

Syddansk Universitet

Two cases of erythema induratum of Bazin - a rare cutaneous manifestation of tuberculosis

Leicht von Huth, Sebastian ; Holm, Anne Lindebo; Lindahl, Kim Hein; Johansen, Isik Somuncu

Published in:
International Journal of Infectious Diseases

DOI:
[10.1016/j.ijid.2015.08.002](https://doi.org/10.1016/j.ijid.2015.08.002)

Publication date:
2015

Document version
Final published version

Document license
CC BY-NC-ND

Citation for pulished version (APA):
von Huth, S., Øvrehus, A. L., Lindahl, K. H., & Johansen, I. S. (2015). Two cases of erythema induratum of Bazin - a rare cutaneous manifestation of tuberculosis. International Journal of Infectious Diseases, 38(September), 121–124. DOI: 10.1016/j.ijid.2015.08.002

General rights

Copyright and moral rights for the publications made accessible in the public portal are retained by the authors and/or other copyright owners and it is a condition of accessing publications that users recognise and abide by the legal requirements associated with these rights.

- Users may download and print one copy of any publication from the public portal for the purpose of private study or research.
- You may not further distribute the material or use it for any profit-making activity or commercial gain
- You may freely distribute the URL identifying the publication in the public portal ?

Take down policy

If you believe that this document breaches copyright please contact us providing details, and we will remove access to the work immediately and investigate your claim.



Medical Imagery

Two cases of erythema induratum of Bazin – a rare cutaneous manifestation of tuberculosis



ARTICLE INFO

Article history:

Received 19 May 2015

Received in revised form 30 July 2015

Accepted 1 August 2015

Keywords:

Tuberculosis

Erythema induratum

Bazin

Cutaneous tuberculosis

IGRA

SUMMARY

Tuberculosis remains a global disease burden, counting more than 9 million new cases per year. Tuberculosis is caused by infection with *Mycobacterium tuberculosis*-complex. Though most commonly affecting the lungs, any organ can become a site of tuberculous infection. Cutaneous tuberculosis is rare, representing 1–2% of all cases of tuberculosis. There are numerous different cutaneous manifestations of tuberculosis. We describe two cases of erythema induratum of Bazin, a so-called tuberculid manifestation of cutaneous TB. Both cases are patients from endemic areas. In the cases presented, there were no signs of other organs affected, and cutaneous lesions disappeared during anti-tuberculous treatment.

© 2015 The Authors. Published by Elsevier Ltd on behalf of International Society for Infectious Diseases. This is an open access article under the CC BY-NC-ND license (<http://creativecommons.org/licenses/by-nc-nd/4.0/>).

1. Introduction

Since the late 80s, industrialized countries have experienced an increasing incidence of tuberculosis (TB), mainly due to immigration. This has led to new health challenges. Even though the notification rates of overall TB and pulmonary TB have been decreasing in the European Union/European Economic Area since 2002, the proportion of extrapulmonary TB has increased from 16.4% in 2002 to 22.4% in 2011.¹

Cutaneous manifestations of TB are rare, and represents 1–2% of all TB-cases.² We describe two cases of erythema induratum of Bazin (EIB), a rare cutaneous manifestation of TB, in immigrants from endemic areas, presented with no or few symptoms of active TB.

2. Case presentation

2.1. Case #1

An Afghan male, age 45, was referred for dermatological evaluation due to round, tender, erythematous skin lesions on both lower extremities, sized 1–3 cm in diameter. The patient had fled from Afghanistan over Pakistan to Denmark one year prior to initial evaluation. He was reported previously healthy and without any medication. The skin lesions had been present for some months. The patient reported no night sweats, no weight loss and no pulmonary symptoms.

A punch skin biopsy was performed, and standard histology showed lobar panniculitis with focal non-caseous necrosis,

vasculitis and granulomas (Figure 1A–D). No acid-fast bacilli were demonstrated. The patient was found to have a strong positive Interferon Gamma Release Assay (IGRA)-reaction (Quantiferon®-TB Gold, Cellestis, Ltd., Carnegie, Australia) for *M. tuberculosis* infection. Chest x-ray was normal, and the patient's blood samples were without suspicious findings. The patient was tested negative for HIV and chronic viral hepatitis B and C. Due to the absence of pulmonary symptoms, the positive IGRA was interpreted as a manifestation of latent TB, and the patient underwent six months of mono-therapy with isoniazid and pyridoxine. The skin eruptions were still present at the end of treatment.

The patient was re-evaluated one year after end of treatment. He had increasing dyspnoea, but no expectoration. He had persistent and new onset of skin eruptions, and a repeated skin biopsy showed lobar panniculitis. The IGRA was still positive, and the skin biopsy was polymerase chain reaction (PCR)-negative for *M. tuberculosis*-complex. A positron-emission-tomography-CT (PET-CT) scan revealed one FDG-positive lymph node in the right lung. Biopsy from this lymph node showed numerous lymphocytes, but no acid-fast bacilli or malignant cells. PCR was negative for *M. tuberculosis*-complex. Due to positive IGRA and the histological changes found in the punch skin biopsy, skin lesions were interpreted as erythema induratum of Bazin (EIB). The patient underwent 8 weeks of treatment with ethambutol, rifampicin, moxifloxacin and pyrazinamide, followed by 16 weeks of rifampicin and moxifloxacin. The skin eruptions gradually shrunk, and had disappeared before end of treatment. Prior to initiation of treatment, the patient was evaluated for sarcoidosis and asthma by

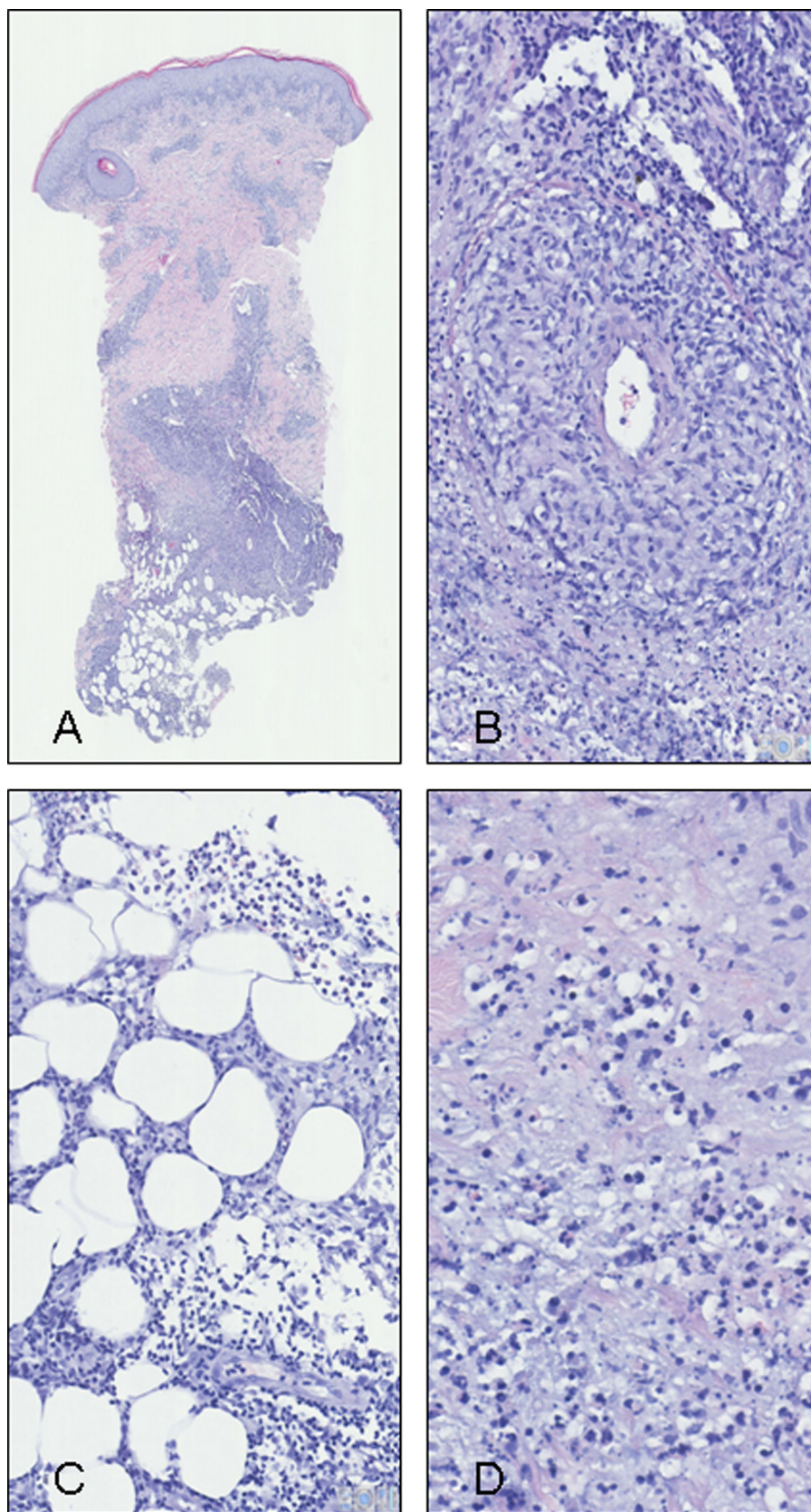

Figure 1. Histopathological findings of erythema induratum of Bazin.

A, Punch biopsy of the skin. B, There is vasculitis, focally granulomatous. C, Deep dermal and subcutaneous inflammation with a dense diffuse neutrophilic and granulomatous infiltrate. D, Widespread leukocytoclasia and necrosis without caseation. (hematoxylin-eosin, original magnifications x 30 (A), x 300 (B and C) and x 500 (D)).

a consultant in pulmonary medicine, but neither was confirmed. The dyspnoea disappeared during treatment.

2.2. Case #2

A 67-year old woman from Romania was referred to dermatological evaluation for tender, round skin-eruptions, primary located on the trunk and lower extremities. The patient had been living in Denmark for the last 30 years, and had no known exposure to TB.

The skin eruptions had been present on/off for the last 25 years, with spontaneous regression some months after presence. Punch skin biopsy revealed non-caseous necrotising panniculitis, with no demonstrated acid-fast bacilli. PCR-assay of the skin biopsy was negative for *M. tuberculosis*-complex. The patient had a strong positive IGRA-reaction. Other blood samples were within reference intervals, and a chest x-ray was normal. The patient was tested negative for HIV and chronic viral hepatitis B and C. The clinical and histologic picture was consistent with EIB.

The patient underwent anti-tuberculous treatment, and the skin lesions shrunk in size. After six months of treatment, a few smaller and painless lesions were still present, and treatment was continued for another three months with acceptable response.

3. Discussion

Cutaneous TB is classified into multibacillary and paucibacillary forms.² Multibacillary forms demonstrate acid-fast bacilli in biopsies, and include tuberculous chancres, scrofuloderma and perforating TB. Paucibacillary forms include TB- verrucosa cutis, lupus vulgaris and tuberculids, and are characterized by the possible absence of acid-fast bacilli. Tuberculids include papulonectrotic tuberculid, lichen scrofulosorum and erythema induratum of Bazin (EIB). Although rare in Western countries, EIB is the most common of the tuberculids. EIB shows female predominance, and the cutaneous lesions often occur on the lower extremities. The lesions are described as tender, erythematous and may vary from 1 to 5 cm in size. The skin lesions may ulcerate, and can in these cases cause permanent scarring and/or hyperpigmentation (Figure 2 – please note that the photo provided is not from the cases described above, but lesions from the cases were similar).

EIB is caused by infection with *M. tuberculosis*-complex. The direct cause of the skin lesions is unknown, but is thought to be caused by autoimmune reaction to the presence of the acid-fast bacilli. EIB shows similarities to nodular vasculitis, which can be caused by sarcoidosis, chronic hepatitis C and other chronic inflammatory conditions. Both conditions represent a hypersensitivity reaction to antigens, e.g. tubercle bacilli. Positive IGRA can support infection with *M. tuberculosis*-complex, and is thus useful in differentiation between EIB and other causes of nodular vasculitis.³

Case 1 was re-evaluated due to increasing dyspnoea after six months of mono-therapy with isoniazid. Since he showed no expectoration, weight loss or night sweats, and no signs of infiltration by PET-CT, pulmonary TB was not suspected. Since EIB is regarded as an autoimmune reaction, a possible explanation for the dyspnoea is a component of pulmonary vasculitis.

Histologic findings of EIB are non-specific, and include mixed septal and lobular panniculitis with varying combinations of vasculitis, septal fibrosis, granulomatous inflammation and necrosis, which may be caseation-like (Figure 1A-D).⁴



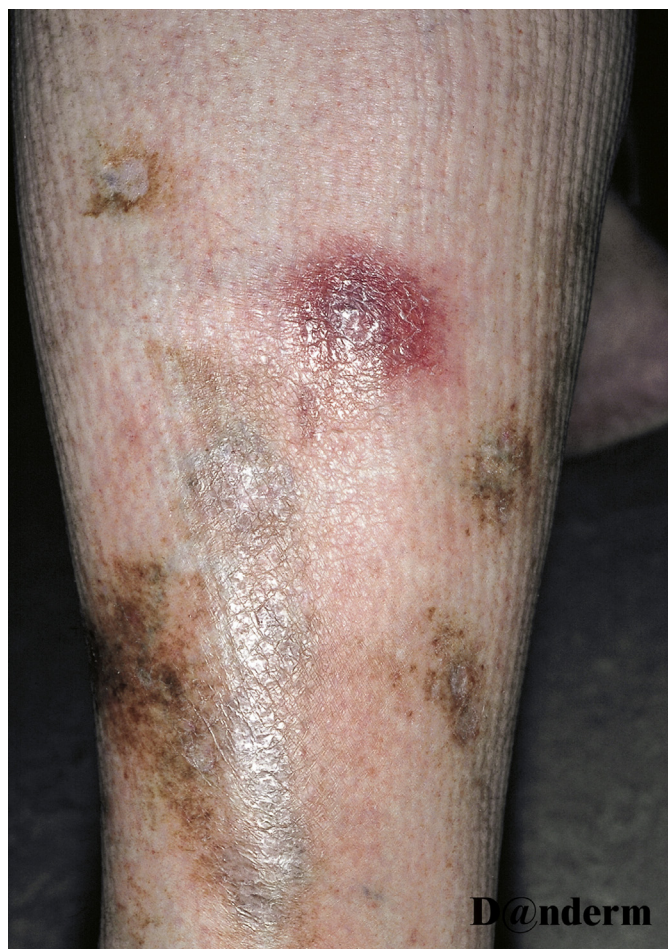

Figure 2. Macroscopic skin changes that are found in erythema induratum of Bazin. Tender, round, erythematous (approx. 3 cm in size) lesion localized to the calf. Please note that the photo provided is not from the cases described above, but lesions from the cases were similar.

Photo courtesy to professor Niels K. Veien, Danderm.

Treatment of EIB does not differ from conventional antituberculous therapy. In the first case described here, moxifloxacin was included, since the patient previously underwent six months of isoniazid therapy for suspected latent TB, resulting in possible isoniazid resistance. Skin lesions may be treated with potassium iodide, but evidence of efficacy is sparse.⁵

We have described two cases of EIB in patients with no obvious symptoms of active TB, who were born in TB-endemic countries, where IGRA has limited clinical relevance in active TB. Still IGRA was in these cases useful in strengthening a clinical suspicion of EIB. However, the confirmation of the diagnosis lay somewhat in the favourable treatment outcome in both cases.

Acknowledgements

The authors wish to thank professor Niels K. Veien, Danderm, for providing a photo of the macroscopic lesions.

Conflicts of interest statement: None of the authors have anything to disclose. No author has neither financial nor personal relationships with other people or organisations that could inappropriately influence their work on this paper.

Funding source: There has been no need for financial support in the making of this paper, and funding source is thus not applicable.

References

1. Sandgren A, Hollo V, van der Werf MJ. Extrapulmonary tuberculosis in the European Union and European Economic Area, 2002 to 2011. *Euro Surveill* 2013;**18**(12).
2. Bravo FG, Gotuzzo E. Cutaneous tuberculosis. *Clinics in Dermatology* 2007;**25**(2):173–80. <http://dx.doi.org/10.1016/j.clindermatol.2006.05.005>.
3. Vera-Kellet C, Peters L, Elwood K, Dutz JP. Usefulness of Interferon- γ release assays in the diagnosis of erythema induratum. *Arch Dermatol* 2011;**147**(8):949–52. <http://dx.doi.org/10.1001/archdermatol.2011.183>.
4. Segura S, Pujol RM, Trindade F, Requena L. Vasculitis in erythema induratum of Bazin: a histopathologic study of 101 biopsy specimens from 86 patients. *J Am Acad Dermatol* 2008;**59**(5):839–51. <http://dx.doi.org/10.1016/j.jaad.2008.07.030>.
5. Gilchrist H, Patterson JW. Erythema nodosum and erythema induratum (nodular vasculitis): diagnosis and management. *Dermatol Ther* 2010;**23**(4):320–7. <http://dx.doi.org/10.1111/j.1529-8019.2010.01332.x>.

Sebastian von Huth^{a,*}

Anne Lindebo Øvrehus^a

Kim Hein Lindahl^b

Isik Somuncu Johansen^a

^aDepartment of Infectious Diseases, Odense University Hospital,
Denmark

^bDepartment of Clinical Pathology, Odense University Hospital,
Denmark

*Corresponding author. Department of Infectious Diseases,
Odense University Hospital, Sdr. Boulevard 29,
Indgang 18 Penthouse 2. sal, DK-5000 Odense C,
Denmark. Tel.: +45 2023 3878