



Syddansk Universitet

Atypical Hand, Foot, and Mouth Disease Caused by Coxsackievirus A6 in Denmark: A Diagnostic Mimicker

Horsten, Hans-Henrik; Kemp, Michael; Fischer, Thea Kølsen; Hein Lindahl, Kim; Bygum, Anette

Published in:
Acta Dermatovenereologica

DOI:
[10.2340/00015555-2853](https://doi.org/10.2340/00015555-2853)

Publication date:
2018

Document version
Publisher's PDF, also known as Version of record

Document license
CC BY-NC

Citation for pulished version (APA):
Horsten, H-H., Kemp, M., Fischer, T. K., Lindahl, K. H., & Bygum, A. (2018). Atypical Hand, Foot, and Mouth Disease Caused by Coxsackievirus A6 in Denmark: A Diagnostic Mimicker. Acta Dermatovenereologica, 98, 350–354. DOI: 10.2340/00015555-2853

General rights

Copyright and moral rights for the publications made accessible in the public portal are retained by the authors and/or other copyright owners and it is a condition of accessing publications that users recognise and abide by the legal requirements associated with these rights.

- Users may download and print one copy of any publication from the public portal for the purpose of private study or research.
- You may not further distribute the material or use it for any profit-making activity or commercial gain
- You may freely distribute the URL identifying the publication in the public portal ?

Take down policy

If you believe that this document breaches copyright please contact us providing details, and we will remove access to the work immediately and investigate your claim.

Atypical Hand, Foot, and Mouth Disease Caused by Coxsackievirus A6 in Denmark: A Diagnostic Mimicker

Hans-Henrik HORSTEN¹, Michael KEMP², Thea K. FISCHER³, Kim H. LINDAHL⁴ and Anette BYGUM¹

¹Department of Dermatology and Allergy Centre, Odense University Hospital, ²Department of Clinical Microbiology, Odense University Hospital, University of Southern Denmark, ³Virology Surveillance and Research Section, Department of Microbiological Diagnostics and Virology, Statens Serum Institut, Copenhagen, Denmark and University of Southern Denmark, Clinical Institute, and Center for Global Health, and ⁴Department of Clinical Pathology, Odense University Hospital, Odense, Denmark

Since 2008, outbreaks of atypical hand, foot, and mouth disease (HFMD) in children and adults have been reported worldwide. The majority of these outbreaks are caused by a new lineage of Coxsackie virus A6 (CV-A6) presenting a more severe clinical phenotype than the classical childhood HFMD caused by CV-A16. Between June 2014 and January 2016, 23 cases of atypical HFMD disease presented at a Dermatology Department at a regional University Hospital in Denmark. Patients were referred by general practitioners and dermatologists with a variety of clinical diagnoses, including eczema herpeticum, vasculitis, syphilis, dermatophytid, erythema multiforme and Stevens-Johnson syndrome. Three adults and 3 children required hospitalization due to extensive skin involvement and fever. All reported patients had laboratory-confirmed enterovirus infection. This study demonstrated an upsurge in atypical HFMD caused by CV-A6 in the Region of Southern Denmark and that atypical HFMD can be difficult to diagnose clinically as it may mimic other severe skin diseases.

Key words: atypical hand, foot, and mouth disease; Coxsackie-virus A6; diagnostic mimicker.

Accepted Nov 24, 2017; Epub ahead of print Nov 28, 2017

Acta Derm Venereol 2018; 98: 350–354.

Corr: Hans-Henrik Horsten, Department of Dermatology and Allergy Centre, Odense University Hospital, DK-5000 Odense C, Denmark. E-mail: hans-henrik.horsten@rsyd.dk

Hand, foot, and mouth disease (HFMD) is a common viral illness generally affecting children under 7 years of age (1). Classical HFMD is a self-limiting condition presenting with oropharyngeal blisters, papular vesicles on the palms and soles, and sometimes fever. Patients will rarely be referred to the hospital, as symptoms are mild and complications, such as encephalitis and myocarditis, are rare in Europe (2–4). Seasonal outbreaks occur, with incident peaks during the summer and early autumn. The major causative agents have been Coxsackievirus A16 (CV-A16) and enterovirus (EV)-A71 within the species EV-A, members of the virus family *Picornaviridae* in the genus *Enterovirus* (5).

Since 2008 outbreaks of atypical HFMD caused by CV-A6 have been reported worldwide, mostly during the winter in temperate climates (6, 7). An increasing number

of reports indicate that this new lineage of CV-A6 is more virulent, causing a widespread vesicular skin eruption in children as well as adults (8, 9). In atopic children, a clinical presentation resembling eczema herpeticum has been described and termed eczema coxsackium (10, 11).

The histopathological findings are mainly in the epithelium and consist of widespread keratinocyte necrosis and spongiosis, often with formation of vesicles. Neutrophilic exocytosis and reticular degeneration of the basal cell layer also occur. In the papillary dermis there is often massive oedema and a variable inflammatory infiltrate dominated by lymphocytes. As opposed to common findings in other viral diseases, there are no multinucleate cells, inclusion bodies or koilocytes (12, 13).

The aim of this study is to present the clinical and paraclinical features of atypical HFMD, in order to inform physicians about the new phenotype. Intrafamilial cases are also reported.

METHODS

The Department of Dermatology and Allergy Centre, Odense University Hospital see patients referred from primary care physicians, practicing dermatologists and other hospital departments in the Region of Southern Denmark, which covers a population of ~1.2 million people. Based on a clinical picture suspicious of atypical HFMD, specimens were taken as vesicle fluid swabs, oropharyngeal swabs, and/or stool samples. The initial testing for EV was performed at the local Department of Microbiology using an in-house real-time PCR method. EV-positive samples were sent to the National World Health Organization (WHO) Reference Center for Polio at Statens Serum Institut for further characterization. Here, EV-RNA was subjected to a multiplex 1-step real-time assay with semi-nested PCR, and subsequently sequenced using Sanger technique targeting the region encoding the VP1 and VP2 genes, whose sequence corresponds with antigenic serotype (14). In addition, all EV-RNA positive samples were routinely cultivated in 3 cell lines established as part of the poliovirus surveillance programme. For samples that might not have been characterized successfully during the first attempts, the typing procedure was repeated on cultivated material.

RESULTS

From June 2014 until January 2016, a total of 26 patients with a clinical presentation suggesting possible atypical HFMD were tested for EV infection. Of these patients, 23 (88%) tested EV-positive, including 15 adults and 8

children. Thirteen patients tested positive for CV-A6, while the others could not be subtyped. A total of 3 adult patients had negative viral testing. Patients were referred to the department with the following diagnoses: erythema multiforme, Stevens-Johnson syndrome, eczema herpeticum, syphilis, dermatophytid, vasculitis, psoriasis, impetigo and atopic dermatitis. HFMD was suggested as a clinical diagnosis in the referral notes for only one patient. Clinical presentations and descriptions of adults and children are given in **Fig. 1** and **Table I**.

All patients were considered immunocompetent. Two children (#2, #5) and 2 adults (#12, #19) had a history of atopic dermatitis, but none had active dermatitis at the initial evaluation. One adult (#13) had a history of psoriasis. No other patients had a previous history of skin disease. Two adults (#22, #23) had artificial heart valves. One child (#1) developed fever and a vesicular eruption on the trunk during the last day of a 1-week trip to Turkey, while no other patients had a travel history or other significant exposures.



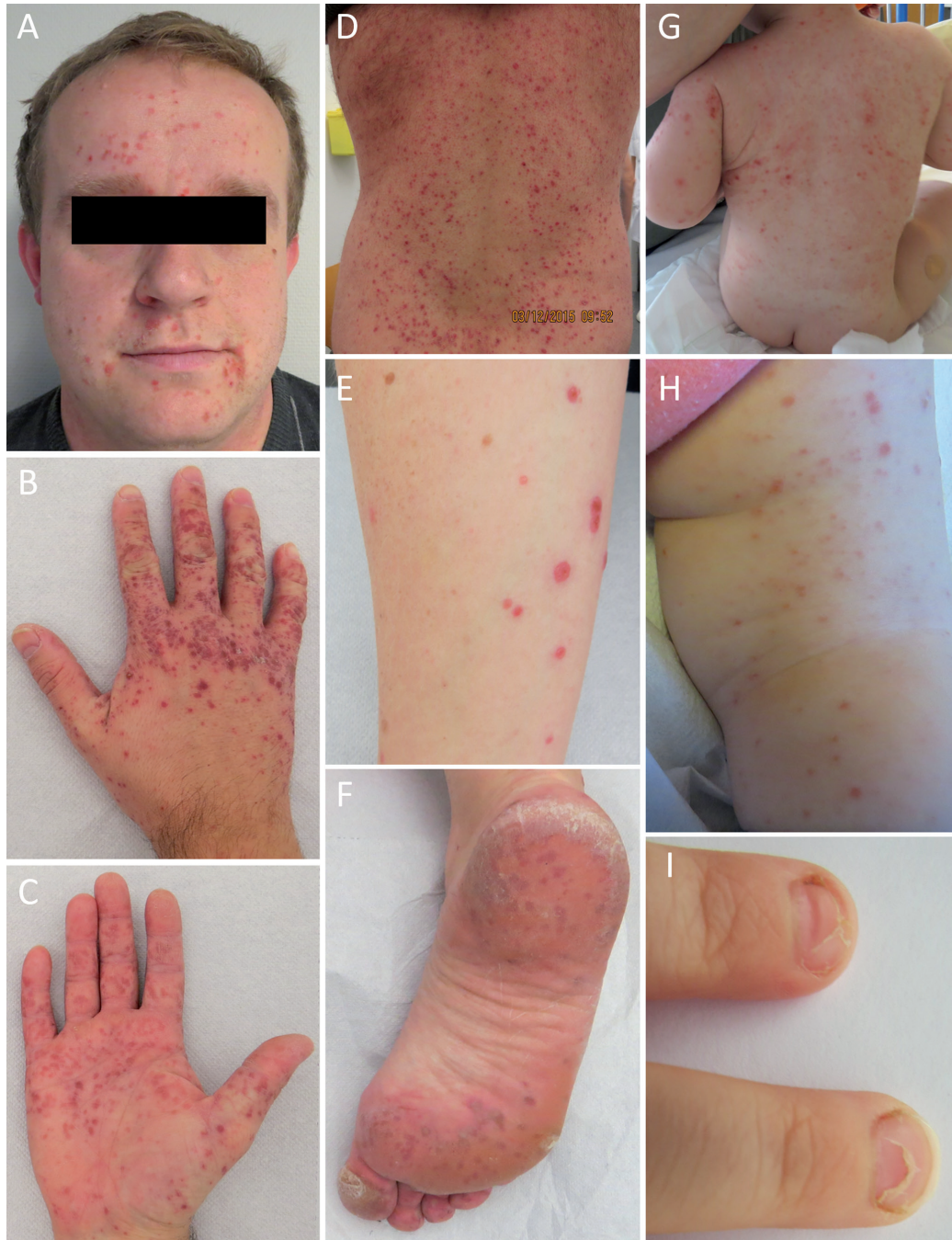

Fig. 1. Examples of skin lesions. Erythematous, papulovesicular eruption on the (A) face, (D) back, (B, C) upper and (E, F) lower limbs of an adult, and (G, H) trunk and leg of a child. (I) Onychomadesis in a child several weeks after remission of skin eruption.

Table I. Clinical presentations and descriptions of 8 children and 15 adults with atypical hand, foot, and mouth disease (HFMD) and confirmed enterovirus infection

Pat. No.	Age, years/ Sex	Fever	Oral symptoms	Involve- ment of hands and feet	Involvement of other sites	Accompanying symptoms	Hospita- lized	Contact with diseased	Skin biopsy
1	1/M	Yes	Yes	Yes	Face, trunk and extremities	No	Yes	No	No
2	1/M	Yes	Yes	Yes	Face, trunk and extremities	No	Yes	No	Yes
3	1/M	Yes	Yes	Yes	Face, trunk and extremities	No	Yes	No	No
4	1/F	Yes	No	Yes	Face and extremities	No	No	Yes, brother with HFMD	No
5	2/M	Yes	No	Yes	Face and extremities	No	No	No	No
6	4/M	Yes	Yes	Yes	Face	No	No	Yes, sister with HFMD	No
7	5/F	Yes	No	No	ND	No	No	Yes, brother and parents with HFMD	No
8	8/M	Yes	No	No	Face, trunk and extremities	No	No	Yes, sister and parents with HFMD	No
9	21/M	Yes	Yes	Yes	Face and buttocks	Diarrhoea	No	No	No
10	23/M	No	Yes	Yes	Face and scrotum	No	No	No	No
11	28/M	Yes	Yes	Yes	Face, wrists, trunk, extremities	No	No	No	No
12	30/M	Yes	Yes	Yes	Face, trunk and extremities	Arthralgia	No	Yes, child with HFMD	Yes
13	31/F	Yes	No	Yes	Face and distal extremities	No	No	Yes, child with HFMD	No
14	32/M	Yes	Yes	Yes	Face, trunk and extremities	No	No	Yes, child with HFMD	Yes
15	33/F	Yes	ND	Yes	ND	No	No	Yes, children and spouse with HFMD	No
16	33/F	ND	ND	Yes	Face, trunk and extremities	ND	No	ND	No
17	34/M	Yes	Yes	Yes	Face, trunk and extremities	ND	Yes	Yes, child with HFMD	No
18	40/M	Yes	Yes	Yes	Wrists and ears	Arthralgia, diarrhoea, testicular pain	No	Yes, child with HFMD	Yes
19	40/F	ND	ND	ND	Face, trunk and extremities	ND	No	ND	No
20	41/M	Yes	Yes	Yes	Face, trunk, extremities, scrotum	No	No	Yes, children and spouse with HFMD	No
21	51/F	No	Yes	Yes	Face, trunk, extremities, genitalia	No	Yes	Yes	Yes
22	58/M	No	No	Yes	No	Arthralgia	No	No	No
23	67/M	Yes	Yes	Yes	Face, trunk and extremities	Arthralgia	Yes	No	No

ND: not determined.

The median age of the adult patients was 33 years (range 28–67 years), and 80% (12/15) presented with fever and oral mucosal symptoms. All adults developed a vesicular eruption and presented skin lesions on the dorsal and palmar surfaces of the hands; 87% (13/15) of adults had facial involvement and 27% (4/15) had lesions on the soles with itching and pain. Seven adult patients sought emergency care and 3 were hospitalized. Of the 8 children included, with a median age of 2 years (range 1–8 years), all presented with fever and 75% (6/8) presented with skin lesions on the hands and feet. Three children were hospitalized with a suspicion of eczema herpeticum or impetigo. Among all included patients, 2 were treated with acyclovir, 4 received systemic antibiotics and 2 received systemic corticosteroids. However, none of these treatments was effective.

Household transmission was documented in 3 families, demonstrating child-to-adult transmission and child-to-child transmission. In 2 of these families, children were only mildly affected compared with their parents, who presented with a severe eruption of atypical HFMD. Among adults, 47% (7/15) reported recent contact with a child who had symptoms compatible with HFMD.

The first sporadic cases of atypical HFMD in our department were seen during summer 2014 and 2015. Subsequently most of our patients were clustered between September 2015 and January 2016 (Fig. 2). No systematic follow-up was performed, but 2 children and no adults were reported to have delayed nail shedding.

EV was identified in vesicle fluid samples (12/12), oropharyngeal swabs (12/16) and stool samples (11/13). In 13 individual cases virus subtyping was performed,

and all identified CV-A6. In the other patients insufficient sample material prevented further subtyping. Details and timing of biological samples are listed in Table II.

Skin biopsies were obtained from 1 child and 4 adults. In 3 of the biopsies, the dominating features were keratinocyte necrosis and foci with confluent necrosis interpreted as erythema multiforme. There was little spongiosis and only sparse intraepithelial inflammation, while oedema and lymphocytic inflammation were found in the papillary dermis. In one patient the epidermis was inconspicuous and the only change was a sparse perivascular infiltrate of lymphocytes. In the biopsy from the child, the epithelium did not have keratinocyte necrosis, but slight degenerative changes were detected. In the papillary dermis, oedema and lymphocytic inflammation were seen. The histopathological conclusion was chronic inflammatory changes with a possible viral aetiology.

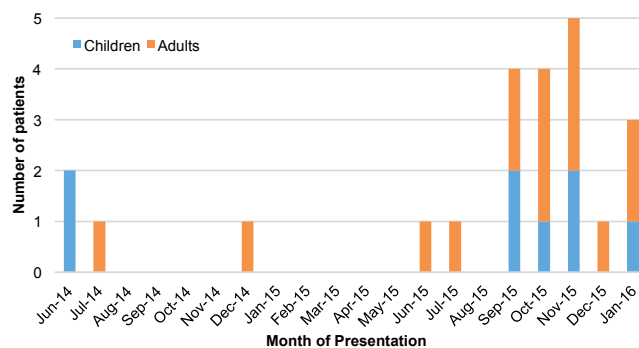

**Fig. 2. Seasonal outbreak of atypical hand, food and mouth disease in 23 Danish patients.**

Table II. Specimen collection (obtained in days after onset of symptoms) and results of diagnostic testing for enterovirus in 23 Danish patients presenting with atypical hand, foot, and mouth disease in the period 2014 to 2016

Specimen (days after onset)	Pat. No.	Vesicle fluid	Oropharyngeal swab	Stool	Enterovirus typing
1	1	ND	Positive	ND	CV-A6
3	23	Positive	Positive	Negative	Not possible
3	11	Positive	Positive	ND	Not possible
4	13	Positive	Positive	ND	Not possible
4	10	Positive	Positive	Positive	CV-A6
5	4	Positive	Negative	ND	CV-A6
5	6	Positive	Positive	ND	CV-A6
5	12	Positive	Positive	ND	Not possible
5	17	Positive	Positive	Positive	CV-A6
6	20	Positive	Negative	Positive	Not possible*
6	5	Positive	ND	ND	CV-A6
7	3	Positive	Positive	ND	CV-A6
8	8	ND	Negative	Positive	CV-A6
9	9	ND	Positive	ND	Not possible
9	18	ND	ND	Positive	Not possible
9	22	ND	ND	Positive	CV-A6
10	15	ND	Negative	Positive	CV-A6
11	21	ND	ND	Positive	CV-A6
14	14	Positive	Positive	ND	CV-A6
15	7	ND	Positive	Negative	Not possible*
34	2	ND	ND	Positive	CV-A6
152	16	ND	ND	Positive	Not possible
~180	19	ND	ND	Positive	Not possible

CV-A6: Coxsackievirus A6; ND: not determined; *relative with CV-A6.

DISCUSSION

This report describes the first outbreak of atypical HFMD caused by CV-A6 in our region of Denmark. A former case report of 2 adults with scalp affection was published in 2012 (15), and recently a childhood case has also been published by our group (11). In recent years CV-A6 has emerged as 1 of the major causes of epidemic HFMD worldwide. The first reported CV-A6 associated outbreak was in Finland in 2008 (6, 16), with subsequent outbreaks in Singapore (17), France (18), China (19, 20), US (21), Thailand (22), Cuba (23), New Zealand (24) and, most recently, the UK in 2014 (25).

Mostly children have been affected during CV-A6 outbreaks. In this study, surprisingly we saw more adult patients than affected children, and also several cases of likely intra-familial transmission. EV is considered highly contagious, and this is supported by the widespread household transmission of CV-A6. Counselling regarding hygiene precautions and information about the risk of infection through contact with fluid in vesicles, saliva, and prolonged stool shedding should be given to prevent disease transmission. In this study, one patient was positive for EV approximately 6 months after onset of symptoms. However, subtyping for CV-A6 was not possible.

All adults had a vesicular eruption involving the palms and dorsal hands, which differs from the typical HFMD, in which the palms are usually favoured. The acral hand and feet eruptions were highly symptomatic and led some adult patients to seek medical assistance in emergency rooms. The palmar and plantar eruption in 2 adult patients led their referring dermatologist to suggest syphilis as a

tentative diagnosis. Several adult patients also displayed facial involvement with widespread vesicles, including the forehead. This was in contrast to children, who mostly had vesicles in a distinct perioral distribution, in accordance with earlier reports (10). Two children aged 1.5 years presented a distinct clinical picture of eczema coxsackium.

The diagnostic methods for determining the presence of EV included vesicle fluid swabs, oropharyngeal swabs and stool samples. Oropharyngeal swabs were positive from day 1 up to 15 days after the onset of symptoms. Stool samples were positive from day 1 to day 180, which exceeds the expected period of faecal excretion of up to 3 months (26, 27).

Skin biopsies were taken from 5 patients due to the atypical clinical picture. Only a few published cases of atypical HFMD have been accompanied by histopathology. One of the important differences between classical HFMD and atypical HFMD is extensive necrosis of the epidermis. The necrotic keratinocytes in CV-A6 associated HFMD may mimic Stevens-Johnson syndrome, erythema multiforme and toxic epidermal necrolysis in the microscope, as was the case in 3 of our 5 biopsies. This can be a possible pitfall, especially when the clinical picture was atypical and could imitate these disorders. A former histopathological study of 3 cases pointed out that intraepidermal vesiculation with a predominantly neutrophil-rich infiltrate was a characteristic feature, as well as a specific involvement of the upper stratum spinosum and stratum granulosum, with relative sparing of the stratum corneum (13). Two of our biopsies were without specific changes, and additional biopsies might be necessary in order to demonstrate the typical histological changes. It has also been reported that histopathology can imitate a severe cutaneous drug reaction (28).

In the presented cases, differential diagnoses to atypical HFMD were ruled out, based on the clinical features, histopathology and PCR for herpes simplex and varicella zoster virus.

The limitation of our study is that it is a case series from a single dermatological department in a hospital setting. The range of referral diagnoses from dermatologists included eczema herpeticum, vasculitis, Stevens-Johnson syndrome and syphilis, highlighting the mimicking of a broad variety of clinical presentations. It is important that clinicians are informed about the atypical presentation of CV-A6-associated HFMD. A correct diagnosis is critical to avoid unnecessary therapy and to provide the patient with accurate prognostic expectations and advice on precautions to limit spread of the disease.

The authors have no conflicts of interest to declare.

REFERENCES

1. Zou XN, Zhang XZ, Wang B, Qiu YT. Etiologic and epidemiologic analysis of hand, foot, and mouth disease in Guangzhou

- city: a review of 4,753 cases. *Braz J Infect Dis* 2012; 16: 457–465.
2. Solomon T, Lewthwaite P, Perera D, Cardoso MJ, McMinn P, Ooi MH. Virology, epidemiology, pathogenesis, and control of enterovirus 71. *Lancet Infect Dis* 2010; 10: 778–790.
 3. Lee MK, Chan PK, HO II, Lai WM. Enterovirus infection among patients admitted to hospital in Hong Kong in 2010: epidemiology, clinical characteristics, and importance of molecular diagnosis. *J Med Virol* 2013; 85: 1811–1817.
 4. Jiang M, Wei D, Ou WL, Li KK, Luo DZ, et al. Autopsy findings in children with hand, foot, and mouth disease. *N Engl J Med* 2012; 367: 91–92.
 5. McMinn PC. An overview of the evolution of enterovirus 71 and its clinical and public health significance. *FEMS Microbiol Rev* 2002; 26: 91–107.
 6. Osterback R, Vuorinen T, Linna M, Susi P, Hyypiä T, et al. Coxsackievirus A6 and hand, foot, and mouth disease, Finland. *Emerg Infect Dis* 2009; 15: 1485–1488.
 7. Bian L, Wang Y, Yao X, Mao Q, Xu M, et al. Coxsackievirus A6: a new emerging pathogen causing hand, foot and mouth disease outbreaks worldwide. *Expert Rev Anti Infect Ther* 2015; 13: 1061–1071.
 8. Shin JU, Oh SH, Lee JH. A Case of hand-foot-mouth disease in an immunocompetent adult. *Ann Dermatol* 2010; 22: 216–218.
 9. Ramirez-Fort MK, Downing C, Doan HQ, Benoist F, Oberste MS, et al. Coxsackievirus A6 associated hand, foot and mouth disease in adults: clinical presentation and review of the literature. *J Clin Virol* 2014; 60: 381–386.
 10. Mathes EF, Oza V, Frieden IJ, Cordero K, Yagi S, et al. "Eczema coxsackium" and unusual cutaneous findings in an enterovirus outbreak. *Pediatrics* 2013; 132: e149–157.
 11. Horsten HH, Fisker N, Bygum A. Eczema Coxsackium caused by Coxsackievirus A6. *Pediatr Dermatol* 2016; 33: e230–231.
 12. Second J, Velter C, Calès S, Truchetet F, Lipsker D, et al. Clinicopathologic analysis of atypical hand, foot, and mouth disease in adult patients. *J Am Acad Dermatol* 2017; 76: 722–729.
 13. Laga AC, Shroba SM, Hanna J. Atypical hand, foot and mouth disease in adults associated with coxsackievirus A6: a clinicopathologic study. *J Cutan Pathol* 2016; 43: 940–945.
 14. Nielsen AC, Böttiger B, Midgley SE, Nielsen LP. A novel enterovirus and parechovirus multiplex one-step real-time PCR-validation and clinical experience. *J Virol Methods* 2013; 193: 359–363.
 15. Lønnberg AS, Elberling J, Fischer TK, Skov L. Two cases of hand, foot, and mouth disease involving the scalp. *Acta Derm Venereol* 2013; 93: 467–468.
 16. Blomqvist S, Klemola P, Kaijalainen S, Paananen A, Simonen ML, et al. Co-circulation of coxsackieviruses A6 and A10 in hand, foot and mouth disease outbreak in Finland. *J Clin Virol* 2010; 48: 49–54.
 17. Wu Y, Yeo A, Phoon MC, Tan EL, Poh CL, et al. The largest outbreak of hand; foot and mouth disease in Singapore in 2008: the role of enterovirus 71 and coxsackievirus A strains. *Int J Infect Dis* 2010; 14: e1076–1081.
 18. Mirand A, Henquell C, Archimbaud C, Ughetto S, Antona D, et al. Outbreak of hand, foot and mouth disease/herpangina associated with coxsackievirus A6 and A10 infections in 2010, France: a large citywide, prospective observational study. *Clin Microbiol Infect* 2012; 18: E110–118.
 19. Lu J, Zeng H, Zheng H, Yi L, Guo X, et al. Hand, foot and mouth disease in Guangdong, China, in 2013: new trends in the continuing epidemic. *Clin Microbiol Infect* 2014; 20: O442–445.
 20. Wei SH, Huang YP, Liu MC, Tsou TP, Lin HC, et al. An outbreak of coxsackievirus A6 hand, foot, and mouth disease associated with onychomadesis in Taiwan, 2010. *BMC Infect Dis* 2011; 11: 346.
 21. Centers for Disease Control and Prevention (CDC). Notes from the field: severe hand, foot, and mouth disease associated with coxsackievirus A6 – Alabama, Connecticut, California, and Nevada, November 2011–February 2012. *MMWR Morb Mortal Wkly Rep* 2012; 61: 213–214.
 22. Puenpa J, Chieochansin T, Linsuwanon P, Korkong S, Thongkomplew S, et al. Hand, foot, and mouth disease caused by coxsackievirus A6, Thailand, 2012. *Emerg Infect Dis* 2013; 19: 641–643.
 23. Fonseca MC, Sarmiento L, Resik S, Martinez Y, Hung LH, et al. Coxsackievirus A6 and enterovirus 71 causing hand, foot and mouth disease in Cuba, 2011–2013. *Arch Virol* 2014; 159: 2451–2455.
 24. Hayman R, Shepherd M, Tarring C, Best E. Outbreak of variant hand-foot-and-mouth disease caused by coxsackievirus A6 in Auckland, New Zealand. *J Paediatr Child Health* 2014; 50: 751–755.
 25. Sinclair C, Gaunt E, Simmonds P, Broomfield D, Nwafor N, et al. Atypical hand, foot, and mouth disease associated with coxsackievirus A6 infection, Edinburgh, United Kingdom, January to February 2014. *Euro Surveill* 2014; 19: 20745.
 26. Li J, Lin C, Qu M, Li X, Gao Z, et al. Excretion of enterovirus 71 in persons infected with hand, foot and mouth disease. *Virol J* 2013; 10: 31.
 27. Chung PW, Huang YC, Chang LY, Lin TY, Ning HC. Duration of enterovirus shedding in stool. *J Microbiol Immunol Infect* 2001; 34: 167–170.
 28. Chung WH, Shih SR, Chang CF, Lin TY, Huang YC, et al. Clinicopathologic analysis of coxsackievirus a6 new variant induced widespread mucocutaneous bullous reactions mimicking severe cutaneous adverse reactions. *J Infect Dis* 2013; 208: 1968–1978.