

# Hydrocephalus in burbot (*Lota lota* L.) larvae

D. Vanheule<sup>1</sup>, N. Nevejan<sup>1\*</sup>, K. Chiers<sup>2</sup>,  
W. Meeus<sup>3</sup>, A. S. Harzevili<sup>1</sup>, W. Van den Broeck<sup>4</sup>,  
D. De Charleroy<sup>5</sup> and A. Decostere<sup>4</sup>

<sup>1</sup>Laboratory for Aquaculture & ARC, Department of Animal Production, Faculty of Bioscience Engineering, Ghent University, Rozier 44, 9000 Gent, Belgium; <sup>2</sup>Department of Pathology, Bacteriology and Avian Diseases, Faculty of Veterinary Medicine, Ghent University, Salisburylaan 133, 9820 Merelbeke, Belgium; <sup>3</sup>Aqua-ERF, KAHO St.Lieven, Hospitaalstraat 23, 9100 Sint-Niklaas, Belgium; <sup>4</sup>Department of Morphology, Faculty of Veterinary Medicine, Ghent University, Salisburylaan 133, 9820 Merelbeke, Belgium; <sup>5</sup>Research Institute for Nature and Forest (INBO), Kliniekstraat 25, 1070 Brussels, Belgium

## Abstract

During an experiment aimed at elucidating the nutritional requirements of burbot (*Lota lota* L.) larvae, the latter displayed a dorsal swelling of the cranium. Histological examination revealed dilated brain ventricles (hydrocephalus internus). Bacterial culture of the content of the swelling was negative. Slightly elevated copper concentrations were found in the culture water resulting in an increased larval body copper content. This is the first reported case of hydrocephalus in burbot larvae.

## Introduction

The burbot (*Lota lota* L.) is the only freshwater member of the cod family *Gadidae*. In several European countries, this fish species is endangered. The exact cause of its declining populations is unknown but several factors such as pollution, global warming and destruction of the habitats play an important role (Harzevili et al., 2003). Larval rearing and weaning is needed to supply juveniles for restocking programmes and farming activities. Hitherto, little information is available on the nutritional needs of burbot larvae, a necessary prerequisite to be able to develop commercial feeds for these larval stages. Commercial dry feeds would decrease the labour cost and need for space and avoid the introduction of infectious agents as opposed to

live feed (Jensen et al., 2008). It is in this context that an experiment was set up to characterize the nutritional requirements of burbot larvae. During this experiment, a cranial swelling was noted in the burbot larvae which is described in the present study. It is possible aetiologies are listed and discussed.

## Materials and methods

The experimental facilities of the Laboratory for Aquaculture & ARC (Ghent University) obtained 32,000 burbot larvae (14 days post hatching (dph)) from the Research Institute for Nature and Forest (INBO) in Linkebeek, Belgium. They were fed *Artemia* nauplii since 8dph. The larvae were divided over four 90l upwelling tanks and

\* Corresponding author's email: [nancy.nevejan@ugent.be](mailto:nancy.nevejan@ugent.be)

were kept under continuous lighting. The tanks were disinfected beforehand by a combination of hydrogen peroxide (210g/l) and peroxyacetic acid (55g/l). Aerated tap water was used which was supplied through copper pipe lines. The hydraulic retention time was 1.5h. The levels of ammonia and nitrite did not exceed 0.05mg/l and 0.01mg/l, respectively. The average dissolved oxygen concentration was 7.02mg/l and was never lower than 6.67mg/l. The temperature of the water was  $12.1^{\circ}\text{C} \pm 1.3^{\circ}\text{C}$  during the first four weeks. Then the temperature was gradually increased to  $14.9^{\circ}\text{C} \pm 1.3^{\circ}\text{C}$ . The pH of the water ranged from 7.58 to 7.70. The carbonate hardness was  $9^{\circ}\text{d}$  ( $161.1\text{mgCaCO}_3/\text{l}$ ).

In the experimental facilities, the larvae were fed plain *Artemia* nauplii Instar I (SepArt OF 500 $\mu\text{m}$ , Inve Aquaculture, Belgium) at an initial feeding intensity of 50 nauplii/larva (44 nauplii/10ml). After one week, the feeding intensity gradually was increased during the next three weeks to 80 nauplii/10ml. This feeding intensity was maintained for another two weeks. The larvae of tank 1 were fed discontinuously, twice a day. The larvae of tank 2, 3 and 4 were continuously fed *Artemia* nauplii with a peristaltic pump. After two weeks, only the larvae of tank 4 received nauplii enriched with highly unsaturated fatty acids (HUFA) (S.presso, INVE Aquaculture, Belgium) for the remaining live feed phase.

Three weeks following their arrival, a cranial swelling was seen in a small number of burbot larvae. One week later about 20% of the population in tank 1, 2 and 3 displayed this abnormality and most of the other larvae got affected during the next three weeks. Initially, the swelling was only visible upon close examination of the larvae but gradually increased in size

to become easily discernible (Figure 1). The incidence of the cranial swelling of the larvae fed enriched *Artemia* nauplii (tank 4) was less than 5%. Most of the affected larvae died a few days later. A minority fully recovered after some weeks with complete disappearance of the swelling.

At the same time, larvae from the same batch were reared at two other institutes in Belgium (Aqua-ERF and INBO). In these larvae no abnormalities were encountered.

The content of the cranial swelling of the affected larvae was sampled aseptically for bacteriological examination. Samples were inoculated on Columbia agar with 5% sheep blood (Difco, Germany) and plates were incubated at  $23^{\circ}\text{C}$  for five days. Affected and clinically normal larvae were sacrificed using an overdose of a benzocaine solution (1g/10ml ethanol), fixed in neutral buffered formaldehyde or Bouin's solution for histological examination and processed as described previously by Rekecki et al. (2009).

Two weeks following the first observation of the cranial swelling in the larvae, the water and whole larval bodies were analysed for their copper and lead content by means of inductively coupled plasma mass spectrometry (ICP-MS) (Chan et al., 1998).

For comparative purposes, burbot larvae from one of the other institutes exhibiting no abnormalities were also sampled for histological, copper and lead analysis.



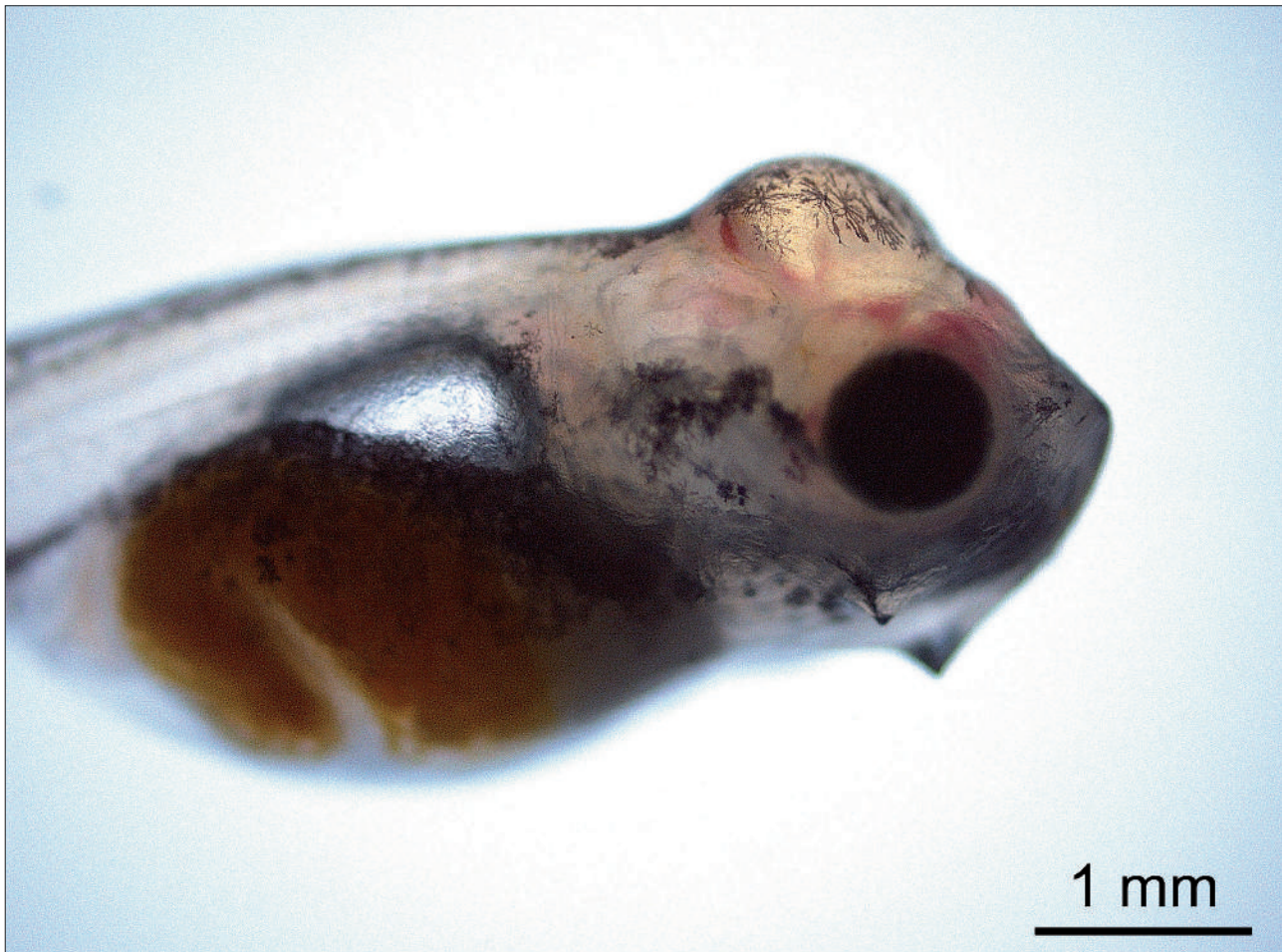

**Figure 1.** Burbot larva (42dph) displaying a cranial swelling.

## Results

No bacterial colonies were observed upon inspection of the incubated agar plates.

Histological examination of the affected larvae revealed a dilation of the forebrain ventricles (hydrocephalus internus). The ventricles protruded dorsally and were only covered by the skin. The dilated ventricles were filled with protein-like material and aggregates of red blood cells occasionally present (Figure 2). Haemorrhagic zones were seen in the neural tissue. The nervous tissue itself and the skin, gills and internal organs displayed no abnormalities, as was the case for all organs in the clinically normal burbot larvae.

The concentration of copper and lead in the water of the affected larvae was  $4.6\mu\text{g/l}$  and below  $0.2\mu\text{g/l}$ , respectively. The concentration of copper in the affected larvae and the clinically normal larvae of the other institute amounted to  $710\mu\text{g/kg}$  and  $414\mu\text{g/kg}$  wet weight, respectively.

## Discussion

Up until now, only a few cases of hydrocephalus in fish have been reported and their aetiology discussed.

Rodger and Murphy (1991) described Atlantic salmon (*Salmo salar* L.) alevins with a congenital





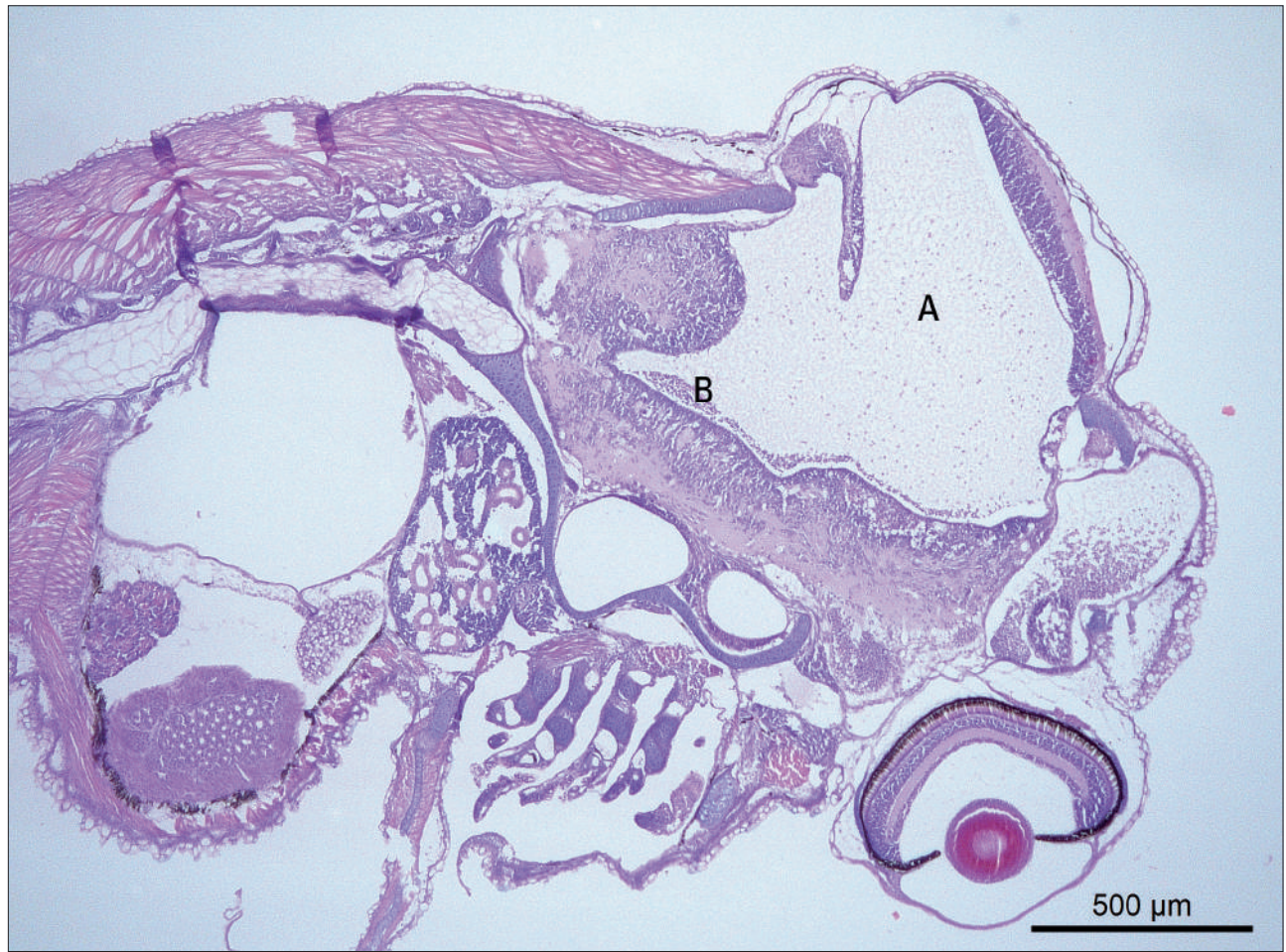

**Figure 2.** Longitudinal histological section (H&E) of a deformed head of an affected burbot larva (38dph). Aggregates of proteins (A) and red blood cells (B) can be detected in the cerebrospinal fluid of the dilated ventricle.

hydrocephalus (externus). Necrotic cells were found in the meninges and on the outer surface of the optic lobes. Some of the alevins had haemorrhages in the subarachnoidal space or in the optic lobes. Muench et al. (1997) reported hydrocephalus internus in four week old channel catfish (*Ictalurus punctatus* L.). Only 0.5 to 3% of the population was affected. In some of the larvae a pale eosinophilic fluid containing red blood cells was found in the distended fourth ventricle. One week later, the incidence dropped below 0.05%. Both anomalies were diagnosed as congenital, because no other causal agents could be detected. In our study, burbot larvae of the same batch were also reared and weaned

at two other institutes. However, no similar deformities were encountered, urging us to speculate that in our case, the main aetiological factor was not genetic.

It is reported that hydrocephalus in pike (*Esox lucius* L.) fry can be caused by two different rhabdoviruses: Pike Fry Rhabdovirus (PFR) and Viral Haemorrhagic Septicaemia Virus (VHSV) (Speare and Frasca, 2006). Both viruses cause a generalized state of disease with high mortality. PFR causes an excess of fluid accumulation in the third ventricle, including brain haemorrhages. In the liver and kidney, necrotic lesions can be found (Muench et al., 1997). VHSV is

known to cause serious problems in European rainbow trout (*Oncorhynchus mykiss* L.). Non-salmonid species like pike can also be infected. Hydrocephalus is the main sign (Meier et al., 1994). In the present case, a possible viral aetiology was excluded because no signs of a generalized state of disease were noted and upon histological examination, no necrotic lesions were seen. The fact that no anomalies were observed in the larvae raised at the two other institutes supports this assumption. Indeed, the tanks in which the larvae were housed, were disinfected before use. If a virus were to have played a role, the larvae would have been carriers upon entering the experimental facilities and one would expect all larvae from this batch (including those kept at the other institutes) to be affected albeit with varying degrees due to their different environment.

In larval salmonids, hydrocephalus can also be the result of inadequate thiamine levels. These low levels can be due to a thiamine degrading factor present in prey fish and consumed by adult salmonids leading to lower thiamine levels in the eggs. Contaminants like PCBs may also play a role (Fitzsimons et al., 2001). Three similar syndromes linked with insufficient thiamine levels are reported: early mortality syndrome (EMS, in salmonids in the Great Lakes), the 'Cayuga syndrome' (in larval landlocked Atlantic salmon) and M74 (in Atlantic salmon from the Baltic Sea) (Fitzsimons et al., 2001). Histological investigation of these larvae revealed the presence of haemorrhages and necrotic zones in the brains (Elliot, 2005). The former could also be seen in the present larvae, but not the necrotic zones. The thiamine level in the burbot eggs was assumed to be sufficient, because larvae of the same origin, but reared at

two other institutes did not suffer from similar disease signs.

Bruno (2005) reported the presence of mostly unilateral cranial nodules in Atlantic salmon fry with unknown aetiology. The cerebellum was displaced dorsally, but no histological abnormalities were detected. In coho salmon (*Oncorhynchus kisutch* L.) fry, a focal swelling on the head due to a cranial defect was described. The aetiology is unknown, but exposure to teratogenic chemicals such as malachite green is suggested as the most likely cause. Malachite green is known to target cranial tissue. A similar sign is seen in salmon fry, with an acquired external hydrocephalus (Speare and Frasca, 2006). The burbot larvae in the present study were not previously exposed to malachite green.

Heavy metals are known to induce a wide range of deformities, including hydrocephalus. For lead, the maximum acceptable toxic concentration for trout fry is 14.6 µg/l (Davies et al., 1976). This is far beyond the level found during this study.

For copper, chronic toxicity concentrations for freshwater fish vary between 2 µg/l and 14 µg/l (Brix et al., 2001). The copper concentration in the water of the present rearing unit was 4.6 µg/l. The copper concentration in the larval tissue was 710 µg/kg wet weight after three weeks of exposure and with a dry weight content of 15%, the calculated body copper content thus amounts to 4.7 µg/g dry weight. Copper exposure of rainbow trout fry to 0.19 µg/l, 4.6 µg/l and 9.5 µg/l for 20 days resulted in a body copper concentration of 4.42 µg/g, 5.82 µg/g and 6 µg/g dry weight, respectively (Marr et al., 1996; Hansen et al., 2002). All exposures resulted



in reduced growth. Deformations were only seen at higher concentrations. Incubation of common carp (*Cyprinus carpio* L.) eggs in water containing 0.2mg/l copper induced mostly vertebral malformations in the larvae, while only some larvae displayed craniofacial deformities (Jezierka et al., 2000). Copper is known to disrupt osmoregulation by influencing the Na<sup>+</sup>/K<sup>+</sup>-adenosine triphosphate pump and the cupric ion replaces the calcium ion in the tight paracellular junctions of the gill cells, leading to increased cell membrane permeability (Zahner et al., 2006). Whether a similar phenomenon took place in the brain of the burbot larva leading to fluid accumulation is unknown. Hence, we cannot confirm nor exclude the slightly elevated copper level of 4.6µg/l having a causative role in the noted hydrocephalus. Important to keep in mind is that burbot is known to be a very sensitive species to polluting agents. Industrial pollution of the aquatic environment is indeed indicated as a reason of the declining populations (Polinski et al., 2010).

When the larvae were fed *Artemia* nauplii enriched with HUFA's, the prevalence of the cranial deformity was markedly lower. Supplementing HUFA's can improve the larval quality and increase their stress resistance, as was seen in several other marine fish species (Sorgeloos et al., 2001; Wilson, 2009; Vizcaino-Ochoa et al., 2010). However, the exact role of HUFA's in these observations remains to be elucidated.

### Acknowledgement

This study was partly financed by the European Commission - European Regional Development Fund (ERDF) – Interreg IV A Flanders – The Netherlands: AquaVlan; the Flemish government and the Province of Oost-Vlaanderen.

Christian Puttevils and Delphine Ameye are thanked for their excellent technical assistance. Annelies Declercq is thanked for her help with the sampling of the larvae. Prof. Dr. Paul Simoens and Prof. Dr. Pieter Cornillie are acknowledged for critically reviewing the manuscript. Prof. Dr. Dominique Adriaens and Anamaria Rekecki are thanked for their help with the interpretation of the histology.

### References

- Brix KV, DeForest DK and Adams WJ (2001). Assessing acute and chronic copper risks to freshwater aquatic life using species sensitivity distributions for different taxonomic groups. *Environmental Toxicology and Chemistry* **20**(8), 1846-1856.
- Bruno DW (1997). Cranial nodules in farmed Atlantic salmon, *Salmo salar* L., fry. *Journal of Applied Ichthyology* **13**, 47-48.
- Chan S, Gerson B and Subramaniam S (1998). The role of copper, molybdenum, selenium, and zinc in nutrition and health. *Clinics in Laboratory Medicine* **18**(4), 673-685.
- Davies PH, Goettl JJP, Sinley JR and Smith NF (1976). Acute and chronic toxicity of lead to rainbow trout *Salmo gairdneri*, in hard and soft water. *Water Research* **10**(3), 199-206.
- Elliot D (2005). Early mortality syndrome in Coho salmon (*Oncorhynchus kisutch*) and Chinook salmon (*Oncorhynchus tshawytscha*) in the Great Lakes. Histopathology Workshop: Reproductive and Early Life Stages Pathology. 12<sup>th</sup> International Conference European Association of Fish Pathologists. Copenhagen 2005.
- Fitzsimons JD, Vandenbyllaardt L and Brown SB (2001). The use of thiamine and thiamine antagonists to investigate the etiology of early mortality syndrome in lake trout (*Salvelinus namaycush*). *Aquatic Toxicology* **52**, 229-239.
- Hansen JA, Lipton J, Welsh PG, Morris J, Cacula D and Suedkamp MJ (2002). Relationship

- between exposure duration, tissue residues, growth, and mortality in rainbow trout (*Oncorhynchus mykiss*) juveniles sub-chronically exposed to copper. *Aquatic Toxicology* **58** (3-4), 175-188.
- Harzevili AS, De Charleroy D, Auwerx J, Vught I, Van Slycken J, Dhert P and Sorgeloos P (2003). Larval rearing of burbot (*Lota lota* L.) using *Brachionus calyciflorus* rotifer as starter food. *Journal of Applied Ichthyology* **19**, 84-87.
- Jensen RN, Ireland SC, Siple JT, Williams SR and Cain KD (2008). Evaluation of egg incubation methods and larval feeding regimes for North American burbot. *North American Journal of Aquaculture* **70**, 162-170.
- Jezierka B, Lugowska K, Witeska M and Sarnowski P (2000). Malformations of newly hatched common carp larvae. *Electronic Journal of Polish Agricultural Universities* **3**, 2.
- Marr JCA, Lipton J, Cacela D, Hansen JA, Bergman HL, Meyer JS and Hogstrand C (1996). Relationship between copper exposure duration, tissue copper concentration, and rainbow trout growth. *Aquatic Toxicology* **36** (1-2), 17-30.
- Meier W, Schmitt M and Wahli T (1994). Viral hemorrhagic septicemia (VHS) of nonsalmonids. *Annual Review of Fish Diseases* **4**, 359-373.
- Muench TR, Sudlow WR and White MR (1997). Internal hydrocephalus of channel catfish fry (*Ictalurus punctatus*). *Journal of Veterinary Diagnostic Investigation* **9**, 306-308.
- Polinski MP, Fehringer TR, Johnson KA, Snekvik KR, LaPatra SE, LaFrentz BR., Ireland SC and Cain KD (2010). Characterization of susceptibility and carrier status of burbot, *Lota lota* (L.), to IHNV, IPNV, *Flavobacterium psychrophilum*, *Aeromonas salmonicida* and *Renibacterium salmoninarum*. *Journal of Fish Diseases* **33**, 559-570.
- Rekecki A, Dierckens K, Laureau S, Boon N, Bossier P and Van den Broeck W (2009). Effect of germ-free rearing environment on gut development of larval sea bass (*Dicentrarchus labrax* L.). *Aquaculture* **293**, 8-15.
- Rodger HD and Murphy TM (1991). Cranial deformities in Atlantic salmon alevins. *Bulletin of the European Association of Fish Pathologists* **11**(6), 219-221.
- Sorgeloos P, Dhert P and Candreva P (2001). Use of brine shrimp, *Artemia* spp., in marine fish larviculture. *Aquaculture* **200**, 147-159.
- Speare D and Frasca SJ (2006). Nervous system. In **"Systematic Pathology of Fish"** (H. Ferguson, Ed.), pp. 218-243. ISBN 978-0-9553037-0-8.
- Vizcaino-Ochoa V, Lazo JP, Baron-Sevilla B and Drawbridge MA (2010). The effect of dietary docosahexaenoic acid (DHA) on growth, survival and pigmentation of California halibut *Paralichthys californicus* larvae (Ayres, 1810) *Aquaculture* **302**, 228-234.
- Wilson R (2009). Dietary effects of n-3 highly unsaturated fatty acid levels on egg and larval quality, and the fatty acid composition of the eggs of Chilean flounder *Paralichthys adspersus* broodstock. *Aquaculture Research* **40**, 1400-1409.
- Zahner HM, VanGenderen EJ, Tomasso JR and Klaine SJ (2006). Whole-body sodium concentration in larval fathead minnows (*Pimephales promelas*) during and following copper exposure. *Environmental Toxicology and Chemistry* **25**(6), 1635-1639.