

RETINA The Journal of Retinal and Vitreous Diseases

Pars Plana Vitrectomy for the treatment of tractional and degenerative lamellar macular holes: functional and anatomical results.

--Manuscript Draft--

Manuscript Number:	Retina-218-1044R2
Full Title:	Pars Plana Vitrectomy for the treatment of tractional and degenerative lamellar macular holes: functional and anatomical results.
Short Title:	Surgery for lamellar macular holes.
Article Type:	Original Study
Keywords:	Tractional Lamellar Macular Hole; Macular Pseudohole; Degenerative Lamellar Macular Hole; Lamellar Macular Hole; Premacular membrane; macular pucker; epiretinal proliferation; epiretinal membrane; pars plana vitrectomy
Corresponding Author:	ANDREA GOVETTO, MD Madrid, SPAIN
Corresponding Author Secondary Information:	
Corresponding Author's Institution:	
Corresponding Author's Secondary Institution:	
First Author:	Marta S Figueroa
First Author Secondary Information:	
Order of Authors:	Marta S Figueroa ANDREA GOVETTO, MD David H Steel Jerry Sebag Gianni Virgili Jean Pierre Hubschman
Order of Authors Secondary Information:	
Manuscript Region of Origin:	SPAIN
Abstract:	<p>Purpose: Functional and anatomic outcomes of vitrectomy with membrane peeling were compared in tractional lamellar macular holes (LMH)/Macular pseudoholes (MPH) versus degenerative LMH.</p> <p>Methods: This multicenter retrospective study enrolled patients with a minimum follow-up of 6 months. The association of spectral-domain optical coherence tomography (SD-OCT) parameters with pre- and postoperative best-corrected visual acuity (BCVA) was analyzed.</p> <p>Results: Seventy-seven (74.8%) tractional LMH/MPH, and 26 (25.2%) degenerative LMH were included. Preoperative BCVA was better in tractional LMH/MPH (0.39 ± 0.2 logMAR, 20/50 Snellen Equivalent) than degenerative LMH (0.56 ± 0.2 logMAR, 20/66 Snellen Equivalent; $p < 0.001$). Premacular membranes (PMM) were found in all tractional LMH/MPH, while LMH associated epiretinal proliferation (LHEP) was present in all degenerative LMH. Primary anatomic success was achieved in 97/103 eyes (94.2%), with foveal restoration occurring earlier in degenerative LMH (1.6 ± 2.3 VS 3.3 ± 3.6 months; $p = 0.025$). BCVA improved in both tractional LMH/MPH and degenerative LMH ($p < 0.001$ and $p = 0.012$, respectively), but was better in tractional LMH/MPH ($p = 0.001$).</p> <p>Conclusions: The presence of PMM and absence of LHEP in all tractional LMH/MPH further distinguishes this from degenerative LMH. BCVA improved in both subgroups, but more so in tractional LMH/MPH. Complete anatomic restoration of foveal</p>

Pars Plana Vitrectomy for the treatment of tractional and degenerative lamellar macular holes: functional and anatomical results.

Short title: Surgery for lamellar macular holes.

Marta S. Figueroa, MD, PhD,¹ Andrea Govetto, MD,^{2,3} David H Steel, MD,^{4,5}

J. Sebag, MD,⁶ Gianni Virgili, MD,⁷ and Jean Pierre Hubschman, MD.²

- 1. Retina Division, Ramon y Cajal Hospital, University of Alcala de Henares Madrid, Spain
- 2. Retina Division, Stein Eye Institute, University of California Los Angeles, USA
- 3. Ophthalmology Department, Fatebenefratelli-Oftalmico Hospital, ASST-Fatebenefratelli-Sacco, Milan, Italy
- 4. Sunderland Eye Infirmary, Sunderland, UK
- 5. Institute of Genetic Medicine, Newcastle University, Newcastle Upon Tyne, UK
- 6. VMR institute for Vitreous Macula Retina, Huntington Beach, California, USA
- 7. Ophthalmology Department, Careggi Hospital, University of Florence, Italy

Each author warrants that he or she has no commercial associations that might pose a conflict of interest in connection with the submitted article.

This study was completed at the Ramon y Cajal Hospital (Madrid, Spain), the Stein Eye institute (Los Angeles, USA), the Sunderland Eye Infirmary (Sunderland, UK) and at the VMR Institute for Vitreous Macula Retina (Huntington Beach, USA).

Corresponding Author:

Andrea Govetto, MD

Department of Ophthalmology, Fatebenefratelli-Oftalmico Hospital

ASST-Fatebenefratelli-Sacco

Piazzale Principessa Clotilde, 3

20121 Milan (Italy).

Email: a.govetto@gmail.com

Keywords:

Tractional Lamellar Macular Hole; Macular Pseudohole; Degenerative Lamellar Macular Hole; Lamellar Macular Hole; Premacular membrane; macular pucker; epiretinal proliferation; epiretinal membrane; pars plana vitrectomy.

Summary Statement:

Pars plana vitrectomy with membrane peeling in the treatment of tractional lamellar macular holes/macular pseudoholes (LMH/MPH) and degenerative LMH has greater functional improvement in the tractional LMH/MPH subgroup. Complete postoperative anatomical restoration occurred in the majority of tractional LMH/MPH lesions, but not in degenerative LMH.

Abstract

Purpose: Functional and anatomic outcomes of vitrectomy with membrane peeling were compared in tractional lamellar macular holes (LMH)/Macular pseudoholes (MPH) versus degenerative LMH.

Methods: This multicenter retrospective study enrolled patients with a minimum follow-up of 6 months. The association of spectral-domain optical coherence tomography (SD-OCT) parameters with pre- and postoperative best-corrected visual acuity (BCVA) was analyzed.

Results: Seventy-seven (74.8%) tractional LMH/MPH, and 26 (25.2%) degenerative LMH were included. Preoperative BCVA was better in tractional LMH/MPH (0.39 ± 0.2 logMAR, 20/50 Snellen Equivalent) than degenerative LMH (0.56 ± 0.2 logMAR, 20/66 Snellen Equivalent; $p < 0.001$). Premacular membranes (PMM) were found in all tractional LMH/MPH, while LMH associated epiretinal proliferation (LHEP) was present in all degenerative LMH. Primary anatomic success was achieved in 97/103 eyes (94.2%), with foveal restoration occurring earlier in degenerative LMH (1.6 ± 2.3 VS 3.3 ± 3.6 months; $p = 0.025$). BCVA improved in both tractional LMH/MPH and degenerative LMH ($p < 0.001$ and $p = 0.012$, respectively), but was better in tractional LMH/MPH ($p = 0.001$).

Conclusions: The presence of PMM and absence of LHEP in all tractional LMH/MPH further distinguishes this from degenerative LMH. BCVA improved in both subgroups, but more so in tractional LMH/MPH. Complete anatomic restoration of foveal microanatomy was rare in degenerative LMH, reflecting significant morphological and pathophysiological differences between the two lesions.

INTRODUCTION

The diagnosis “lamellar macular hole” (LMH) currently includes a heterogeneous group of macular lesions which share common morphologic features such as partial thickness defects in the fovea, irregular foveal contour, and characteristic autofluorescence patterns.^{1,2}

Since the original description of LMH by Gass in 1976, major advances in fundus imaging have led to transformational changes in our understanding of this pathology.³ Specifically, the introduction of high-definition spectral-domain optical coherence tomography (SD-OCT) technology allowed clinicians to study LMH *in vivo* with an unprecedented level of detail.¹ However, with SD-OCT the distinction between LMH and other macular conditions such as macular schisis or pseudohole became controversial.⁴ Consequently, the definition itself of LMH is not uniform in the literature, and it has further changed with improvements in SD-OCT imaging.⁵

Recently, Govetto et. al proposed the distinction between two subtypes of LMH, tractional and degenerative, arguing that they may represent different pathologic conditions with similarly different clinical implications.⁵ The degenerative LMH has a “top hat” morphology on SD-OCT and it is characterized by the frequent presence of a “thick” or “dense” premacular membrane (PMM), recently renamed lamellar macular hole associated epiretinal proliferation (LHEP) by Pang et al.⁶ This subtype of LMH is also characterized by intra-retinal cavitation potentially involving all retinal layers, especially compromise of the foveal photoreceptors (figure 1, A). Tractional LMH is characterized by a “moustache” appearance on SD-OCT. This subtype of LMH is defined by a sharp split at the level of the Henle fiber layer and by the presence of a PMM with little cellularity, while foveal photoreceptors are often spared (figure 1, B).

1
2
3
4
5
6
7
8
9
10
11
12
13
14
15
16
17
18
19
20
21
22
23
24
25
26
27
28
29
30
31
32
33
34
35
36
37
38
39
40
41
42
43
44
45
46
47
48
49
50
51
52
53
54
55
56
57
58
59
60
61
62
63
64
65

However, some authors do not consider tractional LMH to be a “true” LMH but rather a macular pseudohole (MPH) with lamellar cleavage, due to the apparent lack of tissue loss.⁴ Thus, in view of the absence of universal consensus and ongoing controversy on LMH definition and classification, the authors chose to adopt more inclusive terminology: in this work, the terms “tractional” LMH and “macular pseudohole” (MPH) were both used to refer to those lesions with PMM, foveal traction and macular schisis, while the term “degenerative LMH” was employed for those lesions with LHEP.

To date, there is no consensus regarding the treatment of tractional LMH/MPH and degenerative LMH, as published data does not provide any clear recommendations.⁵ In fact, some contend that observation is preferable to surgery, as these lesions have been shown to be relatively stable over time.^{5,7} Yet, surgical intervention with pars plana vitrectomy (PPV) and peeling of PMM or LHEP may be considered in clinically significant cases with visual acuity deterioration or anatomic progression.⁷ However, few studies have investigated surgical outcomes in eyes with degenerative LMH versus tractional LMH/MPH, and the published results are somewhat controversial, particularly in those lesions with LHEP.⁸⁻¹⁰ Indeed, while dell’Omo et al. and Lai et al. reported that the presence of LHEP does not seem to influence the natural course of LMH and the response to surgery,^{8,9} their conclusions were not confirmed in a subsequent study by Ko et al.¹⁰

Therefore, this study performed in-depth analyses of functional and anatomic surgical results after PPV with peeling of the PMM or LHEP in patients diagnosed with degenerative LMH as compared to tractional LMH/MPH.

MATERIAL AND METHODS

This retrospective observational study was approved by the Institutional Review Boards of the Ramon y Cajal University Hospital (Spain), the Sunderland Eye infirmary (UK), the University of California Los Angeles (USA). This research project adhered to the tenets of the Declaration of Helsinki and was designed in compliance with the Health Insurance Portability and Accountability Act regulations.

The clinical records and SD-OCT images of patients diagnosed with either tractional LMH/MPH or degenerative LMH between January 1, 2010 and January 1, 2017 were evaluated by four retina specialists (M.S.F., D.S., J.S. and J.P.H.) at the the Ramon y Cajal University Hospital, the Sunderland Eye infirmary, the Stein Eye Institute and the VMR Institute for Vitreous Macula Retina. In two participating centers, cases were identified by a medical billing record search, using the International Statistical Classification of Diseases and Related Health Problems, Ninth Revision (ICD-9) diagnosis codes 362.56 for macular pucker and 362.54 for macular cysts, holes, and pseudoholes. At the Ramon y Cajal University Hospital (Spain) and at the Sunderland Eye Infirmary (UK) the search was carried out manually using proprietary medical database.

Inclusion criteria were the presence of tractional LMH/MPH and degenerative LMH treated with PPV and peeling of PMM or LHEP, with a minimum follow-up of 6 months and preoperative as well as postoperative SD-OCT imaging. Exclusion criteria were history of advanced age-related macular degeneration, advanced glaucoma, diabetic retinopathy and other vascular retinal diseases, myopic choroidal neovascularization, macular telangiectasis, retinal dystrophies, uveitis and intraocular infections, trauma, and any previous intraocular surgery apart from uncomplicated cataract surgery.

Comprehensive ophthalmologic exams included best-corrected visual acuity (BCVA) assessment, measurement of intraocular pressure, slit-lamp biomicroscopy, and fundus examination. BCVA was recorded at each visit, reported in Snellen fraction and then converted into logarithm of the minimal angle of resolution (logMAR) values for statistical analysis.

SD-OCT images were obtained with either the Spectralis OCT with eye-tracking dual-beam technology (Heidelberg Engineering GmbH, Heidelberg, Germany) or with the Cirrus HD-OCT 5000 (Carl Zeiss Meditec AG, Oberkochen, Germany) or the Optos SD-OCT/SLO (Optos, Marlborough, Mass, USA). Spectralis OCT scans were analyzed with the Heidelberg Eye Explorer (version 1.8.6.0) using the HRA/Spectralis Viewing Module (version 5.8.3.0), while Cirrus OCT scans were analyzed with the Cirrus review software Version 8.0.

With Spectralis OCT, at each visit all eyes were imaged with at least 2 type of SD-OCT scan patterns: 19 B-scans administered over an area of 20 X 15 degrees with each B-scan spaced 242 μ m apart and a single high-definition horizontal B-scan at 30 degrees. In addition, some of the included eyes underwent high-density scanning over a macular area of either 15 X 10 degrees with 97 B-scan each spaced 31 μ m apart, or 15 X 5 degrees with 131 B-Scan spaced 11 μ m apart. With Cirrus OCT, each eye was imaged with the Macular cube 518 x 128 scans and with the HD 5-line raster. Mean central foveal thickness (CFT) values were obtained automatically by the Heidelberg, Zeiss, and Optos proprietary software. Tractional LMH/MPH and degenerative LMH were identified with SD-OCT, defined according to Govetto et al. as illustrated in figure 1.⁵ A PMM was defined as a single, irregular, and hyper-reflective line above the inner limiting membrane (ILM), often associated with signs of tangential traction (retinal wrinkling) and with the occasional presence of hypo-

reflective spaces between the PMM and ILM (figure 2, A). LHEP was defined as thick and uniform iso-reflective material located above the ILM, covered by a thin hyperreflective line without signs of wrinkling in the underlying retina and without the presence of hypo-reflective spaces between LHEP and the ILM (figure 2, B).

Intraretinal cavitation was defined with SD-OCT as the presence of confluent and round hyporeflective intraretinal spaces potentially involving all retinal layers, with the occasional presence of septae of residual retinal tissue. Intraretinal schisis was defined with SD-OCT as a sharp separation between inner and outer retinal layers with a split located between the outer nuclear layer (ONL) and outer plexiform layer (OPL), at the level of the Henle fiber layer. Intraretinal schisis was also characterized by the presence of multiple hypo-reflective intraretinal spaces, separated by hyper or iso-reflective bridges of retinal tissue.

The presence of a discontinuous ellipsoid or external limiting membrane (ELM) band in the foveal region was considered a sign of photoreceptor compromise and outer retinal disruption.

All patients underwent a standard, three ports 23 or 25-Gauge PPV with PMM or LHEP peel performed by four vitreo-retinal surgeons (M.S.F., D.S., J.S., J.P.H.) with the Constellation vision system (Alcon, Fort wort, TX, USA). ILM removal and combined phacoemulsification cataract surgery were performed at the discretion of the surgeon. Core vitrectomy was performed in all cases. After the creation of posterior vitreous detachment, ILM forceps were used to peel the PMM or LHEP and, in some cases, the ILM up to the vascular arcades. Based on the surgeon's discretion, the use of either intraocular Kenalog (Bristol-Myers Squibb, Irvine, CA, USA), Brilliant blue G (DORC, Zuidland, The Netherlands) or indocyanine green (ICG) was applied over the retinal surface to enhance visualization during ILM peeling. At the end of surgery, the

eyes were filled with balanced saline solution (BSS), air, octafluoropropane (C3F8), or sulfur-hexafluoride (SF6).

All patients were evaluated at least at 1 and 6 months after surgery, and potential post-operative complications were recorded at any time point during the follow up period. Primary anatomic success was defined as the absence of breaks in the inner fovea and the disappearance of either intraretinal cavitation or macular schisis (i.e. absence of any intraretinal hyporeflective spaces as seen with SD-OCT) after a single surgical procedure.

Two courses of post-operative healing were observed: delayed and immediate. Delayed healing was defined as persistence of intraretinal hyporeflective spaces in the foveal region beyond the first month following surgery, with their progressive disappearance during the follow-up period (figure 3). Immediate healing was defined as the complete disappearance of all intraretinal hyporeflective spaces in the foveal region at one month following surgery (figure 4).

Mean and standard deviations were calculated for continuous variables, while frequency and percentages were calculated for categorical variables. Student's t-test was used to compare the statistically significant difference in continuous measurements among all subgroups, Chi-square test was used to compare proportions among the study groups. The association of SD-OCT parameters with BCVA was assessed by means of univariate and multivariate linear or logistic regression, as appropriate. Log-rank test was used to compare the survival functions of the two subgroups of LMH (i.e. anatomical restoration) in Kaplan-Meier survival curves. All analyses were conducted using Stata 15.1 software (StataCorp, College Station, TX, USA).

RESULTS

Preoperative findings:

After the review process, this study enrolled 103 eyes of 103 patients, of whom 38 were males (37%) and 65 were females (63%) with a mean age at surgery of 67 ± 8.9 years (range 31-89) and a mean follow-up of 30.8 ± 28.8 months (range 6-96 months). At presentation, 52 out of 103 eyes (50.5%) were phakic, while the remaining 51 (49.5%) were pseudophakic.

Tractional LMH/MPH was diagnosed in 77 out of 103 eyes (74.8%), while degenerative LMH was diagnosed in 26 out of 103 eyes (25.2%) without significant differences in gender and age between the two LMH subgroups.

Preoperative mean BCVA in the tractional LMH/MPH subgroup was 0.39 ± 0.2 LogMAR (20/50 Snellen equivalent), while the degenerative subgroup BCVA was 0.56 ± 0.2 LogMAR (20/72 Snellen equivalent), $p < 0.001$. A PMM was present in all tractional LMH/MPH (77 out of 77 eyes, 100%), while LHEP was found in all degenerative LMH (26 out of 26, 100%). Only 1 out of 77 eyes with tractional LMH/MPH had both PMM and LHEP. No PMM was diagnosed in degenerative LMH eyes.

Preoperatively, 13 out of 26 eyes (50%) diagnosed with degenerative LMH had outer retinal disruption, which was present in only 11 out of 77 eyes (14.3%) diagnosed with tractional LMH/MPH; $p < 0.001$. In the tractional LMH/MPH subgroup the mean CFT was 24.6% thicker ($p = 0.016$) than the degenerative LMH subtype (279.1 ± 108 μm , range 254-303 μm ; versus 224 ± 66 μm , range 197-250 μm).

Surgical intervention:

Twenty-three-gauge PPV was preferred in most of the cases (85 out of 103 eyes, 82.5%), while in the remaining 18 eyes (17.5%) 25-gauge PPV was performed. Combined phacoemulsification with intraocular lens implantation was performed in 13 out of 103 eyes (12.6%).

Double peeling of PMM or LHEP and ILM was performed in the vast majority of eyes (99 out of 103 eyes, 96.1%), while in the remaining 4 cases (3.9%) just the PMM was removed. The ILM was stained with Brilliant Blue G in 66 out of 99 cases (66.6%), and with ICG in 16 out of 99 eyes (16.2%), while in the remaining 15 eyes (15.2%) chromodissection was not performed.

Fifteen out of 103 eyes (14.6%) were filled with BSS at the end of the surgery. Gas tamponade with C3F8 was performed in 32 out of 103 eyes (31.1%), while in 31 out of 103 eyes (30.1%) SF6 tamponade was preferred. The remaining 25 eyes (24.2%) were partially filled with air.

Intraoperative complications (i.e. iatrogenic retinal break during ILM peel and a choroidal detachment) were encountered in 2 out of 103 eyes (1.9%).

Postoperative anatomic outcomes:

Primary anatomic success was achieved in 97 out of 103 eyes (94.2%), in which either intraretinal cavitation or macular schisis disappeared post-operatively. Surgical intervention was not able to achieve foveal anatomy restoration in 5 tractional LMH/MPH and in 1 degenerative LMH (5.8%), in which there was persistent intraretinal cavitation/macular schisis until the end of the follow-up period. The Kaplan-Meier estimate of the probability to miss primary anatomic success was 36% (95%CI:

27-45%) at 1 month, 17% (95%CI: 10-24%) at 6 months and 3% (95%CI: 0-8%) for those LMH with 12 months follow-up.

Postoperative healing times differed significantly between the two LMH subtypes ($p<0.001$): delayed healing was more frequent in tractional LMH/MPH (37 out of 72 eyes, 51.4%) while immediate healing was prevalent in the degenerative subtype (22 out of 25 eyes, 88%), as illustrated in figure 3 and 4. Kaplan-Meier survival analysis confirmed significant differences between tractional LMH/MPH and degenerative LMH ($p=0.025$) as illustrated in figure 5, A: the tractional LMH/MPH subtype appeared to heal more slowly after surgery (mean time to primary anatomic success 3.3 ± 3.6 months, range 1-14 months) as compared to the degenerative group (mean time to primary anatomic success 1.6 ± 2.3 months, range 1-12 months).

Outer retinal disruption resolved postoperatively in 7 out of 24 eyes (5 tractional LMH/MPH and 2 degenerative LMH, 29.2%), while in the remaining 17 eyes (6 tractional LMH/MPH and 11 degenerative LMH, 70.8%) ellipsoid and/or ELM alterations persisted up to the end of the follow-up period.

The type of tamponade did not significantly change postoperative anatomic success rates and LMH healing time ($p=0.064$); see Kaplan-Meier survival analysis in figure 5, B.

The rate of postoperative complications was low, as they were encountered in only 5 out of 103 eyes only (4.8%): 3 cases (two degenerative LMH and one tractional LMH/MPH) developed full thickness macular holes after a mean follow-up of 8 ± 1.7 months. In the remaining 2 eyes, both degenerative LMH, a rhegmatogenous retinal detachment developed 6 months after surgery. In both cases retinal breaks were located in the periphery, without macular involvement in the retinal detachment.

At the end of the follow up-period most eyes were pseudophakic, with no significant differences among the tractional LMH/MPH (22 out of 26 eyes, 84.6%) and the degenerative LMH (64 out of 77 yes, 83.1%) subgroups, with a p-value = 0.859.

Postoperative functional outcome and correlations with SD-OCT parameters

As illustrated in figure 6, BCVA improved in both degenerative LMH and tractional LMH/MPH ($p < 0.001$ and $p = 0.012$, respectively). At the end of the follow-up period of 30.8 ± 28.8 months, BCVA differences between the two groups remained significant ($p < 0.001$). After adjusting for preoperative BCVA, there was still more postoperative visual acuity improvement in tractional LMH/MPH as compared to degenerative LMH ($p = 0.006$). Changes in BCVA over the follow-up period are summarized in table 1. Having delayed, rather than immediate healing was not associated with significant differences in postoperative visual recovery, even adjusting for baseline BCVA ($p = 0.118$). In eyes with delayed healing, BCVA improved significantly with the disappearance of the break in the inner fovea ($p = 0.002$) and continued to increase with the disappearance of the intraretinal schisis/cavitation up to the end of the follow up period ($p = 0.001$). In both univariate and multivariate logistic regression models, worse preoperative BCVA and preoperative outer retinal disruption were significantly associated with lower postoperative visual recovery ($p < 0.010$ for all coefficients).

DISCUSSION

The optimal management of patients diagnosed with LMH is controversial, and observation is often preferred to surgery due to the relative anatomic and functional stability of these lesions.^{2,5} However, a more interventional attitude may be necessary

1 in cases with signs of anatomic and/or functional deterioration, or if preoperative vision
2 is causing significant disability.^{2,8-10}
3

4 This study analyzed the postoperative functional and anatomic outcomes of
5 vitrectomy with membrane peeling in a large series of patients diagnosed with
6 tractional LMH/MPH and degenerative LMH, and found high rates of anatomic
7 restoration and significant improvement in visual acuity of both subtypes. However,
8 improvements were significantly greater in tractional LMH/MPH, as compared to
9 degenerative LMH. This fact is not surprising given that degenerative LMH cases were
10 characterized by worse preoperative BCVA and higher rates of preoperative
11 ellipsoid/ELM disruption, consistent with previous reports.^{2,5,8-13} Indeed, such
12 preoperative features are robust indicators of worse postoperative functional
13 improvement in all vitreo-macular surgery.¹⁴
14
15
16
17
18
19
20
21
22
23
24
25
26
27

28 In the published literature, postoperative findings in LMH are heterogeneous:
29 dell'Omo and associates and Lai et al. reported that the presence of LHEP does not
30 seem to influence the natural course of the disease or the response to surgery, as
31 compared to eyes without LHEP.^{8,9} Contrastingly, Ko et al. found that BCVA
32 significantly improved after surgery in eyes without LHEP, but showed no change in
33 eyes with LHEP.¹⁰ The variability of such results may be due to the absence of
34 consensus on the definition and classification of LMH, which complicates inter-study
35 comparisons.⁵
36
37
38
39
40
41
42
43
44
45
46
47

48 The differing postoperative healing rates (delayed versus immediate) seen in
49 tractional LMH/MPH and degenerative LMH might be explained by the morphological
50 and pathophysiological differences between these lesions. In degenerative LMH, there
51 is no mechanical separation between inner and outer retina, but rather loss of retinal
52 tissue due to presently unknown pathophysiological mechanisms, with the subsequent
53
54
55
56
57
58
59
60
61
62
63
64
65

1 accumulation of LHEP in the foveal region.⁵ With the removal of the ILM and the LHEP,
2 the residual inner retinal tissue might be free to settle over the foveal floor, with the
3 disappearance of cavitations (immediate healing illustrated in figure 3). In tractional
4 LMH/MPH, mechanical forces exerted by the PMM onto the inner retinal surface cause
5 the elongation and verticalization of the axons of the Müller cells in the Henle fiber
6 layer, resulting in a schisis morphology.⁵ With PPV, PMM and ILM peeling such
7 traction is relieved, and the axons of the Müller cells can return to their original
8 morphology, with the restoration of macular anatomy and the disappearance of the
9 macular schisis (delayed healing, illustrated in figure 4).

10 In the present study, qualitative analysis of the postoperative foveal microstructure
11 also showed significant differences between the two subtypes of LMH. After surgery
12 the majority of tractional LMH/MPH, recovered foveal microstructure almost
13 completely, without evidence of disruption in retinal layers and/or apparent tissue loss
14 (figure 4). This confirms the hypothesis that tractional LMH/MPH is characterized by
15 displacement rather than loss of retinal tissue.^{4,5} Contrastingly, postoperative foveal
16 microstructure in degenerative LMH was disrupted in the majority of cases, further
17 distinguishing these two lesions (figure 3). In degenerative LMH cavitation loss was
18 replaced by mid-reflective material on OCT, similar to LHEP.

19 Limitations of this study include its retrospective nature, which may have
20 caused some bias. Moreover, this was not a single-surgeon series, a fact which could
21 have caused data heterogeneity. Also, no imaging of the vitreo-papillary interface was
22 undertaken, although previous studies identified a higher prevalence of vitreo-papillary
23 adhesion (VPA) in LMH than macular pucker, but lower than full-thickness macular
24 holes.^{15,16} Future studies should explore the relative prevalence of VPA in tractional
25 LMH/MPH vs. degenerative LMH and integrate this information into our fund of

1 knowledge about these two LMH subtypes. Strengths of this study include the
2 adequate size of the study population, which increased the power of statistical
3 analyses, and the long duration of follow up.
4
5

6
7 To conclude, this study analyzed the anatomic and functional results of PPV
8 with PMM or LHEP peeling in a large series of tractional LMH/MPH and degenerative
9 LMH. BCVA improved significantly in both lesions, although functional improvements
10 were greater in the tractional LMH/MPH. Rates of healing differed with delayed healing
11 common in tractional LMH/MPH, and immediate healing in degenerative LMH.
12 Complete anatomic restoration of foveal microanatomy was observed in the majority
13 of the tractional LMH/MPH but not in the degenerative subtype, probably reflecting
14 significant morphological and pathophysiological differences between the two LMH
15 subtypes. Thus, the results presented herein support current thinking which considers
16 tractional LMH/MPH and degenerative LMH as two distinct clinical entities.^{4,5}
17 However, the authors stress the compelling need for uniform terminology and
18 definitions of LMH, MPH and similar macular lesions, which would simplify the design
19 of future research and communication among clinicians.
20
21
22
23
24
25
26
27
28
29
30
31
32
33
34
35
36
37
38

39 Future larger and prospective investigations employing uniform and universally
40 accepted disease classifications and terminology are needed to reduce bias and to
41 better understand the effectiveness of surgical treatment with and PMM or LHEP
42 peeling for both tractional LMH/MPH and degenerative LMH.
43
44
45
46
47
48
49
50
51
52
53
54
55
56
57
58
59
60
61
62
63
64
65

REFERENCES

1. Witkin AJ, Ko TH, Fujimoto JG, et al. Redefining lamellar holes and the vitreomacular interface: an ultrahigh-resolution optical coherence tomography study. *Ophthalmology*. 2006;113(3):388-397.
2. Nava U, Cereda MG, Bottoni F, et al. Long-term follow-up of fellow eye in patients with lamellar macular hole. *Graefes Arch Clin Exp Ophthalmol*. 2017;255(8):1485-1492.
3. Gass JD. Lamellar macular hole: a complication of cystoid macular edema after cataract extraction. *Arch Ophthalmol*. 1976;94(5):793-800.
4. Gaudric A, Aloulou Y, Tadayoni R, Massin P. Macular pseudoholes with lamellar cleavage of their edge remain pseudoholes. *Am J Ophthalmol*. 2013;155(4):733-742.
5. Govetto A, Dacquay Y, Farajzadeh M, et al. Lamellar Macular Hole: Two Distinct Clinical Entities? *Am J Ophthalmol*. 2016;164:99-109.
6. Pang CE, Spaide RF, Freund KB. Epiretinal proliferation seen in association with lamellar macular holes: a distinct clinical entity. *Retina*. 2014;34(8):1513-1523.
7. Bottoni F, Deiro AP, Giani A, Orini C, Cigada M, Staurenghi G. The natural history of lamellar macular holes: a spectral domain optical coherence tomography study. *Graefes Arch Clin Exp Ophthalmol*. 2013;251(2):467-475.
8. dell'Omo R, Virgili G, Rizzo S, et al. Role of Lamellar Hole-Associated Epiretinal Proliferation in Lamellar Macular Holes. *Am J Ophthalmol*. 2017;175:16-29.
9. Lai TT, Chen SN, Yang CM. Epiretinal proliferation in lamellar macular holes and full-thickness macular holes: clinical and surgical findings. *Graefes Arch Clin Exp Ophthalmol*. 2016;254(4):629-638.

10. Ko J, Kim GA, Lee SC, Lee J, et al. Surgical outcomes of lamellar macular holes with and without lamellar hole-associated epiretinal proliferation. *Acta Ophthalmol.* 2017;95(3):e221-e226.
11. Compera D1, Schumann RG, Cereda MG, et al. Progression of lamellar hole-associated epiretinal proliferation and retinal changes during long-term follow-up. *Br J Ophthalmol.* 2017. doi: 10.1136/bjophthalmol-2016-310128.
12. Zampedri E, Romanelli F, Semeraro F, Parolini B, Frisina R. Spectral-domain optical coherence tomography findings in idiopathic lamellar macular hole. *Graefes Arch Clin Exp Ophthalmol.* 2017;255(4):699-707.
13. Schumann RG, Compera D, Schaumberger MM, et al. Epiretinal membrane characteristics correlate with photoreceptor layer defects in lamellar macular holes and macular pseudoholes. *Retina* 2015;35(4):727-735.
14. Falkner-Radler CI, Glittenberg C, Hagen S, Benesch T, Binder S. Spectral-Domain Optical Coherence Tomography for Monitoring Epiretinal Membrane Surgery. *Ophthalmology* 2010;117:798–805.
15. Wang MY, Nguyen D, Hindoyan N, Sadun AA, Sebag J. Vitreo-papillary adhesion in macular hole and macular pucker. *Retina* 2009; 29(5):644-650.
16. Wang MY, Sadun AA, Sebag J. Vitreo-Papillary adhesion and traction. In: *Vitreous - in Health & Disease* (J. Sebag, ed.) Springer, New York, 2014, 299-310.

FIGURE CAPTIONS:

Figure 1: Degenerative and tractional lamellar macular holes / macular pseudoholes. A: Degenerative lamellar macular hole. This subtype of lamellar macular hole has a “top hat” morphology and it is associated with the presence of lamellar macular hole associated preretinal proliferation. These lesions present with intraretinal cavitation, potentially affecting all retinal layers. A foveal “bump” of spared retinal tissue is frequently present, as well as outer retinal disruption. **B. Tractional lamellar macular hole/macular pseudohole.** This subgroup of lamellar macular hole has a “moustache” morphology, and it is associated with the presence of premacular membranes. These lesions present with a “schitic” morphology, with a sharp split located in the Henle fiber layer, which separates inner and outer retina. Foveal photoreceptors are frequently spared.

Figure 2: Differences between lamellar macular hole associated epiretinal proliferation (LHEP) and premacular membrane (PMM) without proliferation. A. LHEP. LHEP (black arrows) appears on SD-OCT as a thick isorefective preretinal formation, covered by a thin hyperreflective line. The LHEP is always in direct contact with the inner limiting membrane, and no signs of retinal wrinkling are present. **B. PMM.** Premacular membrane (white arrows) is visible with SD-OCT as a sharp hyperreflective line, frequently associated with multiple hyporefective empty spaces between the membrane and the inner limiting membrane (white star). Wrinkling of the underlying retina is evident.

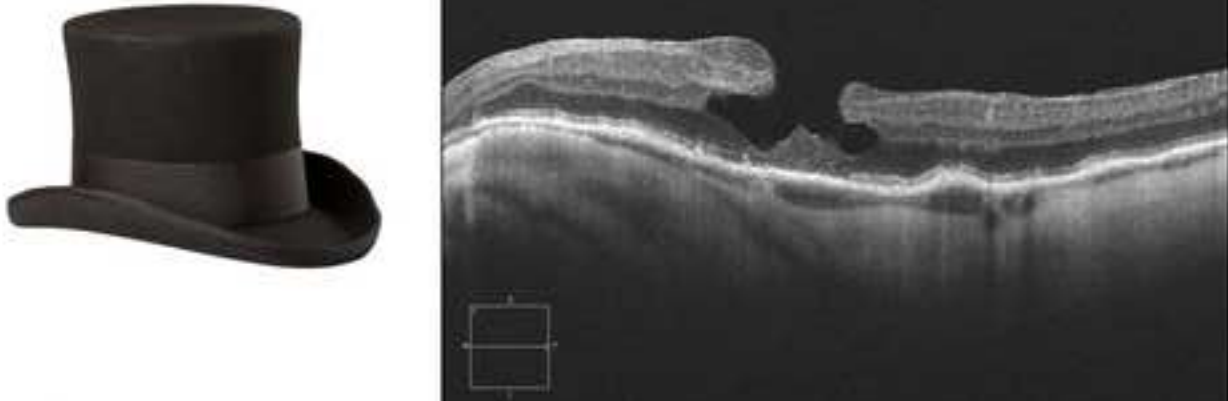
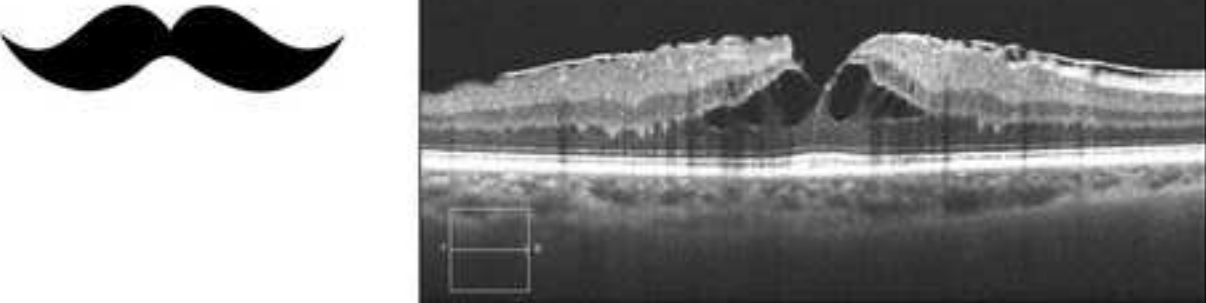
Figure 3: Immediate healing. A. Preoperative appearance. A degenerative lamellar macular hole is diagnosed with spectral-domain optical coherence tomography. **B.**

Postoperative appearance at 1 month. Intraretinal cavitation disappeared, but the foveal microstructure appears disrupted.

Figure 4: Delayed healing. A. Preoperative appearance. A tractional lamellar macular hole/macular pseudohole is diagnosed with spectral domain optical coherence tomography (SD-OCT). **B. Postoperative appearance at 1 month.** The foveal break is closed, but intraretinal hyporeflective spaces are still visible with SD-OCT. **C. Postoperative appearance at 2 months.** Foveal thickness decreased, intraretinal hyporeflective spaces reduced, but are still visible with SD-OCT. **D. Postoperative appearance at 3 months.** At three months, intraretinal hyporeflective spaces disappeared, and the foveal microanatomy is restored.

Figure 5. Kaplan-Meier Analyses of Healing Rates. A. Tractional lamellar macular hole/macular pseudohole versus degenerative lamellar macular hole. Delayed healing is common in the tractional lamellar macular hole (LMH)/macular pseudohole (MPH) subtype, as compared to the degenerative LMH. Therefore, the tractional LMH/MPH subtype appeared to heal significantly more slowly after surgery. **B. Healing rates according to different intraocular tamponade.** There are no significant differences in healing rates among different endotamponade agents.

Figure 6. Preoperative and Postoperative best corrected visual acuity in tractional lamellar macular holes/macular pseudoholes and degenerative lamellar macular holes. In both tractional lamellar macular holes/macular pseudoholes and degenerative lamellar macular holes, best-corrected visual acuity significantly improved after surgery.

A	 The left side of panel A features a black silhouette of a top hat. The right side shows a cross-sectional OCT image of a degenerative macular hole. The hole is characterized by a large, full-thickness defect in the central retina. The edges of the hole are rounded, and there is a noticeable elevation of the surrounding retinal tissue, known as a foveal bump. A small box in the bottom left corner of the OCT image indicates the location of the scan line.	DEGENERATIVE <ul style="list-style-type: none">• Inner/Outer diameter ratio $> 1:2$• Ellipsoid Defect• Round-Edged Cavitation• Foveal Bump• Epiretinal Proliferation
B	 The left side of panel B features a black silhouette of a mustache. The right side shows a cross-sectional OCT image of a tractional macular hole. The hole is characterized by a full-thickness defect with sharp, well-defined edges. The surrounding retinal tissue appears relatively flat, and there are visible intraretinal cystoid spaces. A small box in the bottom left corner of the OCT image indicates the location of the scan line.	TRACTIONAL <ul style="list-style-type: none">• Inner/Outer diameter ratio $< 1:2$• Intact Ellipsoid• Sharp-Edged Split• Intraretinal Cystoid Spaces• Premacular Membrane

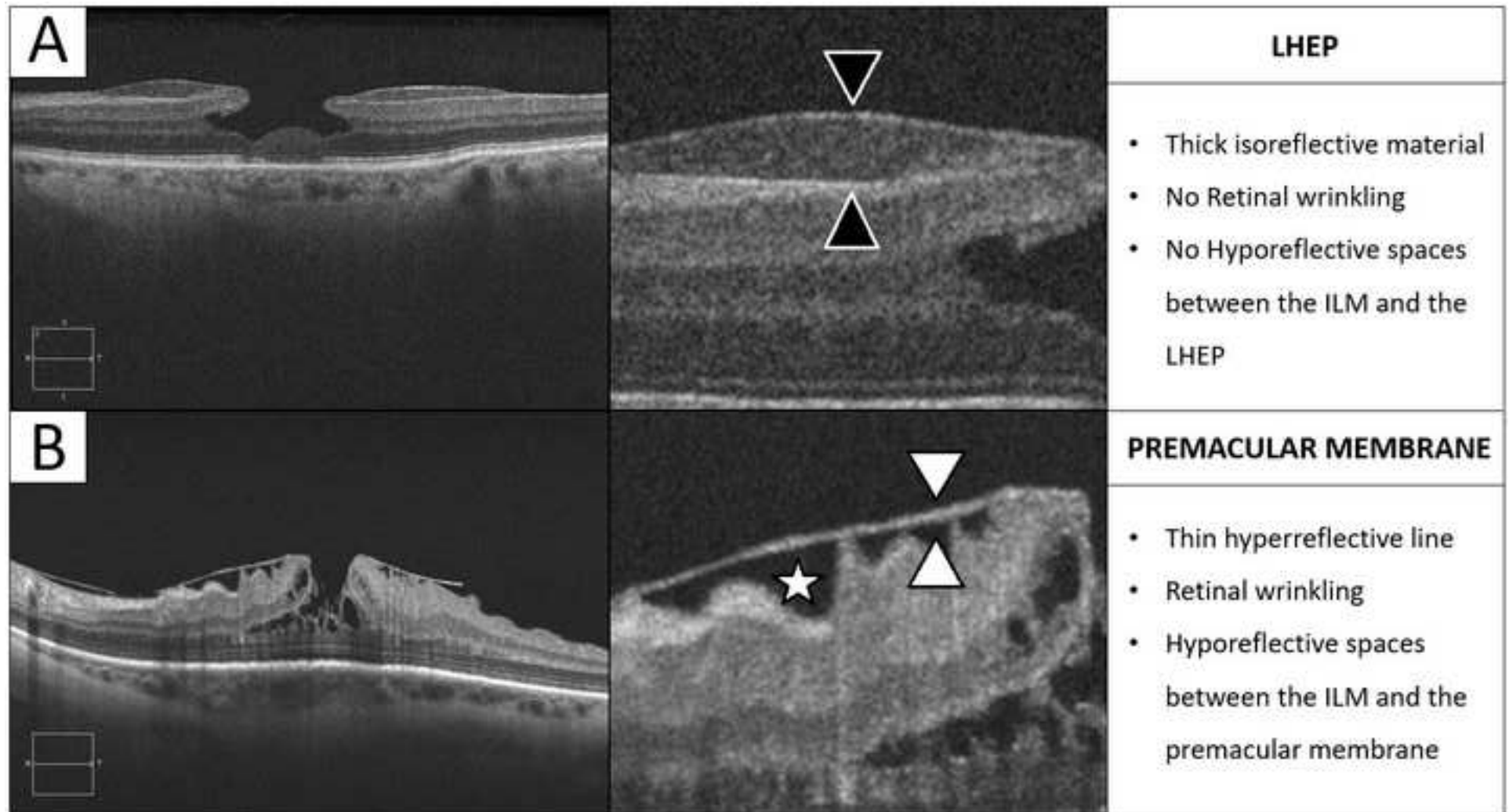

Figure 3

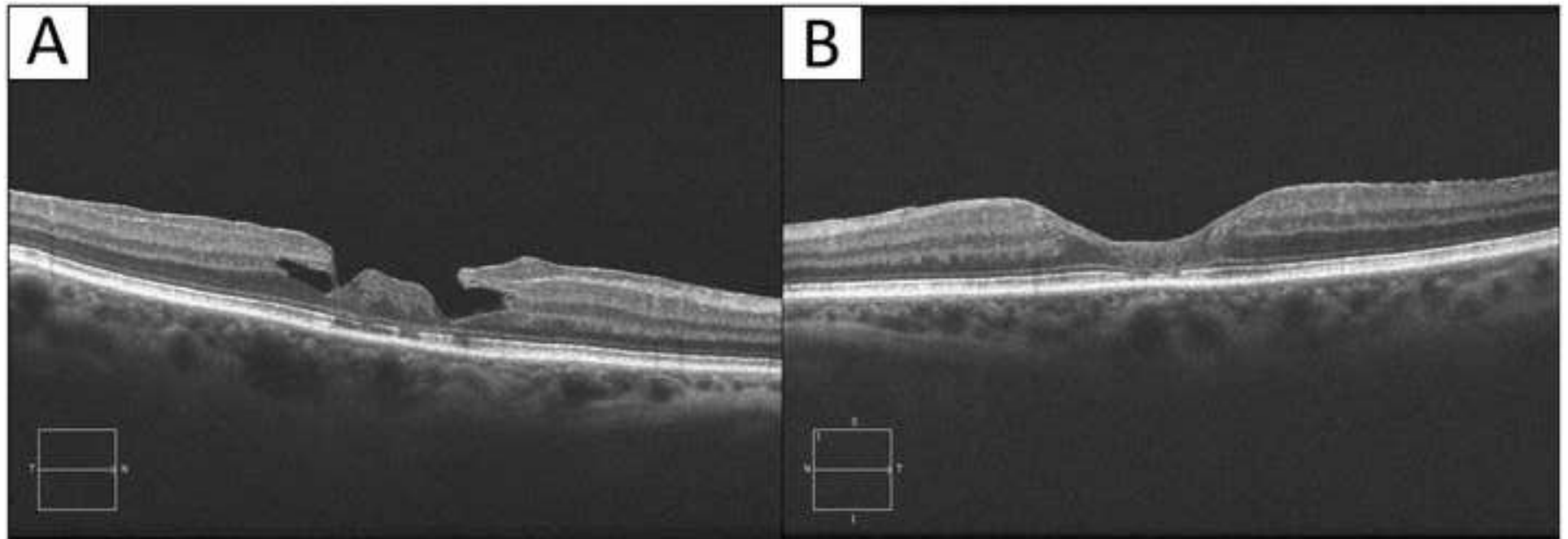

Figure 4

[Click here to download Figure \(Please type in the figure number in the Description Box; Fig 1, Fig 2, etc.\) Figure4300.jpg](#) 

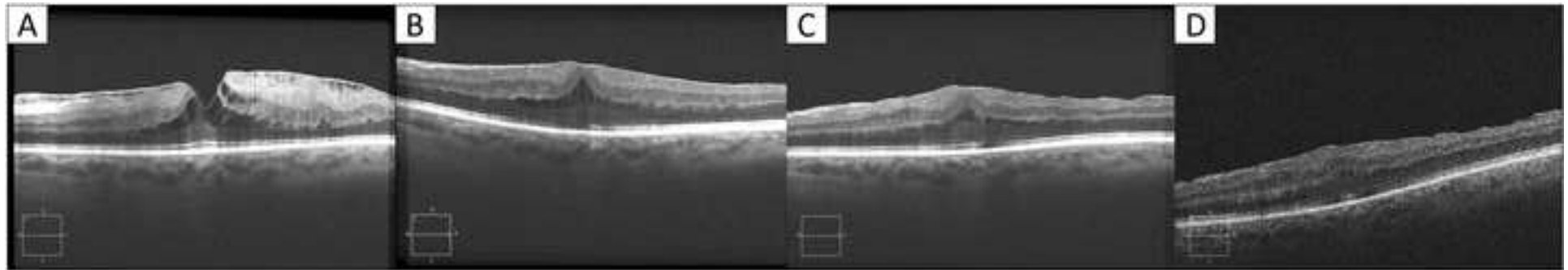

Figure 5

[Click here to download Figure \(Please type in the figure number in the Description Box; Fig 1, Fig 2, etc.\) Figure5tiff.tif](#)

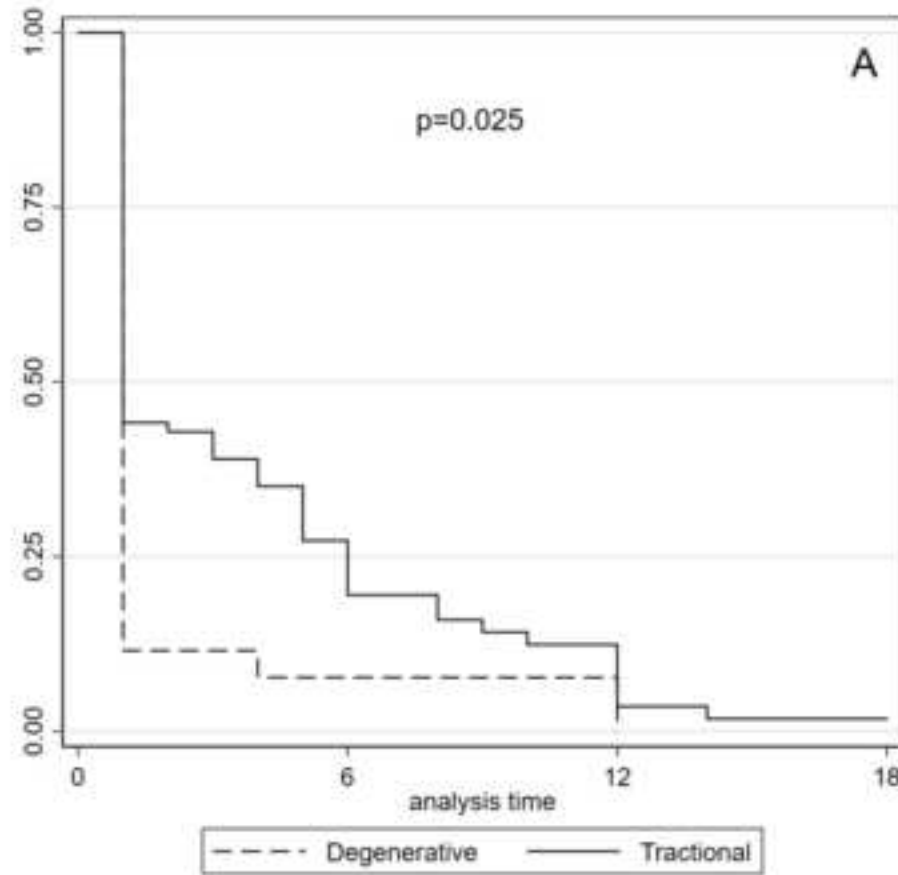

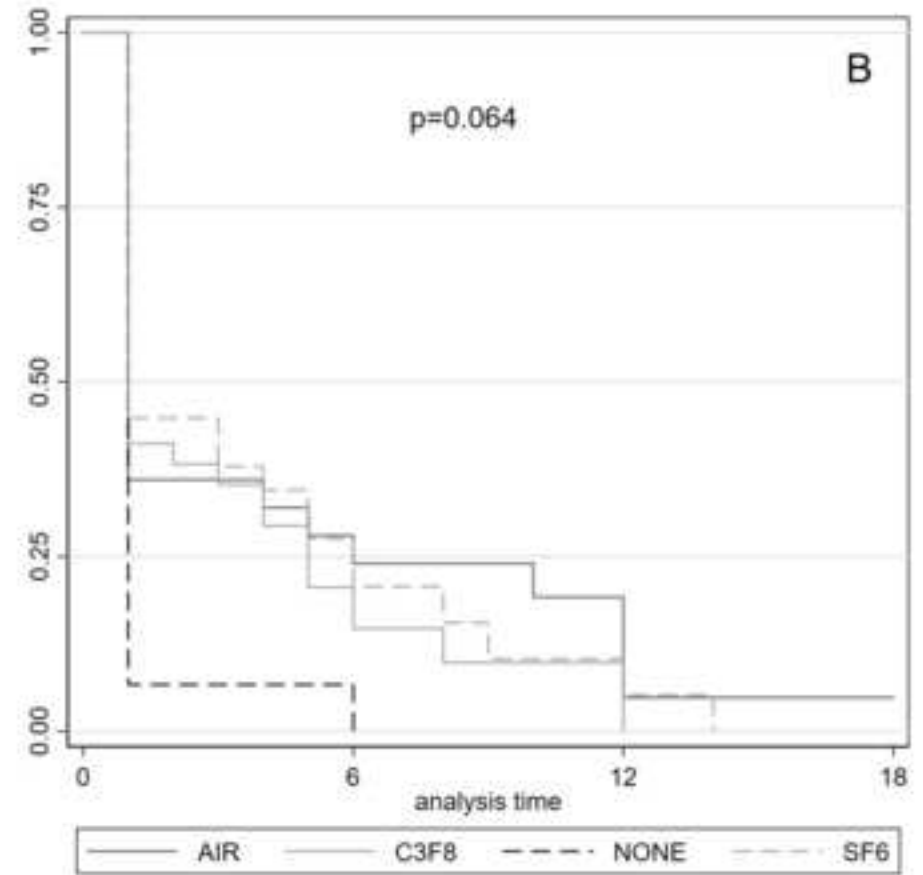

Figure 6

[Click here to download Figure \(Please type in the figure number in the Description Box; Fig 1, Fig 2, etc.\) Figure6new.jpg](#)

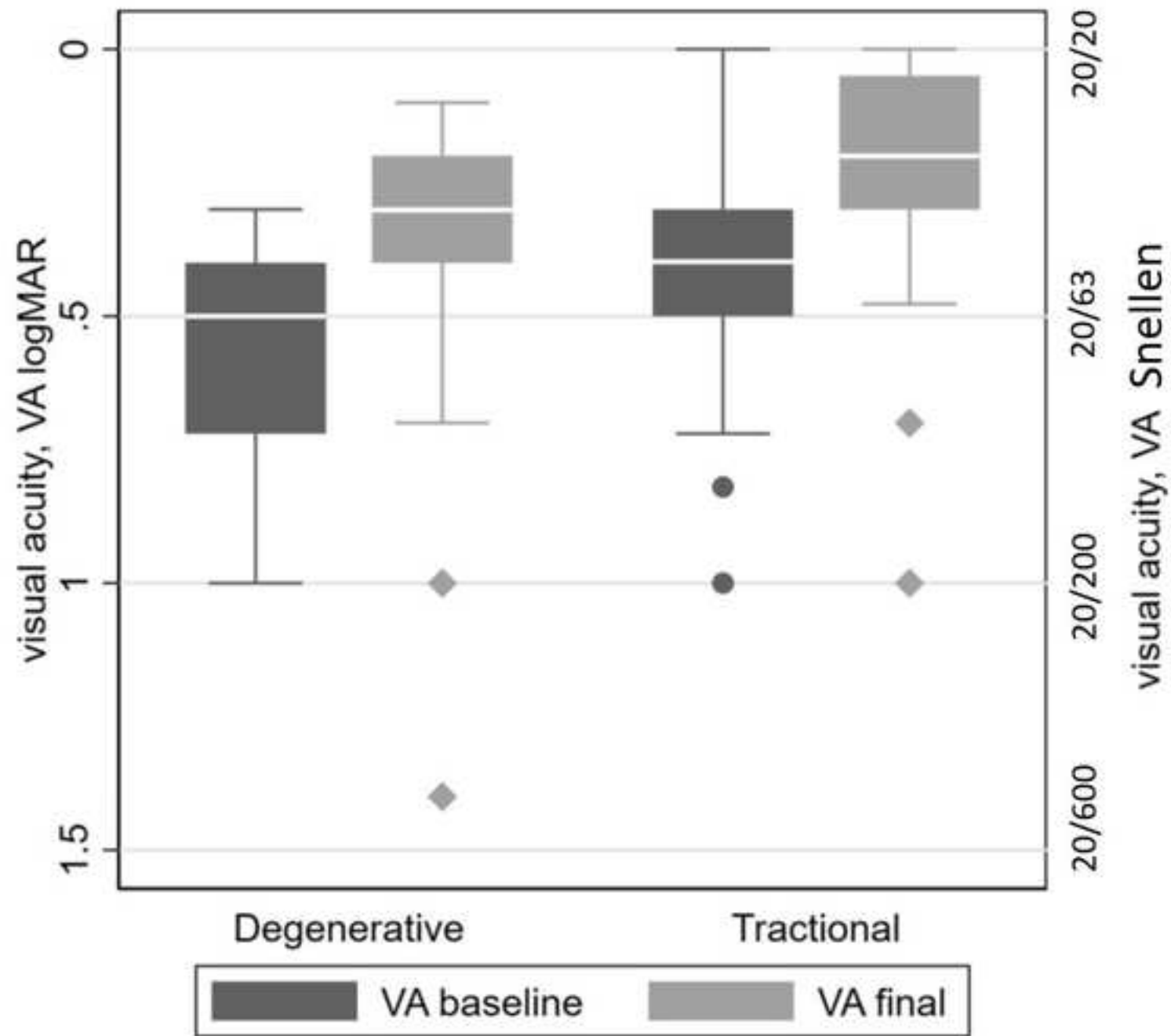

Table 1: Preoperative and postoperative best corrected visual acuity

	Preoperative BCVA	Postoperative BCVA	p-value
Tractional LMH/MPH	0.38 ± 0.19 LogMar (20/48 Snellen Equivalent)	0.18 ± 0.17 LogMar (20/30 Snellen Equivalent)	0.012
Degenerative LMH	0.56 ± 0.19 LogMar (20/72 Snellen Equivalent)	0.39 ± 0.28 LogMar (20/50 Snellen Equivalent)	<0.001
p-value	<0.001	<0.001	

BCVA: Best corrected visual acuity; PMM: Premacular membrane; LMH: lamellar macular hole; MPH: Macular pseudohole.