



Ng YS, Powell H, Hoggard N, Turnbull DM, Taylor RW, Hadjivassiliou M. [Novel POLG variants associated with late-onset de novo status epilepticus and progressive ataxia](#). *Neurology Genetics* 2017, **3**(5), e181.

DOI link

<https://doi.org/10.1212/NXG.0000000000000181>

ePrints link

http://eprint.ncl.ac.uk/pub_details2.aspx?pub_id=243291

Date deposited

27/11/2017

Copyright

Copyright © 2017 The Author(s). Published by Wolters Kluwer Health, Inc. on behalf of the American Academy of Neurology.

This is an open access article distributed under the terms of the Creative Commons Attribution License 4.0 (CC BY), which permits unrestricted use, distribution, and reproduction in any medium, provided the original work is properly cited.

Licence

This work is licensed under a [Creative Commons Attribution 4.0 International License](#)



Yi Shiao Ng, PhD,
MRCP
Helen Powell, BSc
Nigel Hoggard, MD
Doug M. Turnbull, PhD,
FRCP
Robert W. Taylor, PhD,
FRCP
Marios Hadjivassiliou,
MD

Neurol Genet
2017;3:e181; doi: 10.1212/
NXG.0000000000000181

NOVEL *POLG* VARIANTS ASSOCIATED WITH LATE-ONSET DE NOVO STATUS EPILEPTICUS AND PROGRESSIVE ATAXIA

OPEN

Mitochondrial disease is phenotypically and genetically heterogeneous with an estimated prevalence of 1 in 4,300.¹ Mutations in the *POLG* gene, encoding the catalytic subunit of DNA polymerase gamma, are an important cause of mitochondrial disease. The spectrum of clinical manifestations in *POLG*-related mitochondrial disease is variable,² with disease onset ranging from adulthood-onset dominant or recessive progressive external ophthalmoplegia (chronic progressive external ophthalmoplegia), ataxia-neuropathy spectrum, myoclonic epilepsy, myopathy, and sensory ataxia to childhood-onset Alpers syndrome, which is characterized by intractable seizures, psychomotor regression, and hepatic impairment. Epilepsy is a poor prognostic factor in *POLG* mutations,³ and the onset of epilepsy often clusters in childhood (<5 years) and teenage.⁴ However, late-onset epileptic encephalopathy is uncommon.^{4,5} Herein, we describe a patient who died of de novo, late-onset refractory status epilepticus with the identification of 2 novel variants in the *POLG* gene.

Case report. A 69-year-old woman presented with an 8-year history of slowly progressive gait ataxia associated with dysarthria to the regional ataxia center. She also noted to have generalized myoclonic jerks for 9 months. There was no other medical history or relevant family history of any neurologic disorder. On examination, she had evidence of ophthalmoplegia in all directions of gaze. She was found to have prominent gait and lower limb ataxia. Myoclonus was demonstrable with outstretched arms. Reflexes were present and symmetrical. She was just able to walk with a stick and required 1 person's assistance. Mitochondrial disease was suspected, and she underwent a muscle biopsy.

She was admitted acutely to the hospital following 2 episodes of generalized tonic-clonic seizures at age 71. She was treated with IV phenytoin and levetiracetam. Her management was rapidly escalated to the administration of general anesthesia due to convulsive status epilepticus. Laboratory investigations including routine biochemistry, autoantibodies, septic screens,

and CSF analysis were unremarkable, except a slightly raised serum lactate level at 3.3 mol/L (normal: <2.2 mmol/L). EEG showed encephalopathic changes. MRI head T2 and fluid attenuation and inversion recovery sequences revealed stroke-like lesions (figure, A), in addition to the previously documented changes in the clinic (figure, B). Epilepsia partialis continua, affecting the left face, arm, and leg, emerged on day 12 of admission. Her seizures were suprarrefractory to treatment, despite receiving a combination of phenytoin, levetiracetam, clonazepam, propofol, midazolam, and pulse methylprednisolone. She died of worsening epileptic encephalopathy and multiorgan failure after 2 weeks of hospitalization.

This patient was tested negative for common mitochondrial DNA (mtDNA) point mutations, including m.3243A>G, m.8344A>G, and m.8993T>C/G. She was also tested negative for 3 common *POLG* mutations (p.Ala467Thr, p.Trp748Ser, and p.Gly848Ser). Her muscle biopsy revealed histochemical and molecular genetic evidence of mitochondrial dysfunction, including cytochrome *c* oxidase-deficient fibers (figure, C) and variable mtDNA deletions (figure, D). No pathogenic variant was identified in *TWINK* and *RRM2B*. Direct sequencing of the *POLG* gene (GenBank accession number NM_002693.2) identified 2 rare variants, c.1232T>C, p.(Leu411Pro) and c.1721G>A, p.(Arg574Gln), both affecting conserved amino acids and predicted to be damaging (figure, E). Familial segregation studies were not feasible, as she was the only child and both her parents were deceased.

Discussion. Our patient's initial presentation of a progressive cerebellar ataxia plus other neurologic features including external ophthalmoplegia and myoclonus is highly suggestive of a mitochondrial etiology. Moreover, her neuroimaging findings of bilateral signal abnormalities in thalami, cerebellar dentate nuclei, and cerebellar atrophy have previously been reported in *POLG*-related mitochondrial disease.⁶ However, the development of fatal epileptic encephalopathy is rather surprising, given the insidious onset of her illness. Our case highlights the progressive nature of *POLG*-related mitochondrial disease, the overlap of clinical syndromes and



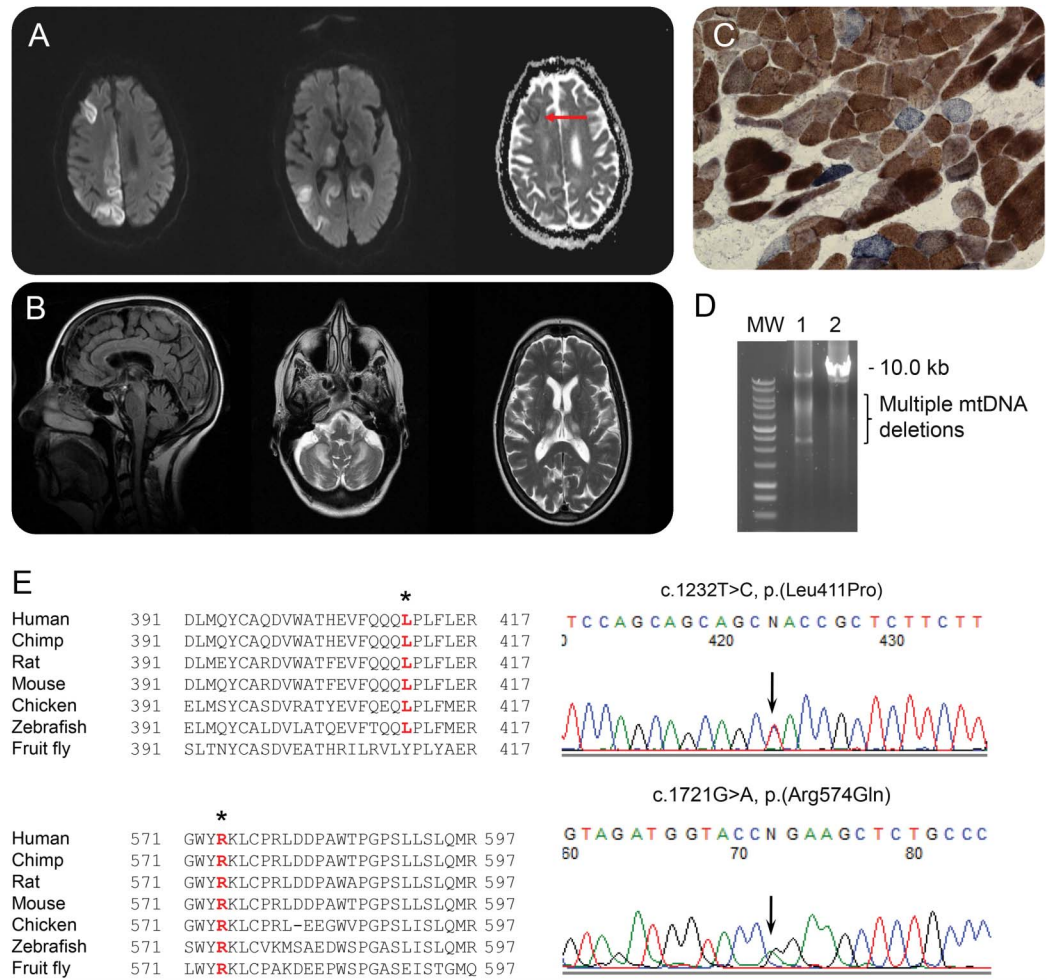

(A) Head MRI performed at age 71 following admission in status epilepticus. Diffusion-weighted imaging sequence showed restricted diffusion in occipital, parietal, and frontal lobes, thalami, and with low ADC map in the right frontal lobe (red arrow). (B) Head MRI performed at onset of ataxia aged 69. Sagittal T1 view showed cerebellar atrophy and axial T2 view showed symmetrical hyperintensities in the cerebellar dentate nuclei and thalami. (C) Sequential cytochrome c oxidase (COX)-succinate dehydrogenase histochemistry demonstrates a mosaic distribution of COX-deficient muscle fibers (blue) among fibers exhibiting normal COX activity (brown). (D) Long range PCR amplification of muscle DNA across the major arc confirms multiple mitochondrial DNA (mtDNA) deletions in patient muscle (lane 1) compared with age-matched control muscle (lane 2); MW = molecular weight marker. (E) Alignments of mutation-containing *POLG* regions across multiple species show the evolutionary conservation of the heterozygous c.1232T>C, p.(Leu411Pro) and c.1721G>A, p.(Arg574Gln) missense *POLG* variants. The c.1232T>C, p.(Leu411Pro) variant is absent from both the ExAC browser (exac.broadinstitute.org) and the NHLBI ESP (evs.gs.washington.edu/EVS/) database (both accessed on October 6, 2016), thus representing a novel missense change, while the c.1721 G>A, p.(Arg574Gln) variant has only identified in 3/120480 alleles on the ExAC browser. A different *POLG* variant affecting the same amino acid c.1720C>T, p.(Arg574Trp) has been previously reported in trans with other known pathogenic variants in 4 unrelated patients, according to the Human DNA Polymerase Gamma Mutation Database (tools.niehs.nih.gov/polg/index.cfm/main/search) (accessed on May 17, 2017). Affected amino acids are highlighted by an asterisk; sequence identity is shown by bold, red typeface.

difficulty of predicting the trajectory of disease progression, and the management challenge of refractory mitochondrial epilepsy.⁴ The presence of focal onset motor status, together with the acute stroke-like lesions, is likely related to the neuronal energy failure⁶ of which inhibitory interneurons have been shown to be particularly vulnerable to mitochondrial dysfunction.⁷

We were unable to unequivocally conclude whether these 2 variants were in cis or in trans. We

speculate that our patient had a late-onset recessive *POLG* disease, given that recessive *POLG* disease is more common than dominant presentations according to our experience and reported cases in the literature. Both variants are located in the linker domain of *POLG*, and we have recently showed that mutations (homozygous or compound heterozygous) in this region are associated with later disease presentation and longer survival compared with other domains within the *POLG* protein.⁴

We propose that *POLG*-related mitochondrial disease should be a differential diagnosis in cases of de novo status epilepticus, particularly with other clinical features such as ataxia and external ophthalmoplegia, irrespective of age. Full sequencing of *POLG* should be performed because more than 20% of patients do not carry 1 of the 3 common mutations,⁴ as exemplified by this case.

From the Wellcome Centre for Mitochondrial Research (Y.S.N., H.P., D.M.T., R.W.T.), Institute of Neuroscience, Newcastle University, Newcastle upon Tyne; and Sheffield Teaching Hospitals NHS Trust and University of Sheffield (N.H., M.H.), Royal Hallamshire Hospital, Sheffield, United Kingdom.

Author contributions: Y. S. Ng: analysis and interpretation of data and drafting and revising the manuscript. H. Powell: acquisition of data and genetic analysis and interpretation of data. N. Hoggard: acquisition, analysis, and interpretation of imaging data. D. M. Turnbull: interpretation of data and revising the manuscript. R. W. Taylor: study concept and design, analysis and interpretation of data, and revising the manuscript. M. Hadjivassiliou: study concept and design, analysis and interpretation of data, and revising the manuscript.

Acknowledgement: The clinical and diagnostic mitochondrial services in Newcastle upon Tyne is funded by the UK NHS Highly Specialised Service for Rare Mitochondrial Disorders of Adults and Children.

Study funding: No target funding reported.

Disclosure: Y. S. Ng holds an NIHR Clinical Lectureship and received funding from the MRC Centre for Neuromuscular Diseases for his doctoral study. H. Powell reports no disclosures. N. Hoggard has served on the editorial board of British Journal of Radiology and has received research support from the Medical Research Council. D. M. Turnbull is supported by the Wellcome Centre for Mitochondrial Research (203105/Z/16/Z) (newcastle-mitochondria.com/), the MRC Centre for Translational Research in Neuromuscular Disease Mitochondrial Disease Patient Cohort (UK) (G0800674), the Lily Foundation and the UK NIHR Biomedical Research Centre for Ageing, and Age-related disease award to the Newcastle upon Tyne Foundation Hospitals NHS Trust. R. W. Taylor is supported by the Wellcome Centre for Mitochondrial Research (203105/Z/16/Z) (newcastle-mitochondria.com/), the MRC Centre for Translational Research in Neuromuscular Disease Mitochondrial Disease Patient Cohort (UK) (G0800674), the Lily Foundation, the UK NIHR Biomedical Research Centre for Aging and Age-related disease award

to the Newcastle upon Tyne Foundation Hospitals NHS Trust, and the UK NHS Highly Specialized "Rare Mitochondrial Disorders of Adults and Children" Service. M. Hadjivassiliou has served on the editorial board of Cerebellum & Ataxias and has been a member of the medical advisory boards of Ataxia UK and Coeliac UK. Go to Neurology.org/ng for full disclosure forms. The Article Processing Charge was funded by the Wellcome Centre for Mitochondrial Research.

This is an open access article distributed under the terms of the Creative Commons Attribution License 4.0 (CC BY), which permits unrestricted use, distribution, and reproduction in any medium, provided the original work is properly cited.

Received March 15, 2017. Accepted in final form June 30, 2017.

Correspondence to Dr. Hadjivassiliou: m.hadjivassiliou@sheffield.ac.uk

1. Gorman GS, Schaefer AM, Ng Y, et al. Prevalence of nuclear and mitochondrial DNA mutations related to adult mitochondrial disease. *Ann Neurol* 2015;77:753–759.
2. Cohen BH, Chinnery PF, Copeland WC. *POLG*-related disorders. In: Pagon RA, Adam MP, Ardinger HH, et al, editors. *GeneReviews*® [Internet]. Seattle: University of Washington, Seattle; 2010: 1993–2016. Available at: <http://www.ncbi.nlm.nih.gov/books/NBK26471/>. Accessed December 18, 2014.
3. Neeve VC, Samuels DC, Bindoff LA, et al. What is influencing the phenotype of the common homozygous polymerase- mutation p.Ala467Thr? *Brain* 2012;135:3614–3626.
4. Anagnostou ME, Ng YS, Taylor RW, McFarland R. Epilepsy due to mutations in the mitochondrial polymerase gamma (*POLG*) gene: a clinical and molecular genetic review. *Epilepsia* 2016;57:1531–1545.
5. Cheldi A, Ronchi D, Bordoni A, et al. *POLG1* mutations and stroke like episodes: a distinct clinical entity rather than an atypical MELAS syndrome. *BMC Neurol* 2013; 13:8.
6. Tzoulis C, Neckelmann G, Mørk SJ, et al. Localized cerebral energy failure in DNA polymerase gamma-associated encephalopathy syndromes. *Brain* 2010;133:1428–1437.
7. Lax NZ, Grady J, Laude A, et al. Extensive respiratory chain defects in inhibitory interneurons in patients with mitochondrial disease. *Neuropathol Appl Neurobiol* 2016; 42:180–193.

Neurology[®] Genetics

Novel *POLG* variants associated with late-onset de novo status epilepticus and progressive ataxia

Yi Shiau Ng, Helen Powell, Nigel Hoggard, et al.

Neurol Genet 2017;3;

DOI 10.1212/NXG.0000000000000181

This information is current as of August 9, 2017

Neurol Genet is an official journal of the American Academy of Neurology. Published since April 2015, it is an open-access, online-only, continuous publication journal. Copyright Copyright © 2017 The Author(s). Published by Wolters Kluwer Health, Inc. on behalf of the American Academy of Neurology.. All rights reserved. Online ISSN: 2376-7839.



Updated Information & Services	including high resolution figures, can be found at: http://ng.neurology.org/content/3/5/e181.full.html
References	This article cites 6 articles, 0 of which you can access for free at: http://ng.neurology.org/content/3/5/e181.full.html##ref-list-1
Subspecialty Collections	This article, along with others on similar topics, appears in the following collection(s): All Clinical Neurology http://ng.neurology.org/cgi/collection/all_clinical_neurology Mitochondrial disorders http://ng.neurology.org/cgi/collection/mitochondrial_disorders MRI http://ng.neurology.org/cgi/collection/mri Spinocerebellar ataxia http://ng.neurology.org/cgi/collection/spinocerebellar_ataxia Status epilepticus http://ng.neurology.org/cgi/collection/status_epilepticus
Permissions & Licensing	Information about reproducing this article in parts (figures,tables) or in its entirety can be found online at: http://ng.neurology.org/misc/about.xhtml#permissions
Reprints	Information about ordering reprints can be found online: http://ng.neurology.org/misc/addir.xhtml#reprintsus

Neurol Genet is an official journal of the American Academy of Neurology. Published since April 2015, it is an open-access, online-only, continuous publication journal. Copyright © 2017 The Author(s). Published by Wolters Kluwer Health, Inc. on behalf of the American Academy of Neurology.. All rights reserved. Online ISSN: 2376-7839.

