See discussions, stats, and author profiles for this publication at: https://www.researchgate.net/publication/333803094

Endocrown Restoration on Postendodontics Treatment on Lower First Molar

Article · May 2019

DOI: 10.4103/jispcd.JISPCD_399_18

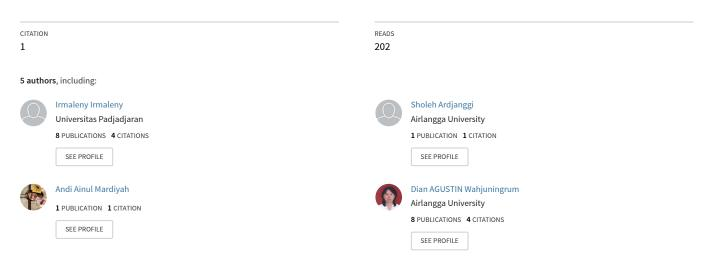

Some of the authors of this publication are also working on these related projects:



BIODEGRADABLE SCAFFOLD MAGNESIUM View project

Case Report

Endocrown Restoration on Postendodontics Treatment on Lower First Molar

Irmaleny¹, Zuleika², Sholeh Ardjanggi³, Andi Ainul Mardiyah³, Dian Agustin Wahjuningrum³

¹Department of Conservative Dentistry, Faculty of Dental Medicine, Padjadjaran University, Bandung, ²Dental Department, Regional General Hospital of Sabang, Sabang, ³Department of Conservative Dentistry, Faculty of Dental Medicine, University of Airlangga, Surabaya, Indonesia

Received : 11-11-18. **Accepted** : 22-01-19. **Published** : 07-06-19.

INTRODUCTION

Restoration is one of the most important things in the field of dentistry, in restoration, there are two main things that must be considered, that was esthetic factors and functional factors. A tooth after endodontics treatment require more complex restoration than normal tooth, because lot of factors needed to be observed first, one of which is tissue residue, root canal anatomy, and even the economics condition of the patient. Post, cores, and crowns themselves have several contra indications in their use, therefore a dentist must be able to have other alternatives in the choice of restoration. Endocrown is an alternative that can be used by a dentist in performing postendodontics restoration.

KEYWORDS: Endocrown, endodontics, esthetic, postcore crown, restoration, vertucci type canal

Endodontics is one of the most common treatments in the field of Dentistry. Endodontics is the treatment of the pulp or root canal, where teeth that have been treated with endodontic treatment have different characteristics with teeth that are not treated endodontic, one of which is endurance or fragility of the tooth structure. Other factors that must be considered are the position of the tooth, anatomy of the tooth itself and the root canal, the remaining healthy tissue structure, the functional activities in the area of dental occlusion, the age of the tooth and the patient itself, the supporting tissue of the tooth which is the periodontal includes alveolar and gingiva, even the financial aspects of the patient. Therefore, the choice of restoration must be exactly as indicated.

The selected restoration in postendodontic treatment must pay attention to various aspects, as mentioned above. Post, core, and crown are one of the main choices of various restoration options on tooth that have been carried out by endodontics. Post, core, and crown are the main choices because of the excellent esthetic, functional factors.^[1-4] The use of composite post and cores, when used appropriately and according to indications, results in long-term satisfaction. Limitations on the use of postcore, including root anatomical

Access this article online				
Quick Response Code:	Website: www.jispcd.org			
	DOI: 10.4103/jispcd.JISPCD_399_18			

variations, dilaceration or short roots, small diameter root shapes, and high costs. An alternative to the use of post and crown is the use of adhesive endodontic crown or also called endocrown.^[5-7]

Endocrown is a partial crown made from ceramic material or composite resin which is applied with resin cement to the postendodontic teeth. This restoration is full occlusal coverage and takes advantage of the pulp chamber to increase the adhesive surface area. Materials used for the manufacture of endocrown are feldsphatic and glass-ceramic, hybrid composite resins, and computer-aided design and computer-aided manufacturing (CAD/CAM) ceramics and composite resins.^[6,8] Endocrown indications include loss of extensive tooth structure, small intermaxillary spaces where rehabilitation using pegs and crowns is not possible because of insufficient thickness of ceramic material, and cases where postuse is contraindicated because there are anatomic variations of the roots.^[7,9]

Address for correspondence: Dr. Dian Agustin Wahjuningrum, Department of Conservative Dentistry, Faculty of Dental Medicine, University of Airlangga, Jl. Prof. Moestopo 47, Surabaya 60132, Indonesia. E-mail: dian-agustin-w@fkg.unair.ac.id

This is an open access journal, and articles are distributed under the terms of the Creative Commons Attribution-NonCommercial-ShareAlike 4.0 License, which allows others to remix, tweak, and build upon the work non-commercially, as long as appropriate credit is given and the new creations are licensed under the identical terms.

For reprints contact: reprints@medknow.com

How to cite this article: Irmaleny, Zuleika, Ardjanggi S, Mardiyah AA, Wahjuningrum DA. Endocrown restoration on postendodontics treatment on lower first molar. J Int Soc Prevent Communit Dent 2019;9:303-10.

In this case, composite endocrown was the treatment of choice based on the loss of extensive tooth structure and orthodontic treatment has been planned after.

CASE REPORT

A 29-year-old female patient had reported to the Department of Conservative Dentistry and Endodontics FKG Unpad, with chief complaint that she wants to get a restoration after treated by endodontist last week, she told that she is going to use orthodontics [Figure 1].

Patient had no history of hypertension, diabetes mellitus, allergic reaction, and blood abnormalities.

EXTRAORAL EXAMINATION

- 1. Symmetrical face, lip, and normal temporomandibular joint
- 2. Normal lymph node.

INTRAORAL EXAMINATION

- 1. Good oral hygiene
- 2. Temporary restoration was done on the occlusal extension to the buccal pit, proximal distal, and some lingual in good condition without any leakage seen
- 3. Biting test and percussion tests shown negative reaction, no sign of tooth movement, and normal periodontal [Figure 2].

Radiological examination results showed that there was a radiopaque appearance in enamel, dentin, up to the dental pulp chamber of tooth 36. There were three straight shape root canals, with distal roots branching into two, and visible radiopaque features resembling root canal fillers from orifice to apex. The alveolar crest is seen within normal height. The periodontal membrane is widened at the apical distal root. The lamina dura appears to disappear or seen diffuse at the apical distal root shows diffuse radiopaque features [Figure 3].

TREATMENT PLAN AND PROCEDURE

On the first visit (July 28, 2016), clinical and radiographic examination was done, and diagnosis and prognosis of tooth 36 was made. Patient was informed

and inform consent was agreed about endocrown restoration according to resistance of the tooth structure, Vertucci Type V root canal form, and minimal invasive principal.

First, a wax up was made and impression by putty was done to get elastomer matrix for temporary restoration. Endocrown preparation was done by wheel diamond bur, taking the coronal part of tooth structure until the supragingival margin. Gutta-percha was taken by flat end tapered diamond bur 1 mm under orifice. Pulp chamber preparation was also made by tapered diamond bur shaping the pulp chamber divergent coronally $5^{\circ}-10^{\circ}$ of tooth axis [Figure 4]. Smart Dentin Replacement (SDR-Dentsply) was applied on the pulp chamber as a base.

After preparation finished, impression was taken by double impression [Figure 5], meanwhile maxillary teeth were impressed by alginate and casted by dental stone. Temporary crown by Bis-Acrilyc Composite (Protemp 4 Temporization Material– 3M ESPE) was applied to elastomer matrix and placed to tooth 36, the excess materials were taken using excavator. Temporary crown can be seen in Figure 6.

Working model was prepared for indirect composite endocrown making [Figure 7a-h]. Application of separator was given to all surface of prepared tooth 36, and proximal surface of tooth 37 and 35 which has a proximal contact to 36, so were antagonist teeth, for several seconds. Application of (SDR-Dentsply) was made in tooth chamber until tooth preparation margin and light-cured.

Resin composite application by layering technique was made on working model. Resin composite that was being used is Dual Shade resin composite (3M-FIItek Z350XT Universal Composite). First A3 dentin shade resin composite is applied to all tooth surface remaining \pm 0, 5 mm space for enamel shade composite. The remaining \pm 0, 5 mm space was measured by hand instrument missura (LM Arte) and by occlusion with antagonist teeth, and light-cured after.

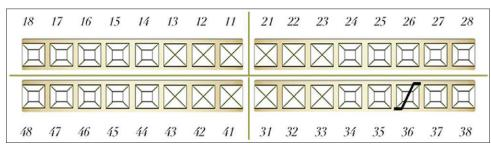

Figure 1: Odontogram

304

Irmaleny, et al.: Endocrown restoration on postendodontics treatment on lower first molar

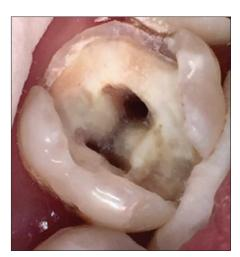

Figure 2: Clinical Appearance on tooth 36

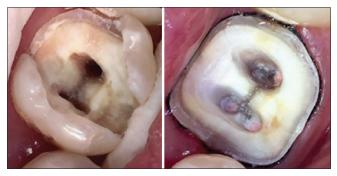

Figure 4: Before and after composite endocrown preparation

Sectional matrix was used for ideal proximal contouring to tooth 35 and 37 [Figure 7e-f]. Application of A2 enamel shade was placed on proximal, buccal, and lingual surface by application of hand instrument (LM Arte) [Figure 7e-g]. Application of A2 enamel shade composite also placed on occlusal, pit and fissure, and then contoured by fissure hand instrument (LM Arte) [Figure 7h]. Each steps of composite placement, continued by light curing process. Stain color (Coltene) was also used on pit and fissure by composite brush, after that a thin layer of A2 enamel shade composite was placed on top and contoured. Oxygen barrier is applied on all surfaces of endocrown and light-cured [Figure 8].

Clinical examination on the second visit (7 days later) showed asymptomatic, insensitivity to percussion, no tooth mobility nor periodontal abnormalities, and temporary restoration was in a good condition.

Temporary restoration was removed using crown remover, and after that try in endocrown on tooth 36 was done. Restoration margin and tooth shoulder preparation was checked. Occlusion was also checked by articulating paper on centric occlusion position. Occlusal adjustment was done by flame fine finishing diamond bur, and polished by rubber polishing enhance (Dentsply),

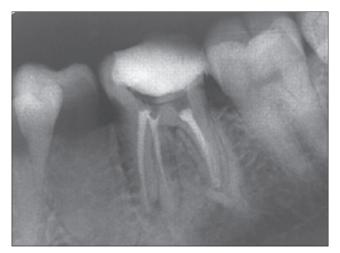

Figure 3: Periapical Radiograph on tooth 36

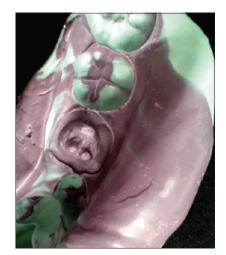

Figure 5: Double impression

SofLex polishing disc (3M– ESPE), interdental strip (3M– ESPE), astro brush (Ivoclaire) and diamond polishing paste 0.5 μ m (Ultradent).

Endocrown surface was etched on intaglio surface, rinsed, and silane was applied for several seconds, bonding, air-dried was used so that the bonding is only a thin layer, and then light-cured [Figure 9].

Adhesive step is also done on tooth surface, selective etch and bonding by the 5th generation bonding was done on all prepared tooth 36 surface [Figure 10]. Etched was done by 37% phosphoric acid for 15 s [Figure 10a], rinsed and dried with three-way syringe until moist [Figure 10b]. Bonding was applied on tooth surface after etching was done by a microbrush [Figure 10c], after waiting for several seconds, bonding was thinned by air-dried, and teflon tape was placed on tooth 35 and 37 [Figure 10d], and then light cured.

Resin cement (Relyx- 3M ESPE) applied to surface of prepared tooth 36 and to intaglio surface of restoration.

Restoration was applied to tooth 36, light-cured for 1 s, excess resin on buccal and lingual surface was removed by sickle scaler interdental, meanwhile excess on interdental surface was removed by dental floss. 20 s light-curing was done on all surface of endocrown restoration.

Oxygen barrier (OxyGel– Ultradent) was applied on cementing surface so that the polymerization is not inhibited by oxygen inhibited layer. After that, light cure was done. Cementation result showed in Figure 11.

Patient was instructed to avoid hard textured food on region 36 for 24 h, and to maintain good oral hygiene. Patient was informed about long term evaluation, 1 week after endocrown insertion and after orthodontic treatment is finished.

Follow-up, 7 days after insertion showed that tooth 36 was asymptomatic, insensitive to percussion, and neither tooth mobility nor periodontal abnormalities. Restoration was under good condition and neither transformation nor discoloration of restoration observed [Figure 12].

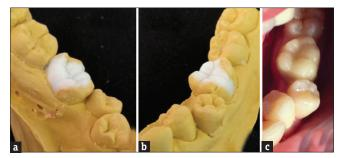

Figure 6: Wax up process (a) Lingual view of wax-up; (b) Buccal view of wax-up; (c) Oclusal view after insertion of temporary crown

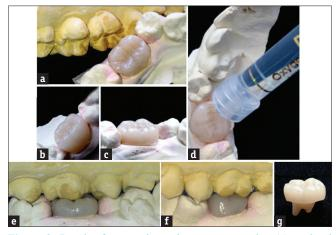

Figure 8: Result of composite endocrown restoration (a) occlusal view; (b) buccal view; (c) lingual view; (d) glycerine application (deox, Ultradent) as a oxygen-barrier gel; (e) relationship of crown height in occlusion with antagonist tooth (lingual view); (f) relationship of crown height in occlusion with antagonist toot (buccal view); (g) endocrown final restoration

Radiographic examination showed radiopaque crown on enamel, dentin, through pulp chamber on tooth 36. Three root canals showed straight form, with distal root has 2 branch, obturation was showed as radiopaque on orifice to apex. Alveolar crest showed normal condition. Periodontal membrane and lamina dura was also in normal condition. Periapical tissue surrounding distal root showed slight radiopaque appearance [Figure 13]. Polishing was done on this visit.

DISCUSSION

Restorative design of teeth that have been treated with endodontics is a challenge for dentists and is still a

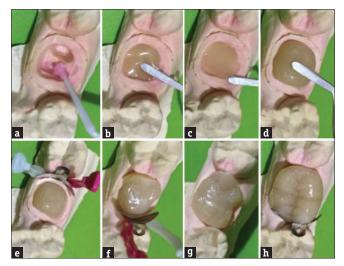

Figure 7: Indirect composite endocrown restoration process on tooth 36 (a) Separator application; (b-d) dentin shade application, layer by layer build the core; (e) application of sectional matrix on distal area of the tooth and application of composite enamel shade; (f) application of sectional matrix on mesial area of the tooth; (g) sculpting the buccal and the lingual wall; (h) sculpting the occlusal anatomy of the tooth

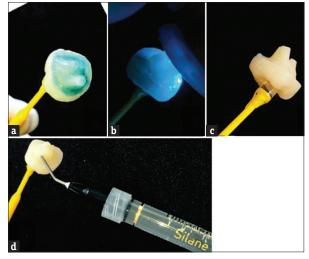

Figure 9: Adhesive step on endocrown (a) Acid-etching the intaglio surface of endocrown then washed off with water syringe and dried off; (b) Application of silane; (c) Application of bonding agent; (d) Light-curing of bonding agent

306

Irmaleny, et al.: Endocrown restoration on postendodontics treatment on lower first molar

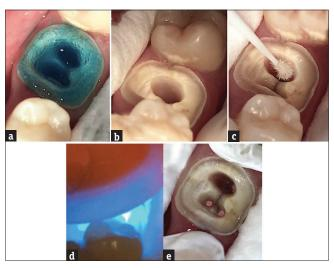

Figure 10: Adhesive step on tooth 36 (a) acid-etching the tooth; (b) acidetch is washed off with water syringe and dried off to the moist state; (c) application of bonding agent; (d) light-curing the bonding agent; (e) application of seal tape to the proximal area of adjacent teeth

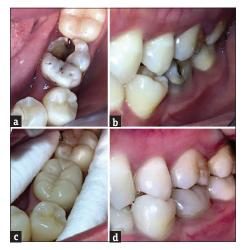

Figure 12: Clinical assessment (a) preoperative occlusal view; (b) preoperative buccal view; (c) occlusal view of 1 week followup after composite endocrown insertion on tooth 36; (d) buccal view of 1 week followup after composite endocrown insertion on tooth 36

contentious issue. Conventional crowns with metal pegs still widely used in the dentistry, but the principle of their invasive use has been widely criticized. New materials for restoration options using adhesive materials have been introduced at this time which can provide more conservative dental results also faster, and cost-effective treatment.^[1-4]

The choice of postendodontic dental restoration is based on several factors. These factors include the healthy tissue structure of the remaining teeth, the teeth location in the mouth, and the esthetics that are important as a selection guide of adequate restorations. Other consideration factors include the function activity in the tooth occlusal area, tooth age, endodontic/periodontal prognosis, and patient financial aspects.

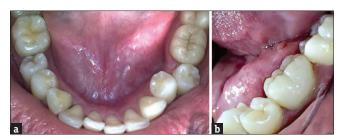

Figure 11: Clinical examination after composite endocrown cementation (a) Oclusal view; (b) Buccal view

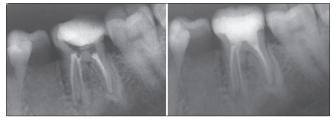

Figure 13: Radiographic examination before and after composite endocrown on tooth 36

Assessment of teeth adhesion properties after endodontic treatment of remaining healthy coronal tissue of teeth is done at the preliminary stage when cavity removed and the pulp tissue is removed. This assessment includes the remaining wall tissue structure that must be healthy, no fissure, and a minimum thickness of 1 mm. Thin physical and cavity walls must be detected before reconstructing the preendodontic build-up with composite resin, because part of the resin will be used as the basis for definitive restoration.

The physiological and anatomical differences between anterior and posterior teeth are important when selecting restorations.^[5] Relationship of molar, canine lateral guidance, incisors anterior guidance to Class I occlusion shows molar teeth receiving axial loads, anterior teeth (incisors and canines) receive shear load, while premolar teeth receive a more complex burden of axial and shear loads, and hence premolars have the potential for fracture compared to other teeth.^[5-7] This indicates the use of postbased on the location of the teeth in the mouth and the load received by the tooth.

Classic treatments such as posts, cores, and crowns must remain a primary consideration for severely damaged premolars, until further clinical trials prove the possibility of restoring teeth adhesively with endocrown.^[10] Several *in vitro* studies have proven the validity of molar endocrown and premolar, only a few *in vivo* studies have been conducted, and reported good clinical performance on molar.^[9,11-13]

The use of post and composite cores, if used appropriately and according to indications, results

in long-term satisfaction. Limitations on the use of post, including root anatomical variations, dilated or short roots, small diameter root shapes, and high costs. An alternative to the use of post and core is the use of adhesive endodontic crown or also called endocrown.^[2,3]

Endocrown is a partial crown made from ceramic material or composite resin which is cemented with resin cement to the postendodontic teeth. This restoration is full occlusal coverage and takes advantage of the pulp chamber to increase the adhesive surface area. Materials used for making endocrown are feldsphatic and glass-ceramic, composite hybrid resin, and CAD/CAM ceramic and composite resin.^[6,8]

Endocrown indications include extensive loss of tooth structure, small intermaxillary spaces where rehabilitation using pegs and crowns is not possible because of insufficient thickness of ceramic material, and cases where postuse is contraindicated because there are anatomic variations of the roots.^[7,9]

In this study, the right maxillary first premolar had V-type root canal morphology according to the Vertucci classification [Figure 14].^[8]

Endocrown has the advantage that its procedures are easy and have better mechanical performance than conventional crowns, lower costs due to fewer procedure stages, less time, and good esthetics.^[9,12,14]

The endocrown preparation principle follows the same pattern as the preparation principle for indirect inlay and onlay restorations. This restoration uses all depth, extension, and inclination of the pulp chamber wall to improve the stability and retention of the restoration, without removing filler material from inside root canal.^[11]

The study states that composite resin overlays, related to their low modulus of elasticity, show better clinical performance than ceramics, including receiving and

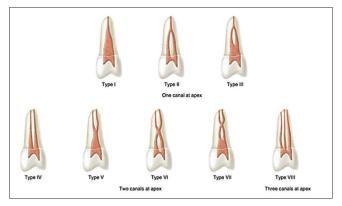

Figure 14: Vertucci classification7

308

minimizing internal loads. The difference in modulus of elasticity between ceramics and dentine causes the risk of root fracture in teeth.^[10,15]

The author chooses indirect nanocluster composite resin, taking into account the stress-absorbing properties and practical advantages including the possibility of modification and easily surface correction.^[1]

Cavity preparation at the first visit and adhesive application when cementing has the same procedure for endocrown ceramic and composite resin restorations. The difference is only intaglio surface adhesive action of both materials when cemented. Occlusal portion cutback at least 2–3 mm with a butt-margin is recommended for ceramics and composite resin restorations. Buccal margins are placed on the $\frac{1}{3}$ supragingival cervix or 0.5–1 mm subgingival for esthetic purposes.^[16,17]

The use of dual shade composite nanocluster, Filtek Z350XT (3M– Espe) for endocrown restorations was chosen based on functional and esthetic considerations, and long-term temporary restoration because patients would use orthodontic braces afterward.

Filtek Z350XT (3M– Espe) contains nanocluster filler, which is a combination of 20 nm silica filler, 4–11 nm zirconia filler, and zirconia/silica filler cluster. The literature states that this system shows good results based on compressive and diametric tensile strength, flexural strength and modulus, fracture toughness, wear resistance, low volumetric shrinkage, and good esthetics.^[18]

The superiority of the Z350XT compared to other composites are easily polished, colors that blend with the surrounding teeth, good handling, and good clinical performance [Table 1]. This system has four complete color opacity, including dentin, body, enamel, and translucent. The Filtek Z350XT Restoration is indicated for use as an anterior and posterior direct restoration, core build-up, splinting, and indirect restorations (inlay, onlay, and veneer).^[18]

The endocrown restoration clinical success depends largely on the exact measurement of the material use at the restorative stage. Selection of temporary crown material with Protemp 4 (3M-ESPE) is an adequate technique for gum health preservation and preventing teeth movement during endocrown restorations procedure.^[6] Protemp 4 (3M-ESPE) was chosen because its advantages than other material, such as fracture resistance for short-term or long-term use, good mechanical strength, decent appearance without polishing, easy to use, and available in six colors.^[19]

Temporary crown making techniques were carried out using modified direct technique with elastomeric matrix which

Irmaleny, et al.: Endocrown	restoration on	postendodontics	treatment on	lower first molar

Table 1: Comparison of physical and mechanical properties of Z350XT composite resin with other composite resin Level Filtek TM Filtek TM CeramX TM Durafill®Estelite®EsthetX®Gradia®Grandio®HerculitePremise TM												
	Lever	Z350 XT		Supreme XT		VS	Sigma	HD	Direct	Grandio	® XRV	1 Tellise
				Universal			Ouick		211000		Ultra™	
		Restorative	Restorative	Restorative								
		(DEB	(T shades)	(DEB								
		shades)		shades)								
Compressive	Mpa	370.56	394.01	361.37	346.8	349.86	364.19	376.83	323.4	341.84	349.1	370.81
Strength	StDev	15.13	25.05	23.78	22.96	10.4	14.03	35.41	7.92	16.04	23.51	18.83
Diametral	Мра	86.12	90.64	85.53	63.31	55.89	77.56	73.64	52.82	81.28	80.65	65.89
Tensile Strength	StDev	3.91	1.4	5.47	6.49	2.87	2.98	2.38	5.89	5.63	5.76	8.18
Flexural	Мра	165.14	157.98	165.9	113.68	64.5	111.08	132.9	106.07	144.03	106.48	108.64
Strength	StDev	13.59	8.16	5.4	11.52	3.62	3.94	8.65	6.77	17.54	14.34	9.64
Flexural	Мра	11348.00	9180.00	11436.00	8830.00	2613.00	7552.00	10128.00	6299.00	19437.00	7679.00	7839.00
Modulus	StDev	271.00	431.00	442.00	379.00	66.00	202.00	146.00	185.00	299.00	541.00	183.00
Fracture	K1c	1.84	1.51	1.92	1.69	1.01	-	1.70	1.05	1.68	-	1.81
Toughness	StDev	0.19	0.02	0.21	0.05	0.09	-	0.12	0.06	0.07	-	0.03
Shrinkage	%	1.97	2.48	2.06	1.97	2.00	1.80	2.58	1.92	1.69	2.70	1.66
	StDev	0.03	0.06	0.06	0.05	0.08	0.05	0.05	0.04	0.04	0.07	0.06
Polish												
Retention												
Initial	Mean	94.83	93.83	92.81	72.9	86.33	93.93	92.45	76.17	67.27	89.67	91.6
	StDev	1.03	1.39	2.35	-	0.15	0.68	2.33	0.32	1.71	2.17	0.96
500 cycles	Mean	86.82	88.04	83.09	36.03	74.82	67.62	54.75	37.98	43.47	69.63	70.36
	StDev	5.77	6.01	6.08	7.27	4.85	7.45	3.86	10.27	4.82	9.21	5.97
1000 cycles	Mean	83.32	85.72	78.73	25.5	68.08	64.14	27.65	21.58	35.31	60.83	63.11
	StDev	5.96	5.6	7.69	6.39	5.67	3.75	1.03	12.86	6.34	7.29	5.81
2000 cycles	Mean	76.55	82.83	69.74	23.18	59.03	63.55	25.05	13.53	20.79	54.89	49.35
	StDev	6.43	5.12	8.57	2.74	6.15	3.88	2.64	5	3.29	6.85	8.48
3000 cycles	Mean	73.19	82.01	62.89	10.45	58.7	64.29	29.28	13	17.26	52.57	44.12
	StDev	5.99	5.96	8.69	1.37	3.38	9.89	2.59	0.81	2.81	11.34	4.93
4000 cycles	Mean	70.33	81.23	56.63	9.8	55.67	62.35	26.78	10.47	13.13	53.71	39.29
	StDev	5.52	4.15	7.28	1.23	6.57	3.66	6.12	0.89	1.33	5.48	6.97
5000 cycles	Mean	69.66	79.8	53.48	9.55	54.02	63.6	28.68	11.77	12.16	52.84	39.26
	StDev	5.36	6.05	8.19	1	3.57	9.53	0.65	1.16	0.96	11.58	3.12
6000 cycles	Mean	68.62	79.72	54.73	7.98	53.21	65.01	27.65	10.55	11.48	54.88	37.18
	StDev	4.77	4.42	7.75	0.71	6.32	3.33	1.01	1.22	0.98	4.57	5
3-Body Wear Rate	um lost	5.61	6.54	5.07	32.04	15.22	7.5	7.38	15.17	8.49	15.78	16.27
	StDev	0.63	0.5	0.8	0.68	0.55	0.46	0.31	1.43	0.64	2.13	0.55

Table 2: Composition of RelyX self-adhesive cement				
Base paste	Catalyst paste			
Methacrylate monomers containing	Methacrylate monomers			
phosphoric acid group				
Methacrylate monomers	Alkaline (basic) fillers			
Silanated fillers	Silanated fillers			
Initiator components	Initiator components			
Stabilizers	Stabilizer			
Rheological additives	Pigment			
	Rheological additives			

chosen because its easy manipulation, good anatomical and morphological shape, well convection for periodontium tissue protection, and great finishing and polishing results. This technique is recommended for one or more teeth because it provides a clinical advantage of the material and working time and can be relined several times.

Dual cure resin cement (RelyX U200 Self Adhesive Resin Cement-3M ESPE) was used in this case by considering the need for light-cured light to penetrate the thickness of the composite endocrown. Relyx U200 is permanent self-adhesive resin cement with dual cure, radiopaque and broad-spectrum polymerization for indirect restoration applications. Its clinical material performance compared to other ingredients shows high adhesion strength, low postoperative sensitivity, good mechanical properties, decent color stability, and long-term stability.^[20]

<309

The combination of two polymerization mechanisms, light and chemical, guarantees polymerization under no light conditions [Table 2]. This material has adequate mechanical and suffice adhesion properties, and is easily applied with double-bodied syringes with provided mixing tips, which prevent air bubbles formation.^[20]

Prepolymerization of the cement may result in easy removal of excess material from the edges of the restoration and teeth. Mechanical reduction of excess cement can cause trauma to the marginal gingival tissue and cause gingival recession.

CONCLUSION

Restoration after endodontic treatment in 36 using endocrown composite in this case gave good results and could be considered as an option in restoring posterior teeth after endodontic treatment with consideration of long-term temporary restoration.

DECLARATION OF PATIENT CONSENT

The authors certify that they have obtained all appropriate patient consent forms. In the form the patient(s) has/have given his/her/their consent for his/her/their images and other clinical information to be reported in the journal. The patients understand that their names and initials will not be published and due efforts will be made to conceal their identity, but anonymity cannot be guaranteed.

SUGGESTION

Long-term evaluation of composite endocrown restorations is needed as long-term temporary restoration

FINANCIAL SUPPORT AND SPONSORSHIP

Nil.

CONFLICTS OF INTEREST

There are no conflicts of interest.

REFERENCES

- Rocca GT, Bonnafous F, Rizcalla N, Krejci I. A technique to improve the esthetic aspects of CAD/CAM composite resin restorations. J Prosthet Dent 2010;104:273-5.
- Magne P, Knezevic A. Thickness of CAD-CAM composite resin overlays influences fatigue resistance of endodontically treated premolars. Dent Mater 2009;25:1264-8.

- Lin CL, Chang YH, Pa CA. Estimation of the risk of failure for an endodontically treated maxillary premolar with MODP preparation and CAD/CAM ceramic restorations. J Endod 2009;35:1391-5.
- Bindl A, Richter B, Mörmann WH. Survival of ceramic computer-aided design/manufacturing crowns bonded to preparations with reduced macroretention geometry. Int J Prosthodont 2005;18:219-24.
- Bindl A, Mörmann WH. Clinical evaluation of adhesively placed cerec endo-crowns after 2 years – preliminary results. J Adhes Dent 1999;1:255-65.
- Göhring TN, Peters OA. Restoration of endodontically treated teeth without posts. Am J Dent 2003;16:313-7.
- Hargreaves M, Berman L. Cohen's Pathways of the Pulp. 11th ed. St. Louis, Missouri: Mosby Elsevier; 2016.
- Dietschi D, Duc O, Krejci I, Sadan A. Biomechanical considerations for the restoration of endodontically treated teeth: A systematic review of the literature - part 1. Composition and micro- and macrostructure alterations. Quintessence Int 2007;38:733-43.
- Biacchi GR, Basting RT. Comparison of fracture strength of endocrowns and glass fiber post-retained conventional crowns. Oper Dent 2012;37:130-6.
- Filser F, Kocher P, Weibel F, Lüthy H, Schärer P, Gauckler LJ, *et al.* Reliability and strength of all-ceramic dental restorations fabricated by direct ceramic machining (DCM). Int J Comput Dent 2001;4:89-106.
- Rocca GT, Krejci I. Crown and post-free adhesive restorations for endodontically treated posterior teeth: From direct composite to endocrowns. Eur J Esthet Dent 2013;8:156-79.
- Veselinović V, Todorović A, Lisjak D, Lazić V. Restoring endodontically treated teeth with all-ceramic endo-crowns: Case report. Stomatol Glas Srb 2008;55:54-64.
- 13. Kohli A. Textbook of endodontics. J Conserv Dent 2010;13:2.
- Dietschi D, Duc O, Krejci I, Sadan A. Biomechanical considerations for the restoration of endodontically treated teeth: A systematic review of the literature, part II (Evaluation of fatigue behavior, interfaces, and *in vivo* studies). Quintessence Int 2008;39:117-29.
- Heymann HO, Swift EJ Jr., Ritter AV. Sturdevant's Art and Science of Operative Dentistry. Missouri: Elsevier Health Sciences; 2014.
- Asmussen E, Peutzfeldt A, Sahafi A. Finite element analysis of stresses in endodontically treated, dowel-restored teeth. J Prosthet Dent 2005;94:321-9.
- Zarow M, Devoto W, Saracinelli M. Reconstruction of endodontically treated posterior teeth – With or without post? Guidelines for the dental practitioner. Eur J Esthet Dent 2009;4:312-27.
- ESPE 3M. Filtek Z350XT. Technical Product Profile FILTEK; 2014. Available from: http://www.multimedia. 3m.com/mws/ media/631547O/filtek-z350-xt-technical-product-profile. pdf. [Downloaded on 2018 Nov 26].
- ESPE 3M. Ideal Temporisation Solution; 2014. Available from: https://multimedia. 3m.com/mws/media/1010658O/protemp-4.pdf. [Downloaded on 2018 Nov 26].
- 20. Posts F, Pack A. The Strong Bond you Can Rely on elyx U200 Strength we Put Trust; 2012.

310