



Tyrosine Kinase Inhibitors for Non-Small Cell Lung Cancer and Eye Metastasis: Disease Relapse or a New Entity?

Paul ZAROGOULIDIS ¹; Sofia LAMPAKI ¹; Panos CHINELIS ¹; George LAZARIDIS ²; Sofia BAKA ³; Aggeliki RAPTI ⁴

1. Pulmonary Department, Oncology Unit, G. Papanikolaou General Hospital, Aristotle University of Thessaloniki, Thessaloniki, Greece
2. Oncology Department, G. Papageorgiou University General Hospital, Thessaloniki, Greece
3. Oncology Department, Interbalkan European Medical Center, Thessaloniki, Greece
4. Pulmonary Department, Sotiria Hospital of Chest Diseases, Athens, Greece

ABSTRACT

Lung cancer is still diagnosed during the advanced stage of the disease and most patients do not have the opportunity for surgical treatment, despite the new diagnostic equipment that has been made available in recent years, such as the radial and linear endobronchial ultrasound (EBUS) and electromagnetic fiberoptic bronchoscopy. However, novel targeted therapies with second generation tyrosine kinase inhibitors and immunotherapy are available. In this commentary, we will focus on eye metastasis after initiation of tyrosine kinase inhibitors due to epidermal growth factor mutation of lung cancer adenocarcinoma.

KEY WORDS

Tyrosine Kinase Inhibitor; Non-Small Cell Lung Cancer; Eye Metastasis

©2016, Med Hypothesis Discov Innov Ophthalmol.

This is an open-access article distributed under the terms of the Creative Commons Attribution Non-Commercial 3.0 License (CC BY-NC 3.0), which allows users to read, copy, distribute and make derivative works for non-commercial purposes from the material, as long as the author of the original work is cited properly.

Correspondence to:

Paul Zarogoulidis MD, Pulmonary Department, Oncology Unit, G. Papanikolaou General Hospital, Aristotle University of Thessaloniki, Thessaloniki, Greece. Tel: +306977271974, Fax: +302310992424; E-mail: pzarog@hotmail.com

INTRODUCTION

Lung cancer still remains the leading cause of cancer in male cancer patients and very soon it will be the leading cause of cancer death among women (1). Disease symptoms are such that patients are not diagnosed until they are in an advanced stage. Since most patients are smokers, a non-specific cough is usually attributed to their smoking habit. Only patients with hemoptysis are typically worried and seek medical attention. We still do

not have a blood test that could be used as an early diagnostic marker, such as those used in prostate or gastrointestinal cancers (2). Non-small cell lung cancer treatment had a breakthrough in the past 15 years with tyrosine kinase inhibitors, specifically with the first generation erlotinib and gefitinib and, currently, with the second generation afatinib. These agents are referred to as "targeted" therapy since they target epidermal



growth factor mutations in lung cancer adenocarcinoma patients (3-8). The most common side effects of these agents are skin rash and gastrointestinal disorders, making them safer as therapy. It has been observed that more severe side effects are associated with a higher treatment efficiency. In the past two years, clinical physicians have also searched for epidermal growth factor mutations in mixed non-small cell lung cancer patients (adenocarcinoma and squamous, or squamous alone) in an effort to determine whether tyrosine kinase inhibitors would be effective in these patients (9, 10). Current guidelines indicate that for epidermal growth factor mutations, these agents should be used as first-line treatment. However, disease relapse has been observed by many clinical physicians during the course of treatment. "Relapse" still has not been correctly identified in patients receiving chemotherapy. For example, we are still evaluating these patients with the response evaluation criteria in solid tumors (RECIST), even though we are not sure if these criteria should be applied to these patients (11-13). A very serious issue that has not been answered is whether all tumor sites have epidermal growth factor receptor (EGFR) mutations. In tissue samples from the primary site, we typically find that the newly diagnosed adenocarcinoma is EGFR positive; however, we do not know if the metastatic sites are also EGFR positive. We assumed that they are and we studied the response using the RECIST criteria. There are some treatment proposals for the treatment options after disease relapse when a patient receives tyrosine kinase inhibitors (TKIs). In regards to targeted therapy options, there is the option of a re-biopsy of the primary lesion or at a new metastatic site. If the T790 mutation is observed, then osimertinib is a treatment option (14). It has also been reported that crizotinib, another TKI that is used to treat an anaplastic lymphoma kinase (ALK) mutation, is able to efficiently block uveal metastasis (15-17). In regards to gefitinib, there is data that indicate that it can be used efficiently for blocking choroidal metastasis as well as for treating choroidal metastasis (18). Moreover, it has been previously reported that several molecular pathways are deregulated, usually by overexpression, which induces TKI resistance. The same pathways have been identified in uveal metastasis of a lung adenocarcinoma under conditions of treatment with

TKI (19, 20). It has been observed that afatinib, which is a second generation TKI, has been used to effectively treat and control brain metastasis (21). In our institute we recently diagnosed a patient with adenocarcinoma (a 50-year-old woman, non-smoker, and EGFR positive) and we administered afatinib. Upon diagnosis, the patient was identified to be at stage IV due to 3 metastatic sites in the brain with local edema (an oral suspension of dexamethasone was also initiated). She received afatinib (40 mg) and brain irradiation. Due to severe adverse effects, which were mostly gastrointestinal, the dosage was lowered to 20 mg within 60 days of initiation (Figure 1).



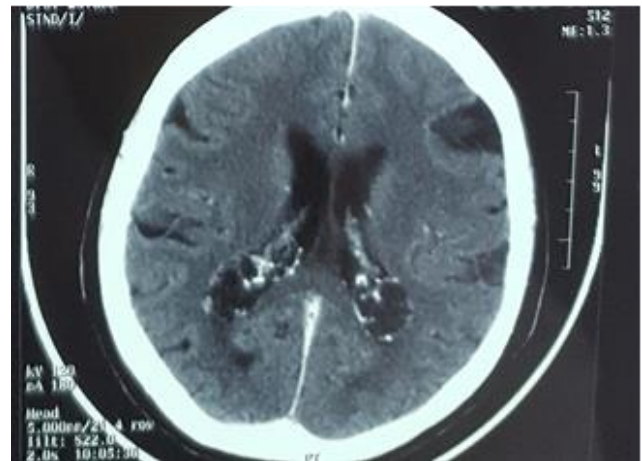

Figure 1. CT scan of the brain after irradiation

However, eye puffiness slowly developed around the right eye and an MRI revealed local tissue. The repeat biopsy also revealed an adenocarcinoma without EGFR mutation. Although we could have changed the treatment to chemotherapy, we considered this progress an oligometastatic disease progression and decided to continue with afatinib until disease progression in the primary site. We decided to evaluate the primary site within the following two months (two months after diagnosis and treatment initiation with the TKI). Based on the current data re-biopsy of the eye metastasis should be performed if there is an easy approach. The tissue could provide us information regarding the biological behavior of the metastatic site and future solutions for treatment. For example in our case if T790 is observed then osimertinib could be considered. The major issue



that still remains is whether we should biopsy sites other than the primary cancer site or biopsy metastatic sites as a gold standard for the approach to treatment ([16](#), [22-30](#)).

DISCLOSURE

Conflicts of Interest: None declared.

REFERENCES

1. Lee PN, Hamling JS. Environmental tobacco smoke exposure and risk of breast cancer in nonsmoking women. An updated review and meta-analysis. *Inhalation toxicology*. 2016;28(10):431-54. [PMID: 27541291](#)
2. Holdenrieder S. Biomarkers along the continuum of care in lung cancer. *Scandinavian journal of clinical and laboratory investigation*. 2016;76(sup245):S40-S5. [PMID: 27542002](#)
3. Papadopoulou E, Tsoulos N, Tsigoti A, Apeessos A, Agiannitopoulos K, Metaxa-Mariatou V, et al. Determination of EGFR and KRAS mutational status in Greek non-small-cell lung cancer patients. *Oncology letters*. 2015;10(4):2176-84. [PMID: 26622815](#)
4. Milovancev A, Stojisic V, Zaric B, Kovacevic T, Sarcev T, Perin B, et al. EGFR-TKIs in adjuvant treatment of lung cancer: to give or not to give? *OncoTargets and therapy*. 2015;8:2915-21. [PMID: 26508876](#)
5. Lampaki S, Lazaridis G, Zarogoulidis K, Kioumis I, Papaiwannou A, Tsigogianni K, et al. Defining the role of tyrosine kinase inhibitors in early stage non-small cell lung cancer. *Journal of Cancer*. 2015;6(6):568-74. [PMID: 26000049](#)
6. Domvri K, Zarogoulidis P, Darwiche K, Browning RF, Li Q, Turner JF, et al. Molecular Targeted Drugs and Biomarkers in NSCLC, the Evolving Role of Individualized Therapy. *Journal of Cancer*. 2013;4(9):736-54. [PMID: 24312144](#)
7. Zarogoulidis K, Zarogoulidis P, Darwiche K, Boutsikou E, Machairiotis N, Tsakiridis K, et al. Treatment of non-small cell lung cancer (NSCLC). *Journal of thoracic disease*. 2013;5 Suppl 4:S389-96. [PMID: 24102012](#)
8. Boutsikou E, Kontakiotis T, Zarogoulidis P, Darwiche K, Eleftheriadou E, Porpodis K, et al. Docetaxel-carboplatin in combination with erlotinib and/or bevacizumab in patients with non-small cell lung cancer. *OncoTargets and therapy*. 2013;6:125-34. [PMID: 23467839](#)
9. Xu Y, Ding VW, Zhang H, Zhang X, Jablons D, He B. Spotlight on afatinib and its potential in the treatment of squamous cell lung cancer: the evidence so far. *Therapeutics and clinical risk management*. 2016;12:807-16. [PMID: 27307741](#)
10. Schwitter M, Rodriguez R, Schneider T, Kluckert T, Brutsche M, Fruh M. Epidermal growth factor receptor mutation in a patient with squamous cell carcinoma of the lung: who should be tested? *Case reports in oncology*. 2013;6(2):263-8. [PMID: 23741221](#)
11. Stefano A, Russo G, Ippolito M, Cosentino S, Mure G, Baldari S, et al. Evaluation of erlotinib treatment response in non-small cell lung cancer using metabolic and anatomic criteria. *The quarterly journal of nuclear medicine and molecular imaging : official publication of the Italian Association of Nuclear Medicine*. 2016;60(3):264-73. [PMID: 27463889](#)
12. He X, Zhang Y, Ma Y, Zhou T, Zhang J, Hong S, et al. Optimal tumor shrinkage predicts long-term outcome in advanced nonsmall cell lung cancer (NSCLC) treated with target therapy: Result from 3 clinical trials of advanced NSCLC by 1 institution. *Medicine*. 2016;95(31):e4176. [PMID: 27495021](#)
13. Mattonen SA, Ward AD, Palma DA. Pulmonary imaging after stereotactic radiotherapy-does RECIST still apply? *The British journal of radiology*. 2016;89(1065):20160113. [PMID: 27245137](#)
14. Sun JM, Ahn MJ, Choi YL, Ahn JS, Park K. Clinical implications of T790M mutation in patients with acquired resistance to EGFR tyrosine kinase inhibitors. *Lung cancer*. 2013;82(2):294-8. [PMID: 24035188](#)
15. Surriga O, Rajasekhar VK, Ambrosini G, Dogan Y, Huang R, Schwartz GK. Crizotinib, a c-Met inhibitor, prevents metastasis in a metastatic uveal melanoma model. *Molecular cancer therapeutics*. 2013;12(12):2817-26. [PMID: 24140933](#)
16. Tseng JS, Su KY, Yang TY, Chen KC, Hsu KH, Chen HY, et al. The emergence of T790M mutation in EGFR-mutant lung adenocarcinoma patients having a history of acquired resistance to EGFR-TKI: focus on rebiopsy timing and long-term existence of T790M. *Oncotarget*. 2016. [PMID: 27384480](#)
17. Isobe K, Hata Y, Tochigi N, Kaburaki K, Kobayashi H, Makino T, et al. Usefulness of nanofluidic digital PCR arrays to quantify T790M mutation in EGFR-mutant lung adenocarcinoma. *Cancer genomics & proteomics*. 2015;12(1):31-7. [PMID: 25560642](#)
18. Inoue M, Watanabe Y, Yamane S, Kobayashi S, Arakawa A, Tsukahara T, et al. Choroidal metastasis with adenocarcinoma of the lung treated with gefitinib.



- European journal of ophthalmology. 2010;20(5):963-5. [PMID: 20383850](#)
19. Economou MA. Uveal melanoma and macular degeneration: molecular biology and potential therapeutic applications. *Acta ophthalmologica*. 2008;86(8):930-1. [PMID: 19086934](#)
 20. All-Ericsson C, Girnita L, Seregard S, Bartolazzi A, Jager MJ, Larsson O. Insulin-like growth factor-1 receptor in uveal melanoma: a predictor for metastatic disease and a potential therapeutic target. *Investigative ophthalmology & visual science*. 2002;43(1):1-8. [PMID: 11773005](#)
 21. Li SH, Hsieh MH, Fang YF. Afatinib in Treatment-Naive Patients With EGFR-Mutated Lung Adenocarcinoma With Brain Metastasis: A Case Series. *Medicine*. 2015;94(41):e1739. [PMID: 26469914](#)
 22. Yu HA, Tian SK, Drilon AE, Borsu L, Riely GJ, Arcila ME, et al. Acquired Resistance of EGFR-Mutant Lung Cancer to a T790M-Specific EGFR Inhibitor: Emergence of a Third Mutation (C797S) in the EGFR Tyrosine Kinase Domain. *JAMA oncology*. 2015;1(7):982-4. [PMID: 26181354](#)
 23. Hasegawa T, Sawa T, Futamura Y, Horiba A, Ishiguro T, Marui T, et al. Feasibility of Rebiopsy in Non-Small Cell Lung Cancer Treated with Epidermal Growth Factor Receptor-Tyrosine Kinase Inhibitors. *Internal medicine*. 2015;54(16):1977-80. [PMID: 26278287](#)
 24. Hata A, Katakami N, Yoshioka H, Kaji R, Masago K, Fujita S, et al. Spatiotemporal T790M Heterogeneity in Individual Patients with EGFR-Mutant Non-Small-Cell Lung Cancer after Acquired Resistance to EGFR-TKI. *Journal of thoracic oncology : official publication of the International Association for the Study of Lung Cancer*. 2015;10(11):1553-9. [PMID: 26309190](#)
 25. Jekunen AP. Role of rebiopsy in relapsed non-small cell lung cancer for directing oncology treatments. *Journal of oncology*. 2015;2015:809835. [PMID: 25699082](#)
 26. Bosc C, Ferretti GR, Cadranet J, Audigier-Valette C, Besse B, Barlesi F, et al. Rebiopsy during disease progression in patients treated by TKI for oncogene-addicted NSCLC. *Targeted oncology*. 2015;10(2):247-53. [PMID: 25119973](#)
 27. Moldvay J, Papay J, Kovalszky I, Balazs G, Puskas R, Losonczy G. [Gefitinib treatment in lung cancer -- rebiopsy, retreatment, remission]. *Magyar onkologia*. 2014;58(2):133-7. [PMID: 25010762](#)
 28. Kuiper JL, Heideman DA, Thunnissen E, Paul MA, van Wijk AW, Postmus PE, et al. Incidence of T790M mutation in (sequential) rebiopsies in EGFR-mutated NSCLC-patients. *Lung cancer*. 2014;85(1):19-24. [PMID: 24768581](#)
 29. Hata A, Katakami N, Yoshioka H, Takeshita J, Tanaka K, Nanjo S, et al. Rebiopsy of non-small cell lung cancer patients with acquired resistance to epidermal growth factor receptor-tyrosine kinase inhibitor: Comparison between T790M mutation-positive and mutation-negative populations. *Cancer*. 2013;119(24):4325-32. [PMID: 24105277](#)
 30. Arcila ME, Oxnard GR, Nafa K, Riely GJ, Solomon SB, Zakowski MF, et al. Rebiopsy of lung cancer patients with acquired resistance to EGFR inhibitors and enhanced detection of the T790M mutation using a locked nucleic acid-based assay. *Clinical cancer research : an official journal of the American Association for Cancer Research*. 2011;17(5):1169-80. [PMID: 21248300](#)