

# Integrated taxonomic approaches to seven species of capillariid nematodes (Nematoda: Trichocephalida: Trichinelloidea) in poultry from Japan and Indonesia, with special reference to their 18S rDNA phy

*by* Muchammad Yunus

---

**Submission date:** 19-Dec-2019 03:35PM (UTC+0800)

**Submission ID:** 1236916940

**File name:** Bukti\_C\_06.\_Integrated\_taxonomic\_approaches\_to\_Seven....pdf (645.43K)

**Word count:** 10049

**Character count:** 50656



# Integrated taxonomic approaches to seven species of capillariid nematodes (Nematoda: Trichocephalida: Trichinelloidea) in poultry from Japan and Indonesia, with special reference to their 18S rDNA phylogenetic relationships

Seiho Sakaguchi<sup>1</sup> · Muchammad Yunus<sup>2</sup> · Shinji Sugi<sup>3</sup> · Hiroshi Sato<sup>1,2,3</sup>

Received: 26 January 2019 / Accepted: 6 November 2019  
© Springer-Verlag GmbH Germany, part of Springer Nature 2019

## Abstract

Morphological and genetic analyses were performed on seven species of the family Capillariidae (Nematoda: Trichocephalida: Trichinelloidea), viz. *Eucoleus perforans*, *Eucoleus contortus*, *Aonchotheca bursata*, *Baruscapillaria obsignata*, *Capillaria anatis*, *Capillaria phasianina*, and *Capillaria spinulosa*, detected in poultry from Japan and Indonesia. Two *Eucoleus* spp., perforating the esophageal mucosa of the Japanese green pheasant farmed in Japan (*E. perforans*) and domestic goose in Indonesia (*E. contortus*), were morphologically characterized. Furthermore, we observed substantial nucleotide differences between their 18S ribosomal RNA gene (rDNA), revealing maximum identity (97.27%) over the 1797-bp length. Similarly, *B. obsignata* in the small intestine of Japanese green pheasants in Japan, a chicken, geese, domestic pigeons, and a turkey in Indonesia, and *C. anatis* in the ceca of chickens in Indonesia were morphologically and molecular-genetically compared with previously reported isolates of these species in Japan. *Aonchotheca bursata* collected from the small intestine of the Japanese green pheasant was also molecular-genetically characterized for the first time; however, sequencing of the 18S rDNA of *C. phasianina* from the cecum of the same bird was unsuccessful. *Capillaria* worms in the ceca of a domestic duck and geese in Indonesia were identified as *C. spinulosa*, which had only previously been recorded in wild birds of the Anseriformes in the Palearctic region. Morphologically, this species was closest to *Capillaria pudendotecta* recorded from the ceca of wild and captive swans, except for the lack of vaginal appendages in female worms and shorter esophagi relative to the body length in both male and female worms. Phylogenetically, these two species were closely related, although substantial nucleotide changes were noted. The 18S rDNA nucleotide sequences of the species isolated here were consistent with the recent taxonomic system established for Capillariidae based primarily on the morphology of male caudal ends.

**Keywords** *Eucoleus perforans* · *Eucoleus contortus* · *Aonchotheca bursata* · *Baruscapillaria obsignata* · *Capillaria anatis* · *Capillaria phasianina* · *Capillaria spinulosa* · Capillariidae · Poultry · 18S rDNA

Seiho Sakaguchi and Muchammad Yunus contributed equally to this work.

Section Editor: Georg von Samson-Himmelstjerna

Hiroshi Sato  
sato7dp4@yamaguchi-u.ac.jp

<sup>1</sup> Laboratory of Parasitology, Joint Faculty of Veterinary Medicine, Yamaguchi University, 1677-1 Yoshida, Yamaguchi 753-8515, Japan

<sup>2</sup> Department of Parasitology, Faculty of Veterinary Medicine, Airlangga University, Campus C, Mulyorejo, Surabaya 60115, Indonesia

<sup>3</sup> United Graduate School of Veterinary Science, Yamaguchi University, 1677-1 Yoshida, Yamaguchi 753-8515, Japan

## Introduction

Members of the family Capillariidae Railliet, 1915 (Nematoda: Trichocephalida: Trichinelloidea) are thin, thread-like nematodes with long characteristic esophagi comprising a short muscular part and a long glandular part (termed the stichosome) and lemon- or barrel-shaped eggs with plug-like structures on both ends (Gibbons 2010; Hodda 2011). There are approximately 390 animal species recorded from a variety of organs/tissues and a wide range of hosts, such as fish, amphibians, reptiles, birds, and mammals, including humans (Moravec 2001; Hodda 2011). However, the taxonomic identification of capillariid nematodes is fairly difficult



as fragile thin worms are required to undergo robust laboratory manipulation for morphological observation. Additionally, limited microscopic resolution can hinder the observation of very fine structures of thin worms (Anderson 1992).

In an earlier study from our laboratory (Tamaru et al. 2015), we performed morphological and molecular genetic characterizations of four avian species of the family Capillariidae and assessed as far as was possible the validity of the latest classification of the family following Moravec's redefinition of its genera in 1982 based on the male caudal end as the most important morphological feature for separating the genera (Moravec 1982; Gibbons 2016). In that study, we characterized three *Capillaria* spp., i.e., *Capillaria anatis* (Schränk 1790) Travassos 1915, *Capillaria pudendotecta* Lubimova 1947, and *Capillaria madseni* Wakelin, Schmidt et Kuntz 1970, and *Baruscapillaria obsignata* (Madsen 1945) Moravec 1982 collected from chickens (*Gallus gallus domesticus* (Linnaeus 1758)), captive swans (*Cygnus olor* (Gmelin 1789) and *Cygnus atratus* (Latham 1790)), and carrion and jungle crows (*Corvus corone* Linnaeus 1758 and *Corvus macrorhynchos* Wagler 1827) in Japan and the Philippines; and several species of the genera *Aonchotheca* López-Neyra 1947, *Pearsonema* Freitas et Mendona 1960, and *Eucoleus* Dujardin 1845 from mammalian hosts. Because the family currently contains 27 genera (Gibbons 2010), the coverage of phylogenetic relationships of genera and species within Capillariidae is rather minimal and requires expansion.

Accordingly, in the current study, we collected eight capillariid species (two *Eucoleus* spp., one *Aonchotheca* sp., one *Baruscapillaria* sp., and three *Capillaria* spp.) from avian hosts in Japan and Indonesia, and analyzed these species from integrated taxonomic viewpoints, i.e., morphologically and genetically based on the 18S ribosomal RNA gene (rDNA).

## Materials and methods

### Parasite collection and morphological examination

Five farmed Japanese green pheasants (*Phasianus colchicus versicolor* (Vieillot 1825)) were obtained on September 28, 2016, to diagnose the causative agent(s) of crop inflammation. The birds came from a farm located in Hitoyoshi City, Kumamoto Prefecture, southern Japan, which maintains approximately 350 parent pheasants with an annual production of more than 4000 yearling pheasants for release into the wild in early autumn (approximately 90 days old at release). During the periods from September 21 to 25 and December 9 to 17, 2017, six common pigeons (*Columba livia* Gmelin 1789), 16 domestic chickens (*Gallus gallus domesticus*), six domestic ducks (*Anas platyrhynchos* var. *domesticus* (Linnaeus 1758)), 11 geese (*Anser cygnoides domesticus*

(Linnaeus 1758)), and a domestic turkey (*Meleagris gallopavo* Linnaeus 1758) were obtained as living birds at wet markets in Surabaya City, Indonesia.

The birds were dissected on the day after euthanasia according to the guidelines for animal experiments outlined by the university, and helminth parasites were collected according to standard procedures (Tamaru et al. 2015). The collected parasites were preserved in either 10% neutral-buffered formalin solution or 70% ethanol and were categorized by host organ, parasite sex, and certain morphological characters under a dissection microscope. Intensive morphological analysis of fixed specimens was performed under a light microscope at high magnifications and partially by scanning electron microscopy (SEM). The processing procedure for SEM was similar to that detailed in an earlier report (Tran et al. 2015). Figures were drawn with the aid of a camera lucida. Measurements were performed on these drawn figures using a digital curvimeter type S (Uchida Yoko, Tokyo, Japan) when necessary and are expressed in millimeters as ranges, with means  $\pm$  standard deviations (SD) in parentheses. The collected specimens were deposited in the National Museum of Nature and Science, Tokyo, Japan (specimen numbers NSMT-As4476–As4503).

### DNA extraction, polymerase chain reaction, and sequencing

The DNA of male and/or female worms of different species, stored in 70% ethanol, was extracted using an Illustra™ tissue and cells genomicPrep Mini Spin Kit (GE Healthcare UK, Buckinghamshire, UK) according to the manufacturer's instructions. PCR amplification of overlapping fragments of 18S rDNA was performed as described previously (Tamaru et al. 2015). For some worms, two forward primers, i.e., S.r18S-SSU22F and S.r18S-SSU23F, were used instead of the primer NSF573/19 described by Tamaru et al. (2015). Table 1 summarizes all the forward and reverse universal eukaryotic primers employed in the current study. The DNA polymerase was Blend Taq-Plus- (TOYOBO, Kita-ku, Osaka, Japan), and PCRs were conducted in a thermal cycler in 20- or 25- $\mu$ L reactions using the following cycling protocol: 2 min at 94 °C; followed by 40 cycles at 94 °C for 30 s, 64 or 62 °C for 30 s, and 72 °C for 90 s; and final extension at 72 °C for 2 min. The PCR products were purified using a FastGene Gel/PCR Extraction Kit (NIPPON Genetics Co., Tokyo, Japan) and sequenced directly with the primer for amplification and sequencing as described by Tamaru et al. (2015). When direct sequencing was not satisfactory, the purified PCR products were cloned into a plasmid vector, pTA2 (Target Clone™; TOYOBO), and transformed into *Escherichia coli* JM109 cells (TOYOBO) according to the manufacturer's instructions. Following propagation, the plasmid DNA was extracted using a FastGene Plasmid Mini Kit (NIPPON Genetics Co.), and inserts from at least three independent clones were

**Table 1** Primers used to amplify and sequence overlapping segments of the 18S rDNA of Capillariidae worms

Primer name <sup>a</sup>	Nucleotide sequences	Position of 5'-end <sup>b</sup>
Primers for amplification and sequencing of DNA fragments		
NSF4/18	5'-CTGGTTGATCCTGCCAGT-3'	1
NSF573/19	5'-CGCGGTAATCCAGCTCCA-3'	595
S.r.18S-SSU22F	5'-TCCAAGGAAGGCAGCAGGC-3'	436
S.r.18S-SSU23F	5'-ATTCCGATAACGAGCGAGACT-3'	1344
18S-1192R/20	5'-CAGGTGAGTTTCCCCGTGT-3'	1243
NSR1438/20	5'-GGGCATCACAGACCTGTTAT-3'	1475
NSR1787/18	5'-CGACGGGCGGTGTGTACA-3'	1683
S.r.18S-SSU18R	5'-TGATCCTTCYGCAGGTTAC-3'	1848
Primers for only sequencing of DNA fragments		
NSR581/18	5'-TCTCAGGCTCCCTCTCCGG-3'	422
NSF1179/18	5'-AATTGACTCAACACGGG-3'	1196

<sup>a</sup> F: forward, R: reverse

<sup>b</sup> The relative position of 5'-end of each primer in *Baruscapillaria obsignata* rDNA sequence (DDBJ/EMBL/GenBank accession no. LC052336). The 5'-end of NSF4/18 primer is considered as the beginning of 18S rDNA here

sequenced using universal M13 forward and reverse primers. The nucleotide sequences reported in the current study are available from the DDBJ/EMBL/GenBank databases under the accession numbers LC424996–LC425006.

## Phylogenetic analysis

For phylogenetic analysis, the newly obtained 18S rDNA sequences of capillariid worms collected in the current study and those of the same family retrieved from the DDBJ/EMBL/GenBank databases were aligned using the CLUSTAL W multiple alignment program (Tompson et al. 1994), with subsequent manual adjustment. Regions judged to be poorly aligned and characters with a gap in any sequence were excluded from subsequent analyses; 1515 characters, of which 427 were variable, remained for subsequent analysis. Maximum likelihood (ML) analysis was performed with the program PhyML (Guindon and Gascuel 2003; Dereeper et al. 2008) provided on the “phylogeny.fr” website (<http://www.phylogeny.fr/>). The probability of inferred branches was assessed by the approximate likelihood ratio test, an alternative to the non-parametric bootstrap estimation of branch support (Anisimova and Gascuel 2006).

## Results

### Sample collection

Male and female worms of Capillariidae were collected from the esophagus including the crop; small intestine; and cecum of pheasants, pigeons, chickens, ducks, geese, and a turkey.

Based on the morphology of the male caudal end and female vulval position and appendages, along with the parasite location (organs and tissues) and other morphometric features, the collected nematodes were divided into seven species classified into the genera *Eucoleus*, *Aonchotheca*, *Baruscapillaria*, or *Capillaria* (Table 2).

## Morphological observation

### *Eucoleus perforans* (Kotlan et Orosz 1931) López-Neyra 1946

From the mucosa of the esophagus, particularly the crop, of four (80%) Japanese green pheasants, 4–52 worms were collected from each host. The whole lengths of these worms were deeply embedded in the mucosal epithelium. Posterior ends of male worms were slightly tapered, and the extremities ended in a pseudobursa under light microscopy; two rounded dorso-lateral lobes, each having a relatively large protrusion on its ventral surface and a dorsal papilla-like protrusion on each side, were observed (Fig. 1). Spicules were slender and indistinct owing to insufficient sclerotization. The spicular sheath was long and covered with cuticular spines. Posterior ends of female worms were slightly tapered and rounded, and the anus was situated terminally. The vulva had no appendages. Eggs were barrel-shaped with a smooth surface. Measurements are shown in Table 3.

Remarks: According to Baskin (1983) and Sergejeva (1989b), all capillariid species localized in the upper digestive tract of birds, such as the mucosal linings of the oral cavity, esophagus, and stomach, are classified in the genus *Eucoleus*, and they recognized only five valid species of the genus in a variety of avian species of the Palearctic region: *E. annulatus*



**Table 2** Worm recovery from poultry examined in the present study

Parasite species	Host	Parasite location	Prevalence <sup>a</sup>	Intensity <sup>b</sup>	Male worm <sup>c</sup>	Female worm <sup>c</sup>
<i>Eucoleus perforans</i>	Pheasant	Esophagus	4/5	4–52 (21.3)	0–8 (14)	3–44 (71)
<i>Eucoleus contortus</i>	Goose	Esophagus	3/11	3–11 (6.0)	1–7 (11)	1–4 (7)
<i>Aonchotheca bursata</i>	Pheasant	Small intestine	3/5	1–4 (2.7)	0–1 (2)	1–3 (6)
<i>Baruscapillaria obsignata</i>	Pheasant	Small intestine	3/5	3–4 (3.7)	1–2 (4)	2–3 (7)
	Pigeon	Small intestine	3/6	4	2	2
	Goose	Small intestine	3/11	7–9 (8.0)	2 (4)	5–7 (12)
	Chicken	Small intestine	1/16	4–131 (80.0)	1–45 (85)	3–86 (155)
	Turkey	Small intestine	1/1	26	14	12
<i>Capillaria anatis</i>	Chicken	Cecum	3/16	3–5 (4.0)	0–2 (4)	1–5 (7)
<i>Capillaria phasianina</i>	Pheasant	Cecum	2/5	2–3 (2.5)	1 (2)	1–2 (3)
<i>Capillaria spinulosa</i>	Duck	Cecum	1/6	4	3	1
	Goose	Cecum	3/11	1–6 (3.0)	1–3 (5)	0–3 (4)

<sup>a</sup> Number of positive birds / Number of examined birds

<sup>b</sup> Range (average) of worm numbers in infected birds

<sup>c</sup> Range (total) of worm numbers in infected birds

(Molin 1858) López-Neyra 1947, *E. contortus*, *E. dispar* (Dujardin 1845) López-Neyra 1947, *E. obtusiuscula* (Rudolphi 1819) Baruš et Sergejeva 1982, and *E. perforans*. Three of these species, i.e., *E. annulatus*, *E. contortus*, and *E. perforans*, are frequently isolated from the crop of domestic birds (chicken, turkey, goose, grouse, guinea fowl, partridge,

pheasant, pigeon, and quail) when investigating the cause of high pathogenicity, i.e., serious inflammation of crops with heavy infection (Saif 2008). *Eucoleus dispar* and *E. obtusiuscula* are species parasitic to terrestrial birds of various orders and aquatic birds of Charadriiformes and Gruiformes, respectively (Baruš and Sergejeva 1989b). The



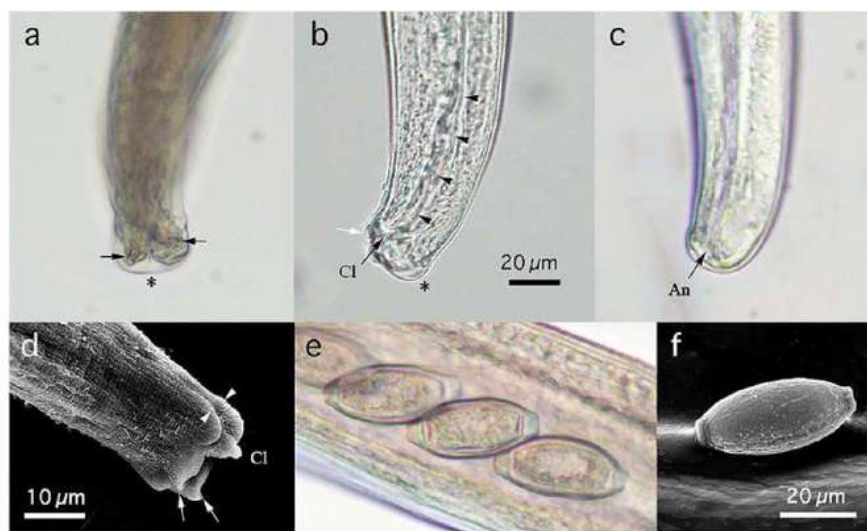

**Fig. 1** Morphology of *Eucoleus perforans* from Japanese green pheasant analyzed by light microscopy (a–c, e) and SEM (d, f). **a** Dorsal view of the caudal end of a male worm with a pseudobursa (asterisk) and two dorsal papilla-like protrusions (arrows). **b** Ventrolateral view of the caudal end of a male worm with cuticular expansion of the pseudobursa (asterisk). Close to the cloaca (Cl), ventral protrusions, one each (white arrow), are situated on two dorsolateral

lobes. Black arrowheads indicate spines on inverted spiculate sheath. **c** Caudal end of a female worm with a terminal anus (An). **d** SEM view of the caudal end of a male worm demonstrating the cloaca (Cl), ventral protrusions on two dorsolateral lobes (arrowheads), and dorsal papilla-like protrusions (arrows). **e** Intrauterine eggs with smooth surfaces. **f** SEM view of smooth eggshell surface. All photographs by light microscopy are at the same magnification and the scale bar is shown in b

**Table 3** Measurements of *Eurocoleus* spp. dwelling in the esophageal mucosa of poultry

Parasite species Host	<i>E. perforans</i> <i>Phasianus colchicus</i>	<i>E. perforans</i> <i>Numida</i> <i>meleagris</i>	33 <i>Mcleagris gallopavo</i> , <i>Numida</i> <i>meleagris</i> , <i>Perdix</i> <i>phasianus colchicus</i>	<i>Eucolius contortus</i> <i>Anser cygnoides domesticus</i>	<i>E. contortus</i> <i>Larus argentatus</i> , <i>Philomachus</i> <i>pugnax</i> , <i>Charadrius hiaticula</i> , <i>Anas</i> <i>crecca</i> , <i>Anas acuta</i> , <i>Anas</i> <i>falcata</i>	<i>E. annulatus</i> <i>Gallus gallus</i> <i>domestica</i>
Location of nematodes	Esophagus	Esophagus	Esophagus	Esophagus	Esophagus	Esophagus
Locality	Kumamoto, Japan	Japan	Europe, Asia	Surabaya, Indonesia	Europe, Asia	Russia
Reference	Present study	Iitagaki et al. (1974)	Banuš and Sergejeva (1989b)	Present study	Banuš and Sergejeva (1989b)	Banuš and Sergejeva (1989b)
Male	(n = 9)	(n = ?)	(n = ?)	(n = 9)	(n = 41)	(n = 5)
Body length	22.79–28.42 (25.96 ± 1.95)	37–58	32.5–60.0	15.91–19.44 (18.35 ± 1.16)	6.8–11.6	10.9–11.8
Max. body width	0.042–0.069 (0.059 ± 0.009)	0.1	0.09–0.12	0.054–0.084 (0.070 ± 0.009)	0.055–0.067	0.070–0.082
Esophagus length	5.10–11.87 (6.47 ± 2.07)	7–10	> 7.5–10.7	4.97–6.02 (5.60 ± 0.33)	> 2.96–4.50	> 3.35–3.60
Length ratio of posterior body to anterior body	1.26–3.97 (3.22 ± 0.78)	4.3–4.8	—	2.12–2.50 (2.28 ± 0.16)	—	—
Spicule length	—	—	—	—	0.36–0.47	0.25–0.32
Body length	22.79–28.42 (25.96 ± 1.95)	37–58	32.5–60.0	15.91–19.44 (18.35 ± 1.16)	6.8–11.6	10.9–11.8
Female	(n = 37)	(n = ?)	(n = ?)	(n = 3)	(n = 29)	(n = 9)
Body length	14.65–40.82 (29.68 ± 6.09)	31–72	57–82	28.22–35.04 (31.52 ± 3.42)	10.8–20.0	10.5–12.8
Max. body width	0.069–0.148 (0.113 ± 0.019)	0.151–0.168	0.15–0.27	0.112–0.164 (0.134 ± 0.027)	0.08–0.12	0.095–0.100
Esophagus length	4.42–7.66 (6.51 ± 0.77)	10–13	9.5–14.5	7.13–7.97 (7.61 ± 0.44)	> 2.75–4.50	> 3.55–4.20
Length ratio of posterior body to anterior body	2.31–4.59 (3.52 ± 0.56)	4.5–5.2	—	2.48–3.68 (3.06 ± 0.60)	—	—
Distance from esophageal end to vulva	0.017–0.180 (0.093 ± 0.043)	—	—	0.047–0.363 (0.185 ± 0.161)	—	—
Egg length	0.043–0.053 (0.049 ± 0.003)	0.041–0.044	0.041–0.056	0.051–0.058 (0.055 ± 0.002)	0.055–0.067	0.057–0.062
Egg width	0.018–0.026 (0.023 ± 0.002)	0.020	0.021–0.028	0.023–0.024 (0.024 ± 0.000)	0.022–0.027	0.025–0.027



morphology of the current species coincided well with that of *E. perforans*, with particular reference to the lack of a cuticular swelling at the head (typical for *E. annulatus*), indistinct spicules, wide expansion of fine spines on the spicular sheath (limited areas in other species), and smooth eggshell surface (granular, spotted, or striated surface in other species).

# **16** ***Eucoleus contortus* (Creplin 1839) Gagarin 1951**

From the mucosa of the esophagus, particularly the crop, of three geese (27.3%), 3–11 worms were collected from each host. The whole lengths of these worms were deeply embedded in the mucosal epithelium. The morphological features of male and female worms of *E. contortus* were almost identical to those of *E. perforans* except that the eggs were larger (0.051–0.058 mm versus 0.043–0.053 mm in length, respectively) with a different eggshell surface (finely granular versus smooth, respectively) as shown in Fig. 2 and Table 3. Spicules were slender and indistinct owing to insufficient sclerotization. The spicular sheath was long and densely covered with cuticular spines.

Remarks: As described by Baruš and Sergejeva (1989b), *E. contortus* is cosmopolitan in distribution and has been isolated from a great variety of birds, including domestic geese. Madsen (1951) stated that *E. contortus* and *E. perforans* had no substantial morphological differences; thus, the latter should be a junior synonym of *E. contortus*.

Baruš and Sergejeva (1989b) emphasized, however, the need to observe very carefully certain special characteristics that had only rarely been used in the past to distinguish the species, e.g., bacillary bands and structure of the external surface of eggs. Since the eggshell surface of the current specimens was finely granular (Fig. 2), contrary to the smooth surface of *E. perforans* (Fig. 1), we could identify the species as *E. contortus* with reference to Baruš and Sergejeva (1989b). As demonstrated later, the specimens from Japanese pheasants and geese, i.e., *E. perforans* and *E. contortus*, were actually differentiated by a phylogenetic analysis based on their 18S rDNA nucleotide sequences, which revealed a maximal 97.27% (1748/1797) identity with two insertion/deletion (indel) base positions.

# ***Aonchotheca bursata* (Freitas et Almeida 1934) López-Neyra 1947**

From the small intestines of three (60%) Japanese green pheasants, one or two worms were collected from each host. Male worms were characterized by the presence of distinct precloacal caudal alae (Fig. 3), a small membranous bursa supported by two digitate processes of different lengths on each side (total of four), and a nonspinous spicular sheath with transverse convolutions. Female worms had a subterminal anus, semicircular transparent structures around the opening



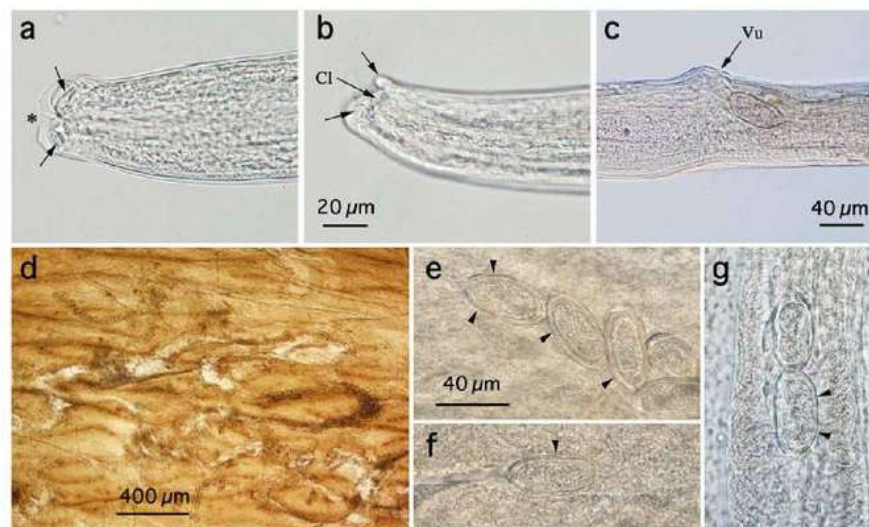

**Fig. 2** Morphology of *Eucoleus contortus* from domestic geese in Surabaya, Indonesia. **a** Dorsal view of the caudal end of a male worm with a pseudobursa (as a disk) and two dorsal papilla-like protrusions (arrows). **b** Ventrolateral view of the caudal end of a male worm with two ventral protrusions (arrows) on lateral lobes close to the cloaca (Cl). **c** No appendages around the vulva (Vu). **d** Epithelial sheet of the crop showing remarkable destruction of stratified squamous epithelium structures by

undulating worm tracts (void areas) and deposited eggs. **e, f** Deposited eggs with finely granular surfaces in the crop epithelium (evident sites are indicated by arrowheads). **g** Intrauterine egg with finely granular surface (evident sites are indicated by arrowheads). Photographs **a** and **b** are at the same magnification and the scale bar is shown in **b**. Photographs **e–g** are at the same magnification and the scale bar is shown in **e**



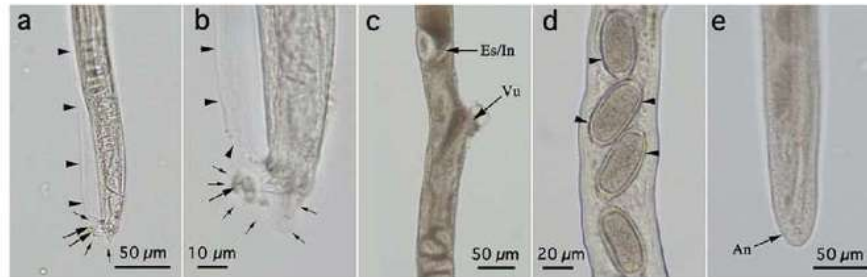

**Fig. 3** Morphology of *Aonchotheca bursata* from Japanese green pheasants. **a** Left view of the caudal end of a male worm with left prelocaudal caudal alae (arrowheads) and membranous bursa (smaller arrows) supported by two digitate processes on left side (larger arrows). **b** A higher magnification of the caudal end of the male worm shown in **a**. See explanation of arrows and arrowheads in **a**. At this magnification, only

one digitate process on left side is visible. **c** Semicircular transparent appendage around the opening of the vulva (Vu), which lies posteriorly to the esophageal and intestinal border (Es/In). **d** Intrauterine eggs with finely granular surfaces (evident sites are indicated by arrowheads). **e** Caudal end of a female worm with a subterminal anus (An)

of the vulva, and eggs with a finely granular surface. Measurements are shown in Table 4.

**Remarks:** According to Baruš and Sergejeva (1990b), five valid *Aonchotheca* species have been differentiated in birds from the Palearctic region: *A. bursata*, *A. caudinflata* (Molin 1858) Moravec 1982, *A. alpina* (Boch et Forstner 1959) Freitas et Mendonca 1961, *A. longifilla* (Dujardin 1845) Baruš et Sergejeva 1990, and *A. exilis* (Dujardin 1845) Freitas et Mendonca 1981. Two of these species, *A. bursata* and *A. caudinflata*, are frequently isolated from the small intestine of domestic birds (chickens, turkeys, geese, guinea fowl, pigeons, and quails) in the absence of pathogenicity (Saif 2008). Among the five species described above, only these two have vulval appendages of different shapes (small

transparent semicircular versus conspicuous structures). The caudal ends of male worms collected in the current study were similar to that of *A. bursata* and distinct from that of *A. caudinflata*, in which the membranous bursa is supported by “T”-shaped processes (Baruš and Sergejeva 1990b). Baruš and Sergejeva (1990b) divided the genus into two subgenera, *Aonchotheca* for species in mammalian hosts and *Avesaonchotheca* for species in avian hosts.

#### *Baruscapillaria obsignata* (Madsen 1945) Moravec 1982

This species was collected from the small intestines of various hosts, i.e., three (60%) Japanese green pheasants, three (50%) pigeons, three (27.3%) geese, one (6.3%) chicken, and one

**Table 4** Measurements of *Aonchotheca bursata* from poultry at different localities

Parasite species	<i>A. bursata</i>	<i>A. bursata</i>	<i>A. caudinflata</i>
Host	<i>Phasianus colchicus</i>	<i>Gallus gallus domestica</i>	<i>Gallus gallus domestica</i>
Location of nematodes	Small intestine	Small intestine	Small intestine
Locality	Kumamoto, Japan	Russia	Czechoslovakia
Reference	Present study	Baruš and Sergejeva (1990b)	Baruš and Sergejeva (1990b)
<b>Male</b>			
	(n = 2)	(n = 7)	(n = 10)
Body length	15.66–17.71 (16.69)	14.8–16.0	8.80–17.60
Max. body width	0.032–0.042 (0.037)	0.060–0.072	0.041–0.059
Esophagus length	6.66–7.11 (6.89)	> 4.9–5.2	> 3.4–6.3
Length ratio of posterior body to anterior body	1.35–1.49 (1.42)	—	—
Spicule length	1.50–1.61 (1.56)	1.52–1.78	0.71–1.25
<b>Female</b>			
	(n = 5)	(n = 6)	(n = 10)
Body length	21.03–28.92 (25.99 ± 3.07)	19.0–22.0	11.88–25.38
Max. body width	0.052–0.071 (0.063 ± 0.008)	0.060–0.068	0.054–0.063
Esophagus length	6.65–8.02 (7.44 ± 0.62)	> 6.5–7.6	> 3.8–7.2
Length ratio of posterior body to anterior body	2.17–2.92 (2.49 ± 0.29)	—	—
Distance from esophageal end to vulva	0.045–0.127 (0.087 ± 0.036)	—	—
Egg length	0.051	0.052–0.055	0.047–0.058
Egg width	0.024–0.030 (0.026 ± 0.003)	0.020–0.022	0.020–0.024



(100%) turkey. The numbers of worms collected from pigeons were extremely high, with one pigeon having 131 worms (45 males and 86 females). Male worms without caudal alae had an unlobed pseudobursa supported by two small rounded lobes, narrower at the base, each with a tiny projection bent ventrally. Spicules were well sclerotized with bluntly rounded distal ends, and the surface of the spicular sheath was smooth but transversally wrinkled. Female worms had a vulva without any appendages near the midpoint of their body and a rounded posterior end with a subterminal anus. Bi-operculated symmetric eggs had smooth surfaces. Measurements are shown in Table 5.

**Remarks:** This species is the type species of the genus *Baruscapillaria* Moravec 1982. It has a wide host spectrum; all the avian hosts recorded here have previously been reported (Graybill 1924; Wakelin 1963, 1964, 1965; Tamaru et al. 2015). Tamaru et al. (2015) detected different morphometric values of *B. obsignata* from chickens and swans, including differences in the anterior and posterior body ratio of male and female worms as well as the spicule length of male worms. The specimens in the current study also displayed these differences, but were all genetically identified as *B. obsignata* based on their 18S rDNA nucleotide sequences (as discussed later).

#### *Capillaria anatis* (Schränk 1790) Travassos 1915

This species was collected from the ceca of three (18.8%) chickens in Surabaya, Indonesia, although the number of collected worms was small (Table 2). Male worms had a caudal end with two massive ventrolateral lobes, but without a membranous bursa or caudal alae. Spicules were well sclerotized with bluntly rounded distal ends, and the spicular sheath had minute spines on its surface. Female worms had a vulva without any appendages at approximately the anterior 2/5 of the body and a rounded posterior end with a subterminal anus. Bi-operculated bent eggs, brown in color, had rugose surfaces. Measurements are shown in Table 6.

**Remarks:** This species is the type species of the genus *Capillaria sensu stricto* as redefined by Moravec (1982). Although this species has a wide host spectrum (including chickens, ducks, and geese) (Wakelin 1964, 1965) with worldwide distribution (Baruš and Sergejeva 1989a), only a few worms were collected in the current study. Thus, the active prevalence of this species in Indonesia should be determined in future work.

#### *Capillaria phasianina* Kotlan 1940

One male and four female worms were collected from the ceca of two (40%) farmed Japanese green pheasants in Kumamoto, Japan. Because of specimen damage, only one worm of each sex was measured, although the

other worms could be observed microscopically to determine their morphological features. The male worm had an enlarged caudal end with two massive ventrolateral lobes ending in one big papilla (Fig. 4). A well-sclerotized spicule was covered with a sheath densely armed with large triangular spines. Female worms had a vulva with tubular appendages at approximately the anterior 2/5 of the body and a rounded posterior end with a terminal anus. Eggs had a finely rugose surface with protruded lids. Measurements are shown in Table 6.

**Remarks:** Although only a few worms were microscopically observed, all of the aforementioned morphological features coincided well with those of *Capillaria phasianina* (Baruš and Sergejeva 1989a). This species has a cosmopolitan distribution and has been recorded from chickens, Indian peafowls, pheasants, partridges, snowcocks, guinea fowl, and turkeys (Kellogg and Prestwood 1968; Baruš and Sergejeva 1989a).

#### *Capillaria spinulosa* (Linstow 1890) Travassos 1915

One of six (16.7%) ducks and three of 11 (27.3%) geese were found to have this species in their ceca, with one to six worms per host; eight males and five females were collected in total. Because of the extent of specimen damage, only a few worms could be measured, although the other worms were observed microscopically to check critical morphological features. Male worms had a caudal end with two ventrolateral lobes (Fig. 5). Two small papillae were observed at the anteroventral edge of each lobe, around the level of the cloaca. A well-sclerotized spicule was covered with a sheath densely armed with distinct spines. Female worms had a vulva without appendages at approximately the anterior 2/5 of the body and a rounded posterior end with a terminal anus. Bi-operculated eggs had an almost smooth surface and the protrusion of lids was slight. Measurements are shown in Table 7.

**Remarks:** According to Baruš and Sergejeva (1989a), only nine valid *Capillaria* species are distributed in birds of the Palearctic region, including *Capillaria phasianina* and *Capillaria anatis* mentioned above. However, *Capillaria pudendotecta* Lubimova 1947, isolated from the ceca of swans, should also be included in this list of valid species with a Palearctic distribution because Tamaru et al. (2015) recorded the caudal morphology of male worms, which was unknown at that time, and classified the species in the genus *Capillaria sensu stricto*. All the morphological features of the current specimens coincide well with those of *Capillaria spinulosa* recorded from Anseriformes, such as swans and wild ducks (Baruš and Sergejeva 1989a). One exception is the location of the anus in female worms, which was terminal in the current specimens versus subterminal in the description of the species by Baruš and Sergejeva (1989a).

**Table 5** Measurements of *Boriscapillaria obsoletata* from poultry at different localities

Host	Pheasant	Pigeon	Goose	Turkey	Chicken
Location of nematodes	Small intestine	Small intestine	Small intestine	Small intestine	Small intestine
Locality	Kunamoto, Japan	Surabaya, Indonesia	Surabaya, Indonesia	Surabaya, Indonesia	Kagoshima, Japan
Reference	Present study	Present study	Present study	Present study	Tamaru et al. (2015)
Male	(n = 4)	(n = 6)	(n = 4)	(n = 6)	(n = 22)
Body length	7.61–8.60 (8.15 ± 0.51)	8.58–11.00 (9.76 ± 0.89)	7.23–9.67 (8.44 ± 1.19)	8.95–10.50 (9.92 ± 0.60)	5.31–10.61 (7.67 ± 0.99)
Max. body width	0.035–0.039 (0.038 ± 0.002)	0.040–0.059 (0.050 ± 0.008)	0.041–0.045 (0.044 ± 0.002)	0.041–0.067 (0.049 ± 0.010)	0.028–0.056 (0.046 ± 0.007)
Esophagus length	4.10–4.97 (4.54 ± 0.36)	3.96–5.24 (4.77 ± 0.53)	4.48–5.15 (4.80 ± 0.33)	4.65–5.27 (4.93 ± 0.28)	3.61–6.61 (4.77 ± 0.60)
Length ratio of posterior body to anterior body	0.57–0.91 (0.80 ± 0.16)	0.87–1.30 (1.06 ± 0.16)	0.59–0.88 (0.75 ± 0.14)	0.87–1.15 (1.01 ± 0.11)	0.44–0.78 (0.61 ± 0.08)
Spicule length	1.05–1.18 (1.11 ± 0.07)	1.25–1.77 (1.53 ± 0.18)	1.04–1.36 (1.19 ± 0.16)	1.19–1.32 (1.26 ± 0.06)	0.87–1.26 (0.99 ± 0.08)
Female	(n = 3)	(n = 6)	(n = 9)	(n = 6)	(n = 7)
Body length	9.02–16.84 (11.70 ± 4.45)	12.67–16.28 (14.53 ± 1.39)	8.00–12.30 (10.34 ± 1.88)	12.69–14.65 (13.49 ± 0.79)	6.19–10.56 (8.80 ± 1.62)
Max. body width	0.052–0.065 (0.060 ± 0.007)	0.066–0.076 (0.071 ± 0.005)	0.049–0.072 (0.062 ± 0.008)	0.053–0.075 (0.059 ± 0.008)	0.052–0.064 (0.058 ± 0.005)
Esophagus length	4.53–5.71 (5.00 ± 0.63)	5.22–6.95 (6.12 ± 0.57)	4.21–6.20 (5.14 ± 0.72)	5.19–6.31 (5.58 ± 0.67)	3.94–5.64 (4.87 ± 0.69)
Length ratio of posterior body to anterior body	0.89–1.95 (1.30 ± 0.57)	1.28–1.54 (1.38 ± 0.10)	0.77–1.48 (1.01 ± 0.21)	1.00–1.63 (1.31 ± 0.22)	0.57–0.87 (0.80 ± 0.10)
Distance from esophageal end to vulva	0.035–0.076 (0.062 ± 0.023)	0–0.110 (0.064 ± 0.042)	0.047–0.094 (0.074 ± 0.013)	0.076–0.150 (0.112 ± 0.034)	0.039–0.072 (0.060 ± 0.011)
Egg length	0.048	0.045–0.049 (0.047 ± 0.002)	0.041–0.049 (0.044 ± 0.002)	0.042–0.054 (0.049 ± 0.004)	0.048–0.059 (0.053 ± 0.004)
Egg width	0.026	0.023–0.028 (0.025 ± 0.002)	0.023–0.029 (0.025 ± 0.002)	0.025–0.030 (0.028 ± 0.002)	0.024–0.031 (0.027 ± 0.002)



**Table 6** Measurements of *Capillaria anatis* from chickens at different localities, and *Capillaria phasianina* from pheasants

Parasite species Host	<i>C. anatis</i> Chicken	<i>C. anatis</i> Chicken	<i>C. anatis</i> Chicken	<i>C. anatis</i> Chicken	<i>C. phasianina</i> <i>Phasianus colchicus</i> versicolor	<i>C. phasianina</i> <i>Phasianus colchicus</i> , <i>Perdix perdix</i> , <i>Pavo cristatus</i>
Location of nematodes Locality	Cecum Surabaya, Indonesia	Cecum Kagoshima, Japan	Cecum Philippines	Cecum U.K.	Cecum Kumamoto, Japan	Cecum Russia
Reference	Present study	Tamaru et al. (2015)	Tamaru et al. (2015)	Wakelin (1964)	Present study	Baruš and Sergejeva (1989a)
Male	(n = 3)	(n = 28)	(n = 21)	(n = 100)	(n = 1)	(n = 7)
Body length	10.95–13.97 (12.15 ± 1.60)	6.42–9.97 (8.64 ± 1.03)	7.69–14.06 (12.35 ± 1.36)	6.70–13.14 (10.29)	19.29	14.7–19.0
Max. body width	0.053–0.065 (0.059 ± 0.006)	0.036–0.064 (0.049 ± 0.007)	0.050–0.072 (0.064 ± 0.006)	0.035–0.058	0.065	0.045–0.050
Esophagus length	4.76–5.77 (5.29 ± 0.51)	3.44–5.06 (4.30 ± 0.48)	3.50–6.69 (5.69 ± 0.67)	4.23–5.29	5.48	> 5.6–6.7
Length ratio of posterior body to anterior body	1.06–1.42 (1.30 ± 0.21)	0.82–1.29 (1.01 ± 0.12)	1.02–1.41 (1.17 ± 0.12)	—	2.52	—
Spicule length	0.94–1.15 (1.05 ± 0.11)	0.73–1.21 (1.00 ± 0.11)	0.89–1.12 (1.01 ± 0.07)	1.06–1.86 (1.46 [n = 40])	2.55	1.55–2.40
Female	(n = 2)	(n = 29)	(n = 18)	(n = 100)	(n = 1)	(n = 8)
Body length	13.56–14.23 (13.90)	7.25–16.58 (11.98 ± 1.97)	12.61–20.83 (17.39 ± 2.52)	8.11–18.34 (14.62)	19.77	22–28
Max. body width	0.055–0.058 (0.056)	0.050–0.080 (0.065 ± 0.009)	0.060–0.106 (0.086 ± 0.013)	0.044–0.060	0.065	0.065–0.084
Esophagus length	5.24–5.48 (5.36)	3.00–6.56 (4.83 ± 0.65)	4.97–6.94 (6.23 ± 0.52)	4.23–6.70	5.44	> 6.6–8.7
Length ratio of posterior body to anterior body	1.59	1.09–1.88 (1.48 ± 0.18)	1.37–2.13 (1.78 ± 0.23)	ca. 2	2.64	—
Distance from oesophageal 3 <sup>rd</sup> to vulva	0.023–0.068 (0.045)	0.011–0.083 (0.042 ± 0.017)	0.011–0.117 (0.040 ± 0.024)	—	—	—
Egg length	0.054–0.059 (0.057 ± 0.002)	0.053–0.063 (0.059 ± 0.003)	0.049–0.066 (0.059 ± 0.004)	0.055–0.062 (0.058)	0.041–0.049 (0.046 ± 0.004)	0.052–0.057
Egg width	0.024–0.029 (0.027 ± 0.001)	0.024–0.034 (0.029 ± 0.002)	0.026–0.037 (0.029 ± 0.003)	0.022–0.029 (0.027)	0.024–0.025 (0.025 ± 0.001)	0.025–0.027



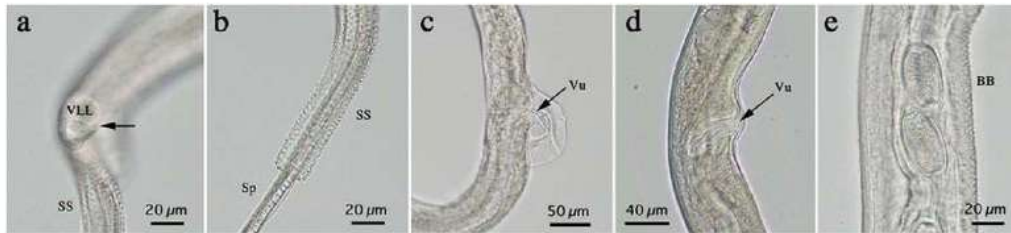

**Fig. 4** Morphology of *Capillaria phasianina* from Japanese green pheasants. **a** Right view of the caudal end of a male worm with two massive ventrolateral lobes (in this photograph, only the right lobe (VLL) is visible laterally), which end in one big papilla (arrow). SS indicates protruded spicular sheath from the cloaca. **b** Protruded spicular sheath densely armed with spines (SS) and spicule (Sp). **c** Tubular vulval

appendage of a female worm (in this case, it bent upon attachment to the cuticular surface). **d** Vulval appendage still inverted in the vaginal space, suggesting that this female worm might have never produced eggs. Vu in **c** and **d** indicates vulval opening. **e** Intrauterine eggs with finely rugose surfaces (not evident in this photograph). The bacillary band on the cuticular surface is evident in one side (BB)

### Phylogenetic analysis

Nucleotide sequences of the 18S rDNA were successfully obtained for six of the seven Capillariidae species examined here. For three worms of *E. perforans* from Japanese green pheasants, two types of 1798-bp-long sequences were obtained. The nucleotide identity between these two sequences was 99.72% (1793/1798). For two worms of *E. contortus* from different goose individuals, absolutely identical 1798-bp-long sequences were obtained. The nucleotide identities between *E. perforans* and *E. contortus* were 97.22% (1747/1797) to 97.27% (1748/1797) with two indels. Among several *Eucoleus* spp. with deposited nucleotide sequences in the DDBJ/EMBL/GenBank databases, *E. dispar* from German *Buteo lagopus* (accession no. EU004821; 1767 bp) was the only one from an avian host. The nucleotide identities of the newly obtained *E. perforans* and *E. contortus* 18S rDNA nucleotide sequences ranged from 96.75% (1698/1755) to 97.78% (1716/1755) with 12 indels. More than a half of the interspecific variations (56.36–57.69%) were localized in the first third of the entire 18S rDNA nucleotide sequences, followed by the final third (25.00–28.21%) and then the middle third (15.38–18.18%).

Among several *Aonchotheca* spp. with deposited nucleotide sequences in the DDBJ/EMBL/GenBank databases,

*A. bursata* from a Japanese green pheasant was closest to *A. putorii* from the small intestine of martens, badgers, feral cats, feral raccoons, and hedgehogs (accession nos. LC052349–LC052363) with 97.63% (1769/1812) to 97.90% (1775/1813) nucleotide identities and 35–37 indels. Since no nucleotide sequences of *Aonchotheca* spp. from birds were available in the databases, we could not compare our isolate with any *Aonchotheca* isolates from avian hosts.

Nucleotide sequences of *B. obsignata* from the small intestine of pigeons in Indonesia were absolutely identical to those of *B. obsignata* from chickens (100% [1812/1812]) and captive swans (100% [1693/1693]) in Japan.

Two isolates of *Capillaria spinulosa* from the ceca of a duck and goose had identical 18S rDNA nucleotide sequences. Among *Capillaria* spp. with deposited 18S rDNA nucleotide sequences (including *Capillaria anatis*, *Capillaria madseni*, *Capillaria pudendotecta*, and *Capillaria tenuissima* (Rudolphi 1803) Travassos 1915), the highest nucleotide identity with our *Capillaria spinulosa* isolates was *Capillaria pudendotecta* in the ceca of captive swans in Japan (97.14% [1768/1820] with 14 indels; accession no. LC052339). Two isolates of *Capillaria anatis* from the ceca of chickens had identical 18S rDNA nucleotide sequences. The highest nucleotide identities were with Japanese isolates from chickens (99.89% [1818/1820]; accession no.



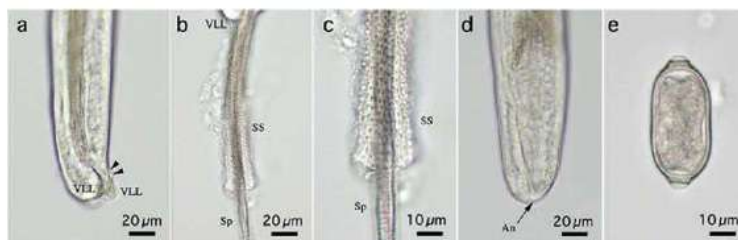

**Fig. 5** Morphology of *Capillaria spinulosa* from domestic geese and ducks. **a** Ventrolateral view of the caudal end of a male worm with two ventrolateral lobes (VLL), each lobe having two small papillae (arrowheads) at the anteroventral edge, around the level of the cloaca. **b**

Well-sclerotized spicule (Sp) covered with a sheath densely armed with distinct spines (SS). **c** A higher magnification of the spicule and sheath shown in **b**. **d** Rounded posterior end of a female worm with a terminal anus (An). **e** Bi-operculated egg with a smooth surface



**Table 7** Measurements of *Capillaria spinulosa* from geese and ducks, with comparison with those of *Capillaria pudendotecta* from swans and *Capillaria anatis* in chickens

Parasite species	<i>C. spinulosa</i>	<i>C. spinulosa</i>	<i>C. spinulosa</i>	<i>C. spinulosa</i> <sup>a</sup>	<i>C. pudendotecta</i>	<i>C. anatis</i>
Host	<i>Anas platyrhynchos</i> var. <i>domesticus</i>	<i>Anser cygnoides domesticus</i>	<i>Aythya fuligula, Aythya marila, Netta rufina</i>	<i>Cygnus olor</i>	<i>Cygnus olor</i>	Chicken
Location of nematodes	Cecum	Cecum	Cecum	Cecum	Cecum	Cecum
Locality	Surabaya, Indonesia	Surabaya, Indonesia	Russia	Kirghizia, USSR	Yamaguchi, Japan	Surabaya, Indonesia
Reference	Present study	Present study	Baruš and Sergejeva (1989a)	Skrjabin et al. (1957)	Tamaru et al. (2015)	Present study
<b>27</b> Male						
Body length	(n = 3) 15.00–16.71 (15.29 ± 1.30)	(n = 3) 12.34–14.58 (13.19 ± 1.21)	(n = 13) 8.30–9.36	(n = 2) 12.5	(n = 12) 11.81–17.53 (15.28 ± 1.89)	(n = 3) 10.95–13.97 (12.15 ± 1.60)
<b>4</b> Max. body width	0.055–0.057 (0.056 ± 0.010)	0.038–0.052 (0.045 ± 0.007)	0.030–0.036	0.108	0.052–0.084 (0.069 ± 0.010)	0.053–0.065 (0.059 ± 0.006)
Esophagus length	5.88–6.74 (6.29 ± 0.43)	5.27–5.84 (5.47 ± 0.32)	> 3.64–4.20	—	6.58–10.08 (8.71 ± 1.13)	4.76–5.77 (5.29 ± 0.51)
Length ratio of posterior body to anterior body	1.26–1.55 (1.43 ± 0.15)	1.34–1.50 (1.41 ± 0.08)	—	—	0.65–0.89 (0.76 ± 0.08)	1.06–1.42 (1.30 ± 0.21)
Spicule length	0.65–0.72 (0.69 ± 0.04)	0.74–0.78 (0.76 ± 0.02)	0.60–0.80	0.58	0.70–0.93 (0.79 ± 0.07)	0.94–1.15 (1.05 ± 0.11)
Body length	15.00–16.71 (15.29 ± 1.30)	12.34–14.58 (13.19 ± 1.21)	8.30–9.36	12.5	11.81–17.53 (15.28 ± 1.89)	10.95–13.97 (12.15 ± 1.60)
<b>1</b> Female						
Body length	(n = 1) 24.4	(n = 3) 10.06–23.61 (16.80 ± 6.77)	(n = 9) 11.0–18.5	(n = 2) —	(n = 14) 18.16–26.27 (22.76 ± 2.07)	(n = 2) 13.25, 14.23 (13.74)
<b>1</b> Max. body width	0.071	0.052–0.073 (0.060 ± 0.012)	0.050–0.056	0.077	0.068–0.102 (0.081 ± 0.009)	0.055, 0.058 (0.057)
Esophagus length	6.65	5.18–7.89 (6.32 ± 1.40)	> 4.7–7.5	—	7.56–10.52 (10.12 ± 1.00)	5.24, 5.48 (5.36)
Length ratio of posterior body to anterior body	2.67	0.94–1.99 (1.59 ± 0.57)	—	—	1.23–1.57 (1.40 ± 0.09)	1.59
Distance from oesophageal end to vulva	—	0.058–0.427 (0.186 ± 0.208)	—	—	0.030–0.167 (0.072 ± 0.042)	0.023, 0.068 (0.046)
Egg length	0.045	0.040–0.050 (0.046 ± 0.06)	—	0.045	0.042–0.052 (0.046 ± 0.002)	0.054–0.059 (0.057 ± 0.002)
Egg width	0.024	0.021–0.024 (0.022 ± 0.002)	—	0.024	0.021–0.026 (0.024 ± 0.001)	0.024–0.029 (0.027 ± 0.001)

<sup>a</sup> Originally described as *Capillaria skrjabini* Lubimova, 1947, and synonymized to *Capillaria spinulosa* by Baruš and Sergejeva (1989a)

LC052334) and Philippine isolates from chickens (99.62% [1813/1820]; accession [LC052335](#)).

An ML phylogenetic tree based on the 18S rDNA nucleotide sequences of representative species of the family Capillariidae is shown in Fig. 6. All species shown in the figure clustered robustly according to the genera redefined by Moravec (1982), regardless of host preference, i.e., birds or mammals.

## Discussion

According to our current findings, the phylogenetic tree based on nucleotide sequences of 18S rDNA from members of the family Capillariidae supported the accuracy of Moravec's taxonomic system because all the included species clustered robustly according to his redefinition of the genera (Moravec 1982). One minor exception is a clade of *Aonchotheca*, which included not only *Aonchotheca* spp. but also *Pearsonema* spp. and *Pseudocapillaria tomentosa*. This point, therefore, requires further investigation in the future. The morphological features of the male caudal end used for separation of genera of the family include the presence or absence and characteristics of caudal lobes, papillae, dorsal cuticular membrane, and caudal alae; the characteristics of the spicular sheath (spinous or non-spinous); and the presence or absence of a spicule (Moravec 1982). According to these morphological criteria, we divided the specimens collected from poultry in Japan and Indonesia into four genera, i.e., *Eucoleus*, *Aonchotheca*, *Baruscapillaria*, and *Capillaria*, and identified seven species based on other morphological features of male and female worms.

By evaluating the 18S rDNA of capillariid species (less than 620 bp in length and situated near the 3'-terminus), Guardone et al. (2013) concluded that this gene was highly conserved among different species and showed very low interspecific variation. However, when almost whole lengths of the 18S rDNA of several capillariid species were sequenced and compared in this study, we found that three-quarters of interspecific variations, including indels, were localized in the anterior half of the gene. Since base positions of indels of any species or isolate(s) are omitted, and only nucleotide substitutions in the remaining base positions are used for the construction of a phylogenetic tree, the phylogenetic distances between different species in the tree are often underestimated. Nevertheless, even under such conditions, the species of different genera, i.e., those of *Eucoleus*, *Baruscapillaria*, *Aonchotheca*, and *Capillaria*, were well separated in different clades in the phylogenetic tree based on the 18S rDNA nucleotide sequences. Therefore, 18S rDNA nucleotide sequences, particularly long ones, may be highly useful for the generic and specific identification of capillariid worms in

instances when morphological speciation is impossible owing to worm damage or poor morphology. However, based on Baruš and Sergejeva's work (1989a, b, 1990a, b) reporting that at least nine *Capillaria* spp., five *Eucoleus* spp., one *Echinocoleus* sp., nine *Baruscapillaria* spp., four *Pterothominx* spp., and five *Aonchotheca* spp. are parasitic in birds of the Palaearctic region, the possibility of generic and specific identification of specimens collected during daily activities is quite low. Thus, increased efforts to collect and genetically characterize more species of this taxonomic group are necessary to facilitate the specific identification of capillariid worms.

In a previous study from our laboratory (Tamaru et al. 2015), we revealed a spectrum of morphometric variations of genetically specified species, e.g., *Capillaria anatis* isolated from chickens in Japan and the Philippines. Although male *Capillaria anatis* worms isolated from chickens in Indonesia appeared to have morphometric features similar to male worms isolated from Philippine chickens, the 18S rDNA nucleotide sequence was apparently identical to that of the isolates from Japanese chickens, suggesting that the morphometric variations cannot be ascribed to genetic backgrounds but to other factors, such as different physiological or immunological conditions. Although *Capillaria spinulosa* cannot be easily morphologically discriminated from *Capillaria pudendotecta* or *Capillaria anatis* owing to variations in several morphometric values and vulval appendages, the genetic characterization of these three species clearly differentiated them from one another. In this regard, morphological examination of capillariid worms together with molecular genetic analysis is highly recommended until the geographical distribution and host ranges of multiple Capillariidae species are known.

Fatal infection by *Eucoleus* spp. in the upper digestive tract (originally crops and extending to the upper esophagus and mouth) is a major problem in guinea fowls, turkeys, partridges, pheasants, and quails (Bickford and Gaafar 1966; Itagaki 1966; Itagaki et al. 1974; De Rosa and Shivappasad 1999; Cruz et al. 2016). Clinically, droopiness, weakness, anorexia, vomiting, and emaciation are observed owing to local necrosis and severe inflammation (mucosal coverage of flocculent exudates, thickening, and sloughing) caused by heavy infection of mucosa-perforating *Eucoleus* spp. and dysfunction of the esophagus. It appears that the causative thin filiform nematodes of Capillariidae tend to be diagnosed as "*E. contortus*" sensu lato (including *E. annulatus* and *E. perforans*) without any detailed morphological observations because of historical taxonomic complications and difficulties in differentiating *Eucoleus* spp. (Madsen 1951; Bickford and Gaafar 1966; De Rosa and Shivappasad 1999). Actually, in the current study, the most evident morphological feature that could be used to separate *E. perforans* and *E. contortus* was eggshell surface,





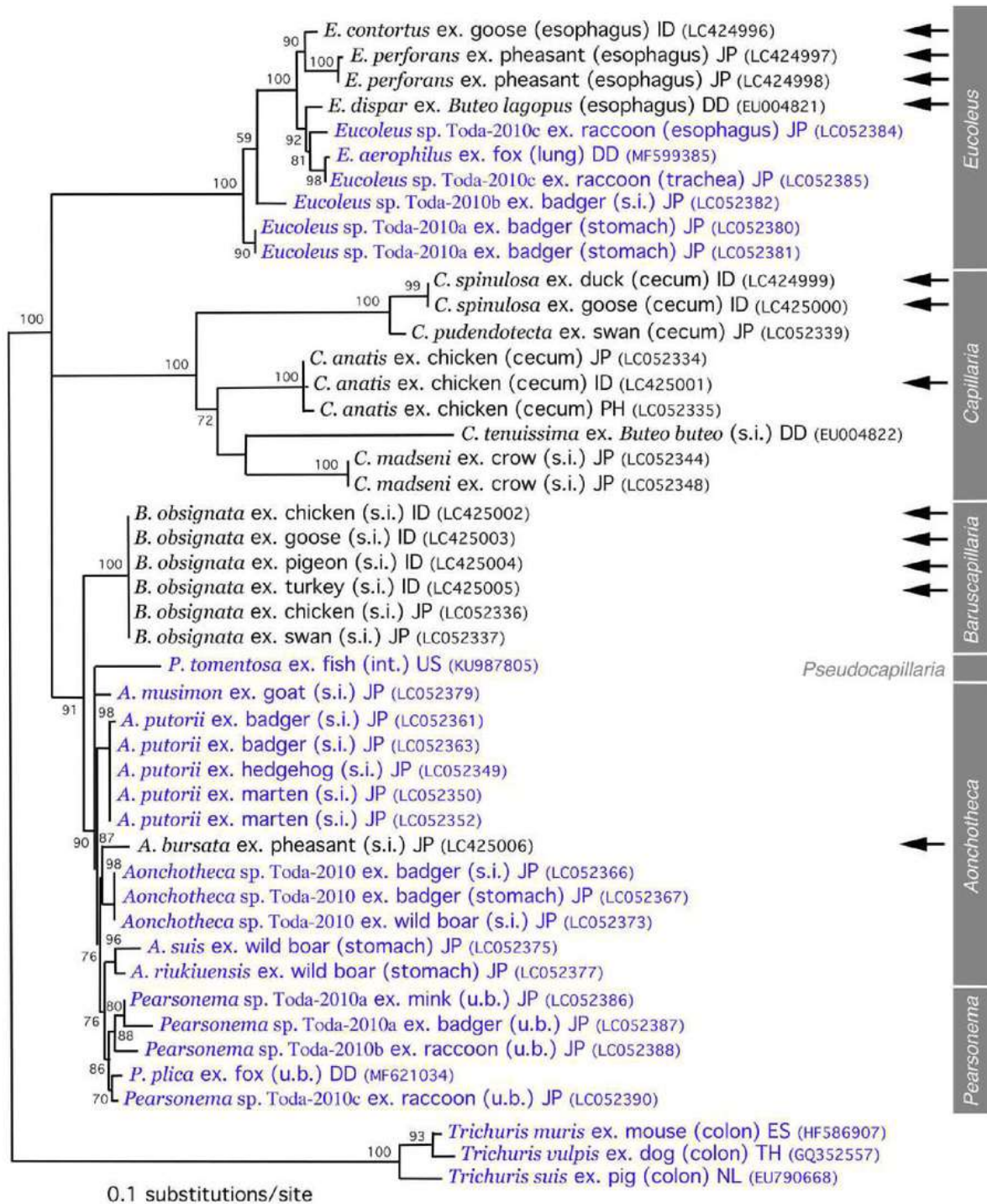

**Fig. 6** ML phylogenetic tree based on the 18S rDNA sequence. The name of the species followed by the host, isolation organ, country where the worm was collected, and accession number in parentheses are given for each isolate. DD, Germany; ES, Spain; ID, Indonesia; int., intestine; JP, Japan; NL, Netherlands; PH, Philippines; s.i., small

intestine; TH, Thailand; u.b., urinary bladder; US, United States of America. Black-colored sequences signify species from avian hosts and blue-colored sequences denote species from mammalian hosts. Newly obtained sequences in the present study are indicated by arrows

and the molecular genetic analyses supported the morphological separation of these two species. Severe capillariasis of crops in game-farm pheasants (*Phasianus colchicus*) has been reported in North America and routinely ascribed to *E. contortus* without careful morphological observation. It is possible that all *Eucoleus* spp. could be pathogenic, and molecular characterization of the 18S rDNA of isolated worms could facilitate specific diagnosis hereafter because three *Eucoleus* spp. dwelling in the esophageal mucosa have been genetically characterized in a previous study (Honisch and Krone 2008) and the current study. *E. annulatus*, another important species in poultry, exhibits cephalic swelling as one of only a few morphological features (Baruš and Sergejeva 1989b) and has not yet been characterized at the molecular genetic level; this should be an objective for future work. This species requires earthworms as an intermediate host, whereas *E. perforans* and *E. contortus* employ the direct life cycle without intermediate hosts (Cram 1936; Wehr 1936; Zuccherro 1942).

The molecular genetic characterization of *B. obsignata* and *Capillaria anatis* from Indonesian poultry demonstrated the lowest nucleotide variation of 18S rDNA sequences, with no or only few nucleotide variations, respectively, between these newly collected Indonesian isolates and Japanese isolates reported previously (Tamaru et al. 2015). In the case of *E. perforans*, however, isolates from farmed Japanese green pheasants at the same locality showed five nucleotide substitutions over the 1798-bp-long 18S rDNA. Therefore, it is important to note that even the stable 18S rDNA nucleotide sequences of capillariid worms from domesticated birds, i.e., poultry, can have a certain degree of nucleotide variations. Consequently, the extent of genetic variation in species, e.g., that in *Eucoleus aerophilus* and *Eucoleus boehmi* in domestic and wild canids (Di Cesare et al. 2014, 2015), requires further investigation.

To date, 18S rDNA nucleotide sequences have been deposited for 10 species of Capillariidae in birds, including four species from wild birds (*E. dispar*, *Capillaria tenuissima*, *Capillaria madseni*, and *Capillaria pudendotecta*) and six species from poultry. Although difficulties in the morphological differentiation of species or taxonomic complications of described species have hindered the accumulation of deposited DNA sequences, increasing our understanding of the molecular genetics of thin filiform nematodes will undoubtedly facilitate the daily diagnoses of the causes of diseases in poultry. Comprehension of the real biodiversity and assessment of the accuracy of the current taxonomic system (recorded species divided into 27 genera) (Gibbons 2010) can be simultaneously achieved by the molecular genetic characterization of collected worms by researchers worldwide to study fine nematodes with taxonomic complications (Zhu et al. 2000; Cesare et al. 2014, 2015; Feldman and Ramirez 2014; Varcasia et al. 2015; Fantozzi et al. 2018).

**Acknowledgment** We thank Professor Emeritus Shuhei Tanaka (Faculty of Agriculture, Yamaguchi University) for assistance with the SEM analysis.

**Funding information** We also thank the Faculty of Veterinary Medicine, Airlangga University, for supporting the international collaborative study with the Joint Faculty of Veterinary Medicine, Yamaguchi University.

## Compliance with ethical standards

The ethics of animal processing and sample collection adhered to in this study followed the guidelines outlined in the veterinary section of the Kumamoto Prefecture for Municipal Routine Survey and Faculty of Veterinary Medicine, Airlangga University for Veterinary Professional Education and Research (Ethical Clearance No. 1.KE.047.04.2019).

**Conflicts of interest** The authors declare that they have no conflicts of interest.

## References

- Anderson RC (1992) Nematode parasites of vertebrates: their development and transmission. CAB International, Oxon, p 578
- Anisimova M, Gascuel O (2006) Approximate likelihood-ratio test for branches: a fast, accurate, and powerful alternative. Syst Biol 55: 539–552
- Baruš V, Sergejeva TP (1989a) Capillariids parasitic in birds in the Palaearctic region (1): Genus *Capillaria*. Acta Sci Nat Brno 23(3): 1–50
- Baruš V, Sergejeva TP (1989b) Capillariids parasitic in birds in the Palaearctic region (2): Genera *Eucoleus* and *Echinocoleus*. Acta Sci Nat Brno 23(6):1–47
- Baruš V, Sergejeva TP (1990a) Capillariids parasitic in birds in the Palaearctic region (3): Genus *Baruscapillaria*. Acta Sci Nat Brno 24(10):1–53
- Baruš V, Sergejeva TP (1990b) Capillariids parasitic in birds in the Palaearctic region (4): Genera *Pterothominx* and *Aonchotheca*. Acta Sci Nat Brno 24(12):1–48
- Bickford AA, Gaafar SM (1966) Multiple capillariasis in game-farm pheasants. Avian Dis 10:428–437
- Cram EB (1936) Species of *Capillaria* in the upper digestive tract of birds. Tech Bull U S Dept Agric 516:1–27
- Cruz CEF, Fredo G, Casagrande R, Oliveira L, Rolim V, Marques S, Pavarini S, Driemeier D (2016) *Eucoleus contortus* parasitism in captive-bred valley quail *Callipepla californica* (Shaw, 1798): Disease and control. Zool Gart 85:152–159
- De Rosa M, Shivappasand HL (1999) Case report: capillariasis in a vulture guinea fowl. Avian Dis 43:131–135
- Dereeper A, Guignon V, Blanc G, Audic S, Buffet S, Chevenet F, Dufayard JF, Guindon S, Lefort V, Lescot M, Claverie JM, Gascuel O (2008) Phylogeny.fr: robust phylogenetic analysis for the non-specialist. Nucleic Acids Res 36:465–469
- Di Cesare A, Otranto D, Latrofa MS, Veronesi F, Perrucci S, Lalosevic D, Gherman CM, Traversa D (2014) Genetic variability of *Eucoleus aerophilus* from domestic and wild hosts. Res Vet Sci 96:512–515
- Di Cesare A, Veronesi F, di Regalbano AF, De Liberato C, Perrucci S, Iorio R, Morganti G, Marangi M, Simonato G, Traversa D (2015) PCR-based assay for the mitochondrial *cox1* specific amplification of *Eucoleus boehmi*. Vet Parasitol 211:67–70
- Fantozzi MC, Robles MR, Peña FE, Antoniazzi LR, Beldomenico PM, Monje LD (2018) *Calodium hepaticum* (Nematoda: Capillariidae) in wild rodent populations from Argentina. Parasitol Res 117:2921–2926



- Feldman SH, Ramirez M (2014) Molecular phylogeny of *Pseudocapillarioides xenopi* (Moravec et Cosgrove 1982) and development of a quantitative PCR assay for its detection in aquarium sediment. *J Am Assoc Lab Anim Sci* 53:668–674
- Gibbons LM (2010) Keys to the nematode parasites of vertebrates. Supplementary volume. CAB International, Oxon, p 416
- Graybill HW (1924) *Capillaria columbae* (Rud.) from the chicken and turkey. *J Parasitol* 10:205–207
- Guardone L, Deplazes P, Macchioni F, Magi M, Mathis A (2013) Ribosomal and mitochondrial DNA analysis of Trichuridae nematodes of carnivores and small mammals. *Vet Parasitol* 197:364–369
- Guindon S, Gascuel O (2003) A simple, fast, and accurate algorithm to estimate large phylogenies by maximum likelihood. *Syst Biol* 52: 696–704
- Hodda M (2011) Phylum Nematoda Cobb 1932. In: Zhang ZQ (ed) Animal biodiversity: an outline of higher-level classification and survey of taxonomic richness, pp 63–95. *Zootaxa* 3148 (Monograph)
- Honisch M, Krone O (2008) Phylogenetic relationships of Spiruromorpha from birds of prey based on 18S rDNA. *J Helminthol* 82:129–133
- Itagaki H (1966) Studies on *Capillaria* sp. from the upper digestive tract of the guinea fowl. I. Morphology and development. *Jpn Parasitol* 15:368–370 (in Japanese)
- Itagaki H, Watanabe T, Kobara J (1974) Studies on *Capillaria perforans* Kotlán et Orosz, 1931 from the guinea fowl I. Morphology. *Bull Azabu Vet Coll* 28:77–82 (in Japanese)
- Kellogg FE, Prestwood AK (1968) Case report and differentiating characteristics of *Capillaria phasianina* from pen-raised pheasants of Maryland. *Avian Dis* 12:518–522
- Madsen H (1951) Note on the species of *Capillaria* Zeder, 1800 known from gallinaceous birds. *J Parasitol* 1:257–265
- Moravec F (1982) Proposal of a new systematic arrangement of nematodes of the family Capillariidae. *Folia Parasitol* 29:119–132
- Moravec F (2001) Trichinelloid nematodes parasitic in cold-blooded vertebrates. Academia, Prague, p 430
- Saif YM (2008) Diseases of poultry, 12th edn. Blackwell Publishing Professional, Ames, p 1324
- Skrjabin KI, Shikhobalova NP, Orlov IV (1957) Essentials of nematology. Trichocephalidae and Capillariidae of animals and man and diseases caused by them. vol. VI. Academy of Sciences of the USSR (Jerusalem, Israel Program for Scientific Translations, 1970), p 599
- Tamaru M, Yamaki S, Jimenez LA, Sato H (2015) Morphological and molecular genetic characterization of three *Capillaria* spp. (*Capillaria anatis*, *Capillaria pudendotecta*, and *Capillaria madseni*) and *Baruscapillaria obsignata* (Nematoda: Trichuridae: Capillariinae) in avians. *Parasitol Res* 114:4011–4022
- Thompson JD, Higgins DG, Gibson TJ (1994) CLUSTAL W: Improving the sensitivity of progressive multiple sequence alignment through sequence weighting, position-specific gap penalties and weight matrix choice. *Nucleic Acids Res* 22:4673–4680
- Tran BT, Sato H, Luc PV (2015) A new *Cosmocercoides* species (Nematoda: Cosmocercidae), *C. tonkinensis* n. sp., in the scale-bellied tree lizard (*Acanthosaura lepidogaster*) from Vietnam. *Acta Parasitol* 60:407–416
- Varcasia A, Briant E, Tamponi C, Pipia AP, Cabras PA, Mereu M, Dantas-Torres F, Scala A, Otranto D (2015) Simultaneous infection by four feline lungworm species and implications for the diagnosis. *Parasitol Res* 114:317–321
- Wakelin D (1963) *Capillaria obsignata* Madsen, 1945 (Nematoda) from the black swan. *J Helminthol* 37:381–386
- Wakelin D (1964) A survey of the intestinal helminths parasitic in British domestic fowl. *J Helminthol* 38:191–200
- Wakelin D (1965) On species of the genus *Capillaria* Zeder, 1800 (Nematoda) from British domestic fowl. *Parasitology* 55:285–301
- Wehr EE (1936) Earthworms as transmitters of *Capillaria annulata*, the cropworm of the chickens. *North Am Vet* 17:18–20
- Zhu X, Spratt DM, Beveridge I, Haycock P, Gasser RB (2000) Mitochondrial DNA polymorphism within and among species of *Capillaria sensu lato* from Australian marsupials and rodents. *Int J Parasitol* 30:933–938
- Zuccherro PJ (1942) Notes on the life cycle of *Capillaria annulata*. *Proc West Va Acad Sci* 15:96–106

**Publisher's note** Springer Nature remains neutral with regard to jurisdictional claims in published maps and institutional affiliations.

# Integrated taxonomic approaches to seven species of capillariid nematodes (Nematoda: Trichocephalida: Trichinelloidea) in poultry from Japan and Indonesia, with special reference to their 18S rDNA phy

---

## ORIGINALITY REPORT

---

13%

SIMILARITY INDEX

7%

INTERNET SOURCES

12%

PUBLICATIONS

1%

STUDENT PAPERS

---

## PRIMARY SOURCES

---

1

[link.springer.com](https://link.springer.com)

Internet Source

2%

---

2

Koichiro Kamimura, Kenzo Yonemitsu, Ken Maeda, Seiho Sakaguchi, Aogu Setsuda, Antonio Varcasia, Hiroshi Sato. "An unexpected case of a Japanese wild boar (*Sus scrofa leucomystax*) infected with the giant thorny-headed worm (*Macracanthorhynchus hirudinaceus*) on the mainland of Japan (Honshu)", *Parasitology Research*, 2018

Publication

1%

---

3

Binh Thi Tran, An Vinh Ong, Pham Van Luc, Hiroshi Sato. "Morphological and molecular genetic diversity of *Strongyluris calotis* (Nematoda: Ascaridida: Heterakidae) in South East and East Asian lizards", *Parasitology Research*, 2016

Publication

1%

---



4	A. Setsuda, A. Varcasia, A. Scala, S. Ozawa et al. "infection of wild mammals in Japan and Sardinia (Italy) ", Journal of Helminthology, 2018 Publication	1 %
5	www.bioone.org Internet Source	1 %
6	Eliakunda Mafie, Atsuko Saito-Ito, Masatoshi Kasai, Mochammad Hatta et al. "Integrative taxonomic approach of trypanosomes in the blood of rodents and soricids in Asian countries, with the description of three new species", Parasitology Research, 2018 Publication	1 %
7	Submitted to Universitas Airlangga Student Paper	1 %
8	"Diseases of Poultry", Wiley, 2020 Publication	<1 %
9	P. Makouloutou, A. Setsuda, M. Yokoyama, T. Tsuji et al. " Genetic variation of from wild animals and cattle in Japan based on ribosomal RNA and mitochondrial cytochrome oxidase subunit I genes ", Journal of Helminthology, 2012 Publication	<1 %
10	A. Varcasia, A. Scala, A. Zidda, P.A. Cabras, G. Gaglio, C. Tamponi, A.P. Pipia, A. Setsuda, H.	<1 %

Sato. "First record of *Gongylonema nepalensis* in domestic and wild ruminants in Europe", *Veterinary Parasitology*, 2017

Publication

11

bioone.org

Internet Source

<1 %

12

K. Sultan, M. Omar, P. Makouloutou, Y. Kaneshiro, E. Saita, M. Yokoyama, K. Suzuki, E. Hosoi, H. Sato. " Molecular genetic conspecificity of (Schwartz, 1926) and (Drózdź, 1965) (Nematoda: Ostertagiinae) from wild ruminants in Japan ", *Journal of Helminthology*, 2012

Publication

<1 %

13

Aogu Setsuda, Alexis Ribas, Kittipong Chaisiri, Serge Morand, Monidarin Chou, Fidelino Malbas, Muchammad Yunus, Hiroshi Sato. "Molecular genetic diversity of *Gongylonema neoplasticum* (Fibiger & Ditlevsen, 1914) (Spirurida: Gongylonematidae) from rodents in Southeast Asia", *Systematic Parasitology*, 2018

Publication

<1 %

14

Gianfranco Puoti, Giorgio Giaccone, Michela Mangieri, Lucia Limido et al. "Sporadic Creutzfeldt-Jakob Disease: The Extent of Microglia Activation Is Dependent on the Biochemical Type of PrPSc", *Journal of*

<1 %



# Neuropathology and Experimental Neurology, 2005

Publication

15

Haruya Sakai, Takao Kawai, Jinyong Zhang, Hiroshi Sato. "New host records of three Kudoa spp. (K. yasunagai, K. thalassomi, and K. igami) with notable variation in the number of shell valves and polar capsules in spores", Parasitology Research, 2018

Publication

<1 %

16

[annals-parasitology.eu](http://annals-parasitology.eu)

Internet Source

<1 %

17

[www.mdpi.com](http://www.mdpi.com)

Internet Source

<1 %

18

[mdpi.com](http://mdpi.com)

Internet Source

<1 %

19

František Moravec, Diane P. Barton. "Capillaria appendigera n. sp. (Nematoda: Capillariidae) from the goldbanded jobfish *Pristipomoides multidens* (Day) (Lutjanidae) and new records of other intestinal capillariids from marine perciform fishes off Australia", Systematic Parasitology, 2017

Publication

<1 %

20

[openpub.fmach.it](http://openpub.fmach.it)

Internet Source

<1 %

21

[www.biomeddefine.com](http://www.biomeddefine.com)

Internet Source

&lt;1 %

22

Saskia Dolinská, Dávid Drutovič, Patrik Mlynárčik, Alžbeta Königová et al. "Molecular evidence of infection with air sac nematodes in the great tit (*Parus major*) and the captive-bred gyrfalcon (*Falco rusticolus*)", *Parasitology Research*, 2018

Publication

&lt;1 %

23

Changling Ma, Kai Liang, Lili Tang, Shanshan He, Xiaoquan Liu, Mian He, Yanwen Li. "Identification and characteristics of a cathepsin L-like cysteine protease from *Clonorchis sinensis*", *Parasitology Research*, 2019

Publication

&lt;1 %

24

H. SATO, A. OSANAI, H. KAMIYA, Y. OBARA, W. JIANG, Q. ZHEN, J. CHAI, Y. UNE, M. ITO. "Characterization of SSU and LSU rRNA genes of three isolates maintained in Mongolian jirds", *Parasitology*, 2004

Publication

&lt;1 %

25

František Moravec, Jean-Lou Justine. "Some trichinelloid nematodes from marine fishes off New Caledonia, including description of *Pseudocapillaria novaecaledoniensis* sp. nov. (*Capillariidae*)", *Acta Parasitologica*, 2010

Publication

&lt;1 %



26

F. Moravec, T. Scholz, V. Našincová. "The systematic status of *Trichosoma carbonis* Rudolphi, 1819 and a description of *Baruscapillaria rudolphii* n. sp. (Nematoda: Capillariidae), an intestinal parasite of cormorants", *Systematic Parasitology*, 1994

Publication

&lt;1 %

27

Y. Liu, Q. Yu, Y.-L. Shu, J.-H. Zhao, J.-Y. Fang, H.-L. Wu. " A new species (Ascaridida: Cosmocercidae), n. sp., from the Asiatic frog (Amphibia: Anura) ", *Journal of Helminthology*, 2019

Publication

&lt;1 %

28

JASON R. CRYAN. "Higher-level phylogeny of the insect order Hemiptera: is Auchenorrhyncha really paraphyletic?", *Systematic Entomology*, 01/2012

Publication

&lt;1 %

29

Guardone, Lisa, Peter Deplazes, Fabio Macchioni, Marta Magi, and Alexander Mathis. "Ribosomal and mitochondrial DNA analysis of *Trichuridae* nematodes of carnivores and small mammals", *Veterinary Parasitology*, 2013.

Publication

&lt;1 %

30

Ignasi Garrido-Castañé, Anna Ortuño, Ignasi Marco, Joaquim Castellà. "Cardiopulmonary helminths in foxes from the Pyrenees", *Acta*

&lt;1 %

31

Abdel-Baki, AAS, H Soliman, M Saleh, S Al-Quraishy, and M El-Matbouli. "Ortholinea saudii sp. nov. (Myxosporea: Ortholineidae) in the kidney of the marine fish *Siganus rivulatus* (Teleostei) from the Red Sea, Saudi Arabia", *Diseases of Aquatic Organisms*, 2015.

Publication

<1 %

32

Binh Thi Tran, Hiroshi Sato, Pham Van Luc. "A new *Cosmocercoides* species (Nematoda: Cosmocercidae), *C. tonkinensis* n. sp., in the scale-bellied tree lizard (*Acanthosaura lepidogaster*) from Vietnam", *Acta Parasitologica*, 2015

Publication

<1 %

33

[repository.up.ac.za](http://repository.up.ac.za)

Internet Source

<1 %

34

[www.scielo.br](http://www.scielo.br)

Internet Source

<1 %

35

Teresa Y. Morishita. "Parasites of Birds", *Flynn's Parasites of Laboratory Animals*, 05/05/2007

Publication

<1 %

36

Pinto, Roberto Magalhães, Rogério Tortelly, Rodrigo Caldas Menezes, and Delir Corrêa Gomes. "Trichurid nematodes in ring-necked pheasants from backyard flocks of the State of

<1 %



Rio de Janeiro, Brazil: frequency and pathology", Memórias do Instituto Oswaldo Cruz, 2004.

Publication

37

Angela Di Cesare, Fabrizia Veronesi, Eleonora Grillotti, Simone Manzocchi et al. "Respiratory nematodes in cat populations of Italy", Parasitology Research, 2015

<1%

Publication

38

Mariko Sekiya, Aogu Setsuda, Hiroshi Sato, Kicheon Song, Jung-Kyun Han, Gyeong-Ju Kim, In Kyu Yeo. "Enteromyxum leei (Myxosporea: Bivalvulida) as the cause of myxosporean emaciation disease of farmed olive flounders (Paralichthys olivaceus) and a turbot (Scophthalmus maximus) on Jeju Island, Korea", Parasitology Research, 2016

<1%

Publication

39

Hua Liu. "Evaluation of taxonomic validity of four species of Acanthamoeba: A. divionensis, A. pardivionensis, A. mauritaniensis, and A. rhysodes, inferred from molecular analyses", The Korean Journal of Parasitology, 2005

<1%

Publication

Exclude bibliography On