

## Case report

Korean J Pediatr 2013;56(3):135-138

<http://dx.doi.org/10.3345/kjp.2013.56.3.135>

pISSN 1738-1061 • eISSN 2092-7258



# A girl with sternal malformation/vascular dysplasia association

Na Yong Lee, MD, Hye Kyung Cho, MD, Kyung-Hyo Kim, MD, Eun Ae Park, MD

Department of Pediatrics, Ewha Womans University School of Medicine, Seoul, Korea

Sternal malformation/vascular dysplasia association is a rare congenital dysmorphology, which has not yet been reported in Korea. Its typical clinical features include a sternal cleft covered with atrophic skin, a median abdominal raphe extending from the sternal defect to the umbilicus, and cutaneous craniofacial hemangiomas. We report a case of a full-term newborn who presented with no anomalies at birth, except for a skin defect over the sternum and a supraumbilical raphe. Multiple hemangiomas appeared subsequently on her chin and upper chest wall, and respiratory distress due to subglottic hemangioma developed during the first 2 months of life. Her symptoms were controlled with oral prednisolone administration. No respiratory distress have recurred during the 3-year follow-up period.

**Key words:** Sternum, Malformation, Hemangioma

**Corresponding author:** Eun Ae Park, MD, PhD  
Department of Pediatrics, Ewha Womans University School of Medicine, 1071 Anyangcheon-ro, Yangcheon-gu, Seoul 158-710, Korea  
Tel: +82-2-2650-5574  
Fax: +82-2-2653-3718  
E-mail: [pea8639@ewha.ac.kr](mailto:pea8639@ewha.ac.kr)

Received: 6 September 2011

Revised: 11 May 2012

Accepted: 12 July 2012

## Introduction

Sternal malformation/vascular dysplasia association was first described by Hersh et al.<sup>1)</sup> in 1985 but it has not yet been reported in Korea. The typical clinical features of this condition include a sternal cleft that is covered with atrophic skin, a median abdominal raphe extending from the sternal defect to the umbilicus and cutaneous craniofacial hemangiomas. This spectrum has been occasionally described as an overlap with PHACE (posterior fossa brain abnormalities, hemangiomas, arterial anomalies in the cranial vasculature, coarctation of the aorta/cardiac defects, and eye abnormalities) syndrome and hence, children with sternal malformation and hemangioma need to be evaluated for internal vascular lesions in the brain, heart, and eyes.

We report the case of an infant girl who was born with a sternal cleft and supraumbilical raphe and who developed facial hemangioma and respiratory compromise at 2 months of age.

## Case report

A newborn girl was admitted for evaluation of a skin defect along the midline of her chest wall and a supraumbilical raphe. She was delivered via cesarean section at a gestational age of 39 weeks and a birth weight of 3,650 g. Her mother had previously undergone 4 pregnancies of which 1 resulted in live birth and 1 was terminated in selective abortion because of cleft palate.

At birth, the patient had a 6-cm long midline supraumbilical raphe extending from the umbilicus to the lower sternal border (Fig. 1A). Her chest wall was slightly depressed at the midsternal area (Fig. 1B). Breathing was noisy during inspiration. Chest radiograph

Copyright © 2013 by The Korean Pediatric Society

This is an open-access article distributed under the terms of the Creative Commons Attribution Non-Commercial License (<http://creativecommons.org/licenses/by-nc/3.0/>) which permits unrestricted non-commercial use, distribution, and reproduction in any medium, provided the original work is properly cited.

showed no skeletal abnormalities. The abdomen and brain ultrasonography results were normal. Chest and abdomen computed tomographic (CT) scan showed no hemangioma or structural abnormalities. Laboratory findings were normal. Ophthalmological findings were within normal limits. At the time of presentation, we made an initial diagnosis of laryngomalacia and skin defect with raphe. Chromosome analysis showed a normal female karyotype (46, XX) and there was no evidence of mosaicism for numerical or structural rearrangement of the genes.

At 7 weeks, the patient was admitted to the hospital due to respiratory difficulty. Three days before admission, she developed cough and rhinorrhea but not fever. She had a severely retracted chest wall. Stridor was heard on auscultation during inspiration. Physical examination revealed multiple hemangiomas on her chin and the midline of her upper chest wall, which had developed 4 weeks after birth and had gradually enlarged (Fig. 2A). The chest wall was depressed above the sternal area with a well-healed depigmented scar (Fig. 2B). With the exception of respiratory



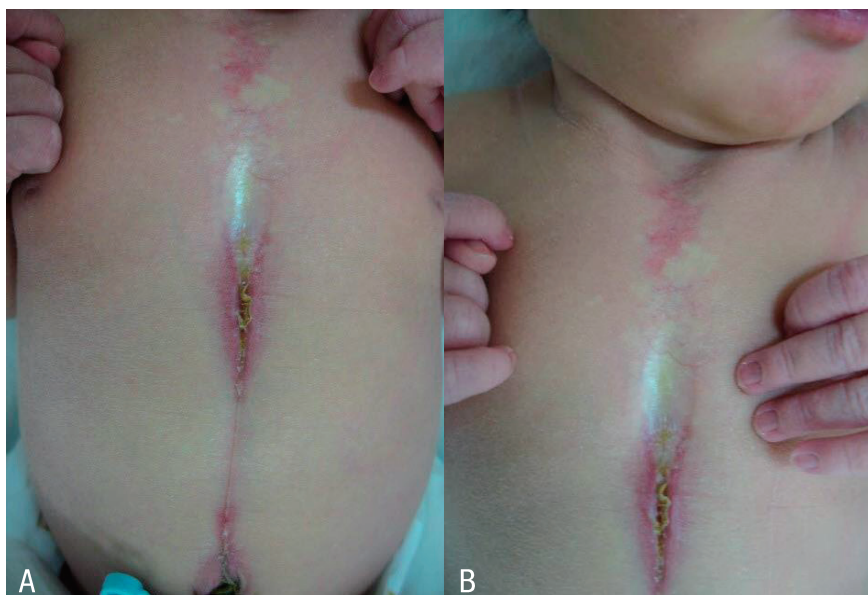

**Fig. 1.** At birth: (A) the patient's chest wall and supraumbilical raphe extending from the umbilicus to the low sternal boarder; (B) the midline depression of the chest wall, with the parchment-like overlying skin.



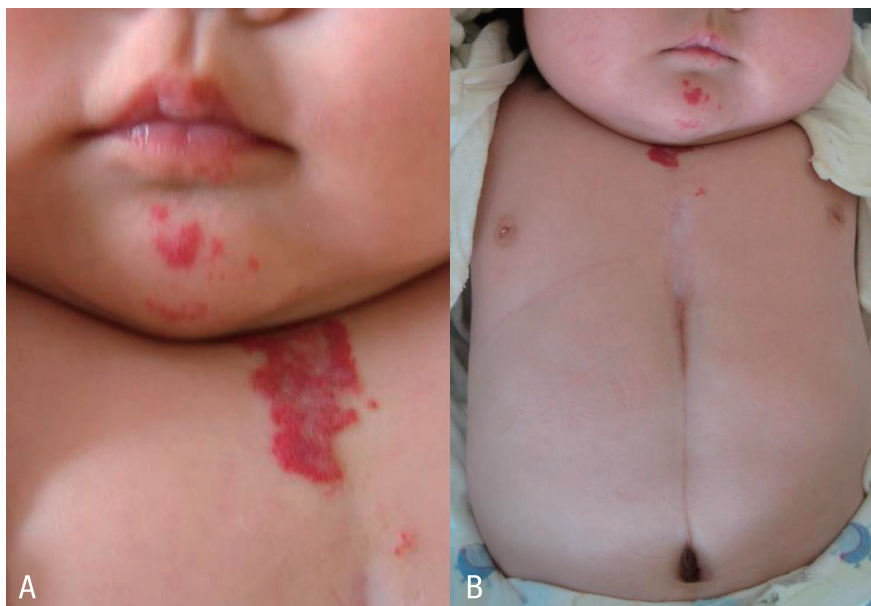

**Fig. 2.** At 7 weeks of age: (A) the multiple cutaneous hemangiomas that developed subsequently on her chin and upper sternal area and (B) the persistent supraumbilical raphe and skin defect.

acidosis on arterial blood gas analysis, all laboratory findings were within normal range. Chest radiographs showed no abnormal lung lesion. The patient was admitted to the intensive care unit for close monitoring. Initial treatment included supplemental oxygen and inhaled corticosteroid. Additional therapy with intravenous dexamethasone (0.5 mg/kg/day) was administered. On the second day of hospitalization, dyspnea and stridor were improved and the vital signs were stable. An upper respiratory tract CT scan revealed a 7 mm×3 mm×6.5 mm-sized hemangioma at the right lateroposterior aspect of the infraglottic airway which resulted in airway constriction, and a 25 mm×10 mm×45 mm-sized hemangioma at the subcutaneous and cutaneous layer of the defective portion of the sternum with duplicated ossification (Fig. 3A, B). Brain magnetic resonance imaging (MRI) scans showed no specific abnormalities. Echocardiography findings were also found to be normal. Ophthalmological evaluation revealed no abnormalities. The patient was discharged from the hospital on the seventh day. Her symptoms were controlled by oral prednisolone treatment. No respiratory distress has been recurred during the 3 years follow-up to date.

## Discussion

Sternal defect is a rare congenital malformation that more commonly presents as an isolated defect but in usual case is associated with other abnormalities. The term 'sternal malformation/vascular dysplasia association' was first proposed by Hersh et al.<sup>1)</sup> in 1985, and was used to describe the unusual association of sternal cleft with superficial craniofacial vascular lesions. The typical clinical features include a sternal cleft that is covered with atrophic skin, a median abdominal raphe extending from the sternal defect to the umbilicus, and cutaneous craniofacial hemangiomas<sup>2)</sup>.

Additionally, a sternal defect may also be associated with vascular malformations on internal organs such as the respiratory tract and viscera. Among the 17 patients described by Hersh et al.<sup>1)</sup>, 15 had hemangiomas in cutaneous structures, 1 in one the upper respiratory tract, and 1 had multiple hemangiomas in the mucosa of the small bowel, mesentery, and pancreas. Abnormalities that are occasionally observed in association with a sternal defect include the absence of anterior pericardium, cleft lip and palate, bifid uvula, micrognathia, and glossoptosis<sup>2,3)</sup>. Infantile hemangiomas are proliferative lesions consisting of aberrant localized growth of capillary endothelium.

An overlap exists between this disorder and PHACE syndrome, a term that refers to the association of posterior fossa brain abnormalities, hemangiomas, arterial anomalies in the cranial vasculature, coarctation of the aorta/cardiac defects, and eye abnormalities<sup>2)</sup>. Today many experts suggest sternal malformation/vascular dysplasia association and PHACE syndrome are a single spectrum of anomalies and also classify these cases as PHACE syndrome<sup>4-6)</sup>.

Although the etiology and pathogenesis of sternal malformation/vascular dysplasia association and PHACE syndrome are unknown, several mechanisms have been suggested. Any disturbance that affects the midline mesodermal structures during gestation can lead to incomplete fusion of lateral sternal bands and overlying cutaneous tissue, or deficient formation of a medioventral unpaired structure which may be involved in sternum formation during the sixth to tenth gestational weeks<sup>1,7,8)</sup>. In this process, a developmental field defect may involve the upper abdominal midline, and persistence and proliferation of midline angioblastic tissue may be possible. The inheritance pattern of this syndrome seems to be sporadic. However, the baby aborted in previous pregnancy of our patient's parents had had cleft palate suggests this syndrome might be associated with a genetic factor. In addition, this syndrome has a marked female predilection of 87%



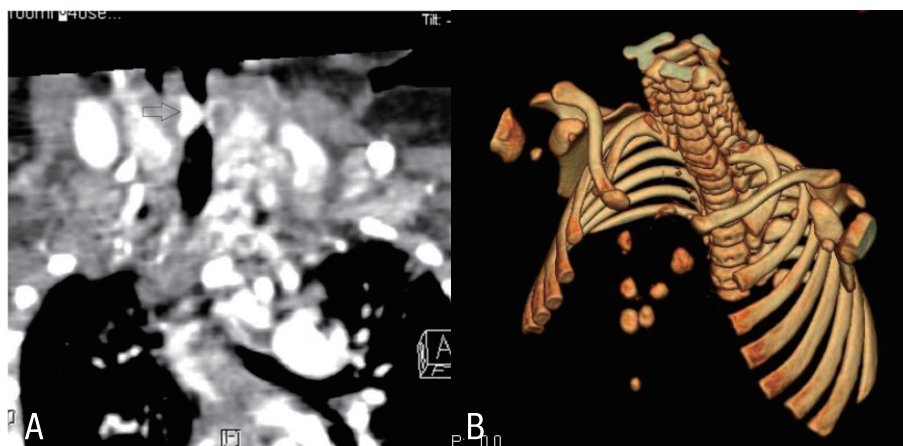

**Fig. 3.** (A) Coronal reconstruction of the chest computed tomographic (CT) scan showing hemangiomas at the right lateroposterior aspect of the infraglottic airway with airway narrowing (arrow). (B) Three-dimensional reconstruction of the chest CT scan depicting the complete sternal defect with split sternum bones.

to 100%<sup>9, 10</sup>. All previously reported patients were females who had either craniofacial and/or multiple hemangiomas<sup>4</sup>. The predominance of the female gender had led to speculate that PHACE syndrome might represent an X-linked dominant condition with lethality in males<sup>9</sup>. Although the homeobox (HOX), Eph genes, and ephrin proteins are suggested in association to this dysmorphogenesis, further studies are needed to confirm the contribution of specific gene defects<sup>11</sup>.

Most hemangiomas in this syndrome are superficial, plaque-like, and segmental, initially involving the face, ears, neck and upper trunk, and then grow in early infancy with appearance of mixed or deep hemangiomas. A prospective study of infantile hemangiomas described 2.3% of children with hemangiomas were PHACE patients, and approximately 20% of those with segmental hemangiomas of the face were PHACE patients<sup>11</sup>. And it was noted that there was a strong correlation between hemangiomas located over the upper half of the face and structural brain, cerebrovascular, and ocular anomalies. In contrast, hemangiomas in a mandibular distribution were associated with sternal defects and/or supraumbilical raphe<sup>11</sup>.

A significant morbidity is related to complicated and enlarged hemangioma. Abnormal vascular structures of respiratory tract may lead to respiratory compromise as in our patient. In addition, rapid expansion of the vascular lesion leads to tissue hypoxia and necrosis, which cause other complications such as gastrointestinal bleeding and infection<sup>2</sup>. Therefore, the presence of this association must signal the necessity of further evaluation for potentially life-threatening internal hemangiomas<sup>11</sup>. However, cutaneous hemangiomas do not appear at birth but develop in early infancy, usually 4 to 6 weeks after birth. Initial presentation of our patient with supraumbilical raphe, who was otherwise healthy without other cutaneous stigmata, suggested the diagnosis of isolated congenital sternal malformation. However, cutaneous and subglottic hemangiomas developed later and enlarged. Only after appearance of hemangiomas she was consistent with the diagnosis of PHACE syndrome. Although large craniofacial hemangiomas have been associated with extracutaneous hemangiomas, there seems to be no apparent correlation between cutaneous hemangiomas and the severity of the internal vascular abnormalities<sup>9,10</sup>.

Therefore, an infant with supraumbilical raphe need to follow up closely for subsequent development of internal and external hemangiomas, which may lead to life threatening events such as potential airway compromise and unexpected internal hemorrhage. And, further evaluations are necessary to find other related malformations of the brain, eyes, heart and great arteries. Recommended tests include MRI to rule out posterior fossa defects

and intracranial vascular anomalies; cardiac examination including blood pressure in all extremities to rule out aortic coarctation; and ophthalmologic examination to rule out ocular abnormalities. As clinically indicated, laryngoscopy can be performed by otolaryngologist<sup>6</sup>. In conclusion, further clinical and radiological investigations have to be performed to minimize the long term complications. A high index of suspicion for sternal malformation/vascular dysplasia association and PHACE syndrome is needed in a newborn with cutaneous hemangioma and sternal cleft.

## Conflict of interest

No potential conflict of interest relevant to this article was reported.

## References

1. Hersh JH, Waterfill D, Rutledge J, Harrod MJ, O'Sheal SF, Verdi G, et al. Sternal malformation/vascular dysplasia association. *Am J Med Genet* 1985;21:177-86, 201-2.
2. Jones KL. *Smith's recognizable patterns of human malformation*. 6th ed. Philadelphia: Elsevier Saunders, 2005, p.746-7.
3. Yapicioglu H, Narli N, Satar M, Soyupak S, Kucrkosmanoglu O. A newborn infant with sternal malformation/vascular dysplasia association. *Genet Couns* 2002;13:35-9.
4. Chan YC, Eichenfield LF, Malchiodi J, Friedlander SF. Small facial haemangioma and supraumbilical raphe: a forme fruste of PHACES syndrome? *Br J Dermatol* 2005;153:1053-7.
5. Metry DW, Dowd CF, Barkovich AJ, Frieden IJ. The many faces of PHACE syndrome. *J Pediatr* 2001;139:117-23.
6. Smith DS, Lee KK, Milczuk HA. Otolaryngologic manifestations of PHACE syndrome. *Int J Pediatr Otorhinolaryngol* 2004;68:1445-50.
7. Mazereeuw-Hautier J, Syed S, Harper JI. Sternal malformation/vascular dysplasia syndrome with linear hypopigmentation. *Br J Dermatol* 2006;155:192-4.
8. Raas-Rothschild A, Nir A, Gillis R, Rein AJ. Giant congenital aortic aneurysm with cleft sternum, supraumbilical raphe, and hemangiomatosis: report and review. *Am J Med Genet* 2000;90:243-5.
9. Durusoy C, Mihci E, Tacoy S, Ozaydin E, Alpsoy E. PHACES syndrome presenting as hemangiomas, sternal clefting and congenital ulcerations on the helices. *J Dermatol* 2006;33:219-22.
10. James PA, McGaughan J. Complete overlap of PHACE syndrome and sternal malformation: vascular dysplasia association. *Am J Med Genet* 2002;110:78-84.
11. Metry DW, Haggstrom AN, Drolet BA, Baselga E, Chamlin S, Garzon M, et al. A prospective study of PHACE syndrome in infantile hemangiomas: demographic features, clinical findings, and complications. *Am J Med Genet A* 2006;140:975-86.