Dentigerous cyst involving mandibular second permanent molar: A case report

Sandeep Kale¹, Subraj Shetty², Treville Pereira³, Swati Gotmare⁴

From ¹Postgraduate Student, ²Associate Professor, ³Professor and Head, ⁴Professor, Department of Oral and Maxillofacial Pathology and Microbiology, D.Y. Patil University, School of Dentistry, Navi Mumbai, Maharashtra, India

Correspondence to:Dr. Sandeep Kale, Department of Oral and Maxillofacial Pathology and Microbiology, D.Y. Patil University,
School of Dentistry, Nerul, Navi Mumbai - 400 706, Maharashtra, India. E-mail: sandeepkale@gmail.com
Initial Review - 31 May 2018Accepted - 25 June 2018

ABSTRACT

Dentigerous cyst is the most common developmental odontogenic cyst, frequently noted as an incidental finding on radiographs. It commonly affects the permanent mandibular third molars and maxillary canines. We present a case of a dentigerous cyst involving an impacted mandibular second molar in a 21-year-old female.

Key words: Dentigerous cyst, Enucleation, Impacted, Unilocular radiolucency

Dentigerous cyst is the second most common cyst of the jaw bones after radicular cyst [1]. A dentigerous cyst encloses the crown of an unerupted tooth by an expansion of its follicle and is attached to the neck of the tooth [2]. It accounts for 24% of all the true jaw cysts with a frequency of 1.44 cysts for every 100 unerupted teeth in general population, and it is usually associated with any of the unerupted teeth, but mandibular third molars are most commonly affected [3,4]. Dentigerous cysts are of two types, developmental and inflammatory [5-7]. It is also been reported that progressive inflammation from the root apex of the primary tooth brings about the development of a dentigerous cyst around the unerupted permanent tooth [8-10]. This finding suggests that root canal-treated teeth may become involved in the development of a dentigerous cyst [11].

Here, we report a case of a dentigerous cyst involving an impacted mandibular second molar in a 21-year-old female.

CASE REPORT

A 21-year-old female reported to the department of oral pathology, with a chief complaint of mild pain in the lower left posterior region of the face for 1 month. The pain was gradual in onset, intermittent in nature, but was relieved by taking medication over the counter.

Intraoral examination revealed permanent second molar to be missing. Hence, an orthopantomogram was advised. Radiographic examination revealed well-defined unilocular radiolucent area characterized by a sclerotic margin in the region of mandibular left second permanent molar surrounding the crown of vertically impacted left second molar tooth (Fig. 1). Oral hygiene was fair. The patient's medical, family, and social history were non-contributory. A provisional diagnosis of the dentigerous cyst was made. An excisional biopsy was performed under local anesthesia. Intraorally, buccal flap was reflected and the lesion was exposed by removing the expanded thinned out bone, followed by enucleation. Cystic sac enclosed the second permanent molar tooth firmly at the cervical margin. The tooth was also extracted since it was buccally placed. Gross specimen showing dentigerous cyst was shown in Fig. 2. Following proper hemostasis, the flap was repositioned and sutured. The patient was recalled after 7 days and sutures were removed and the wound healing was uneventful.

Histopathological examination revealed a cyst cavity lined by non-keratinized stratified squamous epithelium. Few odontogenic epithelial islands were seen in subepithelial connective tissue along with a presence of inflammatory cell infiltration (Fig. 3).

DISCUSSION

A dentigerous cyst can be defined as one which encloses the crown of an unerupted tooth and is affixed at the cementoenamel junction [3]. According to a revised definition, it is a cyst arising by disseverment of the follicle from around the anatomical crown of an unerupted tooth within the jaws [2].

Dentigerous cyst accounts for more than 24% of jaw cysts, and it is the most prevalent developmental cyst of oral region. The dentigerous cyst occurs most commonly in the second [2] and third decade [3]. There are about 70% of dentigerous cysts occurred in the mandible and 30% in the maxilla [12,13]. A very substantial majority involve mandibular third molar, the maxillary permanent canine in next order of frequency of involution, followed by mandibular premolars and maxillary third molars in decrementing order. Our case was cognate with permanent mandibular second molar which is a very infrequent entity.

Most of the dentigerous cysts are minute asymptomatic lesions that are discovered serendipitously on routine radiographs,

Dentigerous cyst involving mandibular molar

although some may grow to considerable size causing bony expansion that is conventionally painless until a secondary infection occurs [14]. Our case was also found incidentally during the radiographic examination.

A report by Mourshed states that 1.44% of impacted teeth may undergo dentigerous cyst transformation [4]. It has been suggested that dentigerous cysts may be of either extrafollicular or intrafollicular origin and that those of intrafollicular inception may develop by an accumulation of fluid either between the reduced enamel epithelium and the enamel or within the enamel organ itself. It has been suggested that the pressure exerted by a potentially erupting tooth on an impacted follicle obstructs the venous outflow and thereby induces rapid transudation of serum capillary walls. The incremented hydrostatic pressure of this pooling fluid dissevers the follicle from the crown with or without reduced enamel epithelium [2]. Extrafollicular inception is more liable to be infrequent examples of radicular cysts associated with deciduous teeth that have been indented by the erupting permanent successors, as denoted in Fig. 4.

Radiographic presentation of the dentigerous cyst shows a unilocular, well-defined radiolucency circumvented by a sclerotic border. There are three variants of dentigerous cyst: (a) Central: Crown is enveloped by the follicle symmetrically,

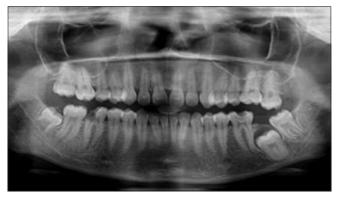

Figure 1: Orthopantomogram revealed well-defined unilocular radiolucent area characterized by sclerotic margin surrounding the crown of vertically impacted left second molar

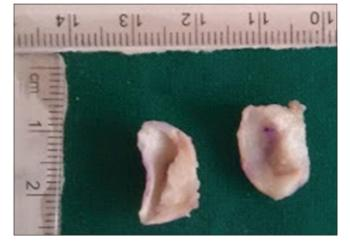

Figure 2: Grossing picture of specimen: Dentigerous cyst cut in two halves

(b) lateral: Dilatation of follicle on one aspect of the crown, and (c) circumferential: The follicle expands in a manner which envelopes the entire tooth [2,13].

The differential diagnosis of a dentigerous cyst includes unicystic ameloblastoma, adenomatoid odontogenic tumor, early stages of Gorlin cyst/calcifying epithelial odontogenic tumor, ameloblastic fibroma, ameloblastic fibro-odontoma, and odontogenic keratocyst [15].

Histologically, dentigerous cysts are lined by a layer of non-keratinized stratified squamous epithelium, with a circumventing wall of thin connective tissue containing odontogenic epithelial reposes. Cases of ameloblastoma or epidermoid carcinomas developing from the lining epithelium of a dentigerous cyst are adequately documented as potential long-term complications, whereas mucoepidermoid carcinomas are less well-documented [16].

The standard treatment for a dentigerous cyst is enucleation [17]. However, larger dentigerous cysts may be marsupialized, and the cyst can be excised at a later date with a less extensive surgical procedure [18]. However, most reports accede that the treatment of choice is enucleation with the extraction of the tooth. In integration to, it must not be forgotten that the major disadvantage of the marsupialization is that the pathologic tissue is left *in situ* without exhaustive histologic examination.

Whereas, in our case, cystic sac was circumventing the unerupted second molar and was firmly annexed to it. Hence, decision to do enucleation of the cyst and extraction of the tooth was taken.

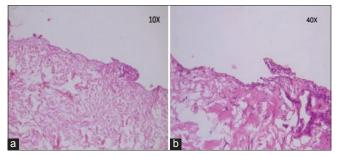

Figure 3: Photomicrograph of (a) $(10\times)$ and (b) $(40\times)$ showing cavity lined by non-keratinized stratified squamous epithelium. Few odontogenic epithelial islands were seen in subepithelial connective tissue along with the presence of inflammatory cell infiltration

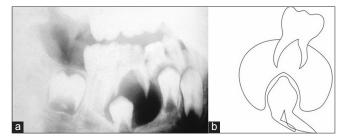

Figure 4: (a) A radicular cyst associated with a deciduous mandibular second molar appears to be in a dentigerous relationship with the erupting premolar. (b) A diagrammatic representation of the probable relationship, where the erupting tooth has indented the radicular cyst wall

CONCLUSION

Although dentigerous cyst is one of the prevalent odontogenic cysts of the maxillofacial region, it is rare phenomenon to be associated with an impacted perpetual mandibular second molar. Whenever, if there is an absence of any perpetual tooth, it is obligatory to do early detection through clinical and radiographic examination for precise diagnosis and opportune treatment orchestrating to evade unwanted effects on adjacent teeth. In the present case, the dentigerous cyst was treated with surgical enucleation; the tooth was also extracted since it was buccally placed.

REFERENCES

- Shah N, Thuan H, Beale T. Spontaneous regression of bilateral dentigerous cysts associated with impacted mandibular third molars. Br Dent J 2002;192:75-6.
- Shear M, Speight P. Cysts of the Oral and Maxillofacial Regions. 4th ed. Oxford: Blackwell Publishing Ltd.; 2007. p. 59-78.
- Daley TD, Wysocki GP, Pringle GA. Relative incidence of odontogenic tumors and oral and jaw cysts in a Canadian population. Oral Surg Oral Med Oral Pathol 1994;77:276-80.
- 4. Mourshed F. A roentgenographic study of dentigerous cysts. I. Incidence in a population sample. Oral Surg Oral Med Oral Pathol 1964;18:47-53.
- Benn A, Altini M. Dentigerous cysts of inflammatory origin. A clinic pathologic study. Oral Surg Oral Med Oral Pathol Oral Radiol Endod 1996;81:203-9.
- Main DM. The enlargement of epithelial jaw cysts. Odontol Revy 1970;21:29-49.
- Toller PA. The osmolality of fluids from cysts of the jaws. Br Dent J 1970;15:275-8.
- 8. Main DM. Epithelial jaw cysts: A clinic pathological reappraisal. Br J Oral

Surg 1970;8:114-25.

- Azaz B, Shteyer A. Dentigerous cysts associated with second mandibular bicuspids in children report of five cases. J Dent Child 1973;40:29-31.
- Shaw W, Smith, M, Hill F. Inflammatory follicular cysts. ASDC J Dent Child 1980;47:97-101.
- Shibata Y, Asaumi J, Yanagi Y, Kawai N, Hisatomi M, Matsuzaki H, *et al.* Radiographic examination of dentigerous cysts in the transitional dentition. Dentomaxillofac Radiol 2004;33:17-20.
- 12. Prasad TS, Sujatha G, Niazi TM, Rajesh P. Dentigerous cyst associated with an ectopic third molar in the maxillary sinus: A rare entity. Indian J Dent Res 2007;18:141-3.
- Chih-Jen W, Po-Hsien H, Yin-Lai W, Yih-Chung S, Wen-Bin K. Dentigerous cyst over maxillary sinus: A case report and literature review. Taiwan J Maxillofac Surg 2009;20:116-24.
- Mhaske S, Raju RT, Doshi JJ, Nadaf I. Dentigerous cyst associated with impacted permanent maxillary canine. Peo J Sci Res 2009;2:17-20.
- Mahesh KR, Umashankar DN, Nandakumar H, Radhika BM, Sudhakar. Inflammatory variant of dentigerous cyst in maxillary sinus: A case report. Int J Oral Maxillofac Pathol 2010;1:17-9.
- Mohan S, Kankariya H, Harjani B, Sharma H. Ectopic third molar in the maxillary sinus. Natl J Maxillofac Surg 2011;2:222-4.
- Buyukkurt MC, Omezli MM, Miloglu O. Dentigerous cyst associated with an ectopic tooth in the maxillary sinus: A report of 3 cases and review of the literature. Oral Surg Oral Med Oral Pathol Oral Radiol Endod 2010;109:67-71.
- Sumer M, Ba B, Yildiz L. Inferior alveolar nerve paresthesia caused by a dentigerous cyst associated with three teeth. Med Oral Patol Oral Cir Bucal 2007;12:E388-90.

Funding: None; Conflict of Interest: None Stated.

How to cite this article: Kale S, Shetty S, Pereira T, Gotmare S. Dentigerous cyst involving mandibular second permanent molar: A case report. Indian J Case Reports. 2018;4(4):278-280.

Doi: 10.32677/IJCR.2018.v04.i04.008