



CODEN [USA]: IAJ PBB

ISSN: 2349-7750

INDO AMERICAN JOURNAL OF PHARMACEUTICAL SCIENCES

Available online at: <http://www.iajps.com>

Research Article

A RANDOMIZED CONTROL TRIAL TO INSPECT THE MERITS AND EFFICACY OF PREEMPTIVE USG STEERED SINGLE INFUSION RECTUS SHEATH SQUARE

¹Dr. Amna Tariq, ²Muhammad Osama Shabbir, ³Dr Rana Mahmood Khurshid
¹RHC Mitha Tiwana, Khushab, ²Dental Surgeon, DHQ Hospital Nankana Sahib, ³Xinjiang
Medical University Urumqi, China.

Article Received: June 2019

Accepted: July 2019

Published: August 2019

Abstract:

Background: Laparoscopic tubal ligation (LTL) is multi day care medical procedure and requires a little supraumbilical entry point for the umbilical port. Torment after LTL is more than indicative laparoscopy.

Objective: Our objective was to inspect the adequacy and advantages of a preemptive ultrasound guided single infusion rectus sheath square (RSB) in giving improved right off the bat postoperative agony scores in contrast with general anesthesia alone.

Place and Time of study: Sir Ganga Ram hospital, Lahore from March 2018 to July 2018.

Methodology: Absolute individuals chose for the investigation were sixty. These patients experienced elective LTL. Every one of the patients was haphazardly apportioned by a PC produced list into two gatherings. One was the ultrasound guided rectus sheath square gathering - the Group R, got a two-sided RSB utilizing 20 ml of 0.25% bupivacaine on either side after commencement of anesthesia and sooner than the careful cut. The other was general anesthesia gathering - the Group G, got general anesthesia alone. Any unfavorable occasions were recorded. Sedation score (from 0 wakeful to 5 unarousable) was utilized to record sedation level. Intravenous tramadol was additionally given and its time was recorded. Torment was estimated by verbal simple score (VAS). Mann-Whitney U-test, t-test, Pearson χ^2 test and Fisher's accurate test was utilized for examination of various factors. Measurable centrality was set at 5%. Measurable Analysis was finished with the assistance of SPSS programming rendition 21.

Results: The recurrence of sickness and sedation was diminished in the Group R. The rectus sheath hinders with bupivacaine contrasted and control gathering decreased verbal simple scores. There were no complexities certify to the rectus sheath square. Tramadol prerequisites in the initial 12 postoperative hours were additionally lower.

Conclusion: Up to 12 postoperative hours after willful laparoscopic tubal ligation, as a piece of multimodal pain relieving routine, Ultrasound guided rectus sheath square gives prevalent absence of pain.

Keywords: Rectus sheath block; Ultrasound, Laparoscopy; Tubal ligation; Pain; Analgesia; Bupivacaine.

Corresponding author:

Dr. Amna Tariq,
RHC Mitha Tiwana, Khushab.

QR code



Please cite this article in press Amna Tariq et al., A Randomized Control Trial to Inspect the Merits and Efficacy of Preemptive Usg Steered Single Infusion Rectus Sheath Square., Indo Am. J. P. Sci, 2019; 06(08).

INTRODUCTION:

The biggest segment of stomach torment is the incisional torment which is typically mellow to direct in force and most extreme postoperatively. Numerous investigations have been directed to manage incisional site torment. Incisional site contributes for up to 70% of agony after laparoscopic medical procedures. Laparoscopic tubal ligation (LTL), multi day care medical procedure requires a little supraumbilical entry point for the umbilical port. A tubal ligation is an everlasting strategy of birth control. Laparoscopy makes it reachable to watch what's more, play out the medical procedure during little cuts in the abdomen.[1] Pain after LTL is more than analytic laparoscopic.[2] Our investigation inspected the viability of a preemptive ultrasound guided reciprocal rectus sheath hinder for postoperative torment in examination to general anesthesia alone. The rectus sheath square (RSB) was accounted for essential in 1899 by Schleicher and was at first used to get unwinding of stomach divider muscles through laparotomy before the aide of neuromuscular block. [3-6] Ultrasound (U/S) direction licenses for a superior achievement rate in managing nearby sedative in the exact plane and diminishing the confusions. This technique meant to hinder the terminal parts of the intercostals nerves that are arranged in the hole connecting the rectus abdominis muscle and its back rectus sheath bringing about anesthesia of the midline. U/S direction contrasted with depending on 'pops' makes this square progressively productive.

METHODOLOGY:

Moral endorsement of study was taken from Sir Ganga Ram hospital, Lahore. The investigation was held from March 2018 to July 2018. The examination was structured as planned, randomized, controlled investigation involving 60 ASA I/II grown-up female patients experiencing intentional LTL. Hypersensitivity to neighborhood soporifics, skin

conditions blocking the square, or pre-usable interminable reliance on narcotic medicine were rejected from the study. Written educated assent was taken from every one of the members. Patients were blinded to the treatment bunch similar to the anesthesiologist engaged with postoperative information accumulation. Auxiliary results were visual simple agony scores and reactions. The essential result estimated in this investigation was time to initially demand pain relieving and 12 h tramadol utilization.

Statistical analysis:

From the past investigations; we see that mean contrast in tramadol necessity in 2 gatherings was 3.5 ± 3.5 . In light of mean 12 h tramadol prerequisite, Sample size was evaluated. For likely drop outs, it was resolved to involve 30 patients for each gathering. Test size of current investigation turned out to be 22 per bunch with 90% power and certainty interim was set at 95 %. Factual essentialness was set at 5%. Measurable Analysis was finished with the assistance of SPS programming adaptation 15. Mann-Whitney U-test, t-test, Pearson χ^2 test and Fisher's accurate test was utilized for investigation of various factors.

RESULTS:

Every single chosen patient finished the examination. The gatherings were comparable in age and BMI. Sixty patients experiencing laparoscopic tubal ligation were taken a crack at the study. The square altogether decreased the occurrence of sedation. Thirty patients gotten rectus sheath square and thirty did not. The correlation of interim to demand by the patients for first absence of pain and aggregate postoperative tramadol prerequisite in two gatherings is given in Table 1. Relative postoperative visual simple agony scores (VPAS) with and without RSB are appeared Table 2. The frequency of sickness was higher in Group R in correlation to Group G.

Table 1: Postoperative tramadol requirement (mean \pm SD)

	Group R	Group G	P value
Request for first analgesia (h)	9.75 ± 2.82	2.82 ± 0.688	0.001
Total tramadol consumption (mg)	13.33 ± 34.57	168.33 ± 63.63	< 0.001

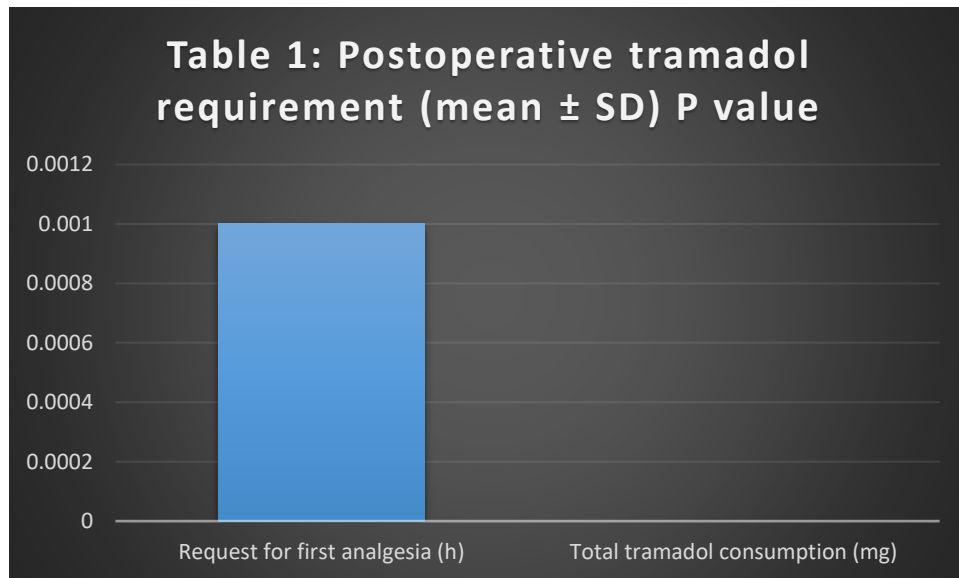

Table 2: Postoperative visual analogue pain score (VPAS). Data presented as median (interquartile range)

Time	Group R	Group G	P- value
2 hours	0(0-0)	7(6-7)	< 0.001
4 hours	0(0-0.25)	6(6-7)	< 0.001
6 hours	0(0-1)	6(5-6)	< 0.001
12 hours	1(1-1)	5(4-5)	< 0.001



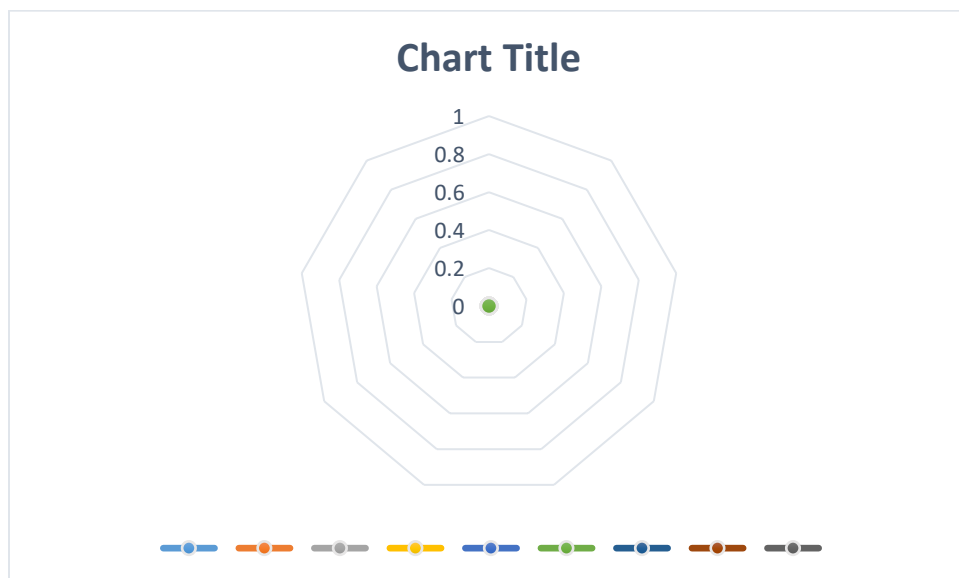

DISCUSSION:

Despite the fact that in a considerable lot of these examinations a huge decrease in postoperative agony score after intraperitoneal rectus sheath obstruct for

tubal ligation medical procedure instillation of neighborhood analgesics has been accounted for. Dominant parts of the examinations were agreeable to neighborhood anesthetics, [7] for the most part during

early postoperative period that they decline the absolute narcotic utilization during the postoperative period. In any case, they have not been observed to be compelling during late postoperative period and they can't be utilized as a solitary operator for torment the board after laparoscopic cholecystectomy. Others have detailed no benefit. LTL is a standout amongst the most generally performed laparoscopic medical procedures. Torment after LTL is for the most part incisional torment, where the umbilical port is embedded. Fringe utilization of nearby sedatives incorporates different courses of organization, for example, intraperitoneal instillation and port site penetration. Blended outcomes were found in regards to the utilization of TAP hinders in laparoscopic transverses abdominis plane (TAP) square. Notwithstanding, supposedly, U/S guided RSB has not been assessed in LTL medical procedure. As of late Kasem et al. [8] reasoned that U/S guided RSB is a viable pain relieving procedure with morphine-saving impact after single cut laparoscopic cholecystectomy. Postoperative VAPS very still were diminished after RSB at unsurpassed focuses evaluated (Table 1). Our investigation shows that the U/S guided RSB reduced the general tramadol prerequisites in the initial 12 post-usable hours.

CONCLUSION:

The procedure U/S guided RSB is viable. During the postoperative period after LTL medical procedure, it offers narcotic saving impact and less queasiness and sedation.

REFERENCES:

- Demir, U., Ince, I., Aksoy, M., Dostbil, A., Ari, M. A., Sulak, M. M., ... & Ozmen, O. (2019). The Effect of Pre-emptive Dexketoprofen Administration on Postoperative Pain Management in Patients with Ultrasound Guided Interscalene Block in Arthroscopic Shoulder Surgery. *Journal of Investigative Surgery*, 1-7.
- Robbin, M. L., Oser, R. F., Lee, J. Y., Heudebert, G. R., Mennemeyer, S. T., & Allon, M. (2006). Randomized comparison of ultrasound surveillance and clinical monitoring on arteriovenous graft outcomes. *Kidney international*, 69(4), 730-735.
- Hassn, A. M. A., Zanfaly, H. E., & Biomy, T. A. (2016). Pre-emptive analgesia of ultrasound-guided pectoral nerve block II with dexmedetomidine-bupivacaine for controlling chronic pain after modified radical mastectomy. *Research and Opinion in Anesthesia and Intensive Care*, 3(1), 6.
- Paulson, W. D., & White, J. J. (2008). Should arteriovenous fistulas and synthetic grafts undergo surveillance with pre-emptive correction of stenosis?. *Nature Reviews Nephrology*, 4(9), 480.
- Ali, W. D., El Kholly, T. A. E. A., El Ezz, T. A. A., & Sherief, H. M. (2019). Comparative study between pre-emptive transcutaneous versus transoral ultrasound-guided peritonsillar space infiltration with bupivacaine during elective tonsillectomy. *Research and Opinion in Anesthesia and Intensive Care*, 6(1), 80.
- Rajagopal, R., Phillips, M. B., & Gottardo, N. G. (2018). "Pre-emptive strike"—the case for early treatment of hepatic sinusoidal obstruction syndrome with defibrotide. *Pediatric blood & cancer*, 65(7), e27036.
- Kamal, S. M., Ahmed, B. M., & Refaat, A. (2019). Effect of ketamine-bupivacaine combination in multilevel ultrasound-assisted thoracic paravertebral block on acute and chronic post-mastectomy pain. *Egyptian Journal of Anaesthesia*, 35(1), 27-35.
- Dosluoglu, H. H., Rivero, M., Khan, S. Z., Cherr, G. S., Harris, L. M., & Dryjski, M. L. (2019). Pre-emptive nonselective perigraft aortic sac embolization with coils to prevent type II endoleak after endovascular aneurysm repair. *Journal of vascular surgery*, 69(6), 1736-1746.