



Syddansk Universitet

Odontogenic sinusitis among patients surgically treated for maxillary sinus disease

Philipsen, B. B.; Ghawsi, Sodaba; Kjeldsen, Anette Drøhse

Published in:
Rhinology Online

DOI:
[10.4193/RHINOL/18.004](https://doi.org/10.4193/RHINOL/18.004)

Publication date:
2018

Document version
Publisher's PDF, also known as Version of record

Document license
Unspecified

Citation for pulished version (APA):
Philipsen, B. B., Ghawsi, S., & Kjeldsen, A. D. (2018). Odontogenic sinusitis among patients surgically treated for maxillary sinus disease. Rhinology Online, 1, 60-66. DOI: 10.4193/RHINOL/18.004

General rights

Copyright and moral rights for the publications made accessible in the public portal are retained by the authors and/or other copyright owners and it is a condition of accessing publications that users recognise and abide by the legal requirements associated with these rights.

- Users may download and print one copy of any publication from the public portal for the purpose of private study or research.
- You may not further distribute the material or use it for any profit-making activity or commercial gain
- You may freely distribute the URL identifying the publication in the public portal ?

Take down policy

If you believe that this document breaches copyright please contact us providing details, and we will remove access to the work immediately and investigate your claim.

Odontogenic sinusitis among patients surgically treated for maxillary sinus disease *

B.B. Philipsen¹, S. Ghawsi², A.D. Kjeldsen^{1,3}

Rhinology Online, Vol 1: 60 - 66, 2018

<http://doi.org/10.4193/RHINOL/18.004>

¹ Department of Otorhinolaryngology-Head and Neck surgery, Odense University Hospital, Denmark

² Department of Oral Maxillofacial Surgery, Odense University Hospital, Denmark

³ Clinical institute University of Southern Denmark

***Received for publication:**

January 22, 2018

Accepted: May 23, 2018

Abstract

Objective: To report the underlying cause and occurrence of odontogenic disease among patients requiring treatment for chronic maxillary sinusitis in a University Hospital setting in Denmark.

Study design: This is a retrospective study including all patients referred for surgical treatment of chronic maxillary sinusitis in the period January 1st, 2000 – December 1st, 2009. All files were reviewed and any concealed odontogenic cause was identified. Demographic data and clinical aspects including duration of illness, radiographic data and prior therapies were assessed. A telephone interview was performed as follow-up.

Results: Files from 788 patients treated with surgery for their maxillary sinus disease were evaluated and among 37 patients an odontogenic origin of sinus disease was identified. Of these 81.1% participated in the telephone interview with the majority of patients reporting symptom improvement after the treatment. There were no major complications. The most common cause of odontogenic sinusitis was complication to tooth extraction. Diagnostic delay was common, 32% had experienced symptoms more than a year.

Conclusion: According to the conducted survey, 4.7% of patients treated for maxillary sinus disease suffered from an underlying dental disease. In patients with Chronic Rhino Sinusitis (CRS) it is important to gather history of dental disease and prescribe evaluation by a maxillofacial surgeon especially in case of recalcitrant disease.

Key words: maxillary sinusitis, chronic maxillary sinusitis, odontogenic sinusitis, dental disease/ complications, periodontitis, oroantral fistula

Introduction

Patients with CRS suffer from nasal blockage, obstruction, congestion with or without facial pain or reduced sense of smell. The symptoms are caused by inflammation of the nasal and paranasal mucosa often in relation to an acute rhinitis. CRS is defined as present when symptoms have lasted for >12 weeks ⁽¹⁾. In these cases, anterior rhinoscopy or more detailed endoscopy should be performed to identify secretion, edema or polyps.

Most cases of CRS can be controlled by medical and surgical treatment; however some patients develop recalcitrant infections. Recalcitrant CRS imposes a huge problem for the afflicted patients. Dental disease, foreign body, immunosuppression and fungus disease are considered to be some of the important causes of recalcitrant CRS ^(1,2).

Most patients with CRS have bilateral problems ⁽³⁾ but in some

Abbreviations: Caldwell-Luc, Radical antrum operation; CRS: Chronic Rhino Sinusitis; CT: Computed tomography; Lothrop-Claoué: Rhino-Antrostomy; Rhemann Plastic: Mobilization of the buccal flap for primary closure +/- buccal fat; PET: Positron emission tomography scan; Schneiderian membrane: Membranous lining of the maxillary sinus cavity

cases, the problems are unilateral. Especially in these cases, it is important for the physician to acknowledge other causes of maxillary sinusitis than nasal disease. A common cause of unilateral maxillary sinusitis is odontogenic sinusitis. Studies show that up to 12-14% of CRS has an odontogenic etiology⁽⁴⁻⁶⁾. However, recent studies indicate that the actual number may be up to 25-40% of patients^(5,7-9).

In this study we report the underlying cause and occurrence of odontogenic disease among patients, requiring treatment for chronic maxillary sinusitis in a University Hospital setting in Denmark. Additionally, we estimate the time from debut of symptom until the correct diagnosis was made.

Methods

Study design

The study is a retrospective study, with focus on dental causes for sinus surgery, including a telephone interview as follow-up. Odense University Hospital has an OMFS (Oral and Maxillofacial surgical) department and an ENT department, which are involved in and responsible for the treatment of odontogenic sinusitis in an interdisciplinary diagnostic setting. All patients who had maxillary sinus surgery performed in the 10-year period January 1st, 2000 to December 31st, 2009 were identified using surgical ICD 10 codes (DMB20 DNB20 DMW00 KPDM10 UDM05 DMB00).

The charts were reviewed according to age, gender, symptoms, date of the first consultation at Odense University Hospital, date of surgery, type of surgery, postoperative complications and treatment results. Most cases were without any sign of odontogenic cause. Cases of doubt were discussed between ADK and BBP. Patients with chronic maxillary sinusitis of odontogenic origin diagnosed on a clinical and radiological base were included. These patients had all been evaluated by either their private dentist or the Hospital OMFS. The etiological promoter responsible for the onset of this disease was recorded and analyzed to establish its frequency. As part of the quality assessment at the department, all patients with odontogenic sinusitis were contacted by telephone and interviewed regarding long-term treatment results and long-term complications. The patients were asked following questions. Were you satisfied with the surgical treatment? Do you still have any of the same symptoms as before surgery? Did you have any early or late complications after the surgery? The results of surgery were considered good if the patient was free of symptoms such as nasal discharge, nasal obstruction, edema and facial pain and if an oroantral fistula had healed completely.

Statistics

The data were statistically analyzed using Statistical Package of Microsoft Excel Software.

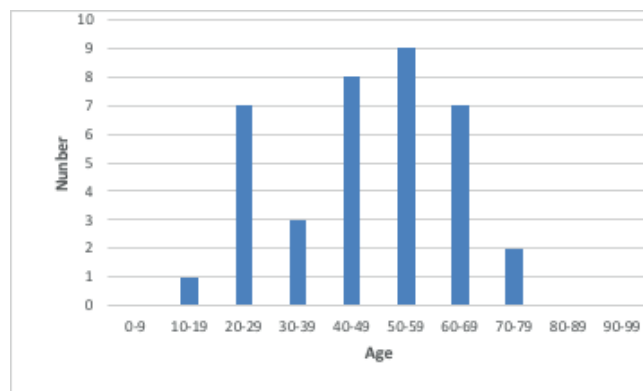

Figure 1. The 37 patients treated for odontogenic sinusitis according to age.

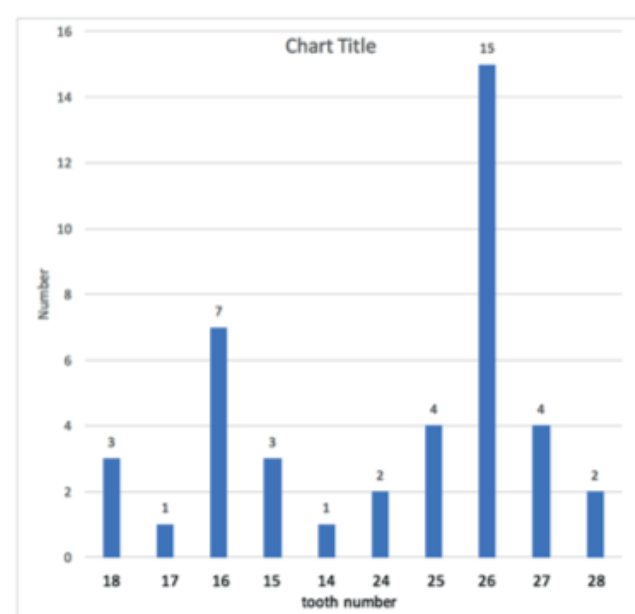

Figure 2. The figure shows which tooth was involved in the 37 cases with odontogenic maxillary sinusitis.

Ethics

We contacted the patients as a part of a quality assurance project. We did not change the treatment. The National Committee on Health Research Ethics approved our project in 2010.

Results

In total, 788 patients with CRS had maxillary sinus surgery performed during the specified time period. A concomitant odontogenic disease was identified in 37 cases (19 men and 18 female) (Figure 1). The median age of the patients was 47.3 years (range 17-71 years) (Figure 1). Prevalence of suspected dental cause was 4.7% of all treated patients. No bilateral cases were identified.

In relation to the etiology (Table 1), tooth extraction and root canal treatment were the most common treatments suspected as responsible for odontogenic sinusitis. Other possible etiolo-

Table 1. Dental origin of sinusitis in 37 patients.

Cause of odontogenic sinusitis	Number of patients
Tooth extraction	10
Root canal treatment	5
Extrusion of endodontic obturation materials into sinus	2
Incorrectly positioned dental implants	2
Dental abscesses	5
Retained teeth	3
Poor dental hygiene	3
Oroantral fistula	3
Periodontitis	2
Unknown cause	2

gies included: poor dental hygiene, periodontitis and retained teeth. Complications to dental treatment were the suspected cause of odontogenic sinusitis in 51.3% of the patients in this study. A significant higher complication rate was observed to treatments in the upper left jaw representing 64.3% of the cases of which tooth 26 was involved in 36% of the cases overall (Figure 2).

The patients suffered from a variety of symptoms with pain being the dominating symptom. 73.0% had pain localized to the involved sinus, 56.8 % purulent nasal discharge, 24.3% nasal obstruction, 18.9% edema, 8.1% fever and 10.8% other symptoms. In 18 of the cases in this study, radiographic examination included a combination of ortopan tomography and computed tomography (CT) (48.6%), nine (24.3%) only had ortopan tomography and 8 (21.6%) only had CT. In one case (2.7%) no radiological examination was performed and in one case (2.7%) results from a positron emission tomography (PET) was used.

Treatments before the first consultation

Characteristic for the majority of patients in this study (22 patients = 59.4%) was a slight response to initial medical therapy or other treatments with long intervals of remission but recurrence of symptoms.

Before the first consultation at Odense University Hospital, 19 patients were treated with antibiotic with or without different kinds of surgeries (51.4%). In 14 patients, no treatment had been initiated. 12 patients (32%) had suffered from symptoms at least one year before the first consultation at Odense University Hospital (Table 2).

Surgical treatment

The surgical treatment was in the majority of cases performed

Table 2. Duration of symptoms before the first consultation at Odense University Hospital.

Duration of symptoms before the first consultation	Number of patients	Percentage
Less than 10 days	5	13.5%
One month	3	8.1%
Three months	6	16.2%
Six months	5	13.5%
One years	6	16.2%
Two years	2	5.4%
Three years	1	2.7%
Four years	2	5.4%
10 years	1	2.7%
Unknown period	6	16.2%

as joint venture procedure including ENT and OMFS. The first surgical step was to identify the odontogenic source and implement this in a treatment strategy. A throughout description is available in table 3. The surgical sinus treatment included trans-nasal endoscopic surgery in 22 cases (59.5%), Lothrop-Clauwe procedure (Rhino-Antro-Stomy) in seven cases (18.9%) and a Caldwell-Luc procedure (radical antrum operation) in two cases (5.4%). Puncture and irrigation of the maxillary sinus had been performed in five cases (13.5%). Sinoscopy and biopsy was used in one case. All surgical sinus treatments were performed under general anesthesia.

Postoperative medicament treatment

In 14 patients (37.8%) treatment with nasal steroid over a period of one to three months after the surgery had been prescribed, one patient had received systemic steroid therapy and in 17 cases (45.9%) postoperative antibiotic treatment had been prescribed.

Postoperative complications

There were no recorded major postoperative complications. Only minor complications such as bleeding, infection or pain were seen in seven cases (18.9%).

Follow up interview

Thirty patients (81.1%) were interviewed by telephone. The median follow-up time between surgery and telephone interview was 52 months (Range, 8-122 months). We were not able to get in touch with two patients and four patients would not participate, one patient was dead. The results of surgery were considered good if the patient was free of symptoms such as nasal discharge, nasal obstruction, edema and facial pain and

Table 3. The odontogenic sources and the treatment.

	Causes of odontogenic maxillary sinusitis	The odontogenic source	Dental surgery	Sinus surgery
Tooth extraction				
1	Tooth extraction	26	None	Transnasal endoscopic surgery radix relictæ removal from sinus
2	Tooth extraction	26	Amotio radix	Puncture and irrigation of the maxillary sinus
3	Tooth extraction	26	None	Transnasal endoscopic surgery
4	Tooth extraction	26	Rehrmann plastic	Claoue
5	Tooth extraction	16+26	Rehrmann plastic	Claoue
6	Tooth extraction	16	None	Transnasal endoscopic surgery radix relictæ16 from sinus maxillaris
7	Tooth extraction	27	Oroantral fistula closure ad modum Rehrmann	Claoue
8	Tooth extraction	Unknown molar	Treatment by own dentist	Transnasal endoscopic surgery
9	Tooth extraction	Unknown molar	Spontaneous closure of oroantral fistula	Transnasal endoscopic surgery
10	Tooth extraction	17+18	Rehrmann plastic	Claoue
Root canal treatment				
1	Root canal treatment	15	Root canal cement residual removal Rehrmann plastic	Luc Caldwell
2	Root canal treatment	15	Apisectomi and retrograde filling	Transnasal endoscopic surgery
3	Root canal treatment	26	Extraction of displaced root canal filling	Transnasal endoscopic surgery
4	Root canal treatment	26	Extraction Rehrmann plastic	Claoue
5	Root canal treatment	Unknown molar	None	Transnasal endoscopic surgery Dental wax material removal
Periapical dental abscess				
1	Periapical dental abscess	14	Treatment in primary sector	Puncture and irrigation of the maxillary sinus
2	Periapical dental abscess	16	Root canal treatment in primary sector	Transnasal endoscopic surgery
3	Periapical dental abscess	18	Tooth extraction	Puncture and irrigation of the maxillary sinus
4	Periapical dental abscess	26+27	Tooth extraction	Transnasal endoscopic surgery
5	Periapical dental abscess	27	Tooth extraction	Puncture and irrigation of the maxillary sinus
Dens retentus				
1	Dens retentus	18	Amotio dens retentus. Keratocystis removal. Recidiv of keratocystis and new surgery	Puncture and irrigation of the maxillary sinus
2	Dens retentus	18	Amotio dens retentus	Sinuscopy and biopsy (Cystis follicularis)
3	Dens retentus	28	Amotio dens retentus	Luc-Caldwell; Sinus cyst removal
Periodontitis				
1	Periapical periodontitis	16	Tooth extractionRehrmann plastic	Claoue
2	Juvenile periodontitis	26	Tooth extraction	Transnasal endoscopic surgery
Oroantral fistula				
1	Oroantral fistula (Sequalae after orbita fracture in 1982)	26	Rehrmann plastic	Transnasal endoscopic surgery
2	Oroantral fistula (Complication to bilateral sinus lift and autolog tibia bone transplantation)	26	Rehrmann plastic	Transnasal endoscopic surgery
3	Oroantral fistula	27	Rehrmann plastic	Transnasal endoscopic surgery

Continued on next page

	Causes of odontogenic maxillary sinusitis	The odontogenic source	Dental surgery	Sinus surgery
Incorrectly positioned implants				
1	Incorrectly positioned implants	24	Implant removal Rerhmann plastic	Transnasal endoscopic surgery
2	Incorrectly positioned implants	25+26	Implant removal	Transnasal endoscopic surgery
Poor dental status				
1	Poor dental status	24-26	Tooth extraction; Rerhmann plastic	Transnasal endoscopic surgery Sinus cyst removal
2	Poor dental status	25+26	Treatment in primary sector	Transnasal endoscopic surgery
3	Poor dental status	27+28	Tooth extraction	Transnasal endoscopic surgery Drainage
Extrusion of obturation materials into sinus				
1	Extrusion of temporary cement into sinus	15+16	Root canal treatment	Transnasal endoscopic surge obturation material removal
2	Extrusion of dental cast acryl into sinus	16	Dental cast acryl material removal	Transnasal endoscopic surgery
Unknown cause				
1	Unknown cause	16	Amotio dentis	Transnasal endoscopic surgery
2	Unknown cause	25+26	Treatment in primary sector	Transnasal endoscopic surgery

Discussion

maxillary sinusitis from OMFS department.

Diagnostic tools include radiographic examination and in most of the cases in this study, radiographic examination included a combination of orthopantomography and CT in order to plan a safe surgical procedure.

A review has suggested that Cone Beam Volumetric Computed Tomography (CBCT) is indicated in cases of odontogenic maxillary sinusitis not being responsive to therapy⁽¹⁷⁾. Cone Beam CT is a relatively new tool which utilizes approximately 10% of the radiation dose of conventional CT, and is able to image bony detail exquisitely, although soft tissue detail is reduced⁽¹⁸⁾. Cone Beam was not available at our institution in the study period. The majority of patients were therefore examined with orthopantomography and/or CT scanning of paranasal sinus.

Complications to dental treatment were the suspected cause of odontogenic maxillary sinusitis in 51.3% of the patients in this study, while other etiological factors such as periodontitis were less frequent. In other studies, odontogenic infections are considered the most common cause of odontogenic sinusitis⁽¹⁹⁾. This difference in occurrence may possibly relate to a better oral health in Denmark. Improved oral health should imply a decreased risk of dental infection.

However, our study shows a wide range of factors indicating, that even in regions with high oral health care odontogenic sinusitis should still be considered a risk. Even so, these may often be caused by advanced and technically challenging dental procedures in all age groups.

One of the common causes of odontogenic sinusitis is the pre-

sence of an oroantral fistula after tooth extraction. An oroantral fistula is defined as an osteomucosal communication between the oral cavity and either a sinus or the nasal cavity. Treatment of these lesions should be performed in close cooperation between ENT and dental surgeons^(13,20). The treatment of oroantral fistula and maxillary sinusitis of odontogenic origin is surgical. The surgeons in this study used a combination of primary closure ad modum Rerhmann Plastic with or without buccal fat and sinus surgery.

Foreign bodies in the maxillary sinus such as root canal cement,



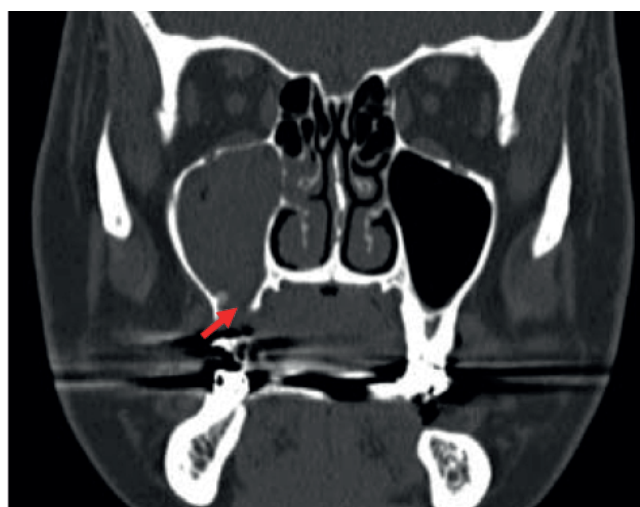

Figure 3. A presurgery CT. The coronal image shows the right maxillary sinus with an oroantral fistula on the inferior wall of the maxillary sinus.

parts of tooth, and parts of bone were the cause of disease in a number of cases. In all these cases removal of the foreign body solved the problem for the patient.

Table 3 shows that the treatment of odontogenic sinusitis involves several different surgical procedures. In this study Claoue was the most common surgical sinus treatment of oroantral fistula. Transnasal endoscopic surgery was also used in treatment of oroantral fistula. Transnasal endoscopic surgery is a safe technique with a lower risk of complications⁽¹³⁾. The Claoue procedure has now in the majority of cases been replaced by endoscopic opening of the maxillary sinus because of less traumatic approach and lower rate of complications and better preservation of antral lining.

Endoscopic opening of the maxillary sinus has gained popularity against Caldwell Luc procedure in treatment of odontogenic maxillary sinusitis, and is the first choice for treating chronic sinusitis. In very rare cases Caldwell Luc procedure could be considered to access disease of anterior maxillary sinus wall. No major complications such as orbital hematoma, visual disturbance and cerebrospinal fluid leak or trigeminal neuralgia were observed during or after the sinus surgery in this study. The follow up interview indicated good results of surgical treatment of the odontogenic maxillary sinusitis and no major early or long term complications.

Conclusion

Characteristic for odontogenic maxillary sinusitis is persistence of symptoms for a long period, and a rather long diagnostic delay before diagnosis was made. Odontogenic origin of infection must be suspected in sinusitis patients who are resistant to standard medical or surgical treatment as well as in those who have a history of dental problems or dental or oral surgical treatment.

The percentage of patients requiring surgery for a (unilateral) odontogenic maxillary sinusitis disease in Odense University Hospital setting (tertiary center) was 4.7% of the total surgical population undergoing surgery involving the maxillary sinus (788 patients).

Iatrogenic causes, which include dental extractions, were the most common etiologic factors related to the development of odontogenic maxillary sinusitis in this study. Complications to dental treatment were responsible for a majority (51.3%) of the cases of odontogenic sinusitis.

In this study the non-surgical treated population is not reviewed, and we cannot conclude from this study alone that management of maxillary sinus disease of odontogenic origin requires surgical drainage/sinus surgery.

We can conclude that the management of maxillary sinus disease of odontogenic origin in Odense University Hospital setting may require surgical drainage/sinus surgery, and treatment to remove the offending dental etiology.

Acknowledgement

Thanks to the patients who participated in the telephone interview.

Authorship contribution

Concept and design, Analysis and interpretation of data: BBP; Drafting manuscript or revision: All authors; All authors gave final approval of the version to be published.

Conflict of interest

The authors declare that they have no conflict of interest.

References

1. Fokkens WJ, Lund VJ, Mullol J, et al. European position paper on rhinosinusitis and nasal polyps 2012. A summary for otorhinolaryngologists. *Rhinology*. 2012 Mar;50(1):1-12.
2. Prokopakis EP, et al. SCUAD and chronic rhinosinusitis. Reinforcing hypothesis driven research in difficult cases. *Rhinology*. 2014 Mar;52(1):3-8.
3. Lee JY, Byun JY, Shim SS, Lee SW. Outcomes after endoscopic sinus surgery for unilateral versus bilateral chronic rhinosinusitis with nasal polyposis. *Am J Rhinol Allergy*. 2010 May;24(3):83-6.
4. Mehra P, Murad H. Maxillary sinus disease of odontogenic origin. *Otolaryngol Clin North Am*. 2004 Apr;37(2):347-64.
5. Simuntis R, Ricardas K, Vaitkus S. Odontogenic maxillary sinusitis: A review. *Stomatologija, Baltic Dental and Maxillofacial Journal*. 2014;16:39-43.
6. Akhlaghi F, Esmaeelinejad M, Safai P. Etiologies and Treatments of Odontogenic Maxillary Sinusitis: A Systematic Review. *Iran Red Crescent Med J*. 2015 Dec;17(12):e25536.
7. Taschieri S, Torretta S, Corbella S, Del Fabbro M, Francetti L, Lolato A, Capaccio P. Pathophysiology of sinusitis of odontogenic origin. *J Investigative Clin Dent*. 2015 July;8:e12202.
8. Patel N, Ferguson B. Odontogenic sinusitis: an ancient but underappreciated cause of maxillary sinusitis. *Curr Opin Otolaryngol Head Neck Surg*. 2012 Febr;20:24-28.
9. Hauman CHJ, Chandler NP, Tong DC. Endodontic implications of the maxillary sinus. *International Endodontics J*. 2002 Oct;35:127-141.
10. Hellings PW, et al. EUFOREA Rhinology Research Forum 2016: report of the brainstorming sessions on needs and priorities in rhinitis and rhinosinusitis. *Rhinology*. 2017 Sep 1;55(3):202-210.
11. Brook I. Sinusitis of odontogenic origin. *Otolaryngol Head Neck Surg*. 2006;135:349-355.
12. Ugincius P, Kubilius R, Gervickas A, Vaitkus S. Chronic odontogenic maxillary sinusitis. *Stomatologija*, 2006 8:44-8.
13. Hajjioannou J, Koudounarakis E, Alexopoulos K, Kotsani A, Kymizakis DE. Maxillary sinusitis of dental origin due to oroantral fistula, treated by endoscopic sinus surgery and primary fistula closure. *J Laryngol Otol*. 2010 Sep;124(9):986-9.
14. Albu S, Baciut M. Failures in endoscopic surgery of the maxillary sinus. *Otolaryngol Head Neck Surg* 2010 February;142 (2) 196-201
15. Christensen LB, Twetman S, Sundby A. Oral health in children and adolescents with

- different socio-cultural and socio-economic backgrounds. *Acta Odontol Scand.* 2010 Jan;68(1):34-42.
16. <http://www.expatsindenmark.com/infocentre/forexpats/Pages/HealthCare.aspx>
 17. Shahbazian M, Jacobs R. Diagnostic value of 2D and 3D imaging in odontogenic maxillary sinusitis: a review of literature. *J Oral Rehabil.* 2012 Apr;39(4):294-300.
 18. Schulze D, Heiland M, Thurmman H. Radiation exposure during midfacial imaging using 4 and 16 slice computed tomography, cone beam computed tomography systems and conventional radiography. *Dentomaxillofac Radiol.* 2004;33:83-6.
 19. Legert KG, Zimmerman M, Stierna P. Sinusitis of odontogenic origin: pathophysiological implications of early treatment. *Acta Otolaryngol.* 2004 Aug;124(6):655-63.
 20. Mehra P, Jeong D. Maxillary sinusitis of odontogenic origin. *Curr Allergy Asthma Rep.* 2009 May;9(3):238-43.

Bahareh Bakhshaie Philipsen
Otorhinolaryngology
Head and Neck surgery
Odense University Hospital
Sdr. Boulevard 29
5000 Odense C
Denmark

Tel: +45 31329298
Fax: +45 66192615
E-mail: Bahareh.bakhshaie.philipsen@rsyd.dk