Assessing the efficacy of aspiration and ethanol injection in recurrent endometrioma before IVF cycle: A randomized clinical trial

Abass Aflatoonian¹ M.D., Elham Rahmani² M.D., Mozhgan Rahsepar¹ M.D.

1 Research and Clinical Center for Infertility, Shahid Sadoughi University of Medical Sciences, Yazd, Iran.

2 Department of Obstetrics and Gynecology, Bushehr University of Medical Sciences, Bushehr, Iran.

Corresponding Author:

Elham Rahmani, Department of Obstetrics and Gynecology, Bushehr University of Medical Sciences, Bushehr, Iran. **Email:** rahmani@bpums.ac.ir **Tel/Fax:** (+98) 7712520657

Received: 11 March 2012 Revised: 28 July 2012 Accepted: 26 September 2012

Abstract

Iran J Reprod Med Vol. 11. No. 3. pp: 179-184, March 2013

Background: Endometriosis is a common hormone-dependent gynecologic disease with a high recurrence. Laparotomy or laparoscopy is the standard surgery for the large endometrioma. Also, sclerotherapy is basically used to treat different diseases one of which is endometrioma.

Objective: The study was designed to assess the value of transvaginal ultrasound-guided ethanol sclerotherapy in patients with a recurrent endometrioma.

Materials and Methods: In a randomized clinical trial, an interventional group of 20 patients underwent transvaginal ethanol sclerotherapy for recurrent ovarian endometrioma. The patients were followed up first after one and two weeks and then after one, two, and three months. If the patients had no endometrioma, they were treated with in vitro fertilization (IVF) (standard long protocol). A control group of 20 patients with endometrioma were enrolled for an IVF protocol. They had no treatment by ethanol sclerotherapy. IVF parameters, pregnancy rates, and implantation rates were compared in both groups.

Results: The demographic data showed no difference between the two groups. The initial mean endometria size was 41.45 ± 15.9 cm, the recurrence rate after 6 months was 4 (20%), FSH before and after sclerotherapy was 6.97 ± 2.25 IU/L and 6.78 ± 1.88 IU/L (p=0.343). The clinical pregnancy rate was 6 (33.3%) vs. 3 (15%), (p=0.616). The fertilization rate emerged 63.06% in study group vs. 60.38%, (p=0.57). The implantation rate turned out 12.9% in study group vs. 7.5%, (p=0.52). None of these results were significant. However, the data pointed to a better trend toward the ethanol sclerotherapy group.

Conclusion: Ethanol sclerotherapy could be an effective strategy for the treatment of recurrent endometrioma especially before IVF.

Key words: Endometrioma, Ethanol sclerotherapy, Fertilization In-vitro. Registration ID in IRCT: IRCT201108024339N4

Introduction

ndometriosis is a general estrogenneedy disorder with a significant recurrence rate (1). Several medical methods are available to treat endometriosis. The current evidence is insufficient to support the superiority of one treatment over another (2). However, medicinal treatment has proved to be of less benefit than surgical treatment for infertile women. On the other hand, ovarian surgery may reduce ovarian reserves in women with an advanced disease (3).

The surgical removal of endometrioma may cause not only the removal of healthy ovarian tissue but also surgery-related local inflammation or vascular compromise, which may have a harmful effect on the residual primordial follicle pool. Actually, the bilateral removal of endometrioma by laparoscopy caused a premature ovarian failure at a 2.4% risk (Busacca et al 2006). Reportedly, this is one of the reasons why sclerotherapy is another option beside laparotomy or laparoscopy. Researchers have shown that the surgical treatment of endometrioma has no considerable impact on in vitro fertilization (IVF) pregnancy rates and ovarian response after stimulation (4). Juan et al recommend keeping on straight to IVF to decrease time of pregnancy, to diminish surgical complications and to lower the costs. Surgery should be considered only for large cysts or painful disorders which are intractable to medical handlings, or once malignancy cannot consistently be excluded (5). One of the other treatments for endometrioma is ultrasoundguided aspiration. After a simple aspiration, the recurrence rate has been up to 100%; however, repeated aspiration of endometrioma is another suggestion (6).

Studies have reported that a combination of aspiration and sclerosing agent could be effective at reducing the recurrence rate (7-10) on the other hand, Kafali *et al* studied high recurrence rate in cyst with a bloody aspirate and high CA125 levels in cyst fluid (11). It seems that the precision of transvaginal ultra sonography is acceptable for discovering the type of ovarian cysts without any fright from malignancy or complication (12).

Another application of sclerotherapy is for simple cysts that are painful or liable to torsion. Such patients, who are at a low risk of malignancy, are relieved with sclerotherapy while avoiding surgery (13). Moreover, the aspiration of basal cysts does not improve ART outcome when E_2 levels are suppressed (14). Ethanol retention in chocolate cysts guided by ultrasound is a therapeutic approach with a high cure rate. Some researchers have pointed out that ethanol is left for five to ten minutes. Also, some others have reported that effective sclerotherapy occurs, when ethanol is retained in the endometrioma (8, 9, 15-19).

In this study, we comparatively investigated the IVF outcome in the recurrent endometrioma with and without ethanol sclerotherapy and the recurrence rate after alcohol treatment.

Materials and methods

In a prospective randomized clinical trial (figure 1), 40 patients participated between March 2011 and February 2012 after they provided a written informed consent. This study was approved by the Committee of Ethics of Yazd Research and Clinical Center for infertility affiliated to Shahid Sadoughi University of Medical Sciences. Randomization was done, besides using computerized randomization, by opening sealed envelopes.

The inclusion criteria were FSH<10, 20<age<39 years, past history of operation on endometrioma which recurrent unilateral endometrioma was occurred again and recurrent endometrioma more than 30 mm. The exclusion criteria were liver or kidney or

heart diseases and sever male factor infertility. The diagnosis of endometrioma was based on sonography and the result of previous laparotomy/laparoscopy.

Twenty patients. assigned as the interventional group, received transvaginal sclerotherapy for ovarian endometrioma. In the operation room, the patients received pentazocin (Ampulla, 30 mg/ml, Tolidaru, Iran) and pethedine (Ampulla, 50 mg/ml, Kaspian, Iran) as analgesic agents. Cefixim 400 mg/day was started as a prophylactic antibiotic before and after sclerotherapy for one week. A needle (three-way needle, Wallace, UK) was introduced into the endometrioma and aspiration was done under sonography guidance (Honda 4000, Japan).

The endometrioma was irrigated with a sterile normal saline till the fluid was clear in color. The endometrioma was filled with 98% ethanol for 10 minute and at the end ethanol was aspirated. The volume of ethanol was calculated 80% of the aspirated endometrioma fluid .Then fluid was sent for a cytological test for all the patients. Then the patients were followed up after one week, one, two, and three months.

After three months, if the patients had no complication or endometrioma, along IVF protocol was started. The IVF protocol was started for the control group without sclerotherapy. All the patients underwent pituitary desensitization (FSH ≤5 IU/ml, LH ≤5 IU/ml, Estradiol ≤50 pg/ml, and progestrone≤1ng/ml) with suprefact (Buserelin acetate. Aventis Pharma Deutschland. Germany) at a dose of 0.5µg/day initiated in the mid luteal phase. It continued after menstruation at a dose of 0.25µg/day until the day of U-HCG administration.

Gonal-F (Gonal-F, Serono, Italy) was initiated from the second day of menses according to the patient's age and antral follicular count. Then, the dose of Gonal-F was adjusted for follicular monitoring by sonography and estradiol. First, sonography was done on the seventh day of menstruation and repeated as needed .When the follicular size reached 18-20 mm, HCG (pregnyl, Daropakhsh, Iran)10000 IU was administered. After 34-36 hours, a transvaginal ultrasoundguided ovum pick-up was performed.

Two fresh embryo transfers were performed on the third day after ICSI with a Labotect catheter (Labotect, Gotting,

Germany). The luteal phase was supported by Cyclogest (Actavis, Barnstaple, EX32 8NS, UK) vaginally 400 mg/ two times per day. It was started on the day after the oocyte retrieval. Serum BhCG was checked 14 days after the embryo transfer. If the patient was pregnant; Cyclogest was continued till the tenth week of gestation. Clinical pregnancy was confirmed by transvaginal sonography with at least one gestational sac in the uterine Recurrence would be anticipated cavitv. if during 6 months there was any reappearance of endometrioma according to vaginal ultrasonography in non-pregnant patients. Finaly, IVF parameters, fertilization rates and implantation rates were compared in the two groups.

Statistical analysis

Statistical analysis was performed with a SPSS software (version 16).The significance of differences was statistically checked by t-test, paired t-test, Mann-Witney and χ^2 -test. P<0.05 was considered statistically significant.

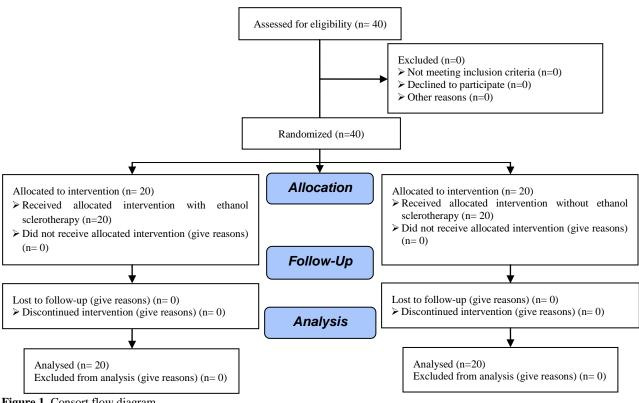

Figure 1. Consort flow diagram.

Results

Forty patients who met the inclusion criteria of the study were randomly divided into two groups. The size of the endometrioma was 41.45±15.9 (cm). Malignant cells were not seen in the pathology report of aspirated endometrial fluid. No complication occurred in any patient. The endometrioma recurred in 4 (20%) patients after 6-months post sclerotherapy.

No difference was seen between the two groups in terms of mean age, duration of infertility, FSH, LH, TSH and antral follicular count (AFC) (Table I). FSH was checked on the second day before $(6.97\pm2.25 \text{ IU/mI})$ and 3 month after $(6.78\pm1.88 \text{ IU/mI})$ sclerotherapy (p=0.343). The IVF outcome was compared in both groups (Table II).

There were no significant differences with regard to the total dosage of gonadotropin (p=0.866), estradiol on the day of HCG (p=0.874), duration of gonadotropin consumption (p=0.553), total number of follicles (p=0.331), oocytes and embrvos. embryos, number of transferred and Metaphase II oocytes (p=0.476). Good-quality embryos were achieved in 94.4% and 50% of the study group and the control group respectively (p=0.003). Chemical pregnancy, clinical pregnancy fertilization and implantation rate were described in the study and control groups as 6 (33.31%) vs. 4 (20%) p=0.468, 5 (27.8%) vs. 3 (15%) p=0.616, 63.06% vs. 60.38% p=0.57, and 12.91% vs. 7.5% p=0.52 respectively.

Table I. Baseline patient characteristics

	Study group Mean ± SD	Control group Mean ± SD	p-value
Age (years)	29.4 ± 5.76	31 ± 3.89	0.231
Duration of infertility (years)	5.05 ± 2.85	6.5 ± 2.81	0.072
FSH (IU/ml)	6.97 ± 2.25	6.64 ± 2.44	0.565
LH (IU/ml)	5.83 ± 2.18	6.03 ± 2.07	0.862
TSH (mIU/L)	2.53 ± 0.8	2.14 ± 0.64	0.149
Antral follicular count(number)	8.8 ± 1.6	8.25 ± 2.1	0.369

Mann-Witney and t-test, p-value <0.05 significant

Table II. Comparison of IVF outcomes in both groups

	Mean ± SD Study group	Mean ± SD Control group	p-value
Total dose of gonadotropin (IU)	2491.6 ± 662.6	2523.7 ± 499.4	0.866
Estradiol (On the Day of HCG)	1466.6 ± 1367.6	1280 ± 892.8	0.874
Duration of gonadotropin	8.94 ± 1.21	9.65 ± 2.25	0.553
NO. of Follicle	10.5 ± 3.88	9.4 ± 3.39	0.331
NO. of total oocyte	7.83 ± 2.22	7.55 ± 4.77	0.393
NO. of total embryo	4.72 ± 2.76	3.8 ± 2.56	0.319
NO. of embryo transfer	2.17 ± 0.7	2.35 ± 0.67	0.331
NO. of Metaphase II oocyte	6.11 ± 2.34	5.45 ± 3.18	0.476

NO= Number, Mann-Witney and t-test, p-value <0.05 significant, HCG=Human Chorionic Gonadotropin.

Table III. Comparison of pregnancy results in both groups

	Study group No (%)	Control group No (%)	p-value
Chemical pregnancy	6 (33.3%)	4 (20%)	0.468
Clinical pregnancy	5 (27.8%)	3 (15%)	0.616
Fertilization rate	63.06%	60.38%	0.57
BMI (kg/m ²)	25.00±3.2	24.30±3.6	0.557

NO=Number, Mann-Witney and t-test, p-value <0.05 significant

Discussion

We found that ethanol sclerotherapy is a safe and alternative modality in the treatment of recurrent endometrioma. Ikuta et al used ethanol for 5 minutes and aspirated it all. The recurrence rate was 11.1% (16). Yazbeck et al left ethanol for 10 minutes, and the recurrence rate was 12.9% at a mean time of 10 months sclerotherapy. after In addition thev demonstrated that the number of mature oocytes was higher in the ethanol group (9). Similarly, Salem et al reported ethanol sclerotherapy may improve IVF outcome (19). Hsieh et al mentioned the retention of ethanol in the endometrioma was more effective than

the removal of alcohol. Hsieh reported the recurrence rate was 13.3% in retention of ethanol versus 32.1% when ethanol was removed during one year (8).

Zhu *et al* reported that the monthly repetition of aspiration could decrease the recurrence rate from 91.5% to 27.9% after two years (6). In our study, ethanol was left for ten minutes and the recurrence rate was 20% in 6 months, as in some other studies. Although there was no significant difference between the IVF outcomes of the two groups, some good results were achieved in favor of the ethanol group. It appears that the presence of bilateral endometrioma during IVF treatment is not associated with reduced embryo quality (20). Koike *et al* observed that the number of good-quality embryos was higher in the ethanol group(17).

Also, we had significantly good-quality embryos in our study group. But Okagaki et al reported unusual adhesion in four patients who had experienced ethanol sclerotherapy which might have been reasoned by the leakage of endometrioma or ethanol (21). The epithelial cells lining the cyst walls play a critical function. When ethanol contacted the cyst walls, the coagulation cascade was activated and inflammatory mediators and fibrosis were produced. It was critical for the adhesion of the cyst walls and for the avoidance of reaccumulation of the endometrioma (13, 22). It has also been reported that ethanol treatment induces dehydration of the surrounding tissues, leading to a loss of function in these tissues (17).

Chang and Hsieh reported a raise in the amount of antral follicles after ethanol sclerotherapy. When endometrioma was in the vicinity of follicles, it could make the oocyte retrieval more complicated and contaminate the follicular fluid with the content of the endometrioma. After sclerotherapy, the negative mechanical pressure of endometrioma was eliminated from the folliculogenic property of the ovary, and a free space was created for the dominant follicles.

Moreover, the ovarian blood supply got better (8, 23, 24). In the endometrium, aromatase P450 is also stated under pathological forms, and local estrogen biosynthesis is considered to be essential to the pathophysiology of a diversity of uterine disorders, including fibroids, endometriosis, and adenomyosis (25). The decreased expression of HOXA10 designate may impaired endometrial receptivity in patients with endometriosis (26, 27).

A probable limit of this study is associated to the period for the follow-up evaluation. It can be guarreled that a 3-6 month period is short for recurrence. too In contrast. endometriosis may progress over time. Therefore a longer follow-up could postpone ovarian stimulation. An attempt for conception as soon as possible after surgery seems advisable since waiting is tantamount to a lower pregnancy rate and a higher rate of recurrence (28). Ethanol sclerotherapy has been a suitable replacement for surgery in some patients, especially before IVF. This result poses a question in mind as how HOXA10 and aromatase P450 will change after doing sclerotherapy. It can be a matter of scrutiny in future clinical trials.

Acknowledgments

The authors wish to thank the staff members of Yazd Research and Clinical Center for Infertility for their kind aid. This study was supported by Shahid Sadoughi University of Medical Sciences.

Conflict of interest

No conflict of interest.

References

- 1. Benaglia L, Somigliana E, Vighi V, Nicolosi AE, lemmello R, Ragni G. Is the dimension of ovarian endometriomas significantly modified by IVF–ICSI cycles? *Reprod Biomed Online* 2009; 18: 401-406.
- 2. Bedaiwy MA. Evidence-based long-term management of endometriosis: Medical therapy and treatment of infertility. *Middle East Fertil Soc J* 2011; 16: 236-239.
- 3. Practice Committee of the American Society for Reproductive Medicine. Endometriosis and infertility. *Fertil Steril* 2006; 86: 156-160.
- Tsoumpou I, Kyrgiou M, Gelbaya TA, Nardo LG. The effect of surgical treatment for endometrioma on in vitro fertilization outcomes: a systematic review and meta-analysis. *Fertil Steril* 2009; 92: 75-87.
- 5. Senapati S, Barnhart K. Managing Endometriosisassociated Infertility. *Clin Obstet Gynecol* 2011; 54: 720-726.
- 6. Zhu W, Tan Z, Fu Z, Li X, Chen X, Zhou Y. Repeat transvaginal ultrasound-guided aspiration of ovarian endometrioma in infertile women with endometriosis. *Am J Obstet Gynecol* 2011; 204: 61. e1-6.
- Kars B, Buyukbayrak EE, Karsidag AYK, Pirimoglu M, Unal O, Turan C. Comparison of success rates of 'transvaginal aspiration and tetracycline sclerotherapy' versus 'only aspiration' in the management of non-neoplastic ovarian cysts. J Obstet Gynaecol Res 2012; 38: 65-69.
- Hsieh CL, Shiau CS, Lo LM, Hsieh TT, Chang MY. Effectiveness of ultrasound-guided aspiration and sclerotherapy with 95% ethanol for treatment of recurrent ovarian endometriomas. *Fertil Steril* 2009; 91: 2709-2713.
- Yazbeck C, Madelenat P, Ayel JP, Jacquesson L, Bontoux LM, Solal P, et al. Ethanol sclerotherapy: a treatment option for ovarian endometriomas before ovarian stimulation. *Reprod Biomed Online* 2009; 19: 121-125.
- 10. André GM, Vilarino FL, Christofolini DM, Bianco B, Barbosa CP. Aspiration and ethanol sclerotherapy to

treat recurrent ovarian endometriomas prior to in vitro fertilization-a pilot study. *Einstein* 2011; 9: 494-498.

- 11. Kafali H, Eser A, Duvan CI, Keskin E, Onaran YA. Recurrence of ovarian cyst after sclerotherapy. *Minerva Ginecol* 2011; 63: 19-24.
- 12. Aflatoonian A, Aflatoonian R, Khashavi Z. Comparison between Transvaginal Sonography and Cytological results for detection of ovarian cysts. *Iran J Reprod Med* 2003; 1: 16-19.
- Kafali H, Yurtseven S, Atmaca F, Ozardali I. Management of non-neoplastic ovarian cysts with sclerotherapy. *Int J Gynaecol Obstet* 2003; 81: 41-45.
- 14. Kumbak B, Kahraman S. Management of prestimulation ovarian cysts during assisted reproductive treatments: impact of aspiration on the outcome. *Arch Gynecol Obstet* 2009; 279: 875-880.
- 15. Wang LL, Dong XQ, Shao XH, Wang SM. Ultrasound-Guided Interventional Therapy for Recurrent Ovarian Chocolate Cysts. *Ultrasound Med Biol* 2011; 37: 1596-1602.
- Ikuta A, Tanaka Y, Mizokami T, Tsutsumi A, Sato M, Tanaka M, et al. Management of transvaginal ultrasound-guided absolute ethanol sclerotherapy for ovarian endometriotic cysts. *J Med Ultrason* 2006; 33: 99-103.
- 17. Koike T, Minakami H, Motoyama M, Ogawa S, Fujiwara H, Sato I. Reproductive performance after ultrasound-guided transvaginal ethanol sclerotherapy for ovarian endometriotic cysts. *Eur J Obstet Gynecol Reprod Biol* 2002; 105: 39-43.
- Noma J, Yoshida N. Efficacy of ethanol sclerotherapy for ovarian endometriomas. Int J Gynecol Obstet 2001; 72: 35-39.
- Salem HA, Soliman AT, Moustafa MZ, Abd Al-Naby EA, Ajlan DM, Alghorab NM. US guided aspiration and 95% ethanol sclerotherapy of ovarian

endometrioma before IVF/ICSI. *Fertil Steril* 2011; 96: S173.

- 20. Reinblatt SL, Ishai L, Shehata F, Son WY, Tulandi T, Almog B. Effects of ovarian endometrioma on embryo quality. *Fertil Steril* 2011; 95: 2700-2702.
- Okagaki R, Osuga Y, Momoeda M, Tsutsumi O, Taketani Y. Laparoscopic findings after ultrasoundguided transvaginal ethanol sclerotherapy for ovarian endometrial cyst. *Hum Reprod* 1999; 14: 270.
- 22. Rodriguez-Panadero F, Antony VB. Pleurodesis: state of the art. *Eur Respir J* 1997; 10: 1648-1654.
- 23. Chang CC, Lee HF, Tsai HD, Lo HY. Sclerotherapy-an adjuvant therapy to endometriosis. *Int J Gynecol Obstet* 1997; 59: 31-34.
- 24. Molloy D, Martin M, Speirs A, Lopata A, Clarke G, McBain J, et al. Performance of patients with a" frozen pelvis" in an in vitro fertilization program. *Fertil Steril* 1987; 47: 450-455.
- 25. Ishihara H, Kitawaki J, Kado N, Koshiba H, Fushiki S, Honjo H. Gonadotropin-releasing hormone agonist and danazol normalize aromatase cytochrome P450 expression in eutopic endometrium from women with endometriosis, adenomyosis, or leiomyomas. *Fertil Steril* 2003; 79: 735-742.
- 26. Wu HH, Wang NM, Lin CY, Tsai HD. Genetic alterations of HOXA10 and their effect on the severity of endometriosis in a Taiwanese population. *Reprod Biomed Online* 2008; 16: 416-424.
- 27. Wei Q, St Clair JB, Fu T, Stratton P, Nieman LK. Reduced expression of biomarkers associated with the implantation window in women with endometriosis. *Fertil Steril* 2009; 91: 1686-1691.
- Somigliana E, Vercellini P, Daguati R, Giambattista E, Benaglia L, Fedele L. Effect of delaying post-operative conception after conservative surgery for endometriosis. *Reprod Biomed Online* 2010; 20: 410-415.