

Syddansk Universitet

## Idiopathic scrotal calcinosis

### A case report

Tareen, Ali; Ibrahim, Rami Mossad

*Published in:*  
International Journal of Surgery Case Reports

*DOI:*  
[10.1016/j.ijscr.2018.02.010](https://doi.org/10.1016/j.ijscr.2018.02.010)

*Publication date:*  
2018

*Document version*  
Publisher's PDF, also known as Version of record

*Document license*  
CC BY-NC-ND

*Citation for pulished version (APA):*  
Tareen, A., & Ibrahim, R. M. (2018). Idiopathic scrotal calcinosis: A case report. International Journal of Surgery Case Reports, 44, 51-53. DOI: 10.1016/j.ijscr.2018.02.010

#### General rights

Copyright and moral rights for the publications made accessible in the public portal are retained by the authors and/or other copyright owners and it is a condition of accessing publications that users recognise and abide by the legal requirements associated with these rights.

- Users may download and print one copy of any publication from the public portal for the purpose of private study or research.
- You may not further distribute the material or use it for any profit-making activity or commercial gain
- You may freely distribute the URL identifying the publication in the public portal ?

#### Take down policy

If you believe that this document breaches copyright please contact us providing details, and we will remove access to the work immediately and investigate your claim.



# Idiopathic scrotal calcinosis – A case report

Ali Tareen<sup>a</sup>, Rami Mossad Ibrahim<sup>b,\*</sup>

<sup>a</sup> Dept. of Dermatology, Odense University Hospital, Odense C, Denmark

<sup>b</sup> Dept. of Plastic surgery, Herlev Hospital, Copenhagen, Denmark

## ARTICLE INFO

### Article history:

Received 16 November 2017

Accepted 10 February 2018

Available online 15 February 2018

### Keywords:

Idiopathic scrotal calcinosis

Case report

Epidermal inclusion cyst

## ABSTRACT

**INTRODUCTION:** Idiopathic scrotal calcinosis is a rare benign condition which presents with asymptomatic multiple nodules on the scrotal skin.

**PRESENTATION OF CASE:** Our patient, a 64-year-old Indian male with Fitzpatrick skin type 4, presented with multiple nodules, which were completely surgically excised with no complications. Histological examination reveals extensive intradermal deposition of calcium surrounded by histiocytes and without cystic structure.

**DISCUSSION:** Numerous theories about the pathogenesis have been proposed and the evidence presented suggests this is a continuum.

**CONCLUSION:** The nature of idiopathic scrotal calcinosis is still unknown and it is up to debate whether the term “idiopathic” is appropriate for the condition.

© 2018 Published by Elsevier Ltd on behalf of IJS Publishing Group Ltd. This is an open access article under the CC BY-NC-ND license (<http://creativecommons.org/licenses/by-nc-nd/4.0/>).

## 1. Introduction

Idiopathic scrotal calcinosis (ISC) is a rare benign condition, characterized by multiple intradermal monomorphic nodules on the scrotum without the presence of any underlying systemic metabolic disease [1–3] e.g. scleroderma and dermatomyositis [4,5]. To the authors knowledge only 86 individual publications of ISC have been described in the PubMed. The condition was first described by Lewinski in 1883 [6].

ISC often presents in the third decade of life. The condition may progress over several years before the patient consults a medical professional [1,3], due to the indolent and painless nature of these tumors on the scrotum.

The typical appearance includes rock-hard white nodules on the scrotal skin. Even though most of the cases are asymptomatic and patients often seek medical advice for cosmetic reasons, some complain with pruritus, soreness and white-chalky exudate from the nodules accompanied with secondary infection of the skin [1,2,7].

Differential diagnoses include epidermal inclusion cysts, steatocystoma, lipoma, angiokeratoma, solitary neurofibroma, genital leiomyoma, scleroderma especially in patients with CREST syndrome (Calcinosis cutis, Raynaud phenomena, Esophageal dysfunction, Sclerodactyly and Teleangiectasia), dermatomyositis especially the juvenile subtype, pilomatricoma and scabies in nodular variant [1,3,8–11].

Epidermal inclusion cysts appear as non-tender, firm dome-shaped skin-colored nodules sometimes with a dilated central pore and surrounding scarring, some authors suggest these can develop

into ICS over time [12]. Steatocystomas in contrast to ICS are characterized by skin-colored soft nodules ranging 1–3 cm in diameter. Fordyce angiokeratomas are often darker than ICS with red to purple, 2–5 mm in diameter papules with surrounding erythema of the scrotal skin. Solitary genital leiomyomas arise from the dartos muscle tissue and appear as single or multiple firm and non-tender pink to red-brown papules, they appear deeper in the tissue than ICS. In particular one should consider CREST as a relevant differential diagnosis because calcinosis cutis is seen in 25–40% [5] of the cases predilected to fingers and pressure points. It presents clinically as rock-hard nodules that may exude white chalky material similar to ICS. In dermatomyositis 30% of the adult cases and 70% [11] of the cases with juvenile dermatomyositis represent with subcutaneous yellow-white nodules, plaques and ulceration. Unlike ICS the typical locations include knees and elbows.

The golden standard for treatment is an elliptical excision of the nodule above dartos fascia, as the nodules are localized within the dermis. Primary closure of the wound is often achievable because of the skin laxity [7,14].

The final diagnosis of ISC is made by excisional biopsy and histopathologic evaluation, which reveals the presence of calcified deposits of varying size in the dermis that may be surrounded by histiocytes and inflammatory giant cell reaction. Partial epithelial lining around the calcified deposits may be visible in some cases. This is a distinctive form of epidermal inclusion cysts because of the epithelial lining [13]. This case is reported in line with the SCARE criteria [14].

## 2. Case

A 64-year-old Indian male with Fitzpatrick skin type 4 was referred to the plastic surgery department from a local dermatol-

\* Corresponding author.

E-mail address: [rami.mossad.ibrahim.01@regionh.dk](mailto:rami.mossad.ibrahim.01@regionh.dk) (R.M. Ibrahim).



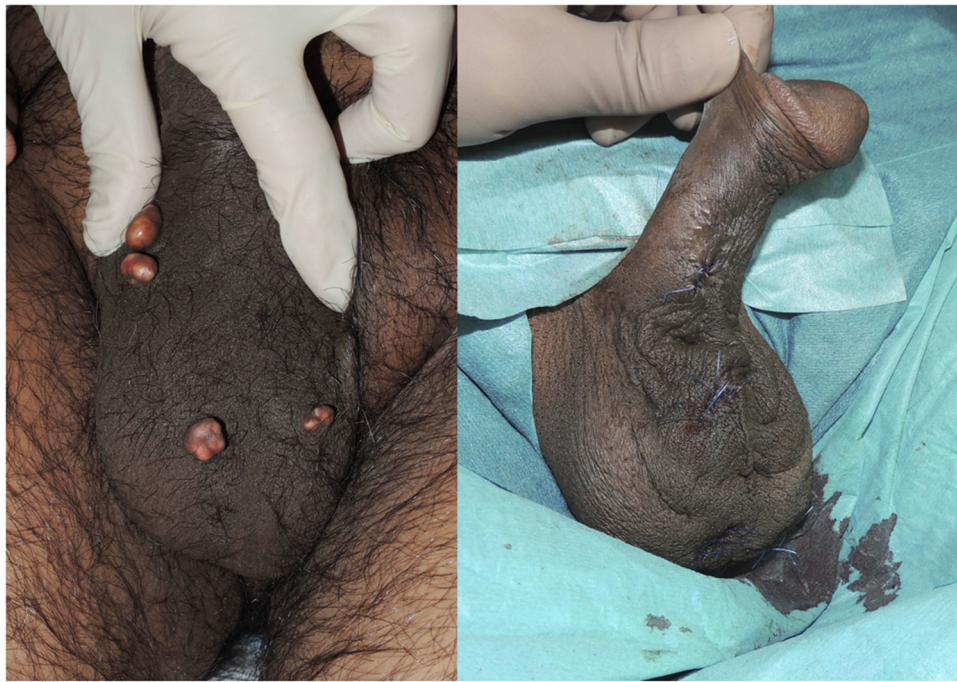

**Fig 1.** Firm flesh-colored nodules within the scrotal dermis before and after surgery.

ogist with 5 scrotal nodules. The lesions had gradually increased in size during the last 2 decades without causing any symptoms or discomfort besides cosmetic reasons. There was no relevant history of previous or actual medical condition. Laboratory examination including serum calcium, phosphorus, thyroid hormone, creatinine, urea, sodium, potassium and alkaline phosphatase levels showed no abnormality.

Physical examination (Fig. 1) revealed 5 prominent flesh/white colored firm and non-tender nodules within the scrotal skin that measured up to 10 mm in diameter. There were no areas of ulceration, discharge or infection. The remaining skin was without any remarks.

Excisional biopsy of 1 nodule was done for microscopic examination. The histopathological evaluation revealed the presence of calcium deposits with periinflammation and without cyst walls representative of the diagnosis ISC (Fig. 2).

The remaining nodules were excised subsequently. The post-operative course was uneventful and there was no observed recurrence after a 6-month follow-up period.

### 3. Discussion

The pathogenesis of ISC remains unclear and numerous theories have been proposed [1]. Controversy concerning the origin of ISC remains, whether the nodules are the result of dystrophic calcification of preexistent epidermal inclusion cysts or if they have emerged de novo without any triggering metabolic condition, infiltration of foreign body material or induced by trauma.

Shapiro et al. [13] proposed the idiopathic nature of the condition after histopathologic evaluation of 14 cases with ISC that demonstrated no cyst wall structure. Other studies have subsequently supported this hypothesis [1,16,17].

In contrast some studies found evidence of epithelial lining. Swinehart et al. [12] examined 3 cases with scrotal epidermoid cysts in varying stages of inflammation appearing concurrently with scrotal calcinosis. Although coincidental calcinosis formation and epidermoid cyst formation could not be excluded, the authors postulated that ISC might represent inflammation associated with

dystrophic calcification, which destroys the cyst walls. Song et al. [18] found cyst wall structure in various stages of inflammation with calcification in 51 nodules from the same case. Shah et al. [2] found cyst walls in 14 out of 20 cases.

Dubey et al. [3] evaluated 100 cases with ISC, in which 53% of the cases revealed inflamed cysts containing calcific material with an intact cyst wall structure and 11% with a partial cyst wall structure.

No cyst wall formation was observed in our case, which is similar to other reported cases. This could be a result of most patients undergoing surgery several years after the initial presentation. Thus only the calcified deposits remained.

The pathogenesis is still controversial and it is up to debate whether the term “idiopathic” is appropriate for the condition.

### Conflicts of interest

None of the authors have any conflict of interests to declare.

### Funding

No funding

### Ethical approval

No ethical approval needed.

### Consent

The patient in the manuscript has signed a written consent.

### Author contributions

*Ali Tareen:* Drafted the first version of the manuscript and critical revision of the manuscript for important intellectual content.

*Rami Mossad Ibrahim:* Critical revision of the manuscript for important intellectual content





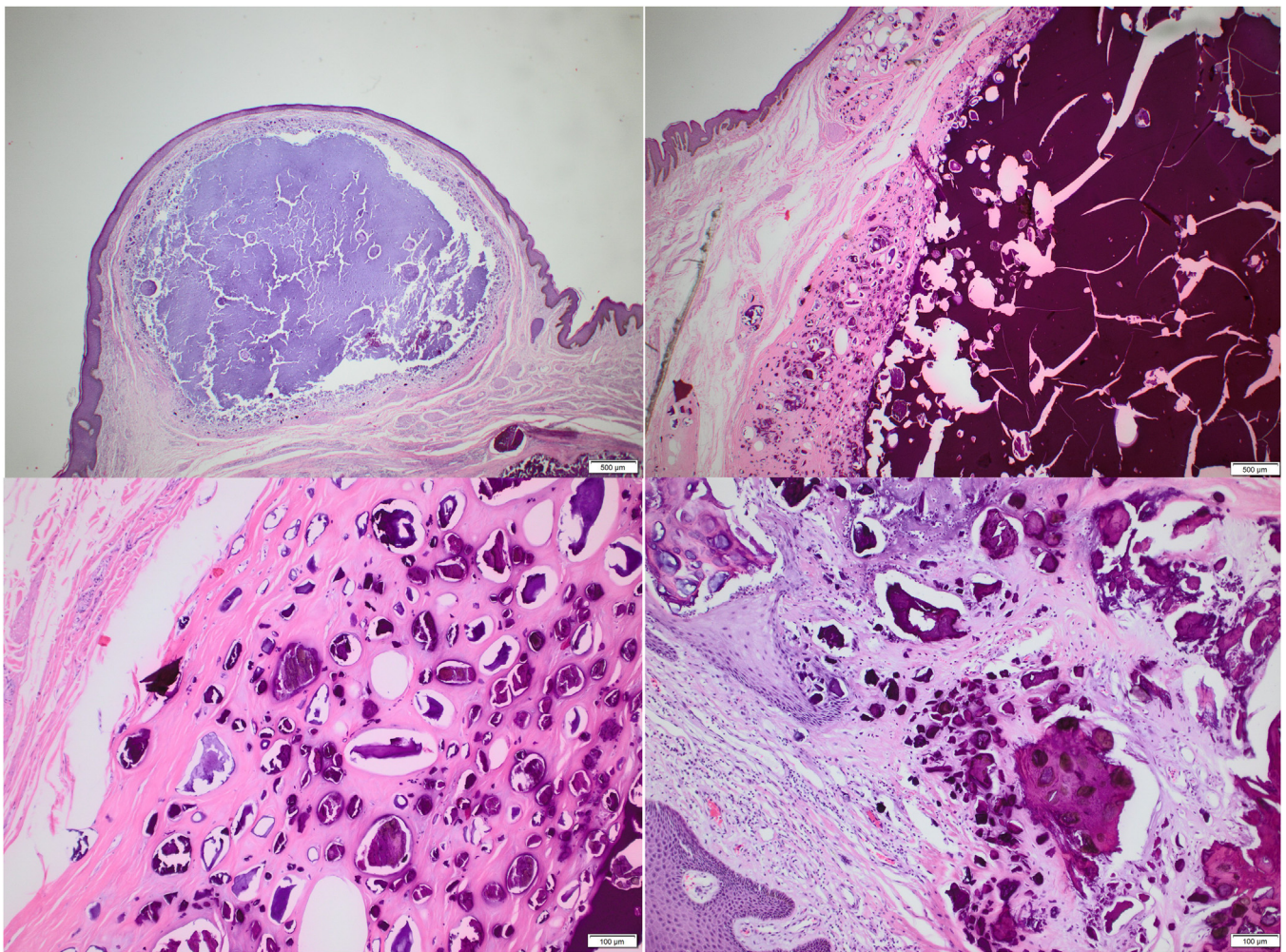

**Fig. 2.** Upper left: Hematoxylin and eosin stain (HE) of complete nodule. Upper right: HE stain revealed numerous amorphous calcified areas within the dermis. Lower left: Close look at calcified deposits. Lower right: Resection shows epidermis, dermis and subcutis. Epidermis shows hyperplastic epithelium with basal hyperpigmentation. In the underlying dermis and subcutis, numerous size variant of calcified deposits. There are no epithelial or melanocytic changes. No evidence of malignancy.

### Guarantor

Ali Tareen

### Acknowledgement

The authors thank Dr. Lene Sjø from Department of Pathology Rigshospitalet for assisting in preparing pathology photos.

### References

- [1] X. Lei, B. Liu, J. Wu, Idiopathic scrotal calcinosis: report of two cases and review of literature, *Int. J. Dermatol.* 51 (2) (2012) 199–203.
- [2] V. Shah, T. Shet, Scrotal calcinosis results from calcification of cysts derived from hair follicles: a series of 20 cases evaluating the spectrum of changes resulting in scrotal calcinosis, *Am. J. Dermatopathol.* 29 (2007) 172–175.
- [3] S. Dubey, R. Sharma, V. Maheshwari, Scrotal calcinosis: idiopathic or dystrophic? *Dermatol. Online J.* 16 (February 15 (2)) (2010) 5.
- [4] Walsh, Fairley, Calcifying disorders of the skin, *J. Am. Acad. Dermatol.* 33 (1995) 693–706.
- [5] Reiter, El-Shabrawi, Leinweber, et al., Calcinosis cutis: part I. Diagnostic pathway, *J. Am. Acad. Dermatol.* 65 (2011) 1–12.
- [6] H.M. Lewinski, Lymphangiome der Haut mit Verkalkem Inhalt, *Arch Pathol Anat.* 91 (1883) 371–374.
- [7] A. Pompeo, W. Molina, G. Pohlman, et al., Idiopathic scrotal calcinosis: a rare entity and a review of the literature, *Can Urol Assoc J.* 7 (5-6) (2013) E439–41.
- [8] R.M. Silver, Clinical aspects of systemic sclerosis (scleroderma), *Ann. Rheum. Dis.* 50 (Suppl 4) (1991) 854–861.
- [9] M.W. Yencha, Head and neck pilomatricoma in the pediatric age group: a retrospective study and literature review, *Int. J. Pediatr. Otorhinolaryngol.* 57 (2) (2001) 123–128.
- [10] Y. Ichiki, T. Akiyama, N. Shimozawa, N. Kondo, Y. Kitajima, An extremely severe case of cutaneous calcinosis with juvenile dermatomyositis, and successful treatment with diltiazem, *Br. J. Dermatol.* 144 (4) (2001) 894–897.
- [11] A.M. Sallum, F.C. Pivato, U. Doria-Filho, N.E. Aikawa, B.L. Liphaut, S.K. Marie, C.A. Silva, Risk factors associated with calcinosis of juvenile dermatomyositis, *J. Pediatr.* 84 (1) (2008) 68–74.
- [12] J.M. Swinehart, L.E. Golitz, Scrotal calcinosis: dystrophic calcification of epidermoid cysts, *Arch. Dermatol.* 118 (1982) 985–988.
- [13] L. Shapiro, N. Platt, V.M. Torres-Rodriguez, Idiopathic calcinosis of the scrotum, *Arch. Dermatol.* 102 (1979) 199–204.
- [14] R.A. Agha, A.J. Fowler, A. Saetta, I. Barai, S. Rajmohan, D.P. Orgill, for the SCARE Group, The SCARE statement: consensus-based surgical case report guidelines, *Int. J. Surg.* (2016).
- [15] S. Wright, H. Navsaria, I.M. Leigh, Idiopathic scrotal calcinosis is idiopathic, *J. Am. Acad. Dermatol.* 24 (1991) 727–730.
- [16] R.N. Saladi, A.N. Persaud, R.G. Phelps, S.R. Cohen, Scrotal calcinosis: is the cause still unknown, *J. Am. Acad. Dermatol.* 51 (2004) S97–101.
- [17] D. Song, K.H. Lee, W.H. Kang, Idiopathic calcinosis of the scrotum: histopathologic observations of fifty-one nodules, *J. Am. Acad. Dermatol.* 19 (1988) 1095–1101.

### Open Access

This article is published Open Access at [sciencedirect.com](https://www.sciencedirect.com). It is distributed under the [IJSCR Supplemental terms and conditions](#), which permits unrestricted non commercial use, distribution, and reproduction in any medium, provided the original authors and source are credited.