

University of Groningen

Echocardiographic features of an atypical presentation of rapidly progressive cardiac amyloidosis

Brugts, Jasper J; Houtgraaf, Jaco; Hazenberg, Bouke P C; Kofflard, Marcel Jm

Published in:
World Journal of Cardiology

DOI:
[10.4330/wjc.v5.i5.154](https://doi.org/10.4330/wjc.v5.i5.154)

IMPORTANT NOTE: You are advised to consult the publisher's version (publisher's PDF) if you wish to cite from it. Please check the document version below.

Document Version
Publisher's PDF, also known as Version of record

Publication date:
2013

[Link to publication in University of Groningen/UMCG research database](#)

Citation for published version (APA):

Brugts, J. J., Houtgraaf, J., Hazenberg, B. P. C., & Kofflard, M. J. (2013). Echocardiographic features of an atypical presentation of rapidly progressive cardiac amyloidosis. *World Journal of Cardiology*, 5(5), 154-156. <https://doi.org/10.4330/wjc.v5.i5.154>

Copyright

Other than for strictly personal use, it is not permitted to download or to forward/distribute the text or part of it without the consent of the author(s) and/or copyright holder(s), unless the work is under an open content license (like Creative Commons).

Take-down policy

If you believe that this document breaches copyright please contact us providing details, and we will remove access to the work immediately and investigate your claim.

Downloaded from the University of Groningen/UMCG research database (Pure): <http://www.rug.nl/research/portal>. For technical reasons the number of authors shown on this cover page is limited to 10 maximum.

Echocardiographic features of an atypical presentation of rapidly progressive cardiac amyloidosis

Jasper J Brugts, Jaco Houtgraaf, Bouke PC Hazenberg, Marcel JM Kofflard

Jasper J Brugts, Jaco Houtgraaf, Marcel JM Kofflard, Department of Cardiology, Albert Schweitzer hospital, 3300 AK Dordrecht, The Netherlands

Bouke PC Hazenberg, Department of Cardiology, University Medical Center Groningen, 9700 RB Groningen, The Netherlands

Author contributions: Brugts JJ prepared the manuscript; Houtgraaf J contributed to preparation of the manuscript, case findings and data collection; Hazenberg BPC drafted the manuscript; Kofflard MJM contributed to revision of the manuscript, case findings and data collection.

Correspondence to: Jasper J Brugts, MD, PhD, MSc, Department of Cardiology, Albert Schweitzer hospital, Albert Schweitzerplaats 50, 3300 AK Dordrecht,

The Netherlands. j.brugts@erasmusmc.nl

Telephone: +31107043938 Fax: +31108003938

Received: June 9, 2012 Revised: October 13, 2012

Accepted: January 31, 2013

Published online: May 26, 2013

Brugts JJ, Houtgraaf J, Hazenberg BPC, Kofflard MJM. Echocardiographic features of an atypical presentation of rapidly progressive cardiac amyloidosis. *World J Cardiol* 2013; 5(5): 154-156 Available from: URL: <http://www.wjgnet.com/1949-8462/full/v5/i5/154.htm> DOI: <http://dx.doi.org/10.4330/wjc.v5.i5.154>

INTRODUCTION

Amyloidosis is a disease that is characterised by the extracellular deposition of proteinaceous material (amyloid). A distinction has to be made between the (rare) AM-amyloidosis and the more common AL-amyloidosis on which this report will focus.

CASE REPORT

A 66-year old man was referred to our outpatient clinic for a second opinion because of slowly increasing shortness of breath on exertion, fatigue and reduced exercise tolerance over the previous year. His medical history included a non-ST segment elevation myocardial infarction with preserved left ventricular (LV) function and mild chronic obstructive pulmonary disease. Family history did not reveal any cardiovascular diseases or sudden cardiac death. On physical examination, blood pressure was 130/80 mmHg, a third heart sound was detected but there were no signs of heart failure. Electrocardiography showed microvoltages in the limb leads, a first degree atrio-ventricular block and Q-waves in the anterior and inferior wall leads. Laboratory tests revealed a ferriprive anaemia Hb 6.6; normal (N) = 8.5-11.0 mmol/L), elevated creatinine (150 μ mol/L, N < 100 μ mol/L), γ -glutamyltransferase (292 U/L, N < 35 E/L) and alkaline phosphatase (200 U/L, N < 120 E/L). Previous echocardiography 8 years before presentation demonstrated preserved LV function with ejection fraction (EF) of 64%, concentric LV hypertrophy with a width of the interventricular septum (IVS) and LV poste-

Abstract

We present the case of a 66 year old male who presented with dyspnea and reduced exercise tolerance. Echocardiography demonstrated impaired left ventricular (LV) function and restrictive diastolic function with pronounced concentric left ventricular hypertrophy (LVH) without a history of hypertension and no aortic valve stenosis. Differential diagnostics of concentric LVH are discussed in detail. In the current case, cardiac amyloidosis (AL) amyloidosis was diagnosed and confirmed by serum amyloid P (SAP) scintigraphy and abdominal fat aspiration biopsy. This case shows the rapid decline in clinical condition with progression of cardiac involvement of AL. As discussed in detail, cardiac involvement in AL-amyloidosis generally denotes a poor prognosis, regardless of the method of treatment.

© 2013 Baishideng. All rights reserved.

Key words: Amyloidosis; Cardiac involvement; Echocardiography; Treatment; Prognosis

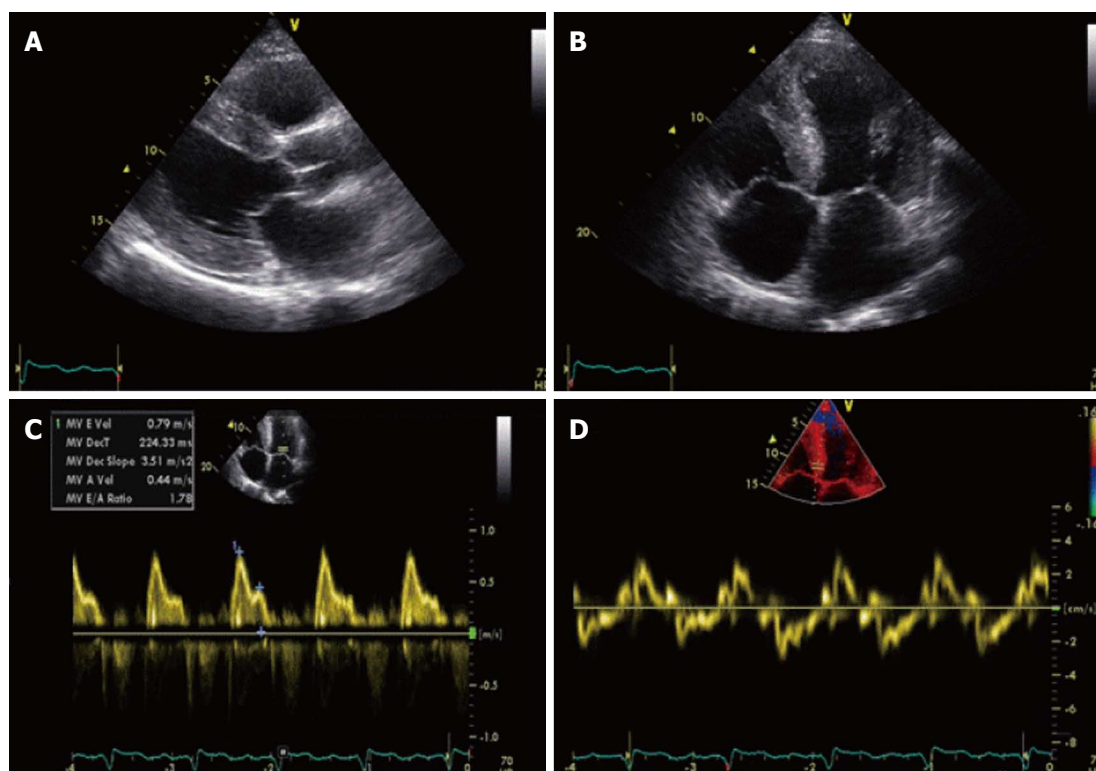

Figure 1 Transthoracic echocardiography images. A: Parasternal long axis view diastolic still frame demonstrating thickened myocardium with sparkling of the septum. IVSd 19 mm, LPWd 19 mm; B: Apical four chamber view end diastolic still frame demonstrating thickened myocardium and normal appearance of heart valves; C: PW Doppler measurement of MV inflow. MV E/A ratio 1.8; E-vel 0.80; A-vel 0.57; IVRT 77 ms; dt 224 ms; D: Tissue Doppler Imaging with PW Doppler measurement on medial annulus of MV with E' 3 cm/s E/E' ratio 26.2 confirming the diastolic dysfunction. S' 3.5 cm/s associated with impaired left ventricular function.

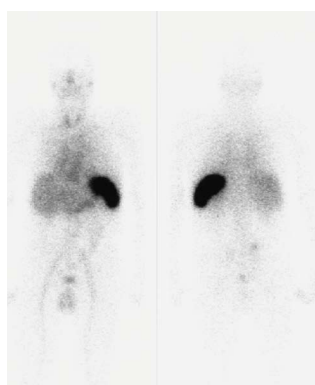

Figure 2 Serum amyloid P scintigraphy 24 h after intravenous injection of ^{123}I -serum amyloid P. Serum amyloid P (SAP) scintigraphy 24 h after intravenous injection of ^{123}I -SAP. Total body uptake from the side (left image) and back (right image). Normal blood pool activity is present in organs such as liver, heart, and kidneys. Intense uptake is present in the spleen.

rior wall of 18 and 12 mm, respectively. Diastolic function was normal (E/A ratio 0.80; E-vel 0.49 m/s; A-vel 0.61 m/s) with a normal right ventricular systolic pressure (RVSP). Subsequent echocardiograms demonstrated a progressive decline in EF, progressive diastolic dysfunction to grade II and pronounced concentric LV hypertrophy (LVH) without sparkling. During follow-up the patient remained asymptomatic until the year before his appearance at our centre. At presentation, echocardiography showed a

moderately impaired LV function (EF 34%) with a sparkling IVS of 19 mm diameter. Diastolic dysfunction had worsened to grade III with E/A ratio of 1.8 [E-vel 0.80 A-vel 0.57; S' 3.5 cm/s ($N > 5$ cm/s); E/E' ratio 26.2 ($N < 15$)] with an increased RVSP of 41 mmHg with moderate tricuspid insufficiency (Figure 1). Values of S' and E/E' reflected the poor systolic function and raised filling pressures in our patient. The decline in ejection fraction and pronounced concentric LVH without a history of hypertension or aortic valve stenosis on echocardiography with new complaints of exertional dyspnea were reasons for further investigation to rule out or demonstrate other causes of concentric LVH such as amyloidosis, Fabry's disease *etc.*^[1,2]. Blood tests showed no para-proteinemia, but free light chains were found in urine (0.06 g/L) and serum samples. Based on the latter finding AL-amyloidosis was suspected^[1,2]. This diagnosis was confirmed by serum amyloid P (SAP) scintigraphy (Figure 2) and abdominal fat aspiration biopsy (Figure 3). Bone biopsy revealed mild clonal plasma cell dyscrasia with excess of light chains and total plasma cells of 5%. Cardiac magnetic resonance imaging (CMR) confirmed cardiac involvement with areas of fibrosis in the inferolateral wall^[1,2]. Upon diagnosis, chemotherapy with Melfalan, Thalidomide and prednisolone was initiated according to the Palumbo-schedule^[3,4]. Chemotherapy did not have any effect on the clinical condition and nine months after the diagnosis of cardiac amyloidosis, the patient died of heart failure.

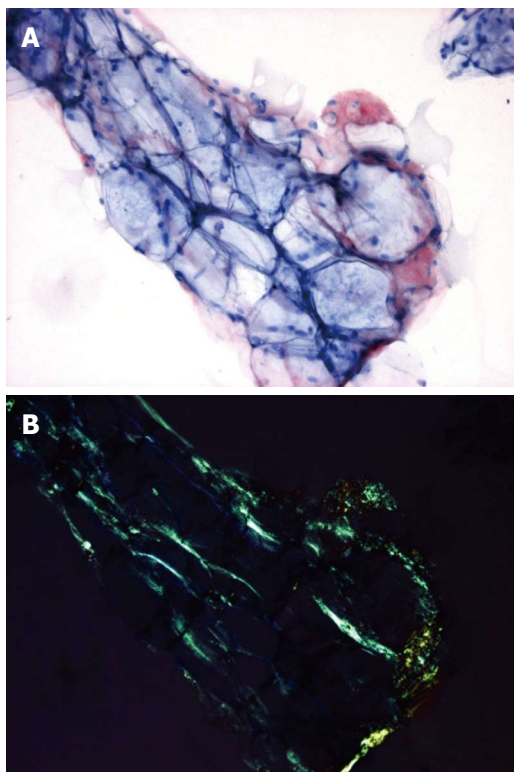

Figure 3 Abdominal subcutaneous fat aspirate of the patient stained with Congo red, magnification x 30. Amyloid score 3+ (10%-60% of the surface is occupied by amyloid). A: When viewed in normal light, amyloid is stained red; B: The same specimen viewed in polarised light: amyloid shows apple-green birefringence.

DISCUSSION

In AL-amyloidosis the amyloid is produced by clonal light chains made by disrupted plasma cells (plasma cell dyscrasia). The extracellular deposition of AL-amyloid can occur in all tissues and organs, but predominates in heart, liver and kidney^[3-5]. Cardiac involvement can vary from being absent to severe and is present in approximately 50% of cases. In half of these cases congestive heart failure (CHF) is the presenting symptom and when CHF is present, median survival is less than six months in untreated patients^[3-5]. When the heart is involved, amyloid infiltration is generalised: ventricular and atrial myocardium, vasculature, conduction system and valves are equally affected. In 95% of patients with cardiac amyloidosis other organs or tissues are also affected, so signs or symptoms of extra-cardiac manifestations should not be ignored^[3-5].

Electrocardiography usually shows low voltages in the limb leads and poor R wave progression in the precordial

leads. Due to amyloid infiltration in the conduction system, several conduction disorders and arrhythmias can occur. Reduced myocardial relaxation is an early echocardiographic finding that usually progresses into restrictive patterns. There may also be left ventricular hypertrophy, granular sparkling, atrial dilation, valvular thickening and pericardial effusion^[3-5].

The diagnosis of systemic amyloidosis can be confirmed by SAP scintigraphy and Congo red staining of abdominal fat aspiration biopsy^[3-5]. Immunohistochemical staining determines the kind of protein from which the amyloid originates. When abdominal fat aspiration biopsy does not result in diagnosis, endomyocardial biopsy should be considered. The latter has a sensitivity of near 100%. Plasma cell dyscrasia in a bone marrow biopsy and free lambda or kappa (less common) light chains in serum and/or urine samples then confirm the diagnosis AL-amyloidosis^[3-5].

This case shows the rapid decline in clinical condition with the progression of cardiac involvement in AL-amyloidosis^[5]. Regardless of the method of treatment, cardiac involvement in AL-amyloidosis generally denotes a poor prognosis. As in our patient, the median survival rate from the onset of symptoms of congestive heart failure is only 6 mo^[6].

REFERENCES

- 1 **Fernandez AB**, Leitner J, Okolo J, Atalay MK, Goldstein L, Abbott JD. Value of cardiovascular magnetic resonance in suspected cardiac amyloidosis. *J Cardiovasc Med (Hagerstown)* 2012; **13**: 590-592 [PMID: 22306785 DOI: 10.2459/JCM.0b013e3283515bcc]
- 2 **Innelli P**, Galderisi M, Catalano L, Martorelli MC, Olivet M, Pardo M, Rotoli B, de Divitiis O. Detection of increased left ventricular filling pressure by pulsed tissue Doppler in cardiac amyloidosis. *J Cardiovasc Med (Hagerstown)* 2006; **7**: 742-747 [PMID: 17001235 DOI: 10.2459/01.JCM.0000247321.49912.23]
- 3 **Selvanayagam JB**, Hawkins PN, Paul B, Myerson SG, Neubauer S. Evaluation and management of the cardiac amyloidosis. *J Am Coll Cardiol* 2007; **50**: 2101-2110 [PMID: 18036445]
- 4 **Sanchorawala V**. Light-chain (AL) amyloidosis: diagnosis and treatment. *Clin J Am Soc Nephrol* 2006; **1**: 1331-1341 [PMID: 17699366]
- 5 **Grogan M**, Gertz MA, Kyle RA, Tajik AJ. Five or more years of survival in patients with primary systemic amyloidosis and biopsy-proven cardiac involvement. *Am J Cardiol* 2000; **85**: 664-665, A11 [PMID: 11078288]
- 6 **Rahman N**, Toqeer M, Hawley I, Weston-Smith S, Whitehead MW, Rademaker JW, McWilliams E. Primary systemic amyloidosis presenting as idiopathic inflammatory colitis. *BMJ Case Rep* 2011; **2011** [PMID: 22679163 DOI: 10.1136/bcr.08.2011.4596]

P- Reviewer Miyasaka Y

S- Editor Cheng JX **L- Editor** Hughes D **E- Editor** Lu YJ

