

SPECIAL ARTICLE

Left Double-Lumen Tubes: Clinical Experience With 1,170 Patients

Jay B. Brodsky, MD, and Harry J.M. Lemmens, MD, PhD

MODERN DISPOSABLE plastic double-lumen tubes (DLTs) are generally safe and easy to use.^{1,2} However, a misplaced or improperly used DLT can jeopardize any procedure and even injure the patient. This article reviews considerations for the selection and placement of left-sided DLTs based on data collected from a large series of patients undergoing thoracic procedures requiring one-lung ventilation (OLV) at this institution. Although the information presented represents the authors' experience at a single center, others can apply many of the lessons in their own practices.

With the permission of the Human Subjects Committee at Stanford University Medical Center, over an 8-year period from 1993 and 2001, 1,170 consecutive patients undergoing anesthesia for noncardiac, general thoracic surgical procedures were studied. All patients were anesthetized by anesthesia residents under the supervision of one of the authors (JBB).

At the time of operation, patient sex, height, weight, site, and type of surgical procedure were recorded. When the patient's chest radiograph (CXR) was available the width of trachea, and in some patients the width of the left bronchus, were measured. The size of the DLT selected, the depth of placement of the DLT in the bronchus, and the volume of air used to inflate the bronchial cuff were recorded. Data are reported as the mean \pm standard deviation unless indicated otherwise. Relationships between parameters were analyzed using regression analysis.

Any difficulties encountered, complications, or changes in tube position during the procedure were also noted. Data for measured parameters were not complete for some patients.

CHOICE OF (RIGHT VERSUS LEFT) DLT

If the bronchus of the operated (left or right) lung is routinely intubated,^{3,4} a malpositioned tube should be obvious during the procedure because its bronchial cuff will usually obstruct the upper lobe.⁵⁻⁷ During thoracotomy the surgeon can manually help reposition the tube.⁸ Because the intubated lung is intentionally collapsed, a malpositioned tube should not compromise ventilation to the opposite lung. However, a DLT in the operated lung can interfere with airway management or can be displaced by the surgeons, so others recommend routine intubation of the nonoperated lung.^{9,10}

The authors prefer a left DLT for both right- and left-sided procedures. The right bronchus is much shorter than the left bronchus so there is a greater risk of upper-lobe obstruction with a right DLT.^{11,12} Because the right upper-lobe bronchus originates at the carina or even the trachea in as many as 3% of the population,^{13,14} a right DLT may be difficult to safely position in some patients.^{15,16} Before placing a right DLT, the patient's CXR or chest computed tomography (CCT) scan

should be closely examined to identify an early takeoff of the right upper-lobe bronchus.

A left DLT was chosen for 1,166 of the 1,170 patients. The DLT was successfully used for lung separation in 1,145 (98.2%). A left DLT was used in 451 left-sided procedures, 534 right-sided procedures, and 99 procedures involving sequential collapse of both lungs (Table 1).

The only DLT used was the BronchoCath DLT (Mallinckrodt Medical, Inc, St. Louis, MO). During the study 3 versions of the BronchoCath left DLT were commercially available. The original BronchoCath tube was modified in 1994. The major change was elimination of the bevel at the tip of the bronchial lumen.¹⁷ This was done to decrease the chance of obstruction to gas flow from adherence of a beveled tip to the bronchial wall, when the patient was in the lateral position and the DLT was in the bronchus of the nonoperated lung.¹⁸ Other modifications at that time included a tighter curve on the bronchial lumen intended to increase the success rate for entering the left bronchus. The bronchial cuff was also shortened and relocated closer to the distal tip to reduce the chance of left upper-lobe obstruction. In 2000 a beveled tip was reintroduced on the bronchial lumen. Analysis of data from patients intubated with each of the 3 versions of BronchoCath tube found no significant differences in any of the parameters reported in this series. The number of patients before 1994 and after 2000 was too small for statistical comparisons with the majority of patients who were intubated with the second version of the BronchoCath tube between 1994 and 2000.

Despite concerns about potential problems, there was just a single instance of intraoperative tube displacement from surgical manipulation of the left lung during a left-sided procedure with a left DLT.^{9,10} This was immediately recognized because the left lung suddenly became inflated when the bronchial seal was lost. The situation was easily corrected by advancing the tube back into the bronchus.

A left DLT in the left bronchus did not interfere with airway management in any patient. A left DLT was used for 32 of 33 left pneumonectomies. At the time of bronchial resection, both

From the Department of Anesthesia, Stanford University School of Medicine, Stanford, CA.

Address reprint requests to Jay Brodsky, MD, Department of Anesthesia, H-3580, Stanford University Medical Center, Stanford, CA 94305. E-mail: Jbrodsky@stanford.edu

© 2003 Elsevier Inc. All rights reserved.

1053-0770/03/1703-0002\$30.00/0

doi:10.1016/S1053-0770(03)00046-6

Key words: thoracic surgery, double-lumen tubes, endobronchial tubes, one-lung anesthesia

Table 1. Procedures in 1,170 Patients

Rightsided	N	Leftsided	N	Bilateral and Other	N
Pneumonectomy	19	Pneumonectomy	33	Thoracotomy	4
Thoracotomy	327	Thoracotomy	243	Thoracoscopy	26
Thoracoscopy	179	Thoracoscopy	148	Sternotomy	69
Other	9	Other	27	Other	86

cuffs were deflated, and, under the guidance of the surgeon, the tube was withdrawn into the trachea. This maneuver resulted in a momentary loss of lung isolation. As soon as the left bronchus was stapled, the tracheal cuff was reinflated and ventilation resumed to the remaining right lung.

A right DLT is indicated when there is obstruction of the left bronchus or for a surgical procedure involving the proximal left main bronchus.¹⁹ A right BronchoCath DLT was selected for 4 patients in this series when obstruction of the proximal left bronchus prevented the use of a left DLT.

In 18 patients the authors were unable to initially advance a left DLT into the left bronchus despite fiberoptic bronchoscope assistance. The usual reason was anatomic distortion of the airway, which was first noted during bronchoscopy after attempted DLT placement. These patients would have been candidates for intubation with a right DLT had the problem been recognized preoperatively. For many patients undergoing pulmonary resection for primary lung tumors, the surgeon often performs a diagnostic bronchoscopy through an ETT before placing a DLT. Potential problems because of abnormal left bronchial anatomy should be sought at the time of that bronchoscopy.

Preoperative examination of the CXR or CCT scan did not show any potential difficulty for left DLT placement in these 18 patients. Except for patients with gross deviations of the major airways, the preoperative CXR has not been shown to help predict problems with left bronchial intubation.²⁰

In these 18 patients, rather than replace the DLT, the left DLT was intentionally kept in the right bronchus. Elective collapse of the right lung was planned in 15 of these 18 patients. In these patients, for OLV, the bronchial lumen of the left DLT was clamped, and the left lung was ventilated through the tracheal lumen. In 4 of these patients, during right thoracotomy, the tube was withdrawn into the trachea, the surgeon manually compressed the right bronchus, and the tube was advanced into the left main bronchus.⁸

SIZE

It is important to choose an appropriate-size DLT to avoid the complications and expense associated with a tube that is either too large or too small. The authors believe that the largest DLT that will fit the intended bronchus should be used. Smaller tubes are more likely to be advanced too deeply where they can obstruct upper-lobe ventilation or cause even more serious complications.²¹ There is less resistance to gas flow and less intrinsic positive end-expiratory pressure developed during OLV through the wider lumens of larger tubes.²² However, a DLT that is too large can injure the airway.²³

There are 2 considerations related to tube size when selecting a DLT. The main body of the tube must pass through the glottis

and advance down the trachea, and the bronchial component must be able to enter the intended bronchus. Therefore, if left bronchial width (L-BW) is known, a DLT with a bronchial lumen whose outer diameter is slightly smaller can be selected.

L-BW can be directly measured from a CXR²⁴ or from a CCT scan.²⁵⁻²⁷ Spiral CCT scanning is even more accurate but requires time to reconstruct the image and the assistance of a radiologist or technician to do airway measurements.^{26,27}

In adults L-BW is directly proportional to tracheal width (TW). This relationship was 0.69 in men and 0.68 in women at autopsy²⁸ and slightly higher (0.75 men, 0.77 women) using CCT airway reconstructions.²⁹

TW is easily measured on any CXR.³⁰ To estimate L-BW, the authors measure TW at the level of the clavicles and multiply that value by 0.68. This formula was used in 860 patients to help select an appropriate-size left DLT (Fig 1).³¹

A smaller tube than predicted was used in 42 patients. In several the tracheal cuff was torn during intubation and only a

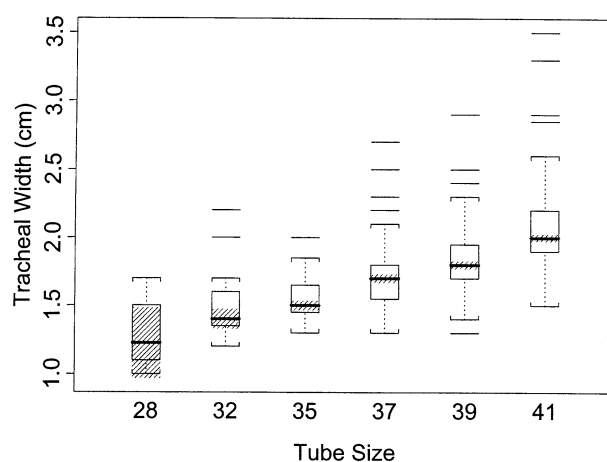

Fig 1. The optimal size left DLT is the largest tube whose bronchial lumen fits the left main bronchus with only a small air leak when its bronchial cuff is not inflated. If LB-W is known, then a left DLT whose bronchial lumen is slightly narrower than the left bronchus can be used. LB-W is directly proportional to tracheal width in adults. Tracheal width was measured from 860 patients' chest radiographs and used as a guide to select a left DLT for each patient. By multiplying measured tracheal width by 0.68, an estimated left bronchial width is obtained. A left BronchoCath DLT was then selected based on estimated LB-W. The horizontal line in the interior of each box is the median tracheal width. The height of the box is the interquartile distance, which is the difference between the third and the first quartile. The whiskers extend to a distance of 1.5 times the interquartile distance. Horizontal lines indicate outliers. Angled hatchings indicate the 95% confidence limits for the median. Non-overlapping confidence limits indicate a significant difference in tracheal width.

smaller tube was available. In others, a small tube was intentionally chosen because of airway pathology (eg, previous tracheostomy and tracheal web).

Estimating L-BW by measuring TW was unsuccessful in selecting an appropriate-size left DLT in 25 of 843 (3.0%) patients. Almost all (23/25 patients) were women with small airways. In 16 of these patients, the next smaller-size DLT was used; in 6 patients a DLT 2 sizes smaller and in 3 patients a DLT 3 sizes smaller than predicted was successfully used.

The left bronchus is reported to be clearly visible and easily measured on fewer than 50% of CXRs.²⁴ The authors examined 155 CXRs and were able to measure L-BW at a point 1.0 cm below the carina in 116 (74.8%). The ratio of directly measured L-BW to directly measured TW was 0.69 ± 0.08 in both men and women, a value almost identical to the one used to estimate L-BW.

If L-BW cannot be directly measured from a CXR or CCT scan, estimated L-BW derived from measuring TW can be used to select an appropriate-size left DLT.³² Like all anatomic relationships, the ratio of L-BW:TW is normally distributed. The authors used the lower 0.68 ratio derived from the autopsy study, rather than the higher value found with 3-dimensional CCT scans because the former will correct for a patient with a smaller-than-average left bronchus.

TRACHEAL INTUBATION

Direct laryngoscopy with a curved laryngoscope blade provides the largest area through which to pass a DLT.³³ Special laryngoscope blades can facilitate tracheal intubation in patients with abnormal anatomy.³⁴

Only 1 patient in this series had a tracheostomy in situ; a 37F DLT was placed through the stoma. Despite concerns that DLTs are "difficult tubes,"³⁵ problems with tracheal intubation were encountered in only 35 (2.6%) of 1,169 patients (Table 2).

Three patients were assessed to have a "difficult" airway preoperatively. After induction of general anesthesia, their tracheas were electively intubated with an FOB in the bronchial lumen of the DLT.³⁶ In 25 other patients the trachea was successfully intubated with a DLT after several attempts at direct laryngoscopy. Four patients were intubated with an ETT. In 2 a tube exchanger was used to change to a DLT. In one a Fogarty catheter was used as a bronchial blocker, and in the other patient the ETT was advanced into the left bronchus for

Table 2. Difficult Tracheal Intubation

Difficult airway	No. of Patients
Multiple attempts by direct laryngoscopy (intubation with left DLT successful)	25
Intubation with an ETT	
Tube exchanger changed to DLT	2
ETT advanced into left bronchus	1
Fogarty embolectomy catheter through ETT	1
Bougie through vocal cords, DLT advanced over bougie	2
Intubated with Univent tube	1
Elective DLT intubation with fiberoptic bronchoscope	3
Failure to intubate; tracheostomy performed	1

Abbreviations: DLT, double-lumen tube; ETT, endotracheal tube.

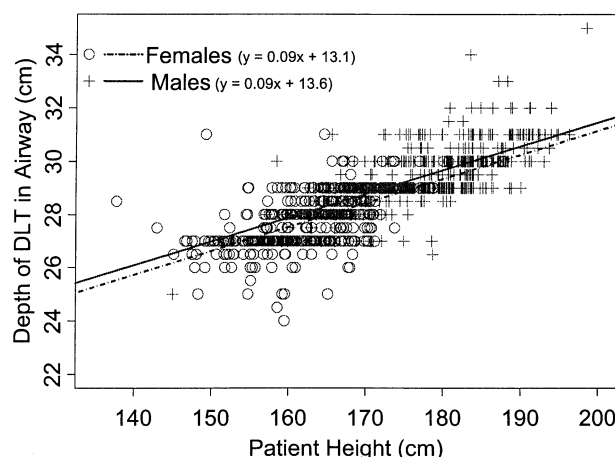

Fig 2. The figure shows the depth of insertion for left DLTs to be in "satisfactory" position in 1,156 patients. In both men and women the depth of insertion of a left DLT is directly proportional to height. The average depth of insertion is 28 to 29 cm for a 170-cm tall patient. For each 10-cm change in height, the tube is advanced or withdrawn approximately 1 cm.

OLV to the left lung. A Univent tube was used in another patient after failure to intubate the airway with a DLT.

The authors were unable to directly intubate 3 patients. In 2 a long bougie was introduced "blindly" through the vocal cords, and a DLT was advanced over it. The airway of only 1 of 1,169 patients could not be intubated. Surgery was considered urgent so a tracheostomy was performed, and a 37F left DLT was placed through the fresh surgical airway.

The cuffs of plastic DLTs are fragile and easily torn by the teeth, usually during a "difficult" laryngoscopy. In 1,169 attempted intubations the bronchial cuff was torn once and the tracheal cuff 11 times (0.9%). If a difficult intubation is anticipated, the tracheal cuff of a DLT can be protected to avoid damage.^{37,38}

DEPTH

Once the tip of the DLT is past the vocal cords, the stylet is removed from the bronchial lumen. The tube is then rotated counter-clockwise and advanced down the airway. The height of each patient is always noted before the induction of anesthesia. The DLT is advanced into the airway to a depth based on the patient's height. In both men and women depth of insertion is directly proportional to height.

The common practice of advancing a DLT until moderate resistance to further passage is encountered^{39,40} can result in a malpositioned tube, especially when a small tube is used.²¹

The authors' experience confirms several previous reports (Fig 2).^{41,42} The average depth of left DLT placement in a 170-cm tall man or woman was 28 to 29 cm, with a change of approximately ± 1.0 cm for each 10-cm change in height.

POSITIONING

DLTs can initially be positioned with one of several techniques using auscultation and clinical signs alone ("blind" placement)⁴³⁻⁴⁷ or with an FOB placed in either the bronchial or

tracheal lumen.⁴⁸⁻⁵⁰ The authors routinely sequentially clamp each lumen and carefully auscultate each lung to position a DLT.⁴³

In 847 of 1,116 (75.9%) patients, the left bronchus was intubated on the first attempt. When the left DLT entered the right bronchus, both cuffs were deflated, and the tube was withdrawn into the trachea. The patient's jaw was turned toward the left shoulder while the right ear was bent to the right shoulder.⁵¹ The tube was then readvanced. This "headturn" maneuver was successful in 208 of the 269 patients (77.4%) in whom it was attempted (Fig 3). The initial attempt to intubate the left bronchus was always with the head and neck in the conventional neutral position. It is possible that by using the "headturn" maneuver from the start the success rate of entrance of the left bronchus might increase.

If the left bronchus could not be intubated after 3 attempts, an FOB was placed down the bronchial lumen and was used to visually guide the DLT into the left bronchus. The authors failed to intubate the left bronchus, even with FOB assistance, in 18 patients.

A recent study claimed 100% success rate (30/30 patients) of left bronchial intubation on the first attempt when the bronchial stylet was retained throughout the entire intubation sequence, compared to a 77% (23/30 patients) success rate when the stylet was removed.⁵² The safety of this practice is a concern, and at least 1 anecdotal case of a left bronchial laceration after intubation with the stylet in place has been reported.⁵³ The authors continue to recommend that the bronchial stylet be removed before advancing a DLT down the trachea.

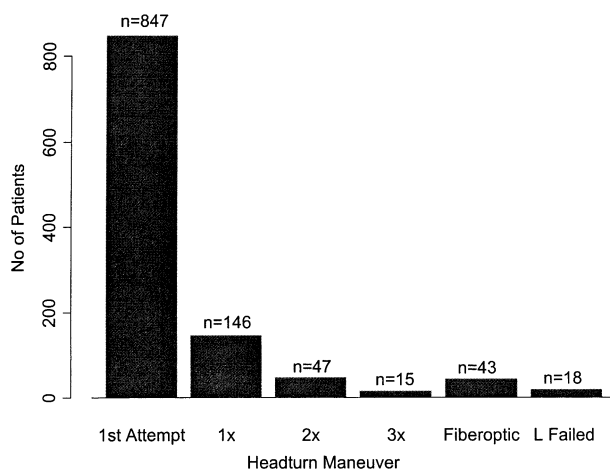

Fig 3. In 847 of 1,116 (75.9%) patients, the left bronchus was intubated directly on the first attempt. When the left DLT inadvertently entered the right bronchus the tube was withdrawn into the trachea. The patient's jaw was turned toward the left shoulder while the right ear was bent to the right shoulder ("headturn" maneuver) and the tube was readvanced. This maneuver enabled successful intubation of the left bronchus in 208 of the 269 patients (77.4%) in whom a right bronchial intubation initially occurred. If the "headturn" maneuver failed after 3 attempts, an FOB was placed down the bronchial lumen and used to visually guide the DLT into the left bronchus. Bronchoscopic assistance was successful in 43 of 61 patients (70.1%) in whom the "headturn" maneuver failed. The authors were unable to intubate the left bronchus in 18 of 1,116 (1.6%) patients.

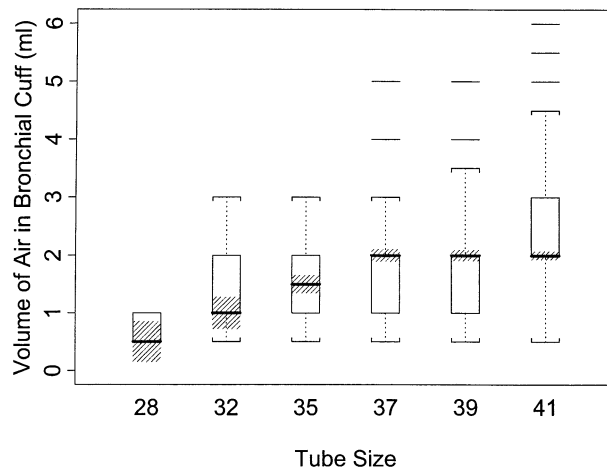

Fig 4. Less than 3 mL of air was needed to inflate the bronchial cuff in 1,037 of 1,145 (90.6%) patients. In 108 patients a larger volume of air was required. Most (88/108 patients) had large airways (average TW = 2.2 cm) and were intubated with a 41F DLT. A larger DLT would have been used had one been available. In only 20 of 643 (3.1%) patients who were intubated with size 28-39F left DLTs (BronchoCath DLT) was more than 3 mL or air necessary in the bronchial cuff to seal the airway. Box plots are coded as described in Fig 1.

Once in the left bronchus, both the bronchial and tracheal cuffs should be slowly inflated with air. The cuffs of plastic DLTs have low-pressure properties⁵⁴ but generate dangerously high pressures when overdistracted.⁵⁵⁻⁵⁷ The volume of air used in the bronchial cuff and the tension of its pilot balloon should be noted. Although cuff pressure can be accurately monitored to a "just-seal" volume,⁵⁸⁻⁶¹ the "feel" of the pilot balloon is relied on. The practice is to inflate the bronchial cuff until its pilot balloon feels tense.

Less than 3 mL of air was needed for most patients (Fig 4). In 108 of 1145 (9.4%) patients, a larger volume was used. Most (88 patients) had large airways (average TW = 2.2 cm) and were intubated with the largest tube (41F) available. In only 20 of 643 (3.1%) patients with smaller DLTs (sizes 28-39F) was >3 mL or air needed in the bronchial cuff.

The bronchial cuff of an appropriate-size left DLT should require 3 mL of air or less. If more air is needed to seal the airway, the cuff is probably (partially) in the trachea and the tube should be advanced further into the bronchus.

CONFIRMATION OF POSITION

The position of a DLT can change at any time.⁶² Correct tube position must always be confirmed before the start of surgery. Auscultation and observation of chest wall movement are used, as well as measure of peak inspiratory pressures during independent ventilation of each lung before turning the patient to the usual lateral position for thoracotomy.

After turning the patient the lungs are again auscultated. Then each lumen is sequentially clamped while ventilating each lung with the same tidal volume. This should produce similar waveforms and peak inspiratory pressures if both lungs have relatively equal volumes and the tube is in satisfactory position.

If there is an unexpected difference in waveform and inspiratory pressures between the 2 lungs, tube position is further evaluated. If the peak inspiratory pressure is significantly higher with the right lumen clamped while ventilating the left lung, the tube is considered too deep. This scenario occurs if the left upper lobe is partially obstructed and only the left lower lobe is being ventilated. The tube is withdrawn in 0.5-cm increments until the pressures are equal. If the peak inspiratory pressure is higher with the left lumen clamped while ventilating through the right lumen, the tube is considered not deep enough. In this situation the bronchial cuff may be partially in the trachea where it will obstruct ventilation to the right lung so the left DLT is advanced in 0.5-cm increments further into the bronchus. An FOB can be useful in these situations to help reposition the DLT.

Immediately after intubation and while the patient is still supine, the volume of air required to inflate the bronchial cuff and the tension of the pilot balloon to the bronchial cuff are noted.⁶³ Unless immediate and complete isolation of the lungs is required (eg, in the presence of an empyema), the bronchial cuff is sometimes deflated before turning the patient to the lateral position. Then, after turning the initial volume of air is used to reinflate the bronchial cuff. Normal practice is to leave the bronchial cuff inflated even when turning the patient.

The direction of DLT movement during lateral positioning is almost always out of the bronchus,⁶⁴ so any subsequent decrease in pilot balloon tension with the same volume of air suggests that the bronchial cuff is no longer completely in the bronchus.⁶⁵ Small decreases in tension often occur after turning, and in most instances slight readvancement of the tube results in a return to the initial tension. In 9 patients the degree of tube dislodgement was greater. Both cuffs were deflated, and the tubes were readvanced to their original depth.

Although dual capnography,^{66,67} continuous spirometry,^{68,69} and a CXR and fluoroscopy are occasionally recommended, bronchoscopy is by far the most widely used adjunct for confirming DLT position.^{70,71} An FOB is first advanced down the tracheal lumen. There should be an unobstructed view of the tube entering the appropriate bronchus. The FOB is then passed down the bronchial lumen to ensure lumen patency and to verify that the upper-lobe orifice is not obstructed. The "margin of safety" is greater with intubation of the left bronchus because of its significantly greater length than the right main bronchus.¹¹

Many anesthesiologists rely on FOBs to provide visual confirmation of DLT position. Many support⁷²⁻⁷⁵ and others (including the authors) oppose^{3,65,76-80} the mandate to always use an FOB to confirm DLT position. The authors find bronchoscopy unnecessary in the majority of patients and do not use it routinely. The decision as to whether to use bronchoscopy, capnography, or another adjunct routinely to confirm left DLT placement is controversial and remains an individual decision. If one technique were universally accepted, there would be no ongoing controversy as to whether to use it.

An FOB was used in 58 patients, often as an aid to cannulate the left bronchus (43 patients) when other attempts failed. However, bronchoscopy is definitely needed to confirm DLT position when absolute lung isolation is essential (eg, lung

lavage) and when breath sounds are too distant (eg, lung volume reduction surgery procedures) to hear clearly.

IDEAL VERSUS SATISFACTORY POSITION

Several studies report a high incidence of DLT malposition in the absence of bronchoscopic confirmation.⁸¹⁻⁸⁵ These studies generally consider a tube to be malpositioned if it is not in ideal position (ie, if the proximal edge of the bronchial cuff is not immediately below the carina in the appropriate bronchus).⁸¹

Because a DLT is usually displaced proximally when turning the patient, others believe that the proximal border of the bronchial cuff should not be immediately below the carina but at least 0.5 to 1.0 cm deeper in the bronchus to reduce the risk of displacement into the trachea.⁸⁶

The authors' goal is for a DLT to be in satisfactory position. The DLT should be in the appropriate bronchus, selective lung collapse and effective and safe isolation of the lungs should be easily achieved, and a decrease in oxygenation during OLV should not occur because of tube malposition. A tube in satisfactory position functions without problems but would be considered "malpositioned" if its bronchial cuff was not immediately below the carina.⁸⁷

Using auscultation and clinical signs, there were 71 patients (6.2%) in this series in whom the DLT was not in satisfactory position and required readjustment after initial placement.

In 15 patients the tube needed to be advanced further. In several the problem was recognized by a leak or failure to collapse the right lung during OLV to the left lung. High peak inspiratory pressure because of partial obstruction by the bronchial cuff of ventilation through the tracheal lumen during OLV to the right lung was another presenting sign.

In 56 patients the DLT was too deep in the left bronchus. In 21 of these 56 patients, hypoxemia occurred during OLV to the left lung (see below). In 16 patients peak inspiratory pressure was noted to be high at the initiation of OLV to the left lung suggesting ventilation to just the left lower lobe. In 4 patients the left upper lobe did not collapse when the (left) bronchial lumen was clamped indicating that the bronchial cuff was below the takeoff of the left upper-lobe bronchus.⁵ In 2 patients undergoing left thoracotomy the left upper lobe was collapsed prior to initiating OLV because the bronchial cuff was obstructing the left upper-lobe bronchus.³ The presentation for the remaining patients included unilateral wheezing and marked differences in breath sounds during bilateral auscultation.

In all 56 patients, both cuffs were deflated and the tube was withdrawn in 0.5-cm increments. In 17 patients pulling the tube back only 0.5 cm corrected the problem. The DLT needed to be withdrawn 1.0 cm in 24 patients, 1.5 to 2.0 cm in 9 patients, and 3.0 cm in 7 patients. In 5 others the distance the DLT was withdrawn was not recorded.

Using an FOB might have initially avoided these problems. However, no method of tube placement, including FOB, is foolproof. In a study that compared FOB DLT placement with auscultation and clinical signs, there were almost equal success (and failure) rates.⁸³ The occurrence of position complications was not correlated with the use of an FOB during intubation. When blind placement alone was used, the overall incidence of complications was 16 of 119 (13%); and when an FOB was used, the incidence of problems was actually slightly higher

Table 3. Hypoxemia During One-lung Ventilation

Procedure	S _p O ₂	Corrective Intervention
R thoracotomy-wedge resection	93	Advanced DLT
L thoracoscopy-lung biopsy	75	Increased tidal volume (OLV)
L thoracotomy-wedge resection	90	Increased tidal volume (OLV)
R thoracotomy-wedge resection	88	Withdrew DLT 1 cm
R thoracotomy-wedge resection	91	Withdrew DLT 1 cm
BIL thoracoscopy-LVRS	88	Increased blood pressure
BIL thoracoscopy-LVRS	88	Increased tidal volume (OLV)
Sternotomy-resect mass	88	Patient supine/withdrew DLT 1 cm
Sternotomy-bilateral tumor resections	89	Patient supine
R thoracotomy-lobectomy	80	Withdrew DLT 1 cm
R thoracoscopy-wedge resection	80	Withdrew DLT 1 cm
R thoracotomy-lobectomy	86	Increased tidal volume (OLV)
R thoracotomy-lobectomy	92	Withdrew DLT 0.5 cm
R thoracoscopy-wedge resection	83	Withdrew DLT 2.0 cm
Sternotomy-resect mass	88	Patient Supine
R thoracotomy-wedge resections	90	No correction-poor pulmonary function
R pneumonectomy	88	Withdrew DLT 1.5 cm
R thoracotomy-esophagogastrectomy	92	Increased tidal volume (OLV)
R thoracotomy-wedge resections	83	Withdrew DLT 1 cm
R thoracoscopy-wedge resection	90	Withdrew DLT 1 cm
Sternotomy-resect mass	92	Increased tidal volume (OLV)
R thoracoscopy-wedge resection	90	Withdrew DLT 0.5 cm
R thoracotomy-lung biopsy	91	Withdrew DLT 1 cm
R thoracoscopy-wedge resection	92	Withdrew DLT 1 cm
R thoracoscopy-wedge resections	94	Withdrew DLT 2 cm
R thoracotomy-lobectomy	88	Withdrew DLT 2 cm
R thoracotomy-lobectomy	90	Bronchodilator treatment
R thoracotomy-bilobectomy	93	Withdrew DLT 0.5 cm
R thoracotomy-lobectomy	90	Withdrew DLT 0.5 cm
R thoracotomy-bilobectomy	94	Withdrew DLT 2 cm
R thoracoscopy-biopsy	92	Withdrew DLT 0.5 cm patient supine
Sternotomy-thymectomy	N/A	Increased tidal volume (OLV)
R thoracotomy-biopsy	N/A	Increased tidal volume (OLV)
R thoracotomy-esophagogastrectomy	N/A	Withdrew DLT 0.5 cm
R thoracotomy-lobectomy	N/A	Withdrew DLT 1.5 cm

NOTE. Many patients were initially treated with CPAP to the nonventilated lung while the cause of hypoxemia was sought and corrected. Abbreviations: OLV, one-lung ventilation; S_pO₂, lowest oxyhemoglobin saturation during OLV; N/A, S_pO₂ not noted.

(25/115, 21%). Using auscultation and clinical signs alone, there were only 71 patients (6%) in whom the tube was not in a satisfactory position after initial placement.

HYPOXEMIA DURING OLV

The authors' practice is to ventilate the lungs with 100% oxygen during both two-lung ventilation and OLV. The patient's lungs are initially ventilated with a tidal volume of 12 mL/kg. After conversion to OLV, the tidal volume is left unchanged and the respiratory rate is adjusted to maintain carbon dioxide within the physiologic range. In general, a peak inspiratory pressure of <40 cm H₂O during OLV is usually acceptable. However, each patient must be considered individually. For example, for patients with bullous pulmonary disease, a smaller tidal volume and peak inspiratory pressure may be indicated to avoid intraoperative rupture of a bleb, which could cause a tension pneumothorax in the ventilated lung.

In this experience, with these ventilatory parameters, hypoxemia is uncommon during OLV. Oxygen saturation as measured by pulse oximetry <90% has been considered a critical

minimal level during OLV.⁸⁸ Only 14 (1%) patients experienced this degree of desaturation. For the purpose of analysis, an oxygen saturation as measured by pulse oximetry <94% was defined as hypoxemia. Using this definition, 35 of 1170 (3.0%) patients undergoing OLV during a variety of thoracic surgical procedures experienced hypoxemia (Table 3). The majority (21/35 patients) underwent a right-sided procedure with the right lung collapsed, with OLV through a left DLT. First suctioning the bronchial lumen and then withdrawing the DLT in 0.5-cm increments to relieve obstruction of the left upper lobe corrected hypoxemia occurring during a right-sided procedure with a left DLT.

A malpositioned left DLT in the operated (left) lung was not implicated in any instance of hypoxemia because the left lung was intentionally collapsed. The only 2 cases of hypoxemia during a left-sided procedure each responded to increasing the tidal volume during OLV.

Several patients undergoing sternotomy experienced hypoxemia because of the increased shunt that occurs in the supine position compared with the lateral position during OLV.⁸⁹

POSTOPERATIVE CONSIDERATIONS

If tracheal intubation at the start of the procedure was not difficult and if postoperative ventilation is required, the authors' practice is to change the DLT to an ETT by direct laryngoscopy after the patient is returned to the supine position at the completion of surgery. Less than 1% of patients required mechanical ventilation after surgery.

Replacing the DLT with a single-lumen ETT can be challenging if the initial intubation was difficult or even hazardous if airway edema has developed during the procedure. In only 1 patient, a man who required multiple attempts at tracheal intubation before surgery, the DLT was changed to an ETT using a tube changer.^{90,91}

The DLT can also be retained for postoperative ventilation. The effective diameter of each lumen of an adult plastic DLT is comparable to a 6.0- to 7.0-mm outside diameter ETT.⁹² In many instances there is no advantage replacing a DLT with an ETT because flow resistance during mechanical ventilation is about the same through either tube.⁹³

COMPLICATIONS

Airway trauma from a plastic DLT is uncommon.⁹⁴ The most serious injury, tracheobronchial rupture, is usually caused by over-inflation of one of the cuffs.^{95,96} Airway rupture has also been reported with small volumes of air.^{97,98} If nitrous oxide is used, both cuffs must be deflated periodically to avoid excessive pressure buildup. To reduce the chance of injury, many deflate the bronchial cuff before turning the patient⁹⁹ and during surgery whenever lung separation is not needed.¹⁰⁰ However, turning the patient with the bronchial cuff inflated has never been implicated in any instance of tracheobronchial rupture.⁹⁴ Because a DLT can directly injure the airway during insertion,¹⁰¹ a warm water bath to soften the DLT has also been used.¹⁰²

The usual site of airway injury is in the membranous wall of the distal trachea or main bronchus. If an injury is suspected, the airway should be immediately examined with an FOB. Early recognition and surgical intervention are essential for a favorable prognosis.^{103,104}

There were no serious airway injuries in this series. One patient had blood in her trachea after 3 attempts at laryngoscopy and tracheal intubation. Diagnostic bronchoscopy was essentially negative, and the operation proceeded without sequelae. The only injury possibly attributed to a DLT was in a patient with leukemia. She complained of hoarseness 2 weeks

after thoracotomy. A granuloma was noted at the back of her throat, which may have been a result of unrecognized trauma at intubation.

There was 1 intraoperative death from tumor embolism during right pneumonectomy. One patient had significant gastric aspiration during intubation and required postoperative ventilation.

CONCLUSIONS

Based on the data from this large clinical series, the authors propose the following scheme for placement of left DLTs.

A left DLT can be used for most general thoracic procedures, including left pneumonectomy. The "margin of safety" is greater when a left DLT is used.

Each patient's CXR or CCT scan should be examined preoperatively. Direct measurement of L-BW or estimation of L-BW by measuring TW at the level of the clavicles can then be performed to select an appropriate-size DLT.

After tracheal intubation, the DLT should be advanced into the airway to a depth based on the patient's height. The bronchial cuff of an appropriate-size DLT should require <3 mL of air. When more air is needed, especially if a smaller DLT is used, the bronchial cuff is most likely partially in the trachea and should be advanced further into the bronchus.

The position of the DLT must be confirmed while the patient is supine and once again after the patient is turned to the lateral position. FOB is the most common adjunct used to confirm DLT in this country. Every anesthesiologist who uses a DLT should be familiar with bronchoscopy for DLT placement. It is also essential for every anesthesiologist to know how to place a DLT using clinical signs alone.¹⁰⁵ In many settings, an appropriate-size FOB may not be available, particularly for the very small (26F-32F) DLTs used for children. Even when an FOB is being used, the presence of blood and secretions may make visual confirmation of DLT position difficult or impossible.

This article reviews a large clinical experience and, as such, reflects the authors' personal biases. On a busy thoracic surgical service, for the majority of their patients, the authors place left DLTs using auscultation and clinical signs alone. For the many anesthesiologists who occasionally use a DLT in their practice, adjuncts such as FOB are extremely helpful and should be used. However, as more confidence and experience are gained, there are fewer and fewer instances when an FOB is needed.

REFERENCES

- Burton NA, Watson DC, Brodsky JB, et al, et al: Advantages of a new polyvinylchloride double-lumen tube in thoracic surgery. *Ann Thorac Surg* 36:78-84, 1983
- Clapham MCC, Vaughan RS: Bronchial intubation. A comparison between polyvinylchloride and red rubber double-lumen tubes. *Anaesthesia* 40:1111-1114, 1985
- Burk WJ III: Should a fiberoptic bronchoscope be routinely used to position a double-lumen tube? *Anesthesiology* 68:826, 1988 (letter)
- Campos JH, Massa CF: Is there a better right-sided tube for one-lung ventilation? A comparison of the right-sided double-lumen tube with the single-lumen tube with right-sided enclosed bronchial blocker. *Anesth Analg* 86:696-700, 1998
- Brodsky JB, Shulman MS, Mark JBD: Malposition of left-sided double-lumen endobronchial tubes. *Anesthesiology* 62:667-669, 1985
- Greene ER Jr, Gutierrez FA: Tip of polyvinylchloride double-lumen endotracheal tube inadvertently wedged in lower lobe bronchus. *Anesthesiology* 64:406, 1986 (letter)
- Gibbs N, Giles K: Malposition of left-sided PVC double-lumen endobronchial tubes. *Anaesth Intens Care* 14:92, 1986 (letter)
- Cohen E, Kirschner PA, Goldofsky S: Intraoperative manipulation for positioning of double-lumen tubes. *Anesthesiology* 68:170, 1988 (letter)
- McKenna MJ, Wilson RS, Botelho RJ: Right upper lobe obstruction with right-sided double-lumen endobronchial tubes: A comparison of two tube types. *J Cardiothor Anesth* 2:734-740, 1988

10. Campos JH, Kernstine KH: Response. Right versus left double-lumen tubes for left-sided thoracic surgery. *Anesth Analg* 91:762-763, 2000 (letter)
11. Benumof JL, Partridge BL, Salvatierra C, et al: Margin of safety in positioning modern double-lumen endotracheal tubes. *Anesthesiology* 67:729-738, 1987
12. Cohen E: Con: Right-sided double-lumen endotracheal tubes should be routinely used in thoracic surgery. *J Cardiothor Vasc Anesth* 16:249-252, 2002
13. Ikeno S, Mitsuhashi H, Saito K, et al: Airway management for patients with a tracheal bronchus. *Br J Anaesth* 76:573-575, 1996
14. Peragallo RA, Swenson JD: Congenital tracheal bronchus: The inability to isolate the right lung with a Univent bronchial blocker tube. *Anesth Analg* 91:300-301, 2000
15. Brodsky JB, Mark JBD: Bilateral upper lobe obstruction from a single double-lumen tube. *Anesthesiology* 74:1163-1164, 1991
16. Stene R, Rose M, Weinger MB, et al: Bronchial trifurcation at the carina complicating use of a double-lumen tracheal tube. *Anesthesiology* 80:1162-1164, 1994
17. Brodsky JB, Macario A: Modified BronchoCath double-lumen tube. *J Cardiothorac Vasc Anesth* 9:784-785, 1995 (letter)
18. Desai FM, Locke DA: Double-lumen tube design fault. *Anesthesiology* 73:575-576, 1990 (letter)
19. Campos JH, Massa C, Kernstine KH: The incidence of right upper-lobe collapse when comparing a right-sided double-lumen tube versus a modified left double-lumen tube for left-sided thoracic surgery. *Anesth Analg* 90:535-540, 2000
20. Black AMS, Harrison GA: Difficulties with positioning Robertshaw double-lumen tubes. *Anaesth Intens Care* 3:299-311, 1975
21. Sivalingham P, Tio R: Tension pneumothorax, pneumomediastinum, pneumoperitoneum, and subcutaneous emphysema in a 15-year-old Chinese girl after a double-lumen tube intubation and one-lung ventilation. *J Cardiothor Vasc Anesth* 13:312-315, 1999
22. Bardoczky G, d'Hollander A, Yernault JC, et al: On-line expiratory flow-volume curves during thoracic surgery: Occurrence of auto-PEEP. *Br J Anaesth* 72:25-28, 1994
23. Hannallah M, Gomes M: Bronchial rupture associated with the use of a double-lumen tube in a small adult. *Anesthesiology* 71:457-459, 1989
24. Hannallah MS, Benumof JL, Ruttimann UE: The relationship between left mainstem bronchial diameter and patient size. *J Cardiothor Vasc Anesth* 9:119-121, 1995
25. Hannallah M, Benumof JL, Silverman PM, et al: Evaluation of an approach to choosing a left double-lumen tube size based on chest computed tomographic scan measurement of left mainstem bronchial diameter. *J Cardiothor Vasc Anesth* 11:168-171, 1997
26. Chow MY, Liam BL, Thng CH, et al: Predicting the size of a double-lumen endobronchial tube using computed tomographic scan measurements of the left main bronchus diameter. *Anesth Analg* 88:302-305, 1999
27. Eberle B, Weiler N, Vogel N, et al: Computed tomography-based tracheobronchial image reconstruction allows selection of the individually appropriate double-lumen tube size. *J Cardiothor Vasc Anesth* 13:532-537, 1999
28. Jesseph JE, Merendino KA: The dimensional interrelationships of the major components of the human tracheobronchial tree. *Surg Gynecol Obstet* 105:210-214, 1957
29. Brodsky JB, Malott K, Angst M, et al: The relationship between tracheal width and left bronchial width: Implications for left-sided double-lumen tube selection. *J Cardiothorac Vasc Anesth* 15:216-217, 2001
30. Chow MY, Liam BL, Lew TW, et al: Predicting the size of a double-lumen endobronchial tube based on tracheal diameter. *Anesth Analg* 87:158-160, 1998
31. Brodsky JB, Macario A, Mark JBD: Tracheal diameter predicts double-lumen tube size: A method for selecting left double-lumen tubes. *Anesth Analg* 82:861-864, 1996
32. Hannallah M: Response: Unexpected small tracheobronchial tree size and separation of the lungs. *J Cardiothor Vasc Anesth* 16:261-262(letter), 2002
33. Gaeta RG, Brodsky JB: A new laryngoscopy blade to facilitate double-lumen tube placement. *J Cardiothorac Anesth* 5:418-419, 1991 (letter)
34. Smith CE, Kareti M: Fiberoptic laryngoscopy (WuScope) for double-lumen endobronchial tube placement in two difficult intubation patients. *Anesthesiology* 93:906-907, 2000 (letter)
35. Benumof JL: Difficult tubes and difficult airways. *J Cardiothorac Vasc Anesth* 12:131-132, 1998
36. Shulman MS, Brodsky JB, Levesque PR: Fiberoptic bronchoscopy for tracheal and endobronchial intubation with a double-lumen tube. *Can J Anaesth* 34:172-173, 1987
37. Coppa GP, Brodsky JB: A simple method to protect the tracheal cuff of a double-lumen tube. *Anesth Analg* 86:675, 1998 (letter)
38. Erb JM: A less difficult method to protect the tracheal cuff of a double-lumen tube. *Anesth Analg* 87:137, 1998 (letter)
39. Cohen E: Anesthetic management of one-lung ventilation, in Cohen E (ed): *The Practice of Thoracic Anesthesia*. Philadelphia, PA, JB Lippincott Co, 1995, p 316
40. Bahk J-H, Oh Y-S: A new and simple maneuver to position left-sided double-lumen tube without the aid of fiberoptic bronchoscopy. *Anesth Analg* 86:1271-1275, 1998
41. Brodsky JB, Benumof JL, Ehrenwerth J, et al: Depth of placement of left double-lumen endobronchial tubes. *Anesth Analg* 73:570-572, 1991
42. Bahk J-H, Oh Y-S: Prediction of double-lumen tracheal tube depth. *J Cardiothor Vasc Anesth* 13:370-378, 1999
43. Brodsky JB, Mark JBD: A simple technique for accurate placement of double-lumen endobronchial tubes. *Anesth Rev* 10:26-30, 1983
44. Russell WJ: A blind guided technique for placing double-lumen endobronchial tubes. *Anaesth Intensive Care* 20:71-74, 1992
45. Russell WJ: Further reflections on a "blind guided technique for endobronchial intubation." *Anaesth Intensive Care* 24:123, 1996 (letter)
46. Panadero A, Iribarren MJ, Fernandez-Liesa I, et al: A simple method to decrease malposition of Robertshaw-type tubes. *Can J Anaesth* 43:984, 1996 (letter)
47. Bahk J-H, Lim Y-J, Kim C-S: Positioning of a double-lumen endobronchial tube without the aid of any instruments: An implication for emergency management. *J Trauma* 49:899-902, 2000
48. Matthew EB, Hirschmann RA: Placing double-lumen tubes with a fiberoptic bronchoscope. *Anesthesiology* 65:118-119, 1986 (letter)
49. Boucek CD, Landreneau R, Freeman JA, et al: A comparison of techniques for placement of double-lumen endobronchial tubes. *J Clin Anesth* 10:557-560, 1998
50. Cheong KF, Koh KF: Placement of left-sided double-lumen endobronchial tubes: Comparison of clinical and fiberoptic-guided placement. *Br J Anaesth* 82:920-921, 1999
51. Neustein SM, Eisenkraft JB: Proper lateralization of left-sided double-lumen tubes. *Anesthesiology* 71:996, 1989 (letter)
52. Lieberman D, Littleford J, Horan T, et al: Placement of left double-lumen endobronchial tubes with or without a stylet. *Can J Anaesth* 43:238-242, 1996
53. Hagiwara S, Takashina M, Taenaka N, et al: Placement of double-lumen tubes with a stylet. *Can J Anesth* 44:101, 1997 (letter)

54. Neto PPR: Bronchial cuff pressure: Comparison of Carlens and polyvinylchloride (PVC) double-lumen tubes. *Anesthesiology* 66:255-256, 1987 (letter)
55. Brodsky JB, Adkins MO, Gaba D: Bronchial cuff pressures of double-lumen tubes. *Anesth Analg* 69:608-610, 1989
56. Slinger PD, Chripko D: A clinical comparison of bronchial cuff pressures in three different designs of left double-lumen tubes. *Anesth Analg* 77:305-308, 1993
57. Hannallah MS, Benumof JL, Bachenheimer LC, et al: The resting volume and compliance characteristics of the bronchial cuff of left polyvinylchloride double-lumen endobronchial tubes. *Anesth Analg* 77:1222-1226, 1993
58. Jenkins AV: An endobronchial cuff indicator for use in thoracic surgery. *Br J Anaesth* 51:905-906, 1979
59. Hannallah MS, Benumof JL, McCarthy PO, et al: Comparison of three techniques to inflate the bronchial cuff of left polyvinylchloride double-lumen tubes. *Anesth Analg* 77:990-994, 1993
60. Guyton DC, Besselièvre TR, Devidas M, et al: A comparison of two different bronchial cuff designs and four different bronchial cuff inflation methods. *J Cardiothorac Vasc Anesth* 11:599-603, 1997
61. Hannallah MS, Gharagozloo F, Gomes MN, et al: A comparison of the reliability of two techniques of left double-lumen tube bronchial cuff inflation in producing water-tight seal of the left mainstem bronchus. *Anesth Analg* 87:1027-1031, 1998
62. Riley RH, Marples IL: Relocation of a double-lumen tube during patient positioning. *Anesth Analg* 75:1071, 1992 (letter)
63. Araki K, Nomura R, Urushibara R, et al: Displacement of the double-lumen endobronchial tube can be detected by bronchial cuff pressure change. *Anesth Analg* 84:1349-1353, 1997
64. Saito S, Dohi S, Naito H: Alteration of double-lumen endobronchial tube position by flexion and extension of the neck. *Anesthesiology* 62:696-697, 1985 (letter)
65. Cheng KS, Wu RSC: Displacement of double-lumen tubes after patient positioning. *Anesthesiology* 89:1282-1283, 1998 (letter)
66. Shafieha MJ, Sit J, Kartha R, et al: End-tidal CO₂ analyzers in proper positioning of the double-lumen tubes. *Anesthesiology* 64:844-845, 1986 (letter)
67. Shankar KB, Moseley HSL, Kumar AY: Dual end-tidal CO₂ monitoring and double-lumen tubes. *Can J Anaesth* 39:100, 1992 (letter)
68. Simon BA, Hurford WE, Alfille PH, et al: An aid in the diagnosis of malpositioned double-lumen tubes. *Anesthesiology* 76:862-863, 1992 (letter)
69. Bardoczky GI, Levarlet M, Engelman E, et al: Continuous spirometry for detection of double-lumen endobronchial tube displacement. *Brit J Anaesth* 70:499-502, 1993
70. Slinger PD: Fiberoptic bronchoscopic positioning of double-lumen tubes. *J Cardiothorac Anesth* 3:486-496, 1989
71. Hurford WE: Fiberoptic endobronchial intubation. *Anesth Clinics North Am* 9:97-109, 1991
72. Ehrenwerth J: Pro: Proper positioning of a double-lumen endobronchial tube can only be accomplished with endoscopy. *J Cardiothorac Anesth* 2:101-104, 1988
73. Benumof JL: The position of a double-lumen tube should be routinely determined by fiberoptic bronchoscopy. *J Cardiothorac Vasc Anesth* 7:513-514, 1993
74. Cohen E: Is bronchoscopy necessary for insertion of double-lumen endotracheal tubes? *J Bronchology* 7:72-77, 2000
75. Pennefather SH, Russell GN: Placement of double-lumen tubes—Time to shed light on an old problem. *Br J Anaesth* 84:308-310, 2000
76. Grum DF, Porembka D: Misconceptions regarding double-lumen tubes and bronchoscopy. *Anesthesiology* 68:826-827, 1988
77. Brodsky JB: Con: Proper positioning of a double-lumen endobronchial tube can only be accomplished with endoscopy. *J Cardiothorac Anesth* 2:105-109, 1988
78. Connacher ID, Herrema IH, Batchelor AM: Robertshaw double-lumen tubes: A reappraisal thirty years on. *Anaesth Intensive Care* 22:179-183, 1994
79. Brodsky JB: Placement of double-lumen tubes—Time to shed light on an old problem. *Br J Anaesth* 85:166-167, 2000 (letter)
80. Brodsky JB: Is bronchoscopy necessary for insertion of double-lumen endotracheal tubes? *J Bronchology* 7:78-83, 2000
81. Smith GB, Hirsch NP, Ehrenwerth J: Placement of double-lumen endobronchial tubes. Correlation between clinical impressions and bronchoscopic findings. *Br J Anaesth* 58:1317-1320, 1986
82. Alliaume B, Coddens J, DeLoof T: Reliability of auscultation in positioning of double-lumen endobronchial tubes. *Can J Anaesth* 39:687-690, 1992
83. Hurford WE, Alfille PH: A quality improvement study of the placement and complications of double-lumen endobronchial tubes. *J Cardiothorac Vasc Anesth* 7:517-520, 1993
84. Cohen E, Neustein SM, Goldofsky S, et al: Incidence of malposition of polyvinylchloride and red rubber left-sided double-lumen tubes and clinical sequelae. *J Cardiothorac Vasc Anesth* 9:122-127, 1995
85. Klein U, Karzai W, Bloos F, et al: Role of fiberoptic bronchoscopy in conjunction with the use of double-lumen tubes for thoracic anesthesia. A prospective study. *Anesthesiology* 88:346-350, 1998
86. Desiderio DP, Burt M, Kolker AC, et al: The effects of endobronchial cuff inflation on double-lumen endobronchial tube movement after lateral decubitus positioning. *J Cardiothorac Vasc Anesth* 11:595-598, 1997
87. Brodsky JB, Macario A, Cannon WB, et al: "Blind" placement of plastic left double-lumen tubes. *Anaesth Intensive Care* 23:583-586, 1995
88. Slinger P, Suissa S, Triolet W: Predicting arterial oxygenation during one-lung anaesthesia. *Can J Anaesth* 39:1030-1035, 1992
89. Watanabe S, Noguchi E, Yamada S, et al: Sequential changes of arterial oxygen tension in the supine position during one-lung ventilation. *Anesth Analg* 90:28-34, 2000
90. Rusch VW, Freund PR, Bowdle TA: Exchanging double-lumen for single-lumen endotracheal tubes after thoracotomy. *Ann Thorac Surg* 51:323-324, 1991
91. Hannallah M: Evaluation of Tracheal Tube Exchangers® for replacement of double-lumen endobronchial tubes. *Anesthesiology* 77:609-610, 1992 (letter)
92. Hannallah MS, Miller SC, Kurzer SI, et al: The effective diameter and airflow resistance of the individual lumens of left polyvinylchloride double-lumen endobronchial tubes. *Anesth Analg* 82:867-869, 1996
93. Slinger PD, Lesiuk L: Flow resistance of disposable double-lumen, single-lumen and Univent tubes. *J Cardiothorac Vasc Anesth* 12:142-144, 1998
94. Fitzmaurice BG, Brodsky JB: Airway rupture from double-lumen tubes. *J Cardiothorac Vasc Anesth* 13:322-329, 1999
95. Foster JM, Lau OJ, Alimo EB: Ruptured bronchus following endobronchial intubation. *Br J Anaesth* 55:687-688, 1983
96. Hasan A, Low DE, Ganado AL, et al: Tracheal rupture with disposable polyvinylchloride double-lumen endotracheal tubes. *J Cardiothorac Vasc Anesth* 6:208-211, 1992
97. Burton NA, Fall SM, Graeber GM: Rupture of the left main bronchus with a polyvinylchloride double-lumen tube. *Chest* 83:928-929, 1983
98. Wagner DL, Gammage GW, Wong ML: Tracheal rupture following insertion of a disposable double-lumen endotracheal tube. *Anesthesiology* 63:698-700, 1985

99. Roth JV: Another potential factor that may cause bronchial rupture by a double-lumen endobronchial tube. *Anesth Analg* 89:1591, 1999 (letter)
100. Gilbert TB: Response. Another factor that may cause bronchial rupture by a double-lumen endobronchial tube. Reply. *Anesth Analg* 89:1591, 1999 (letter)
101. Gilbert TB, Goodsell CW, Krasna MJ: Bronchial rupture by a double-lumen endobronchial tube during staging thoracoscopy. *Anesth Analg* 88:1252-1253, 1999
102. Ovassapian A, Klafta JM: Bronchial injury: An avoidable complication during bronchial injury. *Anesth Analg* 90:1458, 2000 (letter)
103. Meyer M: Iatrogenic tracheobronchial lesions—A report on 13 cases. *Thorac Cardiovasc Surg* 49:115-119, 2001
104. Hofmann HS, Rettig G, Radke J, et al: Iatrogenic ruptures of the tracheobronchial tree. *Eur J Cardiothorac Surg* 21:649-652, 2002
105. Pennefather SH, Russell GN: Response. Placement of double-lumen tubes—Time to shed light on an old problem. *Br J Anaesth* 85:166-167, 2000 (letter)