



EFFECTS OF POLLUTANTS ON DIFFERENT ORGANS OF CERTAIN TELEOSTS

DISSERTATION SUBMITTED
IN PARTIAL FULFILMENT FOR THE DEGREE OF

Master of Philosophy

IN
ZOOLOGY

BY
SALIM SULTAN

DEPARTMENT OF ZOOLOGY
ALIGARH MUSLIM UNIVERSITY

ALIGARH

1980



26 AUG 1981



DS245

Phone . (University : 286
(Public : 5846
(Res. : 6748

DEPARTMENT OF ZOOLOGY
ALIGARH MUSLIM UNIVERSITY
ALIGARH, U. P. INDIA

Sections

- 1 ENTOMOLOGY
- 2 PARASITOLOGY
- 3 ICHTHYOLOGY & FISHERIES
- 4 AGRICULTURAL NEMATODOLOGY
- 5 GENETICS


Ref. No.

Date... 28.3.1981

Sardar Mahmood Khan,
M.Sc., Ph.D.

CERTIFICATE

I certify that " Effects of pollutants on different organs of certain teleosts" is the original work of Salim Sultan and is suitable for submission for the award of the degree of Master of Philosophy of the Aligarh Muslim University, Aligarh. This work has been done by the candidate under my supervision.


Sardar Mahmood Khan
Lecturer,
Department of Zoology, 28/3/81
Aligarh Muslim University,
Aligarh - 202001

ACKNOWLEDGEMENTS

I wish to express my sincere gratitude to Dr. Sardar Mahmood Khan, Lecturer in the Department of Zoology, Aligarh Muslim University, Aligarh for his valuable supervision and for taking great pains in critically going through the manuscript.

I am also indebted to Prof. S.M. Alam, Head, Department of Zoology, for providing facilities of the work.

I shall also record my thanks to my colleagues, Mr. V.I. Sharma, Teacher research fellow, and Miss. Nilofer Rizvi, for whole hearted cooperation and encouragements.

Salim Sultan

C O N T E N T S

INTRODUCTION

HISTORICAL REVIEW

SYSTEMATIC POSITION AND DIAGNOSTIC CHARACTERS

(1) *Garassius auratus auratus*

(ii) *Mollienesia* Sp.

MATERIAL AND METHODS

OBSERVATIONS

(i) The olfactory organs of
Garassius auratus auratus.

(ii) The olfactory organs of *Mollienesia* Sp.

(iii) The histology of olfactory organs of
G. auratus auratus.

(iv) The histology of liver of
G. auratus auratus and
Mollienesia Sp.

(v) The histopathology of olfactory organs
G. auratus auratus.

(vi) The histopathology of liver of
G. auratus auratus and *Mollienesia* Sp.

DISCUSSION

SUMMARY

LITERATURE CITED

INTRODUCTION

It is known that pollution apart from being hazardous to public health, causes serious damage to one of our important natural resources, the fisheries. Due to constant increase in population and the fast expanding pace of industrialisation in India many of our fresh water environments are made to carry an increasing load of sewage and industrial wastes. Though a good deal of information is available on the toxicity of different pollutants (pesticides, heavy metals and other chemicals) in general as such not much is known regarding histopathological effects induced by heavy metals including copper, mercury and cadmium etc.

The determination of histopathological effects of pollutants on the different organs of fishes is an important basic effort leading to our understanding of true impact of pollutants on that ecosystem because the fresh water fishes show dissimilar pattern of responses when exposed to various metals. The extent of damage vary both with body part, nature of ^tmeal, medium and duration of tests. Voyer et al. (1975) reported that the long term exposure of aquatic organisms to pollutant are more significant in comparison to tests of short duration. Organs of the fish like gill, liver, digestive tract and olfactory rosette are known to be seriously damaged both structurally and functionally under prolonged exposure

to even low sub-lethal doses of heavy metals (Baker, 1969; Gardner, 1975). Kleerekoper et al. (1973) revealed that pattern of orientation and locomotion of fishes can be modified by low sub-lethal doses of heavy metals like copper. Further Hidaka (1970) and Hidaka & Yakota (1969) observed that heavy metals block the function of Chemo-receptors in few seconds by causing physical injury or functional impairment.

In the wake of all these facts it was thought worthwhile to take up a detailed work on the effects produced by copper sulphate on the olfactory organs, and liver of two exotic fishes namely Carassius auratus auratus (L) and Mollenesia Sp. The object of this study is to determine the effects of lethal and sub-lethal doses of copper sulphate, a very common pollutant used in drinking water and textile industry, on the olfactory rosette and liver, which play a vital role in the sensation and detoxification respectively. Besides this, the author also studied the morphology, and histology of the aforesaid organs of fishes under present investigation. The present work embodies a part of the detailed investigation which is only required for the award of M.Phil. degree of this University.

HISTORICAL REVIEW

Olfactory Organs

Bateson (1889) described four types of olfactory folds based on the arrangement of plates (1) in cartilaginous fishes (Skate and dog fishes) the plates are radiating in hollow capsule (2) In conger and eels, plates are folded on both sides of central raphe (3) The plates in flat fishes are arranged in one row lying longitudinally to body axis (4) The arrangement of plates are found in a radiating manner on central raphe.

On the basis of morphological characters Burne (1909) classified the rosettes, nostril and nasal sac in three different types (i) oval (ii) Rounded (iii) Elongated. Further he described types of rosette according to behavioural responses to the olfactory stimulation (i) Rosette with only a few lamellae which shows little responses (microsmates) (2) large rosette with greater number of lamellae (macrosmates) showing well developed sense of olfaction. The oval rosette is generally found in most of the fishes and stands intermediate between the two.

Fiechman (1954) distinguished three types of rosette depending upon the relative development of optic and olfactory faculties. (1) Eye fishes which have better developed eye

than the olfactory organs (Phoxinus and gobio) (2) Eye-nose fishes with more or less equally developed optic and olfactory faculties (3) Nose fishes bear relatively better developed olfactory organs than optic faculties.

KlaeserKoper (1969) reviewed the literature on the anatomy of olfactory organs. Since the first cellular description of Schultz (1856) which he categorized in three different types of receptor, supporting and basal cells. Hall (1965) reported several types of arrangement of epithelial cells.

Kapoor & Ojha (1972a, 1973a, 1974) and Ojha & Kapoor (1971a, 1971b, 1972, 1973a, 1973b, 1973c, 1974) described the anatomy of some Indian fishes (Murana undulata, Gnana punctatus, Garra gotyla, Wallago attu, Labeo rohita, Silurichthys talabutta and Sisor rhodonchoma). They also described histology of Labeo rohita and Gnana punctatus.

Electron microscopic studies of olfactory organs in a number of fishes have been done by various workers namely, Bortner (1972a, 1972b) Salmo trutta trutta, Zieske et al. (1976) Labeo rohita, Yamamoto & Ueda (1977) Salmoniformes & Yamamoto & Ueda (1978b) Cypriniformes, Jhan (1972) and Zieske et al. (1976a) studied the development of olfactory organs in cut throat trout and oviparous and viviparous teleosts respectively.

Kara (1975) described various aspects of the olfaction in fishes and classified them into macrosmat and microsmat. Doving *et al.* (1977) classified fishes into 'cyclosmates' and 'isomates' types depending upon the presence or absence of accessory sacs. The fishes provided with sacs are termed as cyclosmates and the sac-less fishes are known as isomates. According to Doving *et al.* (1977) the circulation of water in cyclosmates is carried out by the pumping action of accessory sacs while in isomates the ciliary action of sensory epithelium is mainly responsible for water circulation. Rehmani (1979) considering the types proposed by Doving *et al.* (1977) erected a third type which he termed as 'amphismates', where cilia and sac wall are involved together in the circulation of water through olfactory chamber.

Rehmani & Khan (1977) while studying the functional morphology of olfactory organs of Anabas testudineus revealed the importance of various jaw muscles in the transportation of water through the olfactory chamber. Sharma (1978) studied the anatomy and histology of olfactory organs of Notopterus notopterus and Trichipterus naja and reported former as isomate and later as cyclosmate fish. There exists a variation in the number of lamellae with respect to size of fish. Pecularity in the histological findings of N. notopterus is the presence of heavy ciliation on the periphery of each

lamella. Rizvi (1978) carried out her work on the morphology of Coilia dussumeri, Tetraodon lineatus and Ballistes erythronotus. All the aforesaid fishes bear feebly developed olfactory faculty. Rizvi & Khan (1980) correlating with previous findings further reported that the olfactory rosette of T. lineatus is absolutely abolished leaving leaf like projection on the both sides of the head in front of eye orbits.

Rehmani (1979) studied the functional morphology of olfactory organs of three fresh water fishes (Anabas testudineus, Colisa fasciatus and Nandua nandua) and three marine species (Ephippium orbis, Ceratanax oblongus and Otolithus argenteus). Detailed studies on the architectonic pattern have been done by Rehmani (1979) on the olfactory rosette, the olfactory lamellae, the two nasal pores, the accessory sacs, the route of water circulation in the olfactory chamber, histological studies of olfactory rosette and accessory sacs of A. testudineus and C. fasciatus. A peculiar structure is observed in each lamella of A. testudineus which facilitates easy water circulation through the olfactory rosette. Rehmani & Khan (1980) reported histological features and discussed the functional importance of different cell type distribution in the lamellae of A. testudineus.

Liver

Kendall & Hawkin (1975) studied the hepatic morphology and acid phosphatase activity in the liver of Ictalurus punctatus. The liver parenchyma consists of laminae of dual

plated muratum as in other siluroids and unlike other I. punctatum bear dispersed pancreas. Srivastava and Chaurasia (1976) studied Puntius gonoproctus and Bashira lamingtoni for occurrence and distribution of the pancreas and observed in the form of a compact and dense gland. Hinton & Pool (1976) described the hepatocytes, endothelial cells and Kupffer cells in the liver of I. punctatum. Hocking et al. (1977) studied the structure of the liver of Rainbow trout and observed that liver of this fish differs from the mammalian liver in the absence of Kupffer's cells. Small dense duct type cells were present and they formed a transitioned zone by combining with hepatocytes to form canals microtubules lying in the vicinity of canals. Enlarged liver was found by Puce et al. (1977) in both controlled and wild Dover sole. Desai (1978) described the liver histology of migratory and non migratory Hilina ilisha and Hilina tali respectively during different stages of life cycle. He noticed vacuolisation, pyknotic nuclei, deposits of collagen material, arterio sclerosis and necrosis of hepatocytes. Jain & Jain (1980) reported histological details of Myxus castratus and observed large central nucleus in the hepatocytes which are arranged in irregular cords.

Olfactory rosette pathology :-

Gardner & LeRoche (1973) studied copper induced damages to olfactory epithelium of some estuarine teleosts. They observed lesion of olfactory surface due to exposure to heavy metals. Gardner et al. (1975) described the changes which occurred due to the application of particular metal. Recently DiMichel and Taylor (1978) reported that toxicity of Naphthalene to the sensory tissue of Fundulus heteroclitus is due to its primary effects on the blood composition. Further they pointed out that damages to sensory epithelium are less in extent in comparison to other organs such as liver and kidney.

Liver Pathology :

Malevski et al. (1974) reported that fishes show inability to develop resistance to liver damage caused by cyclopropenoid acid. They reported several types of injury and recovery after histological analysis of the liver. Bhattacharya (1975) revealed that there is a positive correlation between concentration of endrine and changes in hepatopancrease of Clarias batrachus. Degenerative changes are characterised by the liver cord disarray, vacuolisation and necrosis. Hawkes (1976) studied histological damages to liver due to exposure to petroleum.

Sovenson (1976) discussed ultra-structural changes in hepatocytes of Lepomis cynellus when exposed to sodium arsenate and pointed out the occurrence of electron dense particles and increased endoplasmic reticulum. Hacking et al. (1977) studied ultra-structural modifications in the liver of the Rainbow trout after chronic exposure of Polychlorinated biphenyle Arochlor '1254'. They observed changes in the endoplasmic reticulum, increased lysosome; reduced glycogen and increased vacuoles. Koyama & Itazawa (1977) reported accumulation of abnormal black granules in the fish liver due to oral administration of cadmium. Kendall (1977) described acute effects of methyl mercury toxicity in I. punctatus. These are depositions of mercury in liver. Kendall (1977) further observed the accumulation and concentration of mercury in liver and inflammation of hepatocytes. Amminkutty & Rege (1977) described effects of Thiodon '35' and Agallol '3', both acute and chronic on the liver of Gymnocyrtus ternatzi. They reported the destruction of hepatocytes due to chronic treatment. Dimichele & Taylore (1978) studied histopathological responses of Fundulus heteroclitus to Naphthalene and found major effects in brain, liver and pancreas and revealed that the Naphthalene toxicity mainly effects the blood composition.

Dubala & Ehsan (1979) observed that the malathion is hepato-toxic and induced gradual disintegration of blood tissue and bile material in the liver of *Gambusia affinis*. Karain et al. (1980) described under electron microscope, the hepatic cells and renal tissue of some fresh water fishes which were exposed to pollutional stress and observed many lysosomal vesicles and electron dense bodies within the sinusoids followed by increased macrophageal activity. The hepatocytes demonstrated small nuclei and vacuolated cytoplasm. The hyaline bodies of various shapes and sizes are also observed in the sinusoids.

Systematic position and diagnostic characters of
Cerassius auratus auratus (L)

Cerassius auratus auratus an exotic fish, is popularly known as gold fish or silver Crucian carp which is domesticated asiatic sub-species of Cerassius auratus auratus and is found in eastern and central Europe. The gold fishes were first imported to Portugal (Sterba, 1962) in seventeenth century and after successful breeding, in Holland in 1728, these fishes became well acclimatized in all temperate waters including India.

Linnaeus (1758) (vide Sterba, 1962) described the genus Cerassius. Nikol'skii (1954) followed Berg (1940) and placed in the sub-family Cyprininae of the family Cyprinidae of order Cypriniformis. Later Sterba (1962) placed genus Cerassius in family Cyprinidae of sub-order Cyprinoidea and order Ostriophysi. This sub-family Cyprininae (Berg, 1940) is represented by the two genera, the Crucian carp Cerassius and the wild carp Cyprinus.

The genus Cerassius includes two species; the common Crucian carp- Cerassius cerassius (L.) and silver crucian carp Cerassius auratus (L.). The silver crucian carp forms two sub-species Cerassius auratus auratus (L.) and Cerassius auratus gibelio (Bloch). Various types of Cerassius auratus auratus are identified. The important ones which are popularly

known as veiltail, comet, egg fish and lion head. Among all these variates vietail is most common and beautiful.

C. auratus auratus are dark brown; some greenish tints on the back; golden on sides and yellow on the belly; paired fins are generally red gold to yellowish. They are devoid of barbles and usually have twenty five to thirty one scales along lateral line with a large spine at the front of anal fin and one in front of dorsal fin. C. auratus auratus possesses a long intestine with black peritoneus and the fish can grow upto 45 cm.

Carassius auratus auratus is a delicate fish and commonly thrives in reservoirs with sufficient planting and aeration. They are omnivorous, but besides animal food and detritus, the lower water plants and chironomid larvae are favourite food. These fishes are important owing to their rapid growth rate. Optimum temperature is 40-80°F.

Mollienesia Sp.

They are commonly known as black mollies having black varieties which are generally hybrids of different species of the genus Mollienesia, e.g. M. velifera, M. latipinna and M. sphenops. Sterba (1962) reported that the hybrids are comparatively smaller in size than parents. Mollienesia Sp.

are inhabitants of low land waters of south Carolina to Mexico, but now fully adapted to Temperate and sub-temperate waters. They are Warmth living fishes and prefer temperature between 24 to 28°C.

Nikolskii (1934) followed Berg (1940) described the genus Mallinaria under super family poeciloidae of sub-order Cyprinodontoidae of order Cyprinodontiformes. Sterba (1962) placed genus Mallinaria Sp. in the family Cyprinodontidae of order microcyprini. Mallinaria Sp. prefers plant food together with animal food like insect larvae and are surface feeders. According to Sterba (1962) these viviparous, toothed eurypt, show sexual dimorphic characters in the anal fin forming gonopodium in males.

MATERIAL AND METHODS

The living specimens of G. auratus auratus (L) and Mollienesia Sp. were purchased from Delhi aquarist. The G. auratus auratus and Mollienesia Sp. range from 25 to 55 mm. and 25 to 34 mm. in length respectively. The fishes were preserved in formaldehyde solution (3.6%).

The head regions of the fishes were dissected from dorsal side under stereoscopic binocular microscope for the study of olfactory organs and their relationship with the brain. The area of olfactory lamellae was measured by the planometer for calculating the olfactory and retinal areas of the fish (Tiechman, 1954). The microscopic measurements of different parts has been taken by the oculometer. After removing scales and skin of the skull region, the fishes were kept in the 4% KOH for 2-3 days subsequently the muscles were removed with the help of brush and forcep. The cleaning and bleaching were done by hydrogen peroxide. Alizarine transparencies of few specimens were prepared by Hollister's technique (1932).

For the investigation of the histological changes to different organs, the fishes were reared in well aeriated glass aquaria, and acclimatized to tap water medium for two weeks before the commencement of the experiment. The pollutant used was copper sulphate ($\text{CuSO}_4 \cdot 5\text{H}_2\text{O}$, M.W. 249.68).

The solutions were prepared in well aerated and dechlorinated tap water and their concentrations were .01 ppm and .001 ppm. The temperature of experimental media was $23 \pm 3^{\circ}\text{C}$. For the test of acute toxicity, fishes were introduced into .01 ppm solution and after 24 h exposure to experimental solution all fishes were taken out. For chronic toxicity fishes were kept for 25 days in experimental media and were regularly fed on commercial fish food obtained from aquaria dealers. The water was changed every 24 h to maintain the concentration of the copper sulphate constant during the period of experiment.

For usual histological observations, the fishes were sacrificed and organs were dissected out for immediate fixation. For the microscopic preparations normal microtechnique procedure was followed using Bouin's fluids as the fixative, paraffin for embedding, Ehrlich's hematoxyline and eosin as stains and DPX as mounter. 6-8 μ thick sections were cut.

OBSERVATIONS

Olfactory organs of C. auratus auratus :

C. auratus auratus has a pair of well developed olfactory organs on the antero-dorso-lateral position of the eye slightly away from the snout (Plate 1). Each olfactory chamber (OLF.CHAM) communicates out side by an anterior and posterior nasal apertures. The former is rounded while the latter becomes oval and non valvular. The anterior nasal pore bears a small circular rim. In between the two nasal pores, a fleshy textured and rectangular flap (OLF.FP) is present which separates the olfactory chamber from anterior (ANT.NAS.PORE) and posterior nasal openings (POST.NAS.PORE). The rim of anterior nasal pore does not form any tube. Large number of chromatophores are seen on the skin of olfactory chamber and nasal flap.

Each olfactory chamber is oval and the olfactory rosette occupies almost the entire area of the chamber (Plate 2). The anterior nasal pore lies just in front of the raphe (RP) while posterior is above the posterior tip of rosette. Each olfactory rosette is oval in shape, lodged in olfactory chamber and gets connected ventrally to fibrous connective tissue. Its surface is differentiated into ventral convex and dorsal concave. Rosette bears a raphe and

lamellae (OLF.LE) which are arranged in radiating fashion leaving in solitude an individual lamella (Plate 3). The lamellae are well developed with distinct inter-lamellar space in between the two adjacent lamellae. The thick and broad raphe traverses antero-posteriorly between the lamellae of both sides. The oval shaped lamellae of C. auratus auratus are concave dorsally and convex ventrally. They become narrow proximally but get distally broadened. The raphe gets attached with the proximal processes of the lamellae and distally get joined to the wall of the olfactory chamber but become gradually broad at their distal ends. The dorsal surface of each lamella protrudes out distally in the form of a linguiform process. The lamellae lying anteriorly are smaller as compared to the posterior ones. The size of lamellae increases antero-posteriorly suggesting that the growth occurred from anterior to posterior direction.

Dissection of head from dorsal side reveals topographical attachment of olfactory rosette (OLF.RE) with the brain (Plate 3). The olfactory bulbs (OLF.BL) are round in shape and are moderately developed. They are of sessile types because they are compactly attached to the olfactory lobes (OLF.LO). The paired olfactory nerves (OLF.N.) are thick and short originating from the corresponding olfactory bulb and unite with olfactory rosette on its anterior side.

The olfactory lobes are well developed and closely attached to the enormously developed optic lobes (OP.LO).

The olfactory pit lies on lateral ethmoid (LETH) bone which is supported dorsally by palatine and ventero-posteriorly by lacrymal (LAG) and prefrontals (PRE.FRONT). Ventrally, the chamber is bounded by impaired mesoethmoid (Plate 4). The maxilla (MAX) is present at the anterior extremity of olfactory chamber where frontal (FRON) supports the posterior extremity of the olfactory grooves. The olfactory nerve runs along parasphenoid bone (PS.).

To find out the route of water current in olfactory chamber insoluble carmine particles are put at the anterior aperture. At the time of protrusion of jaws rapid rush of carmine particles is seen entering into olfactory chamber through anterior aperture and coming out subsequently from the posterior aperture at the time of retraction (Place 5). The movement of water through olfactory chamber is brought about by the normal breathing of the fish and by the ciliary action of the supporting cells. G. auratus auratus possesses a protrusible mouth which causes increase in the volume of olfactory chamber facilitating the entry of water through anterior nasal pore. At the same time jaw movement also

optimal elevation of the floor of the olfactory chamber which enables rosette to get completely bathed by water current.

The ecological coefficient is calculated so as to determine the relative development of olfactory faculty in relation to optic faculty. The results computed (Table I) show that the olfactory area is much larger than retinal area and so this fish be placed under macrostome group of fishes.

Plate - 1. Lateral view of head of Q. auratus auratus

ANT. NAS. PORE - Anterior nasal pore

POST. NAS. PORE- Posterior nasal pore

OLF. FP. - Olfactory flap.

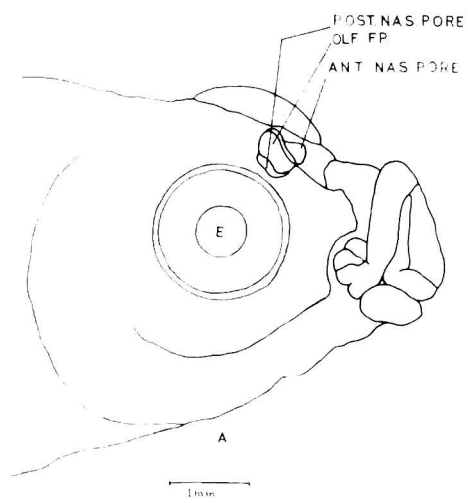

Plate - 2. Rosette of C. auratus auratus in situ.

OLF. RE. - Olfactory rosette.



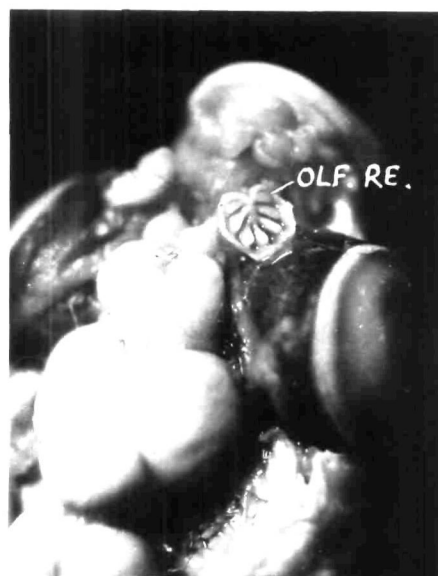

Plate - 3a- (B) - Lateral views of nasal pores.

ANT. NAS. PORE - Anterior nasal pore

POST NAS. PORE - Posterior nasal pore.

(C) Diagram of olfactory rosette

OLF. CHAM - Olfactory chamber

RP. - Raphe

OLF. LA. - Olfactory lamella

**(D) Diagrammatic representation of the
lamellae of right rosette.**

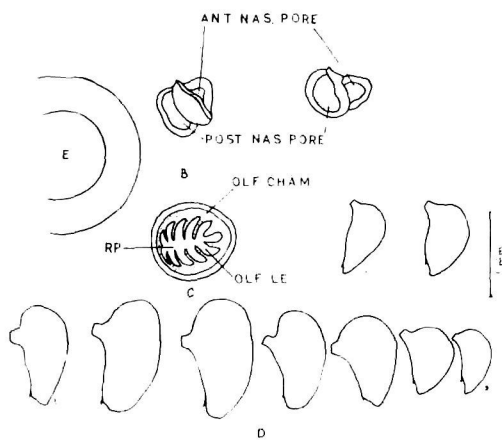

Plate - 3b. Diagram of the brain of G. auratus auratus from the dorsal side to show the relationship of the brain with the olfactory rosette.

CE. - Cerebellum

E. - Eye

OLF. BL. - Olfactory bulb.

OLF. LO. - Olfactory lobe.

OLF. N. - Olfactory nerve.

OLF. RE. - Olfactory rosette.

OP. LO. - Optic lobe.

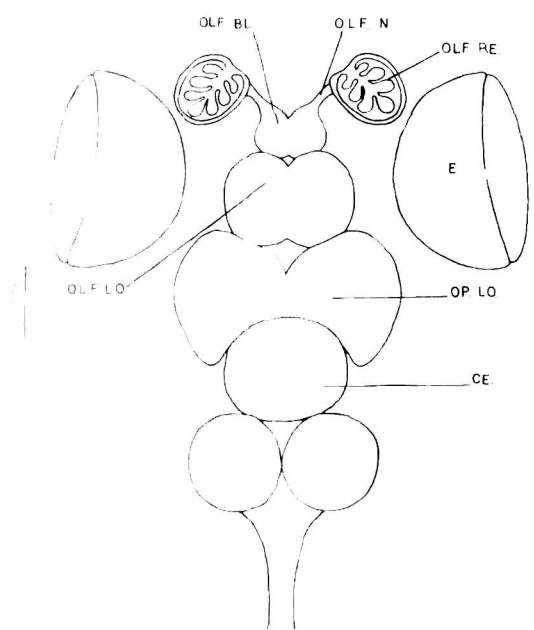

Plate - 4. Lateral view of skull of C. auratus auratus showing the position of olfactory rosette.

ART. - Articular
ANG. - Angular
BRSTG - Branchiostegial
DEN. - Dentary.
DSPH. - Dorsosphenoid.
ENT. - Enteropterygoid
FRONT - Frontal
HYO. - Hyomandibular
IOP. - Inter opercular
LAC. - Lacrymal
MAX. - Maxilla
MPT. - Metapterygoid
NAS. - Nasal
OLF. CHAM. - Olfactory chamber
OS. - Orbitosphemoid
OP. - Opercular
PRE. OP. - Pre opercular
PRE. F. - Pre frontal
PRE. MAX - Pre maxilla
PA. - Parietal
PS. - Parasphenoid
PTG. - Pterygoid
QUAD. - Quadrate
SUB. OR. - Sub orbital
SOP. - Supra orbital

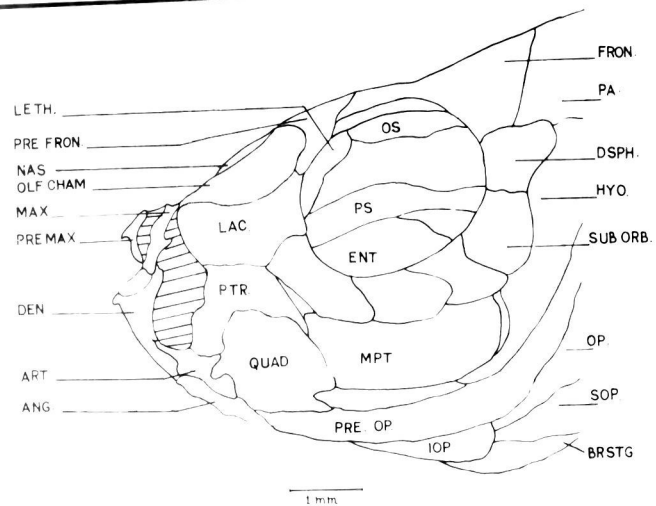

Plate -5. Diagram showing the olfactory chamber of G. auratus auratus. Arrows indicate probable route of water circulation.

ANT. NAS. PORE. - Anterior nasal pore
OLF. FP. - Olfactory flap.
OLF. RE. - Olfactory rosette.
OLF. CHAM. - Olfactory chamber
POST. NAS. PORE. - Posterior nasal pore.

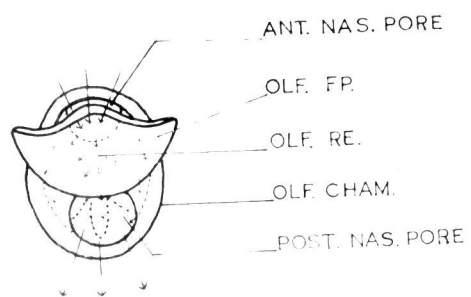

Table - I Q. auratus auratus

Sl. No.	Standard length	Total length	Number of lamellae Rosette		Length of Mesen- cephalon	Length of Telence phalon	Ecological coefficient through lobes Length of Telen. Length of Mes.	Retinal area of eye	Olfactory area of both rosette	Ecological coefficient olfactory area retinal area x 100
			Right	Left						
1.	32	55	9	9	1.755	1.989	113.40	6.76	47.0	352.85
2.	30	49	7	7	1.638	1.872	114.28	5.673	38.6	344.64
3.	21	38	7	7	1.304	1.755	134.58	4.29	16.18 x 2 = 32.36	377.00
4.	29	35	7	7	1.404	1.638	116.66	4.736	53.62	333.00
5.	21	38	7	7	1.404	1.872	133.33	4.29	16.81	391.84

Olfactory organs of Mollienesia Sp.:-

A pair of olfactory chamber (OLF.CHAM) lies on the antero-dorso-lateral side and each chamber communicates outside by an anterior and posterior apertures (Plate 6). The former is tubular projecting externally in the form of broad circular tube while latter is non-tubular and non-valvular lying on the surface of intergument. Anterior nasal tube is present on the extremity of the snout. The anterior aperture (ANT.NAS.PORE) is elliptical while posterior (POST.NAS.PORE) gets inwardly curved. The former rests on a tube. The chromatophores (CHR) are numerous which lie scattered on the entire olfactory chamber leaving the border of nasal pores.

After removing carefully the muscles and the bony components of the cranial vault leads to the exposition of the olfactory rosette and brain of the fish (Plate 7). Each olfactory chamber is triangular in shape. The olfactory rosette occupies almost the entire chamber (Plate 8). Dorsally and dorso-laterally the olfactory rosette appears to be slit like and triangular respectively. The lamellae are wanting in the rosette. The entire rosette under high magnification shows numerous patches or areas which are formed by the lining of the connective tissue.

The rosette and olfactory bulb get joined by the olfactory nerve (OLF.N.) but olfactory bulb (OLF.BL.) and olfactory lobe (OLF.LO) are directly attached with one another

showing sessile condition. Each olfactory nerve traverses through tunnel lying in the pre-frontal-lateral ethmoid and then joins with the olfactory bulb traversing through parasphenoid and desmosphenoid. The olfactory lobes get enormously enlarged and lie in front of the optic lobes (OP.LO).

The olfactory pit is formed by the lacrymal; lateral ethmoid (LETH); a part of parasphenoid (PS) and supra-orbital (SUP.ORB.) cranial components. The frontal (FRO) and pre-frontal (PREFRO.) dorso-laterally and maxilla (MAX.) anteriorly contribute to form the olfactory pit (Plate 9). The roof and the floor of the olfactory pit is formed by the nasal; palatine and anterior extension of the parasphenoid (PS.) when kinematics of jaw movement is considered, it was found that the olfactory chamber shows variation in relation to jaw movement. This involves the movement of the ethmoid and lacrymal along with slight elevation of palatine bones. When carrine particles are placed on the anterior pore they then reach into the olfactory chamber where they get circulated over the rosette by means of cilia and then pass out through the posterior nasal pore. *Mollanania* Sp. is an isosmate where cilia are involved in the circulation (Plate 10).

The ecological coefficient values when obtained after calculating areas of both retinae and olfactory rosette (Table II) it was found that the area of retinae is higher than that of olfactory rosette placing this fish under microsmat type

Plate- 6. (A)- Lateral view of head of Mollipasia Sp.

ANT. NAS. PORE. - Anterior nasal pore.

POST. NAS. PORE - Posterior nasal pore.

(B) Lateral view of Anterior nasal tube and posterior pore.

ANT. NAS. PORE - Anterior nasal pore.

POST. NAS. PORE - Posterior nasal pore.

E. - Eye.

CHR. - Chromatophores.

(C) Diagram of olfactory rosette.

OLF. CHAM. - Olfactory chamber.

OLF. RE. - Olfactory rosette.

Plate -7. Diagram of the brain of Mollinaspia Sp.
from dorsal side to show the relation-
ship of brain with the olfactory rosette.

CE. - Cerebellum.

E. - Eye.

OLF. BL. - Olfactory bulb.

OLF. LO. - Olfactory lobe.

OLF. N. - Olfactory nerve.

OLF. RE. - Olfactory rosette.

OP. LO. - Optic lobe.

Plate - 8. Rosette of Mollanassa Sp. in situ.

OLF. RE. - Olfactory rosette.



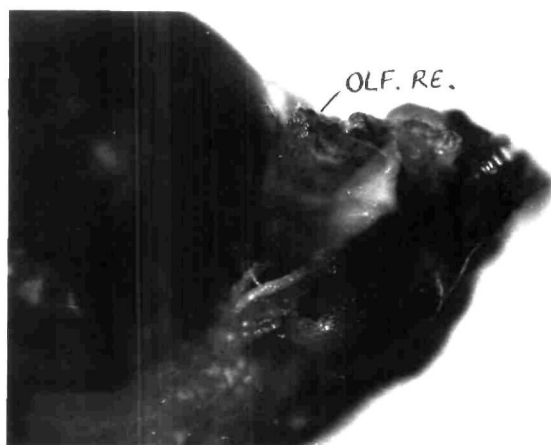

Plate - 9. Lateral view of skull of Mollianesia Sp.
showing the position of olfactory rosette.

ART. - Articular.
ANG. - Angular.
DEN. - Dentary.
DSPH. - Dersphenoid.
ETH. - Ethenoid.
LETH. - Lateral ethenoid.
FRONT. - Frontal.
HYO. - Hyomandibular.
MAX. - Maxilla.
MPT. - Metapterygoid.
OLF. CHAM. - Olfactory chamber.
PRE. OP. - Pre opercular.
PRE. FRON. - Pre frontal.
PRE. MAX. - Pre maxilla.
PA. - Parietal.
PS. - Parasphenoid.
PTR. - Pterygoid.
QUAD. - Quadrate.
SUB. ORB. - Sub orbital.

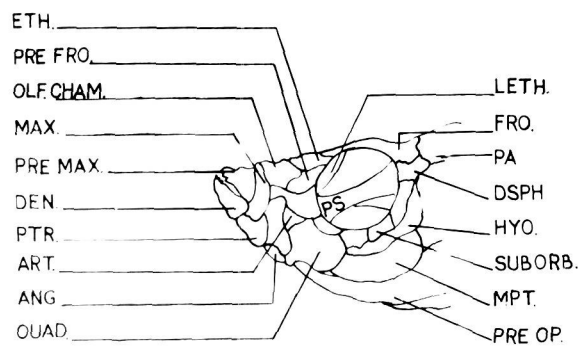

Plate - 10. Diagram showing the olfactory chamber of Mollinnesia Sp. Arrows indicate probable route of water circulation.

ANT. NAS. PORE - Anterior nasal pore.

ANT. NAS. TUBE - Anterior nasal tube.

OLF. RE. - Olfactory rosette.

OLF. CHAM. - Olfactory chamber.

POST. NAS. PORE - Posterior nasal pore.

1 mm

Table - II *Molliensala* Sp.

Sl. No.	Standard length of fish (mm)	Total length of fish (mm)	Length of Mesencephalon (mm)	Length of Telencephalon (mm)	Ecological coefficient of brain lobe $\frac{\text{Length of Telencephalon}}{\text{Length of Mesencephalon}} \times 100$	Retinal area of both rosette (mm) ²	Olfactory area of both rosette (mm) ²	Ecological coefficient $\frac{\text{Olfactory area}}{\text{Retinal area}} \times 100$
1.	31	37	1.287	1.053	81.81	6.96	1.622	25.21
2.	34	40	1.404	1.170	83.33	8.59	2.183	23.30
3.	25	30	1.170	1.053	90.00	5.50	1.387	25.21
4.	25	30	1.053	0.936	88.88	5.50	1.364	25.19

The histology of olfactory organs of G. auratus auratus :-

In G. auratus auratus each lamella splits into a central core or submucosa and peripheral zone. The central core is composed mainly of reticular and collagen connective tissues. The peripheral zone or mucosa consists of pseudostratified columnar and ciliated epithelium. A basement membrane separates the central core from mucosal layer. Below the sensory epithelium lies a few cell layer loose basal zone. (Plate - 11 & 12)

Cells of the olfactory lamella :- The olfactory epithelium consists of supporting or sustentacular cells, receptor cells or neurons, basal cells and goblet or mucous cells. The receptor and supporting cells get arranged in groups similar to those of taste buds.

The supporting cells :- Two types of supporting cells are distinguished - ciliated and non-ciliated. Each supporting cell possesses a large nucleus with clearly visible nucleolus and chromatin material. The nuclei of supporting cells lie at the lower half of the cell. The large and columnar distal ends of supporting cells reach the superficial surface and the cilia are given out through the basal bodies on the peripheral layer of the cell. The ciliated supporting cells are more common and occupy alternate position with respect to receptor cells.

The receptor cells :- The non-ciliated receptor cells bear rounded nuclei lying in the lower half of the cells. The

dendrites of the receptor cells reach upto free surface. Few axons of adjacent receptor cells join together and form folium olfactorium. This extends above the basal membrane to join the non-medulated nerve at the raphe.

The goblet cells :- These are intercepted in the epithelial layer. These mucous secreting unicellular cells vary in size and open at epithelial linings. These cells lie scattered basally with flattened nuclei.

The basal cells :- They are numerous and lie in between basement membrane and lower portion of mucosa. They bear minute nuclei which are not arranged in group and also show division.

The submucosa or central core :- The submucosa gets separated by well defined basement membrane. It consists of collagen and connective tissue. Nerve fibres, blood vessels, fibroblasts and lymphatic cells are also seen.

**Plate - 11. Vertical section of the olfactory lamella
of Q.auratus auratus x 400**

BA. M. - Basal membrane.
CON. T. - Connective tissue.
CL. - Cilia.
CE. CO. - Central core.
G. - Goblet cell.
RC. C. - Receptor cell.
SUP. C. - Supporting cell.
SUP. Z. - Supporting zone.
SEN. Z. - Sensory zone.

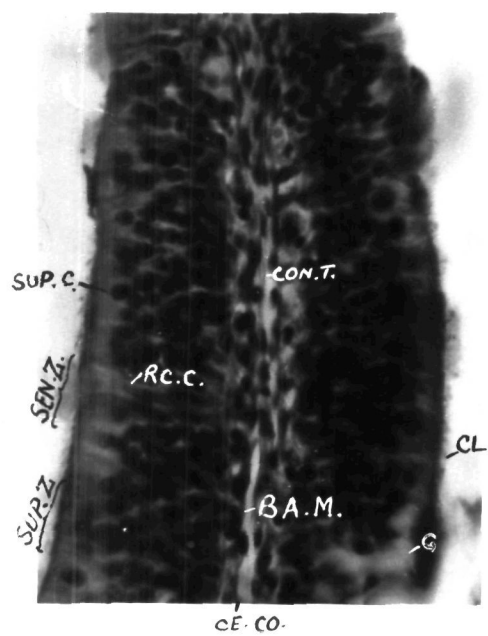

Plate - 12. Details of olfactory lamella of
C. auratus auratus x 4000

G. - Goblet cell.

RC. C. - Receptor cell.

SUP. C. - Supporting cell.

S.F. - Sensory fibre.



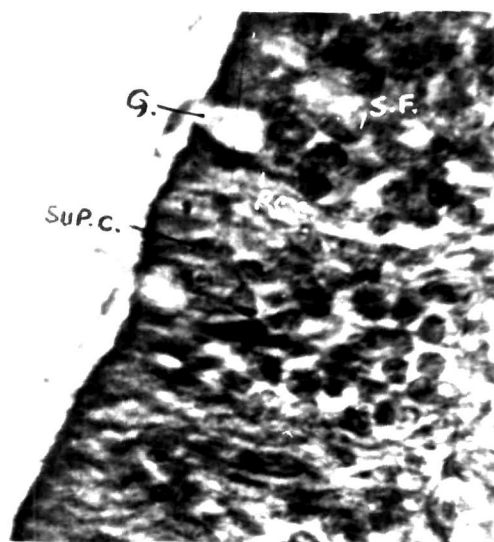

Histology of the Liver of Q. auratus auratus :-

The main hepatic structure includes liver parenchyma and blood vessels. The parenchymatous cells forming cords lie irregularly and get separated by blood channels. The liver cells are polyhedral in shape with prominent peripheral lining. Each cell bears a central nucleus with clear nuclear membrane. Some hepatic cells are binucleate. The hepatic sinusoids are present in between hepatic cords. Each sinusoid consists of an outer peripheral connective tissue and an inner lining of endothelial cells. (Plate - 15)

Histology of liver of Mollisnasia Sp. :-

The hepatic parenchyma of Mollisnasia Sp. consists of continuous masses of cells forming cords. Blood sinusoids lying frequently between hepatic cords are lined by endothelial cells. They also get covered by connective tissue. A single sinusoid often joins with the other by transverse connection. Polyhedral hepatocytes with a well defined cell membrane bears a well defined centrally located nucleus with dense cytoplasm. Portal veins get surrounded by the exocrine pancreas to represent a diffused pancreas. The large pancreatic cells with dark stain are also seen. (Plate - 16)

Plate - 15. Liver tissue from control fish
(C. auratus auratus) x 400

CV. - Central vein.

HT. - Hepatic tissue.

S. - Sinusoids.

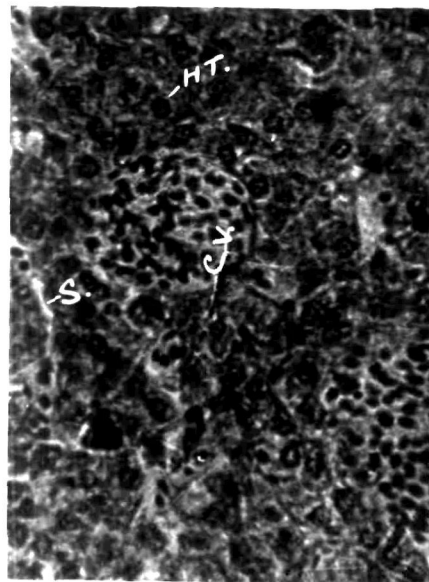

Plate - 16. Liver tissue from control fish
(Mollisanaia Sp.) x 400

HT. - Hepatic tissue.

S. - Sinusoids.



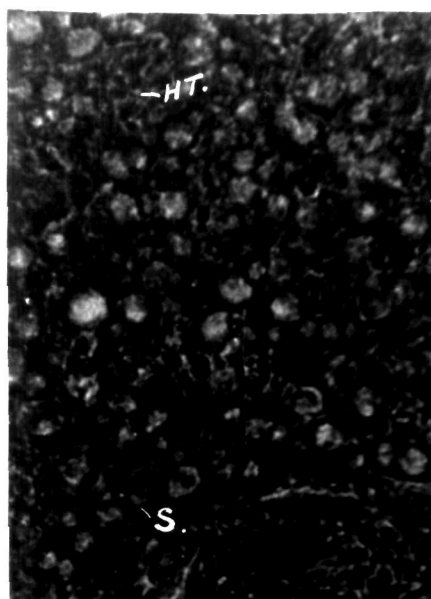

Histopathology of olfactory organs of C. auratus auratus :-

Fish exposed to .01 ppm Copper sulphate :

The olfactory epithelium gets inflamed. The entire olfactory rosette is covered by the thick layer of mucus. The goblet cells undergo swelling. (Plate - 13)

Fish exposed to .001 ppm Copper sulphate :-

The mucous cells get shrunk due to excess mucous secretion. Some of the epithelial cells show intense vacuolization, and lead to disruption in the cytoplasm. The matrix of medullary zone undergoes swelling with dilated blood vessels. (Plate - 14)

Plate - 13. Olfactory lamella from fish (*G. auratus auratus*)
subjected to .01 ppm copper sulphate x 400

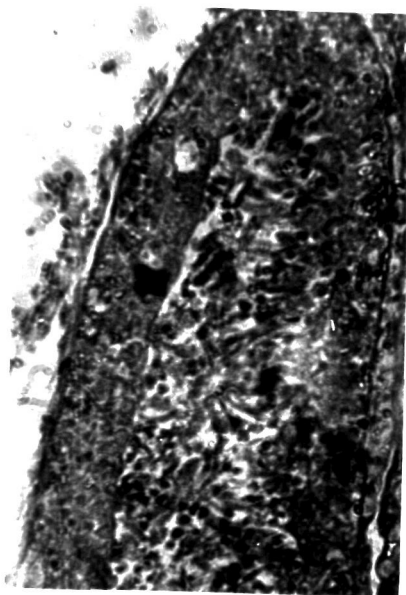

Plate - 14. Olfactory lamella from fish (C. auratus auratus)
subjected to .001 ppm copper sulphate x 400



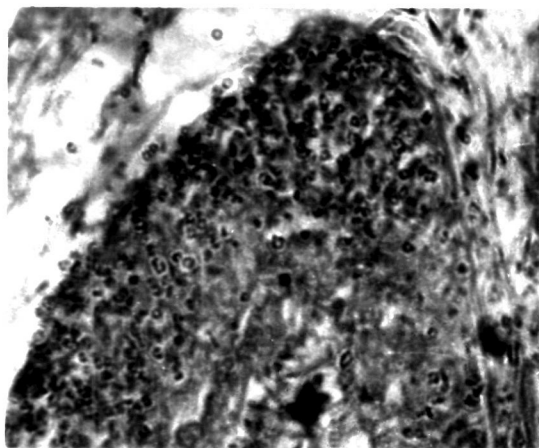

Histopathology of liver of G. auratus auratus :-

Fish exposed to .01 ppm Copper sulphate :-

Specimens exposed to acute concentration of copper sulphate show effects of toxicity on the liver of A.

G. auratus auratus. Architectural deformation is observed due to the inflammation. The hepatocytes show partial vacuolization due to the precipitation of cytoplasm which accumulates in the granular material. The nuclei of hepatic cells become swollen and appear to be pyknotic. The sinusoids also undergo degeneration. (Plate - 17)

Fish exposed to .001 ppm Copper sulphate :-

The changes here appear to be more prominent. Some of the hepatocytes become completely and some become partially vacuolated. The nuclei migrate towards the periphery of cells. The migratory activity is due to the result of precipitation of the cytoplasm leading to vacuolization. Some nuclei bear dense particles with less clear nucleoli in the granular material. The cells in the neighbourhood of the sinusoids are more prone to disintegration. The spaces of blood sinusoids do not fill the entire cavity suggesting the decreased blood supply. (Plate - 18)

Plate - 17. Liver tissue from fish (Q. auratus auratus)
subjected to .01 ppm copper sulphate .x 400

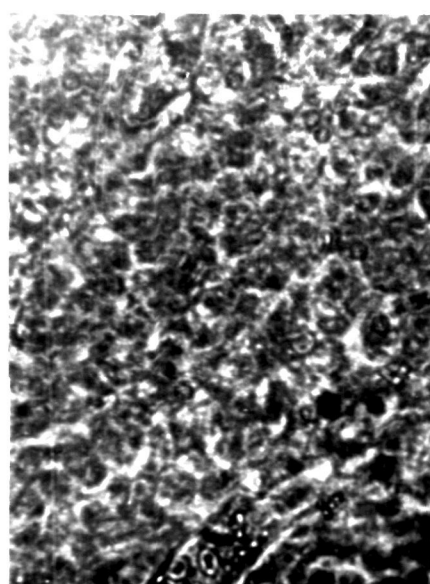

Plate - 18. Liver tissue from fish (C. auratus auratus)
subjected to .001 ppm copper sulphate x 400



Histopathology of liver of Mollienesia Sp.

Fish exposed to .01 ppm Copper sulphate :-

The liver of Mollienesia Sp. when exposed to acute level of copper salt concentration the following diagnostic changes have been observed.

The hepatocytes undergo swelling with condensed cytoplasm. The portal vein shows coagulation of blood. The pancreatic acinar cells lying in the vicinity of the veins become more effected than those of the hepatocytes. The cordal arrangement seems to be crumpled due to swollen and stretched hepatocytes. The nuclei of hepatocytes become large. The deleterious effect appears due to the accumulation of coagulated blood which gets dark stained. (Plate - 19)

Fish exposed to .001 ppm Copper sulphate :-

The vacuolization of hepatocytes causes serious effects which result in the total disruption of hepatic cords. Some of hepatocytes become completely while others are partially vacuolated. This leads to the forced shifting of nuclei towards periphery and may, therefore, be due to the precipitation of the cytoplasm. Nuclei get shrinked. The sinusoids also undergo disintegration. The hepatocytes in the neighbourhood of the sinusoids are liable to more toxic hazards than the central ones (Plate - 20)

Plate - 19. Liver tissue from fish (Mollipania Sp.)
subjected to .01 ppm copper sulphate x 400



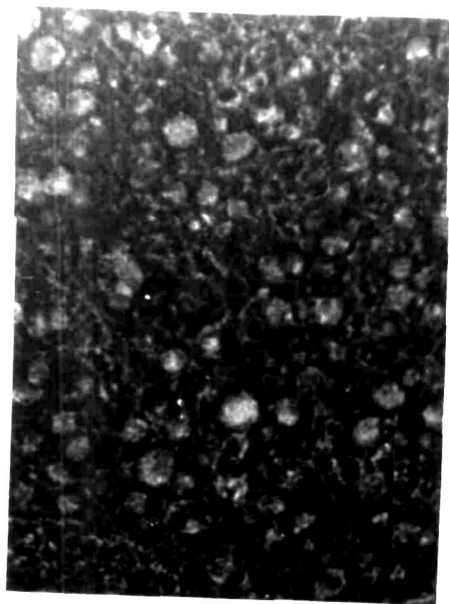

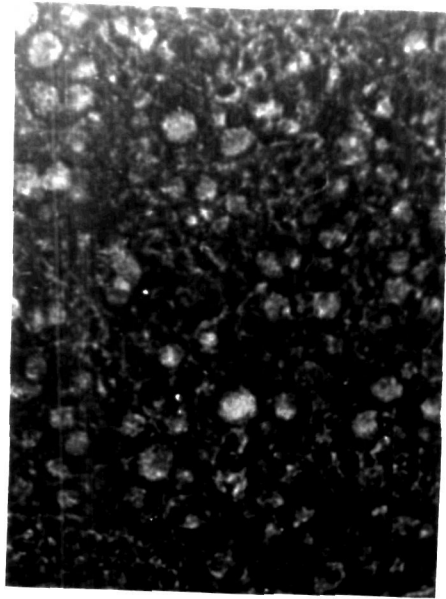

Plate - 20. Liver tissue from fish (Mollanessia Sp.)
subjected to .001 ppm copper sulphate x 400



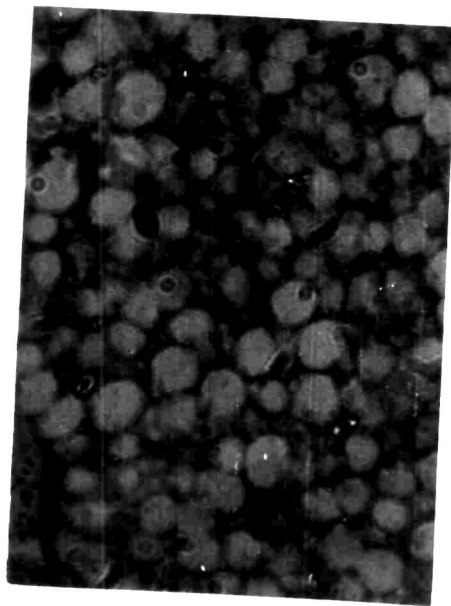

DISCUSSION

The paired olfactory chambers of Q. auratus auratus are enclosed in the ethmo-palato-maxillary complex and are also supported by the lacrymal and frontal dorso-laterally and maxilla anteriorly. In Hollienesia Sp., the floor of the olfactory chamber is formed by ethmoid while the remaining parts of the chamber are supported dorso-laterally and antero-posteriorly by palatine and lacrymal; maxilla and prefrontal respectively. In Q. auratus auratus olfactory chamber lies dorso-laterally in front of eyes while in Hollienesia Sp. it gets shifted laterally. The location of the olfactory chamber in both the fishes under investigation are found to be in line as suggested by Burne (1909). According to him "The olfactory chamber occupies a constant and fixed position with regards to the bones of the skull". Kapeer and Ojha (1972, 1973) and Rehmani and Khan (1977) also reported regarding the location of the olfactory chamber in cyprenoid and siluroid fishes and Anabantoid fish (Anabas testudineus) respectively and agreed with the findings of Burne (1909) but Sharma (1978) reported that the olfactory chamber is formed mainly by palato-ethmoidal complex in Heterostichus heterostichus and Erichthys savala.

There are two nasal openings in both Hollienesia Sp. and Q. auratus auratus. In former the anterior nasal opening is in the form of small nasal tube while latter bears a rim

around the anterior nasal pore and terminates where the flap originates. According to Bateson (1889) and Ojha & Kapoor (1972) the olfactory surface is relatively much more developed in those fishes having tubular anterior opening. The findings of the present author with reference to Mollienasia Sp. do not lead support with the observations of Bateson (1889) and Ojha & Kapoor (1972) because Mollienasia Sp. having tubular opening bears less developed olfactory faculty and be categorized as micrognath. The similar investigations have also been reported by Rehmani (1979) in G. fasciatus and H. nandus. According to Hara (1975) the elongated olfactory chambers are the characteristics of macrognath fishes where anterior and posterior nasal openings are invariably situated at some distances such as morays and eels.

The oval posterior opening is larger in size than the anterior in G. suratus suratus whereas in Mollienasia Sp. it is crescentic in shape and lies posterior to the olfactory chamber. The size and the shape according to Burne (1909) of posterior nostril vary significantly in different species. The presence of a single nostril has been reported by Sharma (1978) in T. naja. According to him the formation of this nostril is due to the elevation of the olfactory floor disrupting the bridge of the two nostrils. Ravi and Khan (1980) observed the complete absence of olfactory chamber in T. naja but reported the presence of olfactory organs which are

represented by well developed olfactory flaps on either side of head. This is in agreement with the findings of Burne (1909). According to him a cavity may be everted and the organ is transformed to a bifoliate tentacle in Tetradons (Weidersheim and Tate regan). Perception of olfactory sense is received by the hexagonal areas present on the flap which remains in contact with water. This may probably be due to ecological needs rather than of any phyletic significance.

Numerous workers on the shape and size of olfactory rosette have classified the fishes. Bateson (1889) and Burne (1909) hold that oval shaped rosette is most common in fishes. The oval shaped rosette with raphe is present in G. ANKARA ANKARA and be classified under Bateson (1889) rosette type 3 (Rosette column).^I The rosette of Mollanagia Sp. is triangular shaped and does not fall in any group as suggested by Bateson (1889) and Burne (1909). The presence of triangular rosette has also been reported in Xiphosoma hillari by Meek et al. (1976 a). Mollanagia sp. and X. hillari are exclusively surface feeders and thrive in similar habitat. The entire rosette bears irregular sensory areas which get demarcated by non sensory connective tissue.

Tiesman (1954) distinguished the fishes on the basis of optical and olfactory faculties. According to him the fishes having predominantly developed sense of olfaction rather than sense of vision are grouped under macromates.

Q. auratus auratus can be placed under group of macrosmate fishes (2) Fishes with enormously developed sense of vision than that of olfaction be included in microsmate. Mollienesia sp can be grouped under this category. (3) Fishes with equally developed sense of vision and olfaction are grouped under eye-nose fishes. Moreover, Tieschman (1954) suggested that the fishes with oval rosettes be included under eye-nose fishes. The present findings contradict the above generalisation because Q. auratus auratus is a macrosmate with a oval rosette. This generalisation of Tieschman (1954) in the author's view seems to be quite immature as he generalised his observations on fewer number of specimens.

Q. auratus auratus bears a nasal flap between the anterior and posterior nostrils. The small flap does not cover the entire anterior pore and thus probably helps to reflect water towards the anterior pore. Johnson & Brown (1962) reported similar structure in Sebastodes melanops. The posterior nasal opening of Mollienesia Sp. is devoid of a valve which is generally absent in fishes having tubular anterior openings (Tieschman, 1954; Ojha & Kapoor, 1972).

The rosette of Q. auratus auratus possesses a raphe which is a thick up folding of epithelial floor of the chamber and gets innervated by olfactory nerve. Burne (1909) studied 52 genera and reported the presence of raphe in 42 genera.

Branson (1963) termed raphe as central lamella. Rehmani (1979) observed that raphe less fishes have less number of lamellae and according to him "The number of olfactory lamellae become restricted due to absence of raphe and generally but not always - such fishes are microsmate".

C. auratus auratus has nine lamellae (when 32 mm total length) in one rosette. The number of lamellae increases with size of fish. Similar observations were also reported by Tiechman, 1954; Pfeiffer, 1963; Kleer Koper, 1969; Doving et al. 1977 and Rehmani, 1979. Pfeiffer (1963) observed the increase in the number of lamellae with the growth of the fish and after it their number become constant upto certain extent. Rehmani and Khan (1977) found that there is no correlation between number of lamellae and size of Anabas testudineus. Devitsyena (1972) revealed that number of lamellae remain relatively constant and is a species characteristics. Moreover, he pointed out that increase in receptor surface is due to increased area of individual lamellae and not their number. Rehmani (1979) suggested that addition of further lamellae takes place only in immature specimens for the purpose to increase in surface area of sensory epithelium but after achieving full complement of lamellae the increase in surface area is mainly due to the enlargement of the individual lamella. The inter-lamellar space is kept constant due to the growth of raphe. Doving et al. (1977) termed these as 'Thumbs' which occur at dorso-lateral end of lamellae.

The accessory nasal sacs are absent in both the fishes under investigation. Kyle (1899) reported that accessory sacs are present in sedentary and semi sedentary fishes. Bertmar (1969) and Kapoor & Ojha (1972 a) also find an accord with above view and reported that an accessory sac is a necessity to sedentary life. Burne (1909) contradicted the Kyle's (1899) suggestion and concluded that there exists no correlation between accessory sac and the habit of the fish. Further he pointed out that the accessory sac is a structural advancement in those fishes which show advanced trend in their development. Bertmar (1969) observed accessory sacs in primitive actinopterygians and fossil crossopterygians and suggested that sacs are primitive specialization. Rehmani (1979) reported that the presence or absence of accessory sac(s) in fishes could not be explained by ecological or phyletic considerations. He pointed out that the presence of accessory sac(s) depends on the general configuration of the head. Further he pointed out that the presence of accessory sac generally depends on the protrusibility of mouth. But this suggestion is also debatable because C. auratus auratus having protrusible mouth is without accessory sac.

Hara (1975) described three types of nerve attachment in fishes (1) the bulb is closely located to the nose, the olfactory nerve is short and long tract is present (pedunculate) (2) the bulb is closely attached to the

hemisphere of brain so as to form long olfactory nerve (nasilla) (3) the position of the bulbis intermediate between nose and brain (intermediate). Both *G. auratus auratus* and *Mollisnesia* Sp. fall under the second category of Hara (1975). It is suggested that categorisation as proposed by Hara (1975) has therefore, no relevance with regard to macrosmate and microsmate nature of the fishes.

Doving et al. (1977) and Doving & Thomson (1977) reported the mechanism of water circulation in the olfactory chamber. They divided fishes into two groups (i) the water circulation is carried out by ciliary movement of olfactory epithelium (isommate) (ii) the circulation is carried out mainly by pumping action of accessory sacs synchronously with respiratory movement of operculum (cyclosmate). The fishes under investigation are isommate types as they do not have accessory sacs and only cilia take part in water circulation. Rehmani (1979) proposed a third type which he termed as amphismates besides cyclosmates and isommate of Doving et al. (1977). Amphismate according to Rehmani (1979) involves participation of both cilia and sac wall for the circulation of water and is found in *Anabas testudineus* and *G. fasciatus*.

Unidirectional flow of water i.e. entry from anterior and expulsion from posterior nasal opening, is observed in both *G. auratus auratus* and *Mollisnesia* Sp. Doving et al. (1977)

also reported unidirectional flow of water but Johnson & Brown (1962) and Kapoor & Ojha (1973a) found that water enters in olfactory chamber through both the openings and is expelled out through posterior opening (Johnson & Brown, 1962) or through both opening (Kapoor & Ojha, 1973a). Rehmani (1979) contradicted the findings of Kapoor & Ojha (1973a) and suggested unidirectional flow of water in olfactory chamber. He described three factors participating (i) Vibratory movement of cilia produces only antero-posterior water current (ii) hinge type of valve in posterior openings when present, restricts the entry of water through this pore (iii) position of accessory sacs causes direct expulsion of water through ^{pos}terior pore.

The topography of the brain was done to find out relative size of the olfactory bulb, lobes and optic lobes which help to determine the degree of development of olfactory and optical faculties. Davis & Miller (1967) reported the significance of their development reflecting the capacity of these faculties. Tieckman (1954) and Devitayana (1972) considered ratio of mesencephalon and telencephalon to calculate the ecological coefficient but Rehmani (1979) considered only percentage ratio of both the foregoing parts to find out the ecological coefficient in numerous fishes. The author adopted Rehmani's (1979) modifications over

Tiechman (1954) and Devitsayana (1972) method in the present work. The ecological coefficient when calculated in C. auratus auratus and Molliesia Sp. was termed to be macromat and micromat respectively.

The structure of olfactory epithelium has been described by various workers (Branson, 1963; Bertmar, 1972a and b; Kapoor & Ojha, 1974; Ojha & Kapoor, 1973; Hara, 1975; Rehmani, 1979 and Rehmani & Khan, 1980). Generally the olfactory lamellae of all fishes possess two layers; a central core or submucosa and outer sensory mucosa. The mucosal layer of C. auratus auratus consists of supporting cells, receptor cells and goblet cells with a proximal lining of basal cells which get separated by a basal membrane from a central core. Both ciliated and non-ciliated supporting cells are present. Former bear prominent cilia while latter are without cilia. The ciliated supporting cells are divisible into cilia bearing distal broad and proximal narrow ends which extends upto the basement membrane. In C. auratus auratus the supporting and receptor cells get arranged in groups. Bertmar (1972a & b) also observed grouping of supporting cells and reported that there is no difference between two types of cells and also have no relevance to olfaction except some nutritional significance. Rehmani & Khan (1980) discussed the functional significance of grouping of different type of cells in A. testudinous. Besides nutritional and complex

secretory function, the cells also help to provide a mechanical support to the existing sensory cells (Bertmar, 1972b) and their cilia help in the circulation of mucus and water (Bertmar, 1972b; Doving & Thomassen, 1977; Doving *et al.*, 1977). The sensory cells bear cilia (Zieske *et al.*, 1976; Yamamoto & Ueda 1977, 1978). The occurrence of non ciliated supporting cells in between the ciliated sensory cells are mainly for the purpose to avoid interference in the ciliary movement.

The receptor cells are confined in group. S. Holl (1965) reported three types of distribution of sensory cells (i) continuous except for dorsal part (ii) separated in larger areas between the lamellae (iii) dispersed in small areas. The arrangement of receptor cells in *G. auratus auratus* is similar to third type. The dendritic supply of receptor cells is formed by neurons which directly unite to form non medulated nerve, such type of axon is also reported by Ziesk *et al.* (1976) and Yamamoto & Ueda (1978b). However, Kapoor and Ojha (1972) and Ojha & Kapoor (1973) observed secondary neurons in *Channa punctatus* and *Laboe rohita* but Rehmani & Khan (1980) contradict the presence of secondary neurons in case of *Anabas testudineus*.

The mucus secretory cells are interspersed among the epithelial cells as observed by Ojha & Kapoor (1973) and Holl (1975). However, several workers (Branson, 1963; Singh, 19 and Rehmani & Khan, 1980) reported their absence in the olfactor epithelium. The basal cells are rounded or oval in shape with small nuclei and lie just above the basal membrane in

C. auratus auratus. These indifferentiated cells may form the receptor cells (Graziadi & Metcalf, 1971) or supporting cells (Gordier, 1964) or both types of cells (Hara, 1975).

Ojha & Kapoor (1973) described gradual transformation of basal cells into supporting cells. Rehmani and Khan (1980) also reported aggregation of these cells in A. testudineus at the places where they may give rise to secondary lamellae.

In pollutant treated C. auratus auratus, the mucus cells of olfactory epithelium get shrunk and the epithelial cells show disruption in the cytoplasm due to vacuolization. Kleerekoper (1972, 1973) reported that gold fish responds to sub-lethal doses of copper (11-17 ug / lit) and the degree of damage depends on the steepness of concentration and duration of testu. Gardner et al. (1974) reported that the pathological lesions in the olfactory epithelium are different to each metal. The swollen condition of matrix of medullary zone is seen in C. auratus auratus which is in agreement with the findings of DiMichele and Taylore (1978). According to them the damages to sensory tissue are not solely due to direct contact to toxic substances but also due to the changes in the blood composition. The toxic effects of copper sulphate are lesser in olfactory rosette in comparison to other organs of C. auratus auratus. This is because the fishes when subjected to toxic environment, the rate of respiratory movement decreases and is synchronous to that of jaw movement. Moreover, the secretion of mucus also forms a barrier with respect to toxic

The fishes under investigation when treated with pollutant show toxic effects on the body organs. As regards hepatic region the lesions in general are characterised by the destruction of the cytoplasmic material of hepatocytes and their consequent vacuolization. A gradual increase in the damages is noticed with larger duration of exposure along with the necrosis of hepatocytes and coagulation of blood in sinusoids. Similar changes are observed by Kendall (1975) in channel cat fish and Malevski *et al.* (1975) in rainbow trout. The higher extent of damages in hepatocytes lying in the vicinity of sinusoids is probably due to the presence of toxic substances in the incoming blood. Baker (1969) reported that copper initially induces haemolytic anaemia and further changes in liver are secondary effects in the Pseudopleuronectes americanus.

Mukhopadhyaya & Dehadrai (1977) observed increase in the cytochrome, P-450 content due to exposure of Malathion, which is known to be associated with the increase in metabolic activity of Mono-oxygenase system to metabolic exteraneous compounds. This induction of metabolic enzymes may enhance the normal rate of detoxification of exteraneous components. Dalela *et al.* (1978) reported the decrease in the activity of acid phosphatase in liver at sub-lethal doses of Thiodon. They suggested that their biochemical changes may cause hazard in hepatic region due to the incoupling of phosphorylation following intoxication of pollutant.

SUMMARY

The olfactory chamber in *C. auratus auratus* and *Mollienesia* Sp. lie antero-dorso-lateral position with respect to eye. Each olfactory chamber opens outside by an anterior and the posterior pore. In *Mollienesia* Sp. the anterior pore is tubular while in *C. auratus auratus* a rim is present. In *C. auratus auratus* a nasal flap is found which deflect water towards the anterior pore. No relationship is established between the presence of a tubular opening and macrostomat nature of the fish. The shape of rosette is oval in *C. auratus auratus* and triangular in *Mollienesia* Sp. The olfactory rosette of *C. auratus auratus* is placed under Bateson's (1889) rosette type 3 and Burne (1909) rosette column I.

The number of lamellae increases with the size of the fish in *C. auratus auratus*. A central raphe is also present in *C. auratus auratus*. The olfactory rosette of *Mollienesia* Sp. is fleshy textured and devoid of lamellae. Accessory nasal sacs are absent in both fishes. No ecological or phyletic correlation is found between the presence or absence of the accessory sacs. The unidirectional flow of water current is present in *C. auratus auratus* and be categorised under isostomat

The olfactory chamber in *C. auratus auratus* splits up due to linguiform process, into central and peripheral parts. The olfactory areas are found to be 47 mm^2 (55 mm TL) and 1.62 mm^2 (37 mm TL) in *C. auratus auratus* and *Mollienesia* sp.

respectively. C. auratus auratus is macrosmat while Mollienesia Sp. is microsmat and can be placed under Tiechman's (1954) group 3 and group 1, respectively. The olfactory nerve of both C. auratus auratus and Mollienesia Sp. is sessile type.

Histologically, the olfactory epithelium of C. auratus auratus is composed of receptor cells, supporting cells, basal cells and goblet cells. The neurons run in the central lamellar space and form dendritic supply to the olfactory epithelium. The goblet cells are interspersed in the olfactory epithelium. The neurons unite to form the olfactory nerve which establishes a synaptic contact with the olfactory bulb. The hepatic parenchyma of Mollienesia Sp. and C. auratus auratus consists of continuous masses of cells forming cords which get separated by blood sinusoids. Polyhyal hepatocytes possess a well defined cell membrane and nucleus.

The pollutant induced histopathology of the olfactory rosette of C. auratus auratus show that the goblet cells are more severely effected and the epithelial cells exhibit disruption in cytoplasmic material due to vacuolization.

The hepatocytes of copper sulphate treated fishes show vacuolization and condensation of cytoplasm. A gradual increase in damages is noticed with larger duration of exposure alongwith necrosis of hepatocytes and coagulation of blood in sinusoids.

LITERATURE CITED

- Aminikutty, C.K. & M.S. Rege (1976)- Effect of acute & chronic exposures to pesticides, Thiodon E.C. 35 & Agallol '3' on the liver of Widow Ietra Gymnecorhynchus ternetzi (Boulenger). Indian J. Ex. Biol., 15 : 197-200.
- Baker, Jeremy T.P. (1969) - Histological and electron microscopical observations on copper poisoning in winter flounder (Pseudopleuronectes americanus). J. Fish. Res. Bd. Canada. 26: 2785-2793
- Bateson, W. (1889) - The sense organs and perception of fishes with remarks on supply of bait. J. Marine Biol. Assoc. 1: 225-256.
- Berge, L.S. (1940) - Classification of fishes both recent and fossil. J.W. Edwards. Ann Arbor, Michigan.
- Bertmar, G. (1969) - The vertebrate nose, remarks on its structural and functional adaptation and evolution. Evolution 23: 131-152.
- Bertmar, G. (1972a) - Scanning electron microscopy of olfactory rosette in sea trout. Z. Zellforsch. 128: 336-346.
- Bertmar, G. (1972b) - Labyrinth cells, a new cell type in vertebrate olfactory organs. Ibid. 132: 245-256.
- Bhattacharya, S. and Mukherjee, B. (1975) - Toxic effects of endrin on hepatopancreas of Teleost fish clarias batrachus. Indian J. Ex. Biol. 13(2): 185-186.
- Branson, B.A. (1963) - The olfactory apparatus of Hybopsis gelida (Girard) and Hybopsis astivalia (Girard). J. Morph. 113: 215-229.
- Burne, R.H. (1909) - The anatomy of olfactory organ of Teleost fishes. Proc. Zool. Soc. (London) No. 2: 610-663.

- Cordier, R. (1964) - Sensory cells. In: The cell, Vol. IV, (Brechet and Mirsky, eds). Academic press. N.York.
- Dalela, R.C., Bhatnagar, M.C. & Verma, S.R. (1973) - Histochemical studies on the effect of 'Regor' and 'Thiodon' on the activity of Acid phosphatase in liver, Muscle and Kidney of Channa asotus. Indian J. Ex. Biol. 10: 1099-1102.
- Davis, B.J. & Miller, R.J. (1967) - Brain patterns in minnows of the genus Hybopsis in relation to feeding habits and habitats. Coniex (1): 1-39.
- Desai, A.K. (1978) - Histological studies on the liver of migratory fish Hilisa ilisha and non-migratory Hilisa toli. J. Anim. Morph. and Physiology. 25 (1&2): 119-123.
- Devitsyana, G.Y. (1972) - Morphology of the organs of olfactory in the Gadidae. J. Ichthyology. 12: 994-1002.
- DiMichele, L. & Taylor, M.H. (1973) - Histopathological and physiological responses of Fundulus heteroclitus to Naphthalene exposure. J. Fish. Res. Bd. Canada. 30: 1060-1066.
- Doving, K.B., Dubeis-Dauphin, M., Holley, A. and Jourdan, P. (1971) - Functional anatomy of the olfactory organ of fish and the ciliary mechanism of water transport. Acta. Zool. (Stockh). 52: 245-255.
- Doving, K.B. & Thommesen, G. (1977) - Sense properties of fish olfactory system. In: olfaction and taste VI, Paris 1977 : 175-183.
- Dubale, M.S. & Punitashah (1979) - Histopathological lesions induced by Malathion in the liver of Channa punctatus 17: 693-697.
- Gardner, G.R. & Lahoche, G. (1973) - Copper induced lesions in estuarine fish. J. Fish. Res. Bd. Canada 30: 363-369.

- Gardner, G.R. (1975) - Chemically induced lesions in estuarine or marine teleosts. p-657-694 In: Pathology of fishes. University of Wisconsin Press, Madison, WI
- Grazisdei, P.P.G. & Metcalf, J.F. (1971) - Autoradiographic and ultrastructural observations on the frog's olfactory mucosa. Z. Zellforsch. 116: 305-318.
- Hara, T.J. (1975) - Olfactory in fish Prog. Neurobiol. 5 : 271-335.
- Hacking, M.A.; Budd, J. & Hodson, K. (1977) - The ultrastructure of liver of Rainbow trout : Normal structure and modification after chronic exposure of polychlorinated biphenyls Arochlor. 1254. Can. J. Zool. 56: 477-91.
- Hawkes, J.W. (1976) - The effect of petroleum hydrocarbon exposure on the structure of fish tissue. In: Fate & effect of petroleum hydrocarbon in marine ecosystem and organism. Proc. Sym. New York(1976) 115-128.
- Hidaka, I. (1970) - The effects of Transition metals on the palatal chemoreceptors of the carp. Jpn. J. Physiol. 17: 652-666.
- Hidaka, I. & Yakota, S. (1967) - Taste receptor stimulation by sweet tasting substances in the carp. Jpn. J. Physiol. 17 : 652-666.
- Hinton, D.E. & Pool, C.R. (1967) - Ultra structure of liver in channel catfish Ictalurus punctatus. J. Fish. Biol. 8(3): 209-219.
- Holl, A. (1965) - Vergleichende morphologische and histologische untersuchungen and Geruchsorgan der knochenfische, Z. Morphol. Gekol. Tiera. 54: 707-782.
- Hollister, G. (1932) - Clearing and Dyeing fish for Bone study. Zoologies, 12.

- Jain, O.P. & Jain, U. (1980) - Architectural histological pattern of hepatopancreas of Myxus caesioides. Fifth All India congress of Zoology. p. 141.
- John, L.A. (1972) - Development of olfactory apparatus of the cutthroat trout. Trans. Am. Fish Soc. 101(2): 284-289.
- Johnson, H.E. & Brown, C.J.D. (1962) - Olfactory apparatus in black rock fish, Sebastes melanops. conia : 838-840.
- Kapoor, A.S. & Ojha, P.P. (1972a) - Functional anatomy of the olfactory organs in the moray Muraena undulata. Japan. J. Ichthyology. 19 : 82-88.
- Kapoor, A.S. & Ojha, P.P. (1973a) - Functional anatomy of the nose and accessory nasal sacs in the teleost, Channa punctatus (Bloch) Acta Anat. 84: 96-105.
- Kapoor, A.S. & Ojha, P.P. (1974) - Histology of the olfactory epithelium of the fish, Channa punctatus (Bloch) Acta Anat. 87: 534-554.
- Kendall, M.W. & Hawkins, W.E. (1975) - Hepatic morphology and acid phosphatase localisation in Channel catfish (Ictalurus punctatus). J. Fish. Res. Bd. Canada. 32(8) : 1459-1464.
- Kendall, M.W. (1977) - Acute effects of methyl mercury toxicity in Channel cat fish (Ictalurus punctatus) liver. Bull. Environ. Contam. Toxicol. 18(2) : 143-151.
- Kleerekoper, H. (1969) - Olfaction in fishes. Indiana University press: Bloomington.
- Kleerekoper, H.; Westlake, F.G.; Matis, J.H. & Gensler, P.J. (1972) - Orientation of gold fish (Carassius auratus) in response to a shallow gradient of sublethal concentration of copper in an open field. J. Fish. Res. Bd. Canada. 29: 45-54.

- Koyama, J. and Itazawa, Y. (1977) - Effects of oral administration of cadmium on fish 2: Results of morphological examinations. Bull. Jap. Soc. Sci. Fish. 43(5): 527-533.
- Kyle, H.M. (1899) - On the presence of nasal secretory sacs and a nasopharyngeal communication in teleosts with special reference to cynoglossus semilaevis (Gthr). J. Linn. Soc. Zool. 27: 541-556.
- Malevski, Y.; Wales, J.H. & Montgomery, M.W. (1974) - Liver damage in Rainbow trout (Salmo gairdneri) fed cyclopropanoid fatty-acids. J. Fish. Res. Bd. Canada 31: 1397-1400.
- Mukhopadhyay & Dehdrai, P.V. (1978) - Malathion toxicity and impairment of drug metabolism in liver & gills of cat fish Gloria batrachus (Linn) Indian J. Exp. Biol. 16 : 688-689.
- Nikolskii, G.V. (1954) - Special Ichthyology. Israel program for scientific translations. Jerusalem.
- Narain, A.S.; Nath, P. and Malhotra, R.M.L. (1980) - Electron microscopy of the tissue of fresh water fishes exposed to pollutional stress. Sym. Sci. Tech. Ecosyst. Gorekhpur, p. 35.
- Ojha, P.P. & Kapoor, A.S. (1971a) - Structure of nose in some Indian teleostean fishes. Curr. Sci. 40: 550-551.
- Ojha, P.P. & Kapoor, A.S. (1971b) - The functional anatomy of the olfactory organs in Garra gotyla, an Indian hill stream carp. Proc. Nat. Acad. Sci. India 41(B) IV: 439-445.
- Ojha, P.P. & Kapoor, A.S. (1972) - Functional anatomy of nose in the teleost Wallago attu (BL. & Schn.) Arch. Biol. (Liege) 83: 105-116.

- Ojha, P.P. & Kapoor, A.S. (1973a) - Structure and function of the olfactory apparatus in the fresh water carp, Lebas rohita (Ham. & Buch.) J. Morpho. 140 : 77-86.
- Ojha, P.P. & Kapoor, A.S. (1973b) - The anatomy of olfactory organs in the hill stream fish Glyptothorax telchitta (Ham.) with a note on its relationship with the mode of life of the fish. Zool. Pol. 22: 287-295.
- Ojha, P.P. & Kapoor, A.S. (1973c) - Histology of the olfactory epithelium of the fish, Lebas rohita (Ham. & Buch.) Arch. Biol. 44: 425-442.
- Ojha, P.P. & Kapoor, A.S. (1974) - Structure and function of the olfactory organs in the fish, Sisor raddophorus (Ham.) Act. Anat. 87: 124-130.
- Pfeiffer, W. (1963) - The morphology of the olfactory organ of the pacific Salmon. Can. J. Zool. 41: 1233-1236.
- Pruce, K.V.; Meeam, B. & Sherwood, M.J. (1977) - Ann. Rep. Calif Coast Water Res. p. 207-212.
- Rehmani, A.R. & Khan, S.M. (1977) - Functional morphology of the olfactory organs of Anabas testudineus (Bloch) J. Zool. Res. 1: 53-60.
- Rehmani, A.R. (1979) - Studies on the anatomy of the olfactory organs of certain teleosts. Ph. D. Thesis, Aligarh Muslim University, Aligarh, India.
- Rehmani, A.R. & Khan, S.M. (1980) - Histology of the olfactory epithelium and the accessory nasal sacs of an Anabantoid fish, Anabas testudineus (Bloch) Arch. Biol. 91: (In press)
- Risvi, N. (1978) - Studies on the anatomy and histology of olfactory organs of certain fishes. M. Phil. Aligarh Muslim University, Aligarh, India.
- Risvi, N.; & Khan, S.M. (1980) - Architectonic pattern of olfactory floy of Tetradon natoca (Ham.) J. Ichthyol. 1: 5-9.

- Schultze, H. (1856) - Über die endigungsweise des Geruchsnerven und die Epithelialgebilde der Nasenschleimhaut. Monatsber, Königl. Preuss. Akad. Wiss, Berlin. 504.
- Sharma, V.I. (1978) - Studies on the anatomy and histology of olfactory organs of certain Teleost. M. Phil. Thesis, Aligarh Muslim University, Aligarh, India.
- Svensson, P.M.B. (1976) - Ultra structural changes in the hepatocytes of green sun fish, Lepomis cyanellus exposed to the solution of sodium arsenate. J. Fish. Bio. 8(3): 229-240.
- Srivastava, S. & Chaurasia, R.C. (1976) - Pancrease in certain fresh water teleosts. Curr. Sci. 45(4)- 144.
- Sterba, G. (1962) - Fresh water fishes of the world studies vista Ltd., London.
- Tiechmann, H. (1954) - Vergleichende untersuchen an der nose der Fische. Z. Morph. Okol. Tiere, 43: 171-212.
- Voyer, R.A.; Yevich, P.P. & Barzies, G.A. (1975) - Histologic and Toxicological responses of the Mummichog, Fundulus heteroclitus (L.) To combination of levels of cadmium and Dissolved Oxygen in a fresh water. Water Res. (9) 1069-1074.
- Yamamoto & Ueda, K. (1978b) - Comparative morphology of fish olfactory epithelium-III cypriniform. Ibid. 44: 1201-1206.
- Zieske, E.; Kux, J. & Melikant, R. (1976a) - Development of olfactory organs of Oviparous and viviparous cyprinodonts (Teleostei). Z. Zool. Syst. Evolt. Forsch. 14: 34-40.
- Zieske, E.; Melikant, R.; Brencker, H. & Kux, J. (1976b) - Ultra structural studies on the epithelia of the olfactory organ of cyprinoids (Teleostei: cyprinodontoides). Cell. Tiss. Res. 172: 245-267.