



Syddansk Universitet

PET-CT findings in patients with polymyalgia rheumatica without symptoms of cranial ischaemia

Lund-Petersen, Alexander; Voss, Anne; Laustrop, Helle

Published in:
Danish Medical Journal

Publication date:
2017

Document version
Publisher's PDF, also known as Version of record

Document license
CC BY-NC

Citation for pulished version (APA):
Lund-Petersen, A., Voss, A., & Laustrop, H. (2017). PET-CT findings in patients with polymyalgia rheumatica without symptoms of cranial ischaemia. Danish Medical Journal, 64(10), [A5410].

General rights

Copyright and moral rights for the publications made accessible in the public portal are retained by the authors and/or other copyright owners and it is a condition of accessing publications that users recognise and abide by the legal requirements associated with these rights.

- Users may download and print one copy of any publication from the public portal for the purpose of private study or research.
- You may not further distribute the material or use it for any profit-making activity or commercial gain
- You may freely distribute the URL identifying the publication in the public portal ?

Take down policy

If you believe that this document breaches copyright please contact us providing details, and we will remove access to the work immediately and investigate your claim.

PET-CT findings in patients with polymyalgia rheumatica without symptoms of cranial ischaemia

Alexander Lund-Petersen, Anne Voss & Helle Lauststrup

ABSTRACT

INTRODUCTION: Polymyalgia rheumatica (PMR) is an inflammatory disorder that affects the elderly. At present, evidence is limited regarding the usefulness of positron emission tomography-computed tomography (PET-CT) in the diagnosis of PMR. This study aimed to compare patient characteristics and symptoms with PET-CT findings in a Danish population of PMR patients without clinical symptoms of giant cell arteritis.

METHODS: The medical records of 50 Danish PET-CT-scanned patients with PMR were reviewed. Symptoms, characteristics and PET-CT findings were registered from the medical records.

RESULTS: Fluorodeoxyglucose (FDG) uptake was seen at the shoulders and/or hips of about 80%, and at the spinous processes of about 50% of the patients. Furthermore, 14% of the patients showed no FDG uptake at any of the studied locations. A sensitivity of 79% for PMR was found if there was FDG uptake at any two of the following three locations: the shoulder, the hip and the spinous processes. Vascular FDG uptake was seen in 7% of the patients. No significant correlations between any symptoms and any PET-CT findings were found. C-reactive protein was significantly lower in patients receiving glucocorticoids, and completely normal scans were seen significantly more often in patients receiving steroid treatment.

CONCLUSIONS: PET-CT is a sensitive imaging technique in PMR patients. Symptoms and PET-CT findings do not correlate in PMR. Steroid treatment prior to PET-CT reduces the scan's ability to demonstrate inflammation in PMR patients.

FUNDING: none.

TRIAL REGISTRATION: not relevant.

Polymyalgia rheumatica (PMR) is a chronic inflammatory disorder characterised by pain and stiffness of the neck, shoulders, upper arms, hips and thighs [1]. The cause of the disorder currently remains unknown, but it is well known that it is most common in people of Northern European descent, and predominantly in elderly women [1]. PMR occurs as a separate entity, but is also present in 40-60% of patients with giant cell arteritis (GCA). Conversely, 16-21% of PMR patients have GCA, and it remains unclear whether the two disorders are different manifestations of the same disease or represent separ-

ate entities [1]. The diagnosis is usually based upon medical history, clinical examination and biochemical evidence of inflammation [1]. In an effort to improve diagnostic accuracy, several sets of diagnostic criteria have been proposed by various authors [1]. Ultrasonography (US) has been shown in several studies to be beneficial in distinguishing PMR from other conditions with similar symptomatology, reflected by the presence of US criteria in the classification criteria proposed by the European League Against Rheumatism and the American College of Rheumatology [2, 3]. The usefulness of novel imaging techniques, such as ^{18}F -labelled fluorodeoxyglucose (FDG) positron emission tomography/computed tomography (PET-CT), is well documented in the diagnosis and monitoring of therapy for cancer and has also been used in the diagnosis of certain inflammatory diseases [4]. However, evidence is limited regarding PET-CT findings in PMR patients. This study aimed to retrospectively compare patient characteristics and symptoms with corresponding PET-CT findings in a Danish population of PMR patients without clinical signs of GCA.

METHODS

Patients were recruited from a register of patients diagnosed with PMR, GCA with PMR, or GCA without PMR at the Department of Rheumatology, Odense University Hospital, Denmark, in the 2014-2015 period. Permission to access the patients' medical records for the purposes of this study was granted by the Danish Health Authority. Patients were included if their medical record revealed that: 1) they had a diagnosis of PMR established by a rheumatologist and 2) a PET-CT had been made at Odense University Hospital, after March 2010. The exclusion criteria were: 1) The PET-CT had not been made as a part of the process of investigation (e.g. physical exams, blood sample analyses, imaging) that led to the patient receiving a PMR diagnosis. 2) Presence of cranial ischaemic symptoms (e.g. headache, visual symptoms) or a positive temporal artery biopsy, indicating GCA. A total of 50 patients were included after performing the above steps in 210 patients. The decision to include 50 patients was made solely for pragmatic reasons. The medical records of the 50 patients were reviewed, and information regarding patient characteristics, constitu-

ORIGINAL ARTICLE

Department of Rheumatology, Odense University Hospital, Denmark

Dan Med J
2017;64(10):A5410

tional symptoms (i.e. fever, weight loss, night sweats, malaise) and musculoskeletal system symptoms (e.g. pain, morning stiffness) was registered. The nuclear medicine physician's description of the PET-CT was scrutinised, and if more than one PET-CT scan had been made, the findings in the one closest to the date of the patient's PMR diagnosis were used. The descriptions were made by various nuclear medicine physicians over a course of 3.5 years, and were based on a visual examination of the PET-CT. We registered FDG uptake at the shoulder, the hip, the spinous processes at any level, the ischial tuberosity, the vasculature and the sternoclavicular joint. Additionally, presence of pathological FDG uptake at any other location was registered.

 **TABLE 1**

Patient characteristics.

	All patients (N = 50)	Steroid naïve patients (N = 29)
Female sex, n (%)	31 (62)	18 (62)
Age at diagnosis, yrs, median (range)	74 (46-88)	76 (46-88)
Time from 1st consultation to diagnosis, days, median (range)	27 (0-333)	21 (0-333)
Time from PET-CT to diagnosis, days, median (range)	9 (-83-322)	10 (-13-322)
<i>CRP before treatment with glucocorticoids, mg/l</i>		
Mean (\pm SD)	67 (\pm 55.0)	64 (\pm 62.8)
Median (range)	57 (2-246)	49 (2-246)
On glucocorticoid treatment at the time of PET/CT, n (%)	21 (42)	0
<i>Clinical suspicion triggering PET-CT, n (%)</i>		
Cancer	31 (62)	18 (62)
Infection	7 (14)	7 (24)
Vasculitis/PMR	11 (22)	4 (14)
Other	1 (2)	0

CRP = C-reactive protein; PET-CT = positron emission tomography-computed tomography; PMR = polymyalgia rheumatica; SD = standard deviation.

 **TABLE 2**

Symptoms or clinical manifestations related to polymyalgia rheumatica in patients. The values are n (%).

	All patients (N = 50)		Steroid naïve patients (N = 29)	
	yes	INP/II	yes	INP/II
Upper extremity pain	49 (98)	1 (2)	29 (100)	0
Lower extremity pain	44 (88)	3 (6)	25 (86)	1 (3)
Back and/or neck pain	35 (70)	12 (24)	22 (76)	6 (21)
Morning stiffness	12 (24)	38 (76)	7 (24)	22 (76)
Constitutional symptoms	32 (64)	17 (34)	22 (76)	7 (24)
Rapid response to glucocorticoids	29 (58)	10 (20)	15 (52)	9 (31)
Clinical evidence of arthritis	9 (18)	6 (12)	3 (10)	3 (10)
US evidence of bursitis	2 (4)	45 (90)	1 (3)	26 (90)
Ischaemic symptoms	0	45 (90)	0	27 (93)
Healey criteria fulfilled [5]	23 (46)	22 (44)	14 (48)	12 (41)

INP/II = information not provided/insufficient information; US = ultrasonographic.

Statistical analysis was made using Excel 2013, with the RealStats and Solver add-ins. For analysis of continuous variables, the Kruskal-Wallis test was used as these variables could not be assumed to be normally distributed. For comparison of binary variables, Fisher's exact test was used. Medians are presented with the range in parentheses.

Trial registration: not relevant.

RESULTS

The median age of the patients was 74 (range: 46-88) years, 62% were female. The patients had a median diagnostic delay of 27 (range: 0-333) days (**Table 1**). The median CRP before treatment was elevated to 57 (range: 2-246) mg/l. Almost all patients had upper extremity pain (98%), most had lower extremity pain (88%) and many had neck/back pain (70%). The diagnostic criteria for PMR, proposed by Healey [5], were met in 46% of the patients (**Table 2**). PET-CTs were performed due to suspicion of malignant disease in slightly more than half of the patients. FDG uptake was found primarily in the shoulders, hips, spinal column, ischial tuberosities and in the sternoclavicular joints (**Table 3**). A temporal artery biopsy was made in nine (31%) cases, one was inconclusive, the rest were negative. A total of 21 patients were receiving glucocorticoid treatment at the time of their PET-CT, and seven (33%) of these patients had normal PET-CTs. In contrast, no steroid-naïve patients had completely normal PET-CTs ($p = 0.001$). CRP at the time of the PET-CT was significantly lower in patients receiving glucocorticoid treatment than in steroid-naïve patients; the median CRP was 7 (range: 0-57) mg/l versus 40 (range: 2-255) mg/l, $p < 0.0001$. Because of these findings, indicating that glucocorticoid treatment might introduce bias, the remainder of the statistical analyses were made on the glucocorticoid-naïve patients exclusively.

No significant correlations were found between any localised pain and FDG uptake in the corresponding region of interest (ROI). Furthermore, presence of constitutional symptoms did not correlate with vascular FDG uptake (**Table 4**). No significant correlations between CRP values and FDG uptake could be found at any ROI. Sensitivity of the FDG-positive PET-CT for the diagnosis of PMR was calculated when combining the following three ROIs: shoulder, hip and spinous processes. A sensitivity of 48% was achieved if there was FDG uptake at all three locations simultaneously. Furthermore, if there was FDG uptake at any two of these three locations, a sensitivity of 76% was achieved. Conversely, only 14% of patients had a finding of only "other pathological uptake" or no uptake at all. As this study did not include a control group, no specificities could be calculated.

DISCUSSION

In the Danish PMR patients included in this study, increased FDG uptake in the shoulders and hips was very common, whereas FDG uptake at the spinous processes was less frequent. Increased FDG uptake at the sternoclavicular joint and the ischial tuberosity was occasionally seen, whereas vascular FDG uptake was rare. Surprisingly, other pathological uptake than what is typically found in PMR was found in roughly three out of five patients. Most of these findings were non-specific, but in a few cases the PET-CT findings warranted further investigation (e.g. colonoscopy and biopsy).

The patients were given their PMR diagnosis by a rheumatologist, but only half of the patients fulfilled the criteria proposed by Healey [5]. This was primarily because the data required to fulfil these criteria were missing in the patients' medical records. This probably reflects the records being every-day clinical tools and not data gathered for scientific purposes, a well-known problem in the retrospective study design. It is not known to which degree the results of the PET-CT influenced the rheumatologist when the PMR diagnosis was given, as it was not specified in the medical records.

A clear majority of the 29 steroid-naïve patients had a very low time delay (days to a few weeks) from PET-CT to a PMR diagnosis was established. Only four patients had a considerable time delay exceeding two months. This patient number is too low to have skewed the results.

The very high frequencies of FDG uptake at the shoulders and at the hips in this study are similar to the frequencies reported by Yamashita et al [4], Blockmans et al [6], Rehak et al [7], Palard-Novello et al [8] and Wakura et al [9], confirming a high prevalence of this finding in PMR patients. However, a history of upper or lower extremity pain does not seem to correlate with these findings. In the present study, there were several patients without upper and/or lower extremity pain who had an increased FDG uptake at these locations. To our knowledge this has not yet been investigated elsewhere. The findings are in contrast to the rather low frequency of FDG uptake at these sites reported by Sondag et al [10] (58% had FDG uptake at the shoulders, 38% at the hips), but 44% of the PMR patients in that study were treated with corticosteroids, which may lower FDG uptake. The findings of the present study also confirm the findings by Camellino et al [11] that FDG uptake at the spinous processes is fairly common (48% of patients), but no connection to columnar pain could be made. Hence, increased FDG uptake detectable by PET-CT might not demonstrate the inflammatory changes responsible for the reported regional pain symptoms. Similarly, an imaging study including 57 PMR patients revealed that US evidence of subacromial bursitis re-



TABLE 3

Positron emission tomography-computed tomography findings. The values are n (%).

FDG uptake	All patients (N = 50)		Steroid naïve patients (N = 29)	
	yes	ND	yes	ND
Shoulder	33 (66)	5 (10)	23 (79)	4 (14)
Spinous process	18 (36)	13 (26)	14 (48)	10 (34)
Hip	34 (68)	4 (8)	24 (83)	3 (10)
Vascular	4 (8)	23 (46)	2 (7)	19 (66)
Ischial tuberosity	13 (26)	19 (38)	9 (31)	15 (52)
Sternoclavicular joint	13 (26)	17 (34)	10 (34)	12 (41)
Other pathological	25 (50)	10 (20)	17 (59)	8 (28)

FDG = ¹⁸F-labelled fluorodeoxyglucose; ND = not described.



TABLE 4

FDG uptake by patient-reported symptoms in the 29 steroid naïve patients.

Symptom: location of FDG uptake	FDG uptake, n/N (%)		p-value
	yes	no	
Any columnar pain: spinous processes (n = 22)	11/14 (76)	11/15 (73)	NS
Lower extremity pain: hip (n = 25)	21/24 (88)	4/5 (80)	NS
Lower extremity pain: ischial tuberosity (n = 25)	8/9 (89)	17/20 (85)	NS
Constitutional symptoms: vascular (n = 22)	2/2 (100)	20/27 (74)	NS

FDG = ¹⁸F-labelled fluorodeoxyglucose; NS = not significant (p ≥ 0.05).

mained in nearly 60% of patients, even after clinical remission or low disease activity was achieved [12].

Our finding of a sensitivity of 76% when combining the PET-CT findings at the hips, shoulders and spinous processes is not surprising as a high frequency of FDG uptake at these locations in PMR patients has also been found in other studies [4, 6-8, 13, 14]. However, some authors have reported that FDG uptake at the hips and shoulders is unsuitable for distinguishing between PMR and similar diseases (e.g. rheumatoid arthritis), as the specificity is low [13], unless the pattern of FDG uptake at these locations is considered [14].

The finding of a significant negative effect of glucocorticoid treatment on PET-CT findings is similar to findings reported by Blockmans et al. The authors were able to demonstrate a significant reduction in FDG uptake at the shoulders, hips and spinous processes after three months of methylprednisolone therapy [6]. Similarly, in a study of GCA patients, previously abnormal PETs were normalised in eight out of 22 patients after three months of methylprednisolone treatment [15]. Sondag et al also found that FDG uptake was significantly lower in PMR patients receiving steroid treatment [10].

A potential connection between CRP values and PET-CT findings could not be demonstrated in this study. Similarly, Stellingwerff et al were unable to establish a



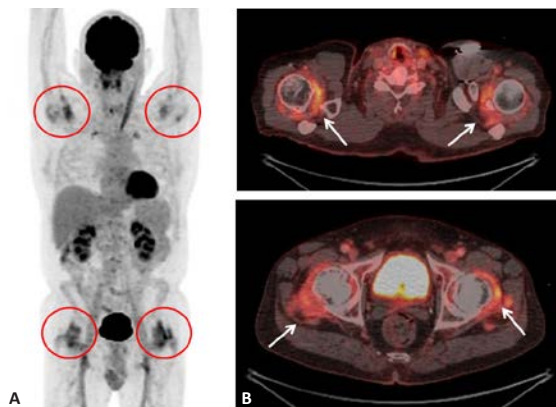

Typical positron emission tomography-computed tomography (PET-CT) findings in a patient with treatment-naïve polymyalgia rheumatica. **A.** Maximum intensity projection PET shows diffusely increased ^{18}F -labelled fluorodeoxyglucose (FDG) uptake in the shoulders and hips (red circles). **B.** Transaxial fused PET-CT images of the same patient show the increased FDG uptake to be located to juxtaarticular soft tissue and muscles (white arrows). This description and image was kindly supplied by Søren Hess, Department of Nuclear Medicine, Odense University Hospital, Denmark.

statistically significant difference in CRP values between positive and negative FDG PETs in their study of GCA patients [16]. In contrast, Moosig et al reported a positive correlation between quantitative PET measures and CRP values in PMR patients ($r = 0.8$, $p < 0.001$) [17]. Similarly, Einspieler et al reported a positive correlation between CRP values and the number of vascular segments affected by vasculitis both when evaluated by PET/MRI ($r = 0.92$, $p < 0.0001$) and by PET alone ($r = 0.75$, $p = 0.0067$) in large vessel vasculitis patients. However, regarding disease activity, no significant correlation between quantitative PET results and CRP was found ($r = 0.55$, $p = 0.0651$) by the authors [18].

There is a notable discrepancy between the reported frequencies of vascular FDG uptake in the various studies made of PET-CT findings in PMR patients. This might, at least in part, be due to the different methods used by authors to assess whether abnormal FDG uptake was present. Using the FDG uptake of the liver as a reference point when assessing a ROI for possible abnormal uptake has been shown to be the most reliable method when assessing vascular FDG uptake [19]. Some of the discrepancy may also be due to inclusion of patients with possible GCA in some studies of PMR patients and therefore possibly a higher frequency of vascular FDG uptake [15, 20].

The lack of statistically significant differences detected in this study may be due to the small sizes of the analysed groups. A strength of this study is the everyday nature of the patient cohort, which is readily comparable to the average Danish PMR patient in a secondary referral centre. Furthermore, inclusion of 50 patients is a relatively large number in this context.

CONCLUSIONS

A majority of PMR patients have an increased uptake at specific locations. Neither regional nor constitutional symptoms correlate with PET-CT findings in PMR. This study supports previous evidence that steroid treatment prior to FDG PET-CT reduces the ability of the scan to demonstrate inflammation in PMR patients. Large prospective studies of PET-CT findings in PMR patients with inclusion of relevant control groups are warranted as PET-CT at present remains an expensive, not readily available imaging modality.

CORRESPONDENCE: Helle Laustруп. E-mail: helle.laustруп@rsyd.dk

ACCEPTED: 10 August 2017

CONFLICTS OF INTEREST: Disclosure forms provided by the authors are available with the full text of this article at www.danmedj.dk

LITERATURE

- Kermani TA, Warrington KJ. Polymyalgia rheumatica. *Lancet* 2013;381:63-72.
- Dasgupta B, Cimmino MA, Kremers HM et al. 2012 Provisional classification criteria for polymyalgia rheumatica: a European League Against Rheumatism/American College of Rheumatology collaborative initiative. *Arthritis Rheum* 2012;64:943-54.
- Dasgupta B, Cimmino MA, Maradit-Kremers H et al. 2012 provisional classification criteria for polymyalgia rheumatica: a European League Against Rheumatism/American College of Rheumatology collaborative initiative. *Ann Rheum Dis* 2012;71:484-92.
- Yamashita H, Kubota K, Takahashi Y et al. Similarities and differences in fluorodeoxyglucose positron emission tomography/computed tomography findings in spondyloarthropathy, polymyalgia rheumatica and rheumatoid arthritis. *Joint Bone Spine* 2013;80:171-7.
- Healey LA. Long-term follow-up of polymyalgia rheumatica: evidence for synovitis. *Semin Arthritis Rheum* 1984;13:322-8.
- Blockmans D, De Ceuninck L, Vanderschueren S et al. Repetitive 18-fluorodeoxyglucose positron emission tomography in isolated polymyalgia rheumatica: a prospective study in 35 patients. *Rheumatology (Oxford)* 2007;46:672-7.
- Rehak Z, Vasinia J, Nemec P et al. Various forms of (18)F-FDG PET and PET/CT findings in patients with polymyalgia rheumatica. *Biomed Pap Med Fac Univ Palacky Olomouc Czech Repub* 2015;159:629-36.
- Palard-Novello X, Querellou S, Gouillou M et al. Value of (18)F-FDG PET/CT for therapeutic assessment of patients with polymyalgia rheumatica receiving tocilizumab as first-line treatment. *Eur J Nucl Med Mol Imaging* 2016;43:773-9.
- Wakura D, Kotani T, Takeuchi T et al. Differentiation between polymyalgia rheumatica (PMR) and elderly-onset rheumatoid arthritis using 18F-fluorodeoxyglucose positron emission tomography/computed tomography: Is enthesitis a new pathological lesion in PMR? *PLoS One* 2016;11:e0158509.
- Sondag M, Guillot X, Verhoeven F et al. Utility of 18F-fluoro-dexoxyglucose positron emission tomography for the diagnosis of polymyalgia rheumatica: a controlled study. *Rheumatology (Oxford)* 2016;55:1452-7.
- Camellino D, Paparo F, Morbelli S et al. Interspinal bursitis is common in polymyalgia rheumatica, but is not associated with spinal pain. *Arthritis Res Ther* 2014;16:492.
- Macchioni P, Catanoso MG, Pipitone N et al. Longitudinal examination with shoulder ultrasound of patients with polymyalgia rheumatica. *Rheumatology (Oxford)* 2009;48:1566-9.
- Yamashita H, Kubota K, Takahashi Y et al. Whole-body fluorodeoxyglucose positron emission tomography/computed tomography in patients with active polymyalgia rheumatica: evidence for distinctive bursitis and large-vessel vasculitis. *Mod Rheumatol* 2012;22:705-11.
- Takahashi H, Yamashita H, Kubota K et al. Differences in fluorodeoxyglucose positron emission tomography/computed tomography findings between elderly onset rheumatoid arthritis and polymyalgia rheumatica. *Mod Rheumatol* 2015;25:546-51.
- Blockmans D, de Ceuninck L, Vanderschueren S et al. Repetitive 18F-fluorodeoxyglucose positron emission tomography in giant cell arteritis: a prospective study of 35 patients. *Arthritis Rheum* 2006;55:131-7.
- Stellingwerff MD, Brouwer E, Lensen KJ et al. Different scoring methods of FDG PET/CT in giant cell arteritis: need for standardization. *Medicine (Baltimore)* 2015;94:e1542.
- Moosig F, Czech N, Mehl C et al. Correlation between 18-fluorodeoxyglucose accumulation in large vessels and serological markers of inflammation in polymyalgia rheumatica: a quantitative PET study. *Ann Rheum Dis* 2004;63:870-3.

18. Einspieler I, Thurmel K, Pyka T et al. Imaging large vessel vasculitis with fully integrated PET/MRI: a pilot study. *Eur J Nucl Med Mol Imaging* 2015;42:1012-24.
19. Lensen KD, Comans EF, Voskuyl AE et al. Large-vessel vasculitis: inter-observer agreement and diagnostic accuracy of 18F-FDG-PET/CT. *Biomed Res Int* 2015;2015:914692.
20. Brodmann M, Lipp RW, Passath A et al. The role of 2-18F-fluoro-2-deoxy-D-glucose positron emission tomography in the diagnosis of giant cell arteritis of the temporal arteries. *Rheumatology (Oxford)* 2004;43:241-2.