## Acta Medica Okayama

Volume 59, Issue 2

2005 April 2005 Article 4

# ARIX and PHOX2B polymorphisms in patients with congenital superior oblique muscle palsy.

Yan Jiang*	Toshihiko Matsuo <sup>†</sup>	hirotake Fujiwara <sup>‡</sup>
Satoshi Hasebe**	Hiroshi Ohtsuki <sup>††</sup>	Tatsuji Yasuda <sup>‡‡</sup>

\*Okayama University, <sup>†</sup>Okayama University, <sup>‡</sup>Okayama University, \*\*Okayama University, <sup>††</sup>Okayama University, <sup>‡‡</sup>Okayama University,

Copyright ©1999 OKAYAMA UNIVERSITY MEDICAL SCHOOL. All rights reserved.

## ARIX and PHOX2B polymorphisms in patients with congenital superior oblique muscle palsy.\*

Yan Jiang, Toshihiko Matsuo, hirotake Fujiwara, Satoshi Hasebe, Hiroshi Ohtsuki, and Tatsuji Yasuda

#### Abstract

To identify ARIX gene and PHOX2B gene polymorphisms in patients with congenital superior oblique muscle palsy, 3 exons of the ARIX gene and PHOX2B gene were sequenced by genomic DNA amplification with polymerase chain reaction (PCR) and direct sequencing in 31 patients with congenital superior oblique muscle palsy and in 54 normal individuals. A family with a father and one daughter each having congenital superior oblique muscle palsy was also included in this study. Eleven patients with congenital superior oblique muscle palsy had heterozygous nucleotide changes in the ARIX gene, including 4 patients reported on previously. One patient with atrophy of the superior oblique muscle had a new change of T-4G in the promoter region of the ARIX gene. The other 6 patients had a heterozygous nucleotide change of G153A in the 5'-untranslated region (UTR) of the exon 1 of the ARIX gene. These nucleotide changes of the ARIX gene, taken together, had a significant association with congenital superior oblique muscle palsy(P = 0.0022). One patient and 5 patients had heterozygous nucleotide changes of A1106 C and A1121 C in exon 3 of the PHOX2B gene, respectively, while these changes were absent in the normal individuals. Two patients had both the G153A change in the 5'-UTR of exon 1 of the ARIX gene and the A1121 C change in exon 3 of the PHOX2B gene. In conclusion, the polymorphisms of the ARIX gene and PHOX2B gene may be genetic risk factors for the development of congenital superior oblique muscle palsy.

**KEYWORDS:** congenital superior oblique muscle palsy, congenital fibrosis of the extraocular muscles (CFEOM), ARIX, PHOX2B, polymorphism

\*PMID: 16049556 [PubMed - indexed for MEDLINE] Copyright (C) OKAYAMA UNIVERSITY MEDICAL SCHOOL Acta Med. Okayama, 2005 Vol. 59, No. 2, pp. 55-62 Copyright©2005 by Okayama University Medical School.

Acta Medica Okayama

http://www.lib.okavama-u.ac.jp/www/acta

Original Article

### ARIX and PHOX2B Polymorphisms in Patients with Congenital Superior Oblique Muscle Palsy

Yan Jiang<sup>*a,b*</sup>, Toshihiko Matsuo<sup>*a*\*</sup>, Hirotake Fujiwara<sup>*a*</sup>, Satoshi Hasebe<sup>*a*</sup>, Hiroshi Ohtsuki<sup>*a*</sup>, and Tatsuji Yasuda<sup>*b*</sup>

<sup>a</sup>Departments of Ophthalmology, and <sup>b</sup>Cell Chemistry, Okayama University Graduate School of Medicine and Dentistry, Okayama 700-8558, Japan

To identify ARIX gene and PHOX2B gene polymorphisms in patients with congenital superior oblique muscle palsy, 3 exons of the ARIX gene and PHOX2B gene were sequenced by genomic DNA amplification with polymerase chain reaction (PCR) and direct sequencing in 31 patients with congenital superior oblique muscle palsy and in 54 normal individuals. A family with a father and one daughter each having congenital superior oblique muscle palsy was also included in this study. Eleven patients with congenital superior oblique muscle palsy had heterozygous nucleotide changes in the ARIX gene, including 4 patients reported on previously. One patient with atrophy of the superior oblique muscle had a new change of T-4G in the promoter region of the ARIX gene. The other 6 patients had a heterozygous nucleotide change of G153A in the 5'-untranslated region (UTR) of the exon 1 of the ARIX gene. These nucleotide changes of the ARIX gene, taken together, had a significant association with congenital superior oblique muscle palsy (P = 0.0022). One patient and 5 patients had heterozygous nucleotide changes of A1106 C and A1121 C in exon 3 of the PHOX2B gene, respectively, while these changes were absent in the normal individuals. Two patients had both the G153A change in the 5'-UTR of exon 1 of the ARIX gene and the A1121 C change in exon 3 of the PHOX2B gene. In conclusion, the polymorphisms of the ARIX gene and PHOX2B gene may be genetic risk factors for the development of congenital superior oblique muscle palsy.

Key words: congenital superior oblique muscle palsy, congenital fibrosis of the extraocular muscles (CFEOM), ARIX, PHOX2B, polymorphism

 $C \quad \begin{array}{l} {\rm ongenital \ superior \ oblique \ muscle \ palsy \ as \ an} \\ {\rm isolated \ event \ is \ a \ common \ cause \ of \ vertical \ deviation \ of \ the \ eyes. \ The \ etiologies \ of \ congenital \ superior \ oblique \ muscle \ palsy \ suggested \ so \ far \ include \ aplasia \ of \ the \ trochlear \ nucleus, \ nerve \ injury \ and \ anatomical \ abnormalities \ of \ the \ superior \ oblique \ tendon \ and/or \ the \ muscle \ [1-4]. \ Recent \ studies \ of \ the \ inheritance \ trait$ 

indicated that congenital superior oblique muscle palsy could be attributed to a genetic abnormality, which may either occur sporadically or be inherited [5–8].

The ARIX gene is involved in the development of the oculomotor and trochlear nerve in mice and zebrafish [9-11]. Furthermore, ARIX gene mutations have been discovered in families with congenital fibrosis of the extraocular muscles type 2 (CFEOM2), in which the superior oblique muscle is involved [12]. More recently, we identified ARIX gene polymorphisms in several patients with congenital superior oblique muscle palsy as

Received September 22, 2004; accepted December 13, 2004.

<sup>\*</sup>Corresponding author. Phone: +81-86-235-7297; Fax: +81-86-222-5059 E-mail: matsuot@cc.okayama-u.ac.jp (T. Matsuo)

56 Jiang et al.

one of the genetic risk factors for its development [13]. An ARIX paralogue, PHOX2B, is 100% identical to the ARIX in the homeodomain region and 71% identical over the whole gene [12]. These 2 genes are coexpressed in the oculomotor and trochlear nuclei which control eye movement [14].

Based on the facts that both the ARIX and PHOX2B gene are expressed in the trochlear nucleus and that the cross-regulation and interaction of these 2 closely related genes occur during neurogenesis, we hypothesized that congenital superior oblique muscle palsy may be associated with both the ARIX and PHOX2B genes. In this study, we analyzed polymorphisms of the ARIX and PHOX2B genes in patients with congenital superior oblique muscle palsy and in normal individuals.

#### **Materials and Methods**

Thirty one patients diagnosed with congenital superior oblique muscle palsy were included in the study (Table 1). Of these 31 patients, 13 had been reported on in our previous paper [13]. All patients were questioned about their age at onset, any history of previous head trauma, and any family history of strabismus. Clinical examinations were performed as described previously [13]. Twenty two patients underwent orbital magnetic resonance imaging to evaluate the status of the superior oblique muscle. Fifty four normal individuals who were confirmed to have no ophthalmologic diseases also participated in this study. All patients and normal individuals were ethnic Japanese. In one family with a father and one daughter who each had congenital superior oblique muscle palsy, the unaffected members of this family also participated (as was also reported in our previous paper [13]). The study was approved by the Institutional Review Board at Okayama University Medical School, and written consent was obtained from each patient or a parent when the patient was below age 15. All of the procedures conformed to the Declaration of Helsinki.

Genomic DNA from the 31 patients and 54 normal individuals was used for the study. Briefly, peripheral leukocytes were isolated from 10 ml blood by gradient centrifugation, and the genomic DNA was purified by phenol/chloroform extraction and ethanol precipitation. Polymerase chain reaction (PCR) amplification for the ARIX gene was performed as described previously [13]. For the PHOX2B gene, 4 sets of primers were used to amplify exons 1, 2 and 3 from 100 ng of genomic DNA. Acta Med. Okayama Vol. 59, No. 2

PCR was carried out with AmpliTaq Gold DNA Polymerase (Roche, Branchburg, NJ, USA) for exons 1 and 2: initial denaturation at 94 °C for 12 min, followed by 40 cycles at 94 °C for 30 sec, at 57 °C for 30 sec, and at 72 °C for 1 min, and final extension at 72 °C for 7 min. For exon 3 (3a and 3b fragments), we carried out PCR amplification with HotStarTaq DNA Polymerase (Qiagen, Hilden, Germany): initial denaturation at 95 °C for 15 min, followed by 35 cycles at 94 °C for 40 sec, at 52-57 °C for 1 min, and at 72 °C for 1 min, and final extension at 72 °C for 10 min. The sequences of the primers for ARIX and PHOX2B are shown in Table 2. The PCR products were purified with ExoSAP-IT (USB, Cleveland, OH, USA) and used as a template for direct sequencing with the ABI 310 Genetic Analyzer (Perkin-Elmer, Foster, CA, USA) using the BigDye Terminator Cycle Sequencing Kit (Perkin-Elmer). Both strands were sequenced for each DNA fragment. The DNA sequences were aligned with the published human sequences (GenBank Accession Numbers: ARIX AF022722, AF022723, and AF022724) and PHOX2B sequence (GenBank Accession Number: AF117979).

#### Results

The characteristics of 31 patients with congenital superior oblique muscle palsy are summarized in Table 1. The first 13 patients were reported on in our previous paper [13]. Of the 31 patients with congenital superior oblique muscle palsy, 11 had heterozygous nucleotide changes in the ARIX gene, including 4 patients reported on previously [13] (Table 1, Fig. 1A). In total, 6 kinds of nucleotide changes in the exon 1 or the promoter region of the ARIX gene were found in 11 patients with congenital superior oblique muscle palsy (Table 1, Fig. 1A). These nucleotide changes were absent in the 54 normal individuals, except for one nucleotide change (G153A), which was also found in 4 normal individuals. The presence of any kind of ARIX gene polymorphism was significantly associated with congenital superior oblique muscle palsy (P = 0.0022, Fisher exact probability test, Table 3). When the 22 patients who underwent orbital magnetic resonance imaging were divided into 2 groups, 12 patients with a normal superior oblique muscle and 10 patients with muscle atrophy, the presence of nucleotide changes did not show a significant association with the presence of the muscle atrophy (P = 0.6749,Fisher exact probability test, Table 3).

Case Sex Age Later No. Sex at onset Later 3 <sup>#</sup> F Childhood R 3 <sup>#</sup> F Childhood R 4 <sup>#</sup> M Forties R 6 M 3 mos R 7* M Childhood R 7* M Childhood R 10 M 3 yrs L 11 F 3 mos R 9 F Twenties R 12 F Birth R 13 M 2 yrs R 13 M 2 yrs R 14 M 5 mos R 15 F Birth R				Magnetic		Surgical procedure	rocedure	Nuc	Nucleotide changes	S
1     F     12 yrs     1       2     M     3 mos     1       3#     F     Childhood     F       3#     F     Childhood     F       4#     M     Forties     F       5     F     3 mos     L       6     M     8 yrs     L       7*     M     Childhood     F       1     F     3 mos     L       10     M     8 yrs     L       11     F     3 mos     L       12     F     Birth     F       13     M     2 yrs     L       15     F     Birth     F       16     F     Birth     L	Laterality <sub>hist</sub>	Past Family history history	Deviation at far	resonance				Promoter of	5'-UTR of	PHOX2B-
1     F     12 yrs     1       2     M     3 mos     1       3#     F     Childhood     F       4#     M     Forties     F       5     F     3 mos     F       6     M     8 yrs     1       7*     M     Childhood     F       7*     M     Childhood     F       1     F     3 mos     F       10     M     3 yrs     1       11     F     Birth     F       12     F     Birth     F       13     M     2 yrs     F       15     F     Birth     F       16     F     Birth     F			(prisiri dioprers)	imaging	LL.	First	Second	ARIX	ARIX-exon I	exon3
2 M 3 mos 3# F Childhood F 4# M Forties F 5 F 3 mos 6 M 8 yrs 7* M Childhood F 7* M Childhood F 7* M 2 yrs 13 M 2 yrs 14 M 5 mos 15 F Birth F 16 F Birth F 16 F Birth F	L	No No	25LHT/16XT	LSO Atrophy	LIO rec	recess				
2 M 3 mos 3# F Childhood F 4# M Forties F 5 F 3 mos 6 M 8 yrs 7* M Childhood F 7* M Childhood F 7* M 2 yrs 13 M 2 yrs 14 M 5 mos 15 F Birth F 16 F Birth 1 16 F F Birth 1 16 F F F F F F F F F F F F F F F F F F F					LLR rec	recess 6 mm				
3#       F       Childhood       F         4#       M       Forties       F         5       F       3 mos       F         6       M       8 yrs       L         7*       M       Childhood       F         7*       M       Childhood       F         1       7*       M       Childhood       F         10       M       8 yrs       L       L         11       F       3 yrs       L       L         12       F       Birth       F       L         13       M       2 yrs       F       L         15       F       Birth       F       L         16       F       Birth       H       L	Z	No No	14LHT/4XT	Normal	LIO rec	recess				AII2IC
4 <sup>#</sup> M Forties F 5 F 3 mos F 6 M 8 yrs 7* M Childhood F 7 M Childhood F 1 F 3 mos F 9 F Twenties F 1 1 F 3 mos F 1 2 F Birth F 1 3 M 2 yrs 1 1 5 F Birth F 1 5 F Birth F 1 6 F Birth F	R	No Father: R) SOP	25RHT/10XT	Normal	RIO rec	recess			G153A	
5       F       3 mos       F         6       M       8 yrs       I         7*       M       Childhood       F         8       M       4 mos       F         9       F       Twenties       F         10       M       3 yrs       I         11       F       3 mos       I         12       F       Birth       F         13       M       2 yrs       I         15       F       Birth       F         16       F       Birth       I	R	No Daughter: R) SOP	: 30RHT/6XT	RSO Atrophy	LIR rec	recess 4 mm			G153A	AII2IC
6 M 8 yrs 7* M Childhood F 8 M 4 mos 9 F Twenties F 10 M 3 yrs 11 F 3 mos 12 F Birth F 13 M 2 yrs 15 F Birth 1 16 F F Birth 1 16 F F Birth 1 16 F F F Birth 1 16 F F F F F F F F F F F F F F F F F F F	R	No Aunt:	25RHT/14XT	RSO Atrophy	RIO rec	recess	LIR recess 3 mm			
6 M 8 yrs 7* M Childhood F 8 M 4 mos 9 F Twenties F 10 M 3 yrs 11 F 3 mos 12 F Birth F 13 M 2 yrs 15 F Birth F 16 F Birth 1 16 F F Birth 1 16 F F F Birth 1 16 F F F F F F F F F F F F F F F F F F F		Hypertropia	a		RSR rec	recess 3 mm	LLR recess 6 mm			
7*     M     Childhood     F       8     M     4 mos     F       9     F     Twenties     F       10     M     3 yrs     L       11     F     3 mos     L       12     F     Birth     F       13     M     2 yrs     F       14     M     5 mos     F       15     F     Birth     F       16     F     Birth     F		No No	I0LHT/4XT	Normal	LIO rec	recess				A1106C
8 M 4 mos 9 F Twenties F 10 M 3 yrs 11 F 3 mos 12 F Birth F 13 M 2 yrs 15 F Birth 1 16 F F Birth 1 16 F F F Birth 1 16 F F F F F F F F F F F F F F F F F F F	R	No No	35RHT/6ET	<b>RSO</b> Absence	RIO rec	recess	LIR recess 3.5 mm	C-44A**	T7C**	
8 M 4 mos 9 F Twenties 10 M 3 yrs 11 F 3 mos 12 F Birth 13 M 2 yrs 15 F Birth 15 F Birth 16 F Birth 16 F Birth 16 F Birth							LSR resect 3.5 mm			
9 F Twenties F 10 M 3 yrs 11 F 3 mos 12 F Birth F 13 M 2 yrs 14 M 5 mos 15 F Birth F 16 F Birth F		No No	I ORHT	Normal	RIO rec	recess				
10     M     3 yrs     L       11     F     3 mos     L       12     F     Birth     F       13     M     2 yrs     F       13     M     2 yrs     F       14     M     5 mos     F       15     F     Birth     F       16     F     Birth     F			I6RHT/I4XT	Normal	_	recess				
11     F     3 mos       12     F     Birth       13     M     2 yrs       13     M     2 yrs       14     M     5 mos       15     F     Birth       16     F     Birth		No No	8LHT/2XT	LSO Atrophy	LIO rec	recess				
12     F     Birth     F       13     M     2 yrs     F       14     M     5 mos     F       15     F     Birth     F       16     F     Birth     F	Z	No No	10LHT/6XT	LSO Atrophy	LIO rec	recess				
13     M     2 yrs     F       14     M     5 mos     F       15     F     Birth     F       16     F     Birth     F		No No	I ORHT/6XT	Normal	RIO rec	recess		C-9A**	C76G**	
13     M     2 yrs     F       14     M     5 mos     F       15     F     Birth     F       16     F     Birth     F					RSR rec	recess 3 mm				
I4 M 5 mos F I5 F Birth F I6 F Birth F	R	No No	8RHT/30XT	NA		recess 5 mm				
14         M         5 mos         F           15         F         Birth         F           16         F         Birth         F					RMR res	resect 5 mm				
15 F Birth F 16 F Birth F	R	No No	20RHT/16XT	Normal	LIR rec	recess 4.5 mm			G153A	AII2IC
16 F Birth F		No Grandfather	er 20RHT/12XT	Normal	RIO rec	recess				
TT HUT F		stra								
	R	No No	I 8RHT	NA	RIO rec	recess				
EI, esotropia; LTT, jeit ityp	bertropia; Ll	IO, left inferior c	ET, esotropia; LHT, left hypertropia; LIO, left inferior oblique; LIR, left inferior rectus; LLR,	rior rectus; LL	R, left late	eral rectus; L	left lateral rectus; LSO, left superior oblique;	lue; LSR, left	LSR, left superior rectus; NA, not	s; NA, not
avariabre, initi, right ripperuopia, ino, right initerior ounque, init, right initerior recus, ivent, right interiar recus, ivot, right superior ounque, right right superior rectus: SOP- superior oblique muscle palsy: XT- exotropia: 5'-LITR-5'-Intranslated region.	superior obl	ligue muscle pals	sv: XT, exotronia: 5'	IUTR 5'-untral	v, rigiit iat Islated rep	renan recuus, n vion.	NNIN, TIBIIL IIICUIALIEC		ir superior un	idue, ivoiv,
*Patient with superior oblique muscle and trochlea absence. *Father and daughter with superior oblique muscle palsy. **These 2 changes are located on the same strand (reported	e muscle and	d trochlea absend	se. #Father and daugh	ter with superio	or oblique	muscle palsy.	**These 2 changes a	re located on t	he same stran	d (reported
previously [13]).			)	-	-	-	)			-

April	2005
-------	------

Jiang et al.: ARIX and PHOX2B polymorphisms in patients with congenital

Table I	Continued											
			+000		Douton of for	Magnetic		Surgical procedure	cocedure	Nucle	Nucleotide changes	
No. Sex	<ul> <li>Age</li> <li>at onset</li> </ul>	Laterality	history	history	peviation at lar (prism diopters)	resonance imaging		First	Second	Promoter of ARIX	5'-UTR of ARIX-exon I	PHOX2B- exon3
17 M	I.5 yrs	R	No	No	30RHT	Normal	RIO	recess			G153A	
18 1	10 yrs	Ж	No	No	14RHT/8XT	Normal	RIO	recess				
	4 yrs	Ж	No	No	I6RHT/I6XT	RSO Atrophy	RIO	recess				
	Birth	Ж	No	No	14RHT	NA	RIO	recess				
21 M	5 yrs		No	No	20LHT/20ET	NA	LIO	recess				
	9 yrs	Ж	No	No	I0RHT/18XT	RSO Atrophy	LIR	recess 4 mm				AIIZIC
							LLR	LLR recess 6 mm				
	5 yrs		No	No	8LHT	NA	LIO	recess				AIIZIC
24 M	Birth	Ж	No	No	I 6RHT	NA	RIO	recess			G 153A	
25 M	2 yrs	Ж	No	No	6RHT/6XT	Normal	Ч	recess 6 mm	RLO recess			
	2 yrs	Ж	No	Mother:	14RHT	Normal	RIO	recess			G 153A	
				L) SOP								
	38 yrs	_	No	No	4LHT/8XT	LSO Atrophy	LIO	recess		T-4G		
28 F	2 yrs	_	No	No	14LHT	LSO Atrophy	LIO	recess			G 153A	
29 F	Childhood	Ж	No	No	20RHT/4XT	RSO Atrophy	RIO	recess				
30 F	Birth	Ж	No	No	30RHT/14ET	NA	RIO	recess			G 153A	
31 F	Birth	_	No	No	20LHT/14XT	NA	LIO	recess				
ET, esotr available; right supe	ET, esotropia; LHT, left hypertropia; LIO, left available; RHT, right hypertropia; RIO, right in right superior rectus; SOP, superior oblique m	eft hypertrop hypertropia; SOP, superic	ia; LIO, le RIO, right or oblique	ft inferior obl inferior obliq muscle palsy;	ET, esotropia; LHT, left hypertropia; LIO, left inferior oblique; LIR, left inferior rectus; LLR, left lateral available; RHT, right hypertropia; RIO, right inferior oblique; RIR, right inferior rectus; RLR, right lateral right superior rectus; SOP, superior oblique muscle palsy; XT, exotropia; 5'-UTR, 5'-untranslated region.	erior rectus; LL srior rectus; RLF ?-UTR, 5'-untra	-R, lef R, rigt nslated	t lateral rectus; L <sup>5</sup> it lateral rectus; F d region.	ET, esotropia; LHT, left hypertropia; LIO, left inferior oblique; LIR, left inferior rectus; LLR, left lateral rectus; LSO, left superior oblique; LSR, left superior rectus; NA, not available; RHT, right hypertropia; RIO, right inferior oblique; RIR, right inferior rectus; RLR, right lateral rectus; RMR, right medial rectus; RSO, right superior oblique; RSR, right superior rectus; SOP, superior oblique muscle palsy; XT, exotropia; 5'-UTR, 5'-untranslated region.	lique; LSR, left s ectus; RSO, right	superior rectus t superior obli	; NA, not que; RSR,

58

Jiang et al.

April 2005

Table 2	Sequences of	primers us	sed in po	olymerase	chain	reaction	for	ARIX	and PHOX2B	amplification
---------	--------------	------------	-----------	-----------	-------	----------	-----	------	------------	---------------

	Forward 5'-3'	Reverse 5'-3'
ARIX exon la	TCCACACCTCTGAGCCCTAAGACGG	GCCGCAGGGGGCTGTATTGGAAGC
ARIX exon 1b	CCCCGGGCCGATGGACTACT	AGCGGGCCCAGGGATTC
ARIX exon 2	CCCCGGAGCTGGACACAAC	GCTCCCACACCTCCTTCCA
ARIX exon 3a	GATCTCACTCGAGCCTTGC	CTGCACGTGGACTCCTTGGA
ARIX exon 3b	CGGGCCAAGTTCCGCAAACAGGAG	GGAGTTTCTGGGGGCAGGCTCGGA
PHOX2B exon I	GCGTTGAGCTGTGCACATCTC	GCTTCCTATATACGGGCGG
PHOX2B exon 2	GAGTCCTCACATTCTAGCTCC	CACTCGAGGCTCCAGGACTTCG
PHOX2B exon 3a	GGCCACCCTAACCGGTGC	CTGCTGCGCCGCCCTTG
PHOX2B exon 3b	CCAGCTGCGGGGCGAATG	CTGGCTCGCCCGCTGTC

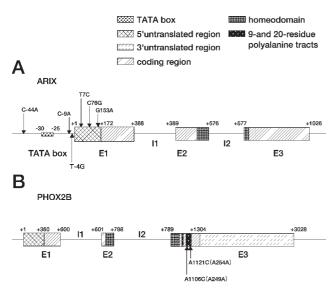

Nucleotide changes of the ARIX gene and PHOX2B gene in Fig. 1 patients with congenital superior oblique muscle palsy in this study. A, Nucleotide changes of the ARIX gene. Above the line are previously reported changes [13]. Below the line, a new change, T-4G, in the promoter region in I patient with congenital superior oblique muscle palsy. The GI53A nucleotide change in the 5'-untranslated region (UTR) of exon I was found in the other 6 patients with congenital superior oblique muscle palsy in addition to the 2 family members reported previously [13]. B, Nucleotide changes of the PHOX2B gene. AII06 C in exon 3 in one patient with congenital superior oblique muscle palsy, resulting in no amino acid substitution (Ala249Ala) (shown in the bracket). AII2I C in exon 3 in the other 5 patients with congenital oblique muscle palsy, also resulting in no amino acid substitution (Ala254Ala) (shown in the bracket). Both are located in the 20-residue polyalanine tract. The numbering system indicates the position of the sequence of the ARIX mRNA (GenBank accession number: NM-005169) and the PHOX2B mRNA (GenBank accession number: NM-003924), and all nucleotide numbers were assigned relative to the transcription start site.

As reported previously [13], one patient (Case 7) with the absence of the superior oblique muscle had a combination of C-44A in the promoter region and T7 C in the 5'-untranslated region (UTR) of exon 1, while another patient (Case 12) with the normal superior oblique muscle on magnetic resonance imaging had a combination of C-9A in the promoter region and C76G in the 5'-UTR of exon 1. In addition to these 2 patients, this study revealed that a third patient (Case 27) with superior oblique muscle atrophy on magnetic resonance imaging had a new change, T-4G, in the promoter region of the ARIX gene. This new change was not found in the 54 normal individuals. The other 8 patients, including the 2 members of the family in our previous report  $\begin{bmatrix} 13 \end{bmatrix}$  (Cases 3, 4, 14, 17, 24, 26, 28, and 30) had a heterozygous nucleotide change of G153A in the 5'-UTR of the exon 1. This G153A nucleotide change of the ARIX gene alone had a significant association with congenital superior oblique muscle palsy (P = 0.0259, Fisher exact probability test, Table 4). When the 22 patients who underwent magnetic resonance imaging were divided into 2 groups, 12 patients with a normal superior oblique muscle and 10 patients with muscle atrophy, there was no significant association of the G153A nucleotide change with the muscle atrophy (P = 0.6462, Fisher exact probability test, Table 4).

As for the PHOX2B gene, one homozygous change of G1234 C in exon 3, compared with the GenBank sequence, was found in the PHOX2B gene of all 31 congenital superior oblique muscle palsy patients and the 54 normal individuals, producing an amino acid substitution of Gly292Ala (not shown in Fig. 1). Six patients

#### 60 Jiang et al.

#### Acta Med. Okayama Vol. 59, No. 2

#### Table 3 Any types of polymorphisms of the ARIX gene and congenital superior oblique muscle palsy

Subjects	The total number	The number with ARIX polymorphisms	Fisher exact probability test P value
All CSOP patients	31	11	0.0022
			(all CSOP patients vs. controls)
With SO atrophy	10	3	0.6749
			(SO atrophy <i>vs.</i> no SO atrophy)
Without SO atrophy	12	5	
With SO absence	I	I	
SO status unknown	8	2	
Controls	54	4	

CSOP, congenital superior oblique muscle palsy; SO, superior oblique muscle.

Table 4 GI53A nucleotide change of the ARIX gene and congenital superior oblique muscle palsy

Subjects	The total number	The number with GI53A	Fisher exact probability test P value
All CSOP patients	31	8	0.0259 (all CSOP patients vs. controls)
With SO atrophy	10	2	0.6462 (SO atrophy vs. no SO atrophy)
Without SO atrophy	12	4	
With SO absence	I	0	
SO status unknown	8	2	
Controls	54	4	

CSOP, congenital superior oblique muscle palsy; SO, superior oblique muscle.

with congenital superior oblique muscle palsy were found to carry heterozygous nucleotide changes in the PHOX2B gene (Table 1, Fig. 1B): 1 patient (Case 6) with the normal superior oblique muscle had A1106 C in exon 3, resulting in no amino acid substitution (Ala249Ala), while 5 patients (Cases 2, 4, 14, 22, and 23) had A1121 C in exon 3, also resulting in no amino acid substitution (Ala254Ala). These 2 kinds of heterozygous nucleotide changes, located in "the 20-residue polyalanine tract" (Fig. 1B), were absent in the 54 normal individuals.

Among the 31 patients with congenital superior oblique muscle palsy, 2 patients (Cases 4 and 14) had both the G153A change in the 5'-UTR of exon 1 of the ARIX gene and the A1121 C change in exon 3 of the PHOX2B gene. One of these 2 patients (Case 4) is the father of the family with congenital superior oblique muscle palsy, while his affected eldest daughter (Case 3) was found to carry only the G153A change in the ARIX gene, but not the A1121 C change in the PHOX2B gene. However, his unaffected youngest daughter was found to carry both changes in the ARIX gene and the PHOX2B gene.

#### Discussion

In the present study, we found a new nucleotide change, T-4G, in the promoter region of the ARIX gene in one patient who showed superior oblique muscle atrophy on magnetic resonance imaging. This change was not found in the 54 normal individuals. Furthermore, 6 additional patients had the same change of G153A in the 5'-UTR of exon 1 in the present study, as did the 2 family members who both had congenital superior oblique muscle palsy [13]. The G153A nucleotide change alone had a significant association with congenital superior oblique muscle palsy. The presence of any nucleotide including the G153A change, changes, was also significantly associated with congenital superior oblique muscle palsy. The combinations of nucleotide changes in the promoter region and the 5'-UTR of exon 1 were found in Cases 7 and 12. In general, mutations in the 5'-UTR and in the promoter region have been proven to inhibit the initiation of translation and to reduce promoter activity, respectively. These 2 types of combinations of nucleotide changes are therefore presumed to reduce ARIX transcription and translation, giving rise to low levels of the normal protein, as discussed in our previous report [13].

Taken together, the results in the present study support our conclusion, as mentioned in our previous article, that ARIX gene polymorphisms may be one genetic risk factor for the development of congenital superior oblique muscle palsy [13].

The etiology of congenital superior oblique muscle palsy remains the subject of controversy. Earlier works suggested the aplasia of the trochlear nucleus [8, 15], and later studies indicated anatomic abnormalities of the superior oblique tendon and/or the muscle [3, 16]. In this study, we analyzed the association of the ARIX gene polymorphisms and superior oblique muscle palsy with or without the muscle atrophy revealed by magnetic resonance imaging. However, no significant association with the muscle atrophy was found. One explanation might be that the statistics in this study was unreliable because magnetic resonance imaging was not performed in all patients.

In this study, one homozygous missense change of G1234 C in exon 3 of the PHOX2B gene was found in all patients and normal individuals, in comparison with the GenBank sequence, producing an amino acid substitution of Gly292Ala. This change of Gly292Ala is located outside the brachyury-like domain and homeodomain regions, which are highly conserved among species. Therefore, this Gly292Ala change is likely due to either a polymorphism of the PHOX2B gene, a common trait in the Japanese population, or an error in the GenBank Sequence. Two heterozygous changes of A1106 C and A1121 C in exon 3 of PHOX2B, which are located in the 20-residue polyalanine tract, were found in 6 patients with congenital superior oblique muscle palsy, but were absent in normal individuals. These changes might be another genetic risk factor for the development of congenital superior oblique muscle palsy.

The PHOX2B gene maps to chromosome 4p12, and encodes a highly conserved homeobox transcription factor of 314 amino acids with 2 short and stable polyalanine repeats of 9 and 20 residues, respectively [17]. It is expressed in the branchiomotor and visceral motor neurons, the oculomotor and trochlear nuclei, and the sympathetic, parasympathetic and enteric ganglia [18, 19]. Both Arix and Phox2b are expressed in the oculomotor and trochlear nuclei in mice, and the expression pattern of Phox2b in Arix-null mice indicates that Arix regulates Phox2b directly or indirectly in cranial ganglia [14]. Furthermore, cross-regulation and interaction occur between Arix and Phox2b [14, 20, 21]. It has been reported that PHOX2B is the major diseasecausing gene in congenital central hypoventilation syndrome (CCHS) and Hirschsprung's disease, indicating the essential role of PHOX2B in the normal patterning of the autonomic nervous system [22–26]. From a clinical point of view, overlapping features are observed between congenital central hypoventilation syndrome (CCHS) and congenital fibrosis of the extraocular muscles type 2 (CFEOM2) [22, 27]. In addition, patients with CCHS sometimes show hypertropia, which might be a manifestation of the congenital superior oblique muscle palsy [27]. These animal experiments and clinical observations in humans, taken together, support the possible role of PHOX2B in the development of congenital superior oblique muscle palsy.

The combination of heterozygous nucleotide changes in the ARIX gene and PHOX2B gene was found in one unrelated patient, and also in the affected father and unaffected youngest daughter of a family with congenital superior oblique muscle palsy, while the affected eldest daughter only carried the G153A change in the ARIX gene [13]. Such inconsistency in the combination of 2 gene polymorphisms suggests that the nucleotide change of G153A in the ARIX gene may be the major polymorphism, which co-segregates with the congenital superior oblique muscle palsy. Furthermore, in this family with superior oblique muscle palsy, there is at least no additive effect of the polymorphisms in the ARIX gene and the PHOX2B gene.

In conclusion, both the ARIX gene and PHOX2B gene polymorphisms may be genetic risk factors for the development of congenital superior oblique muscle palsy, but the ARIX gene may play a more important role.

Acknowledgments. The authors would like to thank Dr. Elizabeth C. Engle and Dr. Jeanne Amiel for providing information on the primers for the ARIX gene and the PHOX2B gene, respectively.

#### References

- Helveston EM, Krach D, Plager DA and Ellis FD: A new classification of superior oblique palsy based on congenital variations in the tendon. Ophthalmology (1992) 99: 1609–1615.
- Matsuo T, Ohtsuki H, Sogabe Y, Konishi H, Takenawa K and Watanabe Y: Vertical abnormal retinal correspondence in three patients with congenital absence of the superior oblique muscle. Am J Ophthalmol (1988) 106: 341–345.
- Sato M: Magnetic resonance imaging and tendon anomaly associated with congenital superior oblique palsy. Am J Ophthalmol (1999) 127: 379–387.
- 4. Chan TK and Demer JL: Clinical features of congenital absence of the

#### 62 Jiang et al.

superior oblique muscle as demonstrated by orbital imaging. J AAPOS (1999) 3: 143-150.

- Bhola RM, Horne GV, Squirrell DM, Chan TK and Kumar D: Autosomal dominant congenital superior oblique palsy. Eye (2001) 15: 479-484.
- Botelho PJ and Giangiacomo JG: Autosomal-dominant inheritance of congenital superior oblique palsy. Ophthalmology (1996) 103: 1508– 1511.
- Harris DJ Jr, Memmen JE, Katz NN and Parks MM: Familial congenital superior oblique palsy. Ophthalmology (1986) 93: 88–90.
- Astle WF and Rosenbaum AL: Familial congenital fourth cranial nerve palsy. Arch Ophthalmol (1985) 103: 532–535.
- Zellmer E, Zhang Z, Greco D, Rhodes J, Cassel S and Lewis EJ: A homeodomain protein selectively expressed in noradrenergic tissue regulates transcription of neurotransmitter biosynthetic genes. J Neurosci (1995) 15: 8109–8120.
- Morin X, Cremer H, Hirsch MR, Kapur RP, Goridis C and Brunet JF: Defects in sensory and autonomic ganglia and absence of locus coeruleus in mice deficient for the homeobox gene Phox2a. Neuron (1997) 18: 411–423.
- Guo S, Brush J, Teraoka H, Goddard A, Wilson SW, Mullins MC and Rosenthal A: Development of noradrenergic neurons in the zebrafish hindbrain requires BMP, FGF8, and the homeodomain protein soulless/Phox2a. Neuron (1999) 24: 555–566.
- Nakano M, Yamada K, Fain J, Sener EC, Selleck CJ, Awad AH, Zwaan J, Mullaney PB, Bosley TM and Engle EC: Homozygous mutations in ARIX(PHOX2A) result in congenital fibrosis of the extraocular muscles type 2. Nat Genet (2001) 29: 315–320.
- Jiang Y, Matsuo T, Fujiwara H, Hasebe S, Ohtsuki H and Yasuda T: ARIX gene polymorphisms in patients with congenital superior oblique muscle palsy. Br J Ophthalmol (2004) 88: 263–267.
- Pattyn A, Morin X, Cremer H, Goridis C and Brunet JF: Expression and interactions of the two closely related homeobox genes Phox2a and Phox2b during neurogenesis. Development (1997) 124: 4065– 4075.
- Mansour AM and Reinecke RD: Central trochlear palsy. Surv Ophthalmol (1986) 30: 279–297.
- Demer JL and Miller JM: Magnetic resonance imaging of the functional anatomy of the superior oblique muscle. Invest Ophthalmol Vis Sci (1995) 36: 906–913.
- Yokoyama M, Watanabe H and Nakamura M: Genomic structure and functional characterization of NBPhox (PMX2B), a homeodomain

#### Acta Med. Okayama Vol. 59, No. 2

protein specific to catecholaminergic cells that is involved in second messenger-mediated transcriptional activation. Genomics (1999) 59: 40–50.

- Brunet JF and Pattyn A: Phox2 genes from patterning to connectivity. Curr Opin Genet Dev (2002) 12: 435–440.
- Pattyn A, Hirsch M, Goridis C and Brunet JF: Control of hindbrain motor neuron differentiation by the homeobox gene Phox2b. Development (2000) 127: 1349–1358.
- Flora A, Lucchetti H, Benfante R, Goridis C, Clementi F and Fornasari D: Sp proteins and Phox2b regulate the expression of the human Phox2a gene. J Neurosci (2001) 21: 7037–7045.
- Hong SJ, Kim CH and Kim KS: Structural and functional characterization of the 5' upstream promoter of the human Phox2a gene: possible direct transactivation by transcription factor Phox2b. J Neurochem (2001) 79: 1225–1236.
- Amiel J, Laudier B, Attie-Bitach T, Trang H, de Pontual L, Gener B, Trochet D, Etchevers H, Ray P, Simonneau M, Vekemans M, Munnich A, Gaultier C and Lyonnet S: Polyalanine expansion and frameshift mutations of the paired-like homeobox gene PHOX2B in congenital central hypoventilation syndrome. Nat Genet (2003) 33: 459–461.
- 23. Matera I, Bachetti T, Puppo F, Di Duca M, Morandi F, Casiraghi GM, Cilio MR, Hennekam R, Hofstra R, Schober JG, Ravazzolo R, Ottonello G and Ceccherini I: PHOX2B mutations and polyalanine expansions correlate with the severity of the respiratory phenotype and associated symptoms in both congenital and late onset central hypoventilation syndrome. J Med Genet (2004) 41: 373-380.
- Trochet D, Bourdeaut F, Janoueix-Lerosey I, Deville A, de Pontual L, Schleiermacher G, Coze C, Philip N, Frebourg T, Munnich A, Lyonnet S, Delattre O and Amiel J: Germline mutations of the paired-like homeobox 2B (PHOX2B) gene in neuroblastoma. Am J Hum Genet (2004) 74: 761–764.
- Benailly HK, Lapierre JM, Laudier B, Amiel J, Attie T, De Blois MC, Vekemans M and Romana SP: PMX2B, a new candidate gene for Hirschsprung's disease. Clin Genet (2003) 64: 204–209.
- Pattyn A, Morin X, Cremer H, Goridis C and Brunet JF: The homeobox gene Phox2b is essential for the development of autonomic neural crest derivatives. Nature (1999) 399: 366–370.
- Goldberg DS and Ludwig IH: Congenital central hypoventilation syndrome: ocular findings in 37 children. J Pediatr Ophthalmol Strabismus (1996) 33: 175–180.