



Maboni, G. and Frosth, S. and Aspán, A. and
Tötemeyer, Sabine (2016) Ovine footrot: new insights
into bacterial colonisation. Veterinary Record, 179 (9).
228/1-228/6. ISSN 2042-7670

Access from the University of Nottingham repository:

http://eprints.nottingham.ac.uk/37672/1/PDF%20final%20submission_Maboni%20et%20al_VetRec_12May2016.pdf

Copyright and reuse:

The Nottingham ePrints service makes this work by researchers of the University of Nottingham available open access under the following conditions.

This article is made available under the University of Nottingham End User licence and may be reused according to the conditions of the licence. For more details see:
http://eprints.nottingham.ac.uk/end_user_agreement.pdf

A note on versions:

The version presented here may differ from the published version or from the version of record. If you wish to cite this item you are advised to consult the publisher's version. Please see the repository url above for details on accessing the published version and note that access may require a subscription.

For more information, please contact eprints@nottingham.ac.uk

Ovine footrot: new insights into bacterial colonisation

Journal:	<i>Veterinary Record</i>
Manuscript ID	vetrec-2015-103610.R2
Article Type:	Paper
Date Submitted by the Author:	n/a
Complete List of Authors:	Maboni, Grazieli; University of Nottingham, School of Veterinary Medicine and Science Frosth, Sara; University of Agricultural Sciences, Department of Biomedical Sciences and Veterinary Public Health Aspán, Anna; National Veterinary Institute, Department of Microbiology Totemeyer, Sabine; University of Nottingham, School of Veterinary Medicine and Science
Abstract:	Ovine footrot is characterised by interdigital dermatitis (ID) and by the separation of the skin and hoof horn (underrunning footrot). <i>Dichelobacter nodosus</i> is the essential pathogen causing footrot; the role of other microorganisms in this disease remains unclear. The aims of this study were: (i) to investigate the colonisation of <i>D. nodosus</i> , <i>Fusobacterium necrophorum</i> and <i>Treponema</i> spp. in biopsies from the ovine interdigital skin of healthy, ID and footrot affected feet and (ii) to characterize the virulence of <i>D. nodosus</i> strains in those biopsies. Post-slaughter biopsy samples (n=241) were collected and analysed by real-time PCR to determine prevalence and load of the different bacterial species. The highest prevalence and load of <i>D. nodosus</i> were found on feet with ID. The vast majority of samples contained virulent <i>D. nodosus</i> and some samples contained both virulent and benign <i>D. nodosus</i> . Notably, the more pathogenic subspecies of <i>F. necrophorum</i> was found in samples from UK sheep. Our findings provide further insights into the role bacterial colonisation may play in the early stage of ID and in the progression towards footrot.

1
2
3
4
5
6
7
8
9
10
11
12
13
14
15
16
17
18
19
20
21
22
23
24
25
26
27
28
29
30
31
32
33
34
35
36
37
38
39
40
41
42
43
44
45
46
47
48
49
50
51
52
53
54
55
56
57
58
59
60

1 **Ovine footrot: new insights into bacterial colonisation**

2
3
4
5
6
7
8
9
10
11
12
13
14
15
16
17
18
19
20
21
22
23
24
25
26
27
28
29
30
31
32
33
34
35
36
37
38
39
40
41
42
43
44
45
46
47
48
49
50
51
52
53
54
55
56
57
58
59
60

G. Maboni^a BVetMed, MSc; **S. Frosth**^{b,c} MSc; **A. Aspán**^c MSc, PhD;
S. Töttemeyer^{a,d} DiplBiol, PhD

^a University of Nottingham, School of Veterinary Medicine and Science,
Sutton Bonington, United Kingdom

^b Department of Biomedical Sciences and Veterinary Public Health, Swedish
University of Agricultural Sciences, Uppsala, Sweden

^c Department of Microbiology, National Veterinary Institute (SVA), Uppsala,
Sweden

^d Email for correspondence: sabine.tottemeyer@nottingham.ac.uk

28

29 **ABSTRACT**

30 Ovine footrot is characterised by interdigital dermatitis (ID) and by
31 the separation of the skin and hoof horn (underrunning footrot).
32 *Dichelobacter nodosus* is the essential pathogen causing footrot; the role of
33 other microorganisms in this disease remains unclear. The aims of this
34 study were: (i) to investigate the colonisation of *D. nodosus*,
35 *Fusobacterium necrophorum* and *Treponema* spp. in biopsies from the
36 ovine interdigital skin of healthy, ID and footrot affected feet and (ii) to
37 characterize the virulence of *D. nodosus* strains in those biopsies. Post-
38 slaughter biopsy samples (n=241) were collected and analysed by real-
39 time PCR to determine prevalence and load of the different bacterial
40 species. The highest prevalence and load of *D. nodosus* were found on feet
41 with ID. The vast majority of samples contained virulent *D. nodosus* and
42 some samples contained both virulent and benign *D. nodosus*. Notably, the
43 more pathogenic subspecies of *F. necrophorum* was found in samples from
44 UK sheep. Our findings provide further insights into the role bacterial
45 colonisation may play in the early stage of ID and in the progression
46 towards footrot.

47

INTRODUCTION

Ovine footrot is a major cause of lameness affecting sheep welfare worldwide (Goddard and others 2006), it is characterized by two different clinical presentations, interdigital dermatitis (ID) and underrunning footrot. ID is an initial inflammation of the interdigital skin where the superficial epidermal layers are inflamed, damaged and slough off irregularly and it may develop into underrunning footrot, which is characterized by the separation of the hoof horn from the sensitive underlying tissue (Beveridge 1941, Egerton and others 1969). In Australia, mild/benign footrot is also used synonymously for ID and underrunning footrot is called virulent footrot (Raadsma and Dhungyel 2013).

Footrot is a complex disease with *Dichelobacter nodosus*, a Gram negative anaerobic bacterium, as the essential pathogen causing underrunning footrot (Egerton and others 1969, Kennan and others 2001, Han and others 2008, Kennan and others 2010). *D. nodosus* load was found to be already increased in ID prior to the development of underrunning footrot, therefore suggesting that *D. nodosus* load drives the early stages of infection (Witcomb and others 2014, Witcomb and others 2015). Additionally, the occurrence of this disease is associated with different factors such as the virulence of *D. nodosus* strains (Kennan and others 2010), farm management (Green and others 2007), environmental conditions (Wassink and others 2005, Muzafar and others 2016) and initial damage in the epithelium of the interdigital skin (Beveridge 1941, Egerton and others 1969).

Whole genome sequencing demonstrated that *D. nodosus* has a global conserved bimodal population, correlating with virulent and benign phenotypes (Kennan and others 2014). A large number of virulent *D. nodosus* strains were identified in Australia (Kennan and others 2014), while in Scandinavian countries, such as Sweden, mainly benign strains have been found (Frosth and others 2015). In UK flocks, virulent *D. nodosus* was more prevalent than benign in swabs from sheep with ID and footrot (Moore and others 2005). Virulent and benign *D. nodosus* strains differ in their ability to degrade the extracellular matrix of the host due to enzymatic activity of extracellular proteases (Riffkin and others 1995). The acidic protease AprV2 is responsible for the overall elastase activity of virulent strains and was shown to be essential for the development of footrot, while the acidic protease AprB2 is associated with a benign phenotype (Kennan and others 2010). Importantly, presence of virulent *D. nodosus* strains does not always correlate with severity of clinical presentations since virulent *D. nodosus* has also been identified in sheep without any clinical sign and in ID cases (Stäubli and others 2014, Moore and others 2005).

In addition, *Fusobacterium necrophorum*, *Treponema* spp. and a range of other bacterial genera have been identified in the ovine interdigital skin (Roberts and Egerton 1969, Bennett and others 2009, Calvo-Bado and others 2011, Frosth and others 2015). The role of *F. necrophorum* in this disease still needs to be fully understood, with two hypothesis currently discussed: (1) *F. necrophorum* is important to

1
2
3
4
5
6
7
8
9
10
11
12
13
14
15
16
17
18
19
20
21
22
23
24
25
26
27
28
29
30
31
32
33
34
35
36
37
38
39
40
41
42
43
44
45
46
47
48
49
50
51
52
53
54
55
56
57
58
59
60

96 establish ID prior to *D. nodosus* infection and hence initiates the disease
97 (Egerton and others 1969), or (2) *F. necrophorum* is involved in the
98 persistence and severity of footrot, once the underrunning lesion has
99 developed, playing a role as an opportunistic, secondary pathogen
100 (Witcomb and others 2014, Witcomb and others 2015). *F. necrophorum* is
101 divided into subspecies *necrophorum* and *funduliforme*, the first is
102 described to be more pathogenic (Tan and others 1996).

103 *Treponema* spp. are usually free living spirochetes, but they have
104 been associated with contagious ovine digital dermatitis (CODD) (Sullivan
105 and others 2015) and bovine digital dermatitis (BDD) (Gomez and others
106 2012). BDD and CODD have polytreponemal aetiology with different
107 *Treponema* species involved in their pathogenesis (Sayers and others
108 2009, Sullivan and others 2015). Initial identification of spirochetes in
109 ovine footrot lesions was reported by Beveridge (1941). Recent studies
110 identified *Treponema* spp. in a sheep with ID lesions from a flock with
111 footrot history (Calvo-Bado and others 2011) and were found in both flocks
112 and feet, with and without footrot (Frosth and others 2015). Hence it
113 suggests that further investigation to elucidate their role and whether
114 different species of *Treponema* can be identified in ovine footrot is
115 warranted.

116 Taken together, current data suggest that footrot is a polymicrobial
117 disease and *D. nodosus* and other microorganisms might have a synergistic
118 relationship. However, the role of bacterial diversity and load and how that
119 differ between healthy, ID and footrot feet remains unclear. In this

context, the aims of this study were (i) to investigate the colonisation of *D. nodosus*, *F. necrophorum*, *Treponema* spp. and eubacteria, and (ii) to characterize the virulence of *D. nodosus* strains in a cross section of healthy, ID and footrot abattoir biopsies from the ovine interdigital skin.

MATERIAL AND METHODS

Collection of tissue biopsies

This study included 241 ovine interdigital post-slaughter biopsies collected at an abattoir using a convenience sampling approach due to variable availability of the clinical conditions at slaughter. The entire sample set included 79 healthy, 39 mild interdigital dermatitis (slight lesion with $\leq 5\%$ of the interdigital skin space affected), 26 moderate/severe interdigital dermatitis (interdigital skin lesions with $\geq 5\%$ of the interdigital space affected), and 97 footrot samples (Table 1). Of these, 40 animals had all four feet sampled, total of 160 samples. During two visits to the abattoir (01/11/2013 and 04/11/2013) it was not possible to follow the same animal on the processing line, therefore 78 feet biopsies were collected without the information if they belonged to the same sheep (Table 1). Since the animals were sampled in the processing line of the abattoir, no information regarding sheep breed or other characteristics were available for this study.

At the abattoir, all feet disease status was scored by two different scorers with one of the scorers present during all visits in order to standardise the sampling and scoring method, for details see Table 1. The

1
2
3
4
5
6
7
8
9
10
11
12
13
14
15
16
17
18
19
20
21
22
23
24
25
26
27
28
29
30
31
32
33
34
35
36
37
38
39
40
41
42
43
44
45
46
47
48
49
50
51
52
53
54
55
56
57
58
59
60

144 scoring system was adapted from Parsonson and others (1967), allowing
145 classification into healthy, ID or footrot feet according to established
146 scoring criteria: absence of interdigital skin lesion = healthy; slight
147 interdigital skin lesion ($\leq 5\%$ affected) = mild ID; moderate to severe ID
148 lesion ($> 5\%$ affected); presence of underrunning lesion = footrot.

149 Tissues were collected as described previously (Davenport and
150 others 2014) and placed into RNALater[®] (Sigma-Aldrich, Saint Louis, USA)
151 at 4°C prior to long term storage at -20°C.

152

153 **DNA extraction and real-time PCR assays**

154 For enzymatic digestion, each tissue was cut into small pieces and
155 incubated with 180µl of ATL buffer and 20µl of proteinase K (20mg/ml)
156 (QIAGEN, Hilden, Germany) at 56°C for 3 hours. DNA was isolated using
157 the QIAamp cador[®] kit according to manufacturer's recommendations and
158 eluted in 50µl AVE buffer (QIAGEN, Hilden, Germany). The final DNA
159 concentration was determined using NanoDrop[®] (ND-1000, (Thermo Fisher
160 Scientific Inc., Waltham, USA). Bacterial load was quantified using real-
161 time PCR based on *16S rRNA* gene for eubacteria (Strub and others 2007)
162 and *D. nodosus* (Frosth and others 2012) and the intergenic spacer region
163 2 (ISR2) containing a tRNA^{Ile} gene for *Treponema* spp. (Frosth and others
164 2015). Real-time PCR for *F. n.* subsp. *necrophorum* and *F. n.* subsp.
165 *funduliforme* targeted the *gyrB* gene (Frosth and others 2015).
166 Differentiation between virulent and benign *D. nodosus* was performed
167 based on the presence of *aprV2* (virulent) and *aprB2* (benign) genes

(Frosth and others 2015). *D. nodosus* and eubacteria assays were performed using PCR Lightcycler[®] 480 (Roche Applied Science, Penzberg, Germany). Virulent and benign *D. nodosus*, *F. necrophorum* and *Treponema* spp. assays were carried out in an Applied Biosystems[®] 7500 Fast Real-Time PCR System (Thermo Fisher Scientific Inc., Waltham, USA).

173

174 **Statistical analysis**

175 Fisher's exact test was performed for bacterial prevalence and One-
176 way ANOVA followed by Dunn's multiple comparisons test for bacterial load
177 using GraphPad Prism[®] (Version 6.0, La Jolla, USA). Confidence intervals of
178 the prevalence data were calculated using Graphpad Software
179 (<http://graphpad.com/quickcalcs/confInterval2/>). A P-value ≤ 0.05 was
180 considered significant.

181

182 **RESULTS**

183 **Prevalence and load of *D. nodosus*, *F. necrophorum* and *Treponema* 184 *spp.* in tissues from the ovine interdigital skin**

185 The prevalence of *D. nodosus*, *F. necrophorum*, *Treponema* spp.
186 and eubacteria was investigated in the ovine interdigital skin biopsies. All
187 samples were positive for eubacteria (100% of prevalence). Both total
188 *D. nodosus* and virulent *D. nodosus* were significantly more prevalent in
189 mild ID ($P < 0.05$ and $P < 0.01$, respectively), moderate/severe ID ($P < 0.001$
190 and $P < 0.0001$, respectively) and footrot ($P < 0.05$ and $P < 0.01$,

1
2
3
4
5
6
7
8
9
10
11
12
13
14
15
16
17
18
19
20
21
22
23
24
25
26
27
28
29
30
31
32
33
34
35
36
37
38
39
40
41
42
43
44
45
46
47
48
49
50
51
52
53
54
55
56
57
58
59
60

191 respectively) in comparison with healthy feet, with highest prevalence in
192 moderate/severe ID samples. Moreover, total *D. nodosus* and virulent
193 *D. nodosus* were significantly more prevalent in moderate to severe ID
194 than in footrot samples (Fig 1a, see online supplementary appendix 1). In
195 contrast, benign *D. nodosus* was only detected in 7% (17/241) of the
196 samples (Fig 1b). Mixed populations of benign and virulent *D. nodosus*
197 strains were found in a small number of samples across all clinical
198 conditions (Fig 1b).

199 *F. necrophorum* was detected in 15% (36/241) of the samples,
200 with 14.5% (35/241) positive for *F. necrophorum* subsp. *necrophorum*,
201 only two samples positive for *F. necrophorum* subsp. *funduliforme* and one
202 sample positive for both subspecies. *F. necrophorum* was significantly more
203 prevalent in footrot than in healthy feet ($P<0.05$) (Fig 1c). Presence of
204 both *D. nodosus* and *F. necrophorum* in the same tissue sample or virulent
205 *D. nodosus* and *F. necrophorum* in the same tissue was significantly higher
206 in footrot compared to healthy feet ($P<0.01$ and $P<0.01$, respectively).
207 *Treponema* spp. prevalence was very low (8%, 20/241) and similar across
208 all clinical conditions (Fig 1d) (see online supplementary appendix 1).

209 Similar proportion of eubacterial DNA was detected at around
210 $0.06\% \pm 0.020$ (mean \pm standard error of the mean) of total DNA for all
211 samples, with $0.07\% \pm 0.041$ for healthy samples, $0.028\% \pm 0.007$ mild ID,
212 0.027 ± 0.011 for moderate/severe ID and 0.073 ± 0.039 for footrot
213 samples. *D. nodosus* load was significantly higher in moderate/severe ID
214 and footrot in comparison to healthy feet ($P<0.0001$ for both) (Fig 2a).

1
2
3 215 Virulent *D. nodosus* load was significantly increased in mild ID,
4
5 216 moderate/severe ID and footrot compared with a healthy feet ($P=0.001$,
6
7 217 $P<0.0001$ and $P<0.0001$, respectively), with highest load in
8
9 218 moderate/severe ID (Fig 2b). *F. necrophorum* load was significantly
10
11 219 increased in footrot but not in ID samples ($P=0.022$) (Fig 2c). The highest
12
13 220 *Treponema* spp. load was found in footrot followed by healthy feet (Fig
14
15 221 2d).

16
17
18
19 222 In summary, while eubacterial load were similar in all feet, both
20
21 223 prevalence and load of total and virulent *D. nodosus* were highest in
22
23 224 moderate to severe ID, while *F. necrophorum* were highest in footrot
24
25 225 samples.
26
27
28

29 226

30 31 32 227 **DISCUSSION**

33
34 228 In this study we provided further insights into the bacterial
35
36 229 colonisation present in healthy, ID and footrot ovine feet. We found similar
37
38 230 patterns regarding the prevalence and load of *D. nodosus* and
39
40 231 *F. necrophorum* in post slaughter biopsies from the interdigital space as
41
42 232 previous studies in UK sheep flocks using swabs and biopsies (Moore and
43
44 233 others 2005, Calvo-Bado and others 2011, Witcomb and others 2014,
45
46 234 Witcomb and others 2015).

47
48
49
50 235 As expected, the highest *D. nodosus* prevalence and load found in
51
52 236 this study was in ID samples, hence supporting the hypothesis that
53
54 237 *D. nodosus* drives the development of the early stages of footrot (Witcomb
55
56 238 and others 2014, Witcomb and others 2015). Interestingly, *D. nodosus* was
57
58
59
60

1
2
3
4
5
6
7
8
9
10
11
12
13
14
15
16
17
18
19
20
21
22
23
24
25
26
27
28
29
30
31
32
33
34
35
36
37
38
39
40
41
42
43
44
45
46
47
48
49
50
51
52
53
54
55
56
57
58
59
60

239 found in a large proportion of biopsy samples from healthy feet (58%,
240 46/79), suggesting it might be present in the stratum corneum (horny
241 layer) but not necessarily causing disease. It is also possible that these
242 visibly healthy feet might have had subclinical footrot and may have
243 developed underrunning lesions in the following days. Risk factors for the
244 development of underrunning footrot in addition to the presence of virulent
245 *D. nodosus* include poor foot conformation (Kaler and others 2010),
246 superficial skin damage (Egerton and others 1969), sheep breed (Emery
247 and others 1984) and presence of co-infecting bacteria such as
248 *F. necrophorum* (Egerton and others 1969, Roberts and Egerton 1969).

249 In this study, the majority of *D. nodosus* present in the ovine
250 interdigital skin biopsies were virulent strains. Similarly, high prevalence of
251 virulent *D. nodosus* in the UK sheep was identified previously using
252 gelatinase gel protease assay (Moore and others 2005). Therefore, these
253 studies demonstrate that virulent strains are currently circulating in UK
254 flocks. In contrast, in Sweden where underrunning footrot is not endemic,
255 most of the *D. nodosus* were found to be benign (Frosth and others 2015).
256 We found a mixed population of benign and virulent *D. nodosus* strains in
257 the same feet, a potential synergistic role of benign and virulent strains
258 needs still to be investigated.

259 *F. necrophorum* prevalence and load were higher in footrot than in
260 ID and healthy samples. These results, together with other published data
261 that also found an increased presence of *F. necrophorum* in footrot lesions
262 (Beveridge 1941, Bennett and others 2009, Witcomb and others 2014,

Witcomb and others 2015), support the hypothesis that *F. necrophorum* contributes to the pathogenesis of underrunning footrot. *F. necrophorum* was presumed to facilitate *D. nodosus* invasion (Egerton and others 1969), in the present study we found that the presence of both *D. nodosus* and *F. necrophorum* in the same tissue was significantly higher in footrot than in healthy feet; nevertheless, the exact nature and the role of the synergy between *F. necrophorum* and *D. nodosus* remains unclear.

Only a small number (9%, 7/79) of healthy biopsy samples were positive for *F. necrophorum* in this study. Similarly, Witcomb and others (2015) found low prevalence of *F. necrophorum* in swabs (8%, 1/12) and biopsies (8%, 1/12) from healthy feet, but in an earlier study where swabs were repeatedly collected from 18 sheep during 5 weeks, *F. necrophorum* was found in 62% (140/225) of healthy feet (Witcomb and others 2014). This suggests that the prevalence of *F. necrophorum* in healthy feet varies according to sampling structure and collection methods. *F. necrophorum* is a commensal in the alimentary tract (Smith and Thornton 1997) and might be present in faeces contaminating ovine feet. Moreover, it was also detected on swabs taken from the oral cavity of sheep and suggested it might be transmitted from the mouth of sheep to the paddock (Bennet and others 2009); hence, the significance of *F. necrophorum* in healthy ovine interdigital skin remains unclear, it may colonise healthy skin as a commensal microorganism without causing any skin disease, while in damaged skin, *F. necrophorum* colonisation may initiate ID and, thus, predispose the invasion of *D. nodosus*. Whether *D. nodosus* essentially

1
2
3
4
5
6
7
8
9
10
11
12
13
14
15
16
17
18
19
20
21
22
23
24
25
26
27
28
29
30
31
32
33
34
35
36
37
38
39
40
41
42
43
44
45
46
47
48
49
50
51
52
53
54
55
56
57
58
59
60

287 requires *F. necrophorum* colonisation to facilitate its skin invasion remains
288 unclear.

289 *F. necrophorum* is divided into subspecies *necrophorum* and
290 *funduliforme*, the first is described to be more pathogenic due to a higher
291 lipopolysaccharide content and higher production of leukotoxin (Tan and
292 others 1996). In this study, the majority of positive samples for
293 *F. necrophorum* was subsp. *necrophorum*. Previous studies investigating
294 this bacterium in UK flocks did not differentiate the subspecies of
295 *F. necrophorum* (Witcomb and others 2014, Witcomb and others 2015).
296 Therefore, despite the fact that this sample set is small, this is the first
297 study suggesting that *F. necrophorum* subsp. *necrophorum* may be the
298 more prevalent subspecies circulating in UK flocks. Since *F. n.* subsp.
299 *necrophorum* is described to be more virulent than *F. n.* subsp.
300 *funduliforme* (Tan and others 1996) and considering the fact that this
301 bacterium may exacerbate footrot lesions, there might be an association
302 between the high prevalence of severe footrot lesions in the UK and the
303 presence of *F. n.* subsp. *necrophorum*. In contrast, in Swedish flocks where
304 most of the footrot lesions were associated with mild footrot, *F. n.* subsp.
305 *funduliforme* was more prevalent than *F. n.* subsp. *necrophorum* (Frosth
306 and others 2015).

307 Spirochaetes have also been identified in ID and/or footrot lesions
308 (Beveridge 1941, Calvo-Bado and others 2011, Frosth and others 2015).
309 In the present study, a small number of biopsies were positive for
310 *Treponema* spp. with similar prevalence in healthy, ID and footrot feet.

1
2
3 311 Similarly, low detection of *Treponema* spp. in ovine biopsies from UK
4
5 312 sheep was also reported by Calvo-Bado and others (2011); moreover, no
6
7 313 significant association between *Treponema* spp. and footrot was reported
8
9 314 by Frosth and others (2015). Hence, whether the low detection of
10
11 315 *Treponema* spp. reflects its importance in the footrot pathogenesis remains
12
13 316 an open question to be further elucidated. We amplified treponemal DNA
14
15 317 using a genus-specific qPCR and not a species-specific assay, hence
16
17 318 detecting free living as well as pathogenic *Treponema* spp.; therefore more
18
19 319 studies are warranted to characterize the *Treponema* species commonly
20
21 320 present in ovine footrot. In contrast to early investigations reporting that
22
23 321 an initial infection with *D. nodosus* is often followed by an infection with
24
25 322 *Treponema* spp. (Beveridge 1941, Thomas 1962), we only found 3% of the
26
27 323 biopsies (8/241) positive for both virulent *D. nodosus* and *Treponema* spp.
28
29
30
31
32

33 324 A limitation of using abattoir samples is that it is impossible to
34
35 325 investigate the progression of the disease and thus verify whether healthy
36
37 326 or ID feet positive for *D. nodosus* would develop footrot lesions. On the
38
39 327 other hand, an advantage of using abattoir samples is the ability to collect
40
41 328 biopsies from animals that are slaughtered for other purposes than this
42
43 329 study and detect bacteria localized within tissues.
44
45
46
47
48
49
50

51 **Conclusions**

52
53
54 332 The results presented in this study, together with other published
55
56 333 data confirm that *D. nodosus* is mainly associated with ID stage, and
57
58
59
60

1
2
3
4
5
6
7
8
9
10
11
12
13
14
15
16
17
18
19
20
21
22
23
24
25
26
27
28
29
30
31
32
33
34
35
36
37
38
39
40
41
42
43
44
45
46
47
48
49
50
51
52
53
54
55
56
57
58
59
60

334 *F. necrophorum* with footrot stage; therefore supporting that *D. nodosus*
335 drives the early stages of footrot and *F. necrophorum* plays a role in the
336 pathogenesis of ovine footrot. Moreover, virulent *D. nodosus* population is
337 more prevalent than benign in UK flocks. *Treponema* spp. was detected in
338 few samples; hence further studies are warranted to provide more detailed
339 information about the role *Treponema* spp. may have in ovine footrot.
340 Additionally, this study reports novel results regarding the higher
341 prevalence of *F. necrophorum* subsp. *necrophorum* than subsp.
342 *funduliforme* in sheep from the UK, and a mixed population of virulent and
343 benign *D. nodosus* present in the same skin biopsy.

344

345 **Conflicts of interest**

346 Authors declare that they have no conflicts of interest.

347

348 **Acknowledgements**

349 This work was funded by the University of Nottingham and Swedish
350 Farmers' Foundation for Agricultural Research is also acknowledged for
351 financial support. GM had a fellowship from the Coordination for the
352 Improvement of Higher Education (CAPES, Brazil). We thank Marianne
353 Gilhuus for kindly providing DNA from *D. nodosus*.

354

355 **References**

356

- 357 BENNETT, G., HICKFORD, J., ZHOU, H., LAPORTE, J. & GIBBS, J. (2009)
358 Detection of *Fusobacterium necrophorum* and *Dichelobacter nodosus* in
359 lame cattle on dairy farms in New Zealand. *Research in Veterinary*
360 *Science* **87**, 413-415
361
- 362 BEVERIDGE, W. I. B. (1941) Foot-rot in sheep: a transmissible disease due
363 to infection with *Fusiformis nodosus* (n. sp.): studies on its cause,
364 epidemiology and control. *CSIRO Australian Bulletin* **140**, 1-56
365
- 366 CALVO-BADO, L. A., OAKLEY, B. B., DOWD, S. E., GREEN, L. E., MEDLEY,
367 G. F., UL-HASSAN, A., BATEMAN, V., GAZE, W., WITCOMB, L.,
368 GROGONO-THOMAS, R., KALER, J., RUSSELL, C. L. & WELLINGTON, E. M.
369 H. (2011) Ovine pedometrics: the first study of the ovine foot 16S rRNA-
370 based microbiome. *The ISME Journal* **5**, 1426-1437
371
- 372 DAVENPORT, R., HEAWOOD, C., SESSFORD, K., BAKER, M., BAIKER, K.,
373 BLACKLAWS, B., KALER, J., GREEN, L. & TÖTEMAYER, S. (2014)
374 Differential expression of Toll-like receptors and inflammatory cytokines in
375 ovine interdigital dermatitis and footrot. *Veterinary Immunology and*
376 *Immunopathology* **161**, 90-8
377
- 378 EGERTON, J. R., ROBERTS, D. S. & PARSONSON, I. M. (1969) The
379 aetiology and pathogenesis of ovine foot-rot. A histological study of the
380 bacterial invasion. *Journal of Comparative Pathology* **79**, 207-217

1
2
3
4
5
6
7
8
9
10
11
12
13
14
15
16
17
18
19
20
21
22
23
24
25
26
27
28
29
30
31
32
33
34
35
36
37
38
39
40
41
42
43
44
45
46
47
48
49
50
51
52
53
54
55
56
57
58
59
60

381

382 EMERY, D.L., STEWART, D.J. & CLARK, B.L. (1984) The comparative
383 susceptibility of five breeds of sheep to foot-rot. *Australian Veterinary*
384 *Journal* **61**, 85-88

385

386 FROSTH, S., KÖNIG, U., NYMAN, A.K., PRINGLE, M. & ASPÁN, A. (2015)
387 Characterisation of *Dichelobacter nodosus* and detection of *Fusobacterium*
388 *necrophorum* and *Treponema* spp. in sheep with different clinical
389 manifestations of footrot. *Veterinary Microbiology* **179**, 82-90

390

391 FROSTH, S., SLETTEMEÅS, J. S., JØRGENSEN, H. J., ANGEN, Ø. & ASPÁN,
392 A. (2012) Development and comparison of a real-time PCR assay for
393 detection of *Dichelobacter nodosus* with culturing and conventional PCR:
394 harmonisation between three laboratories. *Acta Veterinaria Scandinavica*
395 **54**, 6

396

397 GODDARD, P., WATERHOUSE, T., DWYER, C. & STOTT, A. (2006) The
398 perception of the welfare of sheep in extensive systems. *Small Ruminant*
399 *Research* **62**, 215-225

400

401 GOMEZ, A., COOK, N.B., BERNARDONI, N.D., RIEMAN, J., DUSICK, A.F.,
402 HARTSHORN, R., SOCHA, M.T., READ, D.H. & DÖPFER, D. (2012) An
403 experimental infection model to induce digital dermatitis infection in
404 cattle. *Journal of Dairy Science* **95** 1821-1830

405

406 GREEN, L. E., WASSINK, G. J., GROGONO-THOMAS, R., MOORE, L. J. &
407 MEDLEY, G. F. (2007) Looking after the individual to reduce disease in the
408 flock: a binomial mixed effects model investigating the impact of
409 individual sheep management of footrot and interdigital dermatitis in a
410 prospective longitudinal study on one farm. *Preventive Veterinary*
411 *Medicine* **78**, 172-178

412

413 HAN, X., KENNAN, R. M., DAVIES, J. K., REDDACLIFF, L. A., DHUNGYEL, O.
414 P., WHITTINGTON, R. J., TURNBULL, L., WHITCHURCH, C. B. & ROOD, J.
415 I. (2008) Twitching motility is essential for virulence in *Dichelobacter*
416 *nodosus*. *Journal of Bacteriology* **190**, 3323-3335

417

418 KALER, J., MEDLEY, G. F., GROGONO-THOMAS, R., WELLINGTON, E. M.,
419 CALVO-BADO, L. A., WASSINK, G. J., KING, E. M., MOORE, L. J.,
420 RUSSELL, C. & GREEN, L. E. (2010) Factors associated with changes of
421 state of foot conformation and lameness in a flock of sheep. *Preventive*
422 *Veterinary Medicine* **97**, 237-244

423

424 KENNAN, R. M., DHUNGYEL, O. P., WHITTINGTON, R. J., EGERTON, J. R. &
425 ROOD, J. I. (2001) The type IV fimbrial subunit gene (fimA) of
426 *Dichelobacter nodosus* is essential for virulence, protease secretion, and
427 natural competence. *Journal of Bacteriology* **183**, 4451-4458

428

1
2
3 429 KENNAN, R. M., GILHUUS, M., FROSTH, S., SEEMANN, T., DHUNGYEL, O.
4
5 430 P., WHITTINGTON, R. J., BOYCE, J. D., POWELL, D. R., ASPÁN, A.,
6
7 431 JØRGENSEN, H. J., BULACH, D. M. & ROOD, J. I. (2014) Genomic
8
9 432 evidence for a globally distributed, bimodal population in the ovine footrot
10
11 433 pathogen *Dichelobacter nodosus*. *MBio* **5**, e01821-14
12
13
14
15 434
16
17 435 KENNAN, R. M., WONG, W., DHUNGYEL, O. P., HAN, X., WONG, D.,
18
19 436 PARKER, D. and others (2010) The subtilisin-like protease AprV2 is
20
21 437 required for virulence and uses a novel disulphide-tethered exosite to bind
22
23 438 substrates. *PLoS Pathogens* **6**, e1001210
24
25
26
27 439
28
29 440 MOORE, L. J., WASSINK, G. J., GREEN, L. E. & GROGONO-THOMAS, R.
30
31 441 (2005) The detection and characterisation of *Dichelobacter nodosus* from
32
33 442 cases of ovine footrot in England and Wales. *Veterinary Microbiology* **108**,
34
35 443 57-67
36
37
38 444
39
40 445 MUZAFAR, M., GREEN, L. E., CALVO-BADO, L. A., TICHAUER, E., KING, H.,
41
42 446 JAMES, P. & WELLINGTON, E. M. (2016) Survival of the ovine footrot
43
44 447 pathogen *Dichelobacter nodosus* in different soils. *Anaerobe* **38**, 81-87
45
46
47 448
48
49 449 PARSONSON, I. M., EGERTON, J. R. & ROBERTS, D. S. (1967) Ovine
50
51 450 interdigital dermatitis. *Journal of Comparative Pathology* **77**, 309-313
52
53
54
55 451
56
57
58
59
60

- 1
2
3 452 RAADSMA, H.W. & DHUNGYEL, O.P. (2013) A review of footrot in sheep:
4
5 453 new approaches for control of virulent footrot. *Livestock Science* **156**,
6
7 454 115–125
8
9 455
10
11
12 456 RIFFKIN, M. C., WANG, L.F., KORTT, A.A. & STEWART, D.J. (1995) A single
13
14 457 amino-acid change between the antigenically different extracellular serine
15
16 458 proteases V2 and B2 from *Dichelobacter nodosus*. *Gene* **167**, 279–283
17
18
19 459
20
21
22 460 ROBERTS, D. S. & EGERTON. J. R. (1969) The aetiology and pathogenesis
23
24 461 of ovine foot-rot. The pathogenic association of *Fusiformis nodosus* and *F.*
25
26 462 *necrophorus*. *Journal of Comparative Pathology* **79**, 217-227
27
28
29 463
30
31 464 SAYERS, G., MARQUES, P. X., EVANS, N. J., O'GRADY, L., DOHERTY, M. L.,
32
33 465 CARTER, S. D. & NALLY, J. E. (2009) Identification of spirochetes
34
35 466 associated with contagious ovine digital dermatitis. *Journal of Clinical*
36
37 467 *Microbiology* **47**, 1199-1201
38
39
40 468
41
42
43 469 SMITH, G. R. & THORNTON, E. A. (1997) Classification of human and
44
45 470 animal strains of *Fusobacterium necrophorum* by their pathogenic effects
46
47 471 in mice. *Journal of Medical Microbiology* **46**, 879-882
48
49
50 472
51
52 473 STÄUBLE, A., STEINER, A., NORMAND, L., KUHNERT, P. & FREY, J. (2014)
53
54 474 Molecular genetic analysis of *Dichelobacter nodosus* proteases AprV2/B2,
55
56
57
58
59
60

1
2
3
4
5
6
7
8
9
10
11
12
13
14
15
16
17
18
19
20
21
22
23
24
25
26
27
28
29
30
31
32
33
34
35
36
37
38
39
40
41
42
43
44
45
46
47
48
49
50
51
52
53
54
55
56
57
58
59
60

475 AprV5/B5 and BprV/B in clinical material from European sheep flocks.
476 *Veterinary Microbiology* **168**, 177-184
477
478 STRUB, S., VAN DER PLOEG, J., NUSS, K., WYSS, C., LUGINBUHL, A., &
479 STEINER, A. (2007) Quantitation of *Guggenheimella bovis* and
480 treponemes in bovine tissues related to digital dermatitis. *FEMS*
481 *Microbiology Letters* **269**, 48-53
482
483 SULLIVAN, L.E., CLEGG, S.R., ANGELL, J.W., NEWBROOK, K., BLOWEY,
484 R.W., CARTER, S.D., BELL, J., DUNCAN, J.S., GROVE- WHITE, D.H.,
485 MURRAY, R. D. & EVANS, N.J. (2015) The high association of bovine
486 digital dermatitis *Treponema* spp. with contagious ovine digital dermatitis
487 lesions and the presence of *Fusobacterium necrophorum* and
488 *Dichelobacter nodosus*. *Journal of Clinical Microbiology* **53**, 1628-1638
489
490 TAN, Z. L., NAGARAJA, T. G., & CHENGAPPA, M. M. (1996) *Fusobacterium*
491 *necrophorum* infections: virulence factors, pathogenic mechanism, and
492 control measures. *Veterinary Research Communications* **20**, 113-140
493
494 THOMAS, J. H. (1962) Bacteriology and histopathology of footrot in sheep.
495 *Australian Journal of Agricultural Research* **13**, 725
496

497 WASSINK, G. J., MOORE, L. J., GROGONO-THOMAS, R. & GREEN, L. E.
498 (2005) Footrot and interdigital dermatitis in sheep: farmers' practices,
499 opinions and attitudes. *Veterinary Record* **157**, 761-765

500
501 WITCOMB, L. A., GREEN, L. E., CALVO-BADO, L. A., RUSSELL, C. L.,
502 SMITH, E. M., GROGONO-THOMAS, R. & WELLINGTON, E. M. (2015)
503 First study of pathogen load and localisation of ovine footrot using
504 fluorescence in situ hybridisation (FISH). *Veterinary Microbiology* **176**,
505 321-327

506
507 WITCOMB, L. A., GREEN, L. E., KALER, J., UL-HASSAN, A., CALVO-BADO,
508 L. A., MEDLEY, G. F., GROGONO-THOMAS, R. & WELLINGTON, E. M.
509 (2014) A longitudinal study of the role of *Dichelobacter nodosus* and
510 *Fusobacterium necrophorum* load in initiation and severity of footrot in
511 sheep. *Preventive Veterinary Medicine* **115**, 48-55

512

513

514

Figure legends

FIG 1: Bacterial prevalence in the ovine interdigital skin from healthy, interdigital dermatitis and footrot feet biopsies. Prevalence and confidence intervals (CI 95%) are shown for total *Dichelobacter nodosus* (a); virulent and benign *D. nodosus* (b); *Fusobacterium necrophorum* (c); *Treponema* spp. (d). Mild ID (interdigital dermatitis score 1); m/s ID (moderate to severe ID scores 2, 3 and 4). Data were analysed by Fisher's Exact Test.

*P ≤0.05, **P ≤0.01, ***P ≤0.001, ****P ≤0.0001

FIG 2: Bacterial load in the ovine interdigital skin from healthy, interdigital dermatitis and footrot feet biopsies. Load of total *Dichelobacter nodosus* (a), virulent *D. nodosus* (b), *F. necrophorum* (c) and *Treponema* spp. (d) as percentage of total eubacterial DNA. Due to very low numbers of positive samples, mild ID and ms ID have been pooled together as ID (interdigital dermatitis) for *F. necrophorum* (c), and for *Treponema* spp. (d). Healthy= 79 samples; mild ID= 39 samples; m/s ID= 26 samples; footrot= 97 samples. Mean is indicated by a black horizontal line. Data were analysed by Dunn's multiple comparisons test. *P ≤0.05, **P ≤0.01, ***P ≤0.001, ****P ≤0.0001. Number 0.001 (y axis): results below of the detection limit. mild ID score 1; ms ID: moderate to severe ID scores 2, 3 and 4.

TABLE 1: Number of visits to the abattoir and number of biopsies collected from healthy, interdigital dermatitis and footrot ovine feet.

Date of visit to abattoir	N° of healthy feet	N° of ID feet	N° of footrot feet	N° of sheep with all four feet sampled	Total n° of samples collected
21/10/2013 ^{1,2}	32	6	2	10	40
01/11/2013* ^{1,2}	0	20	20	0	40
04/11/2013* ^{1,2}	4	4	30	0	38
13/12/2013 ^{1,2}	14	7	19	10	40
16/12/2013 ^{1,2}	10	19	10	10	39
19/01/2015 ^{1,3}	19	9	16	10	44
Total	79	65	97	40	241

ID= interdigital dermatitis

*It was not possible to follow the same animal in the processing line

¹⁻³ Scorer 1 (GM), scorer 2 (MB), scorer 3 (MA)

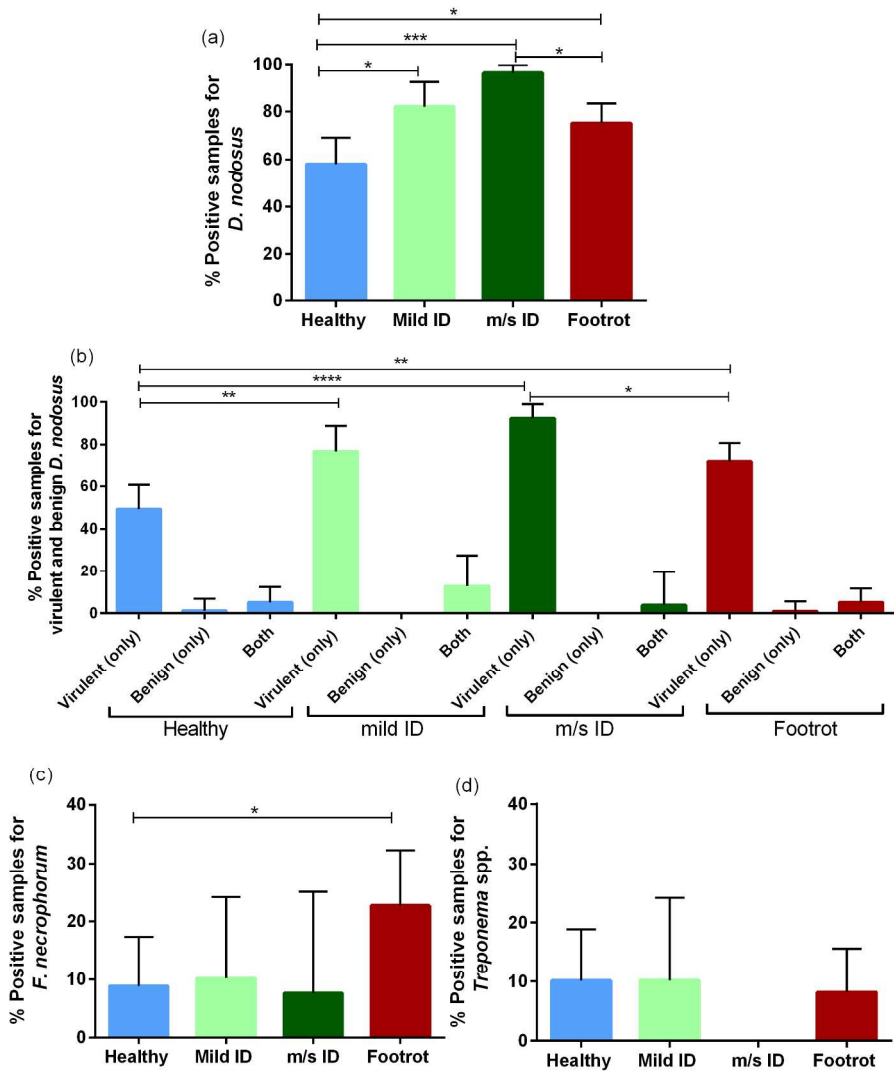

FIG 1 Maboni et al

FIG 1: Bacterial prevalence in the ovine interdigital skin from healthy, interdigital dermatitis and footrot feet biopsies. Prevalence and confidence intervals (CI 95%) are shown for total *Dichelobacter nodosus* (a); virulent and benign *D. nodosus* (b); *Fusobacterium necrophorum* (c); *Treponema* spp. (d). Mild ID (interdigital dermatitis score 1); m/s ID (moderate to severe ID scores 2, 3 and 4). Data were analysed by Fisher's Exact Test. * $P \leq 0.05$, ** $P \leq 0.01$, *** $P \leq 0.001$, **** $P \leq 0.0001$
220x268mm (300 x 300 DPI)

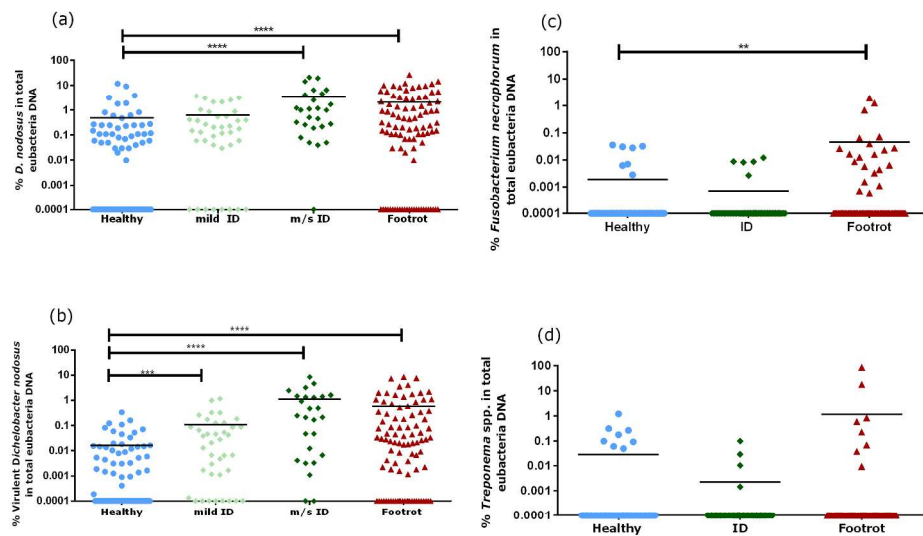

FIG 2 Maboni et al

FIG 2: Bacterial load in the ovine interdigital skin from healthy, interdigital dermatitis and footrot feet biopsies. Load of total *Dichelobacter nodosus* (a), virulent *D. nodosus* (b), *F. necrophorum* (c) and *Treponema* spp. (d) as percentage of total eubacterial DNA. Due to very low numbers of positive samples, mild ID and msID have been pooled together as ID for *F. necrophorum* (c), and for *Treponema* spp. (d). Healthy= 79 samples; mild ID= 39 samples; m/s ID= 26 samples; footrot= 97 samples. Mean is indicated by a black horizontal line. Data were analysed by Dunn's multiple comparisons test. * $p \leq 0.05$, ** $P \leq 0.01$, *** $P \leq 0.001$, **** $P \leq 0.0001$. Number 0.001 (y axis): results below of the detection limit. mild ID score 1; ms ID: moderate to severe ID scores 2, 3 and 4
213x245mm (300 x 300 DPI)



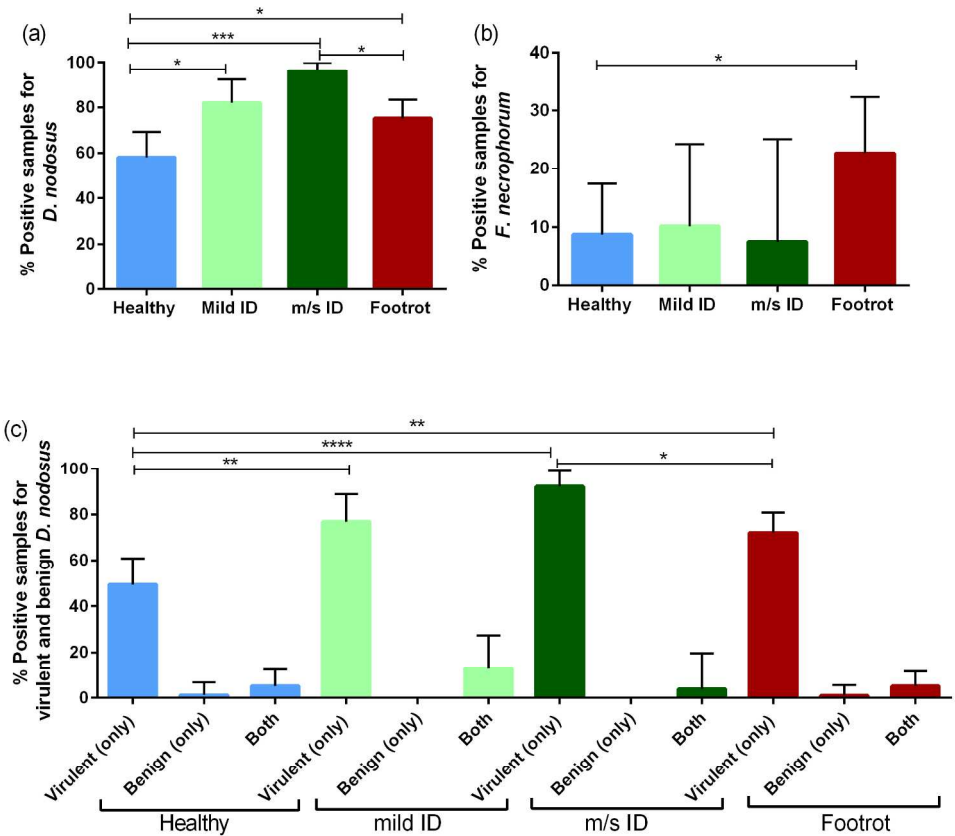

Summary page, Fig 1 - Maboni et al 2016

FIG 1: Bacterial prevalence in the ovine interdigital skin from healthy, interdigital dermatitis and footrot feet biopsies. Prevalence of total *Dichelobacter nodosus* (a); Prevalence of *Fusobacterium necrophorum* (b); Prevalence of virulent and benign *D. nodosus* (c). Mild ID (interdigital dermatitis score 1); m/s ID (moderate to severe ID scores 2, 3 and 4). Data were analysed by Fisher's Exact Test. *P ≤0.05, **P ≤0.01, ***P ≤0.001, ****P ≤0.0001.
220x241mm (300 x 300 DPI)