



OPEN ACCESS

Topical 1% 5-fluoruracil as a sole treatment of corneoconjunctival ocular surface squamous neoplasia: long-term study

Raffaele Parrozzani,¹ Luisa Frizziero,² Sara Trainiti,² Ilaria Testi,² Giacomo Miglionico,² Elisabetta Pilotto,² Stella Blandamura,³ Ambrogio Fassina,³ Edoardo Midena^{1,2}

¹G.B. Bietti Foundation, IRCCS, Ocular Oncology and Toxicology Research Unit, Roma, Italy

²Department of Ophthalmology, University of Padova, Padova, Italy

³Department of Medicine, Surgical Pathology and Cytopathology Unit, University of Padova, Padova, Italy

Correspondence to

Professor Edoardo Midena, Clinica Oculitica di Padova—Policlinico Universitario, Via Giustiniani 2, 35128 Padova, Italy; edoardo.midena@unipd.it

Received 20 June 2016

Revised 11 November 2016

Accepted 19 November 2016

Published Online First

9 December 2016

ABSTRACT

Aims To report long-term clinical outcome of topical 1% 5-fluoruracil (5-FU) as a sole treatment of ocular surface squamous neoplasia (OSSN).

Methods 41 patients affected by OSSN were included. Each patient underwent full ophthalmological examination at baseline, with cytological or histological confirmation. Patients were treated by topical chemotherapy with 1% 5-FU four times a day for 4 weeks. One course was defined as 4 weeks of topical chemotherapy. Adjunctive courses were administered after 1 month of chemotherapy-free interval.

Results Mean follow-up was 105±32 months (range 60–171 months). Complete tumour regression was achieved in 34 cases (83%) after a mean of 1.5 courses (range, 1–3 courses). Univariate analysis revealed that complete response was significantly related to tumour thickness <1.5 mm ($p=0.005$), lack of fornix or tarsal involvement ($p=0.015$ and $p=0.009$, respectively) and the absence of multifocality ($p=0.002$).

Histopathological diagnosis (intraepithelial neoplasia vs squamous cell carcinoma, $p=0.019$) and American Joint Committee on Cancer (AJCC) classification (T1 vs T2 or T3) ($p=0.028$) were also related to incomplete tumour response. In a multivariate analysis, just tumour thickness >1.5 mm ($p=0.045$) and multifocality ($p=0.023$) were correlated with incomplete tumour response. Transient and reversible low-to-mild local side effects were documented in 19 (48%) eyes.

Conclusion Topical 5-FU, as a sole therapy, is a long-term safe and effective treatment for patients affected by preinvasive OSSN and for a limited proportion (50%) of invasive OSSN.

INTRODUCTION

Conjunctival and corneal dysplasia and squamous cell carcinoma (SCC) represent the spectrum of preinvasive ocular surface squamous neoplasia (OSSN) and invasive OSSN, which represent the most common primary tumours of the eye.¹ Surgical excision is the standard treatment modality for OSSN, with recurrence rates ranging from 5% to 69%.² In the last two decades, there has been a shift from surgery alone towards the use of topical chemotherapeutic agents alone or as adjuncts, before or after surgery.³

As currently reported, these agents seem to have comparable efficacy and reasonable side effects.³ At the present time, there seem to be adequate data supporting the use of topical chemotherapy as a monotherapy for intraepithelial dysplasia, or as adjuvant treatment for both intraepithelial dysplasia

and SCC, after surgery.^{4–12} Conversely, less evidence supports the use of topical chemotherapy as a sole treatment of SCC.³

Compared with mitomycin C (MMC) and interferon (IFN)- α 2b, only a few papers have been published about the use of topical 5-fluoruracil (5-FU).^{4–12} 5-FU is a cell cycle-specific pyrimidine analogue with cytotoxic properties due to its effect on both DNA and RNA. 5-FU acts on rapidly proliferating epithelial cells and has therefore been used as a topical treatment for preinvasive OSSN since mid-1980.¹³ Since 2001, topical 1% 5-FU was introduced in our Centre as a first-line treatment of previously untreated OSSN, including selected SCCs.

The aim of the present paper is to report, on a long-term range, the clinical outcomes of topical 1% 5-FU used as a first-line treatment of OSSN.

MATERIALS AND METHODS

The Collaborative Prospective Maintained Ocular Oncology Database at our Ocular Oncology Unit was queried under prospectively obtained institutional review board approval. Each patient signed an individual informed consent. The study was also conducted in adherence to the Declaration of Helsinki. To be included in this retrospective case series, each patient should be affected by cytologically or histologically confirmed OSSN, aged 21 years or older and treated by topical 1% 5-FU as a sole and primary treatment of OSSN. Exclusion criteria were as follows: any previous treatments of the OSSN and follow-up shorter than 5 years. Each patient underwent full ophthalmological examination at baseline. Clinical and demographic characteristics were collected, including: age, gender, involved eye, race, number of clock hours of limbus involvement, tumour largest basal diameter (LBD) by direct measurement using slit-lamp biomicroscopy or by indirect measurement in anterior segment photography and estimated tumour thickness (less than 1.5 mm vs more than 1.5 mm, determined by ultrasound biomicroscopy or assuming a lid margin thickness of 1.5 mm and estimating tumour thickness comparing with it). Since 2005, tumour thickness was also confirmed by in vivo clinical confocal microscopy (ConfoScan4, Nidek, Gamagori, Japan).¹⁴ The presence of clinically detectable fornix and tarsal involvement and the presence of multifocality were documented by anterior segment photography. The number of clinically detectable lesions in multifocal tumours was also recorded. Tumours were also staged based on the American Joint Committee on



CrossMark

To cite: Parrozzani R, Frizziero L, Trainiti S, et al. *Br J Ophthalmol* 2017;**101**:1094–1099.

Cancer (AJCC) clinical staging system,¹⁵ and tumour clinical aspect was documented by anterior segment photography in each case.

Scraping cytology was obtained from each patient at baseline and reported as previously described.^{1–14} Briefly, cytological analysis was reported as low-grade dysplasia (LGD) (cells with enlarged nuclei, hyperchromasia and irregular contour of the nuclear membrane with increased nuclear/cytoplasmic ratio) and high-grade dysplasia (HGD) (pleomorphism of the nucleus with dyskeratotic cells).^{1–14} The presence of syncytial sheath, nucleoli and infiltration of inflammatory cells was reported as suspected of invasive SCC.^{1–14} Each case of SCC suspected by cytology was proven by histopathology (full-thickness biopsy). All patients underwent topical chemotherapy starting within 30 days from conjunctival biopsy or scraping cytology. 1% 5-FU was prepared in aqueous solution and administered four times a day for 4 weeks. One course was defined as 4 continuous weeks of topical chemotherapy. Patients were instructed about possible local side effects. Before instillation of the eye drop, an eye ointment (Ofloxacin 0.3%, Allergan, Irvine, California, USA) was applied to the inferior eyelid skin to minimise skin contact with the drug. The ointment was not washed off after the drops administration and patients did not receive punctal occlusion during the treatment. One medication bottle was used for one entire course, and then returned to the hospital pharmacy. Adjunctive courses were administered after 1 month of chemotherapy-free interval. Topical chemotherapy was repeated until complete clinical tumour regression or clinical evidences of lack of further tumour response. Scraping cytology was performed after 1 and 6 months of complete clinical tumour regression. Complete and partial tumour regressions were defined as the absence of any evidence of residual tumour by biomicroscopy and cytology, respectively. Tumour progression was defined as any increase in size or diffusion of the tumour outside tumour borders. Follow-up was performed monthly during treatment, and after 1, 3 and 6 months and every 6 months thereafter. Ocular surface side effects (symptoms and signs) were prospectively recorded during the treatment and follow-up.

Statistical analysis

Descriptive statistics of subjects' characteristics included: percentage distribution for gender, ethnicity, affected eye and qualitative parameters (location, thickness, fornix and tarsal involvement, multifocality and histopathology) and mean, SD and range for quantitative parameters (age, clock hours of limbus involvement and LBD).

The association between gender and age with patient outcome (response to 1% 5-FU treatment) was tested by Fisher's exact test and Wilcoxon-Mann-Whitney test (normal approximation with continuity correction of 0.5), respectively. Candidate predictor variables included: clock hours of limbus involvement, LBD, location, thickness, fornix and tarsal involvement, multifocality and histopathology. The association of each candidate predictor with outcome was examined using Wilcoxon-Mann-Whitney test (normal approximation with continuity correction of 0.5) and Fisher's exact test. Predictor variables associated with $p < 0.10$ were included in a multivariate logistic regression. The model was further reduced through backward selection. The final model included predictors with $p < 0.05$. Kaplan-Meier curves were also generated to estimate the progression-free survival. Analyses were performed by using SAS V.9.3 (SAS, Cary, North Carolina, USA).

RESULTS

Fifty-nine patients were referred to our institutions between September 2001 and January 2009 and diagnosed as affected by OSSN. Among these patients, 41 (69%; mean age of 68 ± 8 years; range 55–88) were treated with 1% 5-FU as primary treatment and included in this study. Clinical and demographic characteristics are reported in table 1.

Cytological or histological diagnosis resulted in LGD in 20 cases (48%), HGD in 13 cases (31%) and SCC in 8 cases (19%). Mean follow-up was 105 ± 32 months (range 60–171). Twenty-three cases underwent a single 1% 5-FU course (56%), 15 cases (36%) two courses and three cases (7%) three courses. Complete tumour regression was achieved in 34 cases (83%) after a mean of 1.5 courses (range, 1–3 courses). Mean resolution time was 11 ± 9 weeks (range, 3–22 weeks) (figure 1). Univariate analysis showed that complete response to topical chemotherapy was significantly related to tumour thickness < 1.5 mm ($p = 0.005$), lack of fornix or tarsal involvement ($p = 0.015$ and $p = 0.009$, respectively), the absence of multifocality ($p = 0.002$), histopathology (intraepithelial neoplasia vs SCC) ($p = 0.019$) and AJCC classification (T1 classification vs T2 or T3) ($p = 0.028$) (table 1). A multivariate analysis was also performed to correlate the response type to clinical tumour characteristics, showing that only tumour thickness > 1.5 mm ($p = 0.045$) and multifocality ($p = 0.023$) were eventually

Table 1 Clinical and demographic characteristics related to tumour response

Clinical and demographic characteristics	n±SD (%)	Correlation with complete tumour response	
		Univariate analysis	Multivariate analysis
Age (years)	68±8.4	NS	NS
Gender		NS	NS
Male	26 (63)		
Female	15 (36)		
Race			
Non-Hispanic white	38 (93)	NS	NS
Hispanic	2 (5)		
Black	1(2)		
Eye		NS	NS
Right eye (%)	21 (51)		
Left eye (%)	20 (48)		
Thickness > 1.5 mm	10 (24)	0.005	0.045
Fornix involvement	12 (29)	0.015	NS
Tarsal involvement	7 (17)	0.009	NS
Multifocality	9 (22)	0.002	0.023
Limbus involvement (in clock hours)	3.9±1.8	NS	NS
Largest basal diameter (mm)	8.7±4.8	0.059 (NS)	NS
AJCC staging system*		0.028	NS
T1	10 (24)		
T2	19 (46)		
T3	12 (29)		
Histopathology		0.019	NS
Low-grade dysplasia	20 (48)		
High-grade dysplasia	13 (31)		
Squamous cell carcinoma	8 (19)		

Bold values are statistically significant.

*AJCC staging system: T1 (tumour ≤ 5 mm in greatest dimension); T2 (tumour > 5 mm in greatest dimension, without invasion of adjacent structures) and T3 (tumour invades adjacent structures, excluding the orbit).

AJCC, American Joint Committee on Cancer, NS, non-significant.

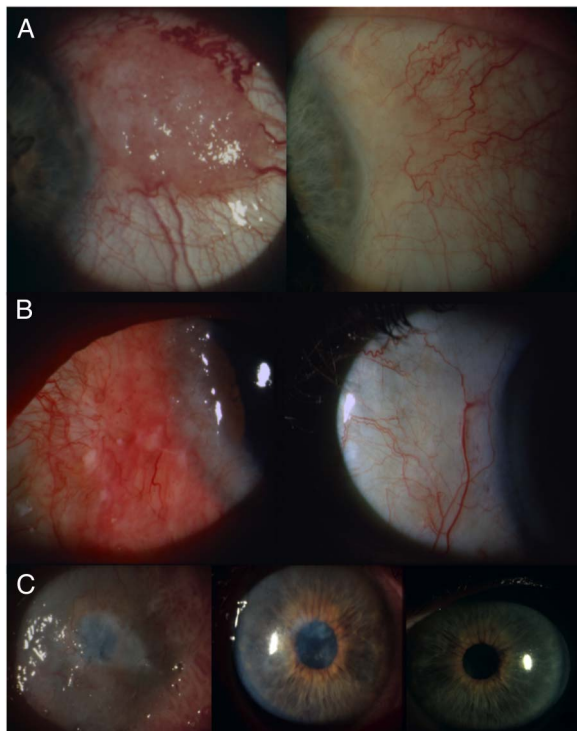

Figure 1 (A) Anterior segment photograph of a leukoplakic ocular surface squamous neoplasia (OSSN) before (left) and 3 months after (right) the end of topical chemotherapy. (B) Anterior segment photograph of a flat but diffuse OSSN before (left) and 3 months after (right) the end of topical chemotherapy. (C) Anterior segment photograph of a diffuse OSSN before (left), during (centre), and at the end of topical chemotherapy (right).

correlated with lack of complete tumour response (table 1). No patient showed tumour progression during chemotherapy. Seven patients (17%) showing incomplete clinical response required: surgery alone (two cases) and surgery plus neoadjuvant topical MMC (five cases) (table 2).

Clinically detectable conjunctival tumour locations in patients affected by multifocal lesions reduced from a mean of 3.1 (range, 2–5) (pretreatment) to 1.0 (range, 1–2) (post-treatment) (figure 2). Among patients characterised by multifocal lesions, four eyes (44%) showed a complete tumour response. Considering the entire sample of enrolled patients, four (10%) developed late local recurrences during follow-up, after a mean of 12 months (range, 8–21 months) (table 3). These patients

were treated with surgery plus topical MMC (two cases) or topical MMC alone (two cases) obtaining a complete tumour response. No correlation was found between late recurrences and primary incomplete response to chemotherapy or number of treatment courses ($p>0.05$). The total treatment time, length of treatment when total resolution was clinically confirmed, recurrence rate and length of follow-up related to histopathology are reported in table 3.

The Kaplan-Meier estimates of progression-free survival are reported in figure 3.

Transient, reversible and low-to-mild 5-FU local side effects were documented in 19 (48%) treated patients, including: superficial punctate keratitis in 11 patients (28%), conjunctival hyperaemia in 19 patients (48%) and lid erythema in 4 patients (8%) (table 4).

All side effects disappeared within 4 weeks after the end of treatment and local treatment with lubricant eye drops. No cases of lacrimal drainage system obstruction or corneal ulceration were observed. No patient discontinued therapy due to side effects.

DISCUSSION

Relatively few published reports describe the clinical effect of topical 1% 5-FU chemotherapy in the treatment of OSSN.^{4–12} These studies are characterised by a limited number of patients or limited follow-up.³ The present one is the largest study on long-term clinical effect of 1% 5-FU as a topical treatment of OSSN. We achieved a complete clinical and cytological regression in 83% of treated lesions, after a mean of 1.5 1% 5-FU courses, with the longest follow-up ever reported.

Our treatment strategy is characterised by one (30 days) or more courses followed by 30 days of no treatment between each course. The standard dosage of topical 5-FU reported is 1% in aqueous solution, used four times a day over 4 weeks.³ A few authors used topical 5-FU in 2–6 courses of 2–4 days, with 30–45 days without any treatment ('pulsed dose').⁵ There are no comparative studies about different topical 5-FU therapeutic regimens. Nevertheless, at least theoretically, antineoplastic drugs should be used as closest as possible to their maximum individual dose, and given as frequently as possible to prevent and discourage tumour regrowth and maximise dose intensity.¹⁶

The Kaplan-Meier curves, separately drawn for invasive OSSN and non-invasive OSSN, clearly show that patients affected by non-invasive OSSN have a better progression-free survival compared with those affected by SCC. Surprisingly, this influence is not confirmed in a multivariate analysis where the

Table 2 Clinical characteristics of tumours showing incomplete clinical response

Age (years)	Gender	Eye	Location	Limbus involvement*	LBD	Thickness >1.5 mm	Fornix involvement	Tarsal involvement	Multifocality	AJCC staging†	Histopathology
73	M	RE	Diffuse	5	15	Yes	Yes	No	Yes	T3	SCC
62	M	LE	Diffuse	3	11	Yes	Yes	Yes	Yes	T3	SCC
72	M	LE	Diffuse	8	18	Yes	Yes	Yes	Yes	T3	SCC
66	M	RE	Diffuse	4	15	Yes	Yes	Yes	Yes	T3	SCC
55	M	RE	Diffuse	6	17	No	Yes	Yes	Yes	T3	HGD
74	F	RE	Bulbar	NA	3	Yes	No	No	No	T1	LGD
63	F	LE	Limbal	3	6	No	No	No	No	T2	HGD

*In clock hours.

†AJCC staging system.

AJCC, American Joint Committee on Cancer; F, female; HGD, high-grade dysplasia; LBD, largest basal diameter; LE, left eye; LGD, low-grade dysplasia; M, male; RE, right eye; SCC, squamous cell carcinoma.

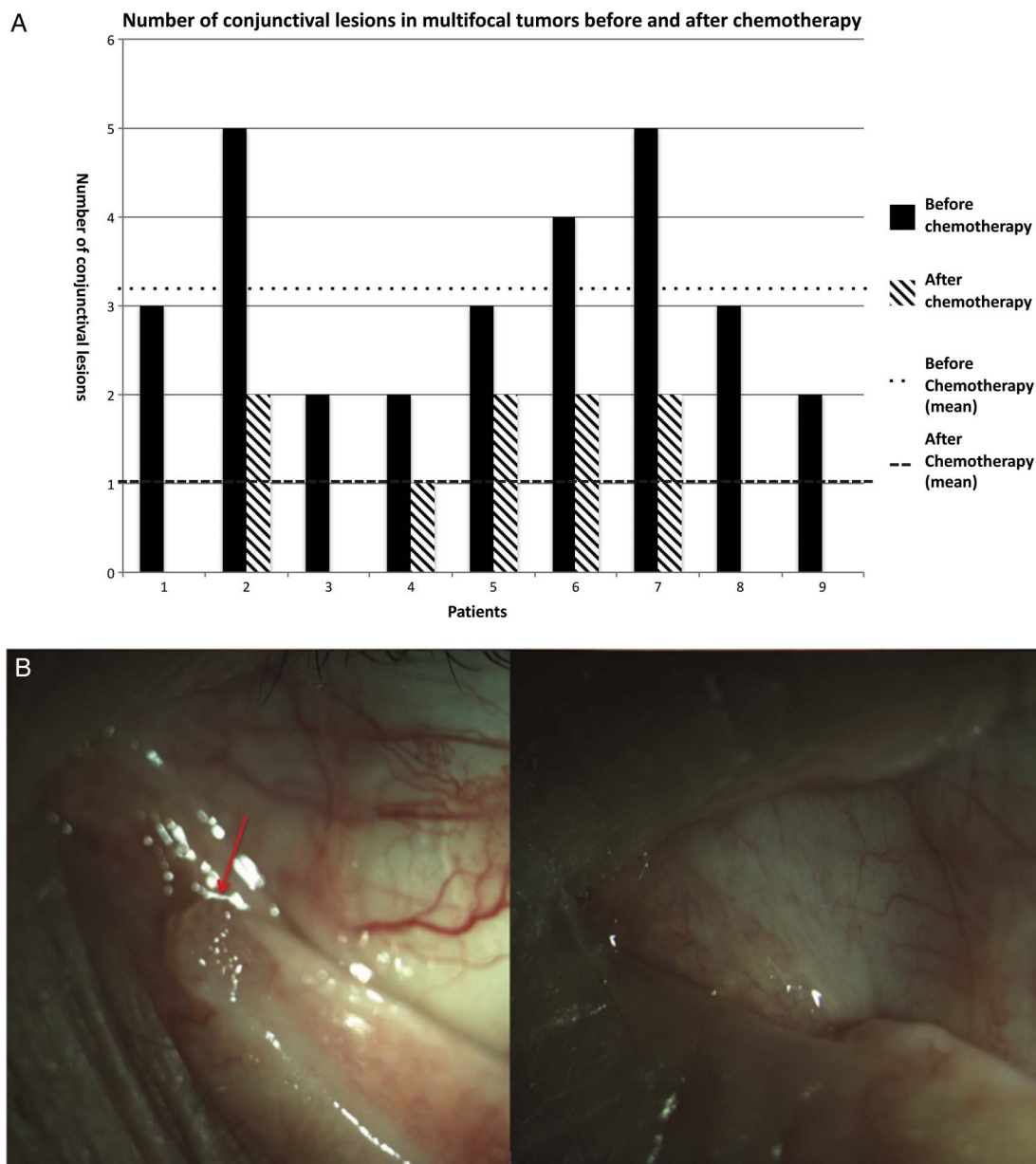

Figure 2 (A) Number of conjunctival lesions in multifocal tumours before and after chemotherapy. (B) Anterior segment photograph of a lesion located in the inferior lacrimal punctum (red arrow) in a case of multifocal ocular surface squamous neoplasia before (right) and after (left) the end of topical chemotherapy.

Table 3 Clinical characteristics related to histopathology

	Low-grade dysplasia	High-grade dysplasia	Squamous cell carcinoma
No of eyes (patients)	20 (20)	13 (13)	8 (8)
Eyes (RE/LE)	10/10	8/5	4/4
Average age of onset (years)	66±8	70±9	70±5
Gender (male/female)	0.65	0.54	0.72
Mean time to resolution (weeks) (range)	10 (3–16)	12 (3–22)	12 (5–22)
Mean treatment courses (range)	1.4 (1–2)	1.5 (1–3)	1.7 (1–3)
Complete response (%)	19 (95)	11 (85)	4 (50)
Recurrences (%)	0 (0)	1 (17)	3 (37)
Mean follow-up (months)	106±33	104±34	115±26

LE, left eye; RE, right eye.

major limitations of topical chemotherapy resulted in tumour thickness and multifocality. The first one may be related to the theoretically insufficient penetration of the drug into the tumour mass. These results confirm that surgical removal plus adjuvant topical chemotherapy remains the best option for nodular/thick lesions with limited superficial diffusion.^{2–3}

The second major limitation in the use of topical 5-FU is tumour multifocality. Considering that multivariate analysis did not show statistical correlations between incomplete tumour response and other clinical parameters related to tumour burden (fornix and tarsal involvement, clock hours of limbus involvement, LBD and AJCC classification), the reduced activity of 5-FU in multifocal lesions, more than a sort of indirect measure of chemoresistance related to tumour burden, may be better interpreted by the presence of different biological behaviours in different parts of a multifocal tumour. Rudkin *et al*¹⁷ have

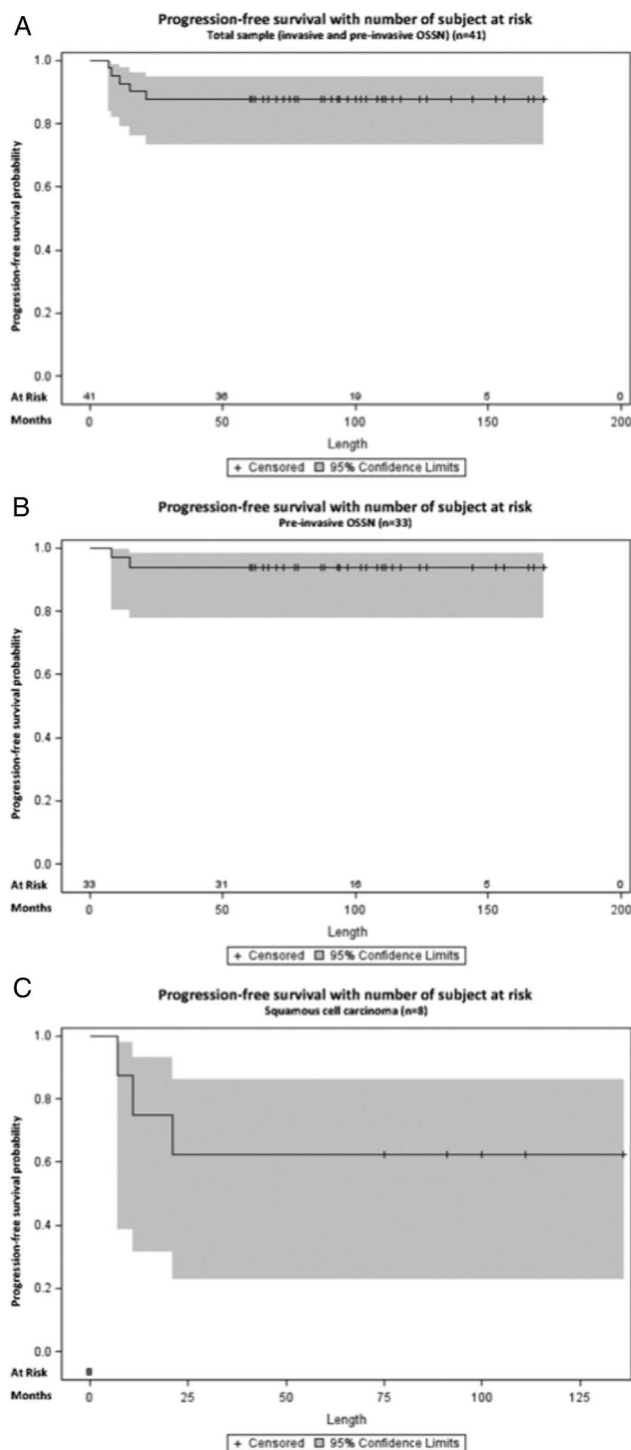

Figure 3 (A) Kaplan-Meier estimate of progression-free survival of the total sample (invasive ocular surface squamous neoplasia (OSSN) and preinvasive OSSN, n=41) (B) Kaplan-Meier estimate of progression-free survival of preinvasive OSSN (n=33) (C) Kaplan-Meier estimate of progression-free survival of squamous cell carcinoma (n=8).

recently reported that diffuse OSSN is often recalcitrant to initial treatment with either 1% 5-FU or 0.04% MMC, suggesting to use them as a debulking procedure. Nevertheless, in our study, a complete response was obtained in 44% of multifocal lesions. Moreover, obtaining at least a partial response (and never tumour progression), we obtained 100% long-term tumour control adding surgery, transforming topical chemotherapy into a debulking procedure. Moreover, the reduction of

Table 4 Topical 1% 5-FU side effects

	n (%)
Symptoms	
Pain	14 (36)
Photophobia	20 (51)
Irritation	17(43)
Signs	
Punctate keratitis	11 (28)
Hiperaemia	19 (48)
Large epithelial defect	–
Corneal haze	–
Blepharospasm	–
Eyelid swelling/erythema	4 (8)
Limbal stem cell deficiency	–
Corneal oedema	–
Pseudomembrane	–
Pannus	–
Cataract	–
Punctal stenosis	–
<i>Any side effect</i>	19 (48)
5-FU, 5-fluoruracil.	

clinically detectable conjunctival tumour nodules in patients affected by multifocal lesions from a mean of 3.1 (range, 2–5) (pretreatment) to a mean of 1.0 nodules (range, 1–2) (post-treatment) simplified the surgical procedure in this subgroup of challenging patients (figure 2). Nevertheless, further prospective studies are essential to assess whether using topical neoadjuvant therapy for multifocal lesions is preferable to surgical excision followed by adjuvant topical treatment.

Another result of the present study is that histological classification is not related to tumour response in multivariate analysis. The major limitation in this analysis is that conjunctival intraepithelial neoplasias (CINs) were classified by cytology; therefore, this result should be confirmed in a larger prospective study with histopathological confirmation. Nevertheless, 5-FU seems to be effective also in a consistent proportion of SCC, suggesting not to exclude this therapeutic approach in SCC, at least in selected cases where surgical alternatives are limited by tumour characteristics (figure 1C).

5-FU topical treatment has some clinical peculiarities compared with MMC, an antimetabolite made by *Streptomyces caespitosus* and converted into an alkylating agent in tissues.¹⁸ Similar to ionising radiation, MMC acts in all phases of the cell cycle and has been applied as a conjunctival topical chemotherapy to treat a wide variety of ocular surface tumours, including: CIN, primary acquired melanosis with atypia and malignant conjunctival melanoma, SCC, sebaceous gland carcinoma and squamous papilloma.¹⁸ The efficacy of 5-FU and MMC is similar in the treatment of both CIN and SCC and is, respectively, 88% versus 87% and 96% versus 90%.^{3 18} Conversely, 5-FU is a cell-cycle-specific antimetabolite (cells that are in the S phase of the cell cycle are inhibited, but dormant cells, such as part of the normal corneal and conjunctival cell population, can proliferate once treatment is completed), whereas MMC acts on cells in all phases of the cell cycle.¹⁸

In our population, only transient and reversible low-to-mild 5-FU local side effects were documented in 48% of treated patients, including superficial punctate keratitis and conjunctival hyperaemia, according to previous published data.^{4–12} Moreover, treatment was never discontinued due to these side effects.

Furthermore, Parrozzani *et al* already demonstrated (by in vivo confocal microscopy) that topical chemotherapy with 1% 5-FU is a safe treatment on long-term range for all corneal layers.^{8 19} Conversely, Poothullil and Colby¹⁸ reported the presence of clinically detectable side effects in 76% of patients treated with 0.04% MMC. These side effects were mainly transient and resolved with discontinuation of therapy, but some of these were clinically relevant (corneal haze, contact dermatitis, limbal stem cell deficiency, corneal oedema).¹⁰ Moreover, allergic reactions and punctal stenosis are relatively common findings, respectively, in 34% and 14% of eyes treated by 0.04% MMC.²⁰ Nevertheless, using MMC at a lower concentration (0.02%), similar side effects of those reported in patients treated by 1%5-FU are expected.²¹ Notwithstanding, most ocular oncologists continue to use 0.04% MMC, which may cause limbal cell deficiency, the most severe side effect of MMC.³ The third chemotherapeutic agent used in the topical treatment of OSSN is IFN- α 2b, whose biological mechanism is only partially understood.²² Sturges *et al*²² reported a recurrence rate of 14% in the largest study ever reported on patients affected by CIN and treated with IFN- α 2b. However, a lower recurrence rate was reported by other authors.^{23–24} Siedlecki *et al*,²⁴ in a recent meta-analysis reported a cumulative recurrence rate of 6%, suggesting that surgical excision followed by IFN- α 2b for positive margins is the favoured strategy for minimising persistence or recurrence of OSSN. Incidence and local clinical relevance of IFN- α 2b local side effects appear comparable with those of 5-FU.^{3 18} However, perilesional and subconjunctival IFN can theoretically cause systemic side effects.^{25 26} Moreover, when choosing a drug, the cost-benefit aspects should also be considered: although the costs vary widely, IFN- α 2b is the most expensive of the three reported topical chemotherapeutic agents.³

Topical chemotherapy has several advantages when compared with standard surgical excision, including: the treatment of the entire ocular surface, targeting of the tumour cells, simplicity of treatment, reduced cost associated with avoidance of the surgical approach and reduced patient morbidity.¹¹ A relevant concern in the use of topical chemotherapy is that some patients may not be fully compliant with drug administration timing and dosage. Nevertheless, in our experience, no cases of clinically significant lack of compliance were documented. Considering its safety and efficacy, 5-FU has adequate characteristics to be chosen as a first-line agent in the topical treatment of OSSN. The long-term primary complete efficacy (83%) paired with the lack of clinically relevant complication is also enhanced by the presence of at least a partial response in each patient, excluding the risk of tumour progression during treatment.

Topical 5-FU, as a sole therapy, is a long-term safe and effective treatment for patients affected by preinvasive OSSN and for a limited proportion (50%) of invasive OSSN. The main clinical limitation of this treatment is elevated tumour thickness (>1.5 mm) and tumour multifocality. Nevertheless, further prospective studies are essential before recommending 5-FU as a sole treatment of invasive OSSN.

Acknowledgements We thank Dr Fabiano Cavarzeran, Department of Ophthalmology, University of Padova, Padova, Italy, for his support in the statistical analysis.

Contributors RP and EM: study conception, design, interpretation of data, drafting and revising, final approval. LF, SR, IT, GM, EP, SB and AF: data acquisition/analysis/interpretation, drafting and revising of work, final approval.

Funding The research for this paper was financially supported by Ministry of Health and Fondazione Roma.

Competing interests None.

Patient consent Obtained.

Ethics approval Institutional Review Board of the University of Padova and G.B. Bietti Foundation.

Provenance and peer review Not commissioned; externally peer reviewed.

Open Access This is an Open Access article distributed in accordance with the Creative Commons Attribution Non Commercial (CC BY-NC 4.0) license, which permits others to distribute, remix, adapt, build upon this work non-commercially, and license their derivative works on different terms, provided the original work is properly cited and the use is non-commercial. See: <http://creativecommons.org/licenses/by-nc/4.0/>

REFERENCES

- Lee GA, Hurst LW. Ocular surface squamous neoplasia. *Surv Ophthalmol* 1995;39:429–50.
- Galor A, Karp CL, Oellers P, *et al*. Predictors of ocular surface squamous neoplasia recurrence after excisional surgery. *Ophthalmology* 2012;119:1974–81.
- Pe'er J. Ocular surface squamous neoplasia: evidence for topical chemotherapy. *Int Ophthalmol Clin* 2015;55:9–21.
- de Keizer RJ, de Wolff-Rouendall D, van Delft JL. Topical application of 5-fluorouracil in premalignant lesions of cornea, conjunctiva and eyelid. *Doc Ophthalmol* 1986;64:31–53.
- Yeatts RP, Ford JG, Stanton CA, *et al*. Topical 5-fluorouracil in treating epithelial neoplasia of the conjunctiva and cornea. *Ophthalmol* 1995;102:1338–44.
- Midena E, Boccato P, Angeli CD. Conjunctival squamous cell carcinoma treated with topical 5-fluorouracil. *Arch Ophthalmol* 1997;115:1000–1.
- Midena E, Angeli CD, Valenti M, *et al*. Treatment of conjunctival squamous cell carcinoma with topical 5-fluorouracil. *Br J Ophthalmol* 2000;81:268–72.
- Parrozzani R, Lazzarini D, Alemany-Rubio E, *et al*. Topical 1% 5-fluorouracil in ocular surface squamous neoplasia: a long-term safety study. *Br J Ophthalmol* 2011;95:355–9.
- Rudkin AK, Muecke JS. Adjuvant 5-fluorouracil in the treatment of localised ocular surface squamous neoplasia. *Br J Ophthalmol* 2011;95:947–50.
- Bahrami B, Greenwell T, Muecke JS. Long-term outcomes after adjunctive topical 5-fluorouracil or mitomycin C for the treatment of surgical-excised, localized ocular surface squamous neoplasia. *Clin Experiment Ophthalmol* 2014;42:317–22.
- Yeatts RP, Engelbrecht NE, Curry CD, *et al*. 5-fluorouracil for the treatment of intraepithelial neoplasia of the conjunctiva and cornea. *Ophthalmology* 2000;107:2190–5.
- Al-Barrag A, Al-Shaer M, Al-Matary N, *et al*. 5-Fluorouracil for the treatment of intraepithelial neoplasia and squamous cell carcinoma of the conjunctiva and cornea. *Clin Ophthalmol* 2010;30:801–8.
- Abraham SM, Selva D, Casson R, *et al*. The clinical applications in fluorouracil in ophthalmic practice. *Drugs* 2007;67:237–55.
- Parrozzani R, Lazzarini D, Dario A, *et al*. In vivo confocal microscopy of ocular surface squamous neoplasia. *Eye* 2011;25:455–60.
- AJCC Ophthalmic Oncology Task Force. Carcinoma of the conjunctiva. In: Edge SB, Byrd DR, Cuccini M, *et al*. eds. *AJCC cancer staging manual*. 7th edn. New York: Springer, 2009:531–8.
- Calabresi P, Chabner BA. Chemotherapy of neoplastic disease. In: Goodman LS, Gilman AG, Rall TW, *et al*. eds. *The pharmacological basis of therapeutics*. New York: Pergamon Press, 1990:1202–63.
- Rudkin AK, Dempster L, Muecke JS. Management of diffuse ocular surface squamous neoplasia: efficacy and complications of topical chemotherapy. *Clin Experiment Ophthalmol* 2015;43:20–5.
- Poothullil AM, Colby KA. Topical medical therapies for ocular surface tumors. *Semin Ophthalmol* 2006;21:161–9.
- Midena E, Lazzarini D, Catania AG, *et al*. Cytostatic and cytotoxic effects of 5-fluorouracil on human corneal epithelial cells and keratocytes. *Cornea* 2013;32:338–44.
- Khong J, Muecke J. Complications of mitomycin C therapy in 100 eyes with ocular surface neoplasia. *Br J Ophthalmol* 2006;90:819–22.
- Prabhasawat P, Tarinvorakup P, Tesavibul N, *et al*. Topical 0.002% mitomycin C for the treatment of conjunctival-corneal intraepithelial neoplasia and squamous cell carcinoma. *Cornea* 2005;24:443–8.
- Sturges A, Butt AL, Lai JE, *et al*. Topical interferon or surgical excision for the management of primary ocular surface squamous neoplasia. *Ophthalmology* 2008;115:1297–302.
- Shah SU, Kaliki S, Kim HJ, *et al*. Topical interferon alfa-2b for management of ocular surface squamous neoplasia in 23 cases: outcomes based on American Joint Committee on Cancer classification. *Arch Ophthalmol* 2012;130:159–64.
- Siedlecki AN, Tapp S, Tosteson AN, *et al*. Surgery versus interferon Alpha-2b treatment strategies for ocular surface squamous neoplasia: a literature-based decision analysis. *Cornea* 2016;35:613–18.
- Guyer DR, Tiedeman J, Yannuzzi LA, *et al*. Interferon-associated retinopathy. *Arch Ophthalmol* 1993;111:350–6.
- Purvin VA. Anterior ischemic optic neuropathy secondary to interferon alfa. *Arch Ophthalmol* 1995;113:1041–4.