

Citation: Castellano I, Metovic J, Balmativola D, Annaratone L, Rangel N, Vissio E, et al. (2017) The impact of malignant nipple discharge cytology (NDc) in surgical management of breast cancer patients. PLoS ONE 12(8): e0182073. https://doi. org/10.1371/journal.pone.0182073

Editor: William B. Coleman, University of North Carolina at Chapel Hill School of Medicine, UNITED STATES

Received: June 5, 2017

Accepted: June 28, 2017

Published: August 14, 2017

Copyright: © 2017 Castellano et al. This is an open access article distributed under the terms of the Creative Commons Attribution License, which permits unrestricted use, distribution, and reproduction in any medium, provided the original author and source are credited.

Data Availability Statement: Data cannot be made publicly available as it would compromise patient confidentiality. The relevant data files are available upon request from the corresponding author or from the Pathology Unit, Azienda Ospedaliera Universitaria Città della Salute e della Scienza di Torino (Italy); Head of Pathology Unit: Prof. Paola Cassoni (email: paola.cassoni@unito.it).

Funding: This work was supported by Fondazione Cassa di Risparmio di Torino (CRT) 2013, Ricerca

RESEARCH ARTICLE

The impact of malignant nipple discharge cytology (NDc) in surgical management of breast cancer patients

Isabella Castellano¹*, Jasna Metovic¹, Davide Balmativola², Laura Annaratone¹, Nelson Rangel^{1,3}, Elena Vissio¹, Riccardo Arisio⁴, Luigia Macrì¹, Carla Pecchioni¹, Ivana Sarotto², Francesca Montarolo¹, Francesca Muscarà⁵, Caterina Marchiò¹, Paola Cassoni¹, Janina Kulka⁶, Anna Sapino^{1,2}

1 Department of Medical Sciences, University of Turin, Turin, Italy, 2 Fondazione del Piemonte per l'Oncologia (FPO) - Candiolo Cancer Institute (IRCCs), Candiolo, Italy, 3 Natural and Mathematical Sciences Faculty, University of the Rosario, Bogotá, Colombia, 4 Department of Surgical Pathology, AOU Città della Salute e della Scienza of Turin, Turin, Italy, 5 Royal Marsden Hospital Foundation Trust, Department of Breast Surgery, London, United Kingdom, 6 Department of Pathology II, Semmelweis University, Budapest, Hungary

* isabella.castellano@unito.it

Abstract

Background

The role of nipple discharge cytology (NDc) in the surgical management of breast cancer patients is unclear. We aimed: (i) to evaluate the effect of malignant NDc on the surgical approach to the nipple-areola complex, and (ii) to verify the association between malignant NDc and nipple malignancy.

Methods

We retrospectively analyzed a case series of 139 patients with NDc who underwent breast surgery. The clinical and histological findings, types of surgery with emphasis on nipple-areola complex amputation, immunohistochemical phenotypes of the carcinomas and measurements of the tumor-nipple distance were recorded. Additionally, in patients who showed HER2-positive lesions on definitive surgery, we evaluated the HER2 immunocytochemistry of the NDc smears.

Results

Thirty-two malignant and 107 benign/borderline NDc diagnoses were identified. All 32 malignant-NDc cases were histologically confirmed as malignant. Thirty borderline/benign-NDc cases were histologically diagnosed as malignant (sensitivity 58%). The majority of the patients with malignant NDc were treated with nipple-areola complex amputations in both the mastectomy and conservative surgery groups (P<0.001, χ^2 51.77). Nipple involvement was strongly associated with HER2-positive ductal carcinoma *in-situ* (P<0.001, χ^2 11.98). HER2 immunocytochemistry on the NDc revealed a 100% correlation with the immunocytochemistry performed on the surgical tissues.



sanitaria Finalizzata (RF-2010-2310674), Lega Italiana per la Lotta ai Tumori (LILT), Sections of Turin and Novara, Health Care 2014 (cinque per mille 2012), Ricerca Locale (ex60%) 2014. NR was supported by Colciencias (Grant N° 617. Colombia).

Competing interests: The authors have declared that no competing interests exist.

Conclusions

Malignant NDc influenced surgical management. The association of malignant NDc with nipple involvement is highly related to ductal carcinoma in-situ with HER2 overexpression. In case of HER2 positive NDc, nipple-areola complex involvement is more likely than in HER2 negative cases.

Introduction

Nipple discharge (ND) accounts for approximately 5% of breast-related symptoms [1] and is the third most common reason women seek medical attention, following breast lumps and breast pain [2]. Hormonal diseases, such as hypo and hyperthyroidism and prolactinoma [1, 2], generally cause bilateral ND. In contrast, the majority of unilateral ND cases result from a breast disease, such as intraductal papilloma, duct ectasia or plasma cell mastitis. In addition, approximately 7% to 15% [2] of unilateral NDs are caused by malignant lesions, primarily ductal carcinoma in-situ (DCIS) [2-4] with micropapillary features in which the cells detach in the ducts and flow into the nipple [5]. ND has been classified based on its appearance as milky, yellow, watery, pink or bloody [6, 7]. A meta-analysis demonstrated that bloody ND is a predictor of breast cancer (BC) risk [7]. The role of the cytological results of ND samples in the planning of surgical approaches for patients remains unsettled. Some authors consider it together with clinical and radiological assessment as a diagnostic evaluation of the risk of underlying carcinoma [8], however others recommend to exclude ND cytology (NDc) from the diagnostic algorithms of breast diseases to avoid confusion in patient surgical management [9], whereas others include it but do not give recommendations in case of malignant NDc results [10]. As a matter of fact, the cytological diagnosis of ND may be difficult because the quality of smears may be poor and the number of diagnostic cells may be low, leading to low sensitivity of the procedure [11-13]. On the other hand, the diagnosis of malignant NDc is highly specific (97 to 100%) [12–14]. Few studies are available on the use of NDc results to address surgical techniques on the nipple-areolar complex (NAC). Discouraging results have been published by Cabioglu N et al. [15] and Chang and Cheung [16] on the use of ND as a marker of NAC involvement, however in both studies few cases were examined by NDc and the majority were within the benign category [16]. Nevertheless, new surgical techniques that improve cosmetic results, such as nipple-sparing breast surgery [17-19], require additional information about the presence of occult tumor cells at the NAC site. For example, Paget's disease of the nipple may be silent at both, clinical examination and radiological imaging.

The Italian Guidelines for nipple sparing mastectomy [20] consider the distance between the lesion and the NAC as the most important parameter for NAC preservation or amputation. In addition, one of the absolute contraindications for nipple preservation is malignant NDc. Thus, in clinical practice it remains uncertain whether this data may be relevant for surgical approach.

Considering this complex background, the aim of this study was twofold: (i) to determine the correlation between malignant NDc and surgical approach to NAC in our retrospective case series; and (ii) to verify the association between malignant NDc and presence of malignancy in less than 2 cm from NAC.

Materials and methods

We retrospectively selected a series of 139 patients with NDc who underwent surgical breast resection at the Breast Unit of Città della Salute e della Scienza, Molinette Hospital and St. Anna Hospital, Turin, Italy from January 2010 to December 2015.

In our Breast Unit, NDc are smeared on two or more slides, which are then air dried and stained with Giemsa. For the study purposes, the ND smears were re-examined by two pathologists who were blinded to the original cytological diagnosis. The samples were classified in three categories: malignant (cancer cells in the smear), borderline (atypical clusters of epithelial cells disposed in papillary structures and/or sporadic epithelial morulae) and benign (presence of histiocytes, amorphous material, but no epithelial cells). Data regarding ND appearance (bloody *vs* not bloody, mono or pluri-ductal involvement, spontaneous or induced) were collected together with imaging data (i.e. US, mammography and quadrant involvement) and type of surgery (conservative vs mastectomy) (Table 1).

Table 1. C	Clinical and imaging data	at presentation of	f patients with	nipple dischar	ge cytology (NDc).

NDc	Benign 62 (45%)	Borderline 45 (32%)	Malignant 32 (23%)	Total 139	<i>P</i> value
Age (years)					
<40	6 (60%)	1 (10%)	3 (30%)	10	0.01
40–50	16 (53%)	6 (20%)	8 (27%)	30	
51–70	30 (45,5%)	28 (42,5%)	8 (12%)	66	
>70	10 (30%)	10 (30%)	13 (40%)	33	
Color					
Bloody	33 (37%)	32 (35%)	25 (28%)	90	0.06
Serous	25 (64%)	9 (23%)	5 (13%)	39	
Others (Serous, Milky or Yellow)	4 (40%)	4 (40%)	2(20%)	10	
Ductal Involvement					
Mono-ductal	54 (44%)	41 (33%)	28 (23%)	123	0.79
Pluri-ductal	8 (50%)	4 (25%)	4 (25%)	16	
Presentation					
Spontaneous	54 (45%)	41 (34%)	26 (21%)	121	0.44
Induced	8 (44,5%)	4 (22%)	6 (33,5%)	18	
Mammography					
Positive (R4/R5)	18 (36%)	5 (10%)	27 (54%)	50	<0.001
Doubt (R3)	22 (61%)	13 (36%)	1 (3%)	36	
Negative (R1/R2)	22 (41%)	27 (51%)	4 (8%)*	53	
Ultrasound					
Positive (U4/U5)	17 (34%)	5 (10%)	28 (56%)	50	<0.001
Doubt (U3)	24 (58%)	16 (39%)	1 (3%)	41	
Negative (U1/U2)	21 (44%)	24 (50%)	3 (6%)	48	
Quadrant involvement					
Central quadrant	38 (41%)	39 (43%)	15 (16%)	92	<0.001
Others	24 (51%)	6 (13%)	17 (36%)	47	
Type of surgery					
Mastectomy	7 (28%)	0	18 (72%)	25	<0.001
Conservative	55 (48.5%)	45 (39.5%)	14 (12%)	114	

*three out four patients were negative for both Mammography and Ultrasound.

https://doi.org/10.1371/journal.pone.0182073.t001

The surgical specimens of patients with ND were re-examined and the lesions were classified as benign (papillary/hyperplastic lesions) and malignant (in-situ/invasive cancers). We reassessed their size and histological type. In case of malignancy, immunophenotype (ER, PR, HER2 and KI67) was obtained from diagnostic report. According to the local protocol, NAC surgical specimen is analyzed on at least two different paraffin embedded blocks. For the study purposes, we evaluated 5 extra hematoxylin-eosin stained sections from each block to better define the distance from the lesion to the tip of the nipple. Taking into account the minimal distance recommended by guidelines for considering nipple-sparing surgical approach [20], we considered involvement of NAC when the lesion was $\leq 2 \text{ cm}$ from the tip of the nipple either in the form of intraductal spreading or of stromal invasion. Ethical approval for this study was obtained from the Comittee for human Biospecimen Utilization (Department of Medical Sciences -ChBU). The project provided a verbal and not written informed consent, obtained at the time of surgery, from the patients due to the retrospective approach of the study, which did not impact on their treatment. The procedure for collecting verbal consent was approved by the Committee for human Biospecimen Utilization (Department of Medical Sciences -ChBU). All the cases were anonymously recorded and data were accessed anonymously.

Immunohistochemistry of NDc

In the cases of HER2-positive malignant lesions at the definitive surgery, considering that HER2 is the biomarker used to highlight the presence of cancer cells in nipple-areola area [21–25], we evaluated the HER2 status of the corresponding ND smears. Specifically, one slide for each case was de-mounted, and endogenous peroxidase was blocked by incubation with 6% H_2O_2 . The slides were then incubated with the primary antibody included in the HercepTestTM (Dako, Glostrup, Denmark) for 30 minutes at room temperature. After washing, the slides were incubated with Dako EnVisionTMSystems solution. The reaction was developed in a solution containing 3,3'diaminobenzidine (LiquidDAB Substrate Pack, BioGenex. Freemont, Ca). HER2 intensity was scored following ASCO/CAP guidelines [26] and NDc were considered as positive if an intense to moderate HER2 staining was present on the membrane of at least ten morphologically malignant cells.

As controls of the specificity of HER2, immunocytochemical (ICC) reaction, 3 negative and 5 borderline ND smears, which were not correlated with malignancy on NAC histological specimens, were stained following the same procedure.

In addition, two air dried smears stained with Giemsa of HER2-positive BT474 and HER2negative MCF7 BC cell lines were prepared and one week later were demounted and were processed as above reported.

Statistical analysis

Statistical analyses were performed using contingency tables (Chi Square test and Fisher Exact test). The statistically significant probability value was set at P<0.05. We calculated at that point the sensitivity, specificity and positive (PPV) and negative (NPV) predictive values of the NDc.

Results

As shown in <u>Table 1</u>, of the 139 NDc smears, 32 were malignant, 45 were borderline, and 62 were benign. In the majority of patients, ND was bloody, spontaneous and mono-ductal.

Malignant NDc correlated with a high suspect of breast malignancy at ultrasound and/or mammography examination (P<0.001). DCIS were detected in 3 patients studied by magnetic



Table 2. Correlation between NDc and histological diagnosis of surgical specimens.

	ND Cytology			<i>P</i> value	
	Total 139	Benign+Borderline 107	Malignant 32		
Histological diagnosis					
Malignant	62 (45%)	30 (28%)	32 (100%)	< 0.001	
DCIS ^a	29	12	17		
DCIS and IC ^b	22	10	12		
IC ^b	11	8	3		
Non malignant	77 (55%)	77 (72%)	0		
Benign Lesion	41	41	/		
Papillary Lesion	36	36	/		

^aDCIS: ductal carcinoma in-situ.

^bIC: Invasive carcinoma.

https://doi.org/10.1371/journal.pone.0182073.t002

resonance with malignant NDc and negative mammography and ultrasound results. Two of these were DCIS with micropapillary features and one was a solid DCIS with intra-ductal papilloma.

The correlation between NDc and histological diagnosis of surgical specimens confirmed that 100% of malignant NDc were related to an in-situ and/or invasive carcinoma. Otherwise, only 28% (30/107) of benign/borderline NDc were related to malignancy. In the remaining 72% (77/107) of cases a papillary or hyperplastic intraductal proliferation was diagnosed (Table 2).

The specificity and the PPV of NDc were 100% with a sensitivity of 58% and a NPV of 63%. The malignant lesions were generally larger in the cases with malignant NDc (P < 0.001) (Table 3).

Correlation between malignant NDc and surgical approach to NAC

Fig 1 provides a summary of the NDc results, surgical approach and NAC status at histology. Of the 32 patients with malignant NDc, in 22 cases NAC amputation was performed, 17 during mastectomy and 5 during conservative surgery with central quadrant excision. On the other hand, in borderline/benign NDc, NAC amputation was performed in all cases with mastectomy and in 2/81 central quadrant excision surgeries (Fig 1A). Approximately, 70% of the patients (22/32) with malignant NDc and 8.4% (9/107) with benign/borderline NDc were treated with NAC amputation (P<0.001).

Table 3. Correlation between NDc and histologi	ical size of surgical specimens.
--	----------------------------------

	ND Cytolog	P value	
Size of lesion	Benign /Borderline 107	Malignant 32	
<20 mm	85	12	< 0.001
20–30 mm	13	8	
>30 mm	2	10	
Multicentric	2	2	

https://doi.org/10.1371/journal.pone.0182073.t003

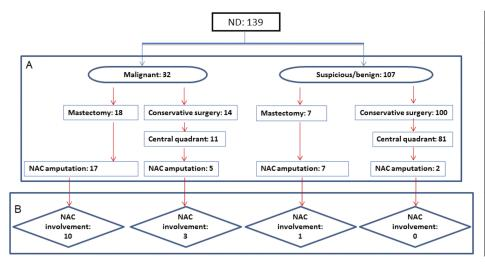

Fig 1. Nipple discharge cytology (NDc). Summary of results, types of surgery and nipple areola complex (NAC) involvement at histology.

https://doi.org/10.1371/journal.pone.0182073.g001

Association between malignant NDc and presence of malignancy in less than 2 cm from NAC

To clarify whether a malignant NDc per se might have a role in the selection of patients who require NAC amputation, we analyzed in detail the specimens of the 31 patients (24 mastectomy and 7 conservative surgery) undergoing this surgical procedure (Fig 1A) and correlated it with the NDc results and histological characteristics (Table 4).

Of the 31 patients with NAC amputation, 14 had NAC involved by DCIS and/or invasive cancer (Fig 2A) and 13 of these had a malignant NDc (P 0.014) (Fig 2B).

HER2 was overexpressed (score 3+) in 9 cases. All of these were DCIS (Fig 2C), growing within lactiferous ducts of the subareolar region and/or the nipple and showing malignant NDc. The immunostaining of the corresponding NDc smears demonstrated that the malignant cells overexpressed HER2 as well (Table 4) (Fig 2D). In the subset of 17 cases without NAC involvement, only 1 (6%) invasive cancer exhibited HER2 overexpression (P<0.001); however, both the associated DCIS and the corresponding NDc were HER2-negative. HER2 membrane expression was not detected on epithelial cells of negative and suspicious NDc smears. The immunostaining performed as control confirmed MCF-7 cells as negative for HER2 overexpression (Fig 3A), while BT474 cells showed a positive membrane staining, but some granules were immunostained within the cell cytoplasm as well (Fig 3B).

Discussion

Some studies suggest that NDc should not be considered in the management of patients [10, 9] because, although its high specificity, it shows a low sensitivity [13, 14]. In the present study, we confirmed the low sensitivity of non-malignant NDc (28% had an underlying malignant lesion). On the other hand, we confirmed the high specificity of malignant NDc, that was demonstrated by the presence of an in-situ and/or an invasive carcinoma at definitive surgery in all patients. We than wanted to verify the association between malignant NDc and the real presence of cancer in the nipple area. We found that 13/14 cases with NAC involvement presented malignant NDc.

Table 4. Pathology data of the malignant breast lesions of patients who underwent nipple-areola complex (NAC) amputation.

NDc ^a Malignant Benign/Borderline Type of lesion DCIS ^b DCIS ^b DCIS + IC ^c Invasive carcinoma Histological Grade of IC ^c 1 2 3 Histological type of DCIS ^d	4 (45%) 13 1 6 6 6 2 3 0 5 5 3 4 4 4 4 4 4 4 4 4 4 4 4 4 4 4 4 4	9 8 6 10 1 1 3 4 4 4 7	22 9 12 16 3 6 4 9 9	0.014
Benign/Borderline Type of lesion DCIS ^b DCIS + IC ^c Invasive carcinoma Histological Grade of IC ^c 1 2 3	1 6 6 2 3 0 5 5 3	8 6 10 1 3 4 4 4 7	9 12 16 3 6 4 9	0.44
Benign/Borderline Type of lesion DCIS ^b DCIS + IC ^c Invasive carcinoma Histological Grade of IC ^c 1 2 3	6 6 2 3 0 5 5 3	8 6 10 1 3 4 4 4 7	12 16 3 6 4 9	0.44
Type of lesion DCIS ^b DCIS + IC ^c Invasive carcinoma Histological Grade of IC ^c 1 2 3	6 2 3 0 5 5 3	10 1 3 4 4 7	16 3 6 4 9	0.44
DCIS ^b DCIS + IC ^c Invasive carcinoma Histological Grade of IC ^c 1 2 3	6 2 3 0 5 5 3	10 1 3 4 4 7	16 3 6 4 9	
Invasive carcinoma Histological Grade of IC ^c 1 2 3	2 3 0 5 5 3	1 3 4 4 7	3 6 4 9	
Histological Grade of IC ^c 1 2 3	3 0 5 5 3	3 4 4 7	6 4 9	
1 2 3	0 5 5 3	4 4 7	4 9	
1 2 3	0 5 5 3	4 4 7	4 9	0.91
3	5 5 3	4	9	0.91
	5	7		0.91
	5			0.91
	3		12	
Micropapillary		1		
Papillary		3	6	
Cribriform	1	1	2	
With comedonecrosis	3	5	8	
Nuclear grade of DCIS ^e				0.76
Low	0	1	1	
Intermediate	2	3	5	
High	4	2	6	
HER2 on histological specimens				<0.001
Positive	9	1*	10	
Negative	5	16	21	
Estrogen Receptor				0.76
>1	11	15	26	
0	3	2	5	
Progesterone Receptor				0.62
>1	4	7	11	
0	2	1	3	
Not Known	8	9	17	
Size of cancer at histology				0.94
<20 mm	5	6	11	
20–30 mm	4	7	11	
>30 mm	5	4	9	
HER2 on malignant NDc				<0.001
Positive	9	0	9	
Negative	5	17	22	1

^aNDc: nipple discharge cytology;

PLOS ONE

^bDCIS: ductal carcinoma in-situ;

^cIC: invasive carcinoma;

 $^{\rm d}{\rm DCIS}$ both as single lesion or associated at invasive carcinomas;

^eDCIS as pure lesion;

*HER2 was positive only in the infiltrating carcinoma.

https://doi.org/10.1371/journal.pone.0182073.t004

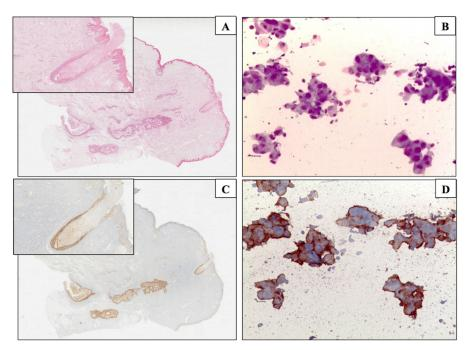

Fig 2. Giemsa staining & ICC. Giemsa staining on ND smear (A) and on the corresponding DCIS (B). HER2 ICC expression of the malignant cells on ND smear (C) and on the corresponding DCIS (D).

https://doi.org/10.1371/journal.pone.0182073.g002

Moreover, in agreement with others [27], we showed that malignant NDc was frequently correlated with large breast cancers primarily located in the central quadrant.

In clinical practice, there is no consensus regarding the surgical approach to patients with malignant cells on NDc. However, the data we obtained from a retrospective cohort of patients revealed that the majority of cases with malignant NDc underwent NAC amputation irrespective of the type of surgery performed (i.e., mastectomy or conservative surgery). These data suggest that malignant NDc diagnosis may influence surgeons in their clinical practice.

We are aware that our case series is small to draw definitive conclusions, however, our findings are in line with previous works, showing that in-situ carcinomas are the primary cause of NAC involvement and that these DCIS frequently overexpress HER2 [28–30, 25]. Bauer *et al.* [27] showed that when ND is the result of DCIS, in 63% of the cases the central location and

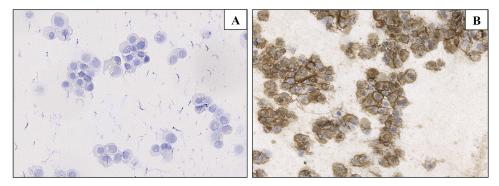

Fig 3. HER2 expression in BC cell lines. Immunohistochemistry for MCF7 (A) and BT474 (B) cells. https://doi.org/10.1371/journal.pone.0182073.g003

the intraductal spreading of cells may preclude breast conserving surgery. In a previous study on micropapillary DCIS, we have demonstrated that this growth pattern may represent a risk factor for local recurrence after breast-conserving surgery and that patient may suffer of spontaneous ND [5], positive at cytology examination. In the present study, we observed that micropapillary and papillary DCIS histotype are frequently related to ND, although this association was not specific of NAC involvement (Table 4).

The rate of occult NAC involvement reported in patients with invasive BC, is highly variable (from 0% to 27%) [31, 32, 18, 33] and mammographic distance between tumor and nipple, axial tumor-NAC distance at magnetic resonance imaging [31, 32], tumor size, pathologic staging [34, 35] and HER2 amplification [33] have been proposed to predict NAC status. The Italian Guidelines for nipple sparing mastectomy [20] consider the distance between the lesion and the NAC evaluated using imaging analysis as the most important parameter for NAC preservation or amputation. A study on imprint cytological assessment of the subareolar tissue showed that it might not be sufficient as an exclusive method for the intraoperative assessment of the NAC, having the sensitivity of 50% and the specificity of 87.58% [36]. The intraoperative assessment of NAC by frozen sections is more sensitive (92%), but to obtain reliable results it is needed to use specific diagnostic protocols [37].

In addition, we showed for the first time the feasibility of the HER2 immunostaining in air dried ND pre-stained smears, and observed a very high concordance with the results obtained on the immunostaining performed on histological sections of the corresponding surgical sample. This suggests the possibility to implement this method for studying malignant NDc and to use the results as an additional biological parameter for guiding NAC surgery.

In conclusion, we observed that malignant NDc influenced surgical decision in our case series and confirmed that malignant NDc is highly specific for the presence of breast cancer, mainly DCIS. Finally, we showed that if NDc is HER2 positive, NAC involvement is more likely than in HER2 negative cases.

Acknowledgments

Authors would like to thank Professor Luigi Cataliotti for his contribution and his suggestion to implement the manuscript.

Author Contributions

- Writing original draft: Isabella Castellano, Jasna Metovic, Davide Balmativola, Laura Annaratone, Nelson Rangel, Elena Vissio, Riccardo Arisio, Luigia Macrì, Carla Pecchioni, Ivana Sarotto, Francesca Montarolo, Francesca Muscarà, Caterina Marchiò, Paola Cassoni, Janina Kulka, Anna Sapino.
- Writing review & editing: Isabella Castellano, Jasna Metovic, Davide Balmativola, Laura Annaratone, Nelson Rangel, Elena Vissio, Riccardo Arisio, Luigia Macrì, Carla Pecchioni, Ivana Sarotto, Francesca Montarolo, Francesca Muscarà, Caterina Marchiò, Paola Cassoni, Janina Kulka, Anna Sapino.

References

- Gulay H, Bora S, Kilicturgay S, Hamaloglu E, Goksel HA. Management of nipple discharge. J Am Coll Surg. 1994; 178(5):471–4. PMID: 8167884
- 2. Leis HP Jr. Management of nipple discharge. World J Surg. 1989; 13(6):736–42. PMID: 2696228
- Louie LD, Crowe JP, Dawson AE, Lee KB, Baynes DL, Dowdy T et al. Identification of breast cancer in patients with pathologic nipple discharge: does ductoscopy predict malignancy? Am J Surg. 2006; 192 (4):530–3. https://doi.org/10.1016/j.amjsurg.2006.06.004 PMID: 16978968

- Morrogh M, Park A, Elkin EB, King TA. Lessons learned from 416 cases of nipple discharge of the breast. Am J Surg. 2010; 200(1):73–80. https://doi.org/10.1016/j.amjsurg.2009.06.021 PMID: 20079481
- Castellano I, Marchio C, Tomatis M, Ponti A, Casella D, Bianchi S et al. Micropapillary ductal carcinoma in situ of the breast: an inter-institutional study. Mod Pathol. 2010; 23(2):260–9. https://doi.org/10.1038/ modpathol.2009.169 PMID: 19915523
- Zervoudis S, latrakis G, Economides P, Polyzos D, Navrozoglou I. Nipple discharge screening. Womens Health (Lond Engl). 2010; 6(1):135–51. https://doi.org/10.2217/whe.09.81 PMID: 20050819
- Chen L, Zhou WB, Zhao Y, Liu XA, Ding Q, Zha XM et al. Bloody nipple discharge is a predictor of breast cancer risk: a meta-analysis. Breast Cancer Res Treat. 2012; 132(1):9–14. https://doi.org/10. 1007/s10549-011-1787-5 PMID: 21947751
- Dolan RT, Butler JS, Kell MR, Gorey TF, Stokes MA. Nipple discharge and the efficacy of duct cytology in evaluating breast cancer risk. Surgeon. 2010; 8(5):252–8. <u>https://doi.org/10.1016/j.surge.2010.03</u>. 005 PMID: 20709281
- Kooistra BW, Wauters C, van de Ven S, Strobbe L. The diagnostic value of nipple discharge cytology in 618 consecutive patients. Eur J Surg Oncol. 2009; 35(6):573–7. <u>https://doi.org/10.1016/j.ejso.2008.09</u>. 009 PMID: 18986790
- Gray RJ, Pockaj BA, Karstaedt PJ. Navigating murky waters: a modern treatment algorithm for nipple discharge. Am J Surg. 2007; 194(6):850–4; discussion 4–5. <u>https://doi.org/10.1016/j.amjsurg.2007.08</u>. 027 PMID: 18005783
- Carvalho MJ, Dias M, Goncalo M, Fernandes G, Rodrigues V, de Oliveira CF. What is the diagnostic value of nipple discharge cytology and galactography in detecting duct pathology? Eur J Gynaecol Oncol. 2009; 30(5):543–6. PMID: 19899412
- El-Daly H, Gudi M. Evaluation of nipple discharge cytology and diagnostic value of red blood cells in cases with negative cytology: a cytohistologic correlation. Acta Cytol. 2010; 54(4):560–2. PMID: 20715656
- Lee WY. Cytology of abnormal nipple discharge: a cyto-histological correlation. Cytopathology. 2003; 14(1):19–26. PMID: 12588306
- Pritt B, Pang Y, Kellogg M, St John T, Elhosseiny A. Diagnostic value of nipple cytology: study of 466 cases. Cancer. 2004; 102(4):233–8. https://doi.org/10.1002/cncr.20379 PMID: 15368315
- Cabioglu N, Krishnamurthy S, Kuerer HM, Hunt KK, Singletary SE, Meric-Bernstam F et al. Feasibility of breast-conserving surgery for patients with breast carcinoma associated with nipple discharge. Cancer. 2004; 101(3):508–17. https://doi.org/10.1002/cncr.20394 PMID: 15274063
- Chang RY, Cheung PS. Nipple Preservation in Breast Cancer Associated with Nipple Discharge. World J Surg. 2017; 41(1):176–83. https://doi.org/10.1007/s00268-016-3679-7 PMID: 27501708
- Sacchini V, Pinotti JA, Barros AC, Luini A, Pluchinotta A, Pinotti M et al. Nipple-sparing mastectomy for breast cancer and risk reduction: oncologic or technical problem? J Am Coll Surg. 2006; 203(5):704– 14. https://doi.org/10.1016/j.jamcollsurg.2006.07.015 PMID: 17084333
- Simmons RM, Brennan M, Christos P, King V, Osborne M. Analysis of nipple/areolar involvement with mastectomy: can the areola be preserved? Ann Surg Oncol. 2002; 9(2):165–8. PMID: <u>11888874</u>
- Vlajcic Z, Zic R, Stanec S, Lambasa S, Petrovecki M, Stanec Z. Nipple-areola complex preservation: predictive factors of neoplastic nipple-areola complex invasion. Ann Plast Surg. 2005; 55(3):240–4. PMID: 16106159
- 20. Cataliotti L, Galimberti V, Mano M. Nipple sparing Mastectomy. Attual Senol. 2010; 59:11.
- de Potter CR, Eeckhout I, Schelfhout AM, Geerts ML, Roels HJ. Keratinocyte induced chemotaxis in the pathogenesis of Paget's disease of the breast. Histopathology. 1994; 24(4):349–56. PMID: 7519165
- 22. Lammie GA, Barnes DM, Millis RR, Gullick WJ. An immunohistochemical study of the presence of cerbB-2 protein in Paget's disease of the nipple. Histopathology. 1989; 15(5):505–14. PMID: 2574705
- Meissner K, Riviere A, Haupt G, Loning T. Study of neu-protein expression in mammary Paget's disease with and without underlying breast carcinoma and in extramammary Paget's disease. Am J Pathol. 1990; 137(6):1305–9. PMID: 1701961
- Wang J, Xiao X, Wang J, Iqbal N, Baxter L, Skinner KA et al. Predictors of nipple-areolar complex involvement by breast carcinoma: histopathologic analysis of 787 consecutive therapeutic mastectomy specimens. Ann Surg Oncol. 2012; 19(4):1174–80. <u>https://doi.org/10.1245/s10434-011-2107-3</u> PMID: 22006374
- 25. Wolber RA, Dupuis BA, Wick MR. Expression of c-erbB-2 oncoprotein in mammary and extramammary Paget's disease. Am J Clin Pathol. 1991; 96(2):243–7. PMID: 1713741

- Wolff AC, Hammond ME, Hicks DG, Dowsett M, McShane LM, Allison KH et al. Recommendations for human epidermal growth factor receptor 2 testing in breast cancer: American Society of Clinical Oncology/College of American Pathologists clinical practice guideline update. J Clin Oncol. 2013; 31 (31):3997–4013. https://doi.org/10.1200/JCO.2013.50.9984 PMID: 24101045
- Bauer RL, Eckhert KH Jr., Nemoto T. Ductal carcinoma in situ-associated nipple discharge: a clinical marker for locally extensive disease. Ann Surg Oncol. 1998; 5(5):452–5. PMID: 9718176
- Brachtel EF, Rusby JE, Michaelson JS, Chen LL, Muzikansky A, Smith BL et al. Occult nipple involvement in breast cancer: clinicopathologic findings in 316 consecutive mastectomy specimens. J Clin Oncol. 2009; 27(30):4948–54. https://doi.org/10.1200/JCO.2008.20.8785 PMID: 19720921
- Niemeyera M, Ettla J, Plattnera B, Schmida R, Mullerb D, Machensb HG et al. Nipple-Sparing Mastectomy—Extended Indications and Limitations. Breast Care (Basel). 2010; 5(4):253–8. https://doi.org/10. 1159/000318186 PMID: 22590446
- Wang SY, Peng DF, Cai ZG, Zhang RZ, Yao TJ, Zhang H et al. [Clinicopathologic analysis of the nipple-areolar complex occult involvement in early stage breast carcinoma]. Zhonghua Zhong Liu Za Zhi. 2008; 30(3):203–6. PMID: 18756937
- D'Alonzo M, Martincich L, Biglia N, Pisacane A, Maggiorotto F, Rosa GD et al. Clinical and radiological predictors of nipple-areola complex involvement in breast cancer patients. Eur J Cancer. 2012; 48 (15):2311–8. https://doi.org/10.1016/j.ejca.2012.04.017 PMID: 22647686
- Ponzone R, Maggiorotto F, Carabalona S, Rivolin A, Pisacane A, Kubatzki F et al. MRI and intraoperative pathology to predict nipple-areola complex (NAC) involvement in patients undergoing NAC-sparing mastectomy. Eur J Cancer. 2015; 51(14):1882–9. https://doi.org/10.1016/j.ejca.2015.07.001 PMID: 26210374
- Weidong L, Shuling W, Xiaojing G, Ronggang L, Yu F, Feng G et al. Nipple involvement in breast cancer: retrospective analysis of 2323 consecutive mastectomy specimens. Int J Surg Pathol. 2011; 19 (3):328–34. https://doi.org/10.1177/1066896911399279 PMID: 21454374
- Rusby JE, Brachtel EF, Othus M, Michaelson JS, Koerner FC, Smith BL. Development and validation of a model predictive of occult nipple involvement in women undergoing mastectomy. Br J Surg. 2008; 95 (11):1356–61. https://doi.org/10.1002/bjs.6349 PMID: 18844271
- 35. Schecter AK, Freeman MB, Giri D, Sabo E, Weinzweig J. Applicability of the nipple-areola complexsparing mastectomy: a prediction model using mammography to estimate risk of nipple-areola complex involvement in breast cancer patients. Ann Plast Surg. 2006; 56(5):498–504; discussion <u>https://doi.org/ 10.1097/01.sap.0000216946.83252.e4</u> PMID: 16641624
- Tomasovic-Loncaric C, Milanovic R, Lambasa S, Krizanac S, Stoos-Veic T, Kaic G et al. Intraoperative imprint cytological assessment of the subareolar tissue of the nipple areola complex (NAC). Coll Antropol. 2010; 34(2):431–5. PMID: 20698114
- Morales Piato JR, Aguiar FN, Mota BS, Ricci MD, Doria MT, Alves-Jales RD et al. Improved frozen section examination of the retroareolar margin for prediction of nipple involvement in breast cancer. Eur J Surg Oncol. 2015; 41(8):986–90. https://doi.org/10.1016/j.ejso.2015.04.019 PMID: 26002985