persistence of viral genomes and left ventricular dysfunction. *Circulation* 2003;**107**: 2793–2798.

- Bodur H, Savran Y, Koca U, Kilinç O, Albayrak S, Itil O, Akoglu S. Legionella pneumonia with acute respiratory distress syndrome, myocarditis and septic shock successfully treated with Drotrecogin Alpha (activated). *Eur J Anaesthesiol* 2006;**23**:808–810.
- Jarasch N, Martin U, Zell R, Wutzler P, Henke A. Influence of pan-caspase inhibitors on coxsackievirus B3-infected CD19+ B lymphocytes. *Apoptosis* 2007;**12**:1633–1643.
- Frustaci A, Chimenti C, Calabrese F, Pieroni M, Thiene G, Maseri A. Immunosuppressive therapy for active lymphocytic myocarditis: virological and immunologic profile of responders versus nonresponders. *Circulation* 2003;**107**:857–863.
- Frustaci A, Russo MA, Chimenti C. Randomized study on the efficacy of immunosuppressive therapy in patients with virus-negative inflammatory cardiomyopathy: the TIMIC study. *Eur Heart J* 2009;**30**:1995–2002.
- Frustaci A, Perrone GA, Gentiloni N, Russo MA. Reversible dilated cardiomyopathy due to growth hormone deficiency. Am J Clin Pathol 1992;97: 503–511.

## **CARDIOVASCULAR FLASHLIGHT**

doi:10.1093/eurheartj/ehp541 Online publish-ahead-of-print 9 December 2009

## Spontaneous closure of a coronary fistula due to cardiac allograft vasculopathy

## Florim Cuculi\* and Christian Seiler

Department of Cardiology, University Hospital Bern, Bern, Switzerland \* Corresponding author. Fax: +41 316324299, Email: florim@gmx.net

A 27-year-old patient underwent cardiac transplantation in 2002 due to dilated cardiomyopathy. The transplanted heart had a large congenital coronary fistula (arrow) from the ramus circumflexus (RCX) to the left atrium (LA), which was regularly surveyed during follow-up by echocardiography (*Panel A*) and by coronary angiography (*Panel B*). A percutaneous closure of the fistula was discussed but not performed due to lack of symptoms and excellent clinical status.

The most recent routine coronary angiography surprisingly revealed a spontaneous closure of the fistula (*Panel D*). The previously enlarged RCX had a normal calibre now, and conversely, the LAD calibre had increased relative to that of the RCX. Intravascular ultrasound of the LAD showed an impressive intimal hyperplasia (*Panel C*: 1, IVUS catheter; 2, lumen of the LAD; 3, intimal hyperplasia) due to cardiac allograft vasculopathy (CAV).

Cardiac allograft vasculopathy is characterized by diffuse intimal hyperplasia and is the main cause of graft loss and death in heart transplant recipi-

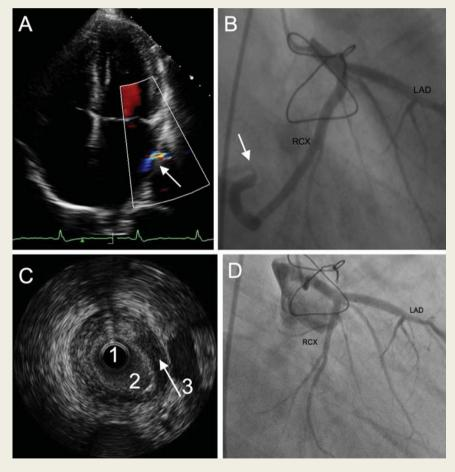

ents surviving >1 year. Coronary fistulas are very rare malformations and spontaneous closure of small fistulas has been reported even less often. In our patient, the fistula was large and we believe that spontaneous closure was due to considerable intimal hyperplasia.

Until better than the actual means against CAV will be found, a conservative approach in the treatment of coronary fistulas is probably warranted in patients after heart transplantation.

Published on behalf of the European Society of Cardiology. All rights reserved. © The Author 2009. For permissions please email: journals.permissions@oxfordjournals.org.