

2. Cleland JG, Bristow MR, Erdmann E, Remme WJ, Swedberg K, Waagstein F. Beta-blocking agents in heart failure. Should they be used and how? *Eur Heart J* 1996; **17**:1629–1639.
3. Billman GE, Schwartz PJ, Stone HL. The effects of daily exercise on susceptibility to sudden cardiac death. *Circulation* 1984; **69**:1182–1189.
4. Braunwald E, Epstein SE, Glick G, Wechsler AS, Braunwald NS. Relief of angina pectoris by electrical stimulation of the carotid-sinus nerves. *N Engl J Med* 1967; **277**:1278–1283.
5. Zhang Y, Popovic ZB, Bibevski S, Fakhry I, Sica DA, Van Wagoner DR, Mazgalev TN. Chronic vagus nerve stimulation improves autonomic control and attenuates systemic inflammation and heart failure progression in a canine high-rate pacing model. *Circ Heart Fail* 2009; **2**:692–699.
6. Li M, Zheng C, Sato T, Kawada T, Sugimachi M, Sunagawa K. Vagal nerve stimulation markedly improves long-term survival after chronic heart failure in rats. *Circulation* 2004; **109**:120–124.
7. Schwartz PJ, De Ferrari GM. Vagal stimulation for heart failure: background and first in-man study. *Heart Rhythm* 2009; **6**(11 Suppl):S76–S81.
8. De Ferrari GM, Crijns HJGM, Borggrefe M, Milasinovic G, Smid J, Zabel M, Gavazzi A, Sanzo A, Dennert R, Kuschyk J, Raspopovic S, Klein H, Swedberg K, Schwartz PJ. Chronic vagus nerve stimulation: a new and promising therapeutic approach for chronic heart failure. *Eur Heart J* 2011; **32**:847–855. First published on 28 October 2010. doi:10.1093/eurheartj/ehq391.
9. Beckers PJ, Denollet J, Possemiers NM, Wuyts FL, Vrints CJ, Conraads VM. Combined endurance–resistance training vs. endurance training in patients with chronic heart failure: a prospective randomized study. *Eur Heart J* 2008; **29**:1858–1866.
10. Duda MK, O’Shea KM, Tintinu A, Xu W, Khairallah RJ, Barrows BR, Chess DJ, Azimzadeh AM, Harris WS, Sharov VG, Sabbah HN, Stanley WC. Fish oil, but not flaxseed oil, decreases inflammation and prevents pressure overload-induced cardiac dysfunction. *Cardiovasc Res* 2009; **81**:319–327.
11. Rupp H, Rupp TP, Alter P, Maisch B. N-3 polyunsaturated fatty acids and statins in heart failure. *Lancet* 2009; **373**:378–379.

## CARDIOVASCULAR FLASHLIGHT

doi:10.1093/eurheartj/ehq423

Online publish-ahead-of-print 1 December 2010

### Myocardial bridging causing infarction and ischaemia

Lars Husmann<sup>1</sup>, Rene Nkoulou<sup>1</sup>, Mathias Wolfrum<sup>1</sup>, and Philipp A. Kaufmann<sup>1,2\*</sup>

<sup>1</sup>Cardiac Imaging, University Hospital Zurich, Ramistrasse 100, CH-8091 Zurich, Switzerland and <sup>2</sup>Zurich Center for Integrative Human Physiology (ZIHP), University of Zurich, Zurich, Switzerland

\* Corresponding author. Tel: +41 1 255 4196, Fax: +41 1 255 4428, Email: pak@usz.ch

This paper was guest edited by Prof. Frank E. Rademakers, University Hospital Gasthuisberg, Leuven, Belgium

A 40-year-old woman with a long history of atypical chest pain and no cardiac risk factors was referred for cardiac work-up. Cardiac stress testing on a treadmill ergometer revealed T-wave inversion in leads V1–V3 and an intermittent left bundle branch block. The patient was subsequently referred to cardiac magnetic resonance imaging (MRI), which revealed normal myocardial perfusion at rest (Panel A). At maximum dobutamin stress (i.e. 85% of age-predicted maximum heart rate), impaired left ventricular contractility and delayed perfusion were observed in the anteroseptal myocardium (Panel B), indicating myocardial ischaemia. Delayed imaging revealed late enhancement in the subendocardial anteroseptal myocardium (arrow in Panel C), indicating a non-transmural myocardial scar. Invasive coronary angiography showed normal coronary arteries without systolic compression (images not shown); however, computed tomography coronary angiography (CTCA) revealed a myocardial bridging in the middle segment of the left anterior descending artery (arrow in Panel D). Finally, hybrid CTCA/<sup>99m</sup>Tc-Tetrafosmin single-photon emission computed tomography images were acquired using a 1-day dobutamin-stress/rest protocol, which confirmed MRI results by displaying a partially reversible perfusion defect (ischaemia) in the anteroseptal myocardium (demonstrated by the arrowheads in Panel E at rest, Panel F at dobutamin stress).



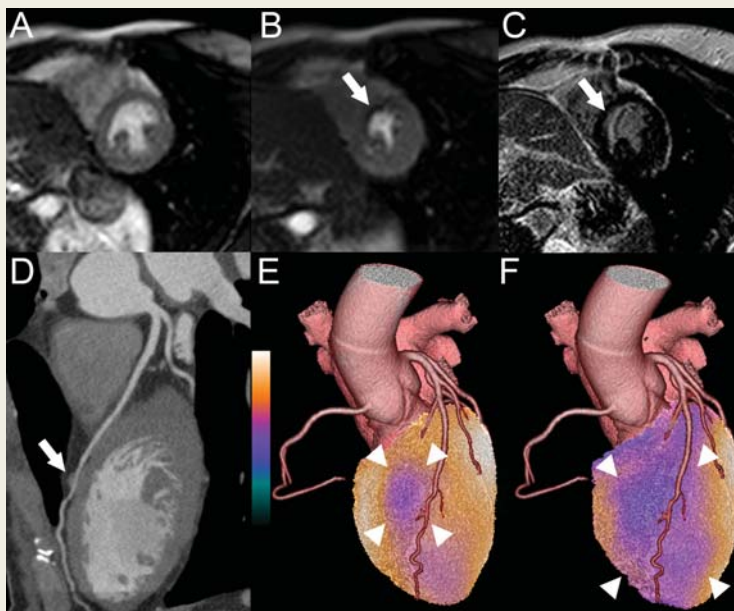

This case illustrates a haemodynamic relevant myocardial bridging, causing a non-transmural myocardial infarction and a stress-induced myocardial ischaemia in a young female patient. The patient was subsequently treated with calcium-channel blockers and reported reduced chest pain in the clinical follow-up.