Acute Muscular Sarcocystosis: An International Investigation Among Ill Travelers Returning From Tioman Island, Malaysia, 2011–2012

Douglas H. Esposito,¹ August Stich,² Loïc Epelboin,³,⁴ Denis Malvy,⁵ Pauline V. Han,¹ Emmanuel Bottieau,⁶ Alexandre da Silva,² Philipp Zanger,⁶ Günther Slesak,⁶ Perry J. J. van Genderen,¹⁰ Benjamin M. Rosenthal,¹¹ Jakob P. Cramer,¹²¹³ Leo G. Visser,¹⁴ José Muñoz,¹⁵ Clifton P. Drew,¹⁶ Cynthia S. Goldsmith,¹⁶ Florian Steiner,¹² Noémie Wagner,¹⁶ Martin P. Grobusch,¹⁰ D. Adam Plier,²⁰ Dennis Tappe,¹³ Mark J. Sotir,¹ Clive Brown,¹ Gary W. Brunette,¹ Ronald Fayer,¹¹ Frank von Sonnenburg,²¹ Andreas Neumayr,²²,²³ and Phyllis E. Kozarsky¹,²²; for the Tioman Island Sarcocystosis Investigation Team²

¹Division of Global Migration and Quarantine, National Center for Emerging and Zoonotic Infectious Diseases, Centers for Disease Control and Prevention (CDC), Atlanta, Georgia; ²Department of Tropical Medicine, Medical Mission Hospital, Würzburg, Germany; ³Assistance Publique—Hôpitaux de Paris, Infectious and Tropical Diseases Department, Groupe Hospitalier Pitié-Salpêtrière, ⁴Université Pierre et Marie Curie, Paris, and ⁵Division of Tropical Medicine, Antwerp, Belgium; ⁷Division of Parasitic Diseases and Malaria, Center for Global Health, CDC, Atlanta, Georgia; ⁸Institute of Tropical Medicine, Eberhard Karls University, and ⁹Tropenklinik Paul-Lechler-Krankenhaus, Tübingen, Germany; ¹⁰Institute for Tropical Diseases, Harbor Hospital, Rotterdam, The Netherlands; ¹¹US Department of Agriculture, Beltsville Agricultural Research Center, Maryland; ¹²Section Tropical Medicine, I. Department of Infectious Diseases, Leiden University Medical Centre, The Netherlands; ¹⁵Barcelona Centre for International Health Research Hospital Clínic, Universitat de Barcelona, Spain; ¹⁶Division of High-Consequence Pathogens and Pathology, National Center for Emerging and Zoonotic Infectious Diseases, CDC, Atlanta, Georgia; ¹⁷Institute of Tropical Medicine and International Health, Charité—Universitätsmedizin Berlin, Germany; ¹⁸Department of Pediatrics, Children's Hospital, University Hospitals of Geneva, Switzerland; ¹⁹Centre of Tropical Medicine and Travel Medicine, Division of Infectious Diseases, University of Alabama at Birmingham; ²¹Department of Infectious Disease and Tropical Medicine, University of Munich, Germany; ²²TropNet and the Swiss Tropical and Public Health Institute, and ²³University of Basel, Switzerland; and ²⁴Department of Medicine, Division of Infectious Diseases, Emory University, Atlanta, Georgia

Background. Through 2 international traveler-focused surveillance networks (GeoSentinel and TropNet), we identified and investigated a large outbreak of acute muscular sarcocystosis (AMS), a rarely reported zoonosis caused by a protozoan parasite of the genus *Sarcocystis*, associated with travel to Tioman Island, Malaysia, during 2011–2012.

Methods. Clinicians reporting patients with suspected AMS to GeoSentinel submitted demographic, clinical, itinerary, and exposure data. We defined a probable case as travel to Tioman Island after 1 March 2011, eosinophilia (>5%), clinical or laboratory-supported myositis, and negative trichinellosis serology. Case confirmation required histologic observation of sarcocysts or isolation of Sarcocystis species DNA from muscle biopsy.

Results. Sixty-eight patients met the case definition (62 probable and 6 confirmed). All but 2 resided in Europe; all were tourists and traveled mostly during the summer months. The most frequent symptoms reported were myalgia (100%), fatigue (91%), fever (82%), headache (59%), and arthralgia (29%); onset clustered during 2 distinct periods: "early" during the second and "late" during the sixth week after departure from the island. Blood eosinophilia and elevated serum creatinine phosphokinase (CPK) levels were observed beginning during the fifth week after departure. Sarcocystis nesbitti DNA was recovered from 1 muscle biopsy.

Conclusions. Clinicians evaluating travelers returning ill from Malaysia with myalgia, with or without fever, should consider AMS, noting the apparent biphasic aspect of the disease, the later onset of elevated CPK and eosinophilia, and

Clinical Infectious Diseases® 2014;59(10):1401–10

Published by Oxford University Press on behalf of the Infectious Diseases Society of America 2014. This work is written by (a) US Government employee(s) and is in the public domain in the US.

DOI: 10.1093/cid/ciu622

Received 21 April 2014; accepted 24 July 2014; electronically published 4 August 2014

^aMembers of the Tioman Island Sarcocystosis Investigation Team are listed in the Appendix

Correspondence: Douglas H. Esposito, MD, MPH, Division of Global Migration and Quarantine, Travelers' Health Branch, National Center for Emerging and Zoonotic Infectious Diseases, Centers for Disease Control and Prevention, 1600 Clifton Rd NE, MS E-03, Atlanta, GA 30333 (hgj4@cdc.gov).

the possibility for relapses. The exact source of infection among travelers to Tioman Island remains unclear but needs to be determined to prevent future illnesses.

Keywords. infectious disease outbreak; sarcocystosis; parasitic disease; Malaysia; travel.

On 25 October 2011, GeoSentinel, the surveillance program of the International Society of Travel Medicine (ISTM) and the US Centers for Disease Control and Prevention (CDC) [1], was notified of a cluster of ill German patients recently returned from Tioman Island, off the eastern coast of peninsular Malaysia (Figure 1) [2, 3]. These patients had an unusual clinical

presentation: All of them reported fever and significant muscle pain, had blood eosinophilia and elevated serum creatinine phosphokinase (CPK) levels, and tested seronegative for trichinellosis and toxoplasmosis. A muscle biopsy from one of these patients was diagnostic for acute muscular sarcocystosis (AMS), a rarely reported zoonotic infection. The GeoSentinel

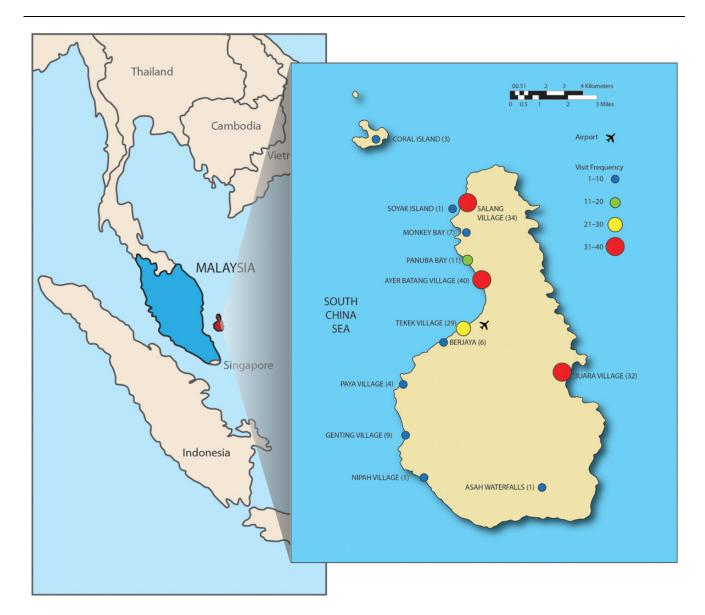

Figure 1. Tioman Island, Malaysia, and locations visited by 68 case patients with acute muscular sarcocystosis, 2011–2012. Marker color represents the frequency of visitation to each village or attraction for the 61 case patients with these data available; each patient may have visited multiple locations. Other locations visited but not mapped include "south of Tekek" (n = 4), "between Ayer Batang and Salang" (n = 3), "between Ayer Batang and Genting" (n = 1), "Tekek to Juara" (n = 1), "northwest of island" (n = 3), and a snorkeling trip circumnavigating the island by boat with multiple stops (n = 1). Tioman Island is not drawn to scale relative to the mainland.

(available at: http://www.istm.org/geosentinel and http://www.istm.org/eurotravnet) and TropNet (available at: http://www.tropnet.net) networks contacted their members and alerted relevant public health authorities to conduct additional case finding. Within days of the network alerts, additional patients were identified, prompting further investigation [2, 4].

Human muscular sarcocystosis is caused by an intracellular protozoan parasite of the genus Sarcocystis (available at: http://www.cdc.gov/dpdx/sarcocystosis/index.html). First described in 1843, approximately 130 species of Sarcocystis have been identified from a variety of wild and domestic mammals, birds, and reptiles [5]. These organisms have an obligatory 2-host life cycle, alternating between predator and prey (the definitive-intermediate hosts). Humans are the definitive host for Sarcocystis hominis and Sarcocystis suihominis, acquired by eating undercooked sarcocyst-containing beef or pork, respectively. Definitive host infection is limited to the intestine and may cause acute gastroenteritis, although most infections are probably asymptomatic [6]. Humans can also become the accidental dead-end intermediate host for an unknown number of other Sarcocystis species, presumably acquired by ingesting sporocyst-containing food or water contaminated with feces from infected carnivores. In the intermediate host, generations of reproduction occur in the vasculature, ultimately leading to the formation of characteristic cysts (sarcocysts) within myocytes of skeletal, cardiac, and, infrequently, smooth muscle.

Until recently, <100 cases of human muscular sarcocystosis were reported in the literature, particularly from Malaysia [7–9]. The majority of these cases were diagnosed incidentally in asymptomatic persons or in patients whose symptoms were not clearly related to their *Sarcocystis* infection. At most, 10 of these cases had symptomatic AMS [10–13]; an additional recent report describes an outbreak involving 89 patients with AMS acquired on Pangkor Island, off the west coast of peninsular Malaysia [14]. Effective treatment for this disease has not been determined.

The principal objectives of this investigation were to describe the clinical, laboratory, and epidemiologic characteristics of this outbreak of AMS. We also sought to identify possible sources of infection among the ill travelers, and to alert clinicians to consider AMS when evaluating ill returned travelers.

METHODS

Epidemiologic Investigation

GeoSentinel is a global provider-based, traveler-focused sentinel surveillance network established collaboratively by ISTM and the CDC [1]. The 57 GeoSentinel sites in 24 countries consist of travel and tropical medicine clinics that actively monitor travel-related morbidity. TropNet is a European travel and tropical medicine research and surveillance network [15]. Together,

these networks encompass >110 travel and tropical medicine sites and >225 participating affiliated sites worldwide.

After the first patients were reported, members of these networks were notified of the outbreak through e-mail alerts and other informal channels. In addition, the networks communicated to the larger infectious diseases community through ProMED Mail postings [16–19] and published outbreak alerts [2, 4]. Relevant global public health authorities were also notified. All were encouraged to report patients suspected of having AMS to GeoSentinel. Clinicians were asked to complete 2 structured questionnaires: one for demographic and clinical data and one for travel and exposures. They were also asked to document the date of onset for a list of symptoms that were based on our experience with the first reported patients, as well as a literature review. This outbreak investigation was determined to be public health response, and thus institutional review board review was not required. All patients gave informed consent.

We report only those patients meeting an intentionally specific outbreak case definition of probable or confirmed AMS. A probable case required travel to Tioman Island after 1 March 2011, with myositis, eosinophilia >500 cells/µL, and negative trichinellosis serology. Myositis required at least 1 of the following: a complaint of muscle pain and a CPK level >200 IU/L; muscle tenderness documented on physical examination; or histologic evidence of myositis in a muscle biopsy. Case confirmation required histologic observation of intramuscular cysts compatible with sarcocysts or the isolation of *Sarcocystis* species DNA from a muscle biopsy.

Laboratory Analysis

Diagnostic testing was at the discretion of the clinician but could include complete blood counts and differentials, serum biochemical testing, electrocardiography, echocardiography, imaging studies, and electromyography. Some patients were tested for specific diseases such as malaria, intestinal parasites, toxocariasis, filariasis, and dengue, chikungunya, and Epstein-Barr virus infection. Serum samples were requested, and testing at the CDC Parasitic Diseases Reference Laboratory for trichinellosis, toxoplasmosis, and strongyloidiasis was performed on available samples not previously tested as part of the initial clinical evaluation. Sera were also used by the CDC for developing a serological assay for human sarcocystosis using both whole digested merozoites and recombinant surface peptides of *Sarcocystis neurona*.

At the discretion of the clinician, some patients underwent muscle biopsy. All biopsies were examined histologically by a pathologist at the institution where collected. When possible, tissue blocks, frozen tissue, and extracted DNA cryoprecipitate were sent to the CDC Infectious Diseases Pathology Branch for additional examination, including histopathology, polymerase chain reaction (PCR) detection, and DNA sequencing analysis of *Sarcocystis* species 18S ribosomal RNA (rRNA) amplicons.

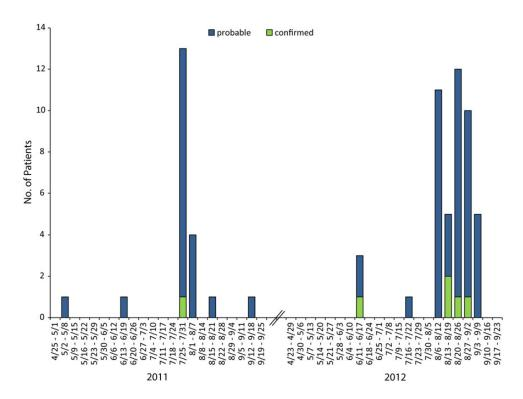

Figure 2. Date of departure from Tioman Island, Malaysia, by week, of 68 travelers with probable and confirmed acute muscular sarcocystosis, 2011–2012. The date of departure from Tioman Island reflects the last possible point of exposure of the traveler to the *Sarcocystis* species parasite. The earliest departure date was 1 May 2011, and the latest was 5 September 2012.

For histopathologic examination, 3-µm sections were cut from formalin-fixed, paraffin-embedded muscle biopsy specimens and stained with hematoxylin and eosin. For electron microscopy (EM), a paraffin section was embedded in Epon-Araldite epoxy resin, removed from the slide and glued to a blank EM block, sectioned and stained, and examined in an FEI Tecnai Spirit microscope. PCR amplification was performed with a primer pair designed to amplify a fragment of approximately 800 base pairs from the 18S rRNA gene of different species of *Sarcocystis* [20]. Amplicons were sequenced by using BigDye version 3.1 chemistry (Applied Biosystems), and sequence data were analyzed as previously described [21].

Statistical Analysis

Descriptive statistics were estimated using SAS software, version 9.2 (SAS Institute).

RESULTS

Epidemiologic Characteristics of Case Patients Demographic and Travel Characteristics

From October 2011 through April 2013, 99 ill persons who returned home after travel to Tioman Island were reported to GeoSentinel as having suspected AMS. Overall, 68 (69%)

patients met the case definition and were included in the analysis; 62 were probable and 6 were confirmed cases. The median age of these patients was 34 years (range, 4–72 years); 39 (57%) were female. Of the 31 who did not meet the case definition, 24 did not satisfy criteria for myositis and 5 did not have eosinophilia, trichinellosis testing, or both.

More than three-quarters of the case patients resided in either Germany (43%) or France (34%). Fourteen (21%) lived elsewhere in Europe (6 in the Netherlands, 3 in Switzerland, 2 each in Belgium and Spain, and 1 in Italy); the 2 non-Europeans resided in Canada and Singapore. Most traveled to Tioman Island during the European summer months (Figure 2); all were tourists. The median stay was 5 days (range, 3–16 days), with 49 (72%) of the travelers staying <7 days.

Exposures

Complete travel and exposure data were submitted from 61 (90%) case patients. Most lodging, eating, and recreational activities were concentrated on the northwest coast of Tioman Island; no single village or attraction was visited by >40 (68%, data missing for 2) case patients (Figure 1). All travelers reported eating at restaurants and lodging at resorts, hotels, huts, or bungalows; no single eating or lodging establishment was visited by >22 (36%, Table 1). All case patients visited a beach, and

Table 1. Exposures Reported by 61 of 68 Case Patients With Acute Muscular Sarcocystosis and With Data Available, Tioman Island, Malaysia, 2011–2012

Travel Exposures (n = 61)	Frequency	%
Transportation to island		
By ferry only	42	69
By air only	8	13
Both ferry and air	11	18
Activity exposures		
Ate at restaurants ^a	61	100
Stayed at resort, hotel, hut, or bungalow ^a	61	100
Visited a beach	61	100
Swam in the ocean	60	98
Swam in freshwater	12	20
Snorkeled	53	87
Scuba dived	18	30
Food/water exposures ^b		
Drank beverages with ice	60	98
Ate fresh vegetables or fruits	47	77
Brushed teeth with tap water	40	66
Animal exposures		
Cats seen in restaurant kitchens, dining rooms, beaches ^c	37	61
Touched or fed a cat or kitten	43	72
Touched or fed a monkey	8	14
Touched or fed a lizard	8	14
Touched or fed a dog or puppy	2	4
Touched or fed a snake or rodent	0	0

Missing values: Swam in fresh water (1), cats seen in restaurant kitchens, dining rooms, beaches (1), touched or fed a monkey (2), touched or fed a lizard (4), touched or fed a dog or puppy (4).

all but 1 (98%) reported swimming in the ocean. All but 1 patient reported consuming drinks with ice, and most ate fresh produce that might have been washed with unsafe water and/or brushed their teeth using tap water. Cats were frequently observed in tourist areas. Reptiles (including snakes and lizards) and monkeys were infrequently contacted.

Clinical and Laboratory Findings

Case patients first became ill a median of 11 days (range, 0–40 days) after departing from Tioman Island. The most frequent symptoms reported among the 68 case patients were myalgia (100%), fatigue (91%), fever (82%), headache (59%), and arthralgia (29%); other symptoms were less frequently reported (Figure 3). Patients were first evaluated by the reporting clinician at different points during the course of their illness;

physical examination data were collected only on that first visit, which was a median of 44 days (range, 12-79 days) after departing from the island. Twenty-nine of 55 (53%) case patients were febrile (temperature ≥38°C); 19 of these had a temperature ≥39°C. Muscle tenderness was present among 47 of 64 (73%) and was described as moderate or severe in 32 (68%). Thirty-eight of 64 (88%) had tenderness involving their extremities; 1 reported tenderness of the masseter muscle of the face and another of the tongue. Skin rash, lung findings, and lymphadenopathy were each found in ≤ 3 patients. One patient reported subcutaneous nodules on the chin and neck that resolved prior to presentation, and another had muscle fasciculations involving all 4 extremities. One patient had a thrombosis of the left sigmoidal and transverse sinuses followed by pulmonary emboli; no clotting abnormality was found, and a sarcocystosis-related vasculitis could not be ruled out. One patient was pregnant at the time of infection; she experienced no complications. No patient was known to have an underlying medical condition (such as immunosuppression) that would have been expected to have affected the infection. At least 7 case patients (10%) were hospitalized; none required intensive care.

Onset of the 5 most frequent symptoms appeared to cluster during 2 distinct periods: early during the second and late during the sixth week after departure (Figure 4A). No other symptom showed this pattern. To account for persons presenting at different times during the course of their illness, we also restricted the analysis to those who sought care after the fourth post-departure week; the biphasic symptom-onset pattern persisted. For 25 (37%) patients, the illness was described as phasic, intermittent, or waxing—waning in character, with periods of symptoms separated by a period of relative improvement.

Although few absolute eosinophil counts or serum CPK levels were performed during the first 4 postdeparture weeks, elevations in both were noted most frequently during the late period, after the fourth week postdeparture (Figure 4B and 4C). Of 10 case patients with a mildly elevated CPK-myocardial band (MB) fraction, 8 had a normal electrocardiogram (ECG), echocardiogram, or troponin, and none were thought to have cardiac pathology. One patient with a normal CPK-MB fraction, troponin, and ECG on presentation had an echocardiogram showing mild dilatation of right ventricular outflow and was thought clinically to have developed mild myocarditis. Eighteen (26%) case patients had positive Toxoplasma immunoglobulin G, but all those tested were immunoglobulin M negative (6 unknown). Strongyloides serology was positive in 4 (6%, 2 unknown). Attempts to develop and validate a serologic assay for human Sarcocystis species infection were unsuccessful due to inconsistent reactivity of sera from patients with confirmed sarcocystosis and cross-reactivity of sera from patients with known toxoplasmosis.

Patients were treated with a range of antiparasitic agents, including albendazole, as well as oral steroids. Some clinicians

 $^{^{\}mathrm{a}}$ No single eating or lodging establishment was visited by >22 (36%) of travelers.

^b A single patient lacked any of these potential exposures.

 $^{^{\}rm c}$ Unsolicited information spontaneously reported in the questionnaire narrative; similar mention was not made for any other animals, including reptiles and monkeys.

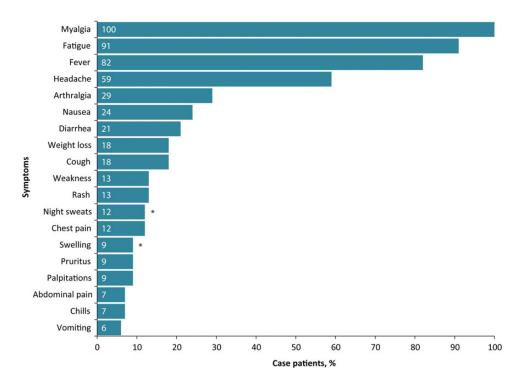

Figure 3. Symptoms among 68 patients with acute muscular sarcocystosis, Tioman Island, Malaysia, 2011–2012. Shown are the proportions of patients experiencing each symptom at any time during the course of their illness. Symptoms reported in <5% of the case patients are not shown and include throat pain* (3%), loss of appetite (3%), and stiff neck* (1%). *Unsolicited symptom spontaneously reported in the questionnaire narrative.

reported symptom improvement on oral steroids, although we could not determine whether improvement was due to the medication or the natural course of the illness. The patient with mild myocarditis was treated with oral steroids and improved, although causality could not be established.

Histopathology and Species Identification

Fifteen patients had a muscle biopsy performed a median of 60 days postdeparture (range, 39–92 days). All tissue samples were examined histologically by a pathologist where collected. The CDC received tissue from a total of 14 (93%) biopsied patients, as tissue blocks, extracted DNA cryoprecipitate, frozen tissue, and/or prepared slides. Photographs of representative histopathology were received from 8 patients, 1 from the patient from whom tissue was not available. In all samples and photographs examined, histopathology showed inflammation that was predominantly perivascular within the endomysium and perimysium with a wide range of severity, from rare foci of predominantly lymphohistiocytic inflammation to more frequent foci of mixed inflammation (Figure 5A). Sarcocysts were observed histologically in the muscle of only 6 patients (40%), despite intensive searches including examination of >60 sections from a single muscle biopsy sample in which a lone sarcocyst was observed by a pathologist at the point where collected. When present, intramyocytic sarcocysts were characterized by

single, large (up to 100 μ m in width and several hundred micrometers in length), thin-walled, septated cysts containing innumerable, crescent-shaped bradyzoites that were approximately $4 \times 8 \mu$ m (Figure 5B); no inflammation was observed immediately adjacent to any sarcocyst. By EM, large cysts were found embedded in skeletal muscle; they contained numerous, approximately 3.5 μ m bradyzoites (Figure 5C). The cyst wall demonstrated short, undulating type 1 protrusions (Figure 5D) [5].

Ten patients had PCR testing for *Sarcocystis* species DNA; 1 biopsy sample, also with sarcocysts visible on histopathology, was positive. The sequencing analysis of the amplified fragment showed 100% similarity with the 18S rRNA gene from *Sarcocystis nesbitti* (GenBank accession number HF544323).

DISCUSSION

We report 68 travelers with AMS acquired while vacationing on Tioman Island, Malaysia. The spectrum of AMS in humans is broad: from asymptomatic, which may characterize most infected patients [7–9], to severe and relapsing illness lasting years [11]. Comparable with other reports, the majority of the Tioman Island patients experienced muscle pain, fatigue, fever, and headache. In contrast, we did not find cough, rash, lymphadenopathy, swelling, facial tenderness, subcutaneous nodules,

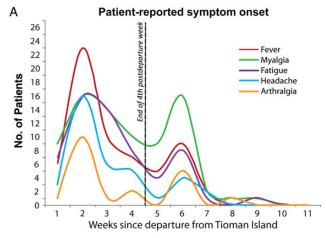

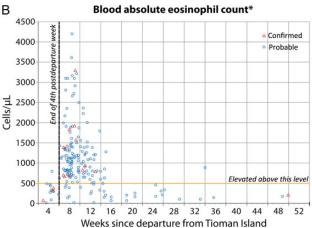

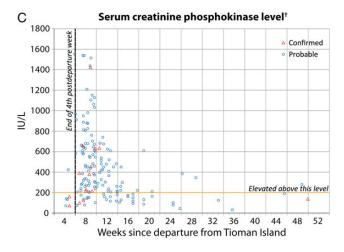

Figure 4. Timing of specific elements of acute muscular sarcocystosis. *A*, Onset of the 5 most frequently reported symptoms of acute muscular sarcocystosis relative to the number of weeks since departing from Tioman Island; onset clustered during the second (early) and the sixth (late) post-departure weeks. More than 1 onset date for at least 1 of these symptoms was reported by 15 patients (myalgia [n = 10], fever [n = 7], headache [n = 2], fatigue [n = 1]; none for arthralgia). For 25 (37%) patients, the illness was described as phasic, intermittent, or waxing—waning in character, with periods of symptoms separated by a period of relative improvement. *B* and *C*, All blood absolute eosinophil counts and serum creatinine phosphokinase (CPK) levels, respectively, for all patients relative to the number

or cardiac abnormalities to be prominent, although patients were not examined at standardized intervals [10–14].

Onset of symptoms occurred in 2 distinct phases: early (beginning within the second week postdeparture) and late (beginning within the sixth week postdeparture). As others have reported, more than one-third of our patients experienced waxing and waning of symptoms [11, 14]. We found that the late phase corresponded with a rise in the serum CPK level and blood eosinophil count, possibly reflecting the onset of an immune-mediated myositis. All 15 muscle biopsies showed histologic evidence of varying degrees of diffuse multifocal myositis; all were done on or after the 39th day after departure from the island, and none had evidence of inflammation immediately adjacent to any observed sarcocyst. As few CPK determinations and no biopsies were done within 5 weeks of departure from the island, earlier development of myositis cannot be ruled out. The lack of clinical suspicion, reflected by the paucity of serum CPK and biopsy data in the early weeks, however, suggests that this is unlikely.

The phasic nature of AMS in humans reported here is well characterized in animals with experimentally induced intermediate-host infections [5]. Signs and symptoms of disease in animals reflect the stages of development and the migratory trajectories of the parasite as it passes from the intestine via the vascular endothelium to its final destination within the myocyte. The exact time course, however, depends on the specific species of infecting *Sarcocystis* and the specific host species that is infected [5]. Given the patterns observed among the Tioman Island patients, we hypothesize that disease in humans parallels that seen in animals. More work is needed to characterize the pathophysiology of disease in humans infected by *Sarcocystis* species as the intermediate host.

Despite the presence of swimming beaches and lodging across the island, the ill travelers concentrated most of their activities on the northwest portion; however, no obvious source of infection could be identified through epidemiologic analyses, although nearly all case patients reported potential exposure to untreated water. Cats were ubiquitous and were frequently observed in tourist areas, with nearly three-quarters of the case patients reporting having either touched or fed a cat. Although long-tailed macaques [22] and numerous reptile species, including water monitors and a variety of snakes [23], inhabit Tioman Island, few patients reported contacts. Interestingly, an environmental evaluation on the island conducted by the Malaysia

Figure 4 continued. of weeks since departing Tioman Island. Each case patient may have had >1 of each laboratory determination. One absolute eosinophil count of 6200 cells/ μ L and 1 CPK level of 3900 U/L, each from a different patient, is not included in B and C, respectively. *Based on the case definition, >500 cells/ μ L is considered elevated. †Based on the case definition, >200 U/L is considered elevated.

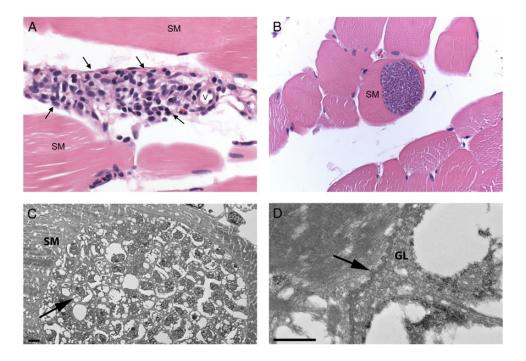

Figure 5. Histopathology and electron microscopy. *A*, Skeletal muscle (SM) with inflammation (arrows) adjacent to a small vessel (v). Inflammation composed of lymphocytes and macrophages with small numbers of plasma cells, eosinophils, and rarely neutrophils. Original magnification \times 400, hematoxylin and eosin staining. *B*, SM with intramyocytic sarcocyst. Note the absence of inflammation surrounding the sarcocyst-containing myocyte. Original magnification 400×, hematoxylin and eosin staining. *C*, Portion of a cyst within SM, containing abundant bradyzoites (arrow). *D*, Higher magnification of the cyst wall, showing short protrusions (arrow) and a fairly thin granular layer (GL). Bars = 2 μ m (*C*) and 500 nm (*D*). Abbreviations: GL, granular layer; SM, skeletal muscle; v, small vessel.

Ministry of Health (MMoH) in response to this outbreak isolated Escherichia coli from almost all, and parasites from several, sampled water sources, although no Sarcocystis species were recovered [24]. In addition, no Sarcocystis species sporocysts were observed in the animal feces that were sampled, including from cats. Although the MMoH isolated Toxoplasma gondii from sampled cats, none of the case patients identified during this outbreak had evidence of acute toxoplasmosis, as might be expected if cats were the source of this outbreak. Notably, the MMoH did not sample any local rodent, bird, or reptile species during their survey of the island, and their investigation was limited in scope and conducted during the monsoon season, at a time when no infections among travelers were being reported [22-25]. Travelers to Tioman Island should be advised to practice proper precautions, including avoiding contact with animals, eating and drinking safe food and water, and washing hands frequently.

We identified *S. nesbitti* from the formalin-fixed muscle tissue of a patient with acute myositis and multiple sarcocysts observed on microscopic examination of histologic sections. This finding corroborates recent data showing that *S. nesbitti* was recovered from the muscle of 2 of 89 acutely ill patients [14]. *Sarcocystis nesbitti* has been considered to be a potential cause

of human infections because it infects Southeast Asian species of nonhuman primates, including the long-tailed macaque, and because it resembles morphologically sarcocysts seen in humans [26–28]. Although the natural life cycle of this organism has not yet been definitively determined, evidence is mounting that *S. nesbitti* has a snake species as its natural definitive host [29–31]. An understanding of the natural life cycle of this zoonotic parasite would aid the development of preventive measures and messaging.

AMS among travelers is largely a clinical diagnosis that requires an understanding of symptoms and symptom progression and the geographic risk distribution of the disease. Early diagnosis is made difficult by the nonspecific nature of the early phase of the disease and the absence of a simple and accurate diagnostic test, such as serology. Diagnosis in the later phase may be easier because relatively few infectious diseases are characterized by clinical myositis and eosinophilia, the most notable exception being trichinellosis. In addition, the biphasic nature of the illness may offer a hint to the clinician. Currently, definitive diagnosis requires histologic observation of sarcocysts in or amplification of *Sarcocystis* species DNA by PCR from a muscle biopsy sample. However, we found that sarcocysts are likely distributed diffusely and difficult to find.

Although there is currently no treatment regimen that has been shown to be effective, anti-inflammatory agents may be helpful in the management of pain. The value of specific antiparasitic agents is an area for further exploration.

These data have several limitations. At the outset of this investigation, AMS in humans was not well characterized and relevant data may have gone unrecorded. Data were gathered retrospectively and at different stages of disease, potentially affecting the accuracy of patient recall. Many clinicians from a variety of countries and practice settings participated in data collection, which may have introduced variability in data consistency. Finally, our methods likely identified more severely affected patients. Our data may not reflect disease among all patients infected with *S. nesbitti*, some of whom may have been asymptomatic.

Our data largely corroborate previous descriptions of human sarcocystosis and offer important new details on this emerging disease. Foremost among these is the suggestion of a 2-phase clinical presentation, commencing about 2 and 6 weeks after infection. Unfortunately, the outbreak investigation did not lend itself to determining what proportion of those infected remain asymptomatic, assessing the various therapeutic measures, or determining the typical duration of illness. Clinicians who see posttravel illness should add AMS to their differential diagnosis of the ill patient returning from Malaysia with myalgia, with or without fever, noting the apparent biphasic aspect of the disease, the later onset of elevated CPK and eosinophilia, and the possibility for relapses. Although only 1 biopsy was positive by PCR, our work and the work of others suggest S. nesbitti as a cause of human AMS. Further studies should focus on confirming the natural life cycle of this organism to develop preventive recommendations, following patients along the full course of their illnesses, and studying treatment options. To prevent future illnesses among travelers to Tioman Island, the exact source of the outbreak needs to be determined and transmission interrupted.

Notes

Acknowledgments. We are grateful to the patients and families who gave generously and energetically of their time to contribute data to this report. We thank David O. Freedman, MD, for his many contributions early in this investigation; Alice M. Spivey, MSTCP, for her expertise and effort in creating Figures 1 and 4; Kira Harvey, MPH, for her contribution to data entry; and Emily W. Lankau, DVM, Epidemic Intelligence Service Officer, for her contribution to the design and planning and the early collection and analysis of the data.

Disclaimer. The findings and conclusions in this report are the findings and conclusions of the authors and do not necessarily represent the official position of the Centers for Disease Control and Prevention (CDC).

Financial support. This work was supported by the CDC. *Potential conflicts of interest.* All authors: No reported conflicts.

All authors have submitted the ICMJE Form for Disclosure of Potential Conflicts of Interest. Conflicts that the editors consider relevant to the content of the manuscript have been disclosed.

APPENDIX

Tioman Island Sarcocystosis Investigation Team. Members of the investigation team who contributed data and background information were Erwin Van Den Enden (deceased) and Marjan Van Esbroeck, Department of Clinical Sciences, Institute of Tropical Medicine, Antwerp, Belgium; Wayne Ghesquiere, Vancouver General Hospital and Vancouver Island Health Authority, Vancouver and Victoria, British Columbia, Canada; Duc Nguyen and Marie-Catherine Receveur, Travel Clinics and Division of Tropical Medicine-Clinical International Health, Department of Infectious and Tropical Medicine, University Hospital Center, Bordeaux, France; François Peyron, Institut de Parasitologie et de Mycologie Médicale, Hôpital de la Croix-Rousse, Lyon, France; Philippe Parola, University Hospital Institute for Infectious and Tropical Diseases, Aix-Marseille University and Assistance Publique Hôpitaux de Marseille, Marseille, France; Hélène Savini, Department of Tropical and Infectious Diseases, Laveran Military Teaching Hospital, Marseille, France; Eric Caumes, AP-HP, Infectious and Tropical Diseases Department, Groupe Hospitalier Pitié-Salpêtrière, Université Pierre et Marie Curie University, Paris, France; Alice Perignon, AP-HP, Infectious and Tropical Diseases Department, Groupe Hospitalier Pitié-Salpêtrière, Paris, France; Michel Develoux, Service de Maladies Infectieuses et Tropicales, APHP Hôpital Tenon, Université Pierre et Marie Curie, Paris, France; Christophe Rapp, Service de Pathologie Infectieuse et Tropicale, Hôpital d'Instruction des Armées Bégin, Saint-Mandé, France; Christian A. Keller, Bernhard Nocht Institute for Tropical Medicine, Hamburg, Germany; Martin Haditsch, Labor Hannover, Hannover, Germany; Wolfgang Güthoff and Ines Liebold, Klinik für Gastroenterologie und Infektiologie, Klinikum Ernst von Bergmann, Potsdam, Germany; Johannes Schäfer, Tropenklinik Paul-Lechler-Krankenhaus, Tübingen, Germany; Federico Gobbi, Centre for Tropical Diseases, Hospital Sacro Cuore-Don Calabria, Negrar, Verone, Italy; Willemijn Kortmann and Gitte van Twillert, Medisch Centrum Alkmaar, Alkmaar, The Netherlands; Abraham Goorhuis, Vanessa Harris, Michèle van Vugt, and Kees Stijnis, Centre of Tropical Medicine and Travel Medicine, Department of Infectious Diseases, Academic Medical Centre, University of Amsterdam, Amsterdam, The Netherlands; Eleonora Aronica, Department of (Neuro)Pathology, Academic Medical Center, University of Amsterdam, Amsterdam, The Netherlands; Lisette van Lieshout and Meta Roestenberg, Laboratory for Parasitology, Leiden University Medical Center, Leiden, The Netherlands; Jan van Wout, Bronovo Hospital, The Hague, The Netherlands; Timothy Barkham, Department of Laboratory Medicine, Tan Tock Seng Hospital, Singapore; Poh Lian Lim, Department of Infectious Diseases, Institute of Infectious Diseases and Epidemiology, Tan Tock Seng Hospital, Singapore; Lee Kong Chian School of Medicine, Singapore; Christoph Hatz, Swiss Tropical and Public Health Institute, Basel, Switzerland; Silvio D. Brugger and Hansjakob Furrer, Department of Infectious Diseases, Bern University Hospital, University of Bern, Bern, Switzerland; Fran ois Chappuis and Yann Michel, Division of International and Humanitarian Medicine, Geneva University Hospitals, Geneva, Switzerland; Sanya Choochumporn, Bangkok Hospital Medical Center, Thailand; Than Narkwiboonwong, Bangkok Samui Hospital, Ko Samui, Thailand; Matthew S. Dryden, Hampshire Hospitals Foundation Trust, Royal Hampshire County Hospital, Winchester, Hampshire, UK; Theresa Benedict, Sukwan Handali, and Patricia P. Wilkins, Division of Parasitic Diseases and Malaria, Center for Global Health, Centers for Disease Control and Prevention, Atlanta, Georgia; Wun-Ju Shieh and Sherif Zaki, Division of High-Consequence Pathogens and Pathology, National Center for Emerging and Zoonotic Infectious Diseases, Centers for Disease Control and Prevention, Atlanta, Georgia; Laura Kogelman, Division of Geographic Medicine and Infectious Diseases, Tufts Medical Center, Boston, Massachusetts; and Steven Hatch, Division of Infectious Disease and Immunology, University of Massachusetts Medical School, Worcester.

References

- Harvey K, Esposito DH, Han PV, et al. Surveillance for travel-related disease—GeoSentinel, United States, 1997–2011. MMWR Morb Mortal Wkly Rep 2013; 62:1–23.
- Esposito DH, Freedman DO, Neumayr A, Parola P. Ongoing outbreak of an acute muscular *Sarcocystosis*-like illness among travellers returning from Tioman Island, Malaysia, 2011–2012. Euro Surveill 2012; 17. pii:20310.
- Tappe D, Ernestus K, Rauthe S, et al. Initial patient cluster and first positive biopsy findings in an outbreak of acute muscular *Sarcocystis*-like infection in travelers returning from Tioman island, peninsular Malaysia, in 2011. J Clin Microbiol 2013; 51:725–6.
- Centers for Disease Control and Prevention. Notes from the field: acute muscular sarcocystosis among returning travelers—Tioman Island, Malaysia, 2011. MMWR Morb Mortal Wkly Rep 2012; 61:37.
- 5. Dubey JP, Speer CA, Fayer R. Sarcocystosis of animals and man. Boca Raton, FL: CRC Press, Inc, 1989.
- Fayer R. Sarcocystis spp. in human infections. Clin Microbiol Rev 2004; 17:894–902.
- 7. Beaver PC, Gadgil RK, Morera P. Sarcocystis in man: a review and report of five cases. Am J Trop Med Hyg 1979; 28:819–44.
- 8. Pathmanathan R, Kan SP. Three cases of human *Sarcocystis* infection with a review of human muscular sarcocystosis in Malaysia. Trop Geogr Med **1992**; 44:102–8.
- 9. Wong KT, Pathmanathan R. High prevalence of human muscle sarcocystosis in south-east Asia. Trans R Soc Trop Med Hyg **1992**; 86:631–2.
- Jeffrey HC. Sarcosporidiosis in man. Trans R Soc Trop Med Hyg 1974; 68:17–29.
- 11. Arness MK, Brown JD, Dubey JP, Neafie RC, Granstrom DE. An outbreak of acute eosinophilic myositis attributed to human sarcocystis parasitism. Am J Trop Med Hyg **1999**; 61:548–53.

- Van den Enden E, Praet M, Joos R, Van Gompel A, Gigasse P. Eosinophilic myositis resulting from sarcocystosis. J Trop Med Hyg 1995; 98:273-6.
- Mehrotra R, Bisht D, Singh PA, Gupta SC, Gupta RK. Diagnosis of human sarcocystis infection from biopsies of the skeletal muscle. Pathology 1996; 28:281–2.
- Abubakar S, Teoh BT, Sam SS, et al. Outbreak of human infection with *Sarcocystis nesbitti*, Malaysia, 2012. Emerg Infect Dis 2013; 19:1989–91.
- Bouchaud O, Mühlberger N, Parola P, et al. Therapy of uncomplicated falciparum malaria in Europe: MALTHER—a prospective observational multicentre study. Malar J 2012; 11:212.
- Freedman DO, Stich A, von Sonnenburg F. Sarcocystosis, human, Malaysia: Tioman Island. ProMed. 31 October 2011. Available at: http://www.promedmail.org. Archive no. 20111031.3240. Accessed 11 August 2014.
- Freedman DO, Caumes E. Sarcocystosis, human—Malaysia (02): Tioman Island. ProMed. 24 August 2012. Available at: http://www.promedmail.org. Archive no. 20120826.1262494. Accessed 11 August 2014.
- Visser LG. Sarcocystosis, human—Malaysia (03): new cases, travel related. ProMed. 21 October 2012. Available at: http://www.promedmail.org. Archive no. 20121021.1356457. Accessed 11 August 2014.
- Nguyen D, Receveur MC, Albert O, Malvy D. Sarcocystosis—Malaysia: (Tioman Island) travel related, 2012. ProMed. February 18 2013. Available at: http://www.promedmail.org. Archive no. 20130309.1578678. Accessed 11 August 2014.
- Oryan A, Sharifiyazdi H, Khordadmehr M, Larki S. Characterization of Sarcocystis fusiformis based on sequencing and PCR-RFLP in water buffalo (Bubalus bubalis) in Iran. Parasitol Res 2011; 109:563–1570.
- 21. de Almeida M, Steurer F, Koru O, Herwaldt B, Pieniazek NJ, da Silva AJ. PCR amplification and sequencing of a fragment of the rRNA internal transcribed spacer 2 (ITS 2) for simultaneous diagnostic characterization of 10 *Leishmania* spp. An alternative approach for the laboratory diagnosis of leishmaniasis. J Clin Microbiol 2011; 49:3143–9.
- Lim BL, Lim KKP, Yong HS. The terrestrial mammals of Pulau Tioman, peninsular Malaysia, with a catalog of specimens at the Raffles Museum, National University of Singapore. Raffles Bull Zool 1999; suppl 6: 101–23.
- Lim KKP, Lim LJ. The terrestrial herpetofauna of Pulau Tioman, peninsular Malaysia. Raffles Bull Zool 1999; suppl 6:131–55.
- Husna Maizura AM, Khebir V, Chong CK, Shah A, Hakim L. Surveillance for sarcocystosis in Tioman Island, Malaysia. Malaysian J Public Health Med 2012; 12:39–44.
- Sodhi NS. An annotated checklist of the birds of Pulau Tioman, peninsular Malaysia. Raffles Bull Zool 1999; suppl 6:125–30.
- Yang ZQ, Wei CG, Zen JS, et al. A taxonomic re-appraisal of Sarcocystis nesbitti (Protozoa: Sarcocystidae) from the monkey Macaca fascicularis in Yunnan, PR China. Parasitol Int 2005; 54:75–81.
- Kan SP, Prathap K, Dissanaike AS. Light and electron microstructure of a Sarcocystis sp. from the Malaysian long-tailed monkey, Macaca fascicularis. Am J Trop Med Hyg 1979; 28:634–42.
- 28. Wong KT, Pathmanathan R. Ultrastructure of the human skeletal muscle sarcocyst. J Parasitol 1994; 80:327–30.
- Tian M, Chen Y, Wu L, et al. Phylogenetic analysis of Sarcocystis nesbitti (Coccidia: Sarcocystidae) suggests a snake as its probable definitive host. Vet Parasitol 2012; 183:373–6.
- Lau YL, Chang PY, Tan CT, Fong MY, Mahmud R, Wong KT. Sarcocystis nesbitti infection in human skeletal muscle: possible transmission from snakes. Am J Trop Med Hyg 2014; 90:361–4.
- 31. Lau YL, Chang PY, Subramaniam V, et al. Genetic assemblage of *Sarcocystis* spp. in Malaysian snakes. Parasit Vectors **2013**; 6:257.