

eCommons@AKU

Department of Surgery

Department of Surgery

January 2007

# Solitary infantile myofibromatosis of the skull

Farah Naz Aga Khan University, farah.naz@aku.edu

Zafar Nazir Aga Khan University, zafar.nazir@aku.edu

Khalid Chishti

Nadeem Aslam

Salman Siddiqui

Follow this and additional works at: https://ecommons.aku.edu/pakistan\_fhs\_mc\_surg\_surg



Part of the <u>Surgery Commons</u>

#### Recommended Citation

Naz, F., Nazir, Z., Chishti, K., Aslam, N., Siddiqui, S. (2007). Solitary infantile myofibromatosis of the skull. Journal of College of Physicians and Surgeons Pakistan, 17(5), 297-298.

Available at: https://ecommons.aku.edu/pakistan\_fhs\_mc\_surg\_surg/671

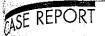

# OLITARY INFANTILE MYOFIBROMATOSIS OF THE SKULL

Naz, Zafar Nazir,\* Khalid Chishti,\*\* Nadeem Aslam and Salman Siddiqui

### ABSTRACT

This is the report of a 6 months old boy presenting with a firm, solitary mass on the temporal region, associated with lysis of local bone. Investigations lead to a diagnosis of infantile myofibromatosis (IM). Wide local excision was performed. At one year follow-up, no recurrence was noted.

KEY WORDS: Infantile myofibromatosis. Soft tissue tumors. Lesions.

#### MTRODUCTION

of described by Stout in 1954, infantile myofibromatosis is a offbroblastic lesion of infancy and childhood. It usually sents as a solitary or multicentric firm, nodular lesion volving the soft tissue, bone or viscera. Three classes of the sease are recognized and carry prognostic implications: tary myofibromatosis, multiple myofibromatosis without seral lesions and multiple myofibromatosis with visceral solvement. The generalized form of the disease is sociated with a high rate of early mortality, especially if seral structures are involved. These tumors are locally gressive and do not metastasize.

the solitary form is the most common, presenting as firm, screte nodules in the skin, bone, muscles, viscera and rarely a central nervous system. In the multicentric form, the imber of lesions may vary from 2-100. Some of these lesions may be highly vascular and resemble hemangiomas. In the meralized form, the most common locations are the lung, art, gastrointestinal tract and pancreas, and rarely the intral nervous system. Infants with generalized visceral sions have the worst prognosis. Death in these cases the occurs due to cardiopulmonary or gastrointestinal implications.

he natural history of infantile myofibromatosis is haracterized by a period of rapid growth, subsequent abilization and spontaneous regression, this is true specially for the solitary type. Radiologic evaluation of lantile myofibromatosis is important in determining the atent of the disease and in monitoring disease progression. Though there are reports of spontaneous regression of IM to rarity of the condition, biopsy is usually required a diagnostic purpose. The biopsy shows a characteristic myofibroblastic pattern with a specific immunositochemistry. Following is the report of infantile myofibromatosis involving the skull.

Startment of Pediatrics, Aga Khan University Hospital, Karachi. Startment of Pediatric Surgery, Aga Khan University Hospital, Karachi. Department of Neurosurgery, Aga Khan University Hospital, Karachi.

<sup>Mrespondence:</sup> Dr. Farah Naz, Instructor, Department of Pediatrics, Mr. Khan University Hospital, Karachi . E-mail: farah-qamar@aku.edu

eceived May 24, 2006; accepted March 7, 2007.

### Case report

A 6 month-old developmentally normal male infant was admitted with a 2 months history of a progressively enlarging swelling in right temporal region. There was no history of weight loss, trauma or swelling elsewhere. On examination, swelling was found just above the right ear in temporal region, measuring 2.5 cm x 2.5 cm. It was firm and non-tender. Rest of the examination was normal. Investigations revealed a normal complete blood count, electrolytes and coagulation profile. Urinary vinyl mandellic acid (VMA) level was also normal. X-ray of skull showed a soft tissue mass over the right temporal region and CT scan showed an expansile lytic lesion in the same region (Figure 1). No calcification was seen and brain parenchyma was normal. Ultrasound of the abdomen was within normal limits and bone scan showed no further lesion. Wide local excision was performed.

Histopathology revealed a lesion composed of interlacing fascicles of spindle cells with elongated nuclei. No significant nuclear polymorphism was appreciated. Scattered mitosis (2-3/hpf) was seen with no evidence of necrosis. Focal areas showed myxoid background. Immunohistochemical studies revealed that the tissue was positive for vimentin and was diagnosed as infantile myofibromatosis.

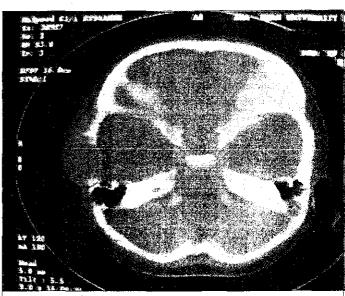

Figure 1: infantile myofibromatosis of the skull: the tumor mass is seen eroding the right temporal bone.

The child made a quick postoperative recovery and was well on 8 weeks follow-up with no recurrence at the excised site and no new nodule elsewhere. The one year follow-up was uneventful.

# DISCUSSION

Fibromatosis represents a spectrum of non-neoplastic spindle cell tumors that may be locally aggressive but do not metastasize. Infantile myofibromatosis (IM) is a rare mesenchymal tumor of infancy. To-date the etiology of IM is uncertain. All modes of inheritance, recessive, dominant and polygenic have been reported in literature. The clinical presentation depends on the site of occurrence of the lesion. The solitary ones are usually subcutaneous and present with a lump on the involved site. This type was found to be the most common in a series of 170 cases reported by Wiswell. Intracranial masses with extension into the skull bones and secondary brain compression have also been reported, defining them as locally aggressive tumors and a misdiagnosis of malignancy is frequently made with such a presentation.

The X-ray usually shows a well-circumscribed lytic lesion with sclerotic margins. On CT scan, the tumor may have a variable appearance, simulating an aggressive lesion. MRI may show isointense lesions which enhance markedly after contrast injection.<sup>2,7</sup> In the present case also, there was a single wellcircumscribed mass on the skull that appeared to be eroding the bone completely on CT scan; suggestive of an aggressive lesion and, therefore, a high index of suspicion is needed to differentiate it from more aggressive tumors like rhabdomyo sarcoma, histiocytosis and neuroblastoma.3 The characteristic histological features differentiate it from other more sinister lesions and might be necessary to reach a final diagnosis, as was the situation in our case. Fascicles of spindle shaped cells which have staining characteristics intermediate between myoblasts and fibroblasts with central areas that are less welldifferentiated and arranged in a hemangiopericytoma like pattern are focal in these tumors. Also the majority of these tumors show immunoreactivity for vimentin and smooth muscle desmin.8

Surgery is the mainstay of treatment, but spontaneous tumor regression has also been documented.<sup>2,3</sup> Hence surgical excision should be reserved for the confirmation of diagnosis or if vital structures are affected. Unfortunately, this is a rare tumor and diagnosis is mostly postoperative.

Multiple modalities other than surgery have been used like radiation and chemotherapy with varying success rates. In this regard, the hypothesis presented by Toren in 1997, that

masses appearing in the neonatal period with the histology of IM and with no life endangering features should be dealy conservatively, seems acceptable.9

Prognosis is excellent for solitary and multiple tumors without visceral involvement. Recurrence rate of 7-15% after regression or resection has been reported.<sup>2</sup> Clinical and histological features suggestive of recurrence are presentation at age greater than 5 years, extremity location of the disease, incomplete surgical resection, mitotic index of 5 or more/hpf and areas of necrosis and inflammation within the tumor.<sup>10</sup> Long-term follow-up is, therefore, required. The mortality rate from multicentric tumors with visceral involvement is upto 73%. IM should be kept in mind while dealing with newborns and infants presenting with solitary or multiple extraoxial subcutaneous nodules.

## REFERENCES

- Chapman PR, Judd CD, Felgenhaver JL, Gruber DP, Morin D. Infantile myofibromatosis of the posterior fossa. Am J Radiol 2005; 184:10-12.
- Lin CJ, Jung SM, Wu CT, Wang H. Infantile myofibromatosis presenting with scalp dermoid cyst. *Pediatr Neurol* 2005; 33:315-8.
- Wiswell TE, Davis J, Cunningham BE, Solenberger R, Thomas PJ. Infantile myofibromatosis: the most common fibrous tumor of infancy. J Pediatr Surg 1988; 23: 15-8.
- Sirichand P, Sachdev. Concurrent fibroadenoma of breast and fibromatosis of vulva and thigh. J Coll Physicians Surg Pak 2005; 15: 661-2.
- Arcangeli F, Calista D. Congenital myofibromatosis in two siblings. Eur J Dermatol 2006; 16: 181-3.
- Kaplan SS, Ojemann JG, Grange DK, Fuller C, Park TS. Intracranial infantile myofibromatosis with intraparenchymal involvement. *Pediatr Neurosurg* 2002; 36: 14-7.
- Koujak K, Ruiz RE, Hernandez RJ. Myofibromatosis: imaging characteristics. *Pediatr Radiol* 2005; 35: 374-80.
- Zelger BW, Calonje E, Sepp N, Fink FM, Zelger BG, Schmod KW. Monophasic cellular variant of infantile myofibromatosis: an unusual histopathologic patter in two siblings. Am J Dermatopathol 1995; 17: 131-8.
- Toren A, Perilman M, Polak Charcon S, Amigad I, Katz M, Kuint Y, et al. Congenital hemangiopericytoma/ infantile myofibromatosis: radical surgery versus a conservative wait and see approach. Pediatr Hematol Oncol 1997; 14: 387-93.
- Baerg J, Murphy JJ, Magee JF. Fibromatosis: clinical and pathological features suggestive of recurrence. J Pediatr Surg 1999; 34: 1112-4.

