

Maxillary peripheral keratocystic odontogenic tumor. A clinical case report

María del Carmen Vázquez-Romero ¹, María de los Angeles Serrera-Figallo ¹, Javier Alberdi-Navarro ², Javier Cabezas-Talavero ³, Manuel-María Romero-Ruiz ¹, Daniel Torres-Lagares ¹, Jose-Manuel Aguirre-Urizar ², Jose-Luis Gutiérrez-Pérez ¹

¹ Master's Degree in Oral Surgery - School of Dentistry - University of Seville

² Master's Degree in Oral Pathology - Department of Stomatology II UFI11/25 School of Medicine and Dentistry - University of the Basque Country/EHU

³ Private practice - Cáceres, Spain

Correspondence:

Oral Surgery Department

Faculty of Dentistry, Seville, Spain

C/ Avicena s/n. 41009. Seville, Spain

danieltl@us.es

Received: 19/08/2016

Accepted: 31/08/2016

Vázquez-Romero MC, Serrera-Figallo MA, Alberdi-Navarro J, Cabezas-Talavero J, Romero-Ruiz MM, Torres-Lagares D, Aguirre-Urizar JM, Gutiérrez-Pérez JL. Maxillary peripheral keratocystic odontogenic tumor. A clinical case report. J Clin Exp Dent. 2017;9(1):e167-71. <http://www.medicinaoral.com/odo/volumenes/v9i1/jcedv9i1p167.pdf>

Article Number: 53438 <http://www.medicinaoral.com/odo/indice.htm>
© Medicina Oral S. L. C.I.F. B 96689336 - eISSN: 1989-5488
eMail: jced@jced.es
Indexed in:
PubMed
PubMed Central® (PMC)
Scopus
DOI® System

Abstract

The keratocystic odontogenic tumor is a benign odontogenic cystic neoplasia characterized by its thin, squamous epithelium with superficial parakeratosis. It has the potential for infiltration and local aggressiveness and has a high rate of recurrence.

This neoplasia is predominantly found in males and people of white origin. The mandible is the most frequently involved site, in particular the third molar region, mandibular angle, and ramus. It has a mandible-maxilla ratio of 2:1. Only about twenty cases of peripheral keratocystic odontogenic tumors (PKCOT) have been reported in the international literature.

This study presents a case of PKCOT localized in the anterior region of the maxilla, on the vestibular side of the upper left lateral incisor and the upper left canine. The diagnosis and treatment procedures, as based on the literature, are also discussed.

Key words: Odontogenic cysts, odontogenic tumors, keratocyst, keratocystic odontogenic tumor.

Introduction

The keratocystic odontogenic tumor (KCOT) is a benign odontogenic cystic neoplasia characterized by its thin, squamous epithelium with superficial parakeratosis. It has the potential for infiltration and local aggressiveness and has a high rate of recurrence (1-3).

This neoplasia is predominantly found in males and people of white origin. It occurs mainly in the mandible, in particular the third molar region, mandibular angle, and ramus, with a mandible-maxilla ratio of 2:1.1. It can appear at any age; however, it is more frequent between the ages of 20 and 30. Its incidence rate ranges from 3

to 12% of odontogenic tumors (4). Similarly, this lesion can appear suddenly as a single clinical entity or as a complication of Gorlin-Goltz Syndrome (3).

Philipsen coined the term “odontogenic keratocystic” (OKC) for the first time in 1956 (4). The histopathologic criteria for diagnosis of OKC were first established by Pindborg *et al.* (5) in 1962, in which particular attention was paid to its parakeratinization. In 2005, the World Health Organization (WHO) reclassified the OKC as KCOT because of its clinical behavior and some genetic aspects (including local aggression, infiltrative growth, and a high rate of recurrence of up to 62.5%) (6).

Said tumor generally occurs intraosseously (1,7) and it is much less likely to grow extrasosseously, in less than 0.5% of the cases described (6). Dayan *et al.* (8) described the term peripheral odontogenic keratocyst (POKC) in 1988, and it was later renamed as peripheral keratocystic odontogenic tumor (PKCOT) (4). According to the literature, to date only 22 cases of PKCOT have been reported, with these being primarily observed on gum tissue (17 out of 22 cases (8-18)), although it can also occur in the oral mucosa (only three cases have been described in the literature (19,20)) and in the lateral facial deep region (two cases reported (21)), with an occurrence rate of 77%, 14%, and 9%, respectively. In some cases, the lesion is characterized by an extraosseous side and a slight bone tissue invasion, a perforation of the cortical bone found under the PKCOT in some cases. Other cases are strictly extraosseous, with normal oral mucosa covering the PKCOT.

This study presents a case of PKCOT localized in the anterior region of the maxilla on the upper left lateral incisor and the upper left canine. The diagnosis and treatment procedures, as well as the main clinicopathological aspects, are also discussed.

Case Report

A 32-year-old male presented a lump located in the anterior region of the left upper jaw. The patient had noticed

a clear growth and self-reported three months of evolution. The patient’s primary concern was not only the increasing gum size itself, but also its esthetic ramifications, as the growth became visible upon smiling.

The intraoral examination revealed a whitish lump with a soft surface located between the upper left lateral incisor and the upper left canine (22 and 23). On palpation, the lump was fluctuant and not painful (Fig. 1). Teeth 22 and 23 were vital. A cone beam computed tomography (CBCT) was performed, revealing a well-defined, unilocular radiolucent lump of 4 mm in diameter, which was causing erosion of the vestibular cortical area.

Clinical and radiological aspects led to a presumptive diagnosis of non-inflammatory odontogenic cyst causing cortical perforation in the maxilla, which was also consistent with a gingival cyst of adult and keratocyst odontogenic tumor.

A cystectomy was performed under local anesthesia without conducting a root canal treatment of adjacent teeth, and the obtained material was sent for histopathologic testing.

A full-thickness incision was made, preserving the papilla to avoid future gum recession (papilla-base incision), beginning on the mesial part of 22 and ending on the distal part of 23. This incision continues with a vertical incision on the distal area of 23, passing the deformity, and penetrating the mucogingival junction to have better visibility and access. A full-thickness flap was carefully elevated to avoid tearing the flap or the cyst capsule. Once localized, the cyst was removed via curettage of the bone tissue.

After removal, the cyst was placed in 10% formalin and was sent to a pathological anatomy lab for histologic diagnosis. Subsequently, the flap was repositioned using a 6/0 non-absorbable suture.

The patient was prescribed antibiotic treatment (one tablet of amoxicillin/clavulanic acid 875mg/125mg every 8 hours for 7 days), as well as nonsteroidal anti-inflammatory drugs (600mg of ibuprofen; one tablet every 8

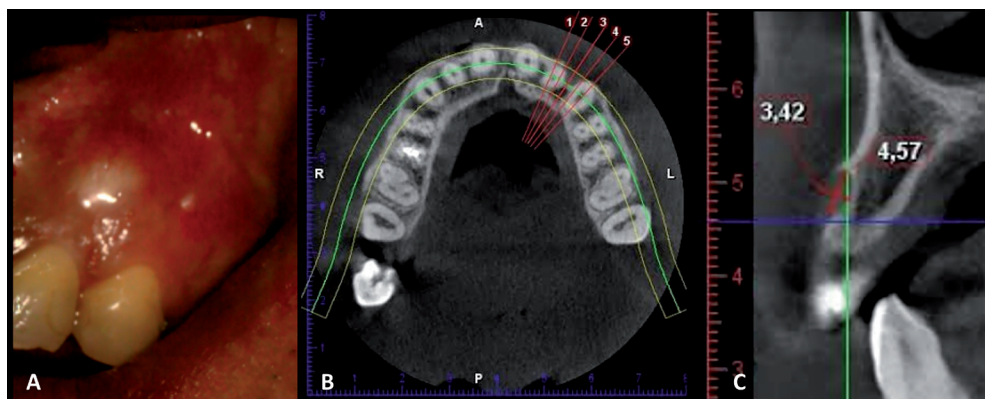

Fig. 1. A) Intraoral view of the lesion B) CBCT: axial section and C) CBCT: sagittal section: lesion location, intraosseous and extraosseous involvement.

hours for 3 to 5 days). The patient was told not to brush in areas near the incision for the first 24 hours, and to use mouthwash with 0.12% chlorhexidine twice a day for two weeks. In addition, the patient was prescribed a soft, cold diet to avoid heavy chewing for at least two or three days. The stitches were removed two weeks later.

The histopathological findings revealed a cystic lesion with a loose connective tissue wall, an inner lining of well-defined simple squamous epithelium (4-8 cells in thickness), basal cells arranged in a palisaded pattern with a superficial parakeratinized focally corrugated surface. The epithelium was focally detached from the connective tissue, and keratin was found inside the cystic lesion. The collected data established a peripheral keratocyst odontogenic tumor as the diagnosis (Fig. 2).

Periodic check-ups were carried out after one month, three months, six months and one year post-surgery, as well as a CBCT, which confirmed no signs of recurrence (Fig. 3). The patient was asked for their informed consent to publish their case, giving this consent.

and undulating. The histological examination was successful, as there was evidence of “keratin scales.” In the majority of cases, this is very difficult to achieve. The lesion in this study revealed the histological characteristics of a PKCOT, including parakeratinization (8-21).

In the systematic review carried out in PubMed using the keywords “peripheral,” “keratocystic,” “odontogenic,” and “tumor,” only 22 cases of PKCOT were found, seventeen of which were localized on the gum tissue (77%), three on the oral mucosa (14%), and two in the lateral facial deep region (9%) (Table 1).

Regarding the tumor’s location, the proportion of maxillary KCOT, with respect to those occurred in the mandible, is 1 to 2 or 1 to 3. The lesion is localized in the maxillary tuberosity in only 10% of cases, and with an even lower percentage in the canine area (21). PKCOT is most commonly found in the mandible, since there is a ratio of 12:7; there are 19 cases described in total, 12 of which occurred in the maxilla and 7 in the mandible (Table 1). Regarding the vestibular or lingual location, it is

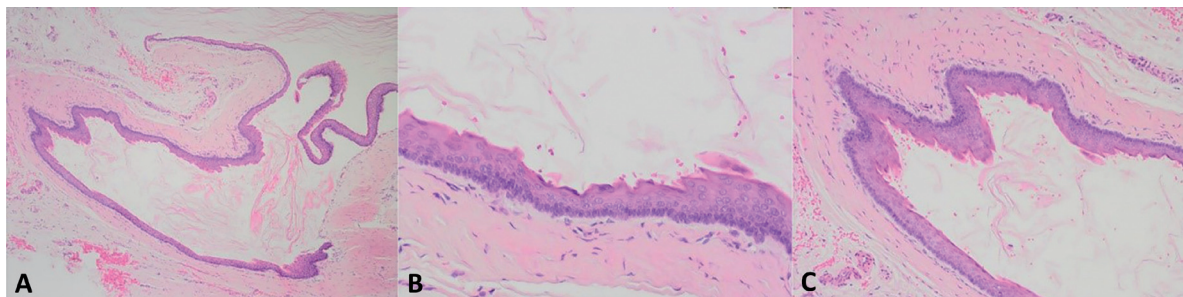

Fig. 2. A) Cystic lesion, inner epithelial lining partially detached and cystic lumen contains keratin (H&E 4x). B) Simple squamous epithelium 4-8 layers with basal cells arranged in palisaded pattern and superficial parakeratosis, focally corrugated. Capsule formed by connective tissue (H&E 20x). C) Simple squamous cystic epithelium with palisaded basal cells and superficial corrugated parakeratosis (H&E 10x).

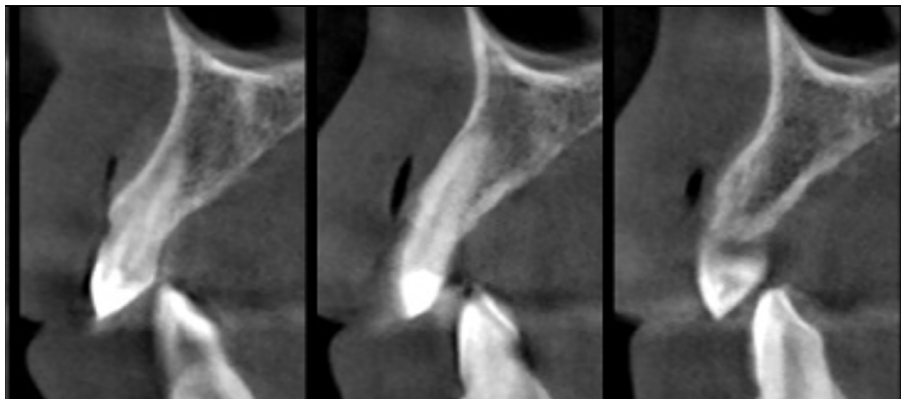

Fig. 3. CBCT: Sagittal sections after a year: the surgical area shows signs of bone healing.

Discussion

Regarding the case’s clinical presentation, the cyst was surrounded by a smooth contour similar to a gingival cyst of adult, while the contour of the peripheral keratocyst odontogenic tumor (PKCOT) is usually irregular

more often found in the vestibular region, as was the case for the patient in this study (21). Likewise, it is important to highlight the esthetic consequences involved (22).

In addition, the tumor’s specific characteristics must be emphasized. Even though it was of relatively small size

(approximately 4 mm), the tumor had perforated the vestibular cortical area. The size of PKCOTs can vary, but the most common dimensions are between 3 and 5 mm, and they are rarely larger, reaching even 3 to 4 cm (21). The link between these tumors and Gorlin-Goltz

syndrome has been described, in which case the size is more commonly between 3 and 5 mm (18).

Controversy exists over whether PKCOT is a locally destructive lesion with a high rate of recurrence like KCOT, or whether it is an indolent lesion more similar to gingi-

Table 1. Summary of reported cases of peripheral keratocyst odontogenic tumor (PKCOT) in the literature.

Author	Year	Cases	Age	Gender	Site	Bone affectation*	% affectación	Linked to syndrome
Stoeltinga <i>et al.</i> (9)	1975	1	-	-	Maxillary gingiva	-	-	No
Buchner and Hansen (19)	1979	2	-	-	Buccal mucosa	-	-	No
					Buccal mucosa	-	-	No
Dayan <i>et al.</i> (8)	1988	1	42	M	Left maxillary gingiva	Yes	18%	No
Chehade <i>et al.</i> (10)	1994	6	37	M	Right mandibular gingiva	No	0%	No
			66	F	Left maxillary gingiva	No	0%	No
			35	F	Mandibular gingiva	No	0%	No
			70	M	Left mandibular gingiva	No	0%	No
			57	F	Right maxillary gingiva	No	0%	No
			42	M	Right mandibular gingiva	Yes	35%	No
Fardal O <i>et al.</i> (11)	1994	1	41	F	Mandibular and maxillary gingiva	No	0%	No
Ide <i>et al.</i> (12,13)	2002	2	38	F	Left maxillary gingiva	No	0%	No
			46	F	Right maxillary gingiva	No	0%	No
Chi <i>et al.</i> (14)	2005	2	81	F	Left maxillary gingiva	Yes	10%	No
			64	F	Left maxillary gingiva	No	0%	No
Rhonda <i>et al.</i> (15)	2005	1	83	F	Left maxillary gingiva	Yes	40%	No
Faustino <i>et al.</i> (16)	2008	1	57	F	Left mandibular gingiva	Yes	15%	No
Vij <i>et al.</i> (17)	2011	1	56	M	Left maxillary gingiva	Yes	30%	No
Grobe <i>et al.</i> (20)	2012	1	52	M	Buccal mucosa	No	0%	No
Ling Zhu <i>et al.</i> (21)	2014	2	44	F	Deep left lateral facial region	Yes	25%	No
			69	M	Deep right lateral facial region	Yes	8%	No
Kei Sakamoto <i>et al.</i> (18)	2014	1	24	F	Mandibular gingiva	No	0%	Yes
Current case	2016	1	32	M	Left maxillary gingiva	Yes	35%	No

*Cortical bone collapse.

val cyst of adult (10-13). Ide *et al.* (12,13) affirmed that the PKCOT and the KCOT were not extraosseous and intraosseous variants within the same entity.

The question of whether or not the PKCOT is a counterpart of KCOT must be answered through exhaustive examination on a case-by-case basis. The PKCOT of the patient in this study seems to be a true expression of a KCOT in soft tissue (3,5,8).

In the cases linked to Gorlin-Goltz syndrome, PTCH1 mutations were identified, and the immunohistochemical results suggested that the KCOT and PKCOT lesions were caused by a genetic alteration in the patients' PTCH1-GLI gene (18). As all cases of Gorlin-Goltz syndrome initially have mutations in PTCH, it is logical that these lesions appear.

Currently, there is no consensus on KCOT treatment due to its high rate of recurrence. As the literature shows, treatment of this tumor can range from marsupialization to a resection in-bloc, from most conservative to most aggressive treatments, respectively (2,7,10).

PKCOT cannot be completely compared to KCOT, as the clinical and biological behavior is not necessarily the same for both. Therefore, choice of treatment will depend on the age of the patient, the location and size of the tumor, and whether it is a primary or recurrent tumor. These factors will justify the differences found in the scientific literature (6).

In the present clinical case, a complete exeresis of the lesion was conducted with posterior curettage and a slight bone drill, thus avoiding the possibility of any remains of the lesions remaining in the affected area. To date, the patient presents no signs and symptoms of recurrence after a year.

References

1. Eryilmaz T, Ozmen S, Findikcioglu K, Kandal S, Aral M. Odontogenic keratocyst: an unusual location and review of the literature. *Ann Plast Surg.* 2009;62:210-2.
2. Sekerci AE, Nazlim S, Etoz M, Deniz K, Yasa Y. Odontogenic tumors: A collaborative study of 218 cases diagnosed over 12 years and comprehensive review of the literature. *Med Oral Patol Oral Cir Bucal.* 2015;20:e34-44.
3. Arshad F. Syndromic odontogenic keratocyst: A case report and review of literature. *J In Soc Prev Community Dent.* 2016;6:84-8.
4. Madras J, Lapointe H. Keratocystic odontogenic tumour: reclassification of the odontogenic keratocyst from cyst to tumour. *J Can Dent Assoc.* 2008;74:165-165h.
5. Menon S. Keratocystic Odontogenic Tumours: Etiology, Pathogenesis and Treatment Revisited. *J Maxillofac Oral Surg.* 2015;14:541-7.
6. Sharif FN, Oliver R, Sweet C, Sharif MO. Interventions for the treatment of keratocystic odontogenic tumours. *Cochrane Database Syst Rev.* 2015;11:CD008464.
7. Sánchez-Burgos R, González-Martín-Moro J, Pérez-Fernández E, Burgueño-García M. Clinical, radiological and therapeutic features of keratocystic odontogenic tumours: a study over a decade. *J Clin Exp Dent.* 2014;6:e259-64.
8. Dayan D, Buchner A, Gorsky M, Harel-Raviv M. The peripheral odontogenic keratocyst. *Int J Oral Maxillofac Surg.* 1988;17:81-3.
9. Stoelinga PJ, Cohen MM Jr, Morgan AF. The origin of keratocysts in the basal cell nevus syndrome. *J Oral Surg.* 1975;33:659-63.

10. Chehade A, Daley TD, Wysocki GP, Miller AS. Peripheral odontogenic keratocyst. *Oral Surg Oral Med Oral Pathol.* 1994;77:494-7.
11. Fardal O, Johannessen AC. Rare case of keratin-producing multiple gingival cysts. *Oral Surg Oral Med Oral Pathol.* 1994;77:498-500.
12. Ide F, Shimoyama T, Horie N. Peripheral odontogenic keratocyst: a report of 2 cases. *J Periodontol.* 2002;73:1079-81.
13. Ide F, Mishima K, Saito I, Kusama K. Rare peripheral odontogenic tumors: report of 5 cases and comprehensive review of the literature. *Oral Surg Oral Med Oral Pathol Oral RadiolEndod.* 2008;106:e22-8.
14. Chi AC, Owings JR Jr, Muller S. Peripheral odontogenic keratocyst: report of two cases and review of the literature. *Oral Surg Oral Med Oral Pathol Oral RadiolEndod.* 2005;99:71-8.
15. Preston RD, Narayana N. Peripheral odontogenic keratocyst. *J Periodontol.* 2005;76:2312-5.
16. Faustino SE, Pereira MC, Rossetto AC, Oliveira DT. Recurrent peripheral odontogenic keratocyst: a case report. *Dentomaxillofac Radiol.* 2008;37:412-4.
17. Vij H, Vij R, Gupta V, Sen Gupta S. Odontogenic keratocyst: a peripheral variant. *Niger J Clin Pract.* 2011;14:504-7.
18. Sakamoto K, Morita K, Shimada Y, Omura K, Izumo T, Yamaguchi A. Peripheral odontogenic keratocyst associated with nevoid basal cell carcinoma syndrome: a case report. *Oral Surg Oral Med Oral Pathol Oral Radiol.* 2014;118:e19-23.
19. Buchner A, Hansen LS. The histomorphologic spectrum of the gingival cyst in the adult. *Oral Surg Oral Med Oral Pathol Oral Radiol Endod.* 1979; 48:532-9.
20. Grobe A, Hanken H, Blessmann M, Zustin J, Heiland M, Al-Dam A. An odontogenic keratocystic tumor in the buccal space: an unusual site of origin and a review of the literature. *In Vivo.* 2012;26:847-51.
21. Zhu L, Yang J, Zheng JW. Radiological and clinical features of peripheral keratocystic odontogenic tumor. *Int J Clin Exp Med.* 2014;7:300-6.
22. Villanueva-Vilchis MC, López-Ríos P, García IM, Gaitán-Cepeda LA. Impact of oral mucosa lesions on the quality of life related to oral health. An etiopathogenic study. *Med Oral Patol Oral Cir Bucal.* 2016;21:e178-84.

Conflict of Interest

The authors declare that they have no conflict of interest.