

Open

Neuroimaging findings in Mowat–Wilson syndrome: a study of 54 patients

Livia Garavelli, MD¹, Ivan Ivanovski, MD^{1,2}, Stefano Giuseppe Caraffi, PhD³, Daniela Santodirocco, MD¹, Marzia Pollazzon, MD¹, Duccio Maria Cordelli, MD⁴, Ebtesam Abdalla, MD, PhD^{5,6}, Patrizia Accorsi, MD⁷, Margaret P. Adam, MD, FACMG⁸, Chiara Baldo, PhD⁹, Allan Bayat, MD^{10,11}, Elga Belligni, MD¹², Federico Bonvicini, MD^{1,13}, Jeroen Breckpot, MD¹⁴, Bert Callewaert, MD, PhD¹⁵, Guido Cocchi, MD¹⁶, Goran Cuturilo, MD^{17,18}, Koenraad Devriendt, MD, PhD¹⁴, Mary Beth Dinulos, MD¹⁹, Olivera Djuric, MD, MSc¹, Roberta Epifanio, MD²⁰, Francesca Faravelli, MD, MSc²¹, Debora Formisano²², Lucio Giordano, MD⁷, Marina Grasso, PhD⁹, Sabine Grønberg, MD²³, Alessandro Iodice, MD²⁴, Lorenzo Iughetti, MD, PhD¹³, Didier Lacombe, MD^{25,26}, Massimo Maggi, MD²⁷, Baris Malbora, MD²⁸, Isabella Mammi, MD²⁹, Sebastien Moutton, MD^{25,30}, Rikke Møller, MD, PhD^{31,32}, Petra Muschke, MD³³, Manuela Napoli, MD²⁷, Chiara Pantaleoni, MD³⁴, Rosario Pascarella, MD²⁷, Alessandro Pellicciari, MD⁴, Maria Luisa Poch-Olive, MD³⁵, Federico Raviglione, MD³⁶, Francesca Rivieri, MD³⁷, Carmela Russo, MD²⁷, Salvatore Savasta, MD³⁸, Gioacchino Scarano, MD³⁹, Angelo Selicorni, MD^{40,41}, Margherita Silengo, MD¹², Giovanni Sorge, MD⁴², Luigi Tarani, MD⁴³, Luis Gonzaga Tone, MD⁴⁴, Annick Toutain, MD⁴⁵, Aurelien Trimouille, MD²⁵, Elvis Terzi Valera, MD⁴⁴, Samantha Schrier Vergano, MD^{46,47}, Nicoletta Zanotta, MD²⁰, Marcella Zollino, MD⁴⁸, William B Dobyns, MD^{49,50} and Alex R Paciorkowski, MD^{51–54}

Purpose: Mowat–Wilson syndrome (MWS) is a genetic disease characterized by distinctive facial features, moderate to severe intellectual disability, and congenital malformations, including Hirschsprung disease, genital and eye anomalies, and congenital heart defects, caused by haploinsufficiency of the *ZEB2* gene. To date, no characteristic pattern of brain dysmorphology in MWS has been defined.

Methods: Through brain magnetic resonance imaging (MRI) analysis, we delineated a neuroimaging phenotype in 54 MWS patients with a proven *ZEB2* defect, compared it with the features identified in a thorough review of published cases, and evaluated genotype–phenotype correlations.

Results: Ninety-six percent of patients had abnormal MRI results. The most common features were anomalies of corpus callosum (79.6% of cases), hippocampal abnormalities (77.8%), enlargement of cerebral

ventricles (68.5%), and white matter abnormalities (reduction of thickness 40.7%, localized signal alterations 22.2%). Other consistent findings were large basal ganglia, cortical, and cerebellar malformations. Most features were underrepresented in the literature. We also found *ZEB2* variations leading to synthesis of a defective protein to be favorable for psychomotor development and some epilepsy features but also associated with corpus callosum agenesis.

Conclusion: This study delineated the spectrum of brain anomalies in MWS and provided new insights into the role of *ZEB2* in neurodevelopment.

Genet Med advance online publication 10 November 2016

Key Words: agenesis of corpus callosum; brain MRI; genotype–phenotype correlation; Mowat–Wilson syndrome; *ZEB2*

INTRODUCTION

Mowat–Wilson syndrome (MWS; OMIM 235730) is caused by heterozygous deletions or loss-of-function variants of the *ZEB2* gene, which maps on region 2q22.3 (GRCh38 genomic coordinates 2:144,384,374–144,520,390). Clinical manifestations include large, deep-set eyes; hypertelorism; large medially flaring and sparse eyebrows; rounded nasal tip; prominent columella;

M-shaped upper lip; pointed triangular chin; uplifted, fleshy ear lobes with a central depression; and microcephaly. Additional features are moderate to severe intellectual disability, epilepsy, Hirschsprung disease, hypospadias in males, congenital heart disease, brain anomalies, and eye defects. The basic genomic defect is heterogeneous, including 2q21–q23 deletions encompassing *ZEB2* and additional contiguous genes or partial gene

affiliations appear on the last page

Submitted 27 May 2016; accepted 22 September 2016; advance online publication 10 November 2016. doi:10.1038/gim.2016.176

deletions in a minority of subjects and intragenic loss-of-function variants, such as frameshift, stop gain, and splice-site variants, in most. Missense variants rarely occur in association with a typical MWS phenotype. Since the first description by Mowat in 1998, and after the definition of the distinct MWS phenotype with or without Hirschsprung disease, more than 270 cases of a proven *ZEB2* haploinsufficiency have been reported so far.^{1–16}

ZEB2 (zinc finger E-box binding homeobox 2), also known as *ZFH1B* (zinc finger homeobox 1B) or *SIP1* (Smad-interacting protein 1),¹⁷ is a member of the *ZEB* family of zinc finger transcription factors, which are essential during normal embryonic development. *ZEB* family members induce epithelial to mesenchymal transition (EMT), a process that reorganizes epithelial cells to become migratory mesenchymal cells and is essential for developmental processes such as gastrulation, neural crest formation, heart morphogenesis, formation of the musculoskeletal system, and craniofacial structures^{18–21} (**Supplementary Figure S1** and **Supplementary Table S1** online). In human embryos, *ZEB2* was found to be homogeneously expressed throughout the central nervous system (CNS), from mesencephalon to spinal cord.¹⁹

Of note, a mouse model expressing a conditional mutation in the *Zeb2* gene in neural cell precursor cells clearly indicated a crucial role of *Zeb2* for proper neural crest cell development.²² Cranial neural crest cells differentiate into connective tissue and skeletal–muscular structures of the head, whereas vagal neural crest cells reach the gastrointestinal tract and the cardiovascular system. Therefore, nearly all MWS-associated clinical signs can be explained by a defect in the induction, migration, and differentiation of neural crest cells, thus fitting the description of a neurocristopathy.

Consistently, neurological involvement is a main feature of MWS in humans. Moderate to severe intellectual disability is present in all patients; epilepsy has a prevalence of 70–75% and has an age-dependent electroclinical pattern.^{8,14,23} Since the delineation of this disorder in 1998 by Mowat and Wilson, there has been an increasing appreciation of distinctive structural and functional neurologic anomalies in this condition. Previous studies point to several recurrent brain abnormalities in MWS. The most frequent are agenesis of corpus callosum (ACC) and corpus callosum hypoplasia (HCC), which account for 46% of the published cases.^{5,14,24} According to the definition by Edwards et al.,²⁵ we consider “ACC” to encompass both total absence (complete ACC) and absence of at least one, but not all, of the anatomically defined regions of the corpus callosum (partial ACC), which results in a shorter anterior–posterior length. Hypoplasia denotes a corpus callosum that is thinner than usual but has a normal anterior–posterior extent. However, in the majority of papers, the authors do not specify what they meant by the terms “partial ACC” and “hypoplasia of corpus callosum.” It is likely that some of the patients reported to have hypoplasia had partial ACC, or vice versa, and that therefore the frequency of this finding has been misrepresented.

Other reported brain anomalies are ventriculomegaly,¹¹ cortical atrophy,⁶ pachygyria and cerebellar hypoplasia,²⁶ and

poor hippocampal formation.^{3,7} Although apparently rare, these findings are more likely to be underrepresented because no extensive neuroimaging studies involving individuals with MWS have been conducted so far—not all published cases involved cranial imaging, and some clinical case reports failed to mention any magnetic resonance imaging (MRI) studies. In particular, no literature studies have taken into account the comparison of the neuroimaging data with direct examination of brain MRI in a wide population of MWS patients.

Here, we performed a systematic longitudinal evaluation of brain MRI studies involving 54 MWS patients with the aims of further characterizing the spectrum of brain abnormalities in this syndrome, investigating genotype–phenotype correlations, and gaining new insights into the role of *ZEB2* in human brain development.

MATERIALS AND METHODS

Cohort analysis

A cohort of 54 patients (23 males and 31 females) with molecularly confirmed *ZEB2* haploinsufficiency and available brain MRI data was assembled through the collaborative efforts of the contributing authors. Genetic and molecular studies are summarized in **Supplementary Table S2** online. All cases were sporadic except for two affected sisters (subjects 29 and 30).

Each patient underwent head MRI from 1 to 12 separate times, for a total of 74 neuroimaging studies (**Table 1**). Minimum requirements for MRI were (i) three-dimensional sagittal T1-weighted (T1-w) images with coronal, axial, and sagittal reconstructions; (ii) axial and coronal T2-weighted (T2-w) images; and (iii) axial fluid attenuation inversion recovery (FLAIR) images.

A direct and systematic longitudinal review of the complete MRI data from the original CD-ROMs of all 74 studies was performed by two multidisciplinary teams consisting of neuro-radiologists, pediatricians, pediatric neurologists, and medical geneticists. In addition to assessment for novel features, findings from a literature review were used as a checklist for evaluating the presence or absence of specific features reported in MWS (**Table 1** and **Supplementary Table S3** online).

Types of epileptic seizures and psychomotor development were assessed via both direct examination of the patients (neurological, electroencephalography, MRI) and evaluation of their medical records.

All procedures involving patients performed in this study were in accordance with the ethical standards of the institutional and/or national research committee and with the 1964 Helsinki Declaration and its later amendments or comparable ethical standards. Written informed consent was obtained.

Evaluation of neuroimaging findings in the literature

In our review of the literature, encompassing all the brain neuroimaging findings reported so far, we identified 109 cases of both brain MRI described and MWS confirmed by *ZEB2* gene analysis. For proper comparison with our cohort, we considered only the 56 cases for which it was clearly described that MRI

Table 1 Neuroimaging in the cohort and number of studies

Patent ID	Number of brain MRI examinations	Age at first brain MRI examination	Age at last brain MRI examination	Complete ACC	Partial ACC	HCC	Lateral ventricles enlargement	Ventricular temporal horn enlargement	Hippocampal abnormalities	Cortical malformations	Reduction of white matter thickness	Localized signal alterations of white matter	Posterior fossa malformations	Large basal ganglia	Other	Total
1	1	9y1m	9y1m	+												5/12
2	1	3m	3m			+										1/12
3	2	1y4m	2y								+					2/12
4	1	37y	37y						+						+	2/12
5	1	1y1m	1y1m								+					4/12
6	1	3y10m	3y10m					+			+					5/12
7	1	2y2m	2y2m					+			+					1/12
8	1	5y11m	5y11m					+			+					5/12
9	1	8y1m	8y1m	+				+			+					4/12
10	1	6m	6m	+				+			+					3/12
11	4	4y	13y7m								+					5/12
12	1	7y	7y	+				+			+					5/12
13	12	6y	15y9m					+			+					3/12
14	1	10d	10d												+	4/12
15	1	3y8m	6y8m		+						+					4/12
16	1	5y7m	5y7m					+								3/12
17	2	11m	3y					+								3/12
18	1	20m	1y8m		+			+								1/12
19	1	7m	7m					+								2/12
20	1	4y7m	4y7m													1/12
21	1	1m	1m													1/12
22	1	34y	34y													2/12
23	1	5y2m	5y2m	+							+					5/12
24	1	10m	10m													Normal
25	2	1m	9m	+							+					5/12
26	1	12y5m	12y5m					+								2/12
27	1	6y9m	6y9m								+					4/12
28	1	1y2m	1y2m		+											3/12
29	2	2y3m	13y1m					+			+					5/12
30	1	7y3m	7y3m	+				+			+					5/12
31	1	1y6m	1y6m								+					4/12
32	1	5y	5y					+			+					3/12
33	1	10y8m	10y8m		+						+					7/12
34	1	6y3m	6y3m								+				+	6/12
35	1	1y2m	1y2m								+					7/12
36	1	10y1m	10y1m	+							+					7/12
37	2	1y2m	3y1m								+					3/12
38	1	2y10m	2y10m								+					Normal
39	1	2m	2m		+											4/12
40	1	12y10m	12y10m		+											5/12
41	1	3y6m	3y6m								+					3/12
42	1	10m	10m								+					5/12
43	1	6y	6y								+					4/12
44	1	2y8m	2y8m								+					4/12
45	1	1y	1y								+					6/12
46	1	1y	1y								+					1/12
47	1	12y5m	12y5m		+						+					5/12
48	1	7y	7y								+					5/12
49	2	14y	18y								+					1/12
50	1	10m	10m								+					5/12
51	1	2m	2m								+					3/12
52	1	2y	2y		+						+					3/12
53	1	5y6m	5y6m								+				+	3/12
54	1	2y6m	2y6m								+				+	2/12
				14/54	9/54	20/54	21/54	32/54	42/54	4/54	22/54	12/54	6/54	3/54	6/54	

ACC, agenesis of corpus callosum; HCC, corpus callosum hypoplasia; m, months; MRI, magnetic resonance imaging; y, years.

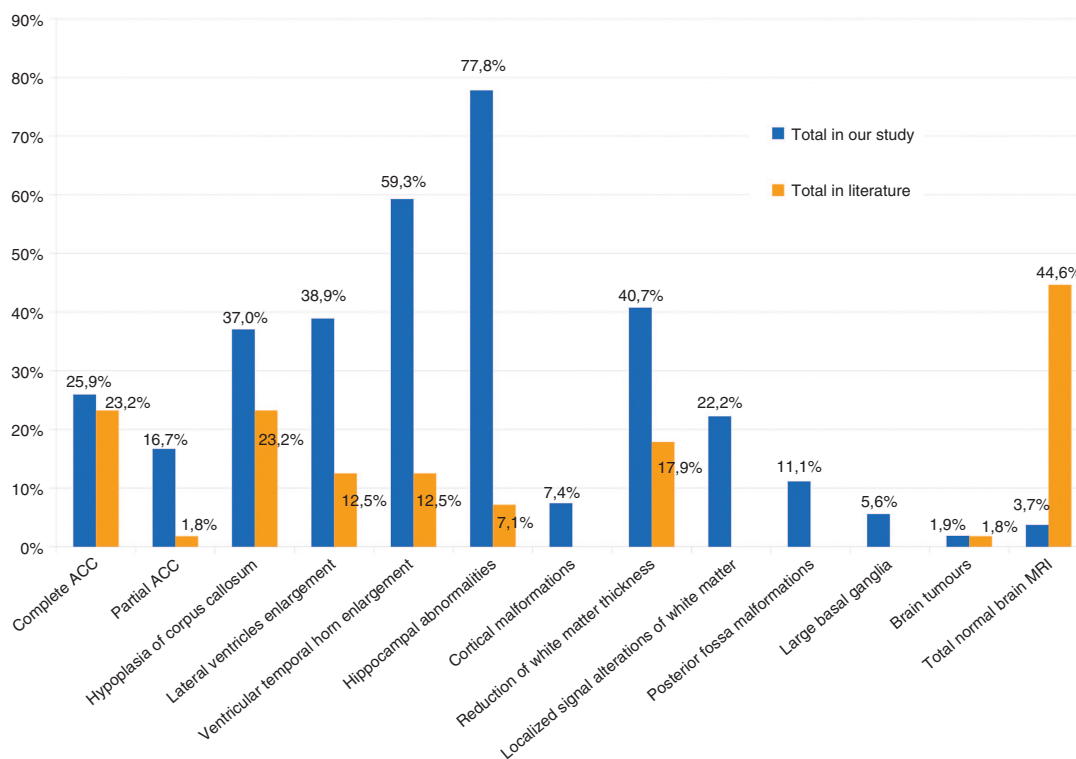

Figure 1 Brain magnetic resonance imaging findings in the cohort and in the literature.

had been evaluated completely and in detail (**Supplementary Table S3** online).

Statistical analysis

Characteristics of patients' neuroimaging findings, epilepsy, and psychomotor development were analyzed by means of descriptive statistics. Differences in the listed categorical characteristics between patients with predicted synthesis or absence of the variant protein were assessed using the Fisher exact test with $P < 0.05$ as the level of significance.

RESULTS

Neuroimaging features

In our cohort, only 2 of 54 patients (3.7%) had normal neuroimaging findings, whereas 25 of 56 (44.6%) in the literature had normal MRI findings (**Figures 1** and **2**, and **Supplementary Figure S2** online); 83.3% of our patients had from 2 to 7 abnormalities, with an average of 3.54.

A distinctive feature observed in more than half of the patients was a commissural defect. Corpus callosum abnormalities were documented for most patients and consisted of complete ACC, partial ACC (localized in the caudal or in the rostral third), or hypoplasia with thin corpus callosum.

We made a comparison between the corpus callosum abnormalities in our study and the 56 in the literature that had both MRI described in detail and MWS confirmed by *ZEB2* gene analysis.

In our series, 14 patients (25.9%) had complete agenesis of corpus callosum compared with 23.2% of the literature. In our

group, partial agenesis of corpus callosum was observed in nine patients (16.67%) compared with 1.8% of the literature. In the majority of the cases the agenesis was typical, with frontal residue, splenium absence, and preservation of the genu.

MRI showed hypoplasia of the corpus callosum with thin corpus callosum in 20 patients (37.04%), whereas it was found in 23.2% of those in the literature.

White matter abnormalities were commonly observed findings, including reduction of thickness, which was widespread in the whole brain or more evident in one or more lobes. Reduction of white matter thickness was present in 22 patients (40.7%) compared with 17.9% in the literature. Localized signal alterations of white matter were present in 22.2% of our cases (12 patients); comparison with data in the literature was not possible because insufficient information was available.

Concurrently, ventriculomegaly was present, with widening of the temporal or occipital horns. Lateral ventricle enlargement was evident in 38.9% of our cases (21 patients) compared with 12.5% in the literature, and ventricular temporal horn enlargement was detected in 59.26% of our series (32 patients) compared with 12.5% in the literature.

Bilateral hippocampal abnormalities were noted in more than half of our population (42 patients, 77.8%) with morphological or positional anomalies, whereas in the literature these abnormalities were noted in only 7.1% of cases. Large basal ganglia, a rare anomaly not previously reported in MWS, was observed in 3 patients (5.6%).

Other findings included two cases of hypoplastic cerebellum and one case each of polymicrogyria,²⁷ periventricular

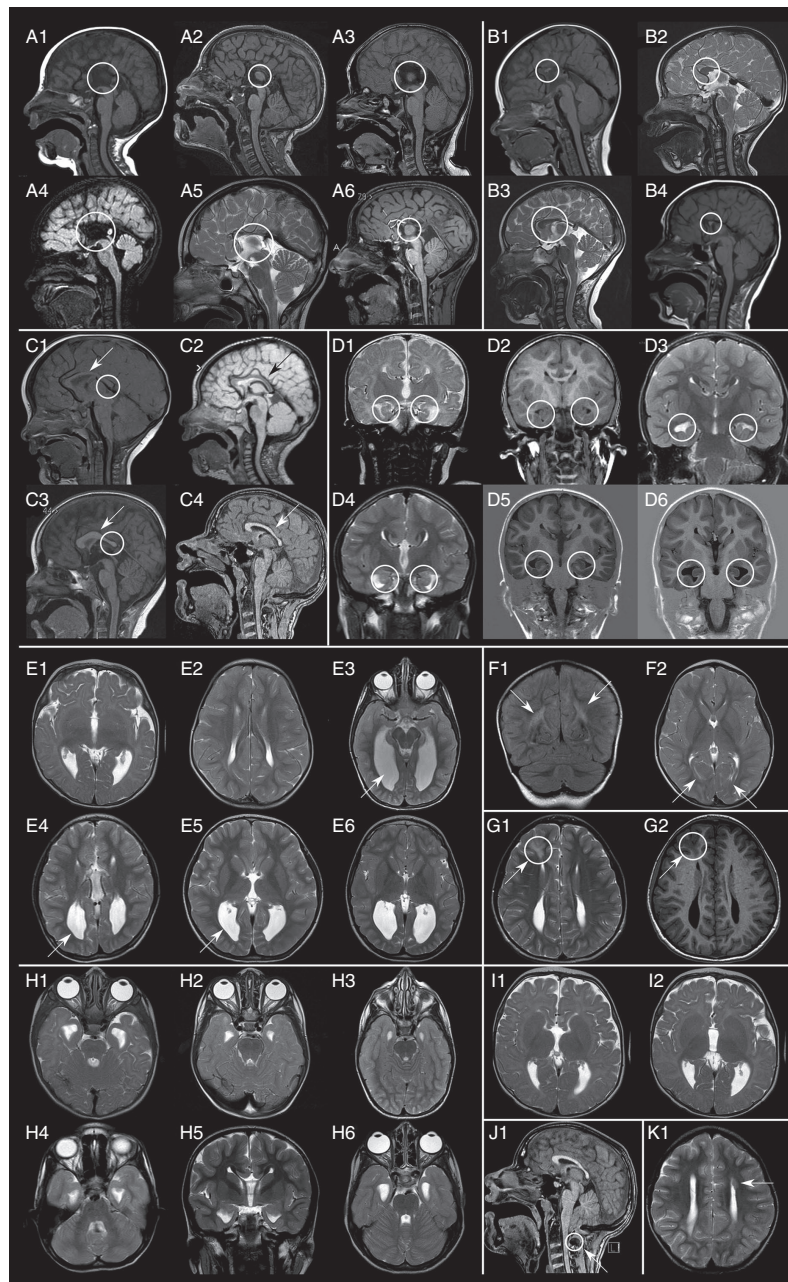

Figure 2 Brain magnetic resonance imaging findings in the cohort. (a) Complete agenesis of corpus callosum; (b) partial agenesis of corpus callosum; (c) hypoplasia of corpus callosum; (d) hippocampal abnormalities; (e) lateral ventricle enlargement and reduction of white matter thickness; (f) localized signal alteration of white matter; (g) cortical dysplasia; (h) ventricular temporal horn enlargement; (i) large basal ganglia; (j) posterior fossa findings; and (k) periventricular nodular heterotopia.

heterotopia, focal cortical dysplasia, Chiari type 1 malformation, absent cerebellar vermis, small cerebellar vermis, and macrocerebellum. We also examined one case of CNS tumor, which had already been reported previously.²⁸

Genotype–phenotype correlations with MRI findings

The types of mutation in our cohort included large deletions (in eight patients: $n = 8$), small deletions/insertions/indels with frameshift ($n = 21$), and nonsense mutations ($n = 25$). According to protein synthesis prediction (taking into account

the position of premature stop codons and possible mRNA degradation²⁹), all of these variants can be stratified into three major groups: (A) complete deletion of a *ZEB2* allele ($n = 7$), (B) mutations predicted to lead to absence of the protein product ($n = 40$), and (C) mutations predicted to lead to synthesis of a defective protein ($n = 7$).

To allow statistical analysis, we also considered individuals with *ZEB2* whole-allele deletion, patients with other variants that lead to absence of the protein in a single group (A+B; $n = 47$), and patients with predicted synthesis of a defective protein

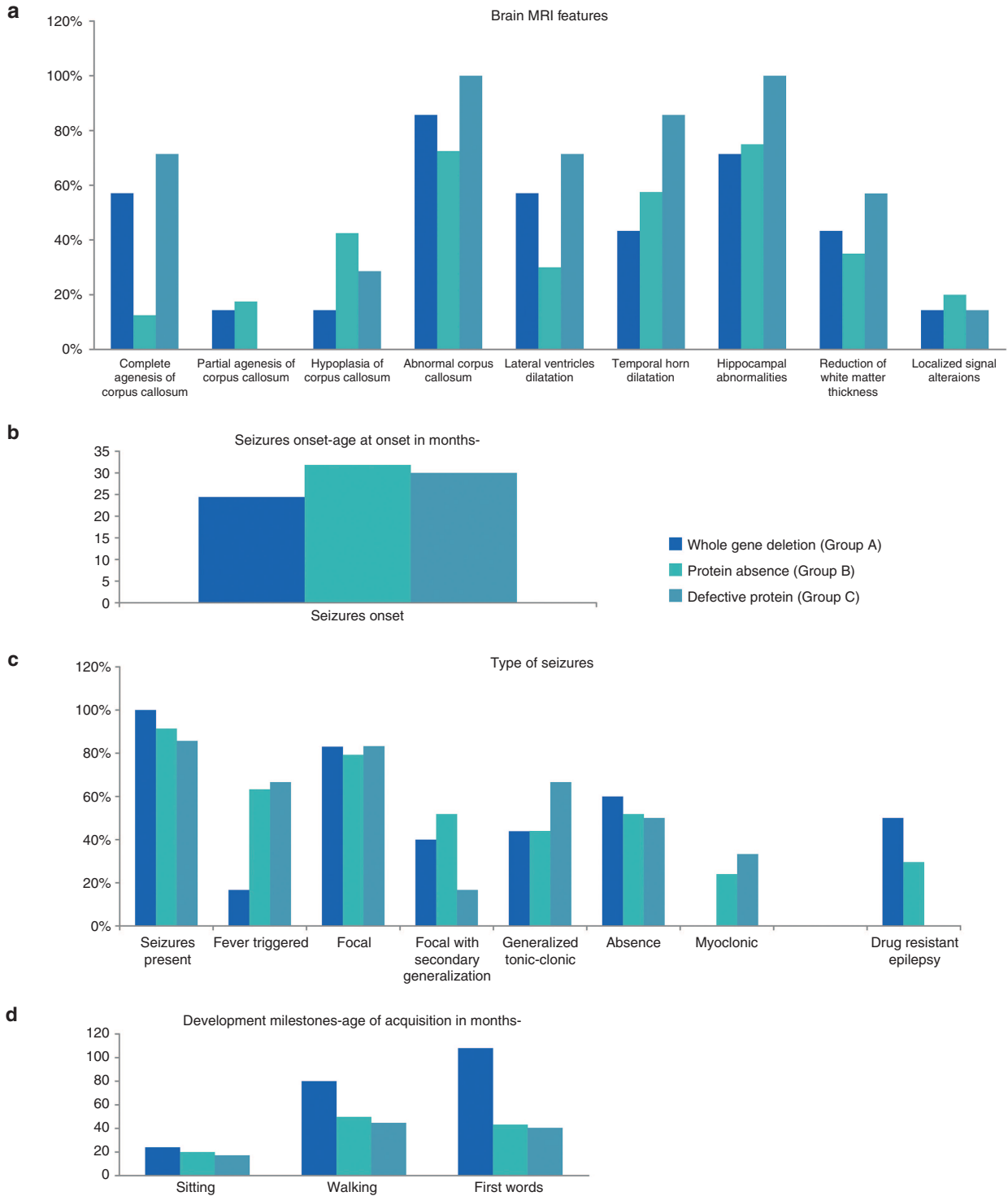

Figure 3 Genotype–phenotype correlation. (a) Brain magnetic resonance imaging features; (b) seizure onset; (c) types of seizures and resistance to therapy; and (d) developmental milestones.

in another group (C; $n = 7$). Based on these categories, we delineated a genotype–phenotype correlation for the neurological features found in our patients (Figure 3).

Overall, anomalies of the corpus callosum were very frequent in all groups: 87.5% ($n = 6/7$) in group A, 72.5% ($n =$

29/40) in group B, and 100% ($n = 7/7$) in group C (Figure 3a). However, some heterogeneity emerged by observing specific defects: complete ACC was most frequent in group C (71.4%, $n = 6/7$), whereas it was rare in group B (12.5%, $n = 5/40$) and fairly common in group A (57.1%, $n = 4/7$). When considering

all variants leading to predicted protein absence, we found a statistically significant difference in the occurrence of complete ACC (19.14% in group A+B vs. 71.4% in group C; $P = 0.0095$).

Hippocampal abnormalities were present in at least 71.4% individuals in each group, with a frequency of 100% in group C (Figure 3a).

Genotype–phenotype correlations with epilepsy

Epilepsy is one of the main features of MWS. In our cohort, 91.8% of the patients ($n = 45/49$) had seizures, with a mean onset at 29.7 months.

The earliest onset was at age 3 months in a patient from group A; the latest onset was in a patient at age 10 years. Patients in group A generally had an earlier onset, with a mean of 24.4 months, whereas patients in groups B and C had average onsets at 32 and 30 months, respectively (Figure 3b). Four patients in our cohort—all in group B—have not manifested seizures to date: two of them are younger than 2 years, one is 4 years old, and the oldest is 11.5 years old.

Fever-triggered seizures occurred in 55.8% of patients ($n = 24/43$), with the highest frequency in group C (66.6%, $n = 4/6$) and the lowest in group A (16.67%, $n = 1/6$).

Focal, absence, and generalized tonic clonic seizures were equally represented in all three groups (79.3–83.3, 50–60, and 43.85–60% respectively).

Focal seizures with secondary generalization were more frequent in group B (51.8%, $n = 14/27$); in groups A and C they occurred in 40% ($n = 2/5$) and 16.67% ($n = 1/6$) of cases, respectively. None of the patients with complete deletion of a *ZEB2* allele presented with myoclonic seizures, whereas in group B and group C the frequencies were 24 and 33.3%, respectively. None of the patients in group C had resistance to antiepileptic drugs, whereas in groups A and B epilepsy was resistant in 50% ($n = 3/6$) and 29.6% ($n = 8/27$) of cases, respectively (Figure 3c).

Genotype–phenotype correlations with psychomotor development

All patients with typical MWS display psychomotor developmental delay, evaluated on the basis of sitting age, walking age, and age of first words. Based on our results, patients with predicted synthesis of a defective protein (group C) have the least severe delay of all three groups.

Considering only the cases for which we have valid data, mean ages of sitting without support were 17.14 months in group C ($n = 7/7$), 19.98 in group B ($n = 26/40$), and 24 in group A ($n = 4/7$). Mean ages of autonomous walking were 44.67, 49.78, and 80 months in groups C, B, and A, respectively. Speech was the most severely affected feature for all patients with MWS. In our cohort, the mean age of first words was 40.5 months in group C, 43.2 months in group B, and undetermined in group A (the exact onset of speech was available only for one 9-year-old patient). At least 60% of the patients with complete deletion of *ZEB2* had complete absence of speech (Figure 3d); the rest of the patients were capable of saying a few words (fewer than five).

DISCUSSION

MWS could be conceived as an *in vivo* model of the consequences of *ZEB2* haploinsufficiency on human neurodevelopment, and neuroimaging is an important tool for highlighting its effects on the macrostructural anatomy of the CNS. To our knowledge, this study is the first attempt to carefully examine the neuroradiological characteristics of MWS in a large cohort of patients and in light of recent advances concerning the role of *ZEB2* in neuroembryology.

Through systematic brain MRI analysis, we delineated a neuroradiological phenotype of MWS, characterized by a high frequency of complete or partial ACC, hypoplasia of corpus callosum (thin corpus callosum), hippocampal abnormalities (particularly malrotation), reduction of white matter thickness, and anomalies in the cerebral ventricles such as dilatation and temporal horn enlargement. Less common but relevant findings were large basal ganglia, polymicrogyria, nodular periventricular heterotopia, cortical dysplasia, cerebellar hypoplasia, Chiari type 1 malformation, and localized signal alteration of white matter (Figures 1 and 2, and Table 1).

Previous studies showed a stable rate of 46% of corpus callosum anomalies (ACC) across different populations.^{5,14,24} Our study highlights that commissural defects are present, at least partially, in a much greater proportion of cases. In addition to complete ACC, several grades of partial ACC and HCC are often displayed, and the other commissures can also be altered in patients with MWS. In particular, partial ACC was almost 10 times more frequent than in previously reported cases.

Other structural brain abnormalities were very common in our cohort, with most patients displaying more than one relevant feature, but were rarely reported in previously published works. In particular, hippocampal anomalies and enlargement of ventricles were, respectively, 10 and 6 times more common in our cohort. Some other features, such as localized signal alterations of the white matter and large basal ganglia, have not been previously described for MWS. Our results suggest that all these may be underrecognized findings.

Alterations of the corpus callosum in MWS are consistent with a mouse model described by Srivatsa *et al.*,³⁰ which indicated that *Zeb2* is essential for the formation of intracortical, intercortical, and corticosubcortical connections in the murine forebrain: *Zeb2*-deficient neocortical neurons fail to form the corpus callosum, anterior commissure, and corticospinal tract.

In another mouse model, Weng *et al.*³¹ demonstrated that *Zeb2* acts as a master regulator for myelination in the CNS, connecting extracellular signaling pathways to intracellular transcriptional programs and promoting the transition from immature to mature myelinating oligodendrocytes. This would explain the reduction in thickness or signaling alterations of the white matter consistently observed in 40.7 and 22.2% of our patients, respectively.

Hippocampal morphological and/or positional abnormalities were found in more than half of our population. This could be the consequence of the commissural defects,

but direct involvement of *ZEB2* cannot be excluded. In fact, Miquelajauregui highlighted the role of *Zeb2* in the development of the hippocampus, as its inactivation causes death of differentiating cells and decreased proliferation in the region of the prospective hippocampus in mutant mice.³² Analysis by Nishizaki confirmed its expression in the pyramidal hippocampal neurons.³³

Two patients showed cerebellar hypoplasia, which has been reported.²⁶ We speculate a possible role of *ZEB2* in this malformation because Nishizaki demonstrated the expression of *Zeb2* in Bergmann cells in the cerebellum of mice.³³

Furthermore, brain anatomy does not seem to discriminate the cognitive outcome among the analyzed patients, who show a marked, global impairment.

Genotype–phenotype correlations

One aim of this study was to delineate a genotype–phenotype correlation for the neurological features of MWS. More than 100 different variations have been described in the literature in patients with clinically typical MWS. They almost always consist of whole-gene deletions or intragenic truncating mutations (nonsense or frameshift) of *ZEB2*, suggesting that haploinsufficiency is the basis of MWS pathology. No obvious genotype–phenotype correlation has been identified to date,¹² but atypical phenotypes have been reported in association with missense or specific splice-site mutations in the *ZEB2* gene, indicating that some sort of genotype–phenotype correlation in MWS probably exists.^{34,35}

In the absence of a detailed functional characterization of each *ZEB2* variant, we compared our neurological findings (brain MRI features, EEG and epilepsy features, psychomotor developmental milestones) with those for three broad genotypic categories determined by the predicted effect of the genomic variation on protein synthesis.

Because some literature reports suggest a more severe phenotype in association with large locus deletions, we separated those cases into a group separate from predicted protein absence due to intragenic mutations.

In addition, a few reported variants are expected—or, in rare cases, have been proven—to affect the protein product in other ways: missense mutations leading to defective repressor activity or protein processing or splice-site mutations eliminating specific functional domains or favoring a documented alternative splicing.^{8,12,34–36} However, their numbers are extremely small: less than 5% of all reported cases worldwide and less than 2% if we consider only typical MWS. None of these were present in our cohort.

Most brain MRI features have no significant relationship to these genotypic groups. Overall, corpus callosum anomalies are equally represented in all categories; however, when observing specific defects, complete ACC seems particularly infrequent in patients with protein absence due to intragenic mutations (Figure 3a). By considering together all variations with predicted absence of protein, variations expected to lead to a defective protein result significantly associated with complete ACC

($P = 0.0095$). Because most of the variants from group C are predicted to be truncated and likely nonfunctional proteins, we hypothesize that corpus callosum formation might be particularly sensitive to a dominant negative effect from protein accumulation or to some undefined feedback mechanism triggered by *ZEB2* synthesis and lack of repressor activity.

Epilepsy

All patients with epilepsy had seizures regardless of the genotypic variation, but we observed some variability, depending on the type of seizure (Figure 3b,c). Although the numbers were small and could be used only for a descriptive analysis, patients with whole-allele deletion were recurrently associated with worsening features, particularly an earlier onset of seizures and a high incidence of drug resistance. However, the later onset of seizures and the lack of resistance to antiepileptic drugs indicate a slightly more favorable evolution of epilepsy in patients predicted to have synthesis of a defective protein.

The four patients who did not present with seizures were all predicted to have protein absence, but we would be cautious to assume that this might be due to simple statistical chance because group B is larger by far than the other two, leading to no significant correlation.

Epilepsy is often caused by malformations of cortical development, but these were rarely observed in our cohort. Furthermore, we found no evidence of significant correlation between the brain malformation phenotype, including hippocampal alterations, and the epilepsy phenotype in our patients. Even when cortical malformations were evident with brain MRI, no differences were observed in the characteristics of epilepsy because these patients showed the typical electroclinical pattern in patients with MWS.²³

These observations, together with the recurrent clinical pattern and age-dependent development, reinforce the plausible hypothesis that epilepsy in MWS has a genetic etiology. *ZEB2* has been demonstrated to play a crucial role in promoting cerebrocortical lamination³⁷ and myelination in mice and humans, through antagonism of inhibitory signaling.³¹ Later studies have supported the influence of *ZEB2* on the neurogenesis of cortical GABA-ergic interneurons: conditional deletion of *Zeb2* in the medial ganglionic eminence of mice prevents the repression of the *Nkx2-1* homeobox transcription factor, causing differentiation into striatal interneurons rather than cortical ones.³⁸ This switch could explain the occurrence of epilepsy in MWS, as proposed by McKinsey, Cordelli, and van den Bergh and colleagues.^{38–40}

Psychomotor development

All patients with typical MWS display psychomotor developmental delay. Based on our results, patients with predicted synthesis of a defective protein have the least severe delays of all three groups (sitting age, walking age, and first words age) (Figure 3d). The more severe developmental delay observed in patients with whole-*ZEB2*-allele deletion may correlate with the severity and type of epileptic seizures.

Conclusions

Several types of malformations can be detected with brain MRI, usually those involving the corpus callosum, hippocampus, and ventricular system. No cortical macrostructural abnormality appears to be clearly related to epilepsy onset and its features, which are probably genetically induced. CNS defects in MWS appear to correlate with the data observed in mice models and confirm *in vivo* the *ZEB2* ability of regulating (at the least) myelination and hippocampus development. Our data are also consistent with *ZEB2*-expression patterns in the CNS of human embryos.¹⁹ Thus, the effects of *ZEB2* haploinsufficiency in the diencephalon would explain the ACC observed in most patients and its defects in the mesencephalon could provide the basis for epilepsy, whereas its defects in the rhombencephalon could correlate with the severe intellectual disability.

We also found an indication that the effect of specific mutations could influence the clinical phenotype of MWS. Overall, our results suggest that the most favorable type of mutation for psychomotor development and for some aspects of epilepsy, such as drug-resistant epilepsy, would be that in which there is synthesis of a defective protein. However, this genomic category seems to be associated with some other features, such as complete ACC.

Specific functional studies are required to understand the biological properties of *ZEB2* in MWS and clarify the molecular pathway of its protein–protein interactions, in order to facilitate prediction of the severity of this syndrome and enable the development of targeted therapeutic strategies.

Until then, the detailed brain MRI phenotype of MWS we provide here will help improve clinical suspicion and therefore the detection rate of this condition.

SUPPLEMENTARY MATERIAL

Supplementary material is linked to the online version of the paper at <http://www.nature.com/gim>

ACKNOWLEDGMENTS

The financial support of Telethon Italy (grant GEP 14131) is gratefully acknowledged. A.R.P. is supported by the National Institute of Neurological Disorders and Stroke under award K08NS078054. The authors thank the Galliera Genetic Bank, member of the Telethon Genetic Biobank Network (project GTB12001), funded by Telethon Italy, and the Associazione Italiana Mowat Wilson ONLUS (AIMW), for assistance in managing patients' samples. We also thank all cooperating family members for contributing the medical and neuroimaging data necessary for this study. In addition, we are grateful to Luca Valcavi for helping with the design and adaptation of the figures and tables.

DISCLOSURE

The authors declare no conflict of interest.

The first three authors contributed equally to this work.

¹Clinical Genetics Unit, Department of Obstetrics and Pediatrics, Arcispedale Santa Maria Nuova–IRCCS, Reggio Emilia, Italy; ²Department of Surgical, Medical, Dental,

and Morphological Sciences with interest in Transplant, Oncology and Regenerative Medicine, University of Modena and Reggio Emilia, Modena, Italy; ³Laboratory of Translational Research, Arcispedale Santa Maria Nuova–IRCCS, Reggio Emilia, Italy; ⁴Child Neurology and Psychiatry Unit, S Orsola Malpighi Hospital, University of Bologna, Bologna, Italy; ⁵Department of Medical Genetics, Faculty of Medicine, King Abdulaziz University, Jeddah, Saudi Arabia; ⁶Department of Human Genetics, Medical Research Institute, University of Alexandria, Alexandria, Egypt; ⁷Neurophysiatrik Department, Spedali Civili Brescia, Italy; ⁸Division of Genetic Medicine, University of Washington School of Medicine, Seattle, Washington, USA; ⁹Laboratory of Human Genetics, Galliera Hospital, Genoa, Italy; ¹⁰Department of Pediatrics, University Hospital of Copenhagen/Hvidovre, Copenhagen, Denmark; ¹¹Department of Clinical Genetics, Rigshospitalet, University Hospital of Copenhagen, Copenhagen, Denmark; ¹²Department of Paediatrics, University of Torino, Torino, Italy; ¹³Pediatric Unit, Department of Medical and Surgical Sciences for Mothers, Children and Adults, University of Modena and Reggio Emilia, Modena, Italy; ¹⁴Center for Human Genetics, Catholic University of Leuven, Leuven, Belgium; ¹⁵Center for Medical Genetics, Ghent University Hospital, Ghent, Belgium; ¹⁶Neonatology Unit, S. Orsola–Malpighi Hospital, University of Bologna, Bologna, Italy; ¹⁷Faculty of Medicine, University of Belgrade, Belgrade, Serbia; ¹⁸Department of Medical Genetics, University Children's Hospital, Belgrade, Serbia; ¹⁹Department of Pediatrics, Dartmouth–Hitchcock Medical Center, Lebanon, New Hampshire, USA; ²⁰Clinical Neurophysiology Unit, IRCCS, E Medea Scientific Institute, Lecco, Italy; ²¹Clinical Genetics, NE Thames Regional Genetics Service, Great Ormond Street Hospital for Children NHS Foundation Trust, London, UK; ²²Scientific Directorate, Arcispedale Santa Maria Nuova–IRCCS, Reggio Emilia, Italy; ²³Center for Rare Diseases, Department of Clinical Genetics, University Hospital Copenhagen, Copenhagen, Denmark; ²⁴Neuropsychiatric Department, Arcispedale Santa Maria Nuova–IRCCS, Reggio Emilia, Italy; ²⁵Génétique Médicale, CHU, Bordeaux, France; ²⁶INSERM U1211, Univ. Bordeaux, Bordeaux, France; ²⁷Neuroradiology Unit, Arcispedale Santa Maria Nuova–IRCCS, Reggio Emilia, Italy; ²⁸Department of Pediatric Hematology & Oncology, Tepecik Training and Research Hospital, Izmir, Turkey; ²⁹Medical Genetics Unit, Dolo Hospital, Venice, Italy; ³⁰CHU Bordeaux, Centre de Référence des Anomalies du Développement Embryonnaire, Service de Génétique Médicale, Bordeaux, France; ³¹Danish Epilepsy Centre, Dianalund, Denmark; ³²Institute for Regional Health Services, University of Southern Denmark, Odense, Denmark; ³³Institute for Human Genetics, University Hospital Magdeburg, Magdeburg, Germany; ³⁴Developmental Neurology Department, IRCCS Fondazione Istituto Neurologico “C. Besta,” Milan, Italy; ³⁵Department of Pediatrics, H. San Pedro, Logrono, Spain; ³⁶Clinical Neurophysiology and Epilepsy Center, Carlo Besta Neurological Institute, IRCCS, Milano, Italy; ³⁷Genetics Unit, St Chiara Hospital, Trento, Italy; ³⁸Department of Pediatrics, IRCCS San Matteo, Pavia, Italy; ³⁹Department of Medical Genetics, Gaetano Rummo Hospital, Benevento, Italy; ⁴⁰Department of Pediatrics, Hospital S. Gerardo, University of Milano–Bicocca, Monza, Italy; ⁴¹Department of Pediatrics, ASST Lariana, Como, Italy; ⁴²Department of Pediatrics and Medical sciences, “Vittorio Emanuele” Hospital, University of Catania, Catania, Italy; ⁴³Department of Pediatrics, University “La Sapienza,” Rome, Italy; ⁴⁴Department of Pediatrics, Ribeirão Preto Medical School, University of São Paulo, São Paulo, Brazil; ⁴⁵Department of Genetics, Tours University Hospital, Tours, France; ⁴⁶Department of Pediatrics, Eastern Virginia Medical School, Norfolk, Virginia, USA; ⁴⁷Division of Medical Genetics and Metabolism, Children's Hospital of The King's Daughters, Norfolk, Virginia, USA; ⁴⁸Institute of Genomic Medicine, Catholic University, Gemelli Hospital Foundation, Roma, Italy; ⁴⁹Department of Pediatrics and Department of Neurology, University of Washington, Seattle, Washington, USA; ⁵⁰Center for Integrative Brain Research, Seattle Children's Research Institute, Seattle, Washington, USA; ⁵¹Department of Pediatrics, University of Rochester Medical Center, Rochester, New York, USA; ⁵²Department of Neurology, University of Rochester Medical Center, Rochester, New York, USA; ⁵³Department of Biomedical Genetics, University of Rochester Medical Center, Rochester, New York, USA; ⁵⁴Center for Neural Development and Disease, University of Rochester Medical Center, Rochester, New York, USA.

Correspondence: Livia Garavelli (garavelli.livia@asmn.re.it)

REFERENCES

- Mowat DR, Croaker GD, Cass DT, et al. Hirschsprung disease, microcephaly, mental retardation, and characteristic facial features: delineation of a new syndrome and identification of a locus at chromosome 2q22–q23. *J Med Genet* 1998;35:617–623.
- Amiel J, Espinosa-Parrilla Y, Steffann J, et al. Large-scale deletions and SMADIP1 truncating mutations in syndromic Hirschsprung disease with involvement of midline structures. *Am J Hum Genet* 2001;69:1370–1377.
- Cacheux V, Dastot-Le Moal F, Kääriäinen H, et al. Loss-of-function mutations in SIP1 Smad interacting protein 1 result in a syndromic Hirschsprung disease. *Hum Mol Genet* 2001;10:1503–1510.
- Wakamatsu N, Yamada Y, Yamada K, et al. Mutations in SIP1, encoding Smad interacting protein-1, cause a form of Hirschsprung disease. *Nat Genet* 2001;27:369–370.
- Zweier C, Albrecht B, Mitulla B, et al. “Mowat–Wilson” syndrome with and without Hirschsprung disease is a distinct, recognizable multiple congenital

- anomalies-mental retardation syndrome caused by mutations in the zinc finger homeo box 1B gene. *Am J Med Genet* 2002;108:177–181.
6. Garavelli L, Donadio A, Zanacca C, et al. Hirschsprung disease, mental retardation, characteristic facial features, and mutation in the gene ZFH1B (SIP1): confirmation of the Mowat-Wilson syndrome. *Am J Med Genet A* 2003;116A:385–388.
 7. Mowat DR, Wilson MJ, Goossens M. Mowat-Wilson syndrome. *J Med Genet* 2003;40:305–310.
 8. Wilson M, Mowat D, Dastot-Le Moal F, et al. Further delineation of the phenotype associated with heterozygous mutations in ZFH1B. *Am J Med Genet A* 2003;119A:257–265.
 9. Garavelli L, Cerruti-Mainardi P, Virdis R, et al. Genitourinary anomalies in Mowat-Wilson syndrome with deletion/mutation in the zinc finger homeo box 1B gene (ZFH1B). Report of three Italian cases with hypospadias and review. *Horm Res* 2005;63:187–192.
 10. Zweier C, Thiel CT, Dufke A, et al. Clinical and mutational spectrum of Mowat-Wilson syndrome. *Eur J Med Genet* 2005;48:97–111.
 11. Adam MP, Schelley S, Gallagher R, et al. Clinical features and management issues in Mowat-Wilson syndrome. *Am J Med Genet A* 2006;140:2730–2741.
 12. Dastot-Le Moal F, Wilson M, Mowat D, Collot N, Niel F, Goossens M. ZFH1B mutations in patients with Mowat-Wilson syndrome. *Hum Mutat* 2007;28:313–321.
 13. Garavelli L, Mainardi PC. Mowat-Wilson syndrome. *Orphanet J Rare Dis* 2007;2:42.
 14. Garavelli L, Zollino M, Mainardi PC, et al. Mowat-Wilson syndrome: facial phenotype changing with age: study of 19 Italian patients and review of the literature. *Am J Med Genet A* 2009;149A:417–426.
 15. Evans E, Einfeld S, Mowat D, Taffe J, Tonge B, Wilson M. The behavioral phenotype of Mowat-Wilson syndrome. *Am J Med Genet A* 2012;158A:358–366.
 16. Wenger TL, Harr M, Ricciardi S, et al. CHARGE-like presentation, craniostenosis and mild Mowat-Wilson Syndrome diagnosed by recognition of the distinctive facial gestalt in a cohort of 28 new cases. *Am J Med Genet A* 2014;164A:2557–2566.
 17. Zollino M, Garavelli L, Rauch A. Clinical utility gene card for: Mowat-Wilson syndrome. *Eur J Hum Genet* 2011;19:.
 18. Postigo AA, Dean DC. Differential expression and function of members of the zfh-1 family of zinc finger/homeodomain repressors. *Proc Natl Acad Sci USA* 2000;97:6391–6396.
 19. Espinosa-Parrilla Y, Amiel J, Augé J, et al. Expression of the SMAD1P1 gene during early human development. *Mech Dev* 2002;114:187–191.
 20. Das S, Becker BN, Hoffmann FM, Mertz JE. Complete reversal of epithelial to mesenchymal transition requires inhibition of both ZEB expression and the Rho pathway. *BMC Cell Biol* 2009;10:94.
 21. Vandewalle C, Van Roy F, Berx G. The role of the ZEB family of transcription factors in development and disease. *Cell Mol Life Sci* 2009;66:773–787.
 22. Van de Putte T, Francis A, Nelles L, van Grunsven LA, Huylebroeck D. Neural crest-specific removal of Zfhx1b in mouse leads to a wide range of neurocristopathies reminiscent of Mowat-Wilson syndrome. *Hum Mol Genet* 2007;16:1423–1436.
 23. Cordelli DM, Garavelli L, Savasta S, et al. Epilepsy in Mowat-Wilson syndrome: delineation of the electroclinical phenotype. *Am J Med Genet A* 2013;161A:273–284.
 24. Yamada Y, Nomura N, Yamada K, et al. The spectrum of ZEB2 mutations causing the Mowat-Wilson syndrome in Japanese populations. *Am J Med Genet A* 2014;164A:1899–1908.
 25. Edwards TJ, Sherr EH, Barkovich AJ, Richards LJ. Clinical, genetic and imaging findings identify new causes for corpus callosum development syndromes. *Brain* 2014;137(Pt 6):1579–1613.
 26. Silengo M, Ferrero GB, Wakamatsu N. Pachygyria and cerebellar hypoplasia in a patient with a 2q22-q23 deletion that includes the ZFH1B gene. *Am J Med Genet A* 2004;127A:109.
 27. Murray SB, Spangler BB, Helm BM, Vergano SS. Polymicrogyria in a 10-month-old boy with Mowat-Wilson syndrome. *Am J Med Genet A* 2015;167A:2402–2405.
 28. Valera ET, Ferraz ST, Brassesco MS, et al. Mowat-Wilson syndrome: the first report of an association with central nervous system tumors. *Childs Nerv Syst* 2013;29:2151–2155.
 29. Nagy E, Maquat LE. A rule for termination-codon position within intron-containing genes: when nonsense affects RNA abundance. *Trends Biochem Sci* 1998;23:198–199.
 30. Srivatsa S, Parthasarathy S, Molnár Z, Tarabykin V. Sip1 downstream Effector ninein controls neocortical axonal growth, ipsilateral branching, and microtubule growth and stability. *Neuron* 2015;85:998–1012.
 31. Weng QJ, Chen Y, Wang HB, et al. Dual-mode modulation of Smad signaling by Smad-interacting protein Sip1 is required for myelination in the central nervous system. *Neuron* 2012;73:713–728.
 32. Miquelajauregui A, Van de Putte T, Polyakov A, et al. Smad-interacting protein-1 (Zfhx1b) acts upstream of Wnt signaling in the mouse hippocampus and controls its formation. *Proc Natl Acad Sci USA* 2007;104:12919–12924.
 33. Nishizaki Y, Takagi T, Matsui F, Higashi Y. SIP1 expression patterns in brain investigated by generating a SIP1-EGFP reporter knock-in mouse. *Genesis* 2014;52:56–67.
 34. Ghoumid J, Drevillon L, Alavi-Naini SM, et al. ZEB2 zinc-finger missense mutations lead to hypomorphic alleles and a mild Mowat-Wilson syndrome. *Hum Mol Genet* 2013;22:2652–2661.
 35. Zweier C, Horn D, Kraus C, Rauch A. Atypical ZFH1B mutation associated with a mild Mowat-Wilson syndrome phenotype. *Am J Med Genet A* 2006;140:869–872.
 36. Balasubramaniam S, Keng WT, Ngu LH, Michel LG, Irina G. Mowat-Wilson syndrome: the first two Malaysian cases. *Singapore Med J* 2010;51:e54–e57.
 37. Seuntjens E, Nityanandam A, Miquelajauregui A, et al. Sip1 (Zfhx1b) regulates sequential fate decisions through feedback signaling from postmitotic neurons to progenitor cells. *Mech Develop.* 2009;126:S202–S202.
 38. McKinsey GL, Lindtner S, Trzcinski B, et al. Dlx1&2-dependent expression of Zfhx1b (Sip1, Zeb2) regulates the fate switch between cortical and striatal interneurons. *Neuron* 2013;77:83–98.
 39. Cordelli DM, Pellicciari A, Kiriazopoulos D, Franzoni E, Garavelli L. Epilepsy in Mowat-Wilson syndrome: is it a matter of GABA? *Epilepsia* 2013;54:1331–1332.
 40. van den Berghe V, Stappers E, Vandesande B, et al. Directed migration of cortical interneurons depends on the cell-autonomous action of Sip1. *Neuron* 2013;77:70–82.



This work is licensed under a Creative Commons Attribution-NonCommercial-NoDerivs 4.0 International License. The images or other third party material in this article are included in the article's Creative Commons license, unless indicated otherwise in the credit line; if the material is not included under the Creative Commons license, users will need to obtain permission from the license holder to reproduce the material. To view a copy of this license, visit <http://creativecommons.org/licenses/by-nc-nd/4.0/>

© The Author(s) (2016)