The HKU Scholars Hub



Title	Transcatheter Leadless Cardiac Pacing with Limited Venous Access
Author(s)	Lau, CP; Lee, KLF
Citation	Pacing and Clinical Electrophysiology, 2016, v. 39 n. 11, p. 1281- 1284
Issued Date	2016
URL	http://hdl.handle.net/10722/234697
Rights	This is the accepted version of the following article: Pacing and Clinical Electrophysiology, 2016, v. 39 n. 11, p. 1281-1284, which has been published in final form at http://onlinelibrary.wiley.com/wol1/doi/10.1111/pace.12895/abstr act; This work is licensed under a Creative Commons Attribution-NonCommercial-NoDerivatives 4.0 International License.



CASE REPORT

2

Q1

0

10

12

13

14

15

16

17

18

19 20

25

26

2.7

28

29

30

31

32

33

34

35

36

37

Q2₃0

40

41

42

43

44

45

46

47

48

49

50

51

52

53

54

55

56

58

59

60

in Renal Failure

Transcatheter Leadless Cardiac Pacing with Limited Venous Access

CHU-PAK LAU, M.D., F.H.R.S.*, and KATHY LAI-FUN LEE, M.B.B.S., F.A.C.C.*

From the *Cardiology Division, Department of Medicine, Queen Mary Hospital, the University of Hong Kong, Hong Kong SAR, China; and †Research Center of Heart, Brain, Hormone and Healthy Ageing, Li Ka Shing Faculty of Medicine, the University of Hong Kong, Hong Kong SAR, China

Entirely leadless cardiac pacemakers that are delivered transvenously required the use of large diameter delivery sheath and femoral venous approach. The complexity of external femoral and iliac venous anatomy may limit their implantation. We describe a patient without subclavian venous access and a conventional pacemaker with a failed right ventricular lead, w v that ... a hemodialysis patient ... was also compressed by an external endovascular abdominal ac using a MicraTM (Medtronic Inc) was accomplished with a strong sup h and guided by venography. (PACE 2016; 00:1-4)

adaptive (DDDR) pacemaker ...

leadless cardiac pacing, heart block, aortic stent graft

Introduction

Transcatheter deployed entirely leadless cardiac pacemaker (LPM) avoids the complications associated with pacing leads and pacemaker pockets.^{1,2} Current LPMs require large diameter sheaths that are introduced through the femoral veins. There is limited information on the implantation of LPM in patients wit ... had a dual chamber rate difficult venous anatomy.

Patient and Method

An 81-year-old woman with atrice and complete heart block had a DDDR pacemaker implanted over her left infraclavicular area 10 years ago. She had chronic renal failure for 7 years, and hemodialysis (HD) using arte nous fistulae on either arm, right subc and right internal jugular veins failed because of tortuosity and repeated infection. She was finally dialysed from a right femoral HD catheter. In 2010, she developed a leaking infrarenal abdominal aortic aneurysm and underwent an emergency endovascular repair with aortic stent graft (EVAR: Enduran $\frac{26}{13}/\frac{145}{145} + \frac{16}{24}/\frac{80R}{80R}$ and $\frac{16}{24}/\frac{120L}{120L}$ in the lower abdominal aorta straddling into the two common iliac arteries. At the time of pacemaker replacement in 2012, the ventricular

lead had a threshold of 4 V at 0.4 ms. An attempt to introduce a new ventricular lead failed and a Boston Scientific AltruaTM was implanted using the original high threshold ventricular lead. The device was programmed at 6.5 mV at 0.9 ms and its battery became depleted in 2015. Lead extraction or an epicardial lead placement was

lient declined both because of ras made to use an LPM for nent.

of a subcutaneous purse string noral venous site, the common

femoral vein was punctured and a stiff support wire was inserted and placed at the level of the right atrium. The support wire had a tortuous hon iliac vein (LCIV) end stage renal failure (ESRF)

ydrophilic sheath and dilator failed to track across (Fig. 1A). A hand injection cine-angiogram was then performed with multipurpose catheter tracked over this wire. The injection showed that the whole LCIV was severely compressed by the right and left iliac extensions of EVAR, and that the multipurpose catheter was in the lower tortuous patent channel (Fig. 1B). The wire was, therefore, repositioned to the straighter patent upper channel. The sheath and dilator was then tracked over the wire but was caught between the left and right common iliac extensions of the EVAR stent in front, and the pelvic bone behind. Using a series of progressively larger dilators, the venous passage was dilated up to 27F size. With gentle but sustained pushing and pulling on the support wire (push and pull technique), the venous sheath and dilator finally achieved a right atrial position, and crossed the tricuspid valve without problem or interference

Address for reprints: Chu-Pak Lau, M.D., F.H.R.S., Cardiac Health Heart Centre, The University of Hong Kong, Suite 1303, Central Building, 1 Pedder Street, Central, Hong Kong. Fax: 852-21795114; e-mail: cplau@hkucc.hku.hk

Received February 2, 2016; revised May 3, 2016; accepted May 17, 2016.

doi: 10.1111/pace.12895

©2016 Wiley Periodicals, Inc.

26

2.7

28

29

56

58

59

60

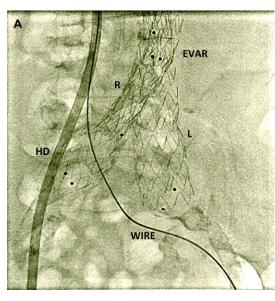

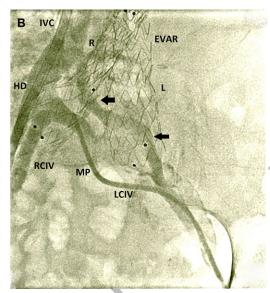

Figure 1. (A) Cine-angiogram in the anteroposterior view of the pelvis showing the placement of a support wire from the left femoral vein, through the left common iliac vein (LCIV) into the inferior vena cava. Shown also are the endovascular aortic repair stent graft (EVAR) with its right (R) and left iliac (L) extensions. The MicraTM deployment sheath could not track over the wire because of venous tortuosity. (B) Hand-injection cine-angiogram in the same position using a 51 compressed by the opacified with this injection, with its entry into the right common iliac vein (RCIV) and reflux of contrast to the inferior vena cava (IVC). An upper channel of the LCIV has a straighter course (arrows), and the MicraTM deployment sheath was successfully tracked over the support wire subsequently placed in this channel.

by the right ventricular lead. A Medtronic Micra $^{\mathrm{TM}}$ TCP w th in the right ventrid Transcatheter pacing m the sheath identif system (TPS) to minimize the ri There was no mechanical interference with the implanted right ventricular lead 0.24 ms was achie The post procedure chest ployed, sheath rem radiograph is shown in with the subcutan old pacemaker was Figure 2. lower rate (30 beats, mm, and output. The patient

made an uneventful recovery, and there was no groin access complication. When seen at 6 weeks and 3 months, the MicraTM TCP a ventricular threshold of 0.63 V and 0.5 TPS 0.24 ms, respectively. There was satisfactory rate adaptation in the VVIR mode. There was no electrical interference with the implanted device or pacemaker syndrome.

Discussion

Current LPMs are relatively large in diameter, and require large diameter delivery sheaths for transcatheter deployment (21F in St. Jude Medical LCPTM and 27F in Medtronic MicraTM TCP TPS

The: Leadless cardiac pacemaker (LCPTM)

venous approach. Because the right common iliac artery crosses in front of the LCIV, the vein is naturally compressed and in some patients venous drainage of the left leg may be compromised (May-Thurner syndrome).³ In this case, the venous passage for the delivery sheath is compressed even further by the rigid EVAR metal stent in both the left and right common iliac arteries. A right femoral venous approach should be easier as the vein is not compressed in front, but is not possible in this patient due to an indwelling HD catheter. By choosing the less obstructed upper venous channel in the LCIV, and using sequentially upsized venous dilators, a stiff support wire, and push and pull technique, the slippery hydrophilic sheath and dilator was successfully passed across the compressed LCIV into the superior vena cava.

We did not find difficulty in physical interference of the delivery catheter and the indwelling ventricular lead across the tricuspid valve. Passage across the tricuspid valve is facilitated by deflectable sheath. With careful positioning and contrast injection, there is no physical interference between the implanted right ventricular lead or the LPM. In a cadaveric study,⁴

o 3 MicraTM TCP TPS implanted in ight ventricle with

a femora

2

0 10

23 24

26 2.7 28

58

59

60

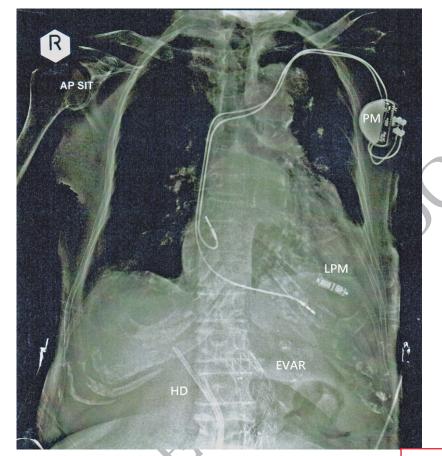

Figure 2. Chest and upper abdomen x-ray showing four implanted devices EVAR = endovascular a ortic repair stent graft; HD = hemodialysis catheter; Ileadless cardiac pacemaker; PM = conventional permanent pacemaker.

Patients with ESRF also have increased bleeding and infection risks with pacemaker implantation. Thus our

There was no physical or electrical interference in our patient both during supine or standing when she was ambulant. An implanted pacemaker is an exclusion criteria in the published MicraTM TCP ver, this patient demonstrates that oid multiple ventricular leads graphid valve in patients whose right ventricular lead has failed and who are not candidates for lead extraction. Upper limb venography may still review patent subclavian veins and enable a repeat transvenous pacing. However, our patient, with her multiple venous failures was reluctant to any further approach from the upper chest. Indeed, LPM has been reported as an alternative to conventional pacing in a patient with recurrent pocket infection of both sides of the chest, using the St. Jude Medical LCPTM LPM.⁵ In another case, MicraTM TCP used in a patient with persistent left superior cava and right subclavian vein that drained to

abnormal superior vena cav system was infected.⁶ Our patient with multiple comorbidities and requiring anticoagulation made leadless pacing a good alternative.

Conclusion

The case exemplifies the following. (1) Implantation of LPM is an alternative in patients who do not have subclavian venous access for permanent VVI pacemaker, (2) Contrast venography is

useful to identify the best for the LPM, and for its ventricle. (3) In patients ESRF patients. large bore catheters req LPM may be difficult by

VVI pacemaker, such as in

downsizing of LPM arta acrivery sneath and catheters will be useful, and (4) LPM is an option void multiple right ventricular leads across the uspid valve in case of right ventricular lead ure.

References

8

10

11

12 13

20

33

36 37

39 40

46

48 49

58 59 60

⁹ **Q4**

 Reddy VY, Exner DV, Cantillon DJ, Doshi R, Bunch TJ, Tomasson Friedman PA, et al. LEADLESS II Study Investigators. Percutan implantation of an entirely intracardiac leadless pacemaker. N J Med 2015; 373:1125–1135.

 Reynolds D, Duray GZ, Omar R, Soejima K, Neuzil P, Zhang S, Narasimhan C, et al. Micra Transcatheter Pacing Study Group. A leadless intracardiac transcatheter pacing system. N Engl J Med 2015. [Epub ahead of print]

3. May R, Thurner occurrence of thror 427.

2. Reynolds D, Duray GZ, Omar R, Soejima K, Neuzil P, Zhang S, Narasimhan C, et al. Micra Transcatheter Pacing Study Group. A Leadless Intracardiac Transcatheter Pacing System. N Engl J Med. 2016 Feb 11;374(6):533-41.

4. Omdahl P, Eggen MD, Bonner MD, Iaizzo PA, Wika K. Right Ventricular Anatomy Can Accommodate Multiple Micra Transcatheter Pacemakers. Pacing Clin Electrophysiol. 2016;39:393-7.

12804)

 Tjong FV, Kooiman KM, de Groot JR, Knops RE. A leadless solution. Europace 2015; 17:800.

 Garweg C, Ector J, Willems R. Leadless cardiac pacemaker as alternative in case of congenital vascular abnormality and pocket infection. Europace 2016. (pii: euw023).

7. Fisher JD. Leadless pacema Pacing Clin Electrophysio First published online 18 Feb 2016

Q5

2016 PACE, Vol. 00