

Open Access

Clinical and Molecular Study of the Extracellular Matrix Protein 1 Gene in a Spanish Family with Lipoid Proteinosis

Rufino Mondejar,^a Jose Manuel Garcia-Moreno,^b Rocio Rubio,^c Francisca Solano,^c Mercedes Delgado,^c Begona Garcia-Bravo,^d Juan Jose Rios-Martin,^e Amalia Martinez-Mir,^f Miguel Lucas^c

^aDepartments of Clinical Biochemistry, ^bNeurology, ^cMolecular Biology, ^dDermatology, and ^ePathology, Virgen Macarena University Hospital Saville, Spain

^fInstituto de Biomedicina de Sevilla (IBIS), Virgen del Rocio University Hospital, CSIC, Sevilla, Spain

Background Lipoid proteinosis (LP) is a rare autosomal recessive disorder characterized by a hoarse voice, variable scarring, and infiltration of the skin and mucosa. This disease is associated with mutations of the gene encoding extracellular matrix protein 1 (*ECMI*).

Case Report This was a clinical and molecular study of a new case of LP with a severe phenotype. A 35-year-old female born to nonconsanguineous parents developed dermatological and extracutaneous symptoms in her 9th month of life. The neurological abnormalities of the disease began to appear at the age of 19 years. Computed tomography revealed cranial calcifications.

Conclusions The diagnosis of LP was confirmed by histopathological findings and direct sequencing of *ECMI*. A new homozygous nonsense mutation was identified in exon 7 of *ECMI*, c.1076G>A (p.Trp359*). This mutation was not detected in 106 chromosomes of healthy individuals with a similar demographic origin. Microsatellite markers around *ECMI* were used to construct the haplotype in both the parents and the patient. Reports on genotype-phenotype correlations in LP point to a milder phenotype in carriers of missense mutations in the Ecm1a isoform, whereas mutations in the Ecm1b isoform are thought to be associated with more severe phenotypes. The present findings in a Spanish patient carrying a truncating mutation in exon 7 revealed complete dermatological and neurological manifestations. **J Clin Neurol 2014;10:64-68**

Key Words *ECMI* gene, lipoid proteinosis, mutation, exon 7, phenotype.

Received September 24, 2012

Revised November 14, 2012

Accepted November 14, 2012

Correspondence

Miguel Lucas, MD
Department of Molecular Biology,
Virgen Macarena University Hospital,
Dr. Fedriani S/N, 41009 Seville, Spain
Tel +34955008114
Fax +34955008015
E-mail lucas@us.es

Introduction

Lipoid proteinosis (LP; OMIM 247100), also known as Urbach-Wiethe disease, is a rare autosomal recessive disorder characterized by variable scarring and infiltration of the skin and mucosa. Clinical features include warty skin infiltration, papules on the eyelids, and skin scarring, in addition to extracutaneous abnormalities such as hoarseness of the voice, epilepsy, and neuropsychiatric abnormalities.¹ In severe cases this infiltration can lead to respiratory obstruction. Histological examinations reveal the widespread deposition of hyaline mate-

© This is an Open Access article distributed under the terms of the Creative Commons Attribution Non-Commercial License (<http://creativecommons.org/licenses/by-nc/3.0>) which permits unrestricted non-commercial use, distribution, and reproduction in any medium, provided the original work is properly cited.

rial and disruption of the basement membrane around blood vessels and at the dermal-epidermal junction.

The molecular basis of LP has been elucidated: it appears to result from mutations in the gene encoding extracellular matrix protein 1 (Ecm1, *ECMI*; OMIM 602201).² Ecm1 is a key protein in epidermal differentiation, binding of dermal collagens and proteoglycans, and regulation of angiogenesis. Homozygous and compound heterozygous mutations in *ECMI* have previously been described in patients with LP. *ECMI* maps to chromosome 1q21.2, and there are three known splice variants (Ecm1a, Ecm1b, and Ecm1c) and a putative fourth variant.^{2,3} Ecm1a is the most widely expressed splice variant, while Ecm1b has a much more restricted expression pattern.⁴ Ecm1 contains numerous cysteine residues that are arranged in a specific manner. The cysteine-containing do-

mains all have the typical CC-(X₇₋₁₀)-C arrangement that is capable of the forming protein double loops involved in protein-protein interactions.⁵ Therefore, Ecm1 and its alternative splicing isoforms may serve as binding and transport proteins in epidermal differentiation.⁶ Ecm1 was found to negatively regulate endochondral bone formation by inhibiting alkaline phosphatase activity and mineralization.^{7,8}

This report describes the case of an LP patient who carries a homozygous, undescribed nucleotide transition in exon 7 of *ECM1* causing a homozygous nonsense mutation. Her clinical, histological, and molecular features indicate that the truncating mutation of exon 7 causes a severe phenotype.

Case Report

Patients

The index patient was a 35-year-old woman born to unrelated parents who developed a progressively hoarse voice from 9 months of age, and vesicular and bullous lesions that appeared

after minimal trauma. A physical examination revealed deposition of hyaline material in the larynx, epidermolysis bullosa, multiple yellowish warty skin papules on the body, and diffuse acneiform scars over her face, with blisters in the mouth, eyes, and areas subject to friction. Neurological symptoms included unilateral paresthesia, dizziness, and memory loss associated with depression, in addition to a decline in verbal fluency and impaired coordination of movement from the age of 19 years. Computed tomography revealed bilateral and symmetric amygdaloid-uncal calcifications (Fig. 1A and B). Gradient refocused-echo T2*-weighted MRI images (Fig. 1C and D) revealed marked hypointense bilateral rounded symmetric lesions in the mesial temporal lobes, involving the amygdaloid complex. A routine EEG (awake and sleep) recording was slightly unstable, but no epileptiform activity was evident. A cognitive event-related potential P-300 wave revealed a reaction-time delay during development of the Posner task, with a normal latency of the P3 component during the oddball task. The results of a neurological examination were unremark-

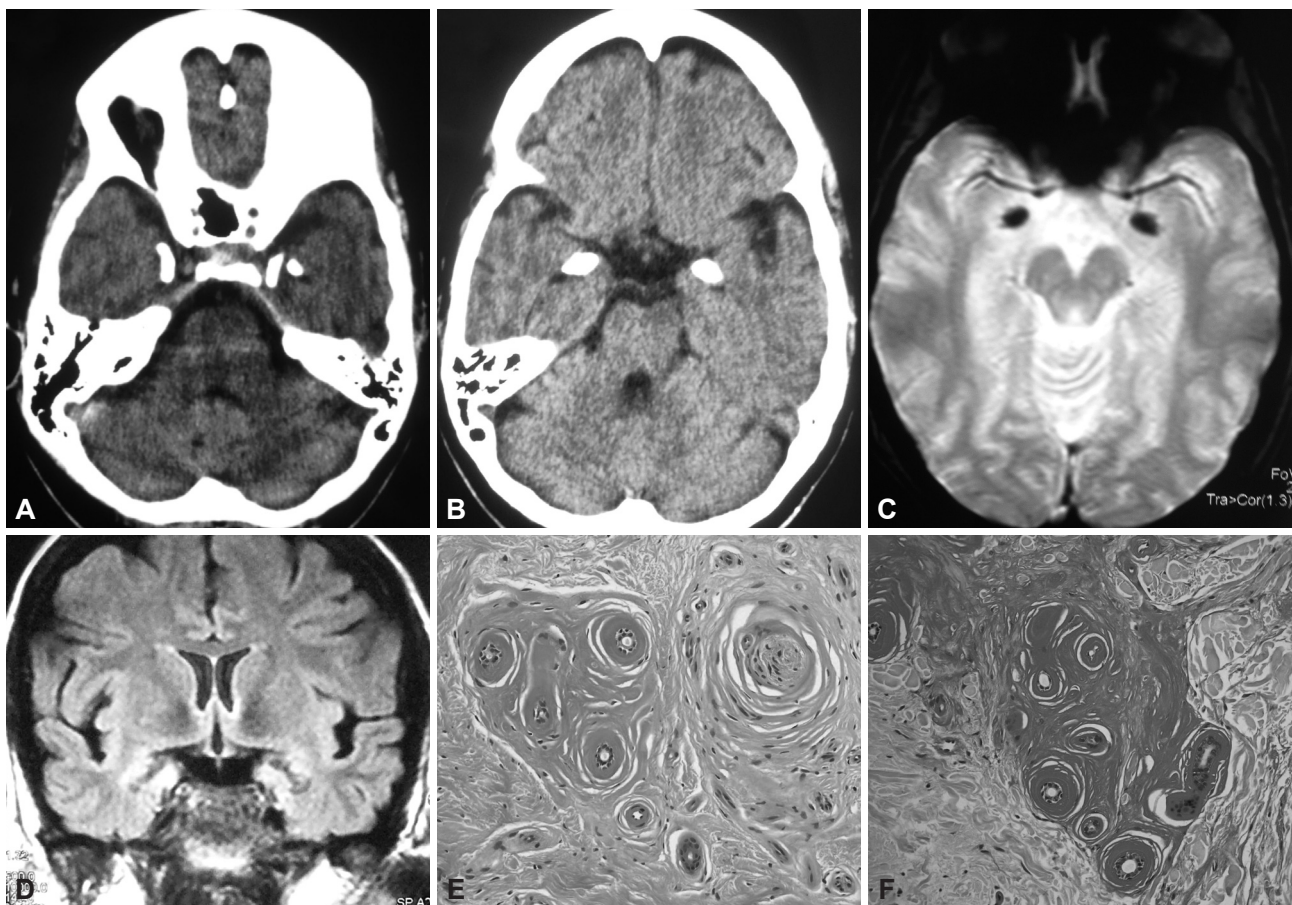

Fig. 1. A and B: Axial brain computed tomography image showing bilateral and symmetric calcifications of the mesial temporal lobes (amygdala complex, uncinata, hippocampi, and parahippocampal giri). C: Axial brain GRE T2*-weighted MRI image (TR; TE) depicting bilaterally hypointense lesions in both amygdaloid bodies. D: Coronal brain T2*-weighted MRI image showing the same horn-shaped amygdaloid lesions. E: Homogeneous eosinophilic material was deposited around the sweat coils and capillaries, with the perineurium of a nerve also being affected (hematoxylin and eosin stain, $\times 200$). F: The deposited material stained very strongly with periodic acid Schiff (diastase-resistant; $\times 200$).

able, and a neuropsychological evaluation revealed a decrease in information processing speed and disturbances in episodic memory and the amnesic evocation process. These findings could be explained by her depressed mood. The results of a blood workup were unremarkable.

A skin biopsy (Fig. 1E and F) of the granuloma annulare revealed sweat glands and small nerves with deposition of strongly periodic-acid-Schiff-positive homogeneous, eosinophilic, hyaline-like material and diastase resistant granules around dermal blood vessels, revealing its glycoproteic nature, which is consistent with LP.

Sequencing of the coding region of *ECM1*

Genomic DNA was purified from blood samples using a salt-out procedure, and stored in TE buffer. *ECM1* was amplified by a polymerase chain reaction (PCR) with primers spanning all ten exons and intronic flanking regions. Genomic DNA (100 ng) was amplified in 20- μ L reaction volumes containing 20 pmol of primers (Table 1), 1.5 nmol of MgCl₂, 4 nmol of dNTP, and 1 U of AmpliTaq DNA polymerase (Applied Biosystems, Warrington, UK). The PCR products were separated by 1.5%-agarose-gel electrophoresis and purified with the Qiaquick Gel Extraction Kit (Qiagen, Crawley, UK). Amplified fragments were run and sequenced in an ABI 3130 genetic analyzer.

Sequencing of exon 7 revealed the presence of a single base substitution at position 1076 of cDNA (GenBank accession no. NM_004425.3). The c.1076G>A transversion causes a premature termination codon, p.Trp359*, that affects the Ecm1a isoform. The patient was found to be homozygous for the mutation, while her parents were heterozygous carriers (Fig. 2). No other changes or polymorphisms were found in the *ECM1* coding region. The mutation causes the loss of a restriction target for NlaIII endonuclease, which was therefore used as a screening test. The mutation was not present in 106 chromosomes of unrelated control subjects.

Haplotype study

Four different polymorphic dinucleotide microsatellites were analyzed in this study: *DIS2344*, *DIS2345*, *DIS305*, and *DIS2624*. The primer sequences were obtained from the uniSTS database of the National Center for Biotechnology Information. The sizes of the microsatellites were determined by direct sequencing in the ABI 3130 genetic analyzer.

The four markers allowed determination of the segregation phase and the haplotypes associated with the c.1076G>A transversion. The parents' haplotypes differed significantly in the mutated chromosomes, although double recombination events cannot be ruled out (Fig. 2).

Discussion

Lipoid proteinosis was first described in 1929, but the current literature still contains only around 300 published cases. A Spanish patient carrier of a homozygous mutation (c.1076G>A) *ECM1* has been described herein. A previous report⁵ described a different mutation in two Caucasian brothers (c.1077G>A). Nonetheless, the same stop codon, W359X, predicts a truncated protein in both cases. Reports on the genotype-phenotype relationship point to a milder phenotype in carriers of missense mutations in the Ecm1a isoform, whereas mutations in the Ecm1b isoform (i.e., with exon-7 skipping) have been associated with more severe phenotypes.⁹ This is in agreement with the present finding in a Spanish patient carrying a truncating mutation in exon 7 and exhibiting a complete dermatological and neurological manifestation. It is difficult to study the genotype-phenotype correlation because of the different ages of patients, since many clinical features vary with age. The patient studied herein reported spontaneous hemorrhagic blisters under both humid and very dry environmental conditions, which suggests that both genetic and environmental factors can modify the disease severity. Therefore, genotype-phenotype differences among reports can be at least partially attributed to age and nongenetic factors that differentially affect the development of neurologic symptoms and the sever-

Table 1. Primers used for sequencing *ECM1*

Exon	Forward primer	Reverse primer	Annealing temperature (°C)	PCR product size (bp)
Exon 1	AGCAGCTGGGACTGAGTCAT	TGCTAGTGATGAGCCGCTCG	61	350
Exon 2, 3	CCTGACTTGCCCTTCTCC	CTCTCCCTCCTTCCACCT	60	347
Exon 4, 5	CAGTGACCCTCCAGGTTTCT	CAGAGCCCACCGTCTGTCT	60	484
Exon 6	CACTGTTTTCCCATCCAG	GGCATCAAGAACCCAACCT	60	365
Exon 7	CTGATCCTCCCCTCTGCTC	CAGGCAAACAGGCTCTCAG	61	439
Exon 8	AGGAGAGAAGGGGCCAAGT	TAGGGTCTTTGGGCATCTC	61	400
Exon 9	AGTTGCCTAGTCTTCCCA	AGGCCAGGTCAGAGTGAAGA	60	408
Exon 10	GGCACCCAAGTATCTACATCTG	CCAAATCCAAGAGGTGTTAGTG	61	399

PCR: polymerase chain reaction.

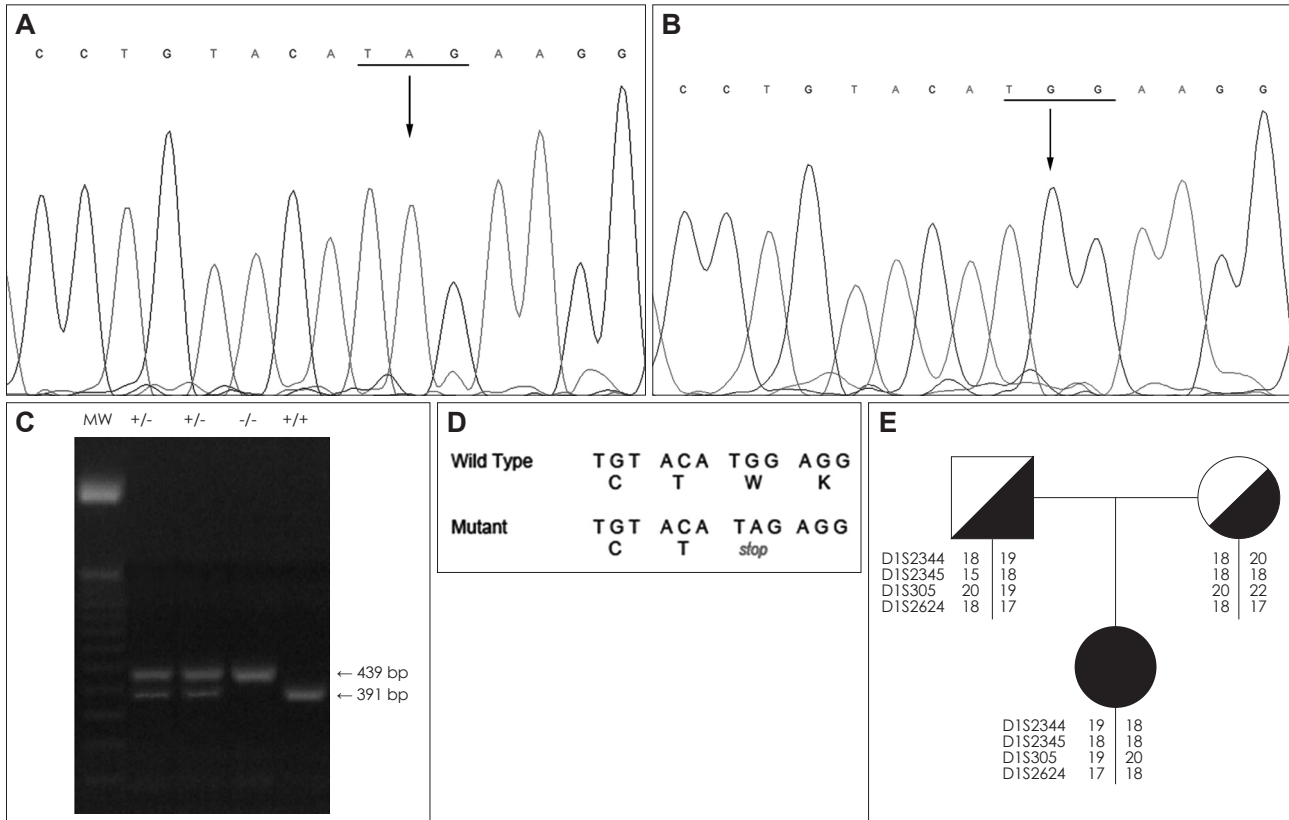

Fig. 2. Identification of the c.1076G>A transversion in *ECM1* in exon 7. (A) Homozygous mutation in the patient, (B) wild-type sequence, and (C) restriction fragment analysis with *NlaIII*. The c.1076G>A transversion causes loss of the restriction site. Fragments of digested amplicons of homozygous carriers (-/-), heterozygous carriers (+/-), and the wild-type control (+/+) were separated on a 1.5% agarose gel. The PCR product was not digested in the homozygous patient, and a single band of 439 bp was detected. MW refers to the 50-bp molecular-weight marker. D: The mutation causes a premature termination codon that predicts a truncated protein. E: Pedigree of the family with LP.

ity of this disease.

Extracellular matrix protein 1 has specific binding sites for several extracellular matrix proteins and polysaccharides: 1) the NH2-terminal free cysteine domain can bind collagen IV [amino acids (aa) 14-207]; 2) the tandem repeat can bind fibulin 1C/1D, matrix metalloproteinase 9 (MMP-9), and laminin (aa 207-361); 3) the C-terminal region can interact with domain V of perlecan (aa 424-540); and 4) Ecm1 promotes the link between collagen IV and laminin.^{6,10-12} Moreover, Sercu et al.¹² suggested that Ecm1 can act as a “biological glue” in the skin’s basement membrane to maintain the structural and functional integrity of this organ. If translated, the stop codon described in the present Spanish patient predicts a truncated protein that would impair the interaction with perlecan, MMP-9, fibulin, and laminin. Given the lack of symptoms in the carrier parents, haploinsufficiency or toxic effects could be discarded as pathogenic mechanisms. Extracutaneous manifestations such as epilepsy and neuropsychiatric disorders^{13,14} can be related to the inhibition by Ecm1 of MMP-9 activity,¹⁰ a protein that is strongly expressed in the brain.¹⁵ The truncated 358 polypeptide lacks regulatory MMP-9 activity and the aforementioned binding domains to several other

matrix components, and therefore causes impairment of the extracellular matrix structure. The histological images obtained in this study clearly showed material deposition around sweat coils and capillaries.

A new mutation in exon 7 of *ECM1* is described herein that leads to a premature termination codon as the cause of a severe phenotype of LP. The lack of coincidence in the parents’ haplotypes is noteworthy, although a recombination among the microsatellite markers cannot be ruled out. In conclusion, the identification of pathogenic mutations in *ECM1* is significant for genetic counseling with respect to clinical severity and prognosis.

Conflicts of Interest

The authors have no financial conflicts of interest.

Acknowledgements

The authors thank the patient and her family for their participation, and the financial support of grants from MICINN (no. SAF2007-60508) and Consejería de Ciencia Junta de Andalucía (no. CVI02790).

REFERENCES

1. Hamada T. Lipoid proteinosis. *Clin Exp Dermatol* 2002;27:624-629.

2. Chan I, Liu L, Hamada T, Sethuraman G, McGrath JA. The molecular basis of lipoid proteinosis: mutations in extracellular matrix protein 1. *Exp Dermatol* 2007;16:881-890.
3. Horev L, Potikha T, Ayalon S, Molho-Pessach V, Ingber A, Gany MA, et al. A novel splice-site mutation in ECM-1 gene in a consanguineous family with lipoid proteinosis. *Exp Dermatol* 2005;14:891-897.
4. Smits P, Ni J, Feng P, Wauters J, Van Hul W, Boutaibi ME, et al. The human extracellular matrix gene 1 (ECM1): genomic structure, cDNA cloning, expression pattern, and chromosomal localization. *Genomics* 1997;45:487-495.
5. Kragh-Hansen U. Structure and ligand binding properties of human serum albumin. *Dan Med Bull* 1990;37:57-84.
6. Smits P, Poumay Y, Karperien M, Tylzanowski P, Wauters J, Huylebroeck D, et al. Differentiation-dependent alternative splicing and expression of the extracellular matrix protein 1 gene in human keratinocytes. *J Invest Dermatol* 2000;114:718-724.
7. Deckers MM, Smits P, Karperien M, Ni J, Tylzanowski P, Feng P, et al. Recombinant human extracellular matrix protein 1 inhibits alkaline phosphatase activity and mineralization of mouse embryonic metatarsals in vitro. *Bone* 2001;28:14-20.
8. Sekiya I, Vuoristo JT, Larson BL, Prockop DJ. In vitro cartilage formation by human adult stem cells from bone marrow stroma defines the sequence of cellular and molecular events during chondrogenesis. *Proc Natl Acad Sci U S A* 2002;99:4397-4402.
9. Hamada T, Wessagowit V, South AP, Ashton GH, Chan I, Oyama N, et al. Extracellular matrix protein 1 gene (ECM1) mutations in lipoid proteinosis and genotype-phenotype correlation. *J Invest Dermatol* 2003;120:345-350.
10. Fujimoto N, Terlizzi J, Aho S, Brittingham R, Fertala A, Oyama N, et al. Extracellular matrix protein 1 inhibits the activity of matrix metalloproteinase 9 through high-affinity protein/protein interactions. *Exp Dermatol* 2006;15:300-307.
11. Fujimoto N, Terlizzi J, Brittingham R, Fertala A, McGrath JA, Uitto J. Extracellular matrix protein 1 interacts with the domain III of fibulin-1C and 1D variants through its central tandem repeat 2. *Biochem Biophys Res Commun* 2005;333:1327-1333.
12. Sercu S, Zhang M, Oyama N, Hansen U, Ghalbzouri AE, Jun G, et al. Interaction of extracellular matrix protein 1 with extracellular matrix components: ECM1 is a basement membrane protein of the skin. *J Invest Dermatol* 2008;128:1397-1408.
13. Sung HJ, Johnson CE, Lessner SM, Magid R, Drury DN, Galis ZS. Matrix metalloproteinase 9 facilitates collagen remodeling and angiogenesis for vascular constructs. *Tissue Eng* 2005;11:267-276.
14. Nagy V, Bozdagi O, Matynia A, Balcerzyk M, Okulski P, Dzwonek J, et al. Matrix metalloproteinase-9 is required for hippocampal late-phase long-term potentiation and memory. *J Neurosci* 2006;26:1923-1934.
15. Szklarczyk A, Lapinska J, Rylski M, McKay RD, Kaczmarek L. Matrix metalloproteinase-9 undergoes expression and activation during dendritic remodeling in adult hippocampus. *J Neurosci* 2002;22:920-930.