

PDF hosted at the Radboud Repository of the Radboud University Nijmegen

The following full text is a publisher's version.

For additional information about this publication click this link.

<http://hdl.handle.net/2066/165751>

Please be advised that this information was generated on 2017-12-05 and may be subject to change.

BRIEF COMMUNICATION

Progressive multifocal leukoencephalopathy in an immunocompetent patient

Nicolien M. van der Kolk^{1,a}, Peer Arts^{2,a}, Ingeborg W. M. van Uden^{1,a}, Alexander Hoischen², Frank L. van de Veerdonk³, Mihai G. Netea³ & Brigit A. de Jong^{1,4}

¹Department of Neurology, Radboud University Medical Center, Nijmegen, The Netherlands

²Department of Genetics, Radboud University Medical Center, Nijmegen, The Netherlands

³Department of Internal Medicine, Radboud University Medical Center, Nijmegen, The Netherlands

⁴Department of Neurology, VU University Medical Center, Amsterdam, The Netherlands

Correspondence

Brigit A. de Jong, Department of Neurology, VU University Medical Center, Amsterdam, The Netherlands. Tel: 020-4442836; Fax: 020-4442800; E-mail: b.dejong@vumc.nl

Funding Information

P. A. was supported by a grant from the Nijmegen Institute for Molecular Life Sciences; F. L. V. and A. H. were supported by Veni grants of The Netherlands Organisation for Scientific Research; M. G. N. was supported by a Vici grant of The Netherlands Organisation for Scientific research and an ERC Consolidator Grant (#310372).

Received: 11 November 2015; Accepted: 24 November 2015

Annals of Clinical and Translational Neurology 2016; 3(3): 226–232

doi: 10.1002/acn3.279

^aThese authors contributed equally to the manuscript.

Introduction

Progressive multifocal leukoencephalopathy (PML) is a destructive demyelinating disease of the central nervous system caused by the John Cunningham virus (JCV), which belongs to the family of polyoma viruses. The onset of the disease is subacute, with a broad range of clinical features. Its course is progressive and often fatal.¹ Carriership of JCV is common among healthy individuals and it remains latent in the kidney, lymphoreticular, or brain tissue. Approximately 70% of adults are seropositive for JCV. Reactivation of the virus, resulting in PML,

Abstract

Progressive multifocal leukoencephalopathy (PML), a demyelinating disease of the brain, is typically diagnosed in immunocompromised persons. Here, we describe the diagnostic challenge of PML in an apparently immunocompetent patient. Thorough analyses, including cytokine release assays and whole exome sequencing, revealed a deficit in the antiviral interferon gamma production capacity of this patient and compound heterozygous mutations in BCL-2-associated athanogene 3. Interestingly, both factors are associated with reduced expression of John Cunningham virus T-antigen, a protein that plays a key role in viral replication in infected cells. After validation in other patients, our findings may contribute to novel insights into the etiology and possibly treatment of PML.

occurs typically under immunosuppressive conditions.¹ The growing number of immunosuppressive and immunomodulatory therapeutics has resulted into an increased number of individuals at risk for PML.² Although the common denominator in all these conditions is suppression of cellular immunity (either iatrogenic or endogenous), PML may also occur in patients with minimal or occult immune suppression (e.g., idiopathic CD4+ lymphocytopenia, chronic kidney, or liver disease)³ and even occasionally in apparently immunocompetent patients.⁴ Here, we present a case of PML in an apparently immunocompetent patient in whom a

deficit of the interferon γ (IFN γ) pathway, and compound heterozygosity for mutations in BCL2-associated athanogene 3 (*BAG3*) were identified.

Patient and Methods

A 49-year-old Caucasian male presented with rapidly progressive symptoms of aphasia, dyscalculia, hyperesthesia of the right arm, and headache. Two months after the first symptoms, his clinical condition worsened acutely with an inability to speak and to carry out activities of daily living, apraxia, confusion, and severe headache. His vital signs were normal and neurologic examination confirmed a nonfluent aphasia, dysgraphia, mild facial paresis on the right, a right-sided hemianopsia, hemi-hypaesthesia, and hyperreflexia without extensor plantar responses. He used no medication and had no significant medical history. The family history was unremarkable for neurologic conditions. Laboratory tests showed normal leukocyte counts, including CD3, CD4, and CD8 counts (ratio T4/T8), low infectious parameters, negative serology for human immunodeficiency virus (HIV), Lues, Borrelia, and Herpes Simplex Virus (HSV). Cerebrospinal fluid

(CSF) analysis showed normal cell counts, protein and glucose levels, no oligoclonal bands or markers of neurodegeneration (except for a slightly elevated Tau [431 ng/L], normal <300 ng/L), and cytological analysis showed no signs of malignancy. Cerebral MRI showed confluating subcortical white matter T2 hyperintensities predominantly in the left hemisphere, which extended on consecutive MRIs without contrast enhancement or mass effect (Fig. 1). PCR for JCV in serum and CSF was negative.

A stereotactic biopsy of the left frontal lobe showed perivascular lymphocytic infiltration with sporadic enlarged nuclei, which resembled astrocytes. No pathologic oligodendrocyte nuclei were found and immunohistochemical staining for SV-40 (polyomavirus) was negative. However, a positive PCR alone is no confirmation of active virus replication. The PCR for JCV on the biopsy material, however, was positive. The normal immune status and the lack of evidence for an active JCV infection led to the primary diagnosis of tumefactive multiple sclerosis, and the patient was treated consecutively with methylprednisolone intravenously, glatiramer acetate (20 mg/mL once daily), acetaminophen (1000 mg four

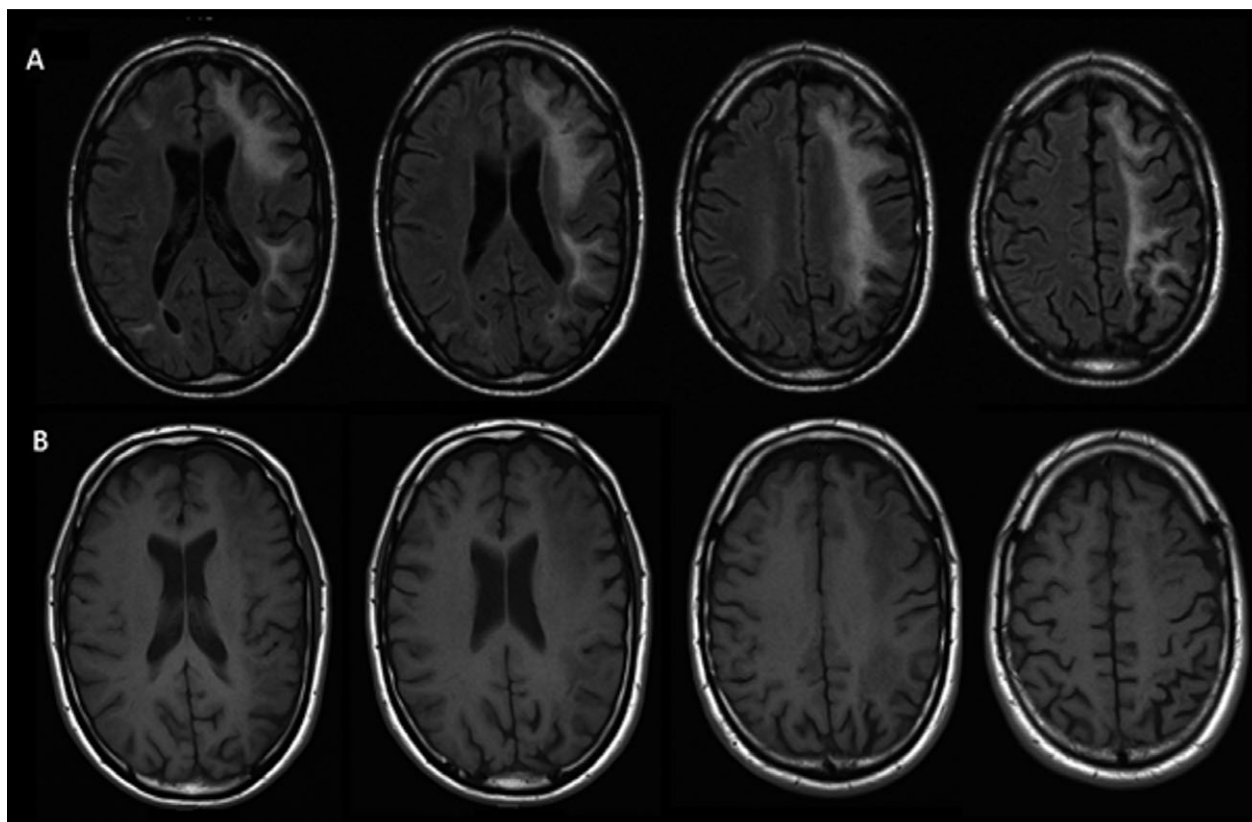

Figure 1. MRI images 4 months after first presentation. (A) Fluid-attenuated inversion recovery (FLAIR) MRI: large confluating asymmetric white matter hyperintensities lesions in the frontal and parietal lobes. (B) T1-gadolinium sequences without contrast enhancement.

times a day), and plasmapheresis.⁵ As deterioration continued the biopsy material was re-examined 7 months after symptom onset, in a tertiary center with extensive expertise on PML. The presence of foam cells, some bizarre astrocytes, and sporadic oligodendrocytes with ground glass appearance combined with the clinical course led to a revision of the diagnosis to PML, and the patient was started on mirtazapine (15 mg once daily). Unfortunately his condition was progressive and he died 9 months after the initial presentation due to cardiopulmonary complications of a bilateral pneumonia. Autopsy confirmed the diagnosis of PML. Macroscopy showed extensive white matter hyperintensities in both hemispheres, with focal gray glass lesions, suggestive for PML. Microscopy showed large white matter hyperintensities with prominent demyelination, and a granular tissue loss. Extensive reactive astrocytosis, and astrocytes with enlarged polymorph hyperchromatic nuclei were found, indicating a viral cytopathogenic effect. A few oligodendrocytes with enlarged nuclei, perivascular foamy macrophages, and some lymphocytic infiltration were seen.

Immunological assessment

After the diagnosis of PML an assessment of the capacity of cells isolated from the patient to respond to microbial stimuli was initiated. Peripheral blood mononuclear cells were isolated from blood collected from the patient, and stimulated with the TLR4-ligand lipopolysaccharide (*Escherichia coli* LPS 10 ng/mL), the TLR3-ligand PolyI:C (5 µg/mL), and a fungal stimulus (heat-killed *Candida albicans* 10⁵ microorganisms/mL). IFN γ production capacity was measured using an enzyme-linked immunosorbent assay.

Genetic analysis

Whole exome sequencing was performed as described earlier.^{6,7} In brief, DNA was isolated from whole blood, enriched with SureSelect v2 exome (Agilent Technologies, Santa Clara, CA) (50 Mb) and sequenced on SOLiD 4 (Life Technologies, Foster City, CA). Variants were called using high stringency settings and annotated with an in-house pipeline containing information from dbSNP134. Variant filtering was applied as previously reported; in brief, we only selected variants affecting coding exons, microRNAs, and canonical splice sites. Subsequently, synonymous variants were filtered out, and only rare variants (frequency of <0.25% in both dbSNP134 and our in-house database containing >2000 exomes) with high quality were reported (Table 1). All genes with rare nonsynonymous variants were systematically checked for involvement role in immunity; based on Gene Ontology terms, mouse knockout phenotypes, information from the

Table 1. Exome sequencing statistics and the filter settings applied to exclude noncoding, nonsynonymous, common, and low-quality variants.

Sample	PML patient
Total mapped bases (Gb)	5.5
On and near target (%)	82.0%
Median fold coverage	57.6
Average fold coverage	81.7
% Covered >onefold	94.1%
% Covered >10-fold	82.8%
% Covered >20-fold	74.5%
Total variants	35,322
Coding, canonical, microRNA	14,595
Nonsynonymous	7211
Rare variants <0.25% SNP, in-house exomes	188
Variant reads >5% and >25%	106
Variants in immune-related pathways	21
Associated with JCV (NCBI)	2 variants, 1 gene (<i>BAG3</i>)

PML, progressive multifocal leukoencephalopathy; *BAG3*, BCL2-associated athanogene 3; JCV, John Cunningham virus.

Kyoto Encyclopedia of Genes and Genomes or direct interaction with JCV according to NCBI (the latter was performed by searching for JCV in NCBI, and selecting for genes in humans).

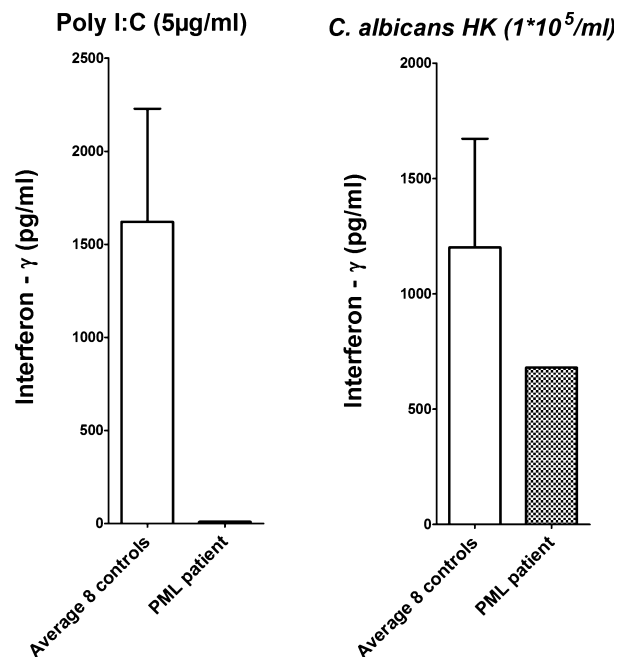

Figure 2. Interferon γ (IFN γ) production capacity was measured in the progressive multifocal leukoencephalopathy (PML) patient and compared with eight healthy controls upon stimulation with the TLR3 ligand PolyI:C (5 µg/mL) (left) and *Candida albicans* (1 × 10⁵ microorganisms/mL) (right). The PML patient showed a clear defect in IFN γ production upon PolyI:C stimulation compared to controls, whereas stimulation with *Candida* does not result in significant differences.

Table 2. Seventeen rare variants with association to immune system for the respective genes.

Selection criteria	Gene name	Gene component	mRNA change	Amino acid change	ExAC allele frequency	ExAC # of alleles/total	SIFT prediction	Polyphen prediction	PhyloP*	Grantham score
A(2), B	BAG3	Exon	230C>T	p.P77L	0.0002883	35/121,382	Tolerated	Benign	-0.157	98
A(2), B	BAG3	Exon	280A>T	p.I94F	0.000758	92/121,376	Deleterious	Probably damaging	2.098	21
B	CDC73	Exon	685A>G	p.R229G	0	0	Deleterious	Probably damaging	2.305	125
B	TP53BP2	Exon	808T>C	p.M399V	0.000239	29/121,318	Tolerated	Benign	2.459	21
B	CPN1	Exon	166C>A	p.E56X	0	0	N/A	N/A	0.354	1000
B	KDM5A	Exon	1885C>T	p.V629M	0.00002485	3/120,732	Deleterious	Possibly damaging	4.234	21
B	HYDIN	Exon	2804T>C	p.N935S	0	0	Not scored	Probably damaging	4.186	46
B	CBFA2T2	Exon	757G>A	p.G282S	0.000008237	1/121,404	Tolerated	Benign	1.669	56
B	NIPBL	Exon	3851A>G	p.N1284S	0.00002486	3/120,678	Deleterious	Benign	2.76	46
B	CALCR	Exon	396T>G	p.E132D	0	0	Deleterious	Benign	0.02	45
B	ATP7A	Exon	3107A>G	p.H1036R	0	0	Deleterious	Probably damaging	4.925	29
B, D	AHNAK	Exon	16255C>T	p.D5419N	0.0004119	50/121,374	Deleterious	Probably damaging	0.387	23
B, E, F	ITGA4	Exon	722A>G	p.K241R	0	0	Tolerated	Benign	-3.015	26
C	IFI16	Exon	494G>A	p.R165H	0.0001236	15/121,400	Tolerated	Benign	-3.32	29
D	KYNU	Exon	1303G>A	p.V435M	0	0	Deleterious	Probably damaging	3.041	21
E	ARRB1	Canonical SA site	N/A	N/A	0.000008239	1/121,376	N/A	N/A	5.068	0
F	LAMB3	Exon	2632G>A	p.R878C	0.00005767	7/121,396	Deleterious	Probably damaging	1.177	180

BAG3, BCL2-associated athanogene 3; JCV, John Cunningham virus. A, NCBI human gene name interaction with JCV and number of PubMed publications (N); B, mouse knockout phenotype "immune"; C, Gene Ontology term "virus"; D, Gene Ontology term "interferon"; E, Kyoto Encyclopedia of Genes and Genomes class "immune"; F, Kyoto Encyclopedia of Genes and Genomes class "infectious." PhyloP* relates to the amino acid conservation among 46 species. ExAC (Exome Aggregation Consortium¹⁰).

Results

Immunological assessment

While cytokine production upon stimulation with LPS and *C. albicans* was normal compared to eight healthy individuals. IFN γ production induced by PolyI:C was severely impaired in the patient versus control stimulation (Fig. 2). We were unable to perform extensive immunophenotyping of T-, B-, and NK-cell subpopulations as our patient deceased shortly after the diagnosis of PML.

Genetic analysis

Whole exome sequencing provided 5.5 Gb of mapped sequencing data, resulting in an average coverage of the exome of 81.7-fold. Standard variant filtering resulted in 106 rare, nonsynonymous, and canonical splice site variants. Only 17 genetic variants remained after filtering for genes with a possible role in immunity (Table 2). A genome-wide search in NCBI for genes associated with JCV interaction resulted in 21 genes. An overlap between these 21 genes, and the 106 rare variants resulted in one gene for which JCV interaction was described earlier^{8,9}; we found two very rare heterozygous variants in exon 2 of the *BAG3*. Cosegregation analysis within the family shows

that both unaffected parents carry one of the variants in a heterozygous state, and both variants are absent in the healthy brother (Fig. 3). The variants (p. P77L; p.I94F) have been reported at population allele frequencies of 0.029% and 0.076%, respectively. In addition, rare (<1%) homozygous protein-altering variants are only reported in 16 of >60,000 controls.¹⁰

Discussion

Although rare, similar cases of PML in apparently immunocompetent individuals have been reported.^{4,11,12}

Due to its variable demographics, presenting symptoms, and prognosis, the diagnosis of PML remains a challenge, especially in apparently immunocompetent individuals. The diagnosis can be strengthened by a positive PCR for JCV in the CSF, which has a high sensitivity and specificity. However, the severity of the immunosuppression seems to determine the accuracy of the available tests, as is illustrated by the low JCV DNA copy numbers in the CSF of highly active anti-retroviral therapy treated (HAART) HIV patients, as well as in nearly half of the multiple sclerosis patients treated with the monoclonal antibody natalizumab who were diagnosed with PML.^{13–15} Moreover, JCV PCR in CSF of PML cases with occult, minimal, or no detected immune suppression was often found negative.⁴ Also, substantial variability exists with

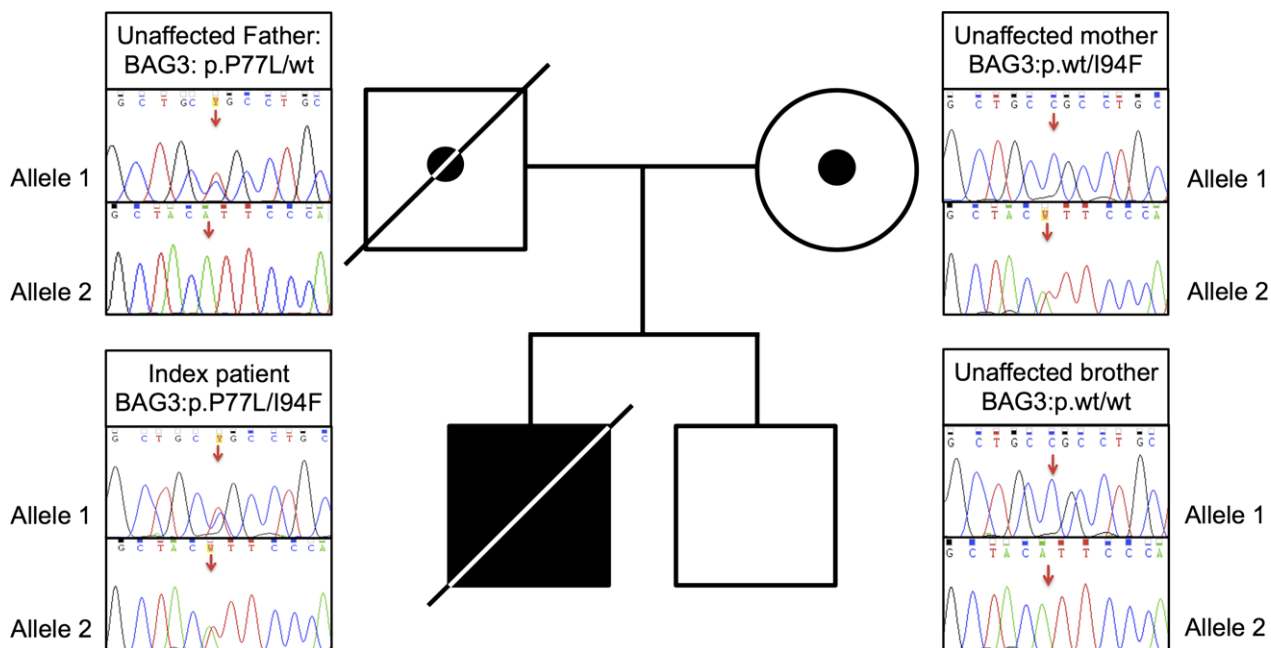

Figure 3. Family pedigree of our progressive multifocal leukoencephalopathy (PML) case; the unaffected parents were both carrier of one rare BCL2-associated athanogene 3 (*BAG3*) variant (paternal variant p.P77L, c.230C>T; maternal variants p.I94F, c.280A>T). The compound heterozygosity for these *BAG3* variants most likely affects the resistance against John Cunningham virus (JCV) in the index patient. Neither of the two variants is present in the unaffected brother.

regard to detection levels and consistency between laboratories even in testing the same sample set. If clinical suspicion remains high and JCV PCR in CSF is negative, a brain biopsy should therefore be performed. It is important to realize that JCV DNA is widespread in the brain of healthy adults and that the viral DNA load seems to increase in immunosuppressive conditions, as was observed in an autopsy study in HIV patients without PML (no clinical symptoms during life and no neuropathologic evidence of PML).¹⁶ Expression of viral proteins, which can be demonstrated by immunohistochemistry is, however, considered a pathognomonic sign of PML. In our case, viral DNA was found in the biopsy material, however, expression of viral proteins was not observed. Therefore, PML was initially not considered the most likely diagnosis in this immunocompetent patient.

Identifying factors that determine JCV reactivation in an immunocompetent patient will profoundly contribute to the understanding of pathogenesis of PML.¹⁷ Moreover, it might contribute to novel treatment options. IFN γ is an important cytokine in human antiviral cellular immune response. The observation that the IFN γ response in our patient was decreased after stimulation with PolyI:C, a synthetic TLR3 ligand used to simulate viral infections, suggests a specific deficit in the cellular antiviral immune response. Interestingly, IFN γ was recently reported to inhibit expression of JCV T-antigen, the major viral regulatory protein.¹⁸ In addition, this study showed a significant decrease of JCV DNA copies in cells upon IFN γ treatment *in vitro*. The observed IFN γ deficit is most likely an important factor in the pathogenesis of PML in our patient; whole exome sequencing was performed in order to identify any genetic defects that could contribute to this deficit. Compound heterozygous *BAG3* variants in our patient are worthy candidates for increased susceptibility to PML as *BAG3* is implicated in autophagy and apoptosis through intracellular protein control. It was previously shown that overexpression of *BAG3* results in a decrease of the JCV replication, and reduced T-antigen expression through autophagic degradation, thereby controlling the JCV lytic cycle and its interaction with host cells.⁹ Although it remains speculative, the observed genetic variants in *BAG3* might compromise the response against JCV T-antigen in our patient, leading to insufficient IFN γ production, and subsequently PML.

Obviously this case report has several limitations and the results should be interpreted with caution. First, although the segregation analysis showed an autosomal recessive inheritance, the family is rather small, which makes the pathogenicity uncertain. Validating our findings in other cases is therefore crucial, however, due to the rarity of PML in apparent immunocompetent patients this remains extremely challenging. We took up this challenge and performed genetic testing for *BAG3* variants in

two previously reported apparent immunocompetent PML cases.^{11,12} Unfortunately, no *BAG3* variants were discovered in these patients. Given the number of factors suggested to be involved in the reactivation of JCV in order to develop PML and therefore increased heterogeneity between these patients, this might not be surprising.^{17,19} In addition to the genetic variants in *BAG3*, we also provide evidence for low IFN γ levels in this case. However, a possible association between the IFN γ deficit and the *BAG3* variants remains to be shown.

This case report shows that specific defects in the IFN γ production upon stimulation may be present in PML patients without known immune deficits. Patients suspected of PML without immunosuppression should, in addition to regular immunologic screening, be tested for IFN γ deficiency to confirm our findings. In these conditions treatment with IFN γ might potentially be an option for PML, similar to other conditions treated with recombinant IFN γ .²⁰

Acknowledgments

The authors thank Professor Halvor Naess, Neurologist in the Haukeland University Hospital, Norway, and Professor Jan O. Aasly, Neurologist in the St. Olavs Hospital, Norway, for their willingness and effort to send us DNA samples of their apparently immunocompetent PML cases. P. A. was supported by a grant from the Nijmegen Institute for Molecular Life Sciences; F. L. V. and A. H. were supported by Veni grants of The Netherlands Organisation for Scientific Research; M. G. N. was supported by a Vici grant of The Netherlands Organisation for Scientific research and an ERC Consolidator Grant (#310372).

Author Contributions

N. M. K., P. A., and I. W. M. U. drafted the manuscript. N. M. K., I. W. M. U., F. L. V., and B. A. J. were involved in the clinical treatment of the patient. P. A. and A. H. performed the genetic analysis. M. G. N. and F. L. V. organized the cytokine analysis. M. G. N. and A. H. were responsible for the laboratory supervision. All authors reviewed the manuscript.

Conflict of Interest

None declared.

References

1. Tan CS, Korallnik IJ. Progressive multifocal leukoencephalopathy and other disorders caused by JC virus: clinical features and pathogenesis. *Lancet Neurol* 2010;9:425–437.

2. Clifford DB, DeLuca A, Simpson DM, et al. Natalizumab-associated progressive multifocal leukoencephalopathy in patients with multiple sclerosis: lessons from 28 cases. *Lancet Neurol* 2010;9:438–446.
3. Gheuens S, Pierone G, Peeters P, Korálnik IJ. Progressive multifocal leukoencephalopathy in individuals with minimal or occult immunosuppression. *J Neurol Neurosurg Psychiatry* 2010;81:247–254.
4. Kastrup O, Görlicke S, Kretzschmar H, et al. Progressive multifocal leukoencephalopathy of the brainstem in an immunocompetent patient – JC and BK polyoma-virus coinfection? A case report and review of the literature. *Clin Neurol Neurosurg* 2013;115:2390–2392.
5. Bastiaans DET, van Uden IWM, Ruiterkamp RA, de Jong BA. Removal of valproic acid by plasmapheresis in a patient treated for multiple sclerosis. *Ther Drug Monit* 2013;35:8–10.
6. de Ligt J, Willemsen MH, van Bon BWM, et al. Diagnostic exome sequencing in persons with severe intellectual disability. *N Engl J Med* 2012;367:1921–1929.
7. Arts P, Plantinga TS, van den Berg JM, et al. A missense mutation underlies defective SOCS4 function in a family with autoimmunity. *J Intern Med* 2015;278:203–210.
8. Basile A, Darbinian N, Kaminski R, et al. Evidence for modulation of BAG3 by polyomavirus JC early protein. *J Gen Virol* 2009;90:1629–1640.
9. Sariyer IK, Merabova N, Patel PK, et al. Bag3-induced autophagy is associated with degradation of JCV oncoprotein, T-Ag. *PLoS One* 2012;7:e45000.
10. Exome Aggregation Consortium (ExAC), Cambridge, MA. Available at: <http://exac.broadinstitute.org> (accessed April 2015).
11. Johansen KK, Torp SH, Rydland J, Aasly JO. Progressive multifocal leukoencephalopathy in an immunocompetent patient? *Case Rep Neurol* 2013;5:149–154.
12. Naess H, Glad S, Storstein A, et al. Progressive multifocal leukoencephalopathy in an immunocompetent patient with favourable outcome: a case report. *BMC Neurol* 2010;10:32.
13. Marzocchetti A, Di Giambenedetto S, Cingolani A, et al. Reduced rate of diagnostic positive detection of JC virus DNA in cerebrospinal fluid in cases of suspected progressive multifocal leukoencephalopathy in the era of potent antiretroviral therapy. *J Clin Microbiol* 2005;43:4175–4177.
14. Ryschkewitsch CF, Jensen PN, Monaco MC, Major EO. JC virus persistence following progressive multifocal leukoencephalopathy in multiple sclerosis patients treated with natalizumab. *Ann Neurol* 2010;68:384–391.
15. Wang Y, Kirby JE, Qian Q. Effective use of JC virus PCR for diagnosis of progressive multifocal leukoencephalopathy. *J Med Microbiol* 2009;58:253–255.
16. Bayliss J, Karasoulos T, McLean CA. Immunosuppression increases JC polyomavirus large T antigen DNA load in the brains of patients without progressive multifocal leukoencephalopathy. *J Infect Dis* 2013;207:133–136.
17. Wollebo HS, White MK, Gordon J, et al. Persistence and pathogenesis of the neurotropic polyomavirus JC. *Ann Neurol* 2015;77:560–570.
18. De-Simone FI, Sariyer R, Otalora Y-L, et al. IFN-gamma inhibits JC virus replication in glial cells by suppressing T-antigen expression. *PLoS One* 2015;10:e0129694.
19. Ferenczy MW, Marshall LJ, Nelson CDS, et al. Molecular biology, epidemiology, and pathogenesis of progressive multifocal leukoencephalopathy, the JC virus-induced demyelinating disease of the human brain. *Clin Microbiol Rev* 2012;25:471–506.
20. Marciano BE, Wesley R, De Carlo ES, et al. Long-term interferon-gamma therapy for patients with chronic granulomatous disease. *Clin Infect Dis* 2004;39:692–699.