

JOURNAL OF CLINICAL AND HEALTH SCIENCES

EDITORIAL

Medical Education and Practice in Malaysia, Quo Vadis?

Mohammed Fauzi Abdul Rani

Dean, Faculty of Medicine, Universiti Teknologi MARA (UiTM), Selangor, Malaysia

As of June 2016 there are 28 medical schools [1] in both private and public sectors in Malaysia offering more than twice as many programs [2] with yearly graduates of about 4500 including those that graduated from overseas. This magnitude is beyond the usual capacity of Ministry of Health (MOH) that is entrusted to accord preregistration training posts to the graduates as the whole process of allocation to available places in public hospitals nationwide is painfully slow. It is already a tragedy having to wait 6 months on average for a placement but words that a delay for up to a year can occur is totally unacceptable when the actual training places available at grade DU41 preregistration house officers is said to be more than the graduate number [3]. Delay can be detrimental to the training itself because waiting is a waste of talent and potential, a disincentive to a young aspirant, tacitly is a testimony of system failure and deprives the public of highly trained graduates to serve in our healthcare system that ironically suffers from chronic and ever growing wait but yet we have excess medical graduates. Some of them have taken a simple and quick route out of the mess by migrating to our neighbours near and far, not entirely their faults, but their thresholds to despair seem very low indeed. The need for a speedy and right solution to the delay is long overdue and this is nothing more than what the public and the young doctors deserve.

How did we get to this? Not unexpectedly but the magnitude stemmed from the unusually large number of *Sijil Pelajaran Malaysia* (SPM; Malaysia Certificate of Education) leavers that opted to study medicine, in part made easy by the many medical schools in the country and those that have been accredited abroad. This was augmented by the constant reminder of the need for more doctors, parental or hype

pressure perhaps for whatever reasons, and also the ease with which scholarships were available to study medicine. The principle driver for the whole mess was money initiated by those who wish to make profits under these “fortunate” circumstances [4]. The resulting deluge of medical graduates clogged the system up and unfortunately created many of the unnecessary challenges that we face today. Paradoxically despite this excess our doctor population ratio is still lower than the Organization for Economic Cooperation and Development (OECD) average and our more prosperous neighbour in the south. These veiled and unscrupulous drivers are addressing the gap in ratio with such a speed that it strains the system to almost breaking point and had somewhat ruffled both Ministry of Higher Education (MOHE) and MOH.

The doctor number that we need should ideally be planned or rather managed at this point and this can only be done by addressing all the factors that had led us to this. For a start we should look at the basic question of what the country needs in the future (2020 and beyond) and then work backwards. This sounds simple enough but in practice this is where the challenge lies. Two ministries MOH and MOHE are both looking at the issue albeit with different focus but inevitably with some overlapping jurisdiction. The MOH concerns with the nation’s health issues and MOHE deals with medical education and consequently doctor number, although seemingly separate but in actual fact they will converge. Whatever the number of medical students approved at Malaysian Qualifications Agency (MQA) / Malaysian Medical Council (MMC) or sponsored by *Jabatan Perkhidmatan Awan* (JPA; Public Services Department) /MOHE the final tally in five years will be the medical graduates that will have to be allocated to training places. Too many medical

graduates too soon appear to be the main problem and therefore it is high time that we try to regulate the number that goes into training. Immediate actions are required too to restore public confidence in the light of unsympathetic media comments. This includes policies that require hard choices such as derecognizing some foreign medical schools in the archaic list of schedule 2 and introducing the right to practice examination for those who have graduated from abroad. Both can regulate number and consequently emphasize quality.

The next challenge is the specialist number now that doctor number at lower grades will address the gap in ratio in time. Although a lot has improved but by most estimates the number of specialists must double to take up the challenges of a developed nation status and we need to add to this the question of disparity (uneven number by specialty) and geographical mal-distribution, unfortunately the issues remain despite numerous incentives introduced by MOH over the years. An easier question of churning up specialist number can be addressed rather immediately because we have a robust, economical, and internationally respected system within our midst that is the Master in Medicine (MMED). But when the issue of increasing the specialist number is debated, the discourse mystically takes a pathetic course to the times when postgraduate medicine began in the country in the 60s, a return to our colonial ancestry for training opportunities and supervision. When postgraduate medicine first started we indeed relied heavily on the hospitals in the United Kingdom (UK) and their college exams but these are things of the past. Except for stated and specific niche areas for training and education, or occasional exception, by and large we have existed and trained our specialist independently from the system in the UK for more than three decades. For the record, to date more than 8000 specialists have graduated from MMED system and for a rapidly growing Malaysia this number is huge. Especially so for the surgical based specialties that are the most challenging to train and in all domains the surgeons have been at par with the very best in the world. In fact from our own survey, MMED trained specialists are the backbone of doctors that service the public hospitals and clinics in Malaysia.

Despite this apparent regression, the universities that offer MMED are in the process of institutionalizing the training pathway and system to maintain the quality and improve the process further. Steps are taken to formalize the training pathway via MQA and MOHE to reinforce public perception of the system and in preparation for soon to be implemented trade and economic liberalization in ASEAN. For practical purposes the MMED system essentially has two types; one that is based on the presence of the faculty's own teaching hospital and the other on the absence of one and thus reliance on the state hospital as the faculty's affiliated teaching hospital. Both models have achieved success and maintained the quality and competency required by a robust comprehensive assessment system that includes standardized examinations attended by a wide selection of examiners in the country and abroad. In the next 5 years or so, the training environment to some extent the MMED will undergo a significant change with the completion of another 7 teaching hospitals and the incorporation of a consortium of university teaching hospitals. With an estimated number of nearly 10000 tertiary care beds at peak activity this will provide an excellent opportunity to train more specialists and partake in subspecialty training. This includes research and teaching activities that will enhance the return on investment to the public.

Based on the cumulative years of experience and a much more organized MQA the future of medical education for both undergraduate and postgraduate looks very promising indeed but the main lingering issues in both must be addressed. For undergraduate medicine the need to maintain a robust and stringent control on quality is paramount and data shows that the emphasis of this is mainly on graduates from some foreign medical schools because the local ones are subject to very stringent accreditation exercise and compliance audit, therefore quality is assured. Another strategy to achieve this is the introduction of fitness to practice examination for foreign medical school graduates. Both will help control number. The main issue that is affecting postgraduate education is the need to institutionalize the MMED for the future and the creation of teaching hospitals consortium by working closely with MQA and MOHE. This will ensure the best deal for the public. The future is in our hands.

REFERENCES

1. The list of medical institutions. Available at: <http://www.mmc.gov.my/v1/index.php/list-of-medical-institution-2?resetfilters=0&clearordering=0&clearfilters=0>. Accessed 15 May 2016.
2. Malaysian qualifications register. Available at: <http://www.mqa.gov.my/mqr/>. Accessed 1 May 2016.
3. Nation. Restriction on new medical courses to ensure quality of junior doctors. The Star Online. 28April2016. <http://www.thestar.com.my/news/nation/2016/04/28/freeze-extended-by-five-years-restriction-on-new-medical-courses-to-ensure-quality-of-junior-doctors/>. Accessed 28 April 2016
4. Rani MF. The big business of undergraduate medical training. *Int Med J Malaysia*. 2012; 11(1):1-3.

Role of Cardiac MRI in Detecting Familial Hypertrophic Cardiomyopathy: Review

Marymol Koshy, Bushra Johari, Mohd Farhan Hamdan, Mohammad Hanafiah

Medical Imaging Unit, Faculty of Medicine, Universiti Teknologi MARA (UiTM), Selangor, Malaysia

Received

5th January 2016

Received in revised form

3rd May 2016

Accepted

23rd May 2016

Corresponding author:

Associate Professor Dr Marymol Koshy,

Medical Imaging Unit,
Faculty of Medicine,
Sungai Buloh Campus,
Universiti Teknologi MARA (UiTM),
Sungai Buloh,

47000 Selangor,
Malaysia.

Email: marymolkoshy@yahoo.com.sg

ABSTRACT

Hypertrophic cardiomyopathy (HCM) is a global disease affecting people of various ethnic origins and both genders. HCM is a genetic disorder with a wide range of symptoms, including the catastrophic presentation of sudden cardiac death. Proper diagnosis and treatment of this disorder can relieve symptoms and prolong life. Non-invasive imaging is essential in diagnosing HCM. We present a review to deliberate the potential use of cardiac magnetic resonance (CMR) imaging in HCM assessment and also identify the risk factors entailed with risk stratification of HCM based on Magnetic Resonance Imaging (MRI).

KEYWORDS: Hypertrophic cardiomyopathy (HCM), Magnetic Resonance Imaging (MRI), Sudden Cardiac Death (SCD), Late gadolinium enhancement (LGE), Phenotypes, Left ventricular hypertrophy (LVH), Left ventricular outflow obstruction (LVOT), Risk Stratification

INTRODUCTION

One of the most common inheritable cardiac disorders is hypertrophic cardiomyopathy (HCM) with an approximated prevalence of 1:500 in the general population [1]. Penetrance tends to remain incomplete as it increases with age. HCM is inherited as a mendelian autosomal dominant trait in approximately 50 – 60 % of cases, which to date has more than 600 mutations identified in sarcomeric genes [2, 3]. However, autosomal recessive, X-linked, and mitochondrial (matrilinear) patterns of inheritance can also occur [3]. Like some inherited cardiomyopathies HCM reveals marked phenotypic variability that occur even within the families.

HCM may be defined as segmental or diffuse left ventricular (LV) hypertrophy in a hyperdynamic and nondilated chamber but with absence of other cardiac or systemic diseases which are able to produce the degree of hypertrophy that is evident [3]. The major characteristics of HCM include fibrosis, myocyte disarray and arcane cardiac hypertrophy. The histopathologic hallmarks of HCM is myofibrillar

disarray and myocyte with a haphazard or non-linear arrangement of myocytes on light microscopy [4]. Another histopathological finding is an abnormal dysplasia of the intramural coronary arterioles occurring due to increased pressure from adjacent hypertrophic myocytes.

Due to the genetic diversity together with modifier genes and environmental factors there is a wide range of penetrance and phenotypic expression, the most common pattern being the asymmetric involvement of the interventricular septum. In majority of cases HCM can be phenotypically expressed either in early adulthood or even adolescence. Although it has been seen that in certain phenotypes, age-related penetrance is becoming increasingly recognized whereby there can be delayed emergence of left ventricular hypertrophy (LVH) in midlife and beyond [5].

Although there is a wide range of clinical manifestation for HCM, the most common features of the disease are systolic with or without diastolic dysfunction, left ventricular outflow tract obstruction

(LVOTO), supraventricular/ventricular arrhythmias and even sudden cardiac death (SCD).

The clinical and electrocardiography findings of HCM are diverse and nonspecific. This is where non-invasive imaging modalities such as cardiac magnetic resonance (CMR) can contribute in not only detecting HCM but also comprehend the pathophysiology. CMR has various roles in the evaluation of HCM, and these include: diagnosing the disease, characterization of its phenotype, assessing the cardiac function, determining whether or not there is dynamic obstruction and classifying the disease severity. It can also be used as a guide for suitable therapy, risk stratification and screening tool for the family.

The diagnosis of HCM traditionally relied on clinical manifestations and transthoracic echocardiography (TTE) in identifying unexplained LVH in a non-dilated LV cavity. Other supporting features on imaging include LVOTO and/or systolic anterior motion (SAM) of the mitral valve. Due to certain technical limitations and the highly variable nature of HCM phenotypic expression, TTE assessment is unable to confidently establish or refute a diagnosis of HCM. TTE can underestimate the degree of LVH which can delay proper treatment and prevent sudden cardiac death [6].

Not only can CMR distinguish HCM from other causes of LVH but it can reliably establish the diagnosis and hence help identify those at risk of SCD. Using steady-state free precession (SSFP) pulse sequence, CMR allows multiplanar imaging where the entire myocardium is covered. Hence allowing a better depiction in the distribution and array of LVH. These sequences also allow excellent contrast between the endocardium and blood pool. Using late gadolinium enhancement (LGE) images presence of myocardial fibrosis or scarring can provide further information on tissue characterization. Aside from that stress cardiac MRI can be used to evaluate the state of the myocardial blood flow.

In majority of HCM patients, septal hypertrophy can directly cause LVOTO, but LVOTO may also be seen in the presence of minimal septal thickening as the result of variant papillary muscle and subvalvular anatomy which highlights the importance

of accurate anatomical assessment [7]. Patients with HCM have shown to have a higher incidence of anomalous papillary muscles including bifid and accessory papillary muscles, as well as antero-apical papillary muscle displacement. In 10 – 15 % of HCM patients, there is focal segmental LVH typically limited to the posterior septum, anterolateral free wall or even the apex, which are technically challenging areas for TTE, due to limitations of imaging windows [6].

CMR has a useful role in surgery, in the pre-operative planning for patients undergoing surgical myectomy where echocardiographic images have found to be suboptimal. It can assist patients with multiple levels of LV obstruction, such as those with mid-cavity and LVOTO and also in those with abnormalities of the right ventricular outflow tract (RVOT). Following surgery, CMR can identify the area of scarring and regression of the myocardium. In addition, it can calculate the sum of tissue necrosis caused by septal alcohol ablation.

In past few years MRI is now established as a useful adjunct to TTE owing to its unrestricted field of view, more accurate assessment of LV wall thickness, mass, volumes and function and its ability to provide non-invasive assessment of myocardial fibrosis. Due to the growing evidence-based practice most cardiac imaging centres now routinely perform CMR in all new patients with suspected HCM as endorsed by the American Society of Echocardiography 2011 consensus guidelines [8].

Cardiac MRI Technique

Standard HCM protocol with addition of flow sensitive sequences and stress perfusion imaging in selected cases can be used to help diagnose HCM.

Steady State Free Precession (SSFP) Sequences

Cine imaging with bright blood SSFP sequences produces high definition of the blood pool-myocardium interface and forms the basis of morphological assessment. SSFP images in standardised 2-, 3- and 4-chamber planes also provide additional morphological assessment. Cine sequences imaged in the short axis plane which are acquired from the base to the apex allows identification and

measurement of hypertrophied regions, ejection fraction, LV volumes, and LV mass (with semi-automated post processing software). LGE imaging provides non-invasive tissue characterization by identification of HCM associated interstitial and replacement fibrosis.

Late Gadolinium Enhancement in HCM

LGE has been recognised in many disease processes involving the myocardium including myocardial infarction, myocarditis and cardiomyopathy. The precise pathophysiology of LGE in HCM remains unclear. There are two hypothesis: some studies suggests that LGE may be due to a pathophysiologic cascade where repetitive bouts of microvascular ischemia occurs from replacement fibrosis due to myocyte cell death and repair as a result of structurally abnormal intramural coronary arteries. Another hypothesis proposes that the increased myocardial connective tissue deposition can be directly caused by the causative sarcomeric gene mutations [7].

The most commonly seen LGE pattern in HCM is the patchy mid-wall-type enhancement which is characteristically most evident within the segments which are severely hypertrophied [9] (Figure 1). LGE usually involves the interventricular septum, particularly the right ventricular insertion points and anteroseptal mid to basal segments [7].

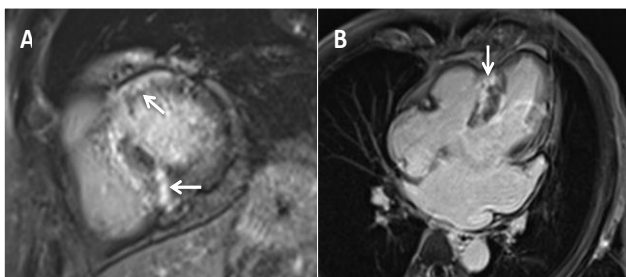

Figure 1 Extensive patchy diffuse mid wall hyperenhancement in the hypertrophied parts (arrow) involving non-coronary distribution.

Studies have shown that a higher frequency of ventricular extrasystoles, non-sustained and induced VTs are likely to develop in patients with LGE [10].

Phase Velocity Flow Mapping Sequences

To calculate the peak velocity of blood flow through the LVOT, phase velocity flow mapping sequences

can be employed. This is done in the cases where there is left ventricular outflow tract obstruction (LVOTO). The drawback is proper aligning of the imaging plane in order to attain the highest flow velocities which is not only inclined to error but is time-consuming as well. Accurate quantification of turbulent flow can be difficult because of signal loss and intravoxel dephasing due to phase offset errors. Hence for quantification of LVOTO Doppler echocardiography is the modality of choice.

Disease Characterization

HCM phenotypes

Phenotypic heterogeneity causes great variability in the imaging appearances of HCM which can present significant diagnostic challenges when trying to establish the diagnosis [11]. HCM can involve any part of the left ventricle. The commonest HCM phenotype is asymmetric septal hypertrophy. The other variants of HCM include apical, symmetric or concentric, midventricular, noncontiguous, masslike, reverse-curve and sigmoid HCMs. MRI is useful in these variants due to its complete unrestricted coverage of the LV, especially when disease is confined to just a few myocardial segments separated by regions of normal wall thickness. The diagnosis of HCM can be made when there is a LV wall thickness which is equal to or more than 15mm in the end-diastolic phase. In HCM cases involving a limited number of LV segments the LV mass will often be within the normal range.

Right ventricular hypertrophy has been seen in 15 – 20 % of patients with HCM and most often affects the mid-to-apical portion of the right ventricle, often contiguous with LVH. There are sporadic case reports of HCM causing right ventricular outflow tract obstruction [12].

Asymmetric (Septal) HCM

The most common form of HCM is the asymmetric HCM and accounts for approximately 60 – 70 % of cases [3]. The diagnosis for this form of the disease is made when: 1) the septal thickening is equal to or more than 15 mm or 2) when the ratio between the thickness of the septal wall and the inferior wall of the left mid-ventricular myocardial wall is more than 1.5

(Figure 2). In this HCM phenotype the hypertrophy is characteristically seen in the anteroseptal portion of the myocardium.

Clinically it is crucial to differentiate between the obstructive and nonobstructive HCM. This is done by determining whether there is a gradient between the LVOT and the aorta whereby the patient is both at rest

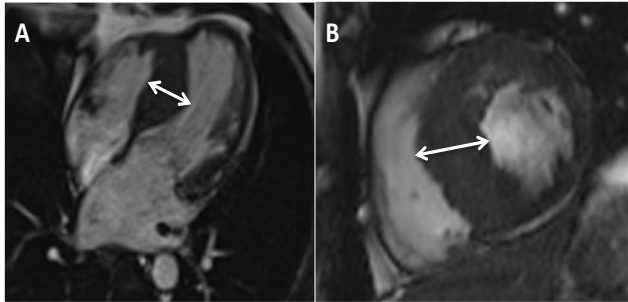

Figure 2 Depiction of asymmetrical septal hypertrophy (arrowhead) SSFP in four chamber (Fig A) and short axis views (Fig B).

and/or on exertion [3]. About 20 – 30 % of those with this form of the disease have systolic anterior motion (SAM) of the mitral valve leaflet and mid-systolic contact with the interventricular septum (Figure 3) [13]. Mitral regurgitation can be present occurring because of SAM and inadequate leaflet apposition. SAM is not only seen in HCM as it can also occur in patients following mitral valve repair or dysfunction, hypertensive hearts, diabetes mellitus, and acute myocardial infarction. SAM of the mitral leaflets can be clearly demonstrated on cine imaging sequences.

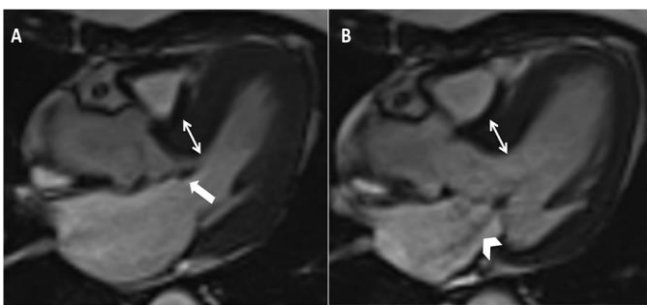

Figure 3 Cine steady-state free precession 3-chamber view shows asymmetric septal hypertrophy (double arrowhead). The left ventricular outflow tract is narrow due to SAM of the anterior leaflet of the mitral valve (arrow). A jet (arrowhead) due to mitral regurgitation is seen.

Apical HCM

In apical hypertrophic cardiomyopathy the myocardial hypertrophy is predominantly in the LV apex [12]. The criteria for diagnosing this form of the disease is either

an apical myocardial thickening greater than 15mm or a 1.3 – 1.5 ratio of apical to basal LV myocardial thickness [14, 15]. On vertical long axis view at end-diastole due to localized apical hypertrophy, the LV cavity can be seen at times to have a “spade-like” shape. MRI has proven clinical utility in its diagnosis and characterization as this HCM subtype can be overlooked on TTE due to acoustic window limitations.

Symmetric HCM (Concentric HCM)

The diagnostic criteria for symmetric or concentric HCM is a symmetric/concentric increase of the LV myocardium with markedly reduced cavity with no sign of a secondary cause. This type of HCM should be differentiated from causes of symmetric LV hypertrophy, like sarcoidosis, amyloidosis, Anderson-Fabry disease, athletic remodeling and the adaptive pattern of myocardial hypertrophy secondary to hypertension or aortic stenosis.

Midventricular HCM

A rare form of asymmetric HCM is midventricular HCM which is characterized by hypertrophy which occurs in the mid third of the LV myocardium and the systolic apposition of the mid myocardial wall [12]. The detection of this variant is important as it is linked with myocardial necrosis, systemic embolism, ventricular arrhythmias and apical aneurysm. Apical aneurysm is believed to be a result of chronically increased systolic pressures occurring in the apex as a result of midventricular obstruction.

Masslike HCM

Masslike HCM displays masslike hypertrophy due to focal segmental fibrosis and myocardial disarray [12]. This has to be differentiated from myocardial based tumours, such as a fibroma. In masslike HCM the homogenous signal intensities and perfusion characteristics of adjacent normal myocardium are identical, as opposed to tumours which show heterogenous signal intensity and perfusion that differs from the rest of the LV myocardium. The enhancement pattern following intravenous contrast also differs in the tumours. Myocardial tagging using SSFP technique can be helpful in distinguishing masslike HCM from a tumour [16].

Noncontiguous HCM

MR imaging is useful in providing a diagnosis of noncontiguous HCM. Noncontiguous HCM manifests as hypertrophic segments that are separated by areas of normal myocardium. It consists of a pattern where there are sudden changes of the myocardial thickness next to portions of normal myocardium creating a “lumpy-bumpy” appearance. This variant can be overlooked or underestimated at echocardiography.

Reverse-Curve HCM and Sigmoid HCM

The reverse-curve and the sigmoid HCM, are categorized by septal morphologic subtypes based on long-axis views acquired at end diastole on echocardiography [17]. The reverse-curve HCM type is frequently linked with hypertension, increased LVOT pressure, and family history of sudden cardiac death. The characteristics of sigmoid HCM is a basal septal bulge which is usually isolated producing a sigmoid septal shape. Sigmoid HCM has a tendency to occur in elderly patients.

Risk Stratification

Criteria for HCM risk stratification on cardiac MRI include LV myocardial thickness, LV dilatation with reduced ejection fraction, fibrosis, LVOT obstruction and perfusion defect.

New Developments in CMR Imaging

Newer developments in CMR imaging such as MR spectroscopy and myocardial tagging have been studied, however their clinical application still remains undecided.

MR spectroscopy with 31-phosphorus showed altered myocardial energy metabolic profile in HCM which correlated with LGE severity. Perhexiline, a modulator of substrate metabolism was then seen to correct diastolic dysfunction, improve cardiac energetic impairment and exercise capacity in symptomatic HCM patients [18].

Myocardial tagging quantifies parameters such as strain, strain rate and torsion. Studies in HCM have shown, strain is reduced in hypertrophied myocardial segments and is inversely related to severity [19].

CONCLUSION

CMR imaging is a robust imaging modality for distinguishing various types of HCM and for differentiating from other cardiomyopathies. It is also a strongly recommended imaging modality for risk stratification in selected HCM patients.

Conflicts of Interest

Authors declare none.

REFERENCES

1. Maron BJ, Maron MS. Hypertrophic Cardiomyopathy. *Lancet* 2013; 381: 242-55.
2. Bos JM, Towbin JA, Ackerman MJ. Diagnostic, prognostic, and therapeutic implications of genetic testing for hypertrophic cardiomyopathy. *J Am Coll Cardiol*. 2009; 54(3): 201-11.
3. Maron BJ, McKenna WJ, Danielson GK, Kappenberger LJ, Kuhn HJ, Seidman CE, Shah PM, Spencer WH 3rd, Spirito P, Ten Cate FJ, Wigle ED; Task Force on Clinical Expert Consensus Documents. American College of Cardiology; Committee for Practice Guidelines. European Society of Cardiology. American College of Cardiology/European Society of Cardiology clinical expert consensus document on hypertrophic cardiomyopathy: a report of the American College of Cardiology Foundation Task Force on Clinical Expert Consensus Documents and the European Society of Cardiology Committee for Practice Guidelines. *J Am Coll Cardiol*. 2003; 42(9): 1687–713.
4. Judge DP, Johnson NM. Genetic evaluation of familial cardiomyopathy. *J Cardiovasc Transl Res*. 2008; 1(2): 144-54.
5. Soor GS, Luk A, Ahn E, Abraham JR, Woo A, Ralph-Edwards A, Butany J. Hypertrophic cardiomyopathy: current understanding and treatment objectives. *J Clin Pathol*. 2009; 62(3): 226–35.
6. Hoey ET, Ellassaly M, Ganeshan A, Watkin RW, Simpson H. The role of magnetic resonance imaging in hypertrophic cardiomyopathy. *Quant Imaging Med Surg*. 2014; 4(5): 397-406.
7. Schulz-Menger J, Abdel-Aty H, Busjahn A, Wassmuth R, Pilz B, Dietz R, Friedrich MG. Left

- ventricular outflow tract planimetry by cardiovascular magnetic resonance differentiates obstructive from non-obstructive hypertrophic cardiomyopathy. *J Cardiovasc Magn Reson.* 2006; 8(5): 741-6.
8. Nagueh SF, Bierig SM, Budoff MJ, Desai M, Dilsizian V, Eidem B, Goldstein SA, Hung J, Maron MS, Ommen SR, Woo A; American Society of Echocardiography; American Society of Nuclear Cardiology; Society for Cardiovascular Magnetic Resonance; Society of Cardiovascular Computed Tomography. American Society of Echocardiography clinical recommendations for multimodality cardiovascular imaging of patients with hypertrophic cardiomyopathy: Endorsed by the American Society of Nuclear Cardiology, Society for Cardiovascular Magnetic Resonance, and Society of Cardiovascular Computed Tomography. *J Am Soc Echocardiogr.* 2011; 24(5): 473-98.
 9. Rubinshtein R, Glockner JF, Ommen SR, Araoz PA, Ackerman MJ, Sorajja P, Bos JM, Tajik AJ, Valeti US, Nishimura RA, Gersh BJ. Characteristics and clinical significance of late gadolinium enhancement by contrast enhanced magnetic resonance imaging in patients with hypertrophic cardiomyopathy. *Circ Heart Fail.* 2010; 3(1): 51-8.
 10. Machii M, Satoh H, Shiraki K, Saotome M, Urushida T, Katoh H, Takehara Y, Sakahara H, Ohtani H, Wakabayashi Y, Ukigai H, Tawarahara K, Hayashi H. Distribution of late gadolinium enhancement in end-stage hypertrophic cardiomyopathy and dilated cardiomyopathy: differential diagnosis and prediction of cardiac outcome. *Magn Reson Imaging.* 2014; 32(2):118-24.
 11. Maron MS, Maron BJ, Harrigan C, Buross J, Gibson CM, Olivetto I, Biller L, Lesser JR, Udelson JE, Manning WJ, Appelbaum E. Hypertrophic cardiomyopathy phenotype revisited after 50 years with cardiovascular magnetic resonance. *J Am Coll Cardiol* 2009; 54(3): 220-8.
 12. Hansen MW, Merchant N. MRI of hypertrophic cardiomyopathy: part I, MRI appearances. *AJR Am J Roentgenol.* 2007; 189(6): 1335-43.
 13. Elliott P, McKenna WJ. Hypertrophic cardiomyopathy. *Lancet.* 2004; 363(9424): 1881-91.
 14. Moon JC, Fisher NG, McKenna WJ, Pennell DJ. Detection of apical hypertrophic cardiomyopathy by cardiovascular magnetic resonance in patients with non-diagnostic echocardiography. *Heart* 2004; 90(6): 645-9.
 15. Suzuki J, Shimamoto R, Nishikawa J, Yamazaki T, Tsuji T, Nakamura F, Shin WS, Nakajima T, Toyo-Oka T, Ohotomo K. Morphological onset and early diagnosis in apical hypertrophic cardiomyopathy: a long term analysis with nuclear magnetic resonance imaging. *J Am Coll Cardiol.* 1999; 33(1): 146-51.
 16. Bergey PD, Axel L. Focal hypertrophic cardiomyopathy simulating a mass: MR tagging for correct diagnosis. *AJR Am J Roentgenol.* 2000; 174(1): 242-4.
 17. Binder J, Ommen SR, Gersh BJ, Van Driest SL, Tajik AJ, Nishimura RA, Ackerman MJ. Echocardiography-guided genetic testing in hypertrophic cardiomyopathy: septal morphological features predict the presence of myofibrillar mutations. *Mayo Clin Proc.* 2006; 81 (4): 459-67.
 18. Abozguia K, Elliott P, McKenna W, Phan TT, Nallur-Shivu G, Ahmed I, Maher AR, Kaur K, Taylor J, Henning A, Ashrafian H, Watkins H, Frenneaux M. Metabolic modulator perhexiline corrects energy deficiency and improves exercise capacity in symptomatic hypertrophic cardiomyopathy. *Circulation.* 2010; 122: 1562-9.
 19. Ennis DB, Epstein FH, Kellman P, Fananapazir L, McVeigh ER, Arai AE. Assessment of regional systolic and diastolic dysfunction in familial hypertrophic cardiomyopathy using MR tagging. *Magn Reson Med.* 2003; 50(3):638 - 42.