

Nathalie Cals
Gérald Devuyst
Nazire Afsar
Theodore Karapanayiotides
Julien Bogousslavsky

Pure superficial posterior cerebral artery territory infarction in The Lausanne Stroke Registry

■ **Abstract** *Objective* To determine the patterns of clinical presentation, lesion topography, and etiology in patients with ischemic stroke limited to the superficial territory of the posterior cerebral artery (s-PCA). *Methods* In the Lausanne Stroke Registry (LSR, 1983–1998), we determined the patterns of clinical presentation,

lesion topography and mechanisms of stroke, among 117 patients with s-PCA infarction (s-PCAI) on brain imaging. *Results* s-PCAI accounted for 30.5% of all PCA territory ischemic strokes. The presumed etiology was embolism in 64 (54.5%) patients [cardiac in 51 (43.5%) and arterial in 13 (11%)], indeterminate in 38 (32%), PCA atherothrombosis in 4 (3.4%), migraine in 4 (3.4%), and other rare causes in 4 (3.4%), and multiple potential sources of embolism in 3 (2.5%). The clinical findings were hemianopsia in 78 (67%), quadrantanopsia in 26 (22%), and bilateral visual field defects in 8 (7%). Motor, sensory, or sensorimotor deficits were detected in 14 (12%), 8 (6.8%), or 8 (6.8%) patients, respectively. Neuropsychological dysfunction included memory impairment in 20 (17.5%; with left [L], right [R], or bilateral [B]

lesions in 15, 2, or 3 patients, respectively), dysphasia in 17 (14.5%; L/B: 14/3), dyslexia with dysgraphia in 5 (4%; L/B: 4/1), dyslexia without dysgraphia in 10 (8.5%; L/B: 8/2), hallucinations in 12 (10%; L/R/B: 5/5/2), visual neglect in 11 (9.5%; L/R: 2/9), visual agnosia in 10 (8.5%; L/B: 7/3), prosopagnosia in 7 (6%; R/B: 4/3), and color dysnomia in 6 (5%; L: 6). *Conclusions* s-PCAI are uncommon, representing less than a third of all PCA infarctions. Although embolism is the main cause in 60% of patients, identification of the emboli source is often not possible. In 1/3 of cases, the stroke mechanism cannot be determined. Neuropsychological deficits are frequent if systematically searched for.

■ **Key words** stroke · posterior cerebral artery · Lausanne Stroke Registry

Received: 31 July 2001
Received in revised form:
23 November 2001
Accepted: 4 December 2001

N. Cals, MD · G. Devuyst, MD ·
N. Afsar, MD · T. Karapanayiotides, MD ·
J. Bogousslavsky, MD
Department of Neurology
CHUV BH 07
Rue du Bugnon, 46
1011 Lausanne, Switzerland
Tel.: +41-21/3 14-12 25
Fax: +41-21/3 14-12 90
E-Mail: gerald.devuyst@chuv.hospvd.ch

Introduction

Posterior cerebral artery territory infarcts (PCAI) represent 5–10% of all strokes in the general population [5]. Isolated superficial territory of the posterior cerebral artery infarctions (s-PCAI), including combinations of the areas supplied by the calcarine, temporo-occipital, parieto-occipital, and temporal arteries, are relatively uncommon, accounting for approximately one-third of all PCAI [23]. Since the advent of non-invasive methods, such as magnetic resonance imaging (MRI), mag-

netic resonance angiography (MRA), and ultrasound, posterior circulation ischemic strokes and their underlying mechanisms can be safely and thoroughly investigated. The PCA occupies a critical anatomic position at the end of the posterior circulation and is often the recipient of emboli from either the heart or basilar and vertebral arteries. Although visual field defects are the predominant clinical feature of s-PCAI, these are frequently associated with visual cognitive disorders. Hitherto, many reports have focused on describing diverse clinico-anatomic correlations [1, 13, 20–22, 27, 28, 31, 38, 40], but only a few large series [23, 29, 36] have assessed

the complete clinico-etiological spectrum of isolated s-PCAs. We have therefore reviewed the clinical features and etiological patterns of all patients with s-PCAs included in the Lausanne Stroke Registry (LSR) between 1983 and 1998.

Patients and methods

From the 3,390 patients consecutively admitted to our population-based primary care stroke center, we selected those with s-PCAI identified by computed tomography (CT) or MRI. We excluded patients with involvement of the deep territory of the PCA, either isolated or in combination with the superficial territory. The patients' data were encoded in the prospective Lausanne Stroke Registry, the characteristics of which have been described in detail elsewhere [4]. Lesion topography was specified according to templates developed in our own center [37]. The s-PCA included the occipital, inferomedial temporal, and posterior parietal lobes. All patients underwent a standard protocol of investigations, including brain CT with and without contrast (except in patients with known allergy to the contrast medium), extracranial carotid and vertebral Doppler sonography, 12-lead electrocardiography, and standard urine and blood tests. Transcranial Doppler sonography was performed on all patients since 1985 (n: 95). Brain MRI (n: 69), cerebral angiography (MRA: 51, intraarterial: 36), two-dimensional transthoracic (TTE, n: 61) and transesophageal echocardiography (TEE, n: 38), and 24-hour electrocardiography (Holter) monitoring (n: 37) were performed when necessary. All patients underwent detailed neurological and neuropsychological examinations using a standardized French battery of tests, focusing particularly on items such as speech disorders, dyscalculia, apraxia, agnosia, visual color function, visual neglect, spatial orientation, and memory. Vascular risk factors, such as age, sex, hypertension (blood pressure of >160/90 mm Hg at least twice before stroke), diabetes mellitus (two or more fasting glucose levels >7 mmol/l), cigarette smoking, hypercholesterolemia (fasting cholesterol levels >6.5 mmol/L), oral contraceptive use, a history of migraine, ischemic heart disease, arrhythmia, or previous transient ischemic attacks (TIAs), were recorded.

Potential causes of infarction were classified according to the following criteria:

1. **Cardioembolism:** in patients with a potential cardiac embolic source [39].
2. **Large artery disease (LAD) with artery-to-artery embolism:** 50% or greater stenosis of the appropriate artery on Doppler ultrasonography, MRA, or conventional angiography, or detection of aortic arch atheromatous plaques by TEE.
3. **PCA atherothrombosis.**
4. **Migraine:** in patients developing stroke during a migraine attack.
5. **Multiple potential sources of embolism (MPSE):** if two or more embolic sources were identified.
6. **Uncommon causes:** arterial dissection, vasculitis, coagulation disorders, and other rare causes of infarcts.
7. **Undetermined etiology:** if none of the above causes was identified.

The functional outcome at 1 month was assessed using a five-grade activities of daily living scale (ADL) with grade I as no disability, grade II mild disability (return to all previous activities, but with difficulty), grade III moderate disability (return to main previous activities, but with difficulty), grade IV severe disability (unable to return to most previous activities), and grade V death as described previously [39].

Statistical significance was estimated using contingency tables and the chi-square test with Yate's correction.

Results

We identified 117 (3.5%; 81 men and 36 women) patients with s-PCAI with a mean age of 61.4 ± 17.1 years (range of 22–89).

Topography

Lesions were located in the left hemisphere in 56 cases (48%), in the right in 53 (45%), and bilaterally in 8 (7%). Lesion topography is summarized in Fig. 1.

Risk factors

The distribution of risk factors is summarized in Table 1. Fifteen (12.8%) patients had no risk factors.

Presumed causes

- a) Cardioembolism, the most common etiology, was observed in 51 (44%) patients. The echocardiographic

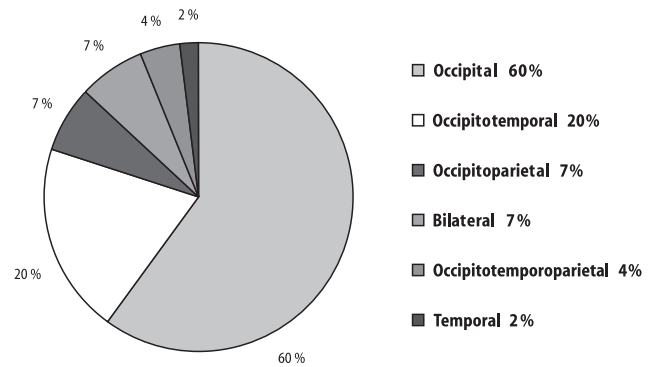

Fig. 1 Topography of infarctions

Table 1 Risk factors in 117 patients with s-PCAI

Risk factor	n = 117 (%)
Hypertension	46 (39.3)
Diabetes mellitus	19 (16.2)
Cigarette smoking	36 (30.7)
Hypercholesterolemia	29 (24.8)
Oral contraceptive use	4 (3.4)
Atrial fibrillation	19 (16.2)
Chronic	9 (7.7)
Paroxysmal	10 (8.5)
Coronary disease	22 (18.8)
Angina pectoris	11 (9.4)
Myocardial infarction	9 (7.7)
Congestive heart failure	2 (1.7)
Migraine	11 (9.4)
Vascular claudication	9 (7.7)

findings in these patients are summarized in Table 2a. Two (2%) patients suffered from sick sinus syndrome, diagnosed after Holter monitoring. Cardioembolism was implicated in 5 out of 7 infarcts with secondary hemorrhagic transformation ($p < 0.05$) and in 5 out of 8 bilateral infarcts ($p < 0.05$).

- b) LAD with artery-to-artery embolism was the presumed cause in 13 (11%) patients. The details are presented in Table 2b. In one case, left ICA occlusion coexisted with a fetal-type PCA configuration.
- c) Local PCA occlusion and stenosis, assessed by conventional angiography or MRA, were each identified separately in two (1.7%) patients who had neither a cardiac source of embolism nor proximal large artery disease.
- d) Migraine was presumed to be the cause of stroke in 4 (3.4%) patients. Other potential causes of infarction were not found.
- e) MPSE: in three (2.5%) patients, LAD plus a potential cardioembolic source were identified.
- f) Rare causes were present in four (3%) patients; these being isolated central nervous system vasculitis, dissection after chiropractic manipulation diagnosed by MRI and Doppler, venous central thrombosis, and hematological disease with hypercoagulopathy.
- g) The cause of stroke was undetermined in 38 (32%) patients. However, embolism was the most likely etiology in 10, although no embolic source could be detected, even after extensive investigation. In 16 patients, the etiology was not determined, probably as a result of technical limitations during the early days of

the LSR (lack of MRA, MRI, transcranial Doppler, or TEE).

Neurological deficit

A previous ipsilateral TIA was reported by 20 (17%) patients. The interval between a TIA and stroke ranged from one day to several months. Clinical features included visual loss on one or both sides, hemianopsia, and/or flashing lights, instability and dizziness, accompanied by a tingling sensation in one or both legs.

The neurological deficit was complete immediately, or within a few minutes, after stroke onset in 97 (83%) patients, progressed smoothly in 13 (11%), and fluctuated in 7 (6%). Headache at stroke onset was reported by 60 (51%) patients, 5 of whom had a history of migraine. It was frontal in 25 (21%), occipital in 6 (5%), diffuse in 6 (5%), above the ipsilateral eye in 10 (8.5%), and hemispheric in 13 (11%).

Visual field defects (summarized in Table 3) were the most common clinical sign ($n = 112$, 96%). Four (3%) patients had no visual field abnormalities. In 49 (42%) patients, visual field defects were the only neurological sign. Sixty-eight (58%) patients had higher order visual dysfunction or other neuropsychological deficits; these are summarized in Tables 4 and 5. Visual neglect was associated ($p < 0.02$) with large right PCA territory infarcts, also involving the temporal or parietal lobe. Memory impairment was frequent (17.5%) and predominantly associated with left hemisphere lesions ($p < 0.02$). Language disturbances occurred in 17 (14.5%) patients [global aphasia in 1 (1%), transcortical sensory dysphasia (TSA) in 8 (7%), and amnesic aphasia (AA) in 8 (7%)]. Prosopagnosia or constructional apraxia ($p < 0.01$) or spatial disorientation ($p < 0.05$) were associated with non-dominant hemisphere or bilateral lesions.

Fourteen (12%) patients had slight motor deficits (transient in 10) in the absence of any sensory dysfunction. Pure sensory deficits were present in 8 (7%) patients. Of these, 5 (4%) complained of transient paresthesias.

Table 2a Echocardiographic features in patients with cardiogenic embolism

Feature	Number of patients (%)
Segmental left ventricular akinesia	10 (8.5%)
PFO	13 (11%)
With left ventricular akinesia	1 (1%)
Isolated valvular abnormalities	5 (4%)
Myocardial abnormalities with arrhythmia	9 (8%)
Endocarditis	1 (1%)
Atrial thrombus with mitral valve prolapse	1 (1%)

PFO patent foramen ovale; ASA atrial septal defect; AF atrial fibrillation

Table 2b Angiographic and sonographic features in patients with proximal large artery disease

Feature	n = 13
BA disease	3
Unilateral VA disease	4
Bilateral VA disease	1
Tandem pathology (VA and BA disease)	2
Fetal PCA and ipsilateral ICA occlusion	1
Aortic arch plaques	2

BA basilar artery; VA vertebral artery; ICA internal carotid artery

Table 3 Frequency of visual field defects

Visual field defect	n = 117 (%)
Homonymous hemianopia	78 (67)
Macular sparing	13 (11)
Quadrantanopia	26 (22)
Lower	6 (5)
Upper	20 (17)
Bilateral deficit	8 (7)
Cortical blindness	5 (4)

Table 4 Visual cognitive deficits related to lesioned cerebral hemisphere

Deficit	Right hemisphere n = 53 (%)	Left hemisphere n = 56 (%)	Bilateral n = 8 (%)	Total n = 117(%)
Agnosia	0 (0)	7 (6)	3 (2.5)	10 (8.5)
Prosopagnosia	4 (3)	0 (0)	3 (2.5)	7 (5.5)
Palinopsia	2 (2)	2 (2)	0 (0)	4 (3)
Color agnosia	0 (0)	0 (0)	4 (3)	4 (3)
Color dysnomia	0 (0)	6 (5)	0 (0)	6 (5)
Visual neglect	9 (8)	2 (2)	0 (0)	11 (9)
Hallucinations	5 (4)	5 (4)	2 (2)	12 (10)
Complex	2 (2)	5 (4)	2 (2)	9 (8)
Elementary	3 (2.5)	0 (0)	0 (0)	3 (2.5)

Table 5 Neuropsychological deficits related to lesioned cerebral hemisphere

Deficit	Right hemisphere n patients (%)	Left hemisphere n patients (%)	Bilateral n patients (%)	Total n patients (%)
Dysphasia	0 (0)	14 (12)	3 (2.5)	17 (14.5)
Dyslexia	0 (0)	12 (10)	3 (2.5)	15 (13)
with dysgraphia	0 (0)	4 (3)	1 (1)	5 (4)
without dysgraphia	0 (0)	8 (7)	2 (2)	10 (9)
Dyscalculia	1 (1)	5 (4)	4 (3)	10 (9)
Constructional apraxia	9 (8)	0 (0)	2 (2)	11 (10)
Ideomotor apraxia	0 (0)	6 (5)	2 (2)	8 (7)
Agitated confusion	3 (2.5)	5 (4)	0 (0)	8 (7)
Disorientation	5 (4)	3 (2.5)	5 (4)	13 (11)
Memory impairment	2 (2)	15 (13)	3 (2.5)	20 (17.5)

■ Short-term outcome

Seventy-five percent of the patients had either no functional disability or only minor sequelae which did not compromise their return to previous activities. Twenty-three (20%) recovered partially, while only 6 (5%) were severely disabled. No deaths occurred.

Discussion

To the best of our knowledge, only a few clinical studies [23, 29, 36] have focused on the underlying etiology of s-PCAI. The existing large series which have studied posterior circulation infarction have often combined deep and superficial involvement. In our series, s-PCAI accounted for 3.5% of all strokes in our registry, in agreement with the rate of 4.2% reported by Milandre et al. [23]. The occipital lobe, the most common cortical PCA territory involved [7], was affected in 97% of cases, with isolated occipital lobe involvement being seen in 60%. The posterior temporal and parietal lobes were implicated in 27% and 12% of patients, respectively, as previously suggested by Yamamoto et al. [42].

When all embolic sources (cardiac, aortic arch, vertebrobasilar) were taken together, embolism was the most common mechanism of stroke, accounting for at least 58% of cases. It was the most likely cause in one-third of indeterminate etiology infarcts, even though no source could be detected. The estimated cumulative rate of em-

bolism would most probably be 66%. Our results agree with those of previous studies reporting rates of embolism ranging from 57% [36] to 77% [29]. Heart disease, especially atrial fibrillation (AF), was the most important source of emboli (44%) and responsible for the majority of hemorrhagic or bilateral infarcts.

Several authors have emphasized the importance of artery-to-artery embolism (AAE) as a cause of PCAIs, with the vertebrobasilar axis being considered to be the major donor site [8, 9, 12, 16, 26, 32, 42]. On the basis of angiographic and echocardiographic findings, Moryasu [25] reported an 11% rate of AAE. Based on angiographic criteria, Brandt [6] identified embolism from a vertebrobasilar source in 17% of patients. Rates of vertebrobasilar LAD of up to 19% have been reported [36]. In Castaigne's post-mortem study [10], AAE from vertebrobasilar atherosclerotic stenosis accounted for 50% of PCAIs. The relatively low frequency (12%) of AAE in our study could be partly explained by the facts that:

a) cerebral angiography was not performed on all patients and b) the majority of the aforementioned series did not include exclusively s-PCAI. Moreover, our personal experience is that the interpretation of Doppler sonography and magnetic resonance angiography in proximal vertebral artery disease can vary considerably. Yamamoto et al. [42] have suggested that AAE tends to produce infarcts involving the PCA in combination with other posterior circulation territories (brainstem and cerebellum), while infarcts caused by cardiac embolism

and intrinsic PCA disease usually produce pure PCA infarcts.

One (22%) or both (7%) PCAs may arise from the ipsilateral ICAs [12]. Infarction attributed to embolism from the ICA through a fetal PCA configuration is rare, even in large series [19, 23, 30, 36]. We here report a single patient (0.8%). Aortic atheroma was identified as a potential emboligenic source in two patients (combined with potential cardiogenic embolism in one). Its significance as a source of embolism to the posterior circulation is unknown, since the aorta is not always systematically studied, even when TEE is performed.

On the basis of intra-arterial and MR angiography, it is often difficult to differentiate embolic from atherosclerotic PCA occlusion; however, in the absence of an emboligenic source, *in situ* disease is strongly suspected. The two conditions cannot be reliably distinguished by clinical features. In our series, local occlusion and stenosis of the PCA were infrequent (1.7% each), as in previous reports [29,36].

Among rare causes, vertebral artery dissection (VAD) was diagnosed by MRA in only one patient.

The frequency of an undetermined etiology in recent large studies ranges from 11% to 32% [6, 23, 25, 33, 36], in agreement with our results (32%).

Although Fisher [12] mentioned that the PCA is “the artery of migraine par excellence”, the relationship between migraine and posterior circulation ischemia is controversial. In published series, migrainous infarct rates range from 0 to 20% [6, 20, 23, 29, 36]. The pathogenesis of migraine-related stroke remains obscure, although various mechanisms (vasospasm, platelet dysfunction, and hypoperfusion secondary to spreading depression) have been evoked. Nevertheless, pathologic changes were not reported in autopsied cases [41]. Migraine patients may be particularly susceptible to stroke-associated headache, simply reflecting the more frequent occurrence of cephalalgia in vertebrobasilar compared to anterior circulation ischemia [17, 18, 24].

PCAs without associated visual symptoms are quite rare [7]. Poor collateral circulation in the inferior striate cortex may explain its vulnerability to infarction [15] and thus the discrepancy between the frequency of inferior and superior quadrantanopsia in our and other studies [5, 23, 33, 42]. The frequency of macular sparing varies widely between different series [5]. Inter-individual differences in the pattern of occipital pole blood supply and the lack of perimetry testing in all patients may account for discrepancies in the rate of macular sparing.

Motor deficits accompanying PCA infarction are infrequent and hard to interpret. They may be with thalamocapsular infarct or cerebral peduncle involvement [5]. However, motor deficits were observed in 19% of our patients (transient or minor in most), although no lesion other than s-PCAI was demonstrated by CT or MRI. In accordance with our results, Johansson et al. [14]

described hemiparesis without brainstem symptoms in 24% of CT-identified occipital infarcts, suggesting involvement of the PCA perforating branches. Steinke et al. [36] reported motor weakness in 20% of s-PCAs. According to Zeal and Rhoton [43], direct PCA perforating branches often arise from the P2 segment, indicating a possible association between cortical infarction and hypoperfusion of the posterior internal capsule.

Sensory deficits in PCA infarcts, generally resulting from lateral thalamic involvement, occur more frequently than motor deficits [9]. In our series, however, as in that of Steinke et al. [36], only 14% of patients reported sensory symptoms. Comparison with other large series is difficult owing to population heterogeneity. Brandt et al. [5] have suggested that the frequency of combined thalamic and s-PCA infarctions has been largely underestimated by CT-based studies, and thalamic involvement is to be expected in 20–30% of cases.

To our knowledge, only a few large series have estimated the frequency of neuropsychological deficits and higher order visual dysfunction encountered in PCA infarction, with results ranging from 32 to 46–50% [6, 23, 36].

Visual agnosia (VAg) usually implies left large or bilateral lesions [2]. In our study, VAg resulting from the former was accompanied by color dysnomia and alexia without dysgraphia in 6 out of 7 patients. VAg resulting from bilateral lesions was always accompanied by color agnosia when the lower banks of the calcarine fissures were mainly involved. Prosopagnosia is described as a rare and unusual finding [27]. Although most autopsy studies demonstrated bilateral involvement [22], we observed that right inferior occipitotemporal lesions are sufficient for prosopagnosia to occur. A bilateral lesion invariably resulted in prosopagnosia associated with color agnosia. Visual perseverations were invariably associated with lesions of either occipitoparietal junction. Visual neglect was usually absent when infarction was limited to the occipital lobe. In 80% of patients with visual neglect, a right occipital lesion extending to the parietal or temporal lobe was detected. Visual hallucinations, a well known phenomenon of PCA infarction [12], were frequently seen if systematically searched for. In contrast to our findings, some authors [12, 38] have suggested that complex hallucinations are preferentially associated with right hemisphere lesions.

Alexia without agraphia, an important and specific syndrome associated with left PCA infarction, has been reported at rates ranging from 6–16% [23, 33]. In our series, color dysnomia, when observed, was always associated with alexia without agraphia. All patients presenting alexia with agraphia also had a certain degree of anomia; this combination invariably resulted from a lesion involving the left parietotemporal junction. Although infrequent, dysphasia (mainly TSA and AA) occurring with left PCA territory infarction is well

documented [9, 23], and was observed in 14% of the patients in our study. Rates approximating 11% have been reported [23, 35]. We were not able to attribute a localizing significance to each type of aphasia; however, we observed that TSA was associated with larger lesions.

Memory impairment, usually resulting from left or bilateral lesions [3, 12, 34], is not uncommon ranging from 11 to 55% [6, 23, 29, 33, 36]. It was associated with left inferomedial temporal involvement in 15 out of 20 of our patients. In 85% of our cases, it manifested as mild to moderate difficulty in learning verbally presented material, which was accompanied by a relatively fair performance in recalling complex visual material as long as the right hemisphere was spared. An agitated confusional state (ACS), though usually related to bilateral or left hemispherical infarcts [12], was not specifically associated in our series with either of the above locations, in accordance with the results of Milandre et al. [23]. The rather low incidence of ACS in our study (7%), as already suggested [11], could be attributed to differences in lesion size, topography, premorbid psychological and

organic factors, and interpretation of visual hallucinations. Furthermore, we preferred to describe patients who were non-agitated, but disoriented in terms of time and/or place, as a distinct subgroup. Although reported in 35% of cases by Steinke et al. [36], spatial disorientation was prominent in only 10 (8%) right or bilateral occipitoparietal infarcts. Left hemisphere lesions resulted in a rather global disorientation involving time, place, and space.

In conclusion, our findings suggest that s-PCAI:

- a) are uncommon, representing 3.5% of all strokes and less than a third of all PCA infarctions.
- b) although associated with embolism in 3 out of 5 patients, documentation of the emboligenic source is often not feasible, hence its ultimate contribution to s-PCA ischemia remains speculative.
- c) if meticulously searched for, neuropsychological deficits accompany the classical visual field manifestations in almost 60% of patients. Visual field manifestations constituted the unique manifestation of s-PCAI in 2 out of 5 patients.

References

1. Aldrich MS, Alessi AG, Beck RW, Gilman S (1987) Cortical blindness: etiology, diagnosis, and prognosis. *Ann Neurol* 21:149–158
2. Alexander MF, Albert ML (1983) The anatomical basis of visual agnosia. In: Kertesz A (ed) *Localization in Neuropsychology*. New York, Academic Press, pp 393–415
3. Benson DF, Marsden CD, Meadows JC (1974) The amnesic syndrome of posterior cerebral artery occlusion. *Acta Neurol Scand* 50:133–145
4. Bogousslavsky J, Van Melle G, Regli F (1988) The Lausanne Stroke Registry: Analysis of 1000 consecutive patients with first stroke. *Neurology* 19: 1083–1092
5. Brandt T, Steinke W, Thie A, Pessin MS, Caplan LR (2000) Posterior cerebral artery territory infarcts: clinical features, infarct topography, causes and outcome. *Cerebrovasc Dis* 10:170–182
6. Brandt T, Thie A, Caplan LR, Hacke W (1995) Infarkte in Versorgungsgebiet der A. cerebri posterior. *Nervenarzt* 66:267–274
7. Caplan LR (1995) Posterior Cerebral Artery. In: Bogousslavsky J, Caplan LR (eds) *Stroke syndromes*. New York, Cambridge University Press, pp 290–299
8. Caplan LR, Amarenco P, Rosengart A, Lafranchise EF, Teal PA, et al. (1992) Embolism from vertebral artery origin occlusive disease. *Neurology* 42: 1505–1512
9. Caplan LR, Bogousslavsky J (1998) Posterior cerebral artery syndromes. In: Ginsberg MD, Bogousslavsky J (eds) *Cerebrovascular disease: pathophysiology, diagnosis, and management*. Boston, Blackwell, pp 1028–1045
10. Castaigne P, Lhermitte F, Gautier JC, Escourrolle R, Derouesne C, et al. (1973) Arterial occlusion in the vertebro-basilar system: A study of 44 patients with post-mortem data. *Brain* 96:133–154
11. Devinsky O, Bear D, Volpe BT (1988) Confusional states following posterior cerebral artery infarction. *Arch Neurol* 45:160–163
12. Fisher CM (1986) The posterior cerebral artery syndrome. *Can J Neurol Sci* 13:232–239
13. Henderson VW, Friedman RB, Teng EL, Weiner JM (1985) Left hemisphere pathways in reading: interferences from pure alexia without hemianopia. *Neurology* 35:962–968
14. Johansson T (1985) Occipital Infarctions associated with hemiparesis. *Eur Neurol* 24:276–280
15. Kitajima M, Korogi Y, Kido T, Ikeda O, Morishita S, et al. (1998) MRI in occipital lobe infarcts: classification by involvement of the striate cortex. *Neuroradiology* 40:710–715
16. Koroshetz WJ, Ropper AH (1987) Artery-to-artery embolism causing stroke in the posterior circulation. *Neurology* 37:292–296
17. Koudstaal PJ, Van Gijn J, Kappelle LJ (1991) TIA Study Group. Headache in transient or permanent cerebral ischemia. *Stroke* 22:754–759
18. Kumral E, Bogousslavsky J, Van Melle G, Regli F, Pierre P (1995) Headache at stroke onset: the Lausanne Stroke Registry. *J Neurol Neurosurg Psychiatry* 58:490–492
19. Linn FH, Chang HM, Caplan LR (1997) Carotid artery disease: a rare cause of posterior cerebral artery territory infarction. *J Neurovasc Dis* 2:31–34
20. Mc Auley DL, Ross Russel RW (1979) Correlation of CAT scan and visual field defects in vascular lesions of the posterior visual pathways. *J Neurol Neurosurg Psychiatry* 42:298–311
21. Meadows JC, Munro SF (1977) Palinopsia. *J Neurol Neurosurg Psychiatry* 40:5–8
22. Meadows JC (1974) The anatomical basis of prosopagnosia. *Journal of Neurology, Neurosurg Psychiatry* 37: 489–501
23. Milandre L, Brosset C, Botti G, Khalil R (1994) Etude de 82 infarctus du territoire des artères cérébrales postérieures. *Rev Neurol (Paris)* 150: 133–141
24. Moen M, Levine SR, Newman DS, Dull-Baird A, Brown GG, et al. (1988) Bilateral Posterior Cerebral Artery Stroke in a Young Migraine Sufferer. *Stroke* 19:525–528

25. Moriyasu H, Yasaka M, Minematsu K, Oita J, Yamaguchi T (1995) The pathogenesis of brain infarction in the posterior cerebral artery territory. *Rinsho Shinkeigaku* 35:344–351
26. Muller-Kupfers M, Graf KJ, Pessin MS, DeWitt LD, Caplan LR (1997) Intracranial vertebral artery disease in the New England Medical Center Posterior Circulation Registry. *Eur Neurol* 37: 146–156
27. Nardelli E, Buonanno F, Coccia G, Fiaschi A, Terzian H, et al. (1982) Prosopagnosia. *Eur Neurol* 21:289–297
28. Peroutka SJ, Sohmer BH, Kumar AJ, Folstein M, Robinson RG (1982) Hallucinations and delusions following a right temporoparietooccipital infarction. *Johns Hopkins Med J* 151:181–185
29. Pessin MS, Lathi ES, Cohen MB, Kwan ES, Hedges TR, Caplan LR (1987) Clinical features and mechanisms of occipital infarction. *Ann Neurol* 21:290–299
30. Pessin MS, Kwan ES, Scott RM, Hedges TR III (1989) Occipital infarction with hemianopsia from carotid occlusive disease. *Stroke* 20:409–411
31. Pillon B, Bakchine S, Lhermitte F (1987) Alexia without agraphia in a left-handed patient with a right occipital lesion. *Arch Neurol* 44:1257–1262
32. Schwarz S, Egelhof T, Schwab S, Hacke W (1997) Basilar artery embolism: clinical syndrome and neuroradiologic patterns in patients without permanent occlusion of the basilar artery. *Neurology* 49:1346–1352
33. Servan J, Catala M, Rancurel G (1992) Posterior cerebral artery (PCA) infarction: a study of 76 cases. *Cerebrovasc Dis* 4:233
34. Servan J, Verstichel P, Catala M, Rancurel G (1994) Syndrome amnesique et fabulations au cours d'infarctus du territoire de l'artère cérébrale postérieure. *Rev Neurol (Paris)* 150: 201–208
35. Servan J, Verstichel P, Catala M, Yakovlev A, Rancurel G (1995) Aphasia and infarction of the posterior cerebral artery territory. *J Neurol* 242:87–92
36. Steinke W, Mangold J, Schwartz A, Hennerici M (1997) Mechanisms of infarction in the superficial posterior cerebral artery territory. *J Neurol* 244: 571–578
37. Tatu L, Moulin T, Bogousslavsky J, Duvernoy H (1998) Arterial territories of the human brain: Cerebral Hemispheres. *Neurology* 50:1699–1708
38. Tohgi H, Watanabe K, Takahashi H, Yonezawa H, Hatano K, et al. (1994) Prosopagnosia without topographagnosia and object agnosia associated with a lesion confined to the right occipitotemporal region. *J Neurol* 241:470–474
39. Vauthey C, de Freitas G R, Van Melle G, Devuyst G, Bogousslavsky J (2000) Better outcome after stroke with higher serum cholesterol levels. *Neurology* 54:1944–1948
40. Von cramon DY, Hebel N, Schuri U (1988) Verbal Memory and Learning in Unilateral Posterior Cerebral Infarction. *Brain* 111:1061–1077
41. Welch KMA, Tatemichi TK, Mohr JP (1998) Migraine and Stroke. In: Barnett HJM, Mohr JP, Stein BM, Yatsu FM (eds) *Stroke: Pathophysiology, Diagnosis and Management*. New York, Churchill Livingstone, pp 845–863
42. Yamamoto Y, Georgiadis AL, Chang HM, Caplan LR (1999) Posterior cerebral artery territory infarcts in the New England Medical Center Posterior Circulation Registry. *Arch Neurol* 56:824–832
43. Zeal AA, Rhoton AL Jr (1978) Microsurgical anatomy of the posterior cerebral artery. *J Neurosurg* 48:354–359