Journal of Cerebral Blood Flow & Metabolism

# The continuum of spreading depolarizations in acute cortical lesion development: examining Leão's legacy

Journal:	Journal of Cerebral Blood Flow and Metabolism
Manuscript ID	Draft
Manuscript Type:	Review Article
Date Submitted by the Author:	n/a
Complete List of Authors:	Hartings, Jed; University of Cincinnati, Neurosurgery Shuttleworth, C.; University of New Mexico, School of Medicine, Neurosciences Kirov, Sergei; Georgia Regents University Ayata, Cenk; Massachusetts General Hospital, Neurology & Radiology Hinzman, Jason; University of Cincinnati, Neurosurgery Foreman, Brandon; University of Cincinnati, Neurology Andrew, David; Queen\'s University Boutelle, Martyn; Imperial College, Bioengineering Brennan, K.C.; University of Utah, Carlson, Andrew; University of New Mexico, School of Medicine, Neurosurgery Dahlem, Markus; TU Berlin, Institut fuer Theoretische Physik Drenckhahn, Christoph; Humboldt-Universität Berlin , Department of Neurology and Experimental Neurology Fabricius, Martin; Rigshospitalet, Department of Neurophysiology Farkas, Eszter; University of Szeged, School of Medicine, Department of Medical Physics and Informatics Feuerstein, Delphine; MPI for Metabolism Reasearch, Graf, Rudolf; MPI for Metabolism Research, Lauritzen, Martin; Rigshospitalet Major, Sebastian; Charité - University Medicine Berlin, Center for Stroke Research Berlin Westover, Brandon; Massachusetts General Hospital Oliveira-Ferreira, Ana; Humboldt-Universität Berlin, Department of Neurology and Experimental Neurology Richter, Frank; Universitatsklinikum Jena Institut fur Physiologie I + II Rosenthal, Eric; Massachusetts General Hospital, Neurology & Radiology Sakowitz, Oliver; University of Heidelberg, Dept. Neurosurgery Deparment Santos, Edgar; University of Heidelberg, Neurosurgery Schöll, Michael; Medical Biometry and Informatics, Strong, Anthony; Kings College Hospital, Department of Neurology Witte, Otto W.; Jena University Hospital, Hans-Berger Department of Neurology Winkler, Maren; Humboldt-Universität Berlin , Department of Neurology

N D	Woitzik, Johannes; Charité - Universitätsmedizin Berlin, Department of Neurosurgery; Dreier, Jens; Humboldt-Universität Berlin , Department of Neurology and Experimental Neurology
Keywords: E T N Is	Spreading depression, Brain edema, Brain trauma, Cerebral Blood Flow, Electrophysiology, Focal Ischemia, Subarachnoid Hemorrhage, Vasospasm, Two photon microscopy, System biology, Stroke, Selective Neuronal Death, Neurovascular coupling, Neuroprotection, Neurocritial Care, Global Ischemia, Diffusion weighted MRI, cerebrovascular disease, Cardiac Arrest, Brain Ischemia

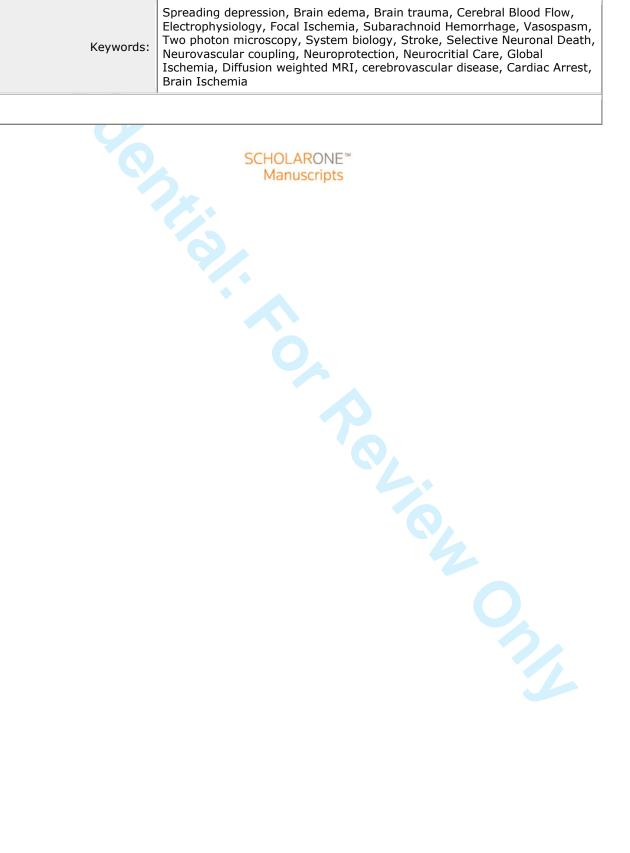



College of Medicine Department of Neurosurgery University of Cincinnati 231 Albert Sabin Way Cincinnati, Ohio 45267-0517

(513) 558-3567 Phone (513) 558-7702 Fax

February 24, 2016

Martin Lauritzen
Editor-in-Chief

Journal of Cerebral Blood Flow and Metabolism
Copenhagen, Denmark

To the Editor:

We are pleased to submit our invited article "The continuum of spreading depolarizations in acute cortical lesion development: examining Leão's legacy" for publication as a Review Article in the special issue of the Journal of Cerebral Blood Flow and Metabolism devoted to Brain Injury Depolarizations.

Our manuscript contains 199 words in the Abstract, 7,985 words in the main text, and contains 7 figures and 2 tables. There are no conflicts of interest to disclose. This manuscript is new and is not being considered for publication elsewhere.

As corresponding author, I can be reached at the above address and phone, or at <a href="mailto:jed.hartings@uc.edu">jed.hartings@uc.edu</a>. We thank you in advance for consideration of our work and hope that you elect to publish it in this special issue.

Sincerely,

Jed A. Hartings, Ph.D.

## The continuum of spreading depolarizations in acute cortical lesion development: examining Leão's legacy

Jed A. Hartings<sup>1,3</sup>, C. William Shuttleworth<sup>4</sup>, Sergei A. Kirov<sup>19</sup>, Cenk Ayata<sup>6</sup>, Jason M. Hinzman<sup>1</sup>, Brandon Foreman<sup>2</sup>, David Andrew<sup>7</sup>, Martyn G. Boutelle<sup>8</sup>, K.C. Brennan<sup>9</sup>, Andrew P. Carlson<sup>5</sup>, Markus A. Dahlem<sup>31</sup>, Christoph Drenckhahn<sup>21</sup>, Christian Dohmen<sup>12</sup>, Martin Fabricius<sup>14</sup>, Eszter Farkas<sup>17</sup>, Delphine Feuerstein<sup>13</sup>, Rudolf Graf<sup>13</sup>, Raimund Helbok<sup>18</sup>, Martin Lauritzen<sup>14,16</sup>, Sebastian Major<sup>20,21,27</sup>, Ana I. Oliveira-Ferreira<sup>20,27</sup>, Frank Richter<sup>30</sup>, Eric S. Rosenthal<sup>6</sup>, Oliver W. Sakowitz<sup>24,25</sup>, Renán Sánchez-Porras<sup>25</sup>, Edgar Santos<sup>25</sup>, Michael Schöll<sup>25</sup>, Anthony J. Strong<sup>26</sup>, Anja Urbach<sup>28</sup>, M. Brandon Westover<sup>6</sup>, Maren K. L. Winkler<sup>20</sup>, Otto W. Witte<sup>28,29</sup>, Johannes Woitzik<sup>20,22</sup>, Jens P. Dreier<sup>20,21,27</sup>

<sup>1</sup>Department of Neurosurgery and <sup>2</sup>Department of Neurology and Rehabilitation Medicine, University of Cincinnati College of Medicine, and <sup>3</sup>Mayfield Clinic, Cincinnati, OH, USA; <sup>4</sup>Department of Neurosciences and <sup>5</sup>Department of Neurosurgery, University of New Mexico School of Medicine, Albuquerque, NM, USA; <sup>6</sup>Department of Neurology, Massachusetts General Hospital, Harvard Medical School, Boston, MA, USA; <sup>7</sup>Department of Biomedical & Molecular Sciences, Queen's University, Kingston, Ontario, Canada; <sup>8</sup>Department of Bioengineering, Imperial College London, London, United Kingdom; <sup>9</sup>Department of Neurology and Department of Neurobiology and Anatomy, University of Utah, Salt Lake City, UT, USA; <sup>12</sup>Department of Neurology, University of Cologne, <sup>13</sup>Multimodal Imaging of Brain Metabolism, Max-Planck-Institute for Metabolism Research, Cologne, Germany; 14 Department of Clinical Neurophysiology, Rigshospitalet and <sup>16</sup>Department of Neuroscience and Pharmacology, Panum Institute, University of Copenhagen, Copenhagen, Denmark; <sup>17</sup>Department of Medical Physics and Informatics, Faculty of Medicine, and Faculty of Science and Informatics, University of Szeged, Szeged, Hungary; <sup>18</sup>Medical University of Innsbruck, Department of Neurology, Neurocritical Care Unit, Innsbruck, Austria; <sup>19</sup>Department of Neurosurgery and Brain and Behavior Discovery Institute, Medical College of Georgia, Augusta, Georgia, USA; <sup>20</sup>Center for Stroke Research Berlin, <sup>21</sup>Department of Neurology, <sup>27</sup>Department of Experimental Neurology and <sup>22</sup>Department of Neurosurgery, Charité University Medicine Berlin, Germany; <sup>24</sup>Department of Neurosurgery, Klinikum Ludwigsburg, Ludwigsburg, Germany; <sup>25</sup>Department of Neurosurgery, Heidelberg University Hospital, Heidelberg, Germany; <sup>26</sup>Department of Basic and Clinical Neuroscience, Institute of Psychiatry, Psychology and Neuroscience, King's College London; <sup>28</sup>Hans Berger Department of Neurology, <sup>29</sup>Brain Imaging Center, and <sup>30</sup>Institute of Physiology/Neurophysiology, Jena University Hospital, Jena, Germany; <sup>31</sup>Department of Physics, Humboldt University of Berlin, Berlin, Germany

#### **ABSTRACT**

A modern understanding of how cerebral cortical lesions develop after acute brain injury is based on Aristides Leão's historic discoveries of spreading depression and asphyxial/anoxic depolarization. Treated as separate entities for decades, we now appreciate that these events define a continuum of spreading mass depolarizations, a concept that is central to understanding their pathologic effects. Within minutes of acute severe ischemia, the onset of persistent depolarization triggers the breakdown of ion homeostasis and development of cytotoxic edema. These persistent changes are diagnosed as diffusion restriction in magnetic resonance imaging and define the ischemic core. In delayed lesion growth, transient spreading depolarizations arise spontaneously in the ischemic penumbra and induce further persistent depolarization and excitotoxic damage, progressively expanding the ischemic core. The causal role of these waves in lesion development has been proven by real-time monitoring of electrophysiology, blood flow, and cytotoxic edema. The spreading depolarization continuum further applies to other models of acute cortical lesions, suggesting that it is a universal principle of cortical lesion development. These pathophysiologic concepts establish a working hypothesis for translation to human disease, where complex patterns of depolarizations are observed in a variety of diseases and appear to mediate and signal ongoing secondary injury.

**Keywords**: spreading depression, brain trauma, cerebral blood flow, electrophysiology, focal ischemia, brain edema, subarachnoid hemorrhage, vasospasm, two photon microscopy, system biology, stroke, selective neuronal death, neurovascular coupling, neuroprotection, neurocritical care, global ischemia, diffusion weighted MRI, cerebrovascular disease, cardiac arrest, brain ischemia

#### I. Introduction

The most important clinical conditions causing acute brain damage are cerebrovascular disease (ischemic and hemorrhagic stroke), head trauma, cardiac arrest, and asphyxiation-hypoxia. These neurologic emergencies affect people of all ages and backgrounds, and cardiac arrest and stroke in particular are the top two causes of mortality globally. In survivors, permanent brain damage often leads to severe disability and loss of independence. Thus, these conditions have been a major priority for public research funding and for pharmaceutical and medical device companies to improve prevention, diagnostics and treatment. In particular, the concept of neuroprotection emerged from advances in understanding the fundamental pathophysiology of these conditions, spawning hope that new therapeutic approaches could limit the extent of damage, and therefore, the burden of morbidity and mortality.<sup>1</sup>

This issue of *JCBFM* highlights a central mechanism in the development of acute brain injury that until recently has scarcely been recognized. The fundamental mechanism was discovered 70 years ago by the Brazilian physiologist, Aristides Leão, who described what is commonly known as "spreading depression" of cortical activity. Beginning in the 1980's, it was increasingly accepted that this mechanism was relevant to acute brain injuries, particularly those resulting from ischemic and hemorrhagic stroke, as well as trauma. Research on spreading depression and its variants gained further momentum when they were convincingly demonstrated in the human brain, occurring with high incidence in each of these diseases. The reader is referred to excellent reviews of spreading depression, covering topics of biophysics and cellular mechanisms, we scaled the mechanisms, and relevance to human disease.

While it is generally agreed among the small community of spreading depression researchers that these events have a causal role in the development of acute brain lesions, this

concept has been slow to infiltrate the broader medical and research communities. This is partly attributable to the recency of major research advances. However, we consider that this may also be due to a historic anomaly, which is the erroneous conceptual separation of spreading depression – often a benign, transient phenomenon – from what is known as anoxic depolarization (Table 1). Anoxic depolarization of the cerebral cortex is a persistent consequence of severe ischemia that defines the core of focal ischemia and is the foundation of the clinical diagnosis of ischemic stroke by diffusion-weighted imaging. In reality, however, spreading depression and anoxic depolarization represent two ends of a continuum of the same essential phenomenon, and appreciation of this continuum is essential for understanding the causative role of these propagating waves – spreading depolarizations – in the development and expansion of acute brain lesions. Because the connection of these two extremes was first made by Leão, <sup>11</sup> assertion of the continuum in a sense re-defines his legacy.

In this paper, we review the history and scientific rationale that establishes the spreading depolarization continuum. On the basis of this understanding, we discuss the role of the initial spreading depolarization in early damage from severe ischemia and then summarize the conclusive evidence that subsequent, spontaneous waves of spreading depolarizations cause secondary lesion growth in focal ischemia. We then review application of the same concepts to other models of acute cortical lesions, including subarachnoid hemorrhage and traumatic brain injury, and conclude with brief comments on clinical translation. Due to space limitations, we focus on acute neuronal cell death in adult cerebral cortex; white matter, developmental changes, specialized structures or cell types, subcortical or other gray matter, graded insults (e.g., concussion or hypoglycemia), and treatment implications are beyond the article's scope. Collectively, the spreading depolarization continuum emerges as a conceptual and practical

framework that is essential to understanding the full spectrum of clinical neurologic conditions resulting in acute brain damage.

#### II. Foundations of the Spreading Depolarization Continuum

Mass depolarization is a fundamental response of cerebral cortical regions subjected to severe ischemia. This was first shown by Leão in 1947 when he described a negative "slow voltage variation" in cortical recordings that occurred 2-5 min after interruption of the cerebral circulation and persisted as long as the arteries were occluded. He noted that this slow voltage variation – a negative shift in extracellular direct current (DC) potential – was similar in several respects to the slow voltage variation that accompanied the spreading depression of spontaneous cortical activity: in amplitude, in abrupt rate of development, and in the spreading, non-simultaneous onset across the cortex. He further observed that recovery of the negative DC shift of spreading depression in normally perfused cortex could be delayed indefinitely by sudden occlusion of the cerebral arteries. Thus, Leão speculated that in the spreading depression of activity, "some change of the same nature as one resulting from prolonged interruption of the circulation occurs in the cerebral cortex" (Figure 1).

In a striking manner, this single study established two poles of a continuum of a fundamental pathological response of the cerebral gray matter to injurious stimuli. In the following years, indirect evidence suggested that the nature of the response, in the case of spreading depression, was a profound depolarization of cortical neurons that blocked neuronal discharges, resulting in suppression of the electrocorticogram. With intracellular recordings, Collewijn and van Harreveld then confirmed that the DC potential shifts both of spreading depression and following cerebral circulatory arrest were indeed "of the same nature",

corresponding in both cases to an abrupt loss of neuronal membrane potential to nearly 0 mV.<sup>14</sup> They concluded that "these asphyxial changes are identical with the corresponding features of (spreading depression)... and are caused by a common mechanism."

Ironically, van Harreveld resisted this conclusion prior to his intracellular recordings 15, 16 since it had been shown that Leão's spreading depression was not asphyxial, but on the contrary provoked a vasodilation and increase in blood oxygenation above the normal resting levels. 17, 18 This is interesting as an illustration of the schism in thought that developed concerning spreading depression on one hand and 'asphyxial depolarization' on the other, despite evidence for their identity. In the decades after Leão's publications, spreading depression was investigated primarily as a phenomenon provoked in the otherwise healthy brain, in accordance with its original description.<sup>2</sup> This was encouraged by early identification of its possible clinical relevance in migraine aura. Karl Lashley's mapping of the neurologic deficits during aura – spreading scotomas in the visual field – predicted a neural correlate that closely matched the speed of Leão's spreading cortical depression.<sup>2, 19, 20</sup> Spreading depression was thus considered clinically relevant only in migraine, a disease which, except in rare cases, does not cause permanent neuronal damage. 21, 22 In agreement with the clinical condition, Nedergaard and Hansen later demonstrated that even multiple repetitive waves of spreading depression do not cause damage to the normally perfused brain.<sup>23</sup> Thus, contemporaneous studies on ischemic brain iniury and asphyxial (later called anoxic<sup>24</sup>) depolarization were conducted under a framework quite distinct from those on spreading depression, and the two phenomena were considered separate entities. Hansen notes in 1985, for instance, that "although the two abnormalities resemble each other and may have common explanations, the common denominator is not evident".<sup>25</sup>

It was in this context that spreading depression-like events were first observed to occur spontaneously in animal models of focal cerebral ischemia, <sup>26-28</sup> a breakthrough discovery that now implicated spreading depression in the pathophysiology of acute brain injury. As evidence accumulated that these depolarization waves might augment injury in the context of an existing insult, new terminology emerged to differentiate them from spreading depression, a term with a benign connotation. These included peri-infarct, peri-focal, or peri-lesional depolarization, hypoxic spreading depression, ischemic depolarization, and spreading depression-like depolarization.<sup>5, 29, 30</sup> As a further matter, such waves were often evident only as DC shifts in electrically silent tissue, which precluded the possibility for the depolarization to induce spreading depression of the electrocorticogram. Thus, as the effects of these waves in injured brain were investigated, confused by proliferating terminology, a re-formulation of pathophysiologic concepts was needed.

The first hint of this new concept was provided by studies that, for the first time, demonstrated a true continuum between spreading depression and anoxic depolarization in focal cerebral ischemia. Recording from multiple electrodes across the cerebral cortex after middle cerebral artery occlusion (MCAO), these studies revealed persistent depolarization in the ischemic core, spreading depression in the periphery, and intermediate-duration depolarizations in the intervening penumbra. Most notably, the first depolarization that erupts in the core propagates into the normal periphery as a single wave, but with gradually changing characteristics and durations (Figure 2A). In the ischemic core, this persistent depolarization is preceded by simultaneously developing suppression of the electrocorticogram (Figure 3A), identical to Leão's asphyxial depolarization in global ischemia (Figure 3B). When the same wave spreads to normally perfused cortex with spontaneous electrical activity, however, it

induces spreading depression of the electrocorticogram (Figure 3C). The continuity of such singular waves may have been the "common denominator"<sup>25</sup> to finally unite prior descriptions of spreading depression and persistent asphyxial depolarization.

While these concepts and their relation to lesion development are reviewed in detail below, of relevance here is that the essential phenomenon of this spreading depolarization is unchanged in its defining features as it transitions through the continuum from persistent depolarization in severely ischemic tissue to spreading depression in normal brain,<sup>5</sup> including i) degree of cellular depolarization and changes in principal ion concentrations (Figure 4), ii) release of neurotransmitters, iii) structural changes of cytotoxic edema and dendritic beading, iv) intrinsic optical signal, v) abrupt onset of extracellular DC shift, and vi) slow speed of spread (1-8 mm/min). Thus, it has become clear that in the context of brain injury, Leão's spreading depression and asphyxial depolarization are two ends of the same spectrum, and are indeed "of the same nature". 11 The reader is referred to comprehensive reviews of differences that arise along the spreading depolarization continuum, and how the continuum may explain diverse clinical correlates.<sup>6, 9, 21, 35</sup> In particular, we note that there are some differences between spreading depolarizations evoked by noxious stimuli in otherwise intact cortex, and those triggered by ischemia. These include preceding tissue changes, such as gradual acidification and rising [K<sup>+</sup>]<sub>e</sub> in ischemia, and thus the pharmacology of initiating mechanisms.<sup>5, 6, 36</sup> These differences, including the nature of the precipitating insult, also exist on a continuum.

Reflecting a new conceptualization of brain injury depolarizations, the term 'spreading depolarization' (SD) is now used as a generic name for all variants of mass tissue depolarization along the continuum originally described by Leão (Table 1). While the term he coined in his 1944 paper, spreading depression,<sup>2, 37</sup> has been widely used for decades, it was unknown at that

time that the underlying mechanism, reflected in the slow voltage variation, was mass neuronal/astrocytic depolarization. Nor could Leão have appreciated the extent to which he was correct in speculating that the slow voltage variation after cerebral circulatory arrest was the same essential phenomenon underlying spreading depression. In hindsight, therefore, we consider that Leão's contribution was discovery of the full continuum of SDs, not only the subset that induces spreading depression of the electrocorticogram. While a subtle shift in terminology may seem a disservice to Leão, we rather consider that it more fully honors his rightful legacy, while also installing a neutral and uniquely descriptive term that may prove durable in growth of the field.

# III. Spreading Depolarization Initiates Neuronal Injury in Global and Focal Cerebral Ischemia

In the sudden onset of severe cerebral ischemia, as occurs in cardiac arrest, asphyxiation, or ischemic stroke, the first electrophysiologic consequence is the suppression of spontaneous activity, reflected in the 0.5-70 Hz band of the electrocorticogram, which develops simultaneously in widespread regions 10-20 sec after reduction of blood flow below the critical threshold of 15-23 ml/100g/min (Figures 2A and 3A,B).<sup>26, 38, 39</sup> Loss of synaptic activity results from neuronal hyperpolarization and adenosine-mediated suppression of vesicular transmitter release, which reduce energy consumption as a survival response to ischemia.<sup>40-43</sup> If blood flow is reduced below 5-10 ml/100g/min, the widespread depression of activity is followed, after a delay of 2-5 min, by mass tissue depolarization (Figures 2A and 3A,B).<sup>11, 14, 15, 44</sup> This depolarization, observed as a negative DC shift of extracellular potential, develops first focally and then spreads through contiguous cortex at 3.3 to 6.8 mm/min.<sup>45-50</sup> In some cases the apparent

propagation velocity of this initial SD developing in severely ischemic cortex may be greater than SDs observed in normally perfused cortex. This occurs mainly because other SD foci develop in adjacent ischemic regions before they are engulfed by the initial wave;<sup>50</sup> the full extent of severely ischemic tissue is then rapidly depolarized by convergence of waves from multiple focal origins.

In both global and focal ischemia, this initial depolarization is persistent in regions where blood flow is below the 5-10 ml/100g/min threshold (Figure 2A). It has sometimes been described as 'terminal depolarization', <sup>24</sup> which is accurate when blood flow is not restored, since depolarization then persists until the tissue becomes infarcted (Table 1). As a generic term, however, 'terminal depolarization' fails to recognize that, depending on time, the initial persistent depolarization in severe ischemia is a reversible phenomenon. <sup>48, 51, 52</sup> This was first demonstrated by Leão, who found that the negative DC shift could be reversed by restoring perfusion after ischemia up to 12 min in duration. <sup>11</sup> There is no precise threshold duration beyond which mass depolarization is irreversible, since recovery can occur in a graded or partial manner. Importantly, reversal of the negative DC shift does not indicate that neurons will survive.

As noted above, the initial persistent depolarization that erupts after severe ischemic onset has historically been termed asphyxial or anoxic depolarization, with implications of conditions and consequences that are distinct from SD.<sup>15, 24, 53</sup> However, specific definitions of 'anoxic depolarization' prove to be elusive and are all misleading in some important respect, which only further illustrates the nature of the SD continuum. First, hypoxia-anoxia during SD is not unique to cases of proximal arterial occlusion, but occurs to some extent in normal tissue<sup>54-56</sup> and more severely when SD induces the profound microvascular constriction known as

spreading ischemia, as discussed below.<sup>57-59</sup> Second, SDs can be triggered by decreased perfusion not only after initial occlusive ischemia, but also by hypotensive transients in the ischemic penumbra as a secondary injury process occurring hours after the initial ictus.<sup>60</sup> Third, not all SDs induced by initial occlusive ischemia are persistent, and persistent depolarization is not unique to this condition. For instance, SDs occurring within minutes of microembolization are short and transient.<sup>61, 62</sup> On the other hand, spontaneous SDs occurring hours after more severe focal ischemia can induce persistent depolarization in the inner penumbra, as reviewed below.<sup>31, 63-66</sup> Finally, the term 'anoxic' is misleading since it is not only the lack of oxygen, but also of glucose and blood flow that are essential in inducing and maintaining tissue depolarization. Therefore, here we use the term 'persistent depolarization' to describe indefinitely prolonged depolarizations under conditions of severe ischemia (Table 1). 'Terminal depolarization' is used more specifically to describe persistent depolarization that endures until tissue becomes infarcted.

As discussed in the following, it is the initial persistent depolarization that triggers a loss of ion homeostasis and cytotoxic edema, and therefore marks the onset of structural injury and countdown to irreversible damage, in both global ischemia and the core of focal ischemia. Delayed lesion expansion in focal ischemia occurs in a similar fashion, triggered by secondary spontaneous SDs that induce persistent/terminal depolarization and excitotoxic injury in the penumbra. Definitions of the ischemic core and penumbra used here are provided in Figure 2 and explained below.

Spreading depolarization triggers the loss of ion homeostasis and release of neurotransmitters after ischemic onset

The sequence of pathophysiologic events following severe ischemia has been well characterized and generally involves the rise of [K<sup>+</sup>]<sub>e</sub>, depolarization of presynaptic terminals, excessive extracellular accumulation of neurotransmitters, activation of N-methyl-D-aspartate (NMDA) receptors, a general loss of ion homeostasis (Ca<sup>2+</sup>, K<sup>+</sup>, Na<sup>+</sup>, H<sup>+</sup>, Cl<sup>-</sup>, HCO<sub>3</sub><sup>-</sup>) with attendant rise of intracellular Ca<sup>2+</sup>, and the onset of cytotoxic edema.<sup>67-69</sup> In the general literature, the central role of SD in these processes is rarely acknowledged. This again may be due to the historical view of asphyxial/anoxic depolarization as distinct from Leão's actively propagating phenomena. When the time course of the extreme ionic changes in ischemia were described, investigators noted the similarity to ionic changes during spreading depression (Figure 4). 28, 36, 70-<sup>73</sup> However, since only SD in normal brain (i.e., spreading depression, "a pathological event without pathology"<sup>70</sup>) was considered, it was difficult to reconcile these transient changes without damage to the persistent ionic changes associated with anoxic-ischemic damage. Hence the concepts of the ischemic penumbra and neuroprotection developed initially, and persist largely today, without consideration of the SD continuum. 26, 38, 39 Marshall was an exception to this trend in describing asphyxial depolarization as asphyxial SD.<sup>74</sup>

Understanding now that persistent DC shifts (i.e. anoxic depolarization) are SDs, there is unequivocal evidence that SD is the network/systems process that triggers the major changes of the ischemic pathophysiologic cascade. In various *in vivo* models including hypoglycemia, respiratory paralysis, and ischemia,  $[K^+]_e$  first rises slowly over 2-4 min until it reaches 9-11 mM, a "ceiling level" in the cortex which is only exceeded when SD occurs. Thus, the next phase is a sharp rise of  $[K^+]_e$  to a new equilibrium up to 75 mM, which coincides with the

negative DC shift that signals the onset of persistent depolarization (Figure 4B).<sup>25, 44, 72</sup> In the same simultaneous event, there is a sharp decline in extracellular Ca<sup>2+</sup> ([Ca<sup>2+</sup>]<sub>e</sub>) from 1.3 to <0.1 mM, [Cl]<sub>e</sub> from 150 to 95 mM, and [Na<sup>+</sup>]<sub>e</sub> from 150 to 60 mM.<sup>9, 25, 28, 73, 76-78</sup> These shifts develop in seconds, while prior to depolarization there is little change in these ions. The same results have been confirmed with imaging studies of global ischemia *in vivo* and oxygen-glucose deprivation *in vitro*: after onset of hypoxia-ischemia, the steep rapid rise in intracellular Ca<sup>2+</sup> occurs only as a consequence of persistent depolarization (Figure 5).<sup>48, 79-81</sup> By comparison, the time course of glutamate changes in relation to the onset of persistent depolarization has been more difficult to resolve *in vivo* since microdialysis techniques have limited resolution. However, several studies suggested a close association, with glutamate increasing at the time of depolarization or thereafter.<sup>82-84</sup> Recent use of amperometric techniques confirmed that a steep rise in glutamate after arterial occlusion develops simultaneous with depolarization onset, and does not precede it,<sup>85</sup> as for SD in normal cortex.<sup>86</sup>

The extreme ionic loading that occurs during the initial persistent depolarization wave might be sufficient to kill neurons simply as a consequence of the increased metabolic demand coupled with the lack of substrates to fuel ATP-dependent ion pumps. That is, even though many of the mechanisms of excitotoxic injury are active at this end of the SD continuum, including profound glutamate accumulation and Ca<sup>2+</sup> loading, it appears NMDA-dependent Ca<sup>2+</sup> pathways may not be required for injury. In some global ischemia and *in vitro* models, for instance, prevention of Ca<sup>2+</sup> loading or antagonism of NMDA receptors fails to protect against the initial structural injury induced by persistent depolarization. 48, 50, 87

Spreading depolarization causes cytotoxic edema and characteristic changes in imaging diagnostics of ischemic stroke

Persistent depolarization following severe ischemia is also an important mechanism to recognize since it induces the structural changes, known as cytotoxic edema, that are the basis of clinical stroke diagnosis by diffusion-weighted imaging. Disruption of the physiological ion gradients during SD results in intracellular water accumulation and abrupt neuronal and astroglial swelling. Neuronal cytotoxic edema involves a plasma membrane reorganization that gives dendrites the appearance of beads on a string, termed dendritic beading (Figure 6A,B). Neuronal and astroglial swelling was first recognized as an abrupt increase in cortical tissue impedance that accompanied the 'asphyxial depolarization', <sup>88, 89</sup> a change also observed for SD in normal brain. <sup>74</sup> These results provided evidence of water and chloride uptake into apical dendrites, <sup>90, 91</sup> and dendritic swelling was visualized using electron microscopy. <sup>92</sup> Cytotoxic edema following persistent depolarization of severely ischemic cortex thus results in a 50-65% shrinkage of the extracellular volume, similar to that during SD in normal brain. <sup>52, 93-95</sup>

These structural changes can be visualized by magnetic resonance imaging (MRI) of restricted water diffusion in cerebral gray matter. Diffusion MRI techniques are a clinical standard in the diagnosis of ischemic stroke, since they have high sensitivity and specificity and characteristic changes are visible within minutes of stroke onset (Figure 6C,D). <sup>96</sup> The decrease in diffusion coefficient reflects restricted intracellular movement of water following edema onset and the development of beaded neurite morphology. <sup>97</sup> Importantly, the imaging changes occur abruptly and simultaneously (within the resolution of MRI sequences) with the negative DC shift of persistent depolarization. <sup>94, 98</sup> SD is sufficient to induce the imaging changes since diffusion restriction is observed as a propagating pattern even during SD in normally perfused cortex. <sup>99</sup>

Some have disputed whether diffusion restriction after stroke is a consequence of depolarization, 100, 101 but this question was conclusively resolved with two-photon real-time imaging of global ischemia in the mouse. 48, 102 About 2-3 min after ischemia onset, prior to any structural changes to cellular processes, persistent depolarization developed with its attendant spreading wave of increased intracellular Ca<sup>2+</sup>. This was followed, ~6 seconds later, by abrupt beading of dendrites and astroglial swelling that progressed in a spreading pattern after the SD wavefront (Figure 6A,B). These structural changes persist as long as depolarization is maintained and mark the onset of permanent damage to synaptic circuitry. 103

While it has been assumed that neurons swell during SD because osmotically obligated water follows Na<sup>+</sup>, Cl<sup>-</sup> and Ca<sup>2+</sup> influx, pyramidal neurons do not express functional aquaporins and are largely water-impermeable under acute osmotic stress.<sup>104</sup> Recent evidence rather suggests that water is carried by select chloride-coupled neuronal cotransporters as a consequence of the altered electrochemical gradients during SD.<sup>105</sup>

#### Persistent depolarization defines the core of severe focal ischemia

The work of Lindsay Symon and colleagues was the first to suggest a connection between persistent depolarization and permanent damage from severe focal ischemia. An early study suggested that damage from MCAO was confined to regions with the lowest post-occlusive blood flow (<10 ml/100g/min). To investigate what changes occur at this threshold, they examined the effects of progressive ischemia on cortical physiology by combining MCAO with controlled steps of exsanguination (hypotension). They found that  $[K^+]_e$  levels changed steeply according to a flow threshold of 8-11 ml/100g/min, with  $[K^+]_e$  remaining <10 mM above this range, but rising *persistently* to a range of 30-90 mM below the threshold. Of note, sharp but

*transient* rises in  $[K^+]_e$  and decreases in  $[Ca^{2+}]_e$  were also observed at higher levels of flow.  $^{26, 28, 107}$  A similarity to spreading depression was noted for the transients, but SD was not invoked to explain the sharp, persistent increases, which were attributed generically to ion pump or membrane failure. This membrane failure, marked by the persistent  $[K^+]_e$  increase, was proposed as the sign of impending infarction. Subsequent work has confirmed that the  $[K^+]_e$  elevation (and  $[Ca^{2+}]_e$  depletion) in the core of focal ischemia is triggered and maintained by persistent depolarization, as for global ischemia reviewed above.  $^{107, 108}$ 

The main legacy of this work was not the role of SD in focal ischemia, however, but rather the classical concept of the ischemic penumbra (Figure 2A). The threshold for the steep rise of  $[K^+]_e$  (persistent depolarization) and consequent structural damage was considerably lower than that for functional failure (suppression of electrocorticogram), identified as ~20 ml/100g/min. This suggested the idea of a penumbra between the dual thresholds, where neurons remain structurally intact but functionally inactive.<sup>38, 39, 109</sup> Thus, the inner boundary of the ischemic penumbra was defined as the spatial limit of persistent depolarization, which defines the ischemic core (Figure 2A).

Three determinants of neuronal damage: depolarization, impaired energy supply, and time

The threshold duration for persistent mass depolarization to cause permanent neuronal injury has been termed the commitment point.<sup>35</sup> The commitment point is not a universal value but depends strongly on the model and the level of residual perfusion, developmental stage and cell populations, and also the marker of damage chosen.<sup>110-112</sup> Threshold durations have been reported as short as 5 min for selective neuronal injury and as long as 60 min for pannecrosis.<sup>113</sup>, In another noteworthy study of global ischemia, it was shown that 15 min of persistent

depolarization, but not 10 min, is sufficient to cause massive neuronal necrosis. <sup>115</sup> Interestingly, animals that did not develop SD, despite severe ischemia at 10% baseline blood flow for 20 min, exhibited minimal or no histologic damage. Thus, depolarization appears to be a requirement for severe acute neuronal damage to develop from ischemic insults of these durations. <sup>103, 115, 116</sup> Critically, however, ischemia is also required. While persistent depolarization will eventually cause infarction even in healthy brain, <sup>23</sup> 1 hr of persistent depolarization resulted in cortical infarction only when accompanied by severe ischemia. <sup>117</sup> Thus, as discussed below, it appears that there are three key determinants for lesion development: depolarization, impaired energy supply, and a minimum duration of each.

It is noteworthy that the minimum durations for depolarizations to cause neuronal cell death appear to be shorter than the maximum durations for reversibility of depolarization. In focal ischemia, for instance, reversal of persistent depolarization in the ischemic core has been observed even after 3 hr.<sup>63</sup> Importantly, this means that reversal of the negative DC shift (i.e. at least partial repolarization) is not an indicator that tissue will survive, as the commitment point for cell death may have already been crossed.<sup>63</sup>

### IV. Lesion Expansion in the Focal Ischemic Penumbra

In comparison to global ischemia, focal ischemia presents a more complex scenario in which a gradient of blood flow and impaired metabolism exists from the ischemic core, through the classical penumbra, and into the normally perfused periphery. Following ischemic onset, SD first develops in the core, where it is persistent and thus the only wave to affect this region. <sup>31, 32, 49</sup> The initial SD is not restricted to the core, however, but propagates outward in a radial pattern through ipsilateral cortex, traversing tissue with a gradient of increasing blood flow. In these

regions, the wave transitions to a transient event with prolonged duration in the penumbra and short duration in non-ischemic cortex (Figures 2A,3). Different depolarization durations are determined by residual perfusion, and thus reflect the perfusion gradient. With the passage of time, additional SDs arise due to energy supply-demand mismatch in the classical penumbra, or even in more peripheral cortex with impaired metabolism but preserved excitability (Figure 2B). These waves can propagate in diverse patterns such as spreading radially or cycling through the penumbra around the ischemic core, sometimes repeatedly, following the path of greatest susceptibility. 49, 63, 119, 120

The causal role of secondary spreading depolarizations in ischemic lesion expansion

This pivotal question of causality (together with the non-injurious nature of SD in normal cortex) has perpetuated skepticism about the relevance of secondary SDs in acute brain injury. There are now, however, several lines of evidence that directly address it (Table 2). The first is a series of studies that were conducted independently in three different laboratories and, remarkably, published in the same year. Lach study used the same general approach to address causality: determine whether additional SDs, induced experimentally (in remote tissue) and propagating into the ischemic focus, augment lesion growth compared to the ischemic insult with sham SD elicitation. Considered together, the studies used two different methods to induce SD (K<sup>+</sup> microinjection, electrical stimulation), two models of focal ischemia (intraluminal thread or photothrombosis with common carotid artery occlusion), and three methods to assess lesions [diffusion-weighted MRI, H&E histology, and triphenyltetrazolium chloride (TTC)]. All studies found that the experimental groups with a greater number of SDs had larger infarct volumes (25-50% increases).

The study by Busch et al. also provided a second line of direct evidence. A series of diffusion-weighted MRIs (DWI) were obtained every 15 min after stroke in synchrony with remote SD induction. They found that the persistent diffusion lesion grew in a stepwise fashion through 2 hr post-stroke, in synchrony with the invasion of SD into the penumbra, thereby directly confirming the effect of SD inferred from final lesion volumes. In particular, SDs caused a transient increase in DWI signal intensity throughout the ipsilateral cortex, but a small rim around the existing lesion did not recover, becoming indistinguishable from the lesion core. Similar results were obtained in a separate study using NADH (nicotinamide adenine dinucleotide) fluorescence imaging. These experiments not only directly visualized a causal role of SD in lesion growth, but also suggested how this is effected: by inducing terminal

depolarization in the inner penumbra, thus expanding the zone of the terminally depolarized core (Figure 2B).

This conclusion is supported by electrophysiological studies that have shown terminal depolarizations develop in a delayed fashion as a consequence of the spread of spontaneous SDs. 31, 63, 65, 66, 85 Surprisingly, these delayed terminal depolarizations are observed not only in the classical penumbra, where metabolism is more severely impaired, but also in tissue with preserved spontaneous activity. 85 That propagating SDs can induce terminal depolarization under conditions of metabolic compromise is confirmed in single neurons 133 and in *in vivo* models of partial global ischemia. 46 Together, these studies provide a third demonstration of SD's causal effect, since it is the propagating wave that induces terminal depolarization, regardless of how or where the SD was remotely initiated.

How can an invading SD cause terminal depolarization in tissue where baseline blood flow was previously adequate to maintain membrane integrity? It is possible that the blood flow requirement for restoration of membrane potentials is higher than that for maintenance. However, it is also known that the SD wave itself induces complex perfusion changes that affect the tissue's capacity to repolarize.<sup>7, 134, 135</sup> While SD in uninjured cortex evokes a spreading hyperemia followed by oligemia, SD in the penumbra elicits a blunted, absent or inverse hemodynamic response, known as spreading ischemia, due to impaired neurovascular coupling and reduced perfusion pressure. As in hyperemia, the perfusion decrease follows the depolarization, and does not precede it. This is also a graded phenomenon, with the perfusion waveform changing shape as SD traverses the penumbra. The blood flow response is a transient decrease followed by increase in the outer penumbra, a transient decrease only in a middle zone, and a persistent decrease in the inner penumbra (Figure 2B).

As a fourth piece of direct evidence of SD's adverse effect, the persistent decreases in perfusion have a cumulative effect with each repetitive SD, progressively increasing the degree and spatial extent of ischemia in a stepwise manner. <sup>49, 60, 120, 137</sup> This effect of SD to exacerbate ischemia results in prolongation of depolarization by reducing energy supply and perhaps vascular clearance of [K<sup>+</sup>]<sub>e</sub>. <sup>7, 141</sup> In the most severe cases, it enables terminal depolarization (Figure 2B). <sup>46, 59, 139</sup> In other words, SD sows the conditions for its own destructive effect. The reader is referred to previous reviews on the vicious cycle of SD-induced [K<sup>+</sup>]<sub>e</sub> elevation leading to vasoconstriction and hence prolonged depolarization in nitric oxide-depleted tissue. <sup>8, 142</sup>

#### Comparison of initial terminal and secondary spreading depolarizations

As discussed, reasonable doubt of the causal role of secondary SDs in time-dependent growth of focal infarcts has been obviated by use of advanced real-time monitoring, including MRI, NADH fluorescence, two-photon and laser speckle imaging, in combination with electrophysiology (Table 2). The direct effect of SD as executioner of vulnerable tissue is observed, as spreading waves induce further terminal depolarization and expand the infarct core. Here, the effect of terminal depolarization to induce persistent loss of ion homeostasis and structural damage is very similar to that of the initial terminal depolarization in the ischemic core. <sup>66, 143</sup> There are, however, critical differences between initial and secondary SDs apart from the triggering mechanisms described above. The first is that the initial terminal depolarization in the ischemic core *follows* the critical reduction in blood flow from arterial occlusion, whereas delayed secondary SDs *induce* the perfusion decreases that prevent or delay recovery in the penumbra (Figure 2). Second, in the case of secondary SDs, neuronal damage can result not only from a single persistent depolarization, but also from the cumulative effects of multiple transient

SDs, particularly if they are prolonged or recur in high numbers. 35, 63, 144, 145 Dendrites, for instance, can undergo repeated rounds of beading and recovery with each transient SD until eventually beading becomes terminal. 143, 146 This progressive course toward permanent injury depends in part on the proximity of cells to capillaries and may develop in specific microdomains of more severe hypoxia/ischemia. 56, 143 During repetitive SDs, the failure of subsets of neurons to repolarize may underlie the shallow negative ultraslow potential (NUP) that is sometimes observed. 10, 147 Third, in comparison to the initial depolarization of ischemia, neuronal injury from secondary SDs may be more dependent on excess accumulation of extracellular glutamate and NMDA receptor-mediated Ca<sup>2+</sup> loading 148. In metabolically compromised but viable neurons, a single SD causes cell death by inducing an irrecoverable Ca<sup>2+</sup> increase in apical dendrites that then spreads to the soma. 133 Excess glutamate release and NMDA receptor activation are required, since persistent Ca<sup>2+</sup> loading and cell death are prevented in the same conditions by NMDA receptor antagonism. Moreover, bursts of glutamate release that occur in vivo during delayed penumbral lesion growth are observed only in synchrony with SDs, and not independently.<sup>64</sup> Thus, it appears that glutamate excitotoxicity occurs only in connection with SD and that excess glutamate signaling and SD are merely different facets of the same secondary injury process. The different role of NMDA receptors in secondary SDs as opposed to the initial persistent depolarization in the ischemic core has important treatment implications. 6,8

#### V. Other Models of Cortical Lesion Development

Ischemic stroke is a model disease for the study of acute brain injury since the cause of cortical dysfunction is singular (vascular occlusion), the onset of pathology is extreme and

abrupt, and animal models are well established. Furthermore, ischemia is an important component of other types of stroke as well as traumatic brain injury (TBI), which are more multifactorial, and the concepts of secondary injury and neuroprotection were conceived largely from the study of ischemic stroke. Accordingly, characterization of the SD continuum in ischemic stroke, as described above, has provided a conceptual framework for understanding how SD may be involved in acute neuronal damage from other causes.

#### Subarachnoid hemorrhage

Aneurysmal subarachnoid hemorrhage (SAH) is a stroke sub-type in which cortical ischemic lesions are observed in two primary phases, early and delayed. Early lesions develop in laminar or band-like patterns of contiguous cortex or symmetrically in midline regions (Figure 6D). 149, 150 Delayed lesions develop around 6-7 days after aneurysm rupture, often in conjunction with neurologic decline in a condition known as delayed cerebral ischemia (DCI). Cortical lesions are often found in regions covered with blood, such as a sulcus or fissure with a thick subarachnoid clot. 151-154 Furthermore, the likelihood of DCI correlates with the amount of subarachnoid blood 155 and the time-course of DCI development corresponds with that of hemolysis. 156

These observations led to the idea that delayed lesions develop from the release of hemolysis products into the subarachnoid space. To model this, the rat cortex was superfused with artificial cerebrospinal fluid (ACSF) containing high concentrations of K<sup>+</sup> and free hemoglobin.<sup>57</sup> These conditions were sufficient to trigger SDs that recurred repeatedly over several hours. Importantly, the electrophysiologic changes developed independently, without prior decrease in blood flow. Rather, it was found that SDs induced a profound constriction in

the microvasculature, termed 'cortical spreading ischemia'. Repeated SDs thus induced and sustained ischemic conditions reaching ~10% basal cerebral blood flow for up to 2 hr. Despite return of baseline blood flow and tissue repolarization after washout with normal ACSF, bandlike cortical infarcts were observed at sacrifice 24 hr later. Therefore, cortical infarcts developed in this model through a pathophysiologic cascade similar to that in ischemic penumbra: SD induces ischemic conditions that preclude rapid recovery from depolarization. Also similar is that the commitment point for cell death was reached, despite subsequent recovery of perfusion. Importantly, spreading ischemia is an essential mechanism in this sequence, since lesion development could be blocked by application of a nitric oxide donor or the calcium channel antagonist, nimodipine, both of which at least partially reverted the spreading ischemia to spreading hyperemia. 158, 159

#### Endothelin model

Another model of cortical neuronal necrosis investigates the effects of mild but prolonged focal cerebral ischemia. Endothelin is a peptide that promotes vasoconstriction and is implicated in a number of disease states. When 1 µM endothelin-1 (ET-1) is topically applied to the rat cortex, CBF remains above the ischemic threshold (~75±15% of baseline), but several spontaneous SDs are observed in 50% of animals. Interestingly, only the animals with SDs develop regions of selective neuronal death after 24 hr. Interestingly, only the animals with SDs were a cause or consequence of neuronal injury, SDs were elicited experimentally in remote cortex and propagated into the ET-1 window in animals that did not develop SD spontaneously. In each case, necrosis developed similar to animals with spontaneous SDs, and neuronal death only occurred in regions exposed to ET-1. Similar to studies of severe focal ischemia 130-132, these

results support the causal role of SDs as a determinant of neuronal cell death even in mild ischemia.

#### Traumatic brain injury

Is the SD continuum observed in acute brain lesions developing from causes other than cerebrovascular disease? TBI is the only other condition in which this question has been addressed experimentally, albeit to a much lesser extent. The injury cascade following cerebral contusion is very similar to that after ischemia, including an early rise in [K<sup>+</sup>]<sub>e</sub>, elevation of extracellular glutamate, and neuronal injury resulting from excitotoxic Ca2+ overload. 161-163 While an initial SD at the time of injury has been shown in multiple studies, 164-167 to date only two studies have specifically examined early ionic changes in relation to histologically confirmed lesions. Nilsson et al. found an increase in [K<sup>+</sup>]<sub>e</sub> (3.0 to 40 mM) and decrease in [Ca<sup>2+</sup>]<sub>e</sub> (1.1 to 0.1 mM) immediately after contusion that corresponded with a negative DC shift. 168 These changes persisted for 5-15 min in the region where a lesion developed, but for only a few minutes in adjacent tissue that survived. Similarly, Takahashi et al. found a permanent increase in [K<sup>+</sup>]<sub>e</sub> (4.0 to 50 mM) in tissue with a histologic contusion after a high impact injury, but only a transient increase in  $[K^+]_e$  (4.0 to 30 mM) in animals that did not develop a contusion after low impact injury. 161 These results demonstrate that SD occurs at the moment of traumatic impact, and that the SD is prolonged when a region of neuronal injury develops.

After the initial impact, spontaneous secondary SDs have been observed for hours to days in some models, but not others. 167, 169-174 Whether they occur and their impact on lesion development seem to depend on injury severity, 165, 174 the extent of a metabolic penumbra, and the presence of secondary insults (e.g., elevated intracranial pressure and hypotension). In the

controlled cortical impact model, von Baumgarten et al. found no effect of remotely elicited SDs on contusion volume, despite a 6-fold increase in the number of SDs in experimental vs. control animals.<sup>164</sup> Sword et al., by contrast, showed that remotely elicited SDs caused reversible but then terminal dendritic beading in the same model.<sup>146</sup> In fluid percussion injury, increases in intracranial pressure to levels observed in clinical severe TBI (30 mm Hg) were associated with continuous repetitive SDs, even in the contralateral hemisphere.<sup>165</sup>

The anatomic pathology of clinical TBI consists not only of contusions, however, but may also include intracerebral hemorrhage, diffuse axonal injury, subdural or epidural hematoma, or any mix of these. Subdural hematoma in particular is one of the most common TBI lesions and is associated with high morbidity and mortality. To study its pathophysiology, Miller et al. developed a rat model in which 400 ul of blood is injected into the subdural space. 175 This results in a large cortical lesion, comprising 15% of hemispheric volume, within 4 hr. The lesion is ischemic in nature, as indicated by H&E histopathology and measurement of blood flow, and is associated with cytotoxic edema and a large glutamate surge. 176, 177 Considering the similarities to focal ischemia, including neuroprotection by hypothermia and NMDA receptor antagonists. <sup>178, 179</sup> electrophysiology was performed to investigate the SD continuum (Figure 7). Preliminary results suggest that the infusion of subdural blood acutely induces terminal depolarization in cortex that evolves to infarction. In the infarct periphery, the initial SD is prolonged, lasting up to 15 min, and spontaneous SDs of shorter duration are subsequently observed throughout 4 hr of monitoring (JMH and JAH, unpublished). SDs are also observed in a swine model of intracerebral hemorrhage, <sup>180</sup> further suggesting that hemorrhagic lesions might explain the high incidence of SD in patients with severe TBI<sup>181, 182</sup> as compared with contusional rodent models. In general, the mixed pathology and heterogeneous nature of clinical TBI present serious challenges for animal modeling, especially considering that the degree and volume of such injuries that are survivable in humans are orders of magnitude greater than those in rodents.

#### VI. Pre-Conditioning: Is Spreading Depolarization Protective?

A substantial literature has accumulated showing that pre-conditioning the cortex with SDs has a neuroprotective effect against subsequent ischemia. <sup>183-187</sup> In such experiments, SD is typically provoked with KCl application to the cortex for 2-3 hr at an interval of 1-7 days prior to induction of global or focal ischemia. Compared to control hemispheres or animals, preconditioning results in significant reduction of the final cell death count or infarct size. The mechanism of neuroprotection likely involves upregulation of cytokines and growth factors, <sup>187-189</sup> down-regulation of metabolism. <sup>190</sup> and altered neurotransmission. <sup>191</sup>

The protective effects of SD pre-conditioning offer potential insight into mechanisms of ischemic tolerance, but have also been advanced as a reason for skepticism concerning the adverse effects of SDs that occur *after* brain injury. We note, however, that the pre-conditioning and post-injury concepts are entirely congruent. First, it is a general principle of physiology that sub-lethal challenges can build resistance and protection against subsequent threats. Thus, neuroprotective pre-conditioning is a phenomenon also observed with ischemia, hypoxia, and glutamate. Second, pre-conditioning is not applicable to an acutely developing brain injury since SDs are initiated by the injury and not before. An exception occurs in patients who are at risk for a 'second hit' within the time window (days) for pre-conditioning, as in the case of DCI after SAH. However, clinical data demonstrate the deleterious nature of both early and delayed SDs even in this condition. 58, 192, 193 Third, the effects of SD can be spatially disparate depending on local conditions of cortex, as explained above. A wave could confer a net benefit in normally

perfused regions remote from an injury focus, but the same wave may trigger vasoconstriction and persistent depolarization in the injury penumbra. Aside from pre-conditioning, remote beneficial effects of SD may include induction of neurogenesis or facilitation of plasticity. <sup>194-196</sup> Whether such effects influence functional recovery or counterbalance the harm of SD deserves further study.

#### **VII. Conclusions**

In view of evidence from these diverse animal models, it appears SD is a necessary and ubiquitous mechanism for the development of pannecrotic and selective neuronal lesions of the cerebral cortex. In every model studied to date, including global ischemia, focal ischemia, products of hemolysis, endothelin, contusion, and hematoma, tissue fate is determined by the occurrence of prolonged or persistent depolarization. The role of depolarizations is causal, as shown by real-time monitoring/imaging of multiple physiologic variables during spontaneous SDs, and also by experimental induction of exogenous SDs. Furthermore, observations from these studies unite the historically separated phenomena of spreading depression and anoxic depolarization into a singular class, as presaged by Leão and described as the SD continuum. The continuum is most notably evidenced by the continuity of singular waves that transform from persistent to progressively shorter SDs as they propagate peripherally from an initial ischemic event, and the same full continuum of singular waves that arise spontaneously as a secondary injury process.

Importantly, the SD continuum is not a semantic formulation, but rather is a pathophysiologic concept that is essential for understanding how lesions develop in cerebral cortex and some other gray matter structures. After ischemic onset, the occurrence of persistent

depolarization is the causal switch between mild ionic changes and the near-complete breakdown of transmembrane gradients, coupled with the structural damage of cytotoxic edema. The study of persistent depolarization in the ischemic core further informs the mechanism of secondary ischemic lesion growth: spontaneous SDs propagate to the innermost penumbra where they expand the core region of persistent depolarization that is fated for infarction. Finally, when it is considered that the commitment point for cell death is reached after a finite duration, the lessons of persistent/terminal depolarization also apply to transient depolarizations occurring in high numbers or with prolonged durations. As illustrated in the hemolysis and endothelin models, such repetitive SDs are a necessary and determining factor for neuronal lesion development. In both the hemolysis model and in secondary ischemic lesion growth, SDs cause not only the ionic and structural changes, but also the ischemic conditions (through spreading ischemia) necessary for their lasting detrimental effects.

Results of ongoing translational research suggest that these pathophysiologic concepts are also essential to understanding human disease. Continuous electrocorticographic (ECoG) monitoring of more than 500 patients by the COSBID group has shown that SDs occur in a very high proportion (55-90%) of patients with acute brain injury, and that they often occur in high numbers for days to weeks after injury. <sup>182, 192, 197-199</sup> As in animals, SDs in patients are associated with excitotoxic injury, <sup>200-202</sup> metabolic crisis, <sup>201, 203-206</sup> decreased blood flow, <sup>58, 207, 208</sup> new lesion development, <sup>58, 192</sup> and poor outcomes <sup>182, 209</sup>. The framework of the SD continuum is necessary to understand these events, since they often have characteristics that defy categorization in the historic dichotomy of 'spreading depression' and 'anoxic depolarization'. <sup>10</sup> Furthermore, the continuum provides a working hypothesis and informs interpretation of clinical neuromonitoring data. For instance, the evidence from experimental stroke that each SD has detrimental effects

when it reaches the most metabolically compromised tissue, inducing decreased perfusion and terminal depolarization, suggests that detection of any SD may be interpreted by the neurointensivist as a warning sign that secondary injury is occurring somewhere in the brain, even if the SD has a short duration with rapid recovery of spontaneous activity at the recording site. This is analogous to detection of a tsunami by an ocean buoy, providing warning of expected effects at distant shores. Experimental studies further demonstrate that SDs are an essential link in the causal chain between triggering insult and neuronal cell death. Thus, it is a fallacy to conclude that SDs in patients are an epiphenomenon based on their upstream triggers, whether systemic insults such as hypoxia, hypotension, hypoglycemia, or pyrexia, <sup>60, 123, 210, 211</sup> or more subtle changes in tissue microenvironment. Rather, identifying causes of secondary SDs may lead to refinements in neurointensive care —whether medications, improved perfusion and temperature management, or minimizing patient stimulation—that minimize the probability of SDs and therefore limit damage and improve outcomes.

#### **ACKNOWLEDGMENTS**

Supported by the Mayfield Education and Research Foundation (JAH), Deutsche Forschungsgemeinschaft (DFG DR 323/6-1 to JPD; DFG DR 323/5-1 to JPD, JW, OS, RG), the Bundesministerium für Bildung und Forschung (Center for Stroke Research Berlin, 01 EO 0801; BCCN 01GQ1001C B2 to JPD), Era-Net Neuron 01EW1212 (JPD), the Hungarian Scientific Research Fund (Grant No. K111923 to EF), the Bolyai János Research Scholarship of the Hungarian Academy of Sciences (BO/00327/14/5 to EF), U.S. Department of Defense (CDMRP PR130373 to KCB), the National Institutes of Health (NS085413 to KCB; NS083858 to SAK), and the Wellcome Trust (HICF 0510-080 to MGB).

#### **AUTHOR CONTRIBUTIONS**

JAH wrote the initial draft, conceived and prepared the figures and tables, and edited and approved the manuscript.

CWS, SAK, CA, JMH, and BF contributed to the initial draft, prepared figures, and edited and approved the manuscript.

DA, MGB, KCB, APC, MAD, CD, MF, EF, DF, RG, RH, ML, SM, AIO-F, FR, ESR, OWS, RS-P, ES, MS, AJS, AU, MBW, MKLW, OWW, and JW edited and approved the manuscript.

JPD contributed to conceptual design and initial draft of the paper and edited and approved the manuscript.

#### DISCLOSURE/CONFLICT

The authors have no conflicts of interest to disclose.

#### **TABLES**

Table 1. Definitions of spreading depolarization and spreading depression		
Spreading depolarization	A self-propagating wave of abruptly developing, near-complete breakdown of transmembrane ion gradients in neurons and astrocytes <i>en masse</i> that spreads through contiguous cerebral gray matter at a typical velocity of 2-5 mm/min (range: 1-9 mm/min) and is locally sustained for at least 15 sec. Depolarization can be recorded as a negative shift of the extracellular direct-current potential (frequency range <0.05 Hz).	
Modifiers	Spreading depolarization can be characterized along the continuum with further descriptors. Thes typically apply to the wave only at the point of monitoring, as characteristics vary along the spatia path of propagation according to local baseline conditions, particularly in brain injury. The followin adjectives are listed as suggestions and do not imply distinct classes or subtypes.	
Transient	Indicates finite duration of depolarization with confirmed tissue repolarization. Durations may vary.	
	Short-lasting Indicates a duration that is observed in intact, normally perfused brain, typically in the range of ~20 to 180 sec depending on species and recording method	
	Prolonged or long-lasting Indicates a duration longer than that observed in intact, normally perfused brain and suggests some degree of dysfunction or metabolic compromise that delays repolarization	
Persistent	Indicates that depolarization is indefinitely prolonged and tissue will not repolarize unless conditions change. Persistence refers to the depolarization duration of an individual wave in a local region of monitored tissue, and should not be interpreted to indicate multiple repetitive waves or to describe the spatial extent (or duration) of a wave's travel through adjacent tissues.	
Terminal	The meaning is similar to persistent, but indicates specifically that repolarization did not occur or that depolarization persisted long enough for tissue infarction.	
Anoxic, asphyxial, or aglycemic	Used historically to describe the initial spreading depolarization that occurs in tissue subjected to the corresponding insult. In such tissue, depolarization is persistent as long as the insult continues. For focal insults, the depolarization becomes transient, repolarizing without a change in conditions, when it spreads to tissue beyond the insult.	
Spreading depression	A wave of depression in spontaneous activity of the electrocorticogram (>0.5 Hz) that propagates through contiguous cerebral gray matter at a typical velocity of 2-5 mm/min. Spreading depression is a consequence of spreading depolarization.	
<u>Uses</u> Historical/ migraine	Current use of the term in migraine research, and historical use throughout neuroscience, also implies the spreading depolarization of neurons/astrocytes (and corresponding negative shift of extracellula DC potential) that causes the depression of spontaneous activity. For purposes of historical review spreading depression is used in this broad sense throughout the manuscript unless further specified Spreading depression has also historically implied a short-lasting transient depolarization in normal brain with benign consequence. <sup>214</sup>	

Brain In the injured brain, spreading depolarization often occurs in tissue that is already electrically silent

injury and the electrocorticogram (> 0.5 Hz) cannot be further depressed. Therefore, spreading

depolarization is not always accompanied by spreading depression and the terms are not diagn.

ace term spr.

aced by spreace
ed by spreacing dep,
geably when ambiguity
orticogram in the injured bra. synonymous. The differentiation between spreading depolarizations with and without spreading depression has diagnostic and prognostic significance. 10, 182, 197, 198, 209 To allow this distinction, we recommend the term spreading depression be used only to describe the depression of spontaneous

## Table 2. Evidence for the role of spreading depolarizations in penumbral expansion of focal ischemic lesions

## Correlational evidence

- 1 Greater burden of spontaneous SDs is associated with larger infarct volumes<sup>29, 31, 63</sup>
- 2 Therapies that inhibit spontaneous SDs also reduce infarct volumes 121-129

## Proofs of causality

- SDs that are elicited remote from lesion and propagate into penumbra increase infarct volumes 60, 130-132, 144
- 2 Ischemic core expansion is time-locked to SD entering penumbra, as visualized with serial DW-MRI and NADH fluorescence imaging<sup>63, 130</sup>
- 3 Electrophysiologic recordings of delayed, terminal depolarization induced by propagating SD<sup>31, 63-66</sup>
- 4 Blood flow recordings demonstrating persistent perfusion decreases induced by SD; corresponding expansion of ischemic zone 46, 49, 59, 60, 120, 137, 139
- 5 Demonstration of terminal dendritic beading of penumbral neurons induced by repetitive SDs<sup>143</sup>

**Epiphenomenon** (noun): a secondary effect or byproduct that arises from a disease but does not causally influence it

SD=spreading depolarization; DW-MRI=diffusion-weighted magnetic resonance imaging; NADH=nicotinamide adenine dinucleotide

## **REFERENCES**

- 1. Stocchetti N, Taccone FS, Citerio G, Pepe PE, Le Roux PD, Oddo M *et al.*Neuroprotection in acute brain injury: an up-to-date review. *Crit Care* 2015; 19: 186.
- 2. Leao AAP. Spreading depression of activity in the cerebral cortex. *J Neurophysiol* 1944; 7: 359-90.
- 3. Strong AJ, Fabricius M, Boutelle MG, Hibbins SJ, Hopwood SE, Jones R *et al.* Spreading and synchronous depressions of cortical activity in acutely injured human brain. *Stroke* 2002; 33(12): 2738-2743.
- 4. Lauritzen M, Dreier JP, Fabricius M, Hartings JA, Graf R, Strong AJ. Clinical relevance of cortical spreading depression in neurological disorders: migraine, malignant stroke, subarachnoid and intracranial hemorrhage, and traumatic brain injury. *J Cereb Blood Flow Metab* 2011; 31(1): 17-35.
- 5. Somjen GG. Mechanisms of spreading depression and hypoxic spreading depression-like depolarization. *Physiological Reviews* 2001; 81(3): 1065-1096.
- 6. Pietrobon D, Moskowitz MA. Chaos and commotion in the wake of cortical spreading depression and spreading depolarizations. *Nat Rev Neurosci* 2014; 15(6): 379-93.
- 7. Ayata C, Lauritzen M. Spreading Depression, Spreading Depolarizations, and the Cerebral Vasculature. *Physiological Reviews* 2015; 95(3): 953-993.
- 8. Dreier JP. The role of spreading depression, spreading depolarization and spreading ischemia in neurological disease. *Nat Med* 2011; 17(4): 439-47.
- 9. Dreier JP, Reiffurth C. The Stroke-Migraine Depolarization Continuum. *Neuron* 2015; 86(4): 902-922.
- 10. Dreier JP, Fabricius M, Ayata C, Sakowitz O, Shuttleworth CW, Dohmen C *et al*. Guidelines of the COSBID study group on recording and analysis of spreading depolarizations in the clinic. *Journal of Cerebral Blood Flow and Metabolism* 2016.
- 11. Leao AAP. Further observations on the spreading depression of activity in the cerebral cortex. *J Neurophysiol* 1947; 10: 409-14.
- 12. Morlock NL, Mori K, Ward AA, Jr. A Study of Single Cortical Neurons during Spreading Depression. *J Neurophysiol* 1964; 27: 1192-8.
- 13. Grafstein B. Mechanism of spreading cortical depression. *J Neurophysiol* 1956; 19(2): 154-71.

- 14. Collewijn H, Harreveld AV. Membrane potential of cerebral cortical cells during spreading depression and asphyxia. *Exp Neurol* 1966; 15(4): 425-36.
- 15. Van Harreveld A, Stamm JS. Cerebral asphyxiation and spreading cortical depression. *Am J Physiol* 1953; 173(1): 171-5.
- 16. Van Harreveld A, Stamm JS. Vascular concomitants of spreading cortical depression. *J Neurophysiol* 1952; 15(6): 487-96.
- 17. Leao AAP. Pial circulation and spreading depression of activity in the cerebral cortex. *J Neurophysiol* 1944; 7: 391-396.
- 18. Leao AAP, Morison RS. Propagation of spreading cortical depression. *J Neurophysiol* 1945; 8: 33-45.
- 19. Lashley KS. Patterns of cerebral integration indicated by the scotomas of migraine. *Archives of Neurology and Psychiatry* 1941; 46(2): 331-339.
- 20. Lauritzen M. Pathophysiology of the migraine aura. The spreading depression theory. *Brain* 1994; 117 ( Pt 1): 199-210.
- 21. Eikermann-Haerter K. Spreading depolarization may link migraine and stroke. *Headache* 2014; 54(7): 1146-57.
- 22. Eikermann-Haerter K, Negro A, Ayata C. Spreading depression and the clinical correlates of migraine. *Rev Neurosci* 2013; 24(4): 353-63.
- 23. Nedergaard M, Hansen AJ. Spreading depression is not associated with neuronal injury in the normal brain. *Brain Res* 1988; 449(1-2): 395-8.
- 24. Bures J, Buresova O. Die anoxischeTerminaldepolarisation als Indicator der Vulnerabilitat des Grosshirnrinde bei Anoxie un Ischamie. *Pflugers Arch* 1957; 264: 325-334.
- 25. Hansen AJ. Effect of anoxia on ion distribution in the brain. *Physiological Reviews* 1985; 65(1): 101-48.
- 26. Branston NM, Strong AJ, Symon L. Extracellular potassium activity, evoked potential and tissue blood flow. Relationships during progressive ischaemia in baboon cerebral cortex. *J Neurol Sci* 1977; 32(3): 305-21.
- 27. Nedergaard M, Astrup J. Infarct rim effect of hyperglycemia on direct-current potential and C-14 2-deoxyglucose phosphorylation. *Journal of Cerebral Blood Flow and Metabolism* 1986; 6(5): 607-615.

- 28. Harris RJ, Symon L, Branston NM, Bayhan M. Changes in extracellular calcium activity in cerebral ischaemia. *J Cereb Blood Flow Metab* 1981; 1(2): 203-9.
- 29. Mies G, Iijima T, Hossmann KA. Correlation between peri-infarct DC shifts and ischaemic neuronal damage in rat. *Neuroreport* 1993; 4(6): 709-11.
- 30. Hossmann KA. Periinfarct depolarizations. *Cerebrovasc Brain Metab Rev* 1996; 8(3): 195-208.
- 31. Dijkhuizen RM, Beekwilder JP, van der Worp HB, Berkelbach van der Sprenkel JW, Tulleken KA, Nicolay K. Correlation between tissue depolarizations and damage in focal ischemic rat brain. *Brain Res* 1999; 840(1-2): 194-205.
- 32. Koroleva VI, Bures J. The use of spreading depression waves for acute and long-term monitoring of the penumbra zone of focal ischemic damage in rats. *Proc Natl Acad Sci U S A* 1996; 93(8): 3710-4.
- 33. Nallet H, MacKenzie ET, Roussel S. The nature of penumbral depolarizations following focal cerebral ischemia in the rat. *Brain Res* 1999; 842(1): 148-58.
- 34. Buresh Y, Koroleva VI, Korolev OS, Maresh V. Changes in the constant potential in brain structures in rats during focal ischemia and systemic hypoxia. *Neurosci Behav Physiol* 1999; 29(5): 569-79.
- 35. Somjen GG. Irreversible hypoxic (ischemic) neuron injury. In: Somjen GG (ed) *Ions in the Brain*. Oxford University Press: New York, 2004, pp 338-372.
- 36. Hansen AJ, Lauritzen M. The role of spreading depression in acute brain disorders. *An Acad Bras Cienc* 1984; 56(4): 457-79.
- 37. Maranhao Filho P. Professor Leao's original note. *Arg Neuropsiquiatr* 2015; 73(8): 729.
- 38. Astrup J, Symon L, Branston NM, Lassen NA. Cortical evoked potential and extracellular K+ and H+ at critical levels of brain ischemia. *Stroke* 1977; 8(1): 51-7.
- 39. Astrup J, Siesjo BK, Symon L. Thresholds in cerebral ischemia the ischemic penumbra. *Stroke* 1981; 12(6): 723-5.
- 40. Canals S, Larrosa B, Pintor J, Mena MA, Herreras O. Metabolic challenge to glia activates an adenosine-mediated safety mechanism that promotes neuronal survival by delaying the onset of spreading depression waves. *J Cereb Blood Flow Metab* 2008; 28(11): 1835-44.
- 41. Raffin CN, Harrison M, Sick TJ, Rosenthal M. EEG suppression and anoxic depolarization: influences on cerebral oxygenation during ischemia. *J Cereb Blood Flow Metab* 1991; 11(3): 407-15.

- 42. Yamamoto S, Tanaka E, Higashi H. Mediation by intracellular calcium-dependent signals of hypoxic hyperpolarization in rat hippocampal CA1 neurons in vitro. *J Neurophysiol* 1997; 77(1): 386-92.
- 43. Hansen AJ, Hounsgaard J, Jahnsen H. Anoxia increases potassium conductance in hippocampal nerve cells. *Acta Physiol Scand* 1982; 115(3): 301-10.
- 44. Vyskocil F, Kritz N, Bures J. Potassium-selective microelectrodes used for measuring the extracellular brain potassium during spreading depression and anoxic depolarization in rats. *Brain Res* 1972; 39(1): 255-9.
- 45. Farkas E, Bari F, Obrenovitch TP. Multi-modal imaging of anoxic depolarization and hemodynamic changes induced by cardiac arrest in the rat cerebral cortex. *Neuroimage* 2010; 51(2): 734-42.
- 46. Bere Z, Obrenovitch TP, Bari F, Farkas E. Ischemia-induced depolarizations and associated hemodynamic responses in incomplete global forebrain ischemia in rats. *Neuroscience* 2014; 260: 217-26.
- 47. Aitken PG, Tombaugh GC, Turner DA, Somjen GG. Similar propagation of SD and hypoxic SD-like depolarization in rat hippocampus recorded optically and electrically. *J Neurophysiol* 1998; 80(3): 1514-21.
- 48. Murphy TH, Li P, Betts K, Liu R. Two-photon imaging of stroke onset in vivo reveals that NMDA-receptor independent ischemic depolarization is the major cause of rapid reversible damage to dendrites and spines. *J Neurosci* 2008; 28(7): 1756-72.
- 49. Kumagai T, Walberer M, Nakamura H, Endepols H, Sue M, Vollmar S *et al.* Distinct spatiotemporal patterns of spreading depolarizations during early infarct evolution: evidence from real-time imaging. *J Cereb Blood Flow Metab* 2011; 31(2): 580-92.
- 50. Jarvis CR, Anderson TR, Andrew RD. Anoxic depolarization mediates acute damage independent of glutamate in neocortical brain slices. *Cereb Cortex* 2001; 11(3): 249-59.
- 51. Ljunggren B, Ratcheson RA, Siesjo BK. Cerebral metabolic state following complete compression ischemia. *Brain Res* 1974; 73(2): 291-307.
- 52. Hossmann KA, Sakaki S, Zimmerman V. Cation activities in reversible ischemia of the cat brain. *Stroke* 1977; 8(1): 77-81.
- 53. Van Harreveld A, Hawes RC. Asphyxial depolarisation in the spinal cord. *Am J Physiol* 1946; 147(4): 669-84.

- 54. Piilgaard H, Lauritzen M. Persistent increase in oxygen consumption and impaired neurovascular coupling after spreading depression in rat neocortex. *J Cereb Blood Flow Metab* 2009; 29(9): 1517-27.
- 55. Chang JC, Shook LL, Biag J, Nguyen EN, Toga AW, Charles AC *et al.* Biphasic direct current shift, haemoglobin desaturation and neurovascular uncoupling in cortical spreading depression. *Brain* 2010; 133(Pt 4): 996-1012.
- 56. Takano T, Tian GF, Peng W, Lou N, Lovatt D, Hansen AJ *et al.* Cortical spreading depression causes and coincides with tissue hypoxia. *Nat Neurosci* 2007; 10(6): 754-62.
- 57. Dreier JP, Korner K, Ebert N, Gorner A, Rubin I, Back T *et al.* Nitric oxide scavenging by hemoglobin or nitric oxide synthase inhibition by N-nitro-L-arginine induces cortical spreading ischemia when K+ is increased in the subarachnoid space. *J Cereb Blood Flow Metab* 1998; 18(9): 978-90.
- 58. Dreier JP, Major S, Manning A, Woitzik J, Drenckhahn C, Steinbrink J *et al.* Cortical spreading ischaemia is a novel process involved in ischaemic damage in patients with aneurysmal subarachnoid haemorrhage. *Brain* 2009; 132(Pt 7): 1866-81.
- 59. Strong AJ, Anderson PJ, Watts HR, Virley DJ, Lloyd A, Irving EA *et al.* Peri-infarct depolarizations lead to loss of perfusion in ischaemic gyrencephalic cerebral cortex. *Brain* 2007; 130: 995-1008.
- 60. von Bornstadt D, Houben T, Seidel JL, Zheng Y, Dilekoz E, Qin T *et al.* Supply-Demand Mismatch Transients in Susceptible Peri-infarct Hot Zones Explain the Origins of Spreading Injury Depolarizations. *Neuron* 2015; 85(5): 1117-31.
- 61. Nozari A, Dilekoz E, Sukhotinsky I, Stein T, Eikermann-Haerter K, Liu C *et al.* Microemboli may link spreading depression, migraine aura, and patent foramen ovale. *Ann Neurol* 2010; 67(2): 221-9.
- 62. Bere Z, Obrenovitch TP, Kozak G, Bari F, Farkas E. Imaging reveals the focal area of spreading depolarizations and a variety of hemodynamic responses in a rat microembolic stroke model. *J Cereb Blood Flow Metab* 2014; 34(10): 1695-705.
- 63. Higuchi T, Takeda Y, Hashimoto M, Nagano O, Hirakawa M. Dynamic changes in cortical NADH fluorescence and direct current potential in rat focal ischemia: relationship between propagation of recurrent depolarization and growth of the ischemic core. *J Cereb Blood Flow Metab* 2002; 22(1): 71-9.
- 64. Hinzman JM, DiNapoli VA, Mahoney EJ, Gerhardt GA, Hartings JA. Spreading depolarizations mediate excitotoxicity in the development of acute cortical lesions. *Exp Neurol* 2015; 267: 243-53.

- 65. Umegaki M, Sanada Y, Waerzeggers Y, Rosner G, Yoshimine T, Heiss WD *et al.* Peri-infarct depolarizations reveal penumbra-like conditions in striatum. *J Neurosci* 2005; 25(6): 1387-94.
- 66. Ohta K, Graf R, Rosner G, Heiss WD. Calcium ion transients in peri-infarct depolarizations may deteriorate ion homeostasis and expand infarction in focal cerebral ischemia in cats. *Stroke* 2001; 32(2): 535-43.
- 67. Lai TW, Zhang S, Wang YT. Excitotoxicity and stroke: identifying novel targets for neuroprotection. *Prog Neurobiol* 2014; 115: 157-88.
- 68. Lee JM, Zipfel GJ, Choi DW. The changing landscape of ischaemic brain injury mechanisms. *Nature* 1999; 399(6738 Suppl): A7-14.
- 69. Szydlowska K, Tymianski M. Calcium, ischemia and excitotoxicity. *Cell Calcium* 2010; 47(2): 122-9.
- 70. Siesjo BK, Bengtsson F. Calcium fluxes, calcium antagonists, and calcium-related pathology in brain ischemia, hypoglycemia, and spreading depression: a unifying hypothesis. *J Cereb Blood Flow Metab* 1989; 9(2): 127-40.
- 71. Siesjo BK. Calcium-mediated processes in neuronal degeneration. *Ann N Y Acad Sci* 1994; 747: 140-61.
- 72. Hansen AJ. The extracellular potassium concentration in brain cortex following ischemia in hypo- and hyperglycemic rats. *Acta Physiol Scand* 1978; 102(3): 324-9.
- 73. Siemkowicz E, Hansen AJ. Brain extracellular ion composition and EEG activity following 10 minutes ischemia in normo- and hyperglycemic rats. *Stroke* 1981; 12(2): 236-40.
- 74. Marshall WH. Spreading cortical depression of Leao. *Physiological Reviews* 1959; 39(2): 239-79.
- 75. Heinemann U, Lux HD. Ceiling of stimulus induced rises in extracellular potassium concentration in the cerebral cortex of cat. *Brain Res* 1977; 120(2): 231-49.
- 76. Hansen AJ, Zeuthen T. Extracellular ion concentrations during spreading depression and ischemia in the rat brain cortex. *Acta Physiol Scand* 1981; 113(4): 437-45.
- 77. Kristian T, Katsura K, Gido G, Siesjo BK. The influence of pH on cellular calcium influx during ischemia. *Brain Res* 1994; 641(2): 295-302.
- 78. Windmuller O, Lindauer U, Foddis M, Einhaupl KM, Dirnagl U, Heinemann U *et al.* Ion changes in spreading ischaemia induce rat middle cerebral artery constriction in the absence of NO. *Brain* 2005; 128(Pt 9): 2042-51.

- 79. Gniel HM, Martin RL. Changes in membrane potential and the intracellular calcium concentration during CSD and OGD in layer V and layer II/III mouse cortical neurons. *J Neurophysiol* 2010; 104(6): 3203-12.
- 80. Dietz RM, Weiss JH, Shuttleworth CW. Zn2+ influx is critical for some forms of spreading depression in brain slices. *J Neurosci* 2008; 28(32): 8014-24.
- 81. Chuquet J, Hollender L, Nimchinsky EA. High-resolution in vivo imaging of the neurovascular unit during spreading depression. *J Neurosci* 2007; 27(15): 4036-44.
- 82. Fabricius M, Jensen LH, Lauritzen M. Microdialysis of interstitial amino acids during spreading depression and anoxic depolarization in rat neocortex. *Brain Res* 1993; 612(1-2): 61-9.
- 83. Satoh M, Asai S, Katayama Y, Kohno T, Ishikawa K. Real-time monitoring of glutamate transmitter release with anoxic depolarization during anoxic insult in rat striatum. *Brain Res* 1999; 822(1-2): 142-8.
- 84. Kunimatsu T, Asai S, Kanematsu K, Zhao H, Kohno T, Misaki T *et al.* Transient in vivo membrane depolarization and glutamate release before anoxic depolarization in rat striatum. *Brain Res* 1999; 831(1-2): 273-82.
- 85. Hinzman JM, DiNapoli VA, Mahoney EJ, Gerhardt GA, Hartings JA. Spreading depolarizations mediate excitotoxicity in the development of acute cortical lesions. *Exp Neurol* 2015.
- 86. Enger R, Tang W, Vindedal GF, Jensen V, Johannes Helm P, Sprengel R *et al.* Dynamics of Ionic Shifts in Cortical Spreading Depression. *Cereb Cortex* 2015.
- 87. Obeidat AS, Jarvis CR, Andrew RD. Glutamate does not mediate acute neuronal damage after spreading depression induced by O2/glucose deprivation in the hippocampal slice. *J Cereb Blood Flow Metab* 2000; 20(2): 412-22.
- 88. Ochs S, Van Harreveld A. Cerebral impedance changes after circulatory arrest. *Am J Physiol* 1956; 187(1): 180-92.
- 89. Freygang WH, Jr., Landau WM. Some relations between resistivity and electrical activity in the cerebral cortex of the cat. *J Cell Physiol* 1955; 45(3): 377-92.
- 90. Van Harreveld A, Schade JP. Chloride movements in cerebral cortex after circulatory arrest and during spreading depression. *J Cell Comp Physiol* 1959; 54: 65-84.
- 91. Van Harreveld A. Changes in volume of cortical neuronal elements during asphyxiation. *Am J Physiol* 1957; 191(2): 233-42.

- 92. Van Harreveld A, Khattab FI. Changes in cortical extracellular space during spreading depression investigated with the electron microscope. *J Neurophysiol* 1967; 30(4): 911-29.
- 93. Jing J, Aitken PG, Somjen GG. Interstitial volume changes during spreading depression (SD) and SD-like hypoxic depolarization in hippocampal tissue slices. *J Neurophysiol* 1994; 71(6): 2548-51.
- 94. Hansen AJ, Olsen CE. Brain extracellular space during spreading depression and ischemia. *Acta Physiol Scand* 1980; 108(4): 355-65.
- 95. Sykova E, Mazel T, Simonova Z. Diffusion constraints and neuron-glia interaction during aging. *Exp Gerontol* 1998; 33(7-8): 837-51.
- 96. Lovblad KO, Altrichter S, Mendes Pereira V, Vargas M, Marcos Gonzalez A, Haller S *et al.* Imaging of acute stroke: CT and/or MRI. *J Neuroradiol* 2015; 42(1): 55-64.
- 97. Budde MD, Frank JA. Neurite beading is sufficient to decrease the apparent diffusion coefficient after ischemic stroke. *Proc Natl Acad Sci U S A* 2010; 107(32): 14472-7.
- 98. de Crespigny AJ, Rother J, Beaulieu C, Moseley ME, Hoehn M. Rapid monitoring of diffusion, DC potential, and blood oxygenation changes during global ischemia. Effects of hypoglycemia, hyperglycemia, and TTX. *Stroke* 1999; 30(10): 2212-22.
- 99. de Crespigny A, Rother J, van Bruggen N, Beaulieu C, Moseley ME. Magnetic resonance imaging assessment of cerebral hemodynamics during spreading depression in rats. *J Cereb Blood Flow Metab* 1998; 18(9): 1008-17.
- 100. Harris NG, Zilkha E, Houseman J, Symms MR, Obrenovitch TP, Williams SR. The relationship between the apparent diffusion coefficient measured by magnetic resonance imaging, anoxic depolarization, and glutamate efflux during experimental cerebral ischemia. *J Cereb Blood Flow Metab* 2000; 20(1): 28-36.
- 101. Huang NC, Yongbi MN, Helpern JA. The influence of preischemic hyperglycemia on acute changes in the apparent diffusion coefficient of brain water following global ischemia in rats. *Brain Res* 1997; 757(1): 139-45.
- 102. Risher WC, Croom D, Kirov SA. Persistent astroglial swelling accompanies rapid reversible dendritic injury during stroke-induced spreading depolarizations. *Glia* 2012; 60(11): 1709-20.
- 103. Anderson TR, Jarvis CR, Biedermann AJ, Molnar C, Andrew RD. Blocking the anoxic depolarization protects without functional compromise following simulated stroke in cortical brain slices. *J Neurophysiol* 2005; 93(2): 963-79.

- 104. Andrew RD, Labron MW, Boehnke SE, Carnduff L, Kirov SA. Physiological evidence that pyramidal neurons lack functional water channels. *Cereb Cortex* 2007; 17(4): 787-802.
- 105. Steffensen AB, Sword J, Croom D, Kirov SA, MacAulay N. Chloride Cotransporters as a Molecular Mechanism underlying Spreading Depolarization-Induced Dendritic Beading. *J Neurosci* 2015; 35(35): 12172-87.
- 106. Symon L, Crockard HA, Dorsch NW, Branston NM, Juhasz J. Local cerebral blood flow and vascular reactivity in a chronic stable stroke in baboons. *Stroke* 1975; 6(5): 482-92.
- 107. Strong AJ, Venables GS, Gibson G. The cortical ischaemic penumbra associated with occlusion of the middle cerebral artery in the cat: 1. Topography of changes in blood flow, potassium ion activity, and EEG. *J Cereb Blood Flow Metab* 1983; 3(1): 86-96.
- 108. Ohta K, Graf R, Rosner G, Heiss WD. Profiles of cortical tissue depolarization in cat focal cerebral ischemia in relation to calcium ion homeostasis and nitric oxide production. *J Cereb Blood Flow Metab* 1997; 17(11): 1170-81.
- 109. Hossmann KA. Viability thresholds and the penumbra of focal ischemia. *Ann Neurol* 1994; 36(4): 557-65.
- 110. Siesjo BK. Cell damage in the brain: a speculative synthesis. *J Cereb Blood Flow Metab* 1981; 1(2): 155-85.
- 111. Pulsinelli WA. Selective neuronal vulnerability: morphological and molecular characteristics. *Prog Brain Res* 1985; 63: 29-37.
- 112. Nicotera P. Molecular switches deciding the death of injured neurons. *Toxicol Sci* 2003; 74(1): 4-9.
- 113. Ayad M, Verity MA, Rubinstein EH. Lidocaine delays cortical ischemic depolarization: relationship to electrophysiologic recovery and neuropathology. *Journal of Neurosurgical Anesthesiology* 1994; 6(2): 98-110.
- 114. Memezawa H, Smith ML, Siesjo BK. Penumbral tissues salvaged by reperfusion following middle cerebral artery occlusion in rats. *Stroke* 1992; 23(4): 552-9.
- 115. Kaminogo M, Suyama K, Ichikura A, Onizuka M, Shibata S. Anoxic depolarization determines ischemic brain injury. *Neurol Res* 1998; 20(4): 343-8.
- 116. Brisson CD, Hsieh YT, Kim D, Jin AY, Andrew RD. Brainstem neurons survive the identical ischemic stress that kills higher neurons: insight to the persistent vegetative state. *PLoS One* 2014; 9(5): e96585.

- 117. Dreier JP, Victorov IV, Petzold GC, Major S, Windmuller O, Fernandez-Klett F *et al.* Electrochemical Failure of the Brain Cortex Is More Deleterious When it Is Accompanied by Low Perfusion. *Stroke* 2013; 44(2): 490-6.
- 118. Mies G. Blood flow dependent duration of cortical depolarizations in the periphery of focal ischemia of rat brain. *Neurosci Lett* 1997; 221(2-3): 165-8.
- 119. Kao YC, Li W, Lai HY, Oyarzabal EA, Lin W, Shih YY. Dynamic perfusion and diffusion MRI of cortical spreading depolarization in photothrombotic ischemia. *Neurobiol Dis* 2014; 71: 131-9.
- 120. Nakamura H, Strong AJ, Dohmen C, Sakowitz OW, Vollmar S, Sue M *et al.* Spreading depolarizations cycle around and enlarge focal ischaemic brain lesions. *Brain* 2010; 133(Pt 7): 1994-2006.
- 121. Hartings JA, Rolli ML, Lu XC, Tortella FC. Delayed secondary phase of peri-infarct depolarizations after focal cerebral ischemia: relation to infarct growth and neuroprotection. *J Neurosci* 2003; 23(37): 11602-10.
- 122. Shin HK, Dunn AK, Jones PB, Boas DA, Lo EH, Moskowitz MA *et al.* Normobaric hyperoxia improves cerebral blood flow and oxygenation, and inhibits peri-infarct depolarizations in experimental focal ischaemia. *Brain* 2007; 130(Pt 6): 1631-42.
- 123. Chen Q, Chopp M, Bodzin G, Chen H. Temperature modulation of cerebral depolarization during focal cerebral ischemia in rats: correlation with ischemic injury. *J Cereb Blood Flow Metab* 1993; 13(3): 389-94.
- 124. Iijima T, Mies G, Hossmann KA. Repeated negative DC deflections in rat cortex following middle cerebral artery occlusion are abolished by MK-801: effect on volume of ischemic injury. *J Cereb Blood Flow Metab* 1992; 12(5): 727-33.
- 125. Gill R, Andine P, Hillered L, Persson L, Hagberg H. The effect of MK-801 on cortical spreading depression in the penumbral zone following focal ischaemia in the rat. *J Cereb Blood Flow Metab* 1992; 12(3): 371-9.
- 126. Mies G, Kohno K, Hossmann KA. Prevention of periinfarct direct current shifts with glutamate antagonist NBQX following occlusion of the middle cerebral artery in the rat. *J Cereb Blood Flow Metab* 1994; 14(5): 802-7.
- 127. Tatlisumak T, Takano K, Meiler MR, Fisher M. A glycine site antagonist ZD9379 reduces number of spreading depressions and infarct size in rats with permanent middle cerebral artery occlusion. *Acta Neurochir Suppl* 2000; 76: 331-3.
- 128. Rawanduzy A, Hansen A, Hansen TW, Nedergaard M. Effective reduction of infarct volume by gap junction blockade in a rodent model of stroke. *J Neurosurg* 1997; 87(6): 916-20.

- 129. Saito R, Graf R, Hubel K, Fujita T, Rosner G, Heiss WD. Reduction of infarct volume by halothane: effect on cerebral blood flow or perifocal spreading depression-like depolarizations. *J Cereb Blood Flow Metab* 1997; 17(8): 857-64.
- 130. Busch E, Gyngell ML, Eis M, HoehnBerlage M, Hossmann KA. Potassium-induced cortical spreading depressions during focal cerebral ischemia in rats: Contribution to lesion growth assessed by diffusion-weighted NMR and biochemical imaging. *Journal of Cerebral Blood Flow and Metabolism* 1996; 16(6): 1090-1099.
- 131. Back T, Ginsberg MD, Dietrich WD, Watson BD. Induction of spreading depression in the ischemic hemisphere following experimental middle cerebral artery occlusion: Effect on infarct morphology. *Journal of Cerebral Blood Flow and Metabolism* 1996; 16(2): 202-213.
- 132. Takano K, Latour LL, Formato JE, Carano RA, Helmer KG, Hasegawa Y *et al.* The role of spreading depression in focal ischemia evaluated by diffusion mapping. *Ann Neurol* 1996; 39(3): 308-18.
- 133. Aiba I, Shuttleworth CW. Sustained NMDA receptor activation by spreading depolarizations can initiate excitotoxic injury in metabolically compromised neurons. *J Physiol* 2012; 590(Pt 22): 5877-93.
- 134. Ayata C. Spreading depression and neurovascular coupling. *Stroke* 2013; 44(6 Suppl 1): S87-9.
- 135. Brennan KC, Charles A. An update on the blood vessel in migraine. *Curr Opin Neurol* 2010; 23(3): 266-74.
- 136. Lauritzen M, Jorgensen MB, Diemer NH, Gjedde A, Hansen AJ. Persistent oligemia of rat cerebral cortex in the wake of spreading depression. *Ann Neurol* 1982; 12(5): 469-74.
- 137. Shin HK, Dunn AK, Jones PB, Boas DA, Moskowitz MA, Ayata C. Vasoconstrictive neurovascular coupling during focal ischemic depolarizations. *Journal of Cerebral Blood Flow and Metabolism* 2006; 26(8): 1018-1030.
- 138. Luckl J, Zhou C, Durduran T, Yodh AG, Greenberg JH. Characterization of periinfarct flow transients with laser speckle and Doppler after middle cerebral artery occlusion in the rat. *J Neurosci Res* 2009; 87(5): 1219-29.
- 139. Takeda Y, Zhao L, Jacewicz M, Pulsinelli WA, Nowak TS, Jr. Metabolic and perfusion responses to recurrent peri-infarct depolarization during focal ischemia in the Spontaneously Hypertensive Rat: dominant contribution of sporadic CBF decrements to infarct expansion. *J Cereb Blood Flow Metab* 2011; 31(9): 1863-73.

- 140. Feuerstein D, Takagaki M, Gramer M, Manning A, Endepols H, Vollmar S *et al.* Detecting tissue deterioration after brain injury: regional blood flow level versus capacity to raise blood flow. *J Cereb Blood Flow Metab* 2014; 34(7): 1117-27.
- 141. Gido G, Katsura K, Kristian T, Siesjo BK. Influence of plasma glucose concentration on rat brain extracellular calcium transients during spreading depression. *J Cereb Blood Flow Metab* 1993; 13(1): 179-82.
- 142. Offenhauser N, Windmuller O, Strong AJ, Fuhr S, Dreier JP. The gamut of blood flow responses coupled to spreading depolarization in rat and human brain: from hyperemia to prolonged ischemia. *Acta Neurochir Suppl* 2011; 110(Pt 1): 119-24.
- 143. Risher WC, Ard D, Yuan J, Kirov SA. Recurrent spontaneous spreading depolarizations facilitate acute dendritic injury in the ischemic penumbra. *J Neurosci* 2010; 30(29): 9859-68.
- 144. Dreier JP, Kleeberg J, Alam M, Major S, Kohl-Bareis M, Petzold GC *et al.* Endothelin-1-induced spreading depression in rats is associated with a microarea of selective neuronal necrosis. *Exp Biol Med (Maywood)* 2007; 232(2): 204-13.
- Hashemi P, Bhatia R, Nakamura H, Dreier JP, Graf R, Strong AJ *et al.* Persisting depletion of brain glucose following cortical spreading depression, despite apparent hyperaemia: evidence for risk of an adverse effect of Leão's spreading depression. *Journal of Cerebral Blood Flow & Metabolism* 2008; 29(1): 166-175.
- 146. Sword J, Masuda T, Croom D, Kirov SA. Evolution of neuronal and astroglial disruption in the peri-contusional cortex of mice revealed by in vivo two-photon imaging. *Brain* 2013; 136(Pt 5): 1446-61.
- 147. Dreier JP, Isele T, Reiffurth C, Offenhauser N, Kirov SA, Dahlem MA *et al.* Is spreading depolarization characterized by an abrupt, massive release of gibbs free energy from the human brain cortex? *Neuroscientist* 2013; 19(1): 25-42.
- 148. Dietz RM, Weiss JH, Shuttleworth CW. Contributions of Ca2+ and Zn2+ to spreading depression-like events and neuronal injury. *J Neurochem* 2009; 109 Suppl 1: 145-52.
- 149. Hadeishi H, Suzuki A, Yasui N, Hatazawa J, Shimosegawa E. Diffusion-weighted magnetic resonance imaging in patients with subarachnoid hemorrhage. *Neurosurgery* 2002; 50(4): 741-7; discussion 747-8.
- 150. Wartenberg KE, Sheth SJ, Michael Schmidt J, Frontera JA, Rincon F, Ostapkovich N *et al.* Acute ischemic injury on diffusion-weighted magnetic resonance imaging after poor grade subarachnoid hemorrhage. *Neurocrit Care* 2011; 14(3): 407-15.

- 151. Weidauer S, Vatter H, Beck J, Raabe A, Lanfermann H, Seifert V *et al.* Focal laminar cortical infarcts following aneurysmal subarachnoid haemorrhage. *Neuroradiology* 2008; 50(1): 1-8.
- 152. Dreier JP, Sakowitz OW, Harder A, Zimmer C, Dirnagl U, Valdueza JM *et al.* Focal laminar cortical MR signal abnormalities after subarachnoid hemorrhage. *Ann Neurol* 2002; 52(6): 825-9.
- 153. Neil-Dwyer G, Lang DA, Doshi B, Gerber CJ, Smith PW. Delayed cerebral ischaemia: the pathological substrate. *Acta Neurochir (Wien)* 1994; 131(1-2): 137-45.
- 154. Stoltenburg-Didinger G, Schwarz K. Brain lesions secondary to subarachnoid hemorrhage due to ruptured aneurysms. In: *Stroke and Microcirculation*. Raven Press: New York, NY, 1987, pp 471-480.
- 155. Kistler JP, Crowell RM, Davis KR, Heros R, Ojemann RG, Zervas T *et al.* The relation of cerebral vasospasm to the extent and location of subarachnoid blood visualized by CT scan: a prospective study. *Neurology* 1983; 33(4): 424-36.
- 156. Pluta RM, Afshar JK, Boock RJ, Oldfield EH. Temporal changes in perivascular concentrations of oxyhemoglobin, deoxyhemoglobin, and methemoglobin after subarachnoid hemorrhage. *J Neurosurg* 1998; 88(3): 557-61.
- 157. Dreier JP, Ebert N, Priller J, Megow D, Lindauer U, Klee R *et al.* Products of hemolysis in the subarachnoid space inducing spreading ischemia in the cortex and focal necrosis in rats: a model for delayed ischemic neurological deficits after subarachnoid hemorrhage? *J Neurosurg* 2000; 93(4): 658-66.
- 158. Dreier JP, Petzold G, Tille K, Lindauer U, Arnold G, Heinemann U *et al.* Ischaemia triggered by spreading neuronal activation is inhibited by vasodilators in rats. *J Physiol* 2001; 531(Pt 2): 515-26.
- 159. Dreier JP, Windmuller O, Petzold G, Lindauer U, Einhaupl KM, Dirnagl U. Ischemia triggered by red blood cell products in the subarachnoid space is inhibited by nimodipine administration or moderate volume expansion/hemodilution in rats. *Neurosurgery* 2002; 51(6): 1457-65; discussion 1465-7.
- 160. Dreier JP, Kleeberg J, Petzold G, Priller J, Windmuller O, Orzechowski HD *et al.* Endothelin-1 potently induces Leao's cortical spreading depression in vivo in the rat: a model for an endothelial trigger of migrainous aura? *Brain* 2002; 125(Pt 1): 102-12.
- 161. Takahashi H, Manaka S, Sano K. Changes in extracellular potassium concentration in cortex and brain stem during the acute phase of experimental closed head injury. *J Neurosurg* 1981; 55(5): 708-17.

- 162. Katayama Y, Becker DP, Tamura T, Hovda DA. Massive increases in extracellular potassium and the indiscriminate release of glutamate following concussive brain injury. *J Neurosurg* 1990; 73(6): 889-900.
- 163. Faden AI, Demediuk P, Panter SS, Vink R. The role of excitatory amino acids and NMDA receptors in traumatic brain injury. *Science* 1989; 244(4906): 798-800.
- 164. von Baumgarten L, Trabold R, Thal S, Back T, Plesnila N. Role of cortical spreading depressions for secondary brain damage after traumatic brain injury in mice. *J Cereb Blood Flow Metab* 2008; 28(7): 1353-60.
- 165. Rogatsky GG, Sonn J, Kamenir Y, Zarchin N, Mayevsky A. Relationship between intracranial pressure and cortical spreading depression following fluid percussion brain injury in rats. *J Neurotrauma* 2003; 20(12): 1315-25.
- 166. Zhang F, Sprague SM, Farrokhi F, Henry MN, Son MG, Vollmer DG. Reversal of attenuation of cerebrovascular reactivity to hypercapnia by a nitric oxide donor after controlled cortical impact in a rat model of traumatic brain injury. *J Neurosurg* 2002; 97(4): 963-9.
- 167. Sato S, Kawauchi S, Okuda W, Nishidate I, Nawashiro H, Tsumatori G. Real-time optical diagnosis of the rat brain exposed to a laser-induced shock wave: observation of spreading depolarization, vasoconstriction and hypoxemia-oligemia. *PLoS One* 2014; 9(1): e82891.
- 168. Nilsson P, Hillered L, Olsson Y, Sheardown MJ, Hansen AJ. Regional changes in interstitial K+ and Ca2+ levels following cortical compression contusion trauma in rats. *J Cereb Blood Flow Metab* 1993; 13(2): 183-92.
- 169. Sunami K, Nakamura T, Kubota M, Ozawa Y, Namba H, Yamaura A *et al.* Spreading depression following experimental head injury in the rat. *Neurol Med Chir (Tokyo)* 1989; 29(11): 975-80.
- 170. von Baumgarten L, Trabold R, Thal S, Back T, Plesnila N. Role of cortical spreading depressions for secondary brain damage after traumatic brain injury in mice. *J Cereb Blood Flow Metab* 2008; 28(7): 1353-60.
- 171. Rogatsky GG, Sonn J, Kamenir Y, Zarchin N, Mayevsky A. Relationship between intracranial pressure and cortical spreading depression following fluid percussion brain injury in rats. *J Neurotrauma* 2003; 20(12): 1315-25.
- 172. Williams AJ, Hartings JA, Lu XC, Rolli ML, Dave JR, Tortella FC. Characterization of a new rat model of penetrating ballistic brain injury. *J Neurotrauma* 2005; 22(2): 313-31.

- 173. Ozawa Y, Nakamura T, Sunami K, Kubota M, Ito C, Murai H *et al.* Study of regional cerebral blood flow in experimental head injury: changes following cerebral contusion and during spreading depression. *Neurol Med Chir (Tokyo)* 1991; 31(11): 685-90.
- 174. Kubota M, Nakamura T, Sunami K, Ozawa Y, Namba H, Yamaura A *et al.* Changes of local cerebral glucose utilization, DC potential and extracellular potassium concentration in experimental head injury of varying severity. *Neurosurg Rev* 1989; 12 Suppl 1: 393-9.
- 175. Miller JD, Bullock R, Graham DI, Chen MH, Teasdale GM. Ischemic brain damage in a model of acute subdural hematoma. *Neurosurgery* 1990; 27(3): 433-9.
- 176. Bullock R, Butcher SP, Chen MH, Kendall L, McCulloch J. Correlation of the extracellular glutamate concentration with extent of blood flow reduction after subdural hematoma in the rat. *J Neurosurg* 1991; 74(5): 794-802.
- 177. Kuroda Y, Bullock R. Local cerebral blood flow mapping before and after removal of acute subdural hematoma in the rat. *Neurosurgery* 1992; 30(5): 687-91.
- 178. Yokobori S, Gajavelli S, Mondello S, Mo-Seaney J, Bramlett HM, Dietrich WD *et al.* Neuroprotective effect of preoperatively induced mild hypothermia as determined by biomarkers and histopathological estimation in a rat subdural hematoma decompression model. *J Neurosurg* 2013; 118(2): 370-80.
- 179. Chen MH, Bullock R, Graham DI, Miller JD, McCulloch J. Ischemic neuronal damage after acute subdural hematoma in the rat: effects of pretreatment with a glutamate antagonist. *J Neurosurg* 1991; 74(6): 944-50.
- 180. Mun-Bryce S, Wilkerson AC, Papuashvili N, Okada YC. Recurring episodes of spreading depression are spontaneously elicited by an intracerebral hemorrhage in the swine. *Brain Res* 2001; 888(2): 248-255.
- 181. Hartings JA, Vidgeon S, Strong AJ, Zacko C, Vagal A, Andaluz N *et al.* Surgical management of traumatic brain injury: a comparative-effectiveness study of 2 centers. *J Neurosurg* 2014; 120(2): 434-46.
- 182. Hartings JA, Bullock MR, Okonkwo DO, Murray LS, Murray GD, Fabricius M *et al.* Spreading depolarisations and outcome after traumatic brain injury: a prospective observational study. *Lancet Neurol* 2011; 10(12): 1058-64.
- 183. Taga K, Patel PM, Drummond JC, Cole DJ, Kelly PJ. Transient neuronal depolarization induces tolerance to subsequent forebrain ischemia in rats. *Anesthesiology* 1997; 87(4): 918-25.
- 184. Kawahara N, Ruetzler CA, Klatzo I. Protective effect of spreading depression against neuronal damage following cardiac arrest cerebral ischaemia. *Neurol Res* 1995; 17(1): 9-16.

- 185. Kobayashi S, Harris VA, Welsh FA. Spreading depression induces tolerance of cortical neurons to ischemia in rat brain. *J Cereb Blood Flow Metab* 1995; 15(5): 721-7.
- 186. Matsushima K, Hogan MJ, Hakim AM. Cortical spreading depression protects against subsequent focal cerebral ischemia in rats. *J Cereb Blood Flow Metab* 1996; 16(2): 221-6.
- 187. Kawahara N, Croll SD, Wiegand SJ, Klatzo I. Cortical spreading depression induces long-term alterations of BDNF levels in cortex and hippocampus distinct from lesion effects: implications for ischemic tolerance. *Neurosci Res* 1997; 29(1): 37-47.
- 188. Kawahara N, Ruetzler CA, Mies G, Klatzo I. Cortical spreading depression increases protein synthesis and upregulates basic fibroblast growth factor. *Exp Neurol* 1999; 158(1): 27-36.
- 189. Shpargel KB, Jalabi W, Jin Y, Dadabayev A, Penn MS, Trapp BD. Preconditioning paradigms and pathways in the brain. *Cleve Clin J Med* 2008; 75 Suppl 2: S77-82.
- 190. Otori T, Greenberg JH, Welsh FA. Cortical spreading depression causes a long-lasting decrease in cerebral blood flow and induces tolerance to permanent focal ischemia in rat brain. *J Cereb Blood Flow Metab* 2003; 23(1): 43-50.
- 191. Douen AG, Akiyama K, Hogan MJ, Wang F, Dong L, Chow AK *et al.* Preconditioning with cortical spreading depression decreases intraischemic cerebral glutamate levels and down-regulates excitatory amino acid transporters EAAT1 and EAAT2 from rat cerebal cortex plasma membranes. *J Neurochem* 2000; 75(2): 812-8.
- 192. Dreier JP, Woitzik J, Fabricius M, Bhatia R, Major S, Drenckhahn C *et al.* Delayed ischaemic neurological deficits after subarachnoid haemorrhage are associated with clusters of spreading depolarizations. *Brain* 2006; 129(Pt 12): 3224-37.
- 193. Dreier JP, Major S, Pannek HW, Woitzik J, Scheel M, Wiesenthal D *et al.* Spreading convulsions, spreading depolarization and epileptogenesis in human cerebral cortex. *Brain* 2012; 135(Pt 1): 259-75.
- 194. Yanamoto H, Miyamoto S, Tohnai N, Nagata I, Xue JH, Nakano Y *et al.* Induced spreading depression activates persistent neurogenesis in the subventricular zone, generating cells with markers for divided and early committed neurons in the caudate putamen and cortex. *Stroke* 2005; 36(7): 1544-50.
- 195. Witte OW, Bidmon HJ, Schiene K, Redecker C, Hagemann G. Functional differentiation of multiple perilesional zones after focal cerebral ischemia. *J Cereb Blood Flow Metab* 2000; 20(8): 1149-65.

- 196. Urbach A, Redecker C, Witte OW. Induction of neurogenesis in the adult dentate gyrus by cortical spreading depression. *Stroke* 2008; 39(11): 3064-72.
- 197. Fabricius M, Fuhr S, Bhatia R, Boutelle M, Hashemi P, Strong AJ *et al.* Cortical spreading depression and peri-infarct depolarization in acutely injured human cerebral cortex. *Brain* 2006; 129(Pt 3): 778-90.
- 198. Dohmen C, Sakowitz OW, Fabricius M, Bosche B, Reithmeier T, Ernestus R-I *et al.* Spreading depolarizations occur in human ischemic stroke with high incidence. *Ann Neurol* 2008; 63(6): 720-728.
- 199. Helbok R, Schiefecker AJ, Friberg CK, Beer R, Kofler M, Rhomberg P *et al.* Spreading depolarizations in patients with spontaneous intracerebral hemorrhage association with perihematomal edema progression. *Journal of Cerebral Blood Flow and Metabolism*.
- 200. Hartings JA, Gugliotta M, Gilman C, Strong AJ, Tortella FC, Bullock MR. Repetitive cortical spreading depolarizations in a case of severe brain trauma. *Neurol Res* 2008; 30(8): 876-82.
- 201. Hinzman JM, Wilson JA, Mazzeo AT, Bullock MR, Hartings JA. Excitotoxicity and metabolic crisis are associated with spreading depolarizations in severe traumatic brain injury patients. *J Neurotrauma*.
- 202. Schiefecker AJ, Beer R, Pfausler B, Lackner P, Broessner G, Unterberger I *et al.* Clusters of Cortical Spreading Depolarizations in a Patient with Intracerebral Hemorrhage: A Multimodal Neuromonitoring Study. *Neurocrit Care* 2014.
- 203. Sakowitz OW, Santos E, Nagel A, Krajewski KL, Hertle DN, Vajkoczy P *et al.* Clusters of spreading depolarizations are associated with disturbed cerebral metabolism in patients with aneurysmal subarachnoid hemorrhage. *Stroke* 2013; 44(1): 220-3.
- 204. Bosche B, Graf R, Ernestus RI, Dohmen C, Reithmeier T, Brinker G *et al.* Recurrent spreading depolarizations after subarachnoid hemorrhage decreases oxygen availability in human cerebral cortex. *Ann Neurol* 2010; 67(5): 607-17.
- 205. Feuerstein D, Manning A, Hashemi P, Bhatia R, Fabricius M, Tolias C *et al.* Dynamic metabolic response to multiple spreading depolarizations in patients with acute brain injury: an online microdialysis study. *J Cereb Blood Flow Metab* 2010; 30(7): 1343-55.
- 206. Parkin M, Hopwood S, Jones DA, Hashemi P, Landolt H, Fabricius M *et al.* Dynamic changes in brain glucose and lactate in pericontusional areas of the human cerebral cortex, monitored with rapid sampling on-line microdialysis: relationship with depolarisation-like events. *J Cereb Blood Flow Metab* 2005; 25(3): 402-13.

- 207. Hinzman JM, Andaluz N, Shutter LA, Okonkwo DO, Pahl C, Strong AJ *et al.* Inverse neurovascular coupling to cortical spreading depolarizations in severe brain trauma. *Brain* 2014.
- 208. Woitzik J, Hecht N, Pinczolits A, Sandow N, Major S, Winkler MK *et al.* Propagation of cortical spreading depolarization in the human cortex after malignant stroke. *Neurology* 2013; 80(12): 1095-102.
- 209. Hartings JA, Watanabe T, Bullock MR, Okonkwo DO, Fabricius M, Woitzik J *et al.* Spreading depolarizations have prolonged direct current shifts and are associated with poor outcome in brain trauma. *Brain* 2011; 134(Pt 5): 1529-40.
- 210. Hartings JA, Strong AJ, Fabricius M, Manning A, Bhatia R, Dreier JP *et al.* Spreading depolarizations and late secondary insults after traumatic brain injury. *J Neurotrauma* 2009; 26(11): 1857-66.
- 211. Hopwood SE, Parkin MC, Bezzina EL, Boutelle MG, Strong AJ. Transient changes in cortical glucose and lactate levels associated with peri-infarct depolarisations, studied with rapid-sampling microdialysis. *J Cereb Blood Flow Metab* 2005; 25(3): 391-401.
- 212. Zhou N, Rungta RL, Malik A, Han H, Wu DC, Macvicar BA. Regenerative glutamate release by presynaptic NMDA receptors contributes to spreading depression. *J Cereb Blood Flow Metab* 2013.
- 213. Tang YT, Mendez JM, Theriot JJ, Sawant PM, Lopez-Valdes HE, Ju YS *et al.* Minimum Conditions for the Induction of Cortical Spreading Depression in Brain Slices. *J Neurophysiol* 2014.
- 214. Strong AJ, Dardis R. Depolarisation phenomena in traumatic and ischaemic brain injury. *Adv Tech Stand Neurosurg* 2005; 30: 3-49.

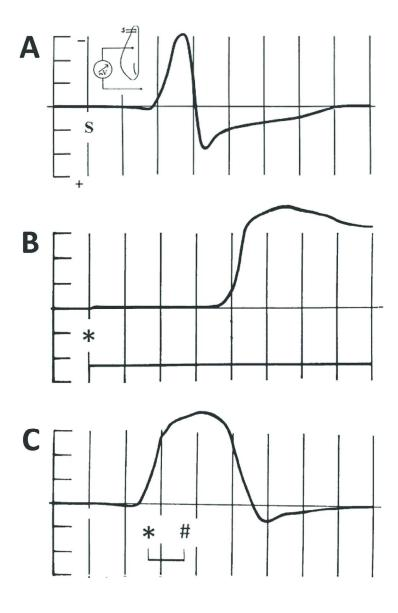

Figure 1. Direct-current potential shifts in spreading depression and after ischemia are of the same nature. In all traces, negative is up, amplitude divisions are 3 mV, and time divisions are 1 min. (A) The original tracing published by Leão showing the initially negative slow voltage variation that accompanies spreading depression.1 Spreading depression was elicited by application of a tetanic current to the cortex at time marked 'S'. Inset shows recording and stimulation schematic. (B) In the same paper, he showed a similar but persistent negative slow voltage variation several minutes after clamping (denoted by \* in the trace) of the common carotid and basilar arteries. (C) The similar nature of these phenomena was further demonstrated by inducing spreading depression with electrical stimulation as in (A) and then clamping the arteries for 1 min (from \* to #) as soon as the slow voltage variation of spreading depression was observed. In this case, the negative slow voltage variation of spreading depression was prolonged. Subsequent studies showed that both spreading depression and the response to ischemia are spreading mass depolarizations that are dependent on energy supply for reversal. In the experiment shown in (C), we further find a prediction of how spreading depolarization causes infarct growth: if the depolarization itself, rather than an

and, can worsen ischemic.
100x

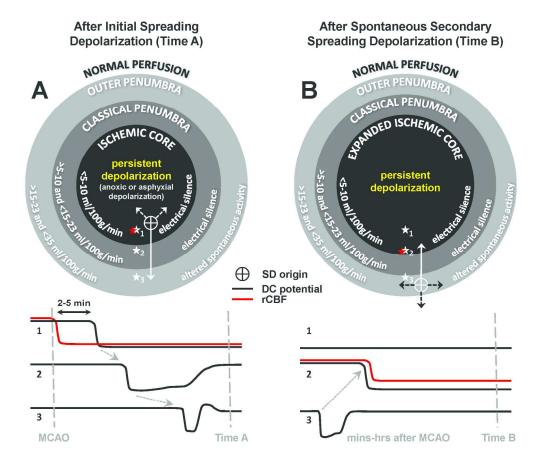

Figure 2. Persistent depolarization defines the ischemic core and causes initial and delayed secondary infarct development. Schematic diagrams illustrate various zones of focal ischemia, such as middle cerebral artery occlusion (MCAO), defined by electrophysiologic function and regional cerebral blood flow (rCBF). Direct current (DC) potential recordings (black) of spreading depolarizations and rCBF (red) are shown below for the three monitoring locations indicated by stars. The diagram in (A) depicts the status of ischemic zones after passage of the initial spreading depolarization (Time A). Within seconds of ischemic onset, a broad area with rCBF <15-23 ml/100g/min simultaneously develops (in a non-spreading manner) complete suppression of the electrocorticogram (electrical silence). After 2-5 min, spreading depolarization then develops, as shown for instance by the cross-hairs, in a more central zone where rCBF is <5-10 ml/100g/min. Here, the depolarization is persistent and will be terminal if perfusion is not restored. The zone of persistent depolarization and rCBF <5-10 ml/100g/min is defined as the ischemic core, and the zone just beyond the core with electrical silence is the classical (inner) penumbra. The initial depolarization spreads through penumbra (arrows) and into normally perfused tissue as a transient wave with decreasing duration determined by local rCBF. (B) In the subsequent course of minutes, hours, or even days, spreading depolarizations arise repeatedly in penumbral hot zones as a result of local energy supply-demand mismatch. These hot zones may be located in the outer penumbra (oligemic tissue with preserved spontaneous activity) or in the inner penumbra. In the former case, as illustrated, the depolarization propagates not only outward, but also inward toward the ischemic core, inducing persistent depolarization and further perfusion decrease in the innermost penumbra (recording location 2). Thus, the ischemic core and region of developing infarction increase in a step-wise manner after the passage of each spreading depolarization (Time B). Note that spreading depolarizations that are prolonged or recur in high numbers can have the same cumulative effect as a single persistent depolarization, reaching the threshold duration of ionic derangement and metabolic impairment that commits neurons to cell death. 204x180mm (300 x 300 DPI)



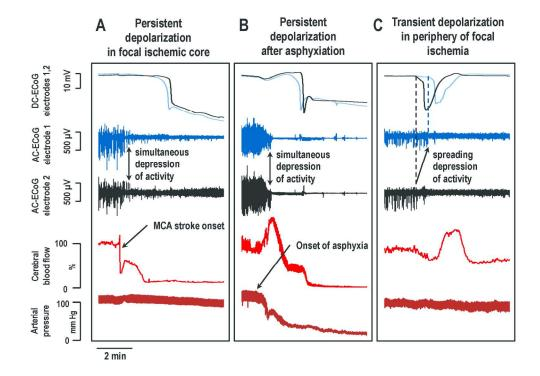

Figure 3. The spreading depolarization continuum unites anoxic (persistent) depolarization and spreading depression. (A) After middle cerebral artery occlusion, simultaneous suppression of the electrocorticogram (AC-ECoG, 0.5-70 Hz) develops within seconds in the ischemic core and classical penumbra. This is followed ~2 minutes later by persistent depolarization that develops in a spreading manner, as revealed by a negative DC shift of the cortical potential (DC-ECoG). (B) The same sequence of events occurs after asphyxiation, as shown in global ischemia by Leão.1 (C) In focal ischemia, the initial spreading depolarization propagates into the normally perfused periphery, where it induces spreading depression of spontaneous AC-ECoG activity.2 Here, asphyxiation was induced by reducing inhaled oxygen to 0% and focal ischemia was induced by injecting a blood clot near the origin of the middle cerebral artery.3 ECoG was recorded from two glass micropipette electrodes separated by 2 mm and cerebral blood flow was monitored by laser Doppler flowmetry.

207x148mm (300 x 300 DPI)



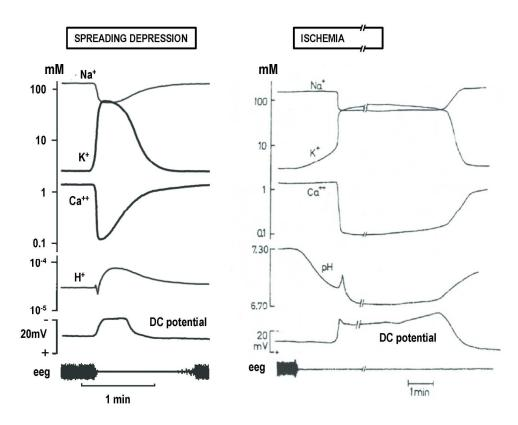

Figure 4. Changes in extracellular ion concentrations in spreading depression and asphyxial depolarization. Extracellular ion concentrations change to a similar degree and with similar time course during spreading depression (historical use, Table 1) in the normal brain and during the spreading depolarization that develops after asphyxiation. In the latter case, depolarization persists until cerebral perfusion is restored. A notable exception between the two cases is the gradual rise in [K+]o and decline of pH prior to the abrupt shifts during asphyxial depolarization. Adapted from Hansen and Lauritzen (1984).4

179x139mm (300 x 300 DPI)

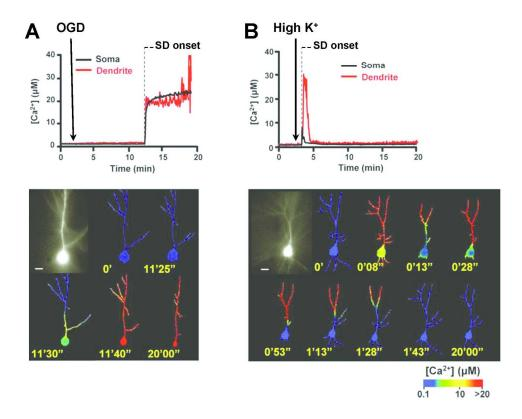

Figure 5. Spreading depolarizations evoked in hippocampal slices by oxygen-glucose deprivation and by high K+. CA1 neurons were loaded with Ca2+ indicator fura-6F. The first image panel shows raw 380 nm flourescence and subsequent panels are pseudocolor images that represent [Ca2+]i. (A) Following oxygen-glucose deprivation, there is no increase in Ca2+ in ~11.5 min prior to onset of spreading depolarization (SD). After SD, there is a large irrecoverable Ca2+ increase (~24 μM) that originates in the soma and progresses toward apical dendrites, resulting in rapid neuronal injury. (B) SD evoked by high K+, by contrast, produces a transient Ca2+ elevation in distal dendrites that propagates toward, but never fully involves the soma, and [Ca2+]i returns to basal levels in <2 min without neuronal injury. SD propagation rates are similar in the two conditions. Initiation and propagation of SD evoked by high K+, but not by oxygen-glucose deprivation, is dependent on the intracellular Ca2+ influx and can be prevented by Ca2+ removal from the bath, illustrating a mechanistic difference that arises along the continuum. Reproduced

169x132mm (300 x 300 DPI)

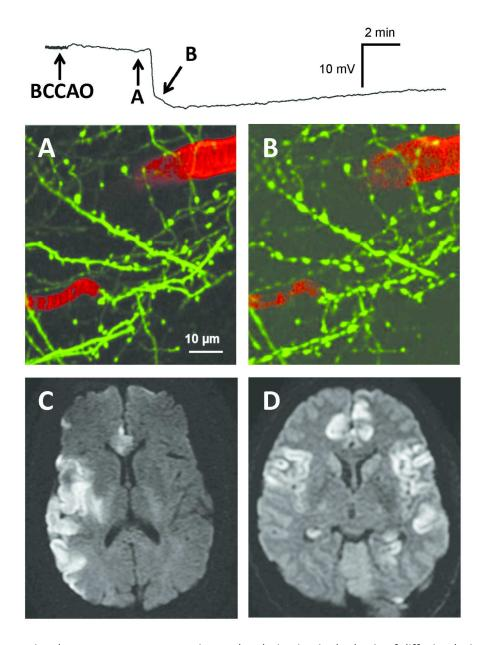

Figure 6. Cytotoxic edema consequent to persistent depolarization is the basis of diffusion lesions in clinical imaging of stroke. (A) and (B) show two-photon images of apical dendrites in superficial layers of mouse cerebral cortex following bilateral common carotid artery occlusion (BCCAO) at times shown in DC potential recording above. The recording shows the onset of spreading depolarization in the imaging field 4 min 30 sec after BCCAO. Normal dendritic morphology with spines, which are sites of excitatory synaptic transmission, is observed for the first minutes after BCCAO, but spines disappear and dendrites become beaded after the tissue depolarizes. Image in (B) is taken 26 sec after depolarization onset. (C) and (D) show diffusion-weighted MRI scans from patients with ischemic stroke and aneurysmal subarachnoid hemorrhage. The scan in (C) was taken within 48 hr of cardioembolic stroke in the right middle and anterior cerebral artery territory of a 41-year old woman with initial NIH stroke scale of 16. The scan in (D) was obtained 3 days following rupture of a basilar tip aneurysm in a 57-year old man who presented as Hunt-Hess grade 4 and modified Fisher grade 2. At this time, transcranial Doppler showed moderate-severe vasospasm in the right and mild-moderate vasospasm in the left middle cerebral arteries. Hyperintense

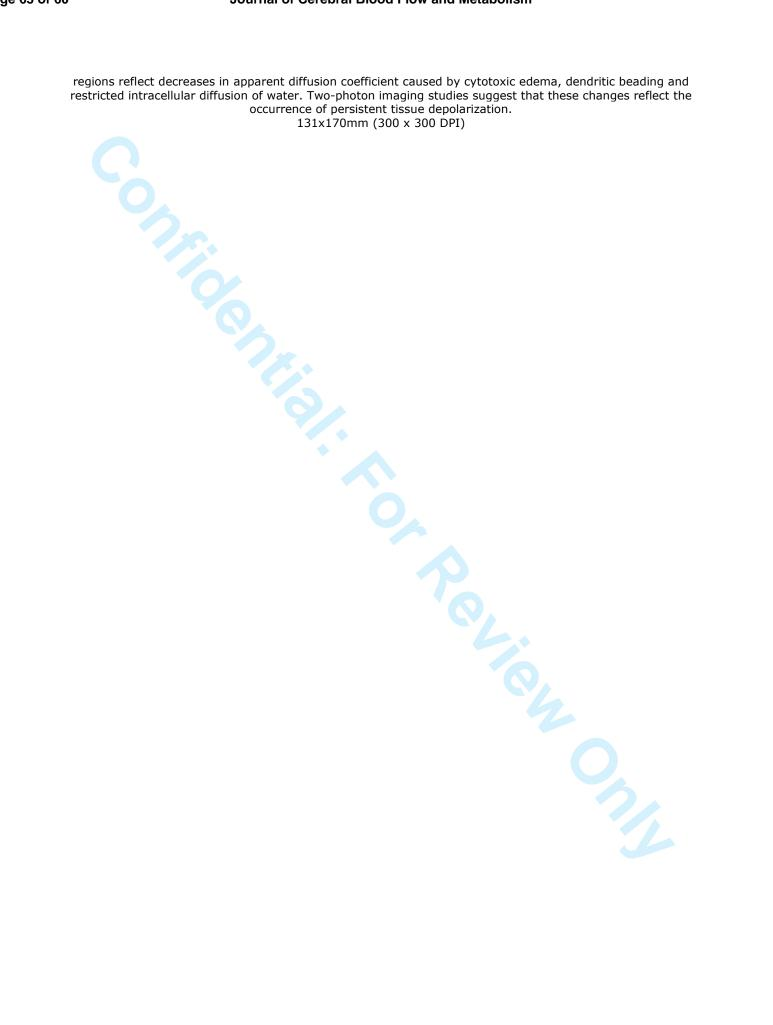

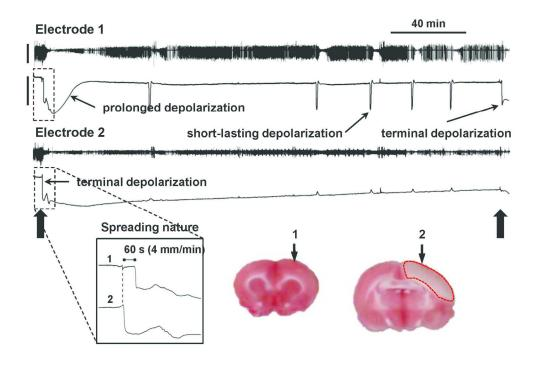

Figure 7. The continuum of spreading depolarizations in a rat model of acute subdural hematoma. Electrophysiologic recordings of spontaneous electrocorticographic activity (top traces; 0.5-50 Hz) and DC potential (bottom traces) from two micropipette electrodes in cerebral cortex. Slow infusion of 0.4 ml of arterial blood into the subdural space (large arrow, left) causes an immediate depolarization that begins at electrode 2 and spreads to electrode 1 at 4 mm/min. At electrode 2, the depolarization is persistent through 4 hr of monitoring and TTC-staining confirms tissue infarction at this location. The initial depolarization at electrode 1 is prolonged with recovery after 15 min, and spontaneous short-lasting depolarizations are subsequently observed. When the animal is killed by asphyxiation after 4 hr (large arrow, right), terminal depolarization is observed in viable cortex (electrode 1) but not in the infarct core. Scale bars are 1 mV and 20 mV for top and bottom traces, respectively, and apply to both electrodes.

163x111mm (300 x 300 DPI)