



SCIENTIFIC LETTER

Decision-making in the management of an incomplete urethral duplication in a young male



R.d.J. Treviño-Rangel^{a,*}, B.A. Bodden-Mendoza^a, N. Cantú-Salinas^b,
M.A. García-Rodríguez^c

^a School of Medicine of the Universidad Autónoma de Nuevo León, Monterrey, Nuevo León, Mexico

^b Urology Services, Sierra Madre Hospital, Monterrey, Nuevo León, Mexico

^c Surgery Institute, Centro Médico Zambrano Hellion, San Pedro Garza García, Nuevo León, Mexico

Received 3 June 2014; accepted 31 July 2014

Available online 5 January 2015

KEYWORDS

Accessory urethra;
Effmann's
classification;
Urethral duplication

Abstract

Objective: This is a case report of a 27-year-old Mexican man complaining of a double urethral meatus located at the tip of the glans.

Material and methods: An exhaustive physical examination was performed together with an intravenous excretory urography and retrograde urethrogram in order to evaluate the case properly.

Results: The patient presented an incomplete urethral duplication type 1B according to Effmann's classification.

Conclusion: The lack of symptoms as well as the absence of significant clinical or functional repercussion in the patient led us to recommend therapeutic abstention for the time being.

© 2014 Universidad Autónoma de Nuevo León. Published by Masson Doyma México S.A. All rights reserved.

Introduction

Urethral duplication is an extremely rare lower urinary tract anomaly (more frequent in males) that was first described by Aristotle, and includes a wide spectrum of

anatomical variants in which the urethra is partially or completely duplicated.¹ The most frequent anomaly occurs in the sagittal plane, in which the duplicated urethra is in either the dorsal or ventral position in relation to the orthotopic urethra.² The therapeutic management of these conditions is complex and depends on the presence of symptoms as well as the type of anomaly.

Case report

A 27-year-old Mexican man without personal or family medical history of interest, attended the Urology Clinic

* Corresponding author at: Facultad de Medicina, Universidad Autónoma de Nuevo León, Ave. Madero & Dr. Eduardo A. Pequeño, Col. Mitras Centro, Monterrey, Nuevo León, 64460, Mexico.
Tel.: +52 81 8329 4177; fax: +52 81 8676 8605.

E-mail address: roghe24@gmail.com (R.d.J. Treviño-Rangel).



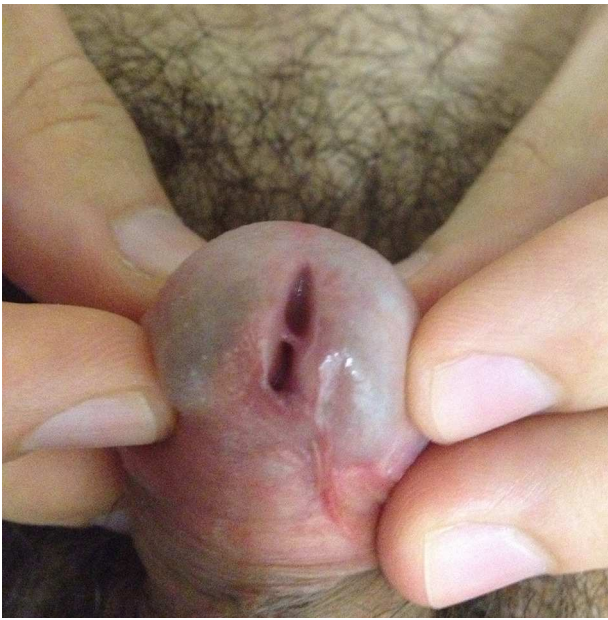

Figure 1 Double urethral meatus in glans.

complaining of a double urethral meatus located at the tip of the glans, one in the orthotopic position and another in the ventral or hypospadiac position, respectively (Fig. 1). The patient informed us that micturition and ejaculation occur just through the hypospadiac meatus. He reported no voiding problems or difficulties such as ejaculatory abnormalities, urinary incontinence or urinary tract infections. An integral physical examination of the patient confirmed the presence of a ventral urethral duplication, a retractable foreskin, and the testicles were normal to palpation without any evidence of mass or tumors. The intravenous excretory urography of the upper urinary tract and the bladder was unremarkable. On the other hand, the retrograde urethrogram revealed a unique origin urethra at the vesical level, which presented an incomplete proximal duplication in its anterior section with a short stenotic segment in the penile urethra of approximately 2.5 cm (Fig. 2). Because of the fact that other anomalies were not present, and due to the absence of functional repercussions, therapeutic abstention was advised.

Discussion

Urethral duplication is an infrequent congenital malformation with an estimate of 150 reported cases worldwide.^{2,3} Embryogenesis of this phenomenon is uncertain and likely multifactorial. In this sense, many hypotheses have been proposed to explain this unusual condition, including ischemia, abnormal Müllerian duct termination and growth failure of the urogenital sinus.¹ However, a universal etiology or embryological explanation cannot be applied to all subtypes of urethral duplication.

Clinical relevance of urethral duplication is diverse. Patients may have a double stream, urinary incontinence, outflow obstruction, recurrent urinary infection or be completely asymptomatic. In the case presented, the patient did not suffer any associated problem, remaining asymptomatic to date. A proper clinical examination,

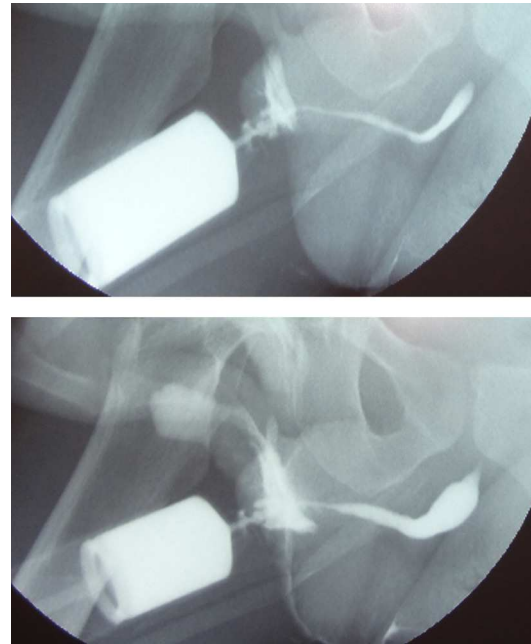

Figure 2 Retrograde urethrogram that shows the proximal duplication of the penile urethra.

voiding cystourethrography, retrograde urography, urethroscopy and intravenous excretory urography orientate in the diagnosis of these anomalies.¹ The retrograde urography, as well as the intravenous excretory urography, were particularly useful to diagnose the condition of the patient.

Several classifications distinguish between complete and incomplete urethral duplication. However, the most exhaustive and widely used classification, based on radiological findings, has been offered by Effmann et al.⁴ as it is functional and represents all clinical aspects involved (Fig. 3). Effmann's classification divides urethral duplications into incomplete (type 1), complete (type 2) and coronal (type 3), the last one being the one usually associated with bladder duplication.⁵ Type 1 is the most common variant of urethral duplication and is usually asymptomatic. Based on the clinical findings obtained in this case and according to Effmann's classification, the patient presented a urethral duplication type 1b due to the proximal localization of the accessory urethra, which originated from the principal urethra and had a blind end in the periurethral tissue.

The treatment of these conditions must be personalized, taking into consideration the anatomic variant and functional outcome, as well as the coexistence of other malformations. The treatment criteria ranges from therapeutic abstention, to the excision of the accessory urethra.⁶ The surgical approach is not always required, as patients are at risk of developing a variety of postoperative complications, such as urethrocutaneous fistula, recurrent meatal stenosis and urethral diverticulum with calculi.⁷ According to the Salle et al. recommendations for the management of each urethral duplication subtype,⁶ in this particular case, the lack of symptoms as well as the absence of significant clinical or functional repercussion in the patient led us to advised therapeutic abstention for the time being.

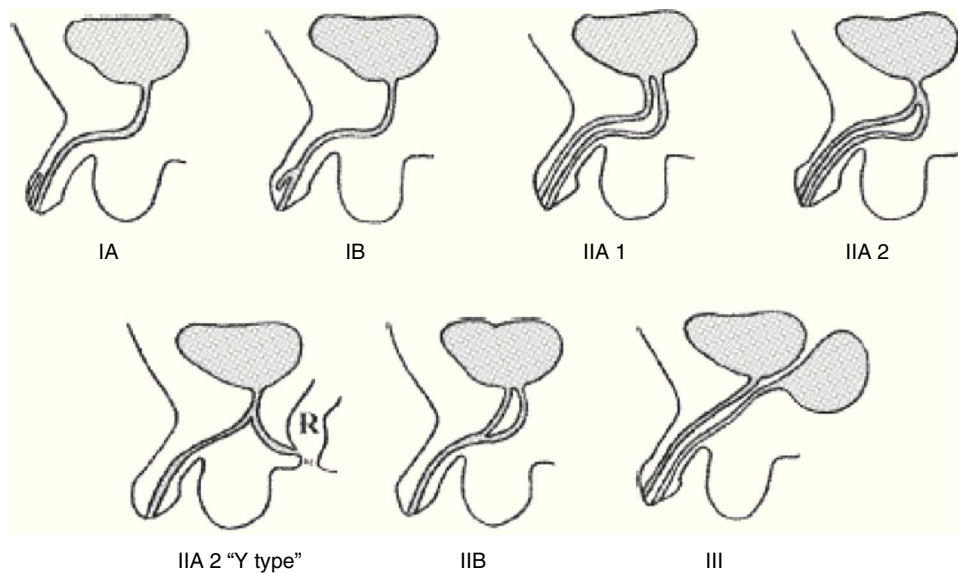

Figure 3 Effmann's classification for urethral duplication.⁴

Conflict of interest

The authors declare that they have no financial or non-financial conflicts of interest related to the subject matter or materials discussed in the manuscript.

Funding

No financial support was provided.

References

1. Arena S, Arena C, Scuderi MG, et al. Urethral duplication in males: our experience in ten cases. *Pediatr Surg Int*. 2007;23:789–94.
2. Onofre LS, Gomes AL, Leão JQ, et al. Urethral duplication – a wide spectrum of anomalies. *J Pediatr Urol*. 2013;9:1064–71.
3. Slavov C, Donkov I, Popov E. Case of duplication of the urethra in an adult male, presenting with symptoms of bladder outlet obstruction. *Eur Urol*. 2007;52:1521–2.
4. Effmann EL, Lebowitz RL, Colodny AH. Duplication of the urethra. *Radiology*. 1976;119:179–85.
5. Woodhouse CR, Williams DI. Duplications of the lower urinary tract in children. *Br J Urol*. 1979;51:481–7.
6. Salle JL, Sibai H, Rosenstein D, et al. Urethral duplication in the male: review of 16 cases. *J Urol*. 2000;163:1936–40.
7. Podesta ML, Medel R, Castera R, et al. Urethral duplication in children: surgical treatment and results. *J Urol*. 1998;160:1830–3.