

University of Pennsylvania ScholarlyCommons

Departmental Papers (Dental)

Penn Dental Medicine

2011

Human Papillomavirus Lesions of the Oral Cavity

Eric T. Stoopler University of Pennsylvania, ets@dental.upenn.edu

Ramesh Balasubramanlam

Follow this and additional works at: https://repository.upenn.edu/dental_papers

Part of the Dentistry Commons, Immune System Diseases Commons, Skin and Connective Tissue Diseases Commons, and the Stomatognathic Diseases Commons

Recommended Citation

Stoopler, E. T., & Balasubramanlam, R. (2011). Human Papillomavirus Lesions of the Oral Cavity. *The New England Journal of Medicine*, 365 (17), e37-. http://dx.doi.org/10.1056/NEJMicm1104783

This paper is posted at ScholarlyCommons. https://repository.upenn.edu/dental_papers/31 For more information, please contact repository@pobox.upenn.edu.

Human Papillomavirus Lesions of the Oral Cavity
Disciplines Dentistry Immune System Diseases Skin and Connective Tissue Diseases Stomatognathic Diseases

IMAGES IN CLINICAL MEDICINE

Human Papillomavirus Lesions of the Oral Cavity

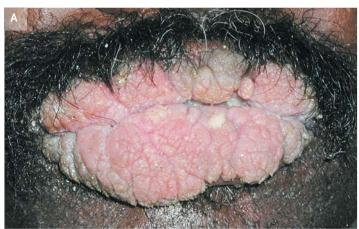

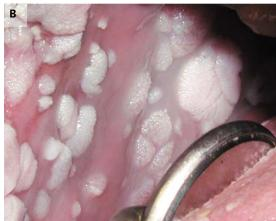

49-YEAR-OLD MAN WHO WAS POSITIVE FOR THE HUMAN IMMUNODEFIciency virus (HIV) and had type 2 diabetes presented with multiple papillary lesions in his mouth and throat. The lesions had initially developed 10 years before presentation and had progressively increased in size and number. He had undergone numerous evaluations but had never received a formal diagnosis or treatment. Clinical examination revealed multiple light-pink, pedunculated lesions of various sizes, with a cauliflower-like surface, involving the lips (Panel A, lesions of the upper and lower lip), oral mucosa (Panel B, lesions of the buccal mucosa), and oropharynx. Pathological examination of biopsy specimens from the labial and buccal mucosa showed that the lesions were consistent with squamous papilloma, and immunohistochemical staining for the human papillomavirus (HPV) was positive. The patient was subsequently lost to follow-up. Although the florid papillomatosis illustrated here can be encountered in patients with HIV, solitary squamous papillomas are common in the general population. Certain HPV types that cause infection in the oropharynx, such as HPV-16, are associated with malignant transformation. Copyright © 2011 Massachusetts Medical Society.

Eric T. Stoopler, D.M.D.

University of Pennsylvania School of Dental Medicine Philadelphia, PA

Ramesh Balasubramaniam, B.D.Sc.

University of Western Australia School of Dentistry Perth, WA, Australia