

Journal section: *Oral Medicine and Pathology*  
 Publication Types: *Research*

doi:10.4317/medoral.18940  
<http://dx.doi.org/doi:10.4317/medoral.18940>

## Oral lichen planus – retrospective study of 563 Croatian patients

Vice Budimir <sup>1</sup>, Ivica Richter <sup>2</sup>, Ana Andabak-Rogulj <sup>3</sup>, Vanja Vučićević-Boras <sup>4</sup>, Jozo Budimir <sup>1</sup>, Vlaho Brailo <sup>5</sup>

<sup>1</sup> DMD, Dental Unit Sinj, Sinj, Croatia

<sup>2</sup> DMD, Dental Unit Fužine, Fužine, Croatia

<sup>3</sup> DMD, Department of Oral Medicine, School of Dental Medicine, University of Zagreb, Zagreb, Croatia

<sup>4</sup> Professor of Oral Medicine, Department of Oral Medicine, School of Dental Medicine, University of Zagreb, Zagreb, Croatia

<sup>5</sup> Assistant Professor of Oral Medicine, Department of Oral Medicine, School of Dental Medicine, University of Zagreb, Zagreb, Croatia

### Correspondence:

Dept. of Oral Medicine  
 School of Dental Medicine  
 Gunduličeva 5  
 10 000 Zagreb Croatia  
[brailo@sfzg.hr](mailto:brailo@sfzg.hr)

Budimir V, Richter I, Andabak-Rogulj A, Vučićević-Boras V, Budimir J, Brailo V. **Oral lichen planus – retrospective study of 563 Croatian patients.** *Med Oral Patol Oral Cir Bucal.* 2014 May 1;19 (3):e255-60.  
<http://www.medicinaoral.com/medoralfree01/v19i3/medoralv19i3p255.pdf>

Received: 14/01/2013  
 Accepted: 16/02/2013

Article Number: 18940 <http://www.medicinaoral.com/>  
 © Medicina Oral S. L. C.I.F. B 96689336 - pISSN 1698-4447 - eISSN: 1698-6946  
 eMail: [medicina@medicinaoral.com](mailto:medicina@medicinaoral.com)  
**Indexed in:**  
 Science Citation Index Expanded  
 Journal Citation Reports  
 Index Medicus, MEDLINE, PubMed  
 Scopus, Embase and Emcare  
 Indice Médico Español

### Abstract

**Objectives:** To investigate the epidemiological and clinical characteristics of oral lichen planus (OLP) in a group of Croatian patients seen between 2006 and 2012.

**Study Design:** A group of 563 patients with a diagnosis of OLP was retrospectively reviewed in our clinic. Data regarding age, gender, medical history, drugs, smoking, alcohol, chief complaint, clinical type, localization, histology, treatment and malignant transformation were registered.

**Results:** Of the 563 patients, 414 were females and 149 were males. The average age at the diagnosis was 58 (range 11-94). The most common site was buccal mucosa (82.4%). Most of our patients did not smoke (72.5%) or consume alcohol (69.6%). Patients reported oral soreness (43.3%), mucosal roughness (7%), xerostomia (3%), gingival bleeding (2%) and altered taste (0.5%) as the chief complaint, while almost half of them were asymptomatic (44.2%). The most common types of OLP were reticular (64.8%) and erosive (22.9%). Plaque-like (5.7%) atrophic/erythematous (4.3%) and bullous (2.3%) type were also observed. Malignant transformation rate of 0.7% was recorded.

**Conclusions:** OLP mostly affects non-smoking middle-aged women. Buccal mucosa is the most commonly affected site. In almost half of the cases patients are asymptomatic. In spite of the small risk for malignant transformation all patients should be regularly monitored.

**Key words:** *Oral lichen planus, malignant transformation, epidemiology, retrospective study.*

## Introduction

Oral lichen planus (OLP) is a chronic mucocutaneous autoimmune disorder characterized by an epithelial basal cell lesion that involves a type IV hypersensitivity reaction, which is mostly mediated by the T lymphocyte population (1,2). The prevalence of the disease in the general population is 0.1-4% (3). OLP usually affects middle aged and elderly people (4) with a female/male ratio 2:1 (5). Exact aetiology of OLP still remains unknown. However, it is believed that in most cases it is a multifactorial process which consists of genetic, psychological and infectious factors (2). Intraorally, buccal mucosa, tongue and gingiva are most commonly involved while other areas like mucosa of the palate and floor of the mouth are rarely affected (1). Clinical presentation can range from asymptomatic white keratotic lesions to painful erosions and ulcerations (6). There are six clinical forms of oral lichen planus: reticular, papular, plaque-like, erosive, atrophic and bullous (5). The most common are reticular and erosive form (1). Histopathological characteristics of OLP are dense subepithelial lymphocytic infiltrate, lymphocytic invasion of epithelium and hydropic degeneration of basal keratinocytes (5).

The treatment of OLP is symptomatic while asymptomatic forms are not treated. Corticosteroids are the most commonly used drugs. Other drugs, like calcineurin inhibitors, azathioprine, mycophenolate mofetil, retinoids, dapsone and hydroxychloroquine can be used in recalcitrant cases (7).

The most concerning fact about OLP is its potential to develop into oral squamous cell carcinoma (5). Therefore the World Health Organization classified OLP as potentially malignant disorder in 1978 (8). Therefore every patient diagnosed with OLP should be regularly monitored since malignant transformation can occur in all forms of OLP (9). According to the literature frequency of malignant transformation varies from 0 % to 12.5% (2).

The aim of this retrospective study was to evaluate sociodemographic and clinical data of 563 Croatian OLP patients.

## Material and Methods

A retrospective chart review of OLP patients treated at the Department of Oral Medicine, School of Dental Medicine, University of Zagreb from 1st January 2006 to 31st December 2011 was performed. Data regarding age, gender, medical history, drugs, smoking and alcohol consumption were registered for 563 patients. Furthermore, clinical data about chief complaint, clinical type of OLP, localization, histology, treatment and malignant transformation were also registered.

The diagnosis of OLP was based on clinical criteria (8). OLP was classified into six clinical types according to the following criteria:

- Reticular – presence of lacelike keratotic lesions on the oral mucosa.
- Papular – presence of small (1 mm) keratotic papules on oral mucosa.
- Plaquelike – presence of plaque-like keratotic lesions on oral mucosa.
- Atrophic/erythematous – presence of areas of thinned/atrophic epithelium within previously defined keratotic lesions.
- Erosive – presence of well-defined erosions within abovementioned lesions.
- Bullous- presence of bullae combined within abovementioned lesions.

Biopsy was performed in atypical cases. Histopathological criteria according to WHO were used (10).

Data were organized in MSExcel® spreadsheets and presented in descriptive manner. Chi square test was used where appropriate. *p* values lower than 0.05 (*p*<0.05) were considered significant.

## Results

Study population consisted of 414 (73.5%) females and 149 (26.5%) males (ratio F:M=2.8:1). The patient age range was 17-94 years with a mean age of 67.12 ± 23.8 years. Majority of patients did not smoke (433;78.4%) and did not consume alcohol (390;70.9%). Females took significantly more systemic medication than men (72.5% vs. 56.5%; *p*=0.0004) and consumed alcohol in significantly smaller proportion (22.2% vs. 48.6%; *p*=0.000009). Significant differences were also found in the prevalence of systemic diseases (*p*=0.025) (Table 1).

The most frequent chief complaint in patients was oral soreness (242;43.3% of the patients), followed by mucosal roughness (39;7% of the patients), xerostomia (17;3% of the patients), gingival bleeding (11;2% of the patients) and taste alteration (3, 0.5% of the patients). Nearly half of the patients (247;44.2% of the patients) reported no symptoms. Women reported symptoms in significantly higher proportion than men (59.6% vs. 45.2%; *p*=0.005) (Table 2).

Reticular type of OLP was most common (365;64.8%) followed by erosive (129;22.9%), plaque-like (32;5.7%) atrophic/erythematous (24;4.3%) and papular type (13;2.3%). No significant differences among females and males were observed (Table 2).

The most affected oral site was buccal mucosa 82.4%, followed by gingiva 19.7% and tongue 16.3%. Distribution of oral lesions is presented in figure 1. No significant differences among females and males were observed.

Biopsy was performed in 214 (38%) patients. Histological diagnosis was consistent with OLP in 156 (73.9%) patients. Other histological diagnoses were non-specific chronic inflammation (43;20%), lichenoid reaction (10;4.1%) and hyperkeratosis (5;2%) (Table 2).

Treatment was not necessary in 210 (40.7%) patients due

**Table 1.** Demographic characteristics of OLP patients.

	Total	Females	Males	p
<b>Gender N (%)</b>	563	414 (73.5%)	149 (26.5%)	
<b>Age (mean)</b>	67.12 ±23.8	57.8 ± 18.2	65.9 ± 23.9	0.298
<b>Smoking N (%)</b>				
Yes	119 (21.6)	83 (20.3%)	36 (25.2%)	0.238
No	433 (78.4%)	326 (79.7%)	107 (74.8%)	
<b>Alcohol consumption N (%)</b>				
≤1 alcohol unit/day	390 (70.9%)	316 (77.8%)	74 (51.4%)	0.000009*
1-4 alcohol units a day	133 (24.2%)	82 (20.2%)	51 (35.4%)	
5 and more alcohol units a day	27 (4.9%)	8 (2.0%)	19 (13.2%)	
<b>Systemic disease<sup>+</sup> N (%)</b>				
	Hypertension 188 (33.6%)	Hypertension 148 (35.7%)	Hypertension 40 (27%)	0.025*
	Gastritis 71 (12.6%)	Gastritis 59 (14.3%)	Gastritis 12 (8.1%)	
	Hypercholesterolemia 57 (10.1%)	Hypercholesterolemia 45 (10.9%)	Hypercholesterolemia 12 (8.1%)	
	Hypothyroidism 38 (6.7%)	Hypothyroidism 34 (8.2%)	Diabetes II 9 (6.1%)	
	Diabetes II 29 (5.2%)	Osteoporosis 25 (6%)	Ischaemic heart disease 6 (4.1%)	
<b>Systemic medication N (%)</b>				
Yes	383 (68.3%)	300 (72.5%)	83 (56.5%)	0.0004*
No	178 (31.7%)	114 (27.5%)	64 (43.5%)	

\* significant difference.

\* five most common conditions were listed.

**Table 2.** Clinical characteristics of OLP patients.

	Total	Females	Males	p
<b>Chief complaint n(%)</b>				
Oral soreness	242 (43.3%)	193 (46.7%)	49 (33.6%)	0.005*
Mucosal roughness	39 (7%)	25 (6.1%)	14 (9.6%)	
Xerostomia	17 (3%)	16 (3.9%)	1 (0.7%)	
Gingival bleeding	11 (2%)	10 (2.4%)	1 (0.7%)	
Taste alteration	3 (0.5%)	2 (0.5%)	1 (0.7%)	
No symptoms	247 (44.2%)	167 (40.4%)	80 (54.8%)	
<b>Clinical type n(%)</b>				
Reticular	365 (64.8%)	258 (62.3%)	107 (72.8%)	0.154
Erosive	129 (22.9%)	101 (24.4%)	27 (18.4)	
Plaque-like	32 (5.7%)	26 (6.3%)	6 (4.1%)	
Atrophic	24 (4.3%)	20 (4.8%)	4 (2%)	
Papular	13 (2.3%)	9 (2.2%)	4 (2.7%)	
<b>Histology<sup>+</sup> n(%)</b>				
Consistent with OLP	156 (73.9%)	108 (75%)	46 (67.6%)	0.395
Non-specific chronic inflammation	43 (20%)	27 (18.8%)	16 (23.5%)	
Lichenoid reaction	10 (4.1%)	6 (4.2%)	4 (5.9%)	
Hyperkeratosis	5 (2%)	3 (2%)	2 (3%)	
<b>Treatment n(%)</b>				
Topical steroids	281 (52.5%)	224 (54.1%)	57 (50.9%)	0.273
Intralesional steroids	30 (5.8%)	21 (5%)	9 (8%)	
Systemic steroids	5 (1%)	4 (1%)	1 (1%)	
No treatment	210 (40.7%)	165 (39.9%)	45 (40.2%)	

\*significant difference.

+biopsy was performed in 214 patients.

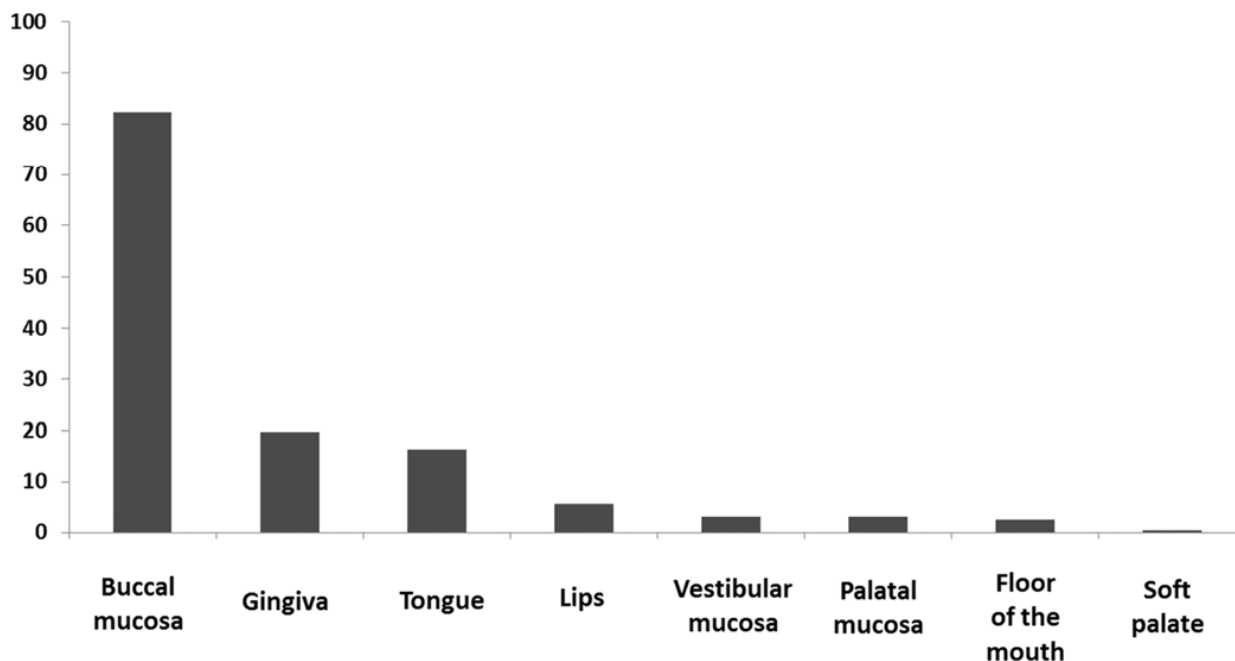

Fig. 1. Localisation of OLP lesions (% of patients).

to the lack of clinically visible inflammation and lack of symptoms. Topical steroids were used in 281 (52.5%) patients, intralesional steroids in 30 (5.8%) patients and systemic steroids in 5 (1%) patients (Table 2).

Malignant transformation occurred in 4 (0.7%) female patients (2 with erosive OLP, one with atrophic and one with plaque-like OLP). One patient was active smoker, one was non-smoker and two were ex-smokers (mean time from smoking cessation 2.5 yrs). Mean age of the patient at the time of malignant transformation was 68.5 (SD  $\pm$  5.4). Malignant transformation occurred after a mean follow up time of 7.6 years (SD  $\pm$  10.7 yrs).

## Discussion

Results of our study are in concordance with similar studies found in literature and confirm that OLP is more frequently found in middle-aged women. Female to male ratio in this study was 2.8:1 which is in concordance with majority of the studies where it varied from 1,6:1 (11) to 3.3:1 (12). However, we found two studies that have shown that both sexes are almost equally affected (13,14).

The age of our patients ranged from 17 to 94 years with the mean age 67.12 $\pm$ 23.8 years. These results indicate that our patients might be somewhat older than patients reported in other studies where mean age was reported to be between 50 and 57 (4,11,15,16). Regardless of that difference, majority of our patients were in their 5th or 6th decade where the peak incidence of OLP is reported (4,11,15,16). On the contrary, Pakfetrat *et al.* (6) reported the peak incidence of OLP between ages 30-44 among

490 Iranian patients. Children are rarely affected with OLP. The prevalence of OLP in childhood is reported to be 0.03% (17).

Smoking and alcohol drinking was not common finding among our patients. Four hundred thirty three patients (78.4%) were non-smokers which is similar to the results reported elsewhere (5,6,12). Great majority (70.9%) of the patients did not drink alcohol which was also reported in other studies (5,6,12). These findings confirm that OLP patients have no increased prevalence of smoking or alcohol abuse compared to the general population (18).

The most common chief complaint in our patients was oral soreness which was reported by 242 (43.3%) patients. Other symptoms like mucosal roughness (39;7%), xerostomia (3%), gingival bleeding (2%) and altered taste (0.5%) were observed in significantly smaller proportion. In nearly half of the patients no symptoms were present (44.2%). Other studies reported similar symptoms in OLP patients and report oral soreness as the most frequent one (4,6). However, the ratio of asymptomatic patients in different studies varied from 16-60% (2,4,6,12).

Buccal mucosa is the most common site of OLP and is reported to be affected in 73%-95.5% of the patients (1,2,4-6). Our results fall within that range with 82.4% patients having bilateral buccal involvement. Other sites that are usually affected are gingiva and tongue. We found tongue involvement in 16.3% of the patients and gingival involvement in 19.7% of our patients. Gingival involvement, on the other hand, was a rare finding (5%) among 518 Chinese patients (5). Sites like palate

and floor of the mouth are usually affected in less than 5% of the cases (1,2,4-6). These sites were also rarely affected among our patients (hard palate in 17 (3%) of the patients, floor of the mouth in 14 (2.5%) patients and soft palate in 2 (0.4%) of the patients, respectively).

The diagnosis of OLP can usually be made based only on the clinical findings. However in atypical cases, clinical diagnosis must be confirmed by histopathological report. The differential diagnosis may include cheek chewing/frictional keratosis, lichenoid reactions, leukoplakia, lupus erythematosus, pemphigus, mucous membrane pemphigoid, erythematous candidiasis and chronic ulcerative stomatitis (7). We performed biopsy only in cases where clinical diagnosis was not straightforward, which was 214 (38%) patients. In the majority of the patients (156;73.9%) the histopathological report was consistent with OLP. The results of other retrospective studies also showed that patients with clinical features of oral lichen planus usually have histopathological features as well (4-6).

Since the aetiology of OLP is still unknown there is no etiological treatment of the disease (19). The aim of the treatment is to relieve the symptoms and minimize the functional impact of the disease. Patients with reticular or papular lesions that don't present any symptoms do not need any kind of treatment. On the other hand, erosive lesions are very painful, and in those patients treatment is required. Corticosteroids are usually the first choice for treatment of OLP.

Spontaneous remission of OLP is rare and is reported to vary between 2.47% (11) and 13% (4). Majority of patients continue to have lesions, irrespective of the treatment modality. We found only one patient whose OLP spontaneously remitted.

The most serious complication of OLP is the development of oral cancer, which occurred in 4 (0.7%) of our patients. The rate of malignant transformation of OLP is reported to be 0.07% to 5.8% (2,4,6-9,11,20-22), which places our patient population among ones with lower malignant transformation rates. Malignant transformation is more common among women (5,12,15), even though there are studies that report higher incidence of malignant transformation among men (4). Erosive and atrophic types of OLP carry the greatest risk of malignant transformation even though it can happen in any clinical type. This was the case in our population where two patients who underwent malignant transformation had erosive form of OLP, one had atrophic and one had plaque-like form of OLP, respectively. Smoking and alcohol consumption is not associated with increased risk of malignant transformation of OLP as majority of cases occurs in non-smokers and non-drinkers (5,12,15).

In conclusion, OLP is chronic mucosal disease affecting mainly non-smoking middle-aged women. OLP mostly affects buccal mucosa but all oral regions can be af-

ected. Lesions are symptom-free in nearly half of the cases. Women with erosive/atrophic form of OLP are at greater risk for malignant transformation. This study sheds additional light on epidemiological and clinical features of OLP patients from South Eastern Europe. It also provides evidence of its potentially malignant course emphasizing the need for regular monitoring of all patients.

## References

- Oliveira Alves MG, Almeida JD, Balducci I, Guimarães Cabral LA. Oral lichen planus: A retrospective study of 110 Brazilian patients. *BMC Res Notes*. 2010;3:157.
- Torrente-Castells E, Figueiredo R, Berini-Aytés L, Gay-Escoda C. Clinical features of oral lichen planus. A retrospective study of 65 cases. *Med Oral Patol Oral Cir Bucal*. 2010;15:e685-90.
- Sugerman PB, Savage NW, Walsh LJ, Zhao ZZ, Zhou XJ, Khan A, et al. The pathogenesis of oral lichen planus. *Crit Rev Oral Biol Med*. 2002;13:350-65.
- Ingafou M, Leao JC, Porter SR, Scully C. Oral lichen planus: a retrospective study of 690 British patients. *Oral Dis*. 2006;12:463-8.
- Shen ZY, Liu W, Zhu LK, Feng JQ, Tang GY, Zhou ZT. A retrospective clinicopathological study on oral lichen planus and malignant transformation: Analysis of 518 cases. *Med Oral Patol Oral Cir Bucal*. 2012;17:e943-7.
- Pakfetrat A, Javadzadeh-Bolouri A, Basir-Shabestari S, Falaki F. Oral Lichen Planus: a retrospective study of 420 Iranian patients. *Med Oral Patol Oral Cir Bucal*. 2009;14:e315-8.
- Lavanya N, Jayanthi P, Rao UK, Ranganathan K. Oral lichen planus: An update on pathogenesis and treatment. *J Oral Maxillofac Pathol*. 2011;15:127-32.
- van der Meij EH, van der Waal I. Lack of clinicopathologic correlation in the diagnosis of oral lichen planus based on the presently available diagnostic criteria and suggestions for modifications. *J Oral Pathol Med*. 2003;32:507-12.
- Kaplan I, Ventura-Sharabi Y, Gal G, Calderon S, Anavi Y. The dynamics of oral lichen planus: a retrospective clinicopathological study. *Head Neck Pathol*. 2012;6:178-83.
- Kramer IR, Lucas RB, Pindborg JJ, Sobin LH. Definition of leukoplakia and related lesions: an aid to studies on oral precancer. *Oral Surg Oral Med Oral Pathol*. 1978;46:518-39.
- Carbone M, Arduino PG, Carrozzo M, Gandolfo S, Argiolas MR, Bertolusso G, et al. Course of oral lichen planus: a retrospective study of 808 northern Italian patients. *Oral Dis*. 2009;15:235-43.
- Bermejo-Fenoll A, Sanchez-Siles M, López-Jornet P, Camacho-Alonso F, Salazar-Sanchez N. Premalignant nature of oral lichen planus. A retrospective study of 550 oral lichen planus patients from south-eastern Spain. *Oral Oncol*. 2009;45:e54-6.
- Pindborg JJ, Mehta FS, Daftary DK, Gupta PC, Bhonsle RB. Prevalence of oral lichen planus among 7639 Indian villagers in Kerala, South India. *Acta Derm Venereol*. 1972;52:216-20.
- Bouquot JE, Gorlin RJ. Leukoplakia, lichen planus, and other oral keratoses in 23,616 white Americans over the age of 35 years. *Oral Surg Oral Med Oral Pathol*. 1986;61:373-81.
- Gandolfo S, Richiardi L, Carrozzo M, Broccoletti R, Carbone M, Pagano M, et al. Risk of oral squamous cell carcinoma in 402 patients with oral lichen planus: a follow-up study in an Italian population. *Oral Oncol*. 2004;40:77-83.
- Xue JL, Fan MW, Wang SZ, Chen XM, Li Y, Wang L. A clinical study of 674 patients with oral lichen planus in China. *J Oral Pathol Med*. 2005;34:467-72.
- GunaShekhar M, Sudhakar R, Shahul M, Tenny J, Ravikanth M, Manikyakumar N. Oral lichen planus in childhood: A rare case report. *Dermatol Online J*. 2010;16:9.
- Eisen D. The clinical features, malignant potential, and systemic associations of oral lichen planus: a study of 723 patients. *J Am Acad Dermatol*. 2002;46:207-14.

19. Nico MM, Fernandes JD, Lourenço SV. Oral lichen planus. *An Bras Dermatol*. 2011;86:633-41.
20. Kesić L, Obradović R, Mihailović D, Radicević G, Stanković S, Todorović K. Incidence and treatment outcome of oral lichen planus in southeast Serbia in a 10-year period (1997-2007). *Vojnosanit Pregl*. 2009;66:435-9.
21. Shen ZY, Liu W, Feng JQ, Zhou HW, Zhou ZT. Squamous cell carcinoma development in previously diagnosed oral lichen planus: de novo or transformation? *Oral Surg Oral Med Oral Pathol Oral Radiol Endod*. 2011;112:592-6.
22. Bermejo-Fenoll A, Sánchez-Siles M, López-Jornet P, Camacho-Alonso F, Salazar-Sánchez N. A retrospective clinicopathological study of 550 patients with oral lichen planus in south-eastern Spain. *J Oral Pathol Med*. 2010;39:491-6.

#### *Acknowledgement*

This study was done in the collaborative project with the Department of Oral Medicine and Pathology at the Institute of Odontology, Sahlgrenska Academy, University of Gothenburg, Sweden. MedView, software for formalized input and analysis of clinical information was used in the study. We would like to thank Prof Mats Jontell for all the help he provided us.