

Washington University School of Medicine Digital Commons@Becker

Open Access Publications

2014

The circuitry of abulia: Insights from functional connectivity MRI

J. S. Siegel

Washington University School of Medicine in St. Louis

A. Z. Snyder

Washington University School of Medicine in St. Louis

N. V. Metcalf

Washington University School of Medicine in St. Louis

R. P. Fucetola

Washington University School of Medicine in St. Louis

C. D. Hacker

Washington University School of Medicine in St. Louis

See next page for additional authors

Follow this and additional works at: http://digitalcommons.wustl.edu/open_access_pubs

Recommended Citation

Siegel, J. S.; Snyder, A. Z.; Metcalf, N. V.; Fucetola, R. P.; Hacker, C. D.; Shimony, J. S.; Shulman, G. L.; and Corbetta, M., "The circuitry of abulia: Insights from functional connectivity MRI." *NeuroImage: Clinical*.6, 320-326. (2014).
http://digitalcommons.wustl.edu/open_access_pubs/3487

This Open Access Publication is brought to you for free and open access by Digital Commons@Becker. It has been accepted for inclusion in Open Access Publications by an authorized administrator of Digital Commons@Becker. For more information, please contact engeszer@wustl.edu.

Authors

J. S. Siegel, A. Z. Snyder, N. V. Metcalf, R. P. Fucetola, C. D. Hacker, J. S. Shimony, G. L. Shulman, and M. Corbetta



The circuitry of abulia: Insights from functional connectivity MRI



J.S. Siegel^a, A.Z. Snyder^{a,b}, N.V. Metcalf^a, R.P. Fucetola^a, C.D. Hacker^a, J.S. Shimony^b, G.L. Shulman^a, M. Corbetta^{a,b,c,*}

^aDepartment of Neurology, Washington University School of Medicine at Washington University, St. Louis, MO, USA

^bMallinckrodt Institute of Radiology, Washington University School of Medicine, Washington University, St. Louis, MO, USA

^cDepartment of Anatomy & Neurobiology, Washington University School of Medicine, Washington University, St. Louis, MO, USA

ARTICLE INFO

Article history:

Received 16 June 2014

Received in revised form 18 September 2014

Accepted 18 September 2014

Available online 23 September 2014

Keywords:

Abulia
Executive function
Anterior cingulate
Functional connectivity
fMRI
apathy

ABSTRACT

Background: Functional imaging and lesion studies have associated willed behavior with the anterior cingulate cortex (ACC). Abulia is a syndrome characterized by apathy and deficiency of motivated behavior. Abulia is most frequently associated with ACC damage, but also occurs following damage to subcortical nuclei (striatum, globus pallidus, thalamic nuclei). We present resting state functional connectivity MRI (fcMRI) data from an individual who suffered a stroke leading to abulia. We hypothesized that, although structural imaging revealed no damage to the patient's ACC, fcMRI would uncover aberrant function in this region and in the relevant cortical networks.

Methods: Resting state correlations in the patient's gray matter were compared to those of age-matched controls. Using a novel method to identify abnormal patterns of functional connectivity in single subjects, we identified areas and networks with aberrant connectivity.

Results: Networks associated with memory (default mode network) and executive function (cingulo-opercular network) were abnormal. The patient's anterior cingulate was among the areas showing aberrant functional connectivity. In a rescan 3 years later, deficits remained stable and fcMRI findings were replicated.

Conclusions: These findings suggest that the aberrant functional connectivity mapping approach described may be useful for linking stroke symptoms to disrupted network connectivity.

© 2014 The Authors. Published by Elsevier Inc. This is an open access article under the CC BY-NC-ND license (<http://creativecommons.org/licenses/by-nc-nd/3.0/>).

1. Introduction

Historically, neurologists have struggled to reconcile the principle of functional localization and the observation that the relationship between behavioral deficits and anatomical damage is only partial. A more modern view is that functionality is represented in distributed functional systems and their internal connections. And a growing body of evidence demonstrates that remote dysfunction can occur in regions functionally connected to – but outside of – the area of lesion. Resting state functional connectivity magnetic resonance imaging (fcMRI) can measure widely distributed brain networks and offers a promising avenue of investigation into ways in which injury and disease affect the connectivity of the brain. Numerous studies have found a correspondence between behavioral measures and brain connectivity (Vaidya and Gordon, 2013). Moreover, previous stroke

research has shown that deficits within attention networks are predictive of spatial neglect and that deficits in motor networks are predictive of motor deficits (He, 2007; Carter, 2010; Van Meer, 2010). In the present case study of a patient with abulia following stroke, we employ fcMRI to map functional abnormalities by comparison with age-matched controls.

Abulia is characterized by the lack of spontaneous, goal-directed behavior. Clinically, it falls between apathy and akinetic mutism on a continuum of disorders of drive and motivation (Barris and Schuman, 1953). Abulia is most commonly associated with lesions of the anterior cingulate cortex (ACC) (Cohen, 1999). This association is consistent with neuroimaging evidence linking the ACC to the initiation of goal-directed behavior (Carter et al., 1999). However, abulia or some degree of apathy is also caused by subcortical lesions of the anterior thalamus, caudate nucleus, globus pallidus, and internal capsule (for a review of abulia see Vijayaraghavan et al., 2002; Ghoshal et al., 2011; Jorge et al., 2010). It is therefore likely that a more accurate functional localization of abulia, and related deficits of willed behavior, involves a network-level dysfunction. A number of networks (fronto-parietal, cingulo-opercular, ventral attention network) have been recently described in relation to executive control (Corbetta et al., 2008; Dosenbach, 2007; Seeley, 2007; Vincent et al., 2008).

* Corresponding author at: Department of Neurology, Washington University School of Medicine, Box 8111, 4525 Scott Ave, St. Louis, MO 63110, USA.

E-mail address: siegelj@wum.wustl.edu (J.S. Siegel), avi@npg.wustl.edu (A.Z. Snyder), metcalfn@npg.wustl.edu (N.V. Metcalf), fucetolar@neuro.wustl.edu (R.P. Fucetola), hackerc@wum.wustl.edu (C.D. Hacker), shimonyj@mir.wustl.edu (J.S. Shimony), gordon@npg.wustl.edu (G.L. Shulman), mau@npg.wustl.edu (M. Corbetta).

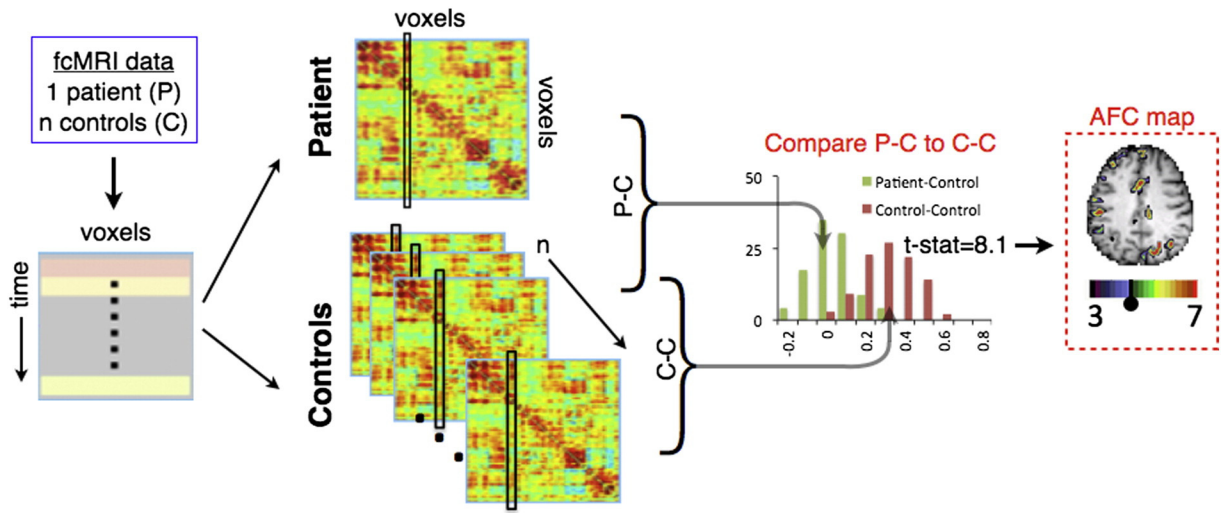

Fig. 1. AFC methodology schematic. fcMRI data are acquired, preprocessed, and registered to atlas space. For each subject, a correlation matrix is produced comparing every gray matter voxel to every other gray matter voxel. Each column of the matrix represents one voxel’s full connectivity map. Next, every correlation matrix is compared to every other correlation matrix, column-by-column using spatial correlations, producing an $(n + 1) \times (n + 1)$ similarity matrix for each gray matter voxel. For each voxel, a Student *t*-test is computed to determine if 23 P–C similarity values (green) fell outside of the distribution of the $n(n - 1) / 2$ or 253 C–C similarity values (brown). Finally, the resultant image is overlaid on the patient’s anatomical image, creating an aberrant functional connectivity (AFC) map.

This report describes findings in a patient who developed abulia, anterograde amnesia, and left-sided weakness following multiple small embolic infarcts. The patient sustained small infarcts in various brain regions, but not the ACC. We investigated the neural correlates of abulia in this patient using fcMRI and a novel analytic strategy designed to

identify atypical functional connectivity both at specific locations and across brain networks. The method compares observed functional connectivity in individuals against an aged-matched reference group. We hypothesized that this tool would identify atypical functionality in abulia-associated cortical areas that were structurally intact.

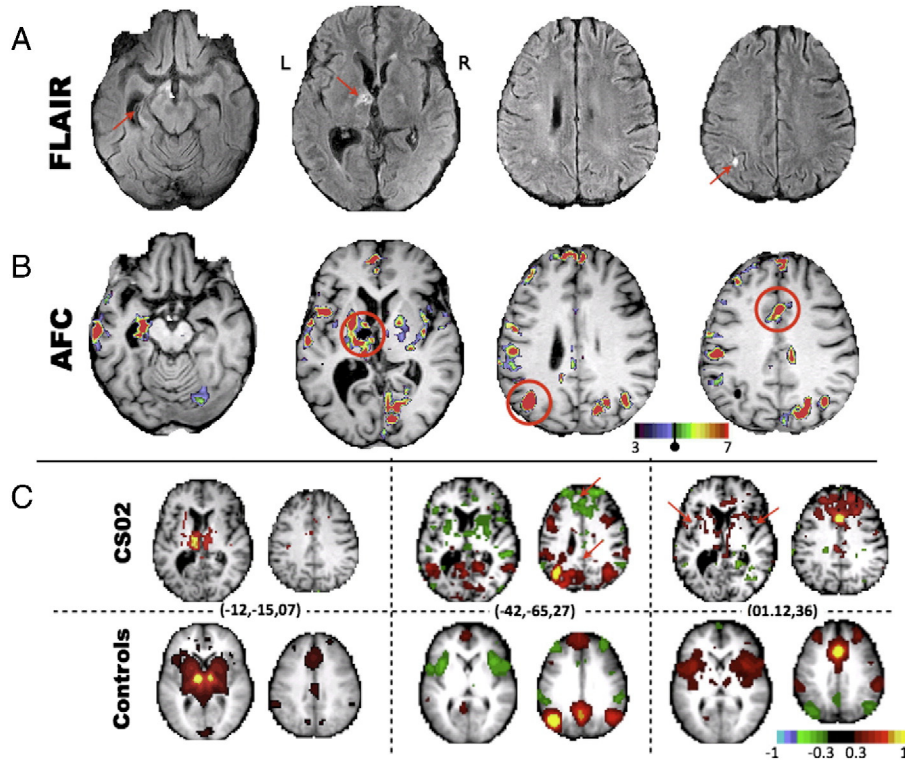

Fig. 2. FLAIR, aberrant functional connectivity (AFC) map, and correlation maps demonstrate lesion—dysfunction relationship and functional connectivity changes. A) FLAIR images with red arrows highlighting a lesion in the left anterior thalamus and micro-infarcts elsewhere. Atrophy of the left hippocampus is also evident. B) AFC map, produced using the aberrant functional connectivity method, demonstrates multiple foci of abnormality. Voxels masked out due to structural damage are shown in black (i.e., the left anterior thalamus). C) Correlation maps demonstrate aberrant functional connectivity. Peaks in the AFC map (circled in B) are used as seeds to generate whole-brain connectivity maps (no lesion mask) for CS02 (top) and average connectivity maps for the 23 controls (bottom). Talairach coordinates for each correlation map are given in parenthesis. Left: a correlation map placed at the center of the lesion in the patient illustrates ACC connectivity. CS02 demonstrates the expected absence of functional connectivity. Middle and right: red arrows highlight areas of connectivity dropout in the patient.

2. Case history

A 38-year-old right-handed male lawyer (CS02) presented in the emergency room in December of 2005 with febrile illness and progressive unresponsiveness. The patient was hypoxicemic and in septic shock secondary to infectious endocarditis of the aortic and mitral valves. CT and MRI revealed multiple small embolic strokes as well as a left subdural hematoma. CS02 remained in a vegetative state for several weeks. He underwent aortic and mitral valve replacement 6 weeks post-onset, and acute inpatient rehabilitation at the Rehabilitation Institute of St. Louis for about 3 weeks. He continued to show improvements in cognitive function over the subsequent 3 months. FLAIR MRI images taken about 3 months post-onset showed areas of hyper-intensity in the left hippocampal formation, anterior thalamus, and inferior parietal lobe. Other lesions were present in the right occipital lobe, bilateral basal ganglia, right motor cortex, and right cerebellum.

Subsequent evaluations indicated that the patient's residual deficits included abulia, anterograde amnesia, left motor weakness and left homonymous upper quadrantanopia. This clinical picture was stable from May 2006 through the dates of functional imaging and neuropsychological assessment in October 2009 and again in December 2012.

Before the illness, CS02 was a highly intelligent, successful district attorney, with an active social life. He was passionate about history, baseball, and was an excellent golfer. After his illness, he was unable to return to the practice of law or live independently. He currently lives with his parents, manages his own finances, and spends his time reading and watching television. He still enjoys playing golf and remains a skilled golfer. He likes to exercise and will participate in cardio-vascular training if brought to a gymnasium. He is well groomed and socially appropriate, but rarely speaks spontaneously. When addressed, he answers tersely and concretely. His emotional range is restricted with absent or minimal positive or negative affect. He will engage in a game of catch as long as balls are thrown to him. He retains an excellent memory for past events, facts, and pictures, but he has trouble learning new verbal information. He retains an interest in baseball statistics, which he continues to acquire.

For the last 7 years (2006–2013), CS02 has been seen twice a year in the Cognitive Neurology Clinic (Dr. Corbetta). CS02 has been tried on multiple medications in isolation or combination including dopaminergic agonists (L-Dopa; amantadine); stimulants (methylphenidate; nicotine); a cholinergic agent (donepezil); and, a nootropic agent (piracetam) with no significant change in his behavior.

3. Methods

3.1. Subjects and MRI acquisition and preprocessing

CS02, and 23 control subjects within 10 years of age of the patient and without any neurologic or psychiatric history were studied. All participants provided informed consent in accordance with the Declaration of Helsinki. All study procedures were approved by the Washington University School of Medicine (WUSM) Institutional Review Board. CS02, as well as 14 of the 23 control subjects, underwent a comprehensive neuropsychological and behavioral evaluation in the domains of language, memory, attention, and motor function at the time of the fMRI. CS02 additionally underwent campimetry to identify visual field cuts. All structural and resting state scans were acquired on a Siemens Tim-Trio 3 T Scanner. Scanning parameters were identical for both of the patient's visits and for all controls. Following atlas transformation of all fMRI data, functional connectivity was assessed in CS02 and all controls within a mask that included gray matter voxels and excluded areas of lesion (see Supplementary methods).

3.2. Aberrant functional connectivity

Aberrant functional connectivity (AFC) mapping is a novel approach that compares an individual (i.e., the patient) to healthy controls (see

Supplementary methods and Fig. 1 for a detailed description of this approach). Voxel-wise correlation matrices were computed by correlating the time series within each gray-matter voxel (excluding those lesioned in the patient) against all other gray-matter voxels. For each voxel in the patient, the correlation map was compared to that of each control subject using spatial correlation. This comparison generated a *t*-statistic map representing the degree to which the patient differed from the reference population. To evaluate statistical significance, the same analysis was performed on the controls, treating each of the control subjects as a surrogate patient. The resulting AFC maps were explored using a 1) seed-based analysis and 2) a network-based analysis. In both cases, a *t*-score threshold ($t = 4.8$) was chosen to define 'AFC+' voxels based on significance after multiple comparisons correction ($p = 1.3e-6$).

The Yeo (2011) seven-network cortical map was used to define networks (Yeo, 2011). Six sub-networks were included: the default mode

Table 1

Neuropsychological data. Normalized scores are based on an age and demographic adjusted population with a mean of 50 and a standard deviation of 10. In rows in which two scores are given, the first is performance at scan 1 (2009) and the second is performance at scan 2 (2012). In all other rows, data were only available from 2012. Indices for which the patient fell outside the confidence interval of healthy controls are highlighted. D-KEFS = Delis–Kaplan executive function system; BVMT = brief visuospatial memory test; HVLT = Hopkins verbal learning test.

		Patient score	
Self-rating	Apathy	68	
	Disinhibition	58	
	Executive dysfunction	67	
	Total Score	67	
Family rating	Apathy	110	
	Disinhibition	55	
	Executive dysfunction	75	
	Total score	85	
Executive function	Animal naming	21, 33	
	WISC-III mazes	48	
	Iowa gambling test	41	
	D-KEFS word context	47	
	D-KEFS tower test	37	
	D-KEFS letter fluency	33	
	Category fluency	20	
	Category switching	27	
	Memory	BVMT total immediate recall	53, 55
		BVMT learning	60, 47
BVMT delayed recall		61, 57	
HVLT learning		33, 46	
HVLT total immediate recall		32, 29	
HVLT delayed recall		13, 18	
HVLT recognition hits		–14, 17	
Spatial span forward		44, 49	
Spatial span backward		65, 45	
Motor		Grip strength L hand (kg)	40, 41
	Grip strength R hand (kg)	56, 46	
	9-Hole peg L (pegs/second)	28, 21	
	9-Hole peg R (pegs/second)	63, 61	
	Motricity index left leg	–88, –97	
	Motricity index right leg	53, 53	
	Combined index FIM walk + timed walk	15, 15	
	Language	Word comprehension	59, 48
		Commands	53, 53
		Complex ideational material	60, 2
Boston naming test		53, 53	
Oral reading of sentences		57, 57	
Comprehension of oral reading of sentences		53, 15	
Nonword reading		57, 57	
Stem completion		60, 60	
Attention		Mesulam total misses	59, 45
		Posner RT	56, 55
	Posner accuracy	55, 55	
	Posner RT VF effect	56, 57	
	Posner RT validity effect	65, 67	
Social cognition	Affect naming	50	
	Prosody comprehension	57	
	Pairs comprehension	50	
	Faces immediate recognition	33	
	Faces delayed recognition	43	

network (DMN), cingulo-opercular network (CON), motor network, dorsal attention network (DAN), fronto-parietal network (FPN), and visual network. The seventh network was excluded as it is comprised of ventral areas affected by susceptibility inhomogeneity artifact (Ojemann, 1997). The AFC map was thresholded and voxels were tallied according to network affiliation. In the region-based analysis, a peak finding algorithm was applied to the AFC map to define spherical regions of interest (ROIs) that showed significant difference from controls (high AFC scores). ROIs were then used to generate correlation maps. Seed-based correlation maps enabled qualitative inspection of FC abnormalities.

A number of follow-up experiments were run to validate the AFC results. CS02 was brought back for additional functional imaging and neuropsychological testing evaluation 3 years after the initial scan. After masking out non-brain and lesioned voxels, spatial correlation between pairs of AFC maps was computed. Both fMRI scans were split in half and within-scan correlation (between AFC maps generated with data from halves of the scan) and between-scan (between AFC maps generated 3 years apart) correlations were computed. Additionally, A 2-fluorodeoxy-D-glucose (FDG) positron emission tomography (PET) scan of CS02 was obtained using a Siemens EXACT 962 HR+ scanner while the patient was resting with his eyes closed.

4. Results

4.1. Neuropsychological evaluation identified abulia and anterograde amnesia

The patient showed low scores on standardized measures of executive functions, as well as anterograde verbal memory and left-sided motor deficits (Table 1). The patient self-reported mild elevations in apathy and executive dysfunction, but collateral sources reported far more significant apathy. On the basis of these results and clinical evaluation, a diagnosis was made of abulia and moderate anterograde amnesia.

4.2. Aberrant functional connectivity (AFC)

Quality control metrics confirmed that atlas registration, fMRI signal properties, subject head motion, and brain-wide functional connectivity were within the range of the 23 controls (Table S1). The ‘patient’ correlation matrix was then compared to ‘control’ correlation matrices

(Fig. 1). The patient was individually compared to every control on a column-by-column basis using spatial correlation, thereby producing a patient-to-control (P–C) similarity image (1 × 34,428). The same comparison was computed between every pair of controls, producing $n \cdot (n - 1) / 2$ control-to-control C–C similarity images. For each of the 34,428 voxels, a Student *t*-test was computed comparing P–C values to C–C values. The *t*-test was chosen after both groups were shown to have normally distributed data (not shown). An image of *t*-scores throughout the brain could then be overlaid on the patient’s anatomical image, creating an aberrant functional connectivity map (AFC map). A *t*-score threshold ($t = 4.8$) was chosen to define ‘AFC+’ voxels by calculating significance after multiple comparisons ($p = 1.3e-6$).

Inline Supplementary Table S1 can be found online at <http://dx.doi.org/10.1016/j.nicl.2014.09.012>.

Fig. 2B shows the patient’s AFC *t*-score map. Overall, the patient showed greater number of AFC+ voxels than 22 out of the 23 controls (Fig. S1B). Areas of aberrant functional connectivity (AFC+) were observed near as well as distant to structural lesions. Regions showing aberrant functional connectivity included the left hippocampus, left thalamus surrounding the thalamic lesion, left inferior parietal lobule, and anterior cingulate cortex.

4.3. Seed-based correlation mapping

A subset of AFC+ regions (red circles in Fig. 2B) was selected to represent resting state networks that, in subsequent analyses, were shown to be especially aberrant in this patient. These regions were used to generate correlations maps to elucidate changes to functional connectivity patterns in AFC+ regions (Fig. 2C). The left panel in Fig. 2C shows the correlation map corresponding to a seed in the lesioned left thalamus. The result obtained in the controls demonstrates functional connectivity with the anterior cingulate cortex in addition to the homotopic thalamus. By comparison, the result obtained in CS02 demonstrates the expected absence of functional connectivity. The middle panel shows maps obtained with a seed in the inferior parietal lobule. Controls show a well-defined DMN including anticorrelations with the cingulo-opercular network (CON). CS02 shows a less well-defined DMN with abnormal anticorrelation between the IPL and the frontal pole. The right panel shows maps obtained with a seed in the ACC. Controls

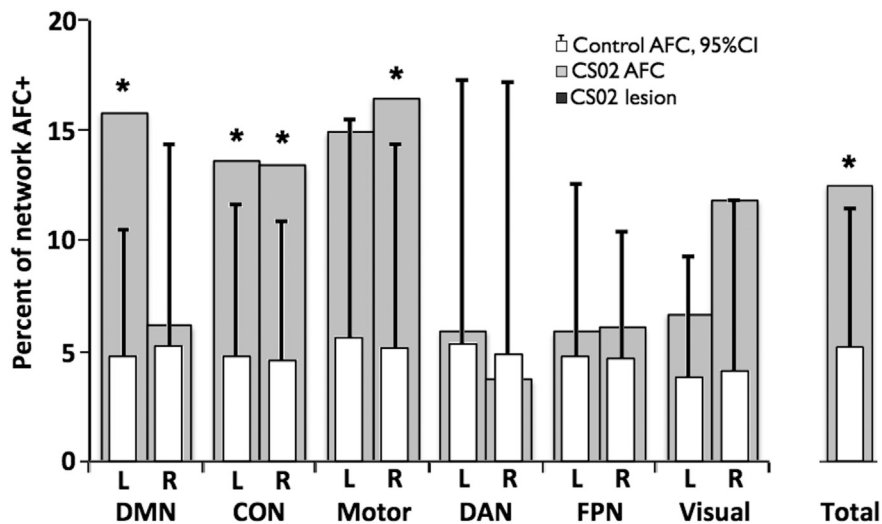

Fig. 3. Left DMN, CON, and motor networks show the largest degree of disruption. Voxels with significant AFC scores are classified based on the seven-network parcellation of Yeo (2011). Networks are additionally split by hemisphere (hemi-networks). In order to account for difference in network sizes, results are displayed as the percent of each network with AFC *t*-score greater than 4.8. Light gray bars display CS02 AFC results averaged over visits 1 and 2. White bars represent the network breakdown of aberrant functional connectivity in the 23 controls. Error lines represent upper 95% confidence intervals. Asterisks indicate hemi-networks in which CS02 shows disruption outside of the 95% CI of controls. The parcellation includes default mode network (DMN), cingulo-opercular network (CON), motor network, dorsal attention network (DAN), fronto-parietal network (FPN), and visual network. The total percent of AFC+ voxels in the patient and controls is shown in the far right.

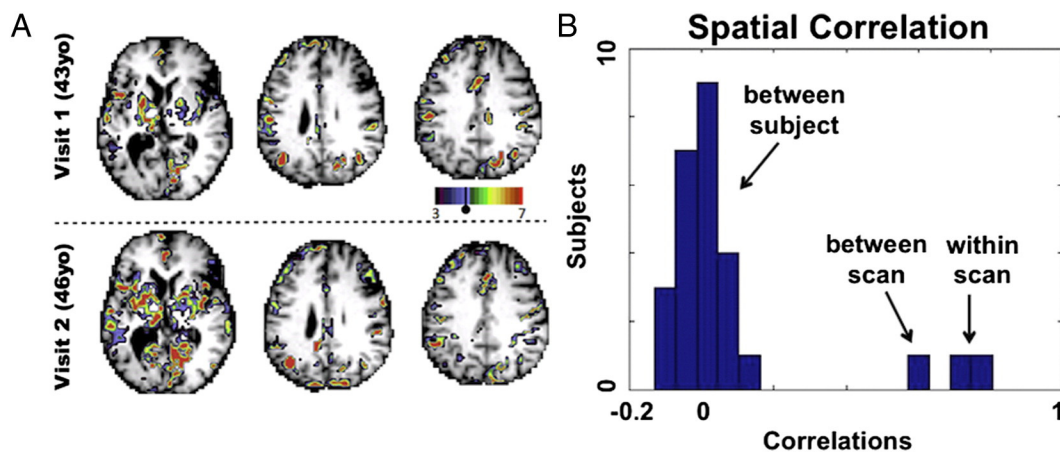

Fig. 4. Reproducibility of AFC maps at 3 year follow up. A) A visual comparison of AFC results from visit 1 and visit 2. The Pearson correlation between AFC maps is 0.5937. B) Pearson correlations for CS02 between AFC maps generated from half scans ('within scan') and AFC maps generated 3 years apart ('between scan') are shown and spatial correlation between different control subjects' AFC maps ('between subjects') is given as a control. Correlations between halves were 0.81 and 0.80 for visits 1 and 2 respectively.

show a well-defined CON, with strong bilateral anterior insula functional connectivity with the dorsal ACC. None of these features are evident in CS02. Instead, CS02 shows diffuse connectivity with anterior portions of the frontal lobe. For comparison, some single control subject correlation maps are shown in Fig. S3. Fig. S3 additionally shows connectivity from the AFC+ left anterior thalamus is disrupted for CS02 relative controls.

4.4. Network-based analysis

Distribution of AFC+ voxels across a seven network parcellations was assessed. Results were averaged between the patient's two visits and compared to averages across the 23 controls (Yeo, 2011). When measured as percentage of network disrupted, the left default, bilateral cingulo-opercular, right motor network, and right visual network showed significant abnormality compared to controls (Fig. 3). In controls, roughly 5% of voxels were above the AFC+ threshold. On average, these were evenly distributed across the resting state networks.

4.5. Rescan and within-scan validation

The within-scan spatial correlation was 0.81 and 0.80 for visits one and two respectively. The between-scan (3 years apart) spatial correlation was 0.60. Dominant patterns of aberrant functional connectivity remained qualitatively similar (Fig. 4A). For comparison, spatial correlation between control subjects' AFC maps was measured. Spatial correlation between pairs of controls was 0.01 (s.d. = 0.07), demonstrating that within-scan and between-scan correlation for CS02 is well above between-subject correlation (Fig. 4B). These results show that AFC results in CS02 are consistent and reproducible.

AFC *t*-score distributions were generated for both scans of CS02 (Fig. S1) and for controls. A *t*-test comparing rightward skewness between CS02 (both scans) and 23 controls yielded $p = 0.0565$ ($t = 1.6579$, $df = 23$). This result means that the number of AFC+ voxels throughout the brain of CS02 was greater than that of controls, although the difference did not reach statistical significance.

Inline Supplementary Fig. S1 can be found online at <http://dx.doi.org/10.1016/j.nicl.2014.09.012>.

4.6. Positron emission tomography

FDG PET scans were acquired to compare functional connectivity to metabolic activity (Fig. S2). No significant relationship between PET-FDG and AFC scores was observed (p -value = 0.274).

Inline Supplementary Fig. S2 can be found online at <http://dx.doi.org/10.1016/j.nicl.2014.09.012>.

5. Discussion

Abulia is most commonly associated with lesions of the anterior cingulate cortex (ACC), but also has been described in association with a variety of subcortical lesions (Vijayaraghavan et al., 2002; Ghoshal et al., 2011; Jorge et al., 2010). These observations raise the question of whether common circuitry is disrupted by both types of lesion. It has been suggested that disconnections of limbic tracts projecting from the anterior thalamus to the cingulate might cause abulia (Mega and Cummings, 1994; Mega and Cohenour, 1997). This is the first study to directly support this hypothesis. Our findings suggest that, even in the absence of cingulate damage, abulia with anterograde amnesia is associated with disruption of functional network organization including the cingulate cortex. Furthermore, among the various recently proposed 'executive' networks (Corbetta et al., 2008; Dosenbach, 2007; Seeley, 2007; Vincent et al., 2008), AFC identified the cingulo-opercular network as most closely affected in a case in which motivational behavior is severely disrupted.

5.1. Case summary – links to behavior

CS02 sustained multiple embolic strokes that resulted in profound abulia, anterograde amnesia, left motor weakness, and left homonymous upper quadrantanopia. Some of these deficits could be explained in terms of focal damage (i.e., left hippocampal atrophy and anterograde amnesia). With respect to abulia the link was less clear. We speculate that the patient's neurologic status is better characterized by network-level disruption of functional organization, and not just for abulia. The association of right motor network AFC with left hemiparesis and of right visual network AFC with a left visual field cut seems apparent. The resting state network correlates of abulia and amnesia likely involve multiple networks and cannot be determined on the basis of a single case that is clinically complex. Possible implications of default mode network and cingulo-opercular network disruption are considered below.

Some AFC+ peaks were adjacent to structural lesions; but others, such as left lateral posterior parietal cortex and dorsal ACC, were not. Elevated AFC scores could result from disconnection caused by damaged cortex or white matter tracts, but correlation maps from AFC peaks suggest that this is not the case. For example, functional connections between ACC and bilateral insula were disrupted despite the absence of

direct damage to ACC, insula, or the interconnecting white matter tracts. Similar considerations apply to inferior parietal lobule and ventromedial prefrontal cortex (Fig. 2C).

5.2. Cingulo-opercular network (CON)

The CON includes the anterior cingulate, bilateral anterior insula, and bilateral anterior thalami (Corbetta et al., 2008; Dosenbach, 2007; Seeley, 2007; Vincent et al., 2008). This network is partially overlapping with other networks putatively related to executive control: frontoparietal, ventral attention network, and salience network. The CON is implicated in task initiation, task switching, and conflict monitoring. FC strength between the ACC and the rest of the CON directly correlates with performance on a range of executive function tasks involving working memory, attention, inhibitory control, fluency, and task switching (Onoda et al., 2012).

The anterior cingulate receives input from the anterior thalamus (Papez, 1937) and has been associated with willed action across a variety of paradigms and a variety of imaging modalities (Carter et al., 1999; Bush et al., 2000; Jahanshahi, 1998). Theoretical models of willed action have been formulated in terms of exploration of the environment (Swanson, 2000) and determining actions necessary to obtain desired goals (Carter et al., 1999; Luu et al., 2003). A recent report in patients with implanted electrodes indicates that stimulation of dorsal ACC cortex leads to 'feelings of strong motivation and willingness' (Parvizi et al., 2013). Our patient demonstrates the converse; functional disruption of the ACC has led to an amotivational state. Together, these findings highlight the critical role of the ACC, and CO network, in willed action.

Inline Supplementary Fig. S3 can be found online at <http://dx.doi.org/10.1016/j.nicl.2014.09.012>.

5.3. Default mode network

The DMN is implicated in introspection, prospection, social cognition and memory (for a review see Buckner et al., 2008). Previous work has shown that the hippocampus is functionally coupled within the DMN (Vincent et al., 2006), and DMN resting state functional connectivity has consistently shown association with memory encoding and recall (Sestieri et al., 2011). Changes to DMN functional connectivity have been observed in amnesic patients (Hayes et al., 2012) and reduced DMN connectivity has been reported in patients with memory-associated conditions such as Alzheimer's disease (Greicius et al., 2004). A prior study on a case of abulia and amnesia similarly found decreased ipsilateral default network connectivity (Jones, 2011). Interestingly, cases of left anterior thalamic lesions causing abulia appear to consistently show comorbid memory deficit (Nishio et al., 2011). Our interpretation is that disruption of DMN functional connectivity is related to the patient's anterograde amnesia. The patient's DMN AFC was lateralized to the left hemisphere. Correspondingly, CS02 exhibits a verbal memory deficit, but not a visuospatial memory deficit (Table 1) (Kelley et al., 1998).

5.4. Limitations and conclusions

This paper demonstrates the use of fMRI in an individual. Challenges to such an approach arise from normal individual variability in brain function and brain anatomy. But recent work has shown that reliable identification of resting state network topography within individuals is possible (Hacker et al., 2013; Mennes, 2010). To the extent that normality can be defined in resting state network terms, fMRI can potentially offer a non-invasive tool for identifying disruption to function and network structure. Notwithstanding these advantages, a single case is insufficient to demonstrate a link between network dysfunction and clinical deficit.

Our approach was inspired by Stufflebeam et al. (2011), who identified epileptogenic foci in individuals by comparing each voxel's local

and global connectedness to that of controls. Although conceptually similar, our approach differs in that the spatial pattern of functional connectivity of a given region (functional connectivity 'fingerprint') is compared to controls. This strategy allows for the possibility that a region's functional connectivity fingerprint may be altered despite no change in sum connectedness. Further comparisons are needed to determine the extent to which 'aberrant' regions identified by these approaches differ.

The patient presented herein had multiple lesions and structural changes. Structural alterations make registration challenging. However, in our experience, adequate atlas transformation (misregistration < 2 mm) is possible even in cases with large lesions provided that the lesion is segmented and masked out of the registration computations (He, 2007). AFC+ regions (Fig. S2) had normal FDG PET scores, suggesting that these regions were in gray matter, and therefore, not identified as abnormal owing to misregistration.

Our patient's total AFC score fell within the tail of the control distribution (Fig. S1B). However, we have not here demonstrated that this measure can reliably distinguish patients from controls. We attribute this limitation to the small sample size, limited signal to noise ratio of functional connectivity data, and natural variability within the population (Mueller, 2013). A much larger subject sample would be needed to determine if the AFC approach can be used to differentiate affected individuals from the normal population. Future technical improvements in resting state fMRI (Uğurbil, 2013) most likely will contribute to making the AFC approach more robust.

Nevertheless, our AFC technique reproducibly localized aberrant functional connectivity within an individual (Fig. 4). We believe that AFC has illuminated the pathophysiology of abulia in a patient without ACC structural damage. Moreover, our results illustrate the utility of functional imaging as a means of improving the understanding of neurologic deficits.

Acknowledgements

The authors disclose receipt of the following financial support for the research and/or authorship of this article: this study was supported by the National Institute of Health National Research Science award 5T32GM007200-39, and National Institute of Mental Health 5R01HD061117-07 and the National Institute of Health Medical Scientist training award 5T32GM007200-40. Additional thanks to Lenny Ramsey, Jonathan Power, Gagan Wig, and Tim Laumann for guidance and code and Jennifer Rengachary for technical assistance (all in Washington University Department of Neurology).

Appendix A. Supplementary data

Supplementary data to this article can be found online at <http://dx.doi.org/10.1016/j.nicl.2014.09.012>.

References

- Barris, R.W., Schuman, H.R., 1953. Bilateral anterior cingulate gyrus lesions. Syndrome of the anterior cingulate gyri. *Neurology* 3, 44–52. <http://dx.doi.org/10.1212/WNL.3.1.4413013498>.
- Buckner, R.L., Andrews-Hanna, J.R., Schacter, D.L., 2008. The brain's default network: anatomy, function, and relevance to disease. *Annals of the New York Academy of Sciences* 1124, 1–38. <http://dx.doi.org/10.1196/annals.1440.01118400922>.
- Bush, G., Luu, P., Posner, M.I., 2000. Cognitive and emotional influences in anterior cingulate cortex. *Trends in Cognitive Sciences* 4, 215–222. [http://dx.doi.org/10.1016/S1364-6613\(00\)01483-210827444](http://dx.doi.org/10.1016/S1364-6613(00)01483-210827444).
- Carter, A.R., et al., 2010. Resting interhemispheric functional magnetic resonance imaging connectivity predicts performance after stroke. *Annals of Neurology* 67, 365–375. <http://dx.doi.org/10.1002/ana.2190520373348>.
- Carter, C.S., Botvinick, M.M., Cohen, J.D., 1999. The contribution of the anterior cingulate cortex to executive processes in cognition. *Reviews in the Neurosciences* 10, 49–5710356991.
- Cohen, R.A., et al., 1999. Alteration of intention and self-initiated action associated with bilateral anterior cingulotomy. *Journal of Neuropsychiatry and Clinical Neurosciences* 11, 444–45310570756.

- Corbetta, M., Patel, G., Shulman, G.L., 2008. The reorienting system of the human brain: from environment to theory of mind. *Neuron* 58, 306–324. <http://dx.doi.org/10.1016/j.neuron.2008.04.01718466742>.
- Dosenbach, N.U.F., et al., 2007. Distinct brain networks for adaptive and stable task control in humans. *Proceedings of the National Academy of Sciences of the United States of America* 104, 11073–11078. <http://dx.doi.org/10.1073/pnas.070432010417576922>.
- Ghoshal, S., Gokhale, S., Rebovich, G., Caplan, L.R., 2011. The neurology of decreased activity: abulia. *Reviews in Neurological Diseases* 8, e55–e6722249571.
- Greicius, M.D., Srivastava, G., Reiss, A.L., Menon, V., 2004. Default-mode network activity distinguishes Alzheimer's disease from healthy aging: evidence from functional MRI. *Proceedings of the National Academy of Sciences of the United States of America* 101, 4637–4642. <http://dx.doi.org/10.1073/pnas.030862710115070770>.
- Hacker, C.D., Laumann, T.O., Szrama, N.P., Baldassarre, A., Snyder, A.Z., 2013. Resting state network estimation in individual subjects. *Neuroimage* 82 (82), 616–633. <http://dx.doi.org/10.1016/j.neuroimage.2013.05.10823735260>.
- Hayes, S.M., Salat, D.H., Verfaellie, M., Default Network Connectivity in Medial Temporal Lobe Amnesia, 2012. Default network connectivity in medial temporal lobe amnesia. *Journal of Neuroscience: the Official Journal of the Society for Neuroscience* 32, 14622–14629a. <http://dx.doi.org/10.1523/JNEUROSCI.0700-12.201223077048>.
- He, B.J., et al., 2007. Breakdown of functional connectivity in frontoparietal networks underlies behavioral deficits in spatial neglect. *Neuron* 53, 905–918. <http://dx.doi.org/10.1016/j.neuron.2007.02.01317359924>.
- Jahanshahi, M., 1998. Willed action and its impairments. *Cognitive Neuropsychology* 15, 483–533. <http://dx.doi.org/10.1080/02643299838100522448836>.
- Jones, D.T., 2011. Default mode network disruption secondary to a lesion in the anterior thalamus. *Archives of Neurology* 68, 242–247. <http://dx.doi.org/10.1001/archneurol.2010.25920937938>.
- Jorge, R.E., Starkstein, S.E., Robinson, R.G., 2010. Apathy following stroke. *Canadian Journal of Psychiatry. Revue Canadienne de Psychiatrie* 55, 350–35420540829.
- Kelley, W.M., et al., 1998. Hemispheric specialization in human dorsal frontal cortex and medial temporal lobe for verbal and nonverbal memory encoding. *Neuron* 20, 927–936. [http://dx.doi.org/10.1016/S0896-6273\(00\)80474-29620697](http://dx.doi.org/10.1016/S0896-6273(00)80474-29620697).
- Luu, P., Tucker, D.M., Derryberry, D., Reed, M., Poulsen, C., 2003. Electrophysiological responses to errors and feedback in the process of action regulation. *Psychological Science* 14, 47–53. <http://dx.doi.org/10.1111/1467-9280.0141712564753>.
- Mega, M.S., Cohenour, R.C., 1997. Akinetic mutism: disconnection of frontal-subcortical circuits. *Neuropsychiatry, Neuropsychology, and Behavioral Neurology* 10, 254–2599359123.
- Mega, M.S., Cummings, J.L., 1994. Frontal-subcortical circuits and neuropsychiatric disorders. *Journal of Neuropsychiatry and Clinical Neurosciences* 6, 358–3707841807.
- Mennes, M., et al., 2010. Inter-individual differences in resting-state functional connectivity predict task-induced BOLD activity. *Neuroimage* 50, 1690–1701. <http://dx.doi.org/10.1016/j.neuroimage.2010.01.00220079856>.
- Mueller, S., et al., 2013. Individual variability in functional connectivity architecture of the human brain. *Neuron* 77, 586–595. <http://dx.doi.org/10.1016/j.neuron.2012.12.02823395382>.
- Nishio, Y., Hashimoto, M., Ishii, K., Mori, E., 2011. Neuroanatomy of a neurobehavioral disturbance in the left anterior thalamic infarction. *Journal of Neurology, Neurosurgery, and Psychiatry* 82, 1195–1200. <http://dx.doi.org/10.1136/jnnp.2010.23646321515557>.
- Ojemann, J.G., et al., 1997. Anatomic localization and quantitative analysis of gradient refocused Echo-planar fMRI susceptibility artifacts. *Neuroimage* 6, 156–167. <http://dx.doi.org/10.1006/nimg.1997.02899344820>.
- Onoda, K., Ishihara, M., Yamaguchi, S., 2012. Decreased functional connectivity by aging is associated with cognitive decline. *Journal of Cognitive Neuroscience* 24, 2186–2198. http://dx.doi.org/10.1162/jocn_a_0026922784277.
- Papez, J.W., 1937. A proposed mechanism of emotion. *Archives of Neurology and Psychiatry* 38, 725–743. <http://dx.doi.org/10.1001/archneurpsyc.1937.02260220069003>.
- Parvizi, J., Rangarajan, V., Shirer, W.R., Desai, N., Greicius, M.D., 2013. The will to persevere induced by electrical stimulation of the human cingulate gyrus. *Neuron* 80, 1359–1367. <http://dx.doi.org/10.1016/j.neuron.2013.10.05724316296>.
- Power, J.D., et al., 2014. Methods to detect, characterize, and remove motion artifact in resting state fMRI. *Neuroimage* 84, 320–341. <http://dx.doi.org/10.1016/j.neuroimage.2013.08.04823994314>.
- Seeley, W.W., et al., 2007. Dissociable intrinsic connectivity networks for salience processing and executive control. *Journal of Neuroscience: the Official Journal of the Society for Neuroscience* 27, 2349–2356. <http://dx.doi.org/10.1523/JNEUROSCI.5587-06.200717329432>.
- Sestieri, C., Corbetta, M., Romani, G.L., Shulman, G.L., 2011. Episodic memory retrieval, parietal cortex, and the default mode network: functional and topographic analyses. *Journal of Neuroscience: the Official Journal of the Society for Neuroscience* 31, 4407–4420. <http://dx.doi.org/10.1523/JNEUROSCI.3335-10.201121430142>.
- Stufflebeam, S.M., et al., 2011. Localization of focal epileptic discharges using functional connectivity magnetic resonance imaging. *Journal of Neurosurgery* 114, 1693–1697. <http://dx.doi.org/10.3171/2011.1.JNS1048221351832>.
- Swanson, L.W., 2000. Cerebral hemisphere regulation of motivated behavior. *Brain Research* 886, 113–164. [http://dx.doi.org/10.1016/S0006-8993\(00\)02905-X1119693](http://dx.doi.org/10.1016/S0006-8993(00)02905-X1119693).
- Uğurbil, K., et al., 2013. Pushing spatial and temporal resolution for functional and diffusion MRI in the Human Connectome Project. *Neuroimage* 80, 80–104. <http://dx.doi.org/10.1016/j.neuroimage.2013.05.01223702417>.
- Vaidya, C.J., Gordon, E.M., 2013. Phenotypic variability in resting-state functional connectivity: current status. *Brain Connectivity* 3, 99–120. <http://dx.doi.org/10.1089/brain.2012.011023294010>.
- Van Meer, M.P., et al., 2010. Recovery of sensorimotor function after experimental stroke correlates with restoration of resting-state interhemispheric functional connectivity. *Journal of Neuroscience: the Official Journal of the Society for Neuroscience* 30, 3964–3972. <http://dx.doi.org/10.1523/JNEUROSCI.5709-09.201020237267>.
- Vijayaraghavan, L., Krishnamoorthy, E.S., Brown, R.G., Trimble, M.R., 2002. Abulia: a Delphi survey of British neurologists and psychiatrists. *Movement Disorders: Official Journal of the Movement Disorder Society* 17, 1052–1057. <http://dx.doi.org/10.1002/mds.1019412360558>.
- Vincent, J.L., et al., 2006. Coherent spontaneous activity identifies a hippocampal–parietal memory network. *Journal of Neurophysiology* 96, 3517–3531. <http://dx.doi.org/10.1152/jn.00048.200616899645>.
- Vincent, J.L., Kahn, I., Snyder, A.Z., Raichle, M.E., Buckner, R.L., 2008. Evidence for a frontoparietal control system revealed by intrinsic functional connectivity. *Journal of Neurophysiology* 100, 3328–3342. <http://dx.doi.org/10.1152/jn.90355.200818799601>.
- Yeo, B.T.T., et al., 2011. The organization of the human cerebral cortex estimated by intrinsic functional connectivity. *Journal of Neurophysiology* 106, 1125–1165. <http://dx.doi.org/10.1152/jn.00338.201121653723>.