

## Washington University School of Medicine Digital Commons@Becker

---

### Open Access Publications

---

2014

# Photo quiz: A 58-year-old female with altered mental status

Morgan A. Pence

*Washington University School of Medicine in St. Louis*

Carey-Ann D. Burnham

*Washington University School of Medicine in St. Louis*

Follow this and additional works at: [http://digitalcommons.wustl.edu/open\\_access\\_pubs](http://digitalcommons.wustl.edu/open_access_pubs)

---

### Recommended Citation

Pence, Morgan A. and Burnham, Carey-Ann D., "Photo quiz: A 58-year-old female with altered mental status." *Journal of Clinical Microbiology*.52,11. 3835. (2014).  
[http://digitalcommons.wustl.edu/open\\_access\\_pubs/3491](http://digitalcommons.wustl.edu/open_access_pubs/3491)

This Open Access Publication is brought to you for free and open access by Digital Commons@Becker. It has been accepted for inclusion in Open Access Publications by an authorized administrator of Digital Commons@Becker. For more information, please contact [engeszer@wustl.edu](mailto:engeszer@wustl.edu).

## Photo Quiz: A 58-Year-Old Female with Altered Mental Status

Morgan A. Pence and Carey-Ann D. Burnham  
*J. Clin. Microbiol.* 2014, 52(11):3835. DOI:  
10.1128/JCM.00853-13.

---

Updated information and services can be found at:  
<http://jcm.asm.org/content/52/11/3835>

---

### CONTENT ALERTS

*These include:*

Receive: RSS Feeds, eTOCs, free email alerts (when new  
articles cite this article), [more»](#)

---

---

Information about commercial reprint orders: <http://journals.asm.org/site/misc/reprints.xhtml>  
To subscribe to to another ASM Journal go to: <http://journals.asm.org/site/subscriptions/>

---

## Photo Quiz

(For answer and discussion, see page 4121 in this issue [[doi:10.1128/JCM.00854-13](https://doi.org/10.1128/JCM.00854-13)].)

### A 58-Year-Old Female with Altered Mental Status

Morgan A. Pence, Carey-Ann D. Burnham

Department of Pathology and Immunology, Division of Laboratory and Genomic Medicine, Washington University School of Medicine, St. Louis, Missouri, USA

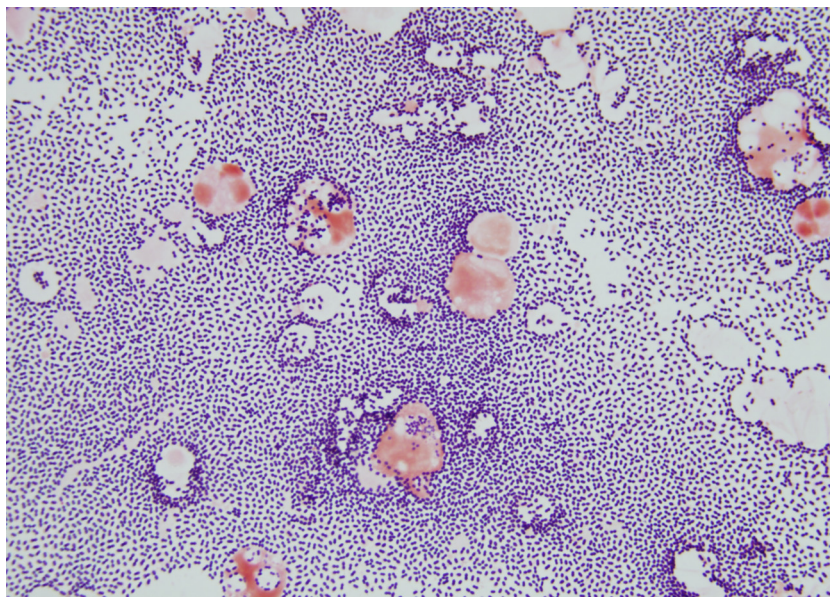

FIG 1 Cytospin Gram stain of cerebral spinal fluid (original magnification,  $\times 1,000$ ).

A 58-year-old woman with a history of hypertension and anemia presented to the emergency department with a 7-month history of progressive exhaustion, shortness of breath, palpitations, and dizziness, in addition to a 20-pound weight loss. She was diagnosed with Waldenström's macroglobulinemia and placed on dexamethasone. The patient was scheduled for chemotherapy and subsequently discharged a few days later. Three weeks after her initial presentation, she presented to the emergency department with altered mental status. Her husband reported that she had complained of a headache, nausea, and vomiting the day prior to presentation. A lumbar puncture was performed, and her cerebrospinal fluid (CSF) had an opening pressure of 38 cm H<sub>2</sub>O (normal range, 8 to 21 cm H<sub>2</sub>O); the patient was empirically started on vancomycin, ceftriaxone, acyclovir, and dexamethasone. Her CSF showed a total cell count of 422 cells/ $\mu$ l, with 169

nucleated cells/ $\mu$ l and a differential of 42% neutrophils, 6% lymphocytes, and 52% monocytes. CSF glucose and protein levels were <20 mg/dl (serum glucose level, 225 mg/dl) and 659 mg/dl, respectively. The CSF specimen was submitted to the microbiology laboratory for culture; the cytospin Gram stain of the specimen is shown in Fig. 1. Two sets of concomitant blood cultures were submitted, and the same pathogen was isolated from both cultures.

Editor: P. Bourbeau

Address correspondence to Carey-Ann D. Burnham, [cburnham@path.wustl.edu](mailto:cburnham@path.wustl.edu).

Copyright © 2014, American Society for Microbiology. All Rights Reserved.

[doi:10.1128/JCM.00853-13](https://doi.org/10.1128/JCM.00853-13)