Washington University School of Medicine Digital Commons@Becker

Open Access Publications

2007

Bilateral pneumothorax after extraperitoneal laparoscopic radical prostatectomy

Sam B. Bhayani Washington University School of Medicine in St. Louis

Lori E. Steinnerd Washington University School of Medicine in St. Louis

Follow this and additional works at: http://digitalcommons.wustl.edu/open access pubs

Recommended Citation

Bhayani, Sam B. and Steinnerd, Lori E., ,"Bilateral pneumothorax after extraperitoneal laparoscopic radical prostatectomy." Journal of Laparoendoscopic & Advanced Surgical Techniques.17,5. 653-654. (2007). http://digitalcommons.wustl.edu/open_access_pubs/3105

This Open Access Publication is brought to you for free and open access by Digital Commons@Becker. It has been accepted for inclusion in Open Access Publications by an authorized administrator of Digital Commons@Becker. For more information, please contact engeszer@wustl.edu.

Volume 17, Number 5, 2007 © Mary Ann Liebert, Inc. DOI: 10.1089/lap.2006.0196

Case Report

Bilateral Pneumothorax After Extraperitoneal Laparoscopic Radical Prostatectomy

SAM B. BHAYANI, MD, and LORI E. STEINNERD, RN

ABSTRACT

A known complication of laparoscopic surgery is pneumothorax. Most reported pneumothoraces occur during laparoscopic transperitoneal abdominal surgery. Clinically significant pneumothorax from pelvic extraperitoneal surgery has not been reported. In this paper, we describe symptomatic bilateral pneumothorax following a totally extraperitoneal radical prostatectomy. The management of the complication is also discussed.

INTRODUCTION

Laparoscopic and robotic prostatectomy has become an alternative to the traditional open radical prostatectomy approach. These surgeries may be performed by an extraperitoneal laparoscopic approach, thus possibly avoiding the complications of the pneumoperitoneum. Although pneumothorax has been widely reported with transperitoneal laparoscopy, symptomatic pneumothorax has not been reported from the extraperitoneal pelvic laparoscopy procedure. In this paper, we report a case of symptomatic bilateral symptomatic pneumothorax associated with totally extraperitoneal pelvic laparoscopic surgery.

CASE HISTORY

A 52-year-old male, ASA 2, 177.8 cm in height and weighing 121.56 kg, and with cancer of the prostate, underwent a laparoscopic radical prostatectomy and bilat-

eral lymphadenectomy. A purely extraperitoneal approach was used and the case was uncomplicated, with an estimated blood loss of 150 cc. Insufflation pressure was 15 mm Hg throughout the case and the procedure time was 176 minutes. In the Recovery Room, it was noted that the patient had low oxygen saturation levels. An arterial blood gas was obtained, which revealed a ph of 7.28, a pO₂ of 61, and a pCO₂ of 59. A chest X-ray was performed in the Recovery Room, which showed bilateral apical pneumothoraces. A chest computed tomography was performed to rule out aspiration or pulmonary embolism, and it, too, revealed bilateral pneumothoraces with pneumomediastinum (Fig. 1). The patient required 100% oxygen by face mask to maintain saturations above 92%. Consideration was given to a bilateral tube thoracostomy; however, over the next 1-2 hours, oxygen requirements gradually decreased. Followup chest radiography revealed an improvement and resolution of pneumothoraces over the next 2 days. The final pathology was organ-confined prostate cancer, stage pT2cN0M0, with margins negative.

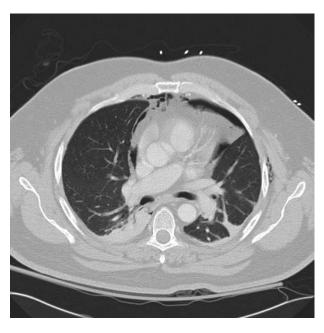

FIG. 1. A computed tomography scan of a patient with bilateral pneumothoraces.

DISCUSSION

Pneumothorax is an uncommon complication of the laparoscopic surgery procedure.

Pathophysiologically, most reported cases are from transperitoneal laparoscopic surgery, in which congenital pleuroperitoneal pathways are the likely culprit.⁵ Upper retroperitoneal laparoscopic surgery may be associated with diaphragmatic trauma and, consequently, pneumothorax. The pathophysiology of pneumothorax associated with pelvic extraperitoneal surgery has not been well defined, but may be from dissection through musculofascial planes into the mediastinum, and then the subsequent rupture into the pleural cavities.⁶ Conservative management was adequate in this case, but tube thoracostomy should nonetheless be entertained in any case. This case illustrated a critical point with regard to laparoscopic surgery of the pelvis versus open surgery of the pelvis. The initial clinical suspicion was for a pulmonary embolism, which is a somewhat common complication of open pelvic cancer surgery. Nevertheless, a

radiographic evaluation proved that the complication was related to the laparoscopic approach. It is likely that carbon dioxide tracked through muscle or fascial plances, perhaps along the great vessels or retroperitoneum, into the mediastinum and then into the pleural spaces. None of the chest radiographs revealed air in the peritoneal cavity; hence, the complication was exclusively an extraperitoneal process.

CONCLUSIONS

Consideration of pneumothorax should be given in all cases of respiratory distress following laparoscopic surgery, including the extraperitoneal pelvic space.

REFERENCES

- Menon M, Shrivastava A, Tewan A. Laparoscopic radical prostatectomy: Conventional and robotic. Urology 2005;66: 101–104.
- Kaul S, Menon M. Robotic radical prostatectomy: Evolution from conventional to VIP. World J Urol 2006;24:152–160.
- Ludemann R, Krysztopik R, Jamieson GG, Watson DI. Pneumothorax during laparoscopy. Surg Endosc 2003;17: 1985–1989.
- Abreu SC, Sharp DS, Ramani AP, et al. Thoracic complications during urological laparoscopy. J Urol 2004;171: 1451–1455.
- Wolf JS, Stroller ML. The physiology of laparoscopy: Basic principles, complications, and other considerations. J Urol 1994;152:294–302.
- Venkatesh R, Kibel AS, Lee D, Rehman J, Landman J. Rapid resolution of carbon dioxide pneumothorax (capnothorax) resulting from diaphragmatic injury during laparoscopic nephrectomy. J Urol 2002;167:1387–1388.

Address reprint requests to:

Sam B. Bhayani, MD

Division of Urologic Surgery

Washington University School of Medicine

Box 8242

660 South Euclid Avenue

St. Louis, MO 63110

E-mail: bhayani@wustl.edu