

# A CASE OF HORNER'S SYNDROME AFTER INTERNAL JUGULAR VENOUS CATHETERIZATION IN A CHILD



Celina Oliveira <sup>(1)</sup>, Celina Gomes <sup>(1)</sup>, Filomena Farinha <sup>(2)</sup>, ,Fernanda Barros <sup>(2)</sup>,  
Anesthesiology Department – Hospital São João <sup>(2)</sup> and Hospital Braga <sup>(1)</sup>, Portugal

## INTRODUCTION

Horner's Syndrome (HS) is characterized by a tryad of miosis, ipsilateral ptosis and facial anhydrosis as a result of a lesion occurring at any given point of the oculosympathetic pathway between the hypothalamus and the eye<sup>1</sup>. Although rare, there are, however, a few reports of this syndrome occurring in the sequence of the internal jugular vein catheterization<sup>2</sup>.

We report a case of Hs postoperatively following IJV catheterization in a child.

## DESCRIPTION OF THE CASE

Boy, 4 years old, 19 kg, admitted for a cardiac septoplasty under general anesthesia due to a partial AV septal defect.

ASA 3

Monitorization: ASA *standards* + Invasive arterial blood pressure + Central venous pressure + BIS®.



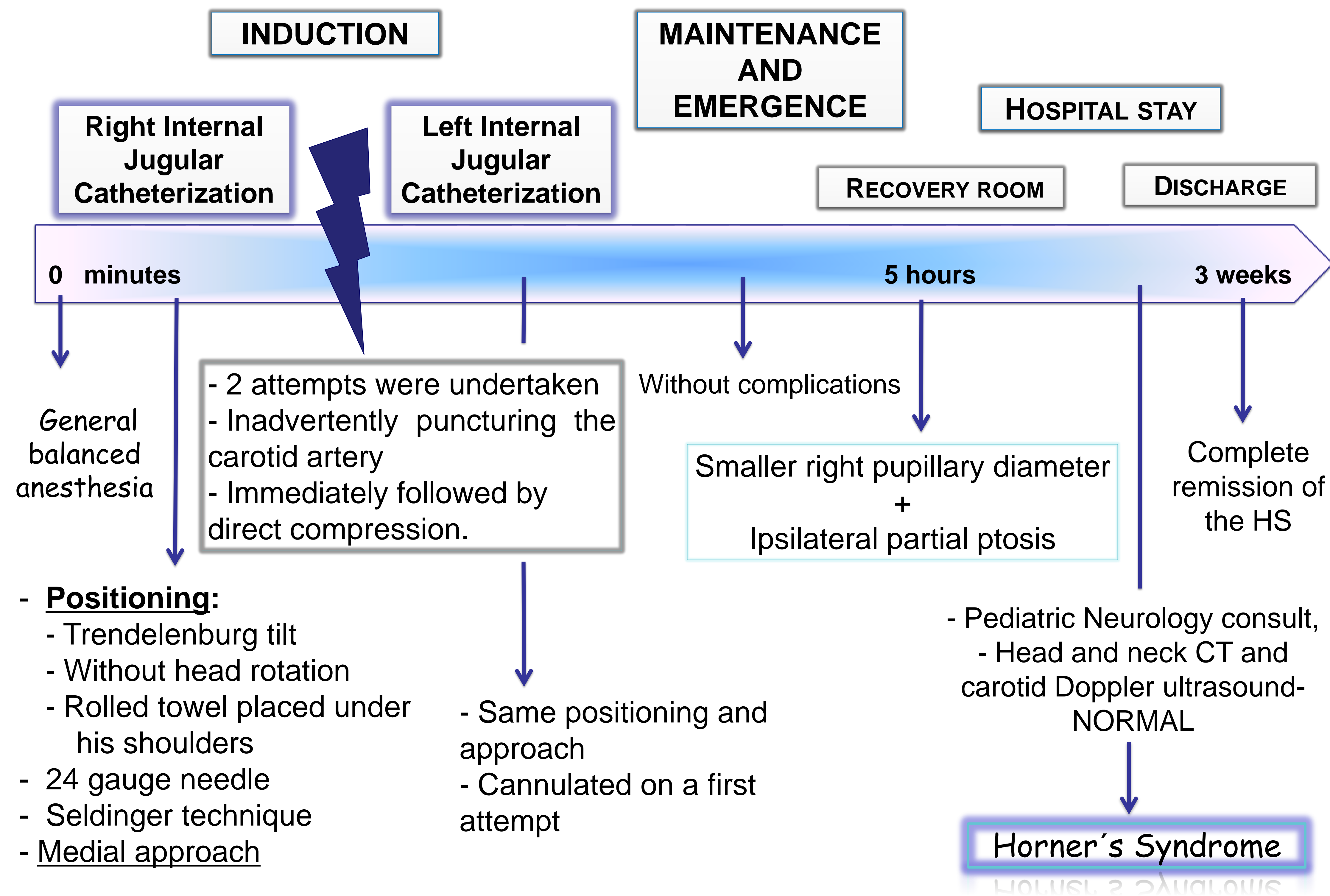

## COMMENTS AND DISCUSSION

The proximity between the cervical sympathetic pathway and the internal jugular vein may predispose it to lesions, either by direct needle trauma or owing to pressure exerted by an expanding local hematoma resultant from an inadvertent carotid artery puncture<sup>1</sup>. In what it relates to the present clinical case, the findings, particularly the sudden onset, point to the HS being a result of the ipsilateral jugular vein catheterization, underlining that an ultrasound-guided puncture was not ensued due to a momentary lack of availability<sup>2</sup>. This case report, therefore, emphasizes the importance of ultrasound monitoring and guidance of central venous cannulation.