Monaldi Archives for Chest Disease

eISSN 2532-5264 https://www.monaldi-archives.org/

Monaldi Arch Chest Dis 2024 [Online ahead of print]

To cite this Article:
Cesaro C, Masi U, Pedicelli I, et al. **Treatment of benign endobronchial tumors: when, how, and why. Insights, experiences, and interventional pulmonology strategies.** *Monaldi Arch Chest Dis* doi: 10.4081/monaldi.2024.2875

Treatment of benign endobronchial tumors: when, how, and why. Insights, experiences, and interventional pulmonology strategies

Cristiano Cesaro,[1] Umberto Masi,[2] Ilaria Pedicelli,[1] Raffaella Lucci,[3] Flavio Cesaro,[4] Dario Amore,[5] Roberta Cianci,[2] Fabio Perrotta,[2] Enzo Zamparelli,[6] Umberto Caterino[1]

[1]Unit of Bronchology, Monaldi Hospital, Azienda Ospedaliera dei Colli, Napoli; [2]Unit of Pulmonology, University of Campania "L.Vanvitelli", Monaldi Hospital, Azienda Ospedaliera dei Colli, Napoli; [3]Unit of Pathology, Monaldi Hospital, Azienda Ospedaliera dei Colli, Napoli; [4]Unit of Emergency Medicine and Surgery and First Aid, C.T.O. Hospital, Azienda Ospedaliera dei Colli, Napoli; [5]Unit of Thoracic Surgery, Monaldi Hospital, Azienda Ospedaliera dei Colli, Napoli; [6]Unit of Anesthesia and Resuscitation, Monaldi Hospital, Azienda Ospedaliera dei Colli, Napoli, Italy

Correspondence: Cristiano Cesaro, Unit of Bronchology, Monaldi Hospital, Azienda Ospedaliera dei Colli, Via Leonardo Bianchi snc, Napoli, Italy.
Tel./Fax: 00390817064141.
E-mail: cristianocesaro@gmail.com

Contributions: CC, UM, IP, RL, FC, DA, RC, FP, EZ, UC, were personally involved in the execution of the described procedures; CC, UC, FP, UM, FC, contributed to data collection and on the manuscript revision; CC, EZ, contributed to study design, interpretation and manuscript revision; CC, FC, FP, EZ, UM, DA, had full access to all the data in the work and take responsibility for data integrity, collection, accuracy and description. All the authors have read and approved the final version of the manuscript and agreed to be accountable for all aspects of the work.

Conflict of interest: all authors involved in this work declare no conflict of interest.

Ethics approval and consent to participate: no ethical committee approval was required for this study by the Department because this article does not contain any studies with human participants or animals. All procedures performed and described in this article were carried out in accordance with international guidelines and in accordance with the ethical standards of the Institutional Research Committee and the 1964 Declaration of Helsinki and its later amendment. Informed consent was obtained from the patients included in this study.

Patient consent for publication: the patients gave their written consent to use their personal data for the publication of this case report and any accompanying images.

Funding: none.

Availability of data and materials: all data underlying the findings are fully available.

Abstract

Benign endobronchial tumors are rare clinical entities characterized by considerable variability in etiology and clinical presentation. The authors report four cases of endobronchial hamartomas treated and followed up from 2018 to 2023. Three of these cases, with identical endobronchial localization in the right lower lobe, were radically treated in flexible bronchoscopy with the only use of biopsy forceps. Another case with a different localization in the left main bronchus was treated with a laser through rigid bronchoscopy. In addition, the authors outline the main interventional pulmonological strategies for the treatment of benign tumors with endobronchial growth based on the existing literature.

Key words: benign endobronchial tumors, hamartomas, bronchoscopy, interventional pulmonology.

Introduction

Benign endobronchial tumors are rare clinical entities characterized by considerable variability in aetiology and clinical presentation [1]. They are usually slow-growing and often present with symptoms of bronchial obstruction and compression of local structures, resulting in coughing, wheezing or chest discomfort [2]. Several benign lung tumors of endobronchial origin have been described in the literature, including hamartomas, lipomas, squamous papillomas, pleomorphic adenomas, papillary adenomas, haemangiomas, neurofibromas, leiomyomas and papillomatosis.

Among benign lung tumors, pulmonary hamartoma is the most common, with an incidence of 0.025% to 0.32% [3]. It can be asymptomatic in the initial pre-occlusive phase, therefore more frequently accidently discovered during CT scan [4]. When present, main respiratory and non-respiratory symptoms include fever, cough, haemoptysis, purulent sputum,

dyspnoea and chest pain. Recurrent pneumonia secondary to bronchial obstruction can occur [5,6] Computed tomography generally reveals an endobronchial lesion with or without signs of obstructive pneumonia or dowstream atelectasis [7]. On bronchoscopic examination, endobronchial hamartoma appears as a polypoid or pedunculated formation, without signs of submucosal infiltration. It can be well circumscribed, with a smooth and sallow surface. Histology usually detects the coexistence of different kinds of tissue such as connective, epithelial, bone, muscular, adipose and especially cartilaginous tissue [8]. Differential diagnosis includes other benign neoplasms, carcinoids, endobronchial involvement in non infective systemic granulomatosis (i.e. sarcodosis, vasculitis), infective granulomatosis (i.e. tuberculosis) , endobronchial metastases and non-small lung cancer [9]. Malignant degeneration of endobronchial hamartomas have been reported though unfrequent [10]. Numerous endoscopic techniques have been described for the treatment of benign endobronchial tumors, using flexible or rigid bronchoscopy: Argon plasma coagulation (APC), Nd-YAG laser therapy, cryotherapy, electrocauterization or diathermic loops.

Case Report 1

A 58-year-old former smoker was referred for a small endoluminal hypodensity at the right lower lobar bronchus detected during a follow-up high-resolution thoracic computed tomography (CT) scan for an organizing pneumonia (Figure 1A). A fiberoptic bronchoscopy was performed using a flexible videobronchoscopy system with a probe diameter of 6.3 mm and a working channel of 2.8 mm. In the border area between the intermediate bronchus and the inferior lobar bronchus of the right lung, a pedunculated encapsuled neoformation was found (Figure 1B). The implantation site was located in the basal-medial segment of the inferior lobar bronchus, without signs of submucosal infiltration. The formation was removed using a biopsy forceps introduced through the bronchoscope working channel. The excised material was reddish, lobulated, elastic cartilaginous mucosa tissue with coated and pseudostratified superficial epithelium. The procedure lasted about 20 minutes with a small amount of bleeding controlled by ice-cold saline solution. Final pathological examination reported bronchial hamartoma mesenchymal lesion with fragments of cartilaginous tissue, partly with fibroadipose stroma, partly coated with atrophic bronchial epithelium (figure 1C). Follow-up chest CT scan (figure 1D) and bronchoscopy (figure 1E) performed 3, 6, 12, 18, 24 and 36 months after removal of the lesion showed good airway patency without any bronchial obstruction and recurrence.

Case Report 2

A 40-year-old non-smoker man was admitted with new onset of hemoptysis. Nasopharyngeal swab revealed SARS-CoV2 infection. He performed contrasted CT scan showing an endobronchial polypoid lesion without iodine contrast enhancement in the distal section of the intermediate bronchus (Figure 1F). The lesion was implanted in the lower lobe bronchus and with partial obstruction of the distal canalization. The bronchoscopy was performed with a single use bronchoscope, with a probe diameter of 5.8 mm and a 2.8 mm working channel. At the border between the intermediate bronchus and the inferior lobar bronchus of the right lung, a circumscribed pedunculated neoformation characterized by a smooth, reddish, poorly vascularized surface with a hard elastic consistency was observed. No signs of submucosal infiltration were present (Figure 1G). Using a biopsy forceps the lesion was hooked and excised totally including the implantation site on the mucosa, obtaining macroscopic total removal. The procedure lasted about 15 minutes and the resulting modest bleeding was stopped mechanically with the disposable bronchoscope. The definitive histological diagnosis was bronchial hamartoma characterized by well-circumscribed, uncapsulated nodule of cartilage, respiratory epithelium and fibrous tissue (Figure 1H). Chest CT (Figure 1I) and bronchoscopy (Figure 1L) performed 3, 6, 18, 24 and 36 months after endoscopic treatment showed no recurrence.

Case Report 3

A 63-year-old former smoker man (52 pack years) was referred for a small endoluminal neoformation at the right lower lobar bronchus (Figure 2A) during a follow-up high-resolution thoracic computed tomography (CT) scan for a previous colon cancer treated with surgery and adjuvant chemotherapy. A fiberoptic bronchoscopy was performed using a flexible videobronchoscopy system with a probe diameter of 6.3 mm and a working channel of 2.8 mm. In the border area between the intermediate bronchus and the inferior lobar bronchus of the right lung, a pedunculated encapsulated neoformation with a smooth surface was found (Figure 2B). No signs of submucosal infiltration were found. The endobronchial neoformation was removed using a biopsy forceps introduced through the bronchoscope working channel. The procedure lasted about 20 minutes with a small amount of bleeding controlled by ice-cold saline solution. The definitive histological diagnosis was hamartochondroma (Figure 2C). Follow-up chest CT scan (Figure 2D) and bronchoscopy (Figure 2E) performed 3, 6, 12, 18 and 36 months after lesion removal showed good airway patency without bronchial obstruction and recurrence.

Case Report 4

A 75-year-old former smoker man (30 pack years) was admitted with new onset of pain in the shoulder and left arm to our hospital. He complained with weight loss and recurrent pneumonia in the last years. He performed high-resolution thoracic computed tomography (CT) scan showing an endobronchial polypoid lesion in the left main bronchus without signs of ilo-mediastinal involvement (Figure 2F). Videobronchoscopy revealed a voluminous multilobated neoformation, with a hard-elastic consistency, richly vascularized surface and a large implantation site on the right posterolateral wall of the left main bronchus (Figure 2G). The lesion was excised with rigid bronchoscopy using a 20 W Nd-YAG laser spots and biopsy forceps. Thermal necrosis of the large implantation site was performed with 15 and 10 W laser spots. The histological diagnosis was lipomatous hamartoma characterized by mature adipocytes in a fibrous background (Figure 2H). A CT scan follow-up (Figure 2I) and videobronchoscopy (Figure 2L) with narrow band imaging (NBI) performed at 30 days and 6, 12, 18, 24 and 36 months after treatment showed no recurrence.

Discussion

We report four cases of endobronchial hamartomas treated and followed up from 2018 to 2023. All patients underwent PET-CT scan to rule out malignancy of the treated lesions. Despite the low occurrence of benign endobronchial tumors, early diagnosis and treatment are crucial due to the potential for serious complications. *There is no standardized consensus or guidelines for the treatment of benign endobronchial tumors*. In the current literature the substrate for the management of benign endobronchial tumors is typically classified into three main groups: non-randomized experiments, observational studies including case series and retrospective studies [11]. The therapeutic managment plan generally depends on three main domains: location, extent and implantation site of the tumor. The recommended first-line approach is endoscopic treatment through rigid bronchoscopy, laser photocoagulation or mechanical resection, due to the benign nature of the tumor and the low rate of recurrence after excision [12]. Traditional surgical treatment of bronchotomy or thoracotomy is currently indicated in cases where endoscopic treatment is not feasable. Irreversible pulmonary fibrotic consequences associated with recurrent infections may also require surgical resection [13]. Bronchoscopic management plays a crucial role in removing obstruction and restoring ventilation, resulting in improved dyspnoea and other obstruction-related symptoms [14]. The endoscopic approach is less invasive with fewer complications and mortality rates, without compromising any future surgical resection in the event of recurrence. Laser treatment with rigid bronchoscopy is considered the gold standard technique. Flexible bronchoscopy with a biopsy forceps supported by Nd-YAG laser or APC

is a potential alternative to rigid bronchoscopy. The choice of endoscopic technique is based on several aspects: the extension of the implantation site, the location of the tumor in the bronchial tree, the presence of underlying vascular structures and specific aspects related to the patient, such as bleeding tendency or neck stiffness [15]. Electrocauterization by flexible bronchoscopy is a possible alternative to rigid bronchoscopy, although it may have potential complications such as profuse bleeding and perforation of the bronchial wall [16]. Cryotherapy has also been reported for the treatment of endobronchial lesions, using flexible or rigid bronchoscopy, though it is mainly used in palliative care for malignant central airway obstruction [17,18]. All these techniques can be used to treat endoluminal tumors that are confined to the subsegmental bronchi, with small implantation site and without infiltration of the submucosal layer. Tumors with a polypoid structure are easier to treat endoscopically [19]. Endobronchial tumors with a large implantation site usually require surgical resection [11].

In our experience, we have used different endoscopic approaches depending on the characteristics of the endobronchial lesions. The results obtained with the different approaches have been almost identical. In case 4 we used laser treatment through rigid bronchoscopy considering that the lesion was located in a main bronchus and its implantation site on the posterior wall was large. In the other three patients the lesion had identical endobronchial localization, the lower lobar bronchus, and small implantation site, therefore a less invasive endoscopic approach than rigid bronchoscopy was used. We removed the lesion exclusively with a biopsy forceps using two types of flexible bronchoscope, the traditional multi-use and the disposable one. It was not necessary to use the Nd-YAG laser, APC, Cryotherapy or other methods. In all cases we obtained the radical removal of the lesion without significant complications during and after the procedure and without disease recurrence to follow-up.

Conclusions

The authors strongly support that benign endobronchial tumors should be referred to centers with good expertise in order to minimize the risk of complications and maximize the outcome of treatment. Experienced radiologists are essential for accurate and systematic evaluation of the CT scan. Interventional pulmonologists and thoracic surgeons are also essential to safely perform the treatment and manage potential complications such as airway haemorrhage. Although many cases of benign endobronchial tumors treated radically by endoscopic approach are described in the literature, there are currently no randomized trials comparing the different endoscopic techniques and with surgery. Authors suggest that in selected cases and in centers with good expertise, the removal of endobronchial benign

tumors by flexible bronchoscopy is a valid, safe, less expensive and less invasive therapeutic approach compared to other endoscopic procedures. The paper's findings indicate that flexible bronchoscopy could be considered as an alternative for removing benign endobronchial tumors in cases where rigid bronchoscopy is not possible and/or available. However, rigid bronchoscopy remains the first choice for both greater safety and better operability.

References

1. Marchioni A, Casalini E, Andreani A, et al. Incidence, etiology, and clinicopathologic features of endobronchial benign lesions: a 10-year consecutive retrospective study. J Bronchology Interv Pulmonol 2018;25:118-24.
2. Insler JE, Seder CW, Furlan K, et al. Benign endobronchial tumors: a clinicopathologic review. Front Surg 2021;8:644656.
3. Lien YC, Hsu HS, Li WY, et al. Pulmonary hamartoma. J Chin Med Assoc 2004;67:21-6.
4. Minalyan A, Gopisetti N, Estepa A, et al. Endobronchial hamartoma as a rare cause of recurrent respiratory symptoms: case report and literature review. Cureus 2019;11:e5489.
5. Borro JM, Moya J, Botella JA, et al. Endobronchial hamartoma. Report of 7 cases. Scand J Thorac Cardiovasc Surg 1989;23:285-7.
6. Box K, Kerr KM, Jeffrey RR, Douglas JG. Endobronchial lipoma associated with lobar bronchiectasis. Respir Med 1991;85:71-2.
7. Altin S, Dalar L, Karasulu L, et al. Resection of giant endobronchial hamartoma by electrocautery and cryotherapy via flexible bronchoscopy. Tuberk Toraks 2007;55:390-4.
8. Ahmed S, Arshad A, Mador MJ. Endobronchial hamartoma; a rare structural cause of chronic cough. Respir Med Case Rep 2017;22:224-7.
9. Lococo F, Galeone C, Lasagni L, et al. Endobronchial hamartoma subtotally occluding the right main bronchus and mimicking bronchial carcinoid tumor. Medicine (Baltimore) 2016;95:e3369.
10. Chen SS, Zhou H, Tong B, et al. Endobronchial hamartoma mimicking malignant lung tumor contralateral endobronchial metastasis: a case report. Medicine (Baltimore) 2017;96:e9085.
11. Turan D, Akif Özgül M, Cengiz Seyhan E, et al. Endobronchial treatment of benign endobronchial neoplasms: our 10 years of experience. Turk Gogus Kalp Damar Cerrahisi Derg 2021;29:61-9.

12. Cosío BG, Villena V, Echave-Sustaeta J, et al. Endobronchial hamartoma. Chest 2002;122:202-5.
13. Na W, Shinn SH, Paik SS.Dumbbell shaped exophytic and endobronchial lipomatous hamartoma. Thorac Cardiovasc Surg 2009;57:122-4.
14. Strand J, Maktabi M. The fiberoptic bronchoscope in emergent management of acute lower airway obstruction. Int Anesthesiol Clin 2011;49:15-9.
15. Kajiwara N, Kakihana M, Usuda J, et al. Interventional management for benign airway tumors in relation to location, size, character and morphology. J Thorac Dis 2011;3:221-30.
16. Liu C, Wang JJ, Zhu YH, Chen C. Successful use of snare electrocautery via flexible fiberoptic bronchoscopy for removal of an endobronchial hamartoma causing chronic lung atelectasis and mimicking malignancy. Ther Adv Respir Dis 2017;11:435-8.
17. Ng BH, Ban Yu-Lin A, Low HJ, Faisal M. Cryodebulking of endobronchial hamartoma via fibreoptic bronchoscopy and literature review. BMJ Case Rep 2020;13:e235316.
18. Sim JK, Choi JH, Oh JY, et al. Two Cases of Diagnosis and Removal of Endobronchial Hamartoma by Cryotherapy via Flexible Bronchoscopy. Tuberc Respir Dis (Seoul) 2014;76:141-5.
19. Scarlata S, Fuso L, Lucantoni G, et al. The technique of endoscopic airway tumor treatment. J Thorac Dis 2017;9:2619-39.

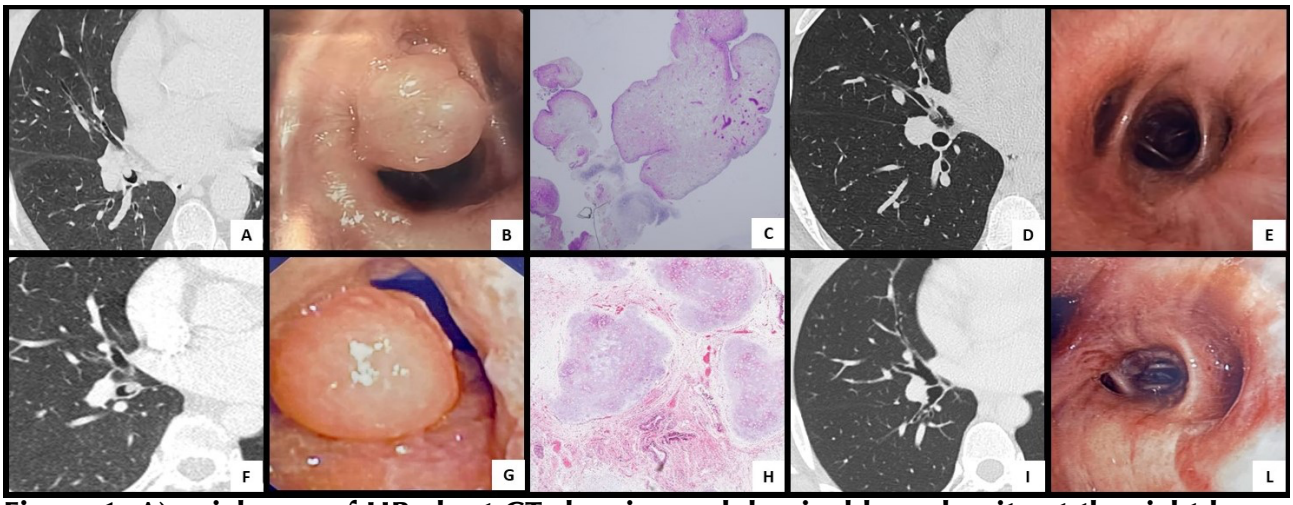

Figure 1. A) axial scan of HR chest CT showing endoluminal hypodensity at the right lower lobar bronchus; B) endoscopic image of a pedunculated encapsuled neoformation in the border area between the intermediate bronchus and the lower lobar bronchus of the right lung; C) histophatological view of bronchial hamartoma with fragments of cartilaginous tissue, partly with fibroadipose stroma, partly coated with atrophic bronchial epithelium; D) axial scan of chest CT and E) endoscopic image 3 month after bronchoscopic treatment showing normal canalization of the intermediate and the right lower bronchus; F) axial scan of HR chest CT an endobronchial polypoid lesion without iodine contrast enhancement in the distal section of the intermediate bronchus; G) endoscopic image of a circumscribed pedunculated neoformation characterized by a smooth, reddish, poorly vascularized surface in the border between the intermediate bronchus and the inferior lobar bronchus of the right lung, a circumscribed pedunculated neoformation characterized by a smooth, reddish, poorly vascularized surface; H) histophatological view of bronchial hamartoma characterized by well-circumscribed, uncapsulated nodule of cartilage, respiratory epithelium and fibrous tissue; I) axial scan of chest CT and L) bronchoscopy performed 18 months after endoscopic treatment showing normal canalization and no recurrence.

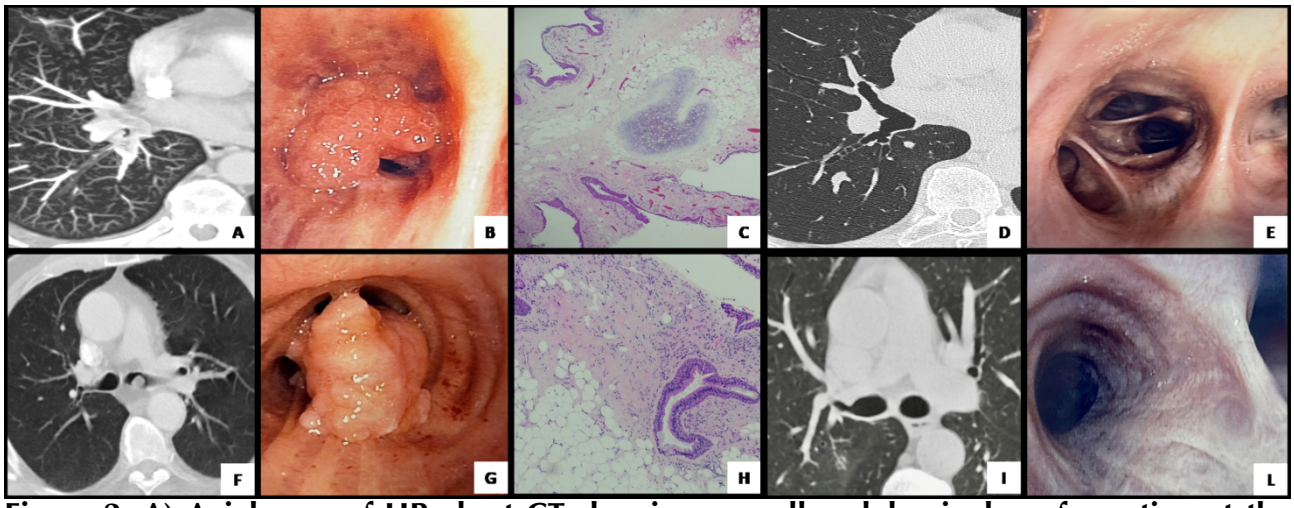

Figure 2. A) Axial scan of HR chest CT showing a small endoluminal neoformation at the right lower lobar bronchus; B) endoscopic image showing a pedunculated encapsulated neoformation with a smooth surface at the border area between the intermediate bronchus and the lower lobar bronchus of the right lung; C) histophatological view of hamartochondroma; D) follow-up chest CT scan and E) bronchoscopy performed 6 months after lesion removal showed good airway patency without bronchial obstruction and relapse; F) axialscan of HR chest CT showing an endobronchial polypoid lesion in the left main bronchus without signs of ilo-mediastinal involvement; G) endoscopic image showing a voluminous neoformation multi-lobed with a large implantation site on right posterolateral wall of the left main bronchus; H) histophatological view of a lipomatous hamartoma characterized by mature adipocytes in a fibrous background; I) axial scan of chest CT and L) bronchoscopy performed 30 days after endoscopic treatment showing normal canalization of left main bronchus.