

# Thomas Jefferson University Jefferson Digital Commons

Abington Jefferson Health Papers

Abington Jefferson Health

4-5-2024

### Swiss Cheese Heart: A Tale of Multiple Valve Perforations

Hussam Al Hennawi Jefferson Abington Hospital

Shayan I. Khan Jefferson Abington Hospital

Aamna Khan Jefferson Abington Hospital

Usama Sadiq Jefferson Abington Hospital

Sung-Hae Cho Thomas Jefferson University

Follow this and additional works at: https://jdc.jefferson.edu/abingtonfp



## Let us know how access to this document benefits you

#### **Recommended Citation**

Al Hennawi, Hussam; Khan, Shayan I.; Khan, Aamna; Sadiq, Usama; and Cho, Sung-Hae, "Swiss Cheese Heart: A Tale of Multiple Valve Perforations" (2024). *Abington Jefferson Health Papers*. Paper 96. https://jdc.jefferson.edu/abingtonfp/96

This Article is brought to you for free and open access by the Jefferson Digital Commons. The Jefferson Digital Commons is a service of Thomas Jefferson University's Center for Teaching and Learning (CTL). The Commons is a showcase for Jefferson books and journals, peer-reviewed scholarly publications, unique historical collections from the University archives, and teaching tools. The Jefferson Digital Commons allows researchers and interested readers anywhere in the world to learn about and keep up to date with Jefferson scholarship. This article has been accepted for inclusion in Abington Jefferson Health Papers by an authorized administrator of the Jefferson Digital Commons. For more information, please contact: JeffersonDigitalCommons@jefferson.edu.





# Swiss Cheese Heart: A Tale of Multiple Valve Perforations

**CASE REPORT** 



\*Author affiliations can be found in the back matter of this article



#### **ABSTRACT**

Gerbode defect, an anomalous connection between the left ventricle and right atrium, is often congenital but can be acquired or iatrogenically formed. We present an exceedingly rare case of this defect associated with multiple valve perforation in an otherwise healthy patient with bicuspid aortic valve and endocarditis.

#### CORRESPONDING AUTHOR:

Hussam Al Hennawi, MD

Jefferson Abington Hospital, Abington, Pennsylvania, US Hussamhennawi.md@gmail. com

#### **KEYWORDS:**

ventricular septal defect; intracardiac shunting; bicuspid aortic valve; infective endocarditis; Gerbode defect

#### TO CITE THIS ARTICLE:

Al Hennawi H, Khan SI, Khan A, Sadiq U, Cho S-H. Swiss Cheese Heart: A Tale of Multiple Valve Perforations. Methodist DeBakey Cardiovasc J. 2024;20(1):18-22. doi: 10.14797/mdcvj.1341

#### **CASE PRESENTATION**

A 31-year-old male with no significant medical history presented with 3 weeks of intermittent fever, fatigue, weight loss, palpitations, and dyspnea. In the emergency department, the patient appeared acutely ill, diaphoretic, and tachypneic. He had a temperature of 101.7°F, blood pressure of 135/47 mm Hg, heart rate of 129 beats per minute, respiratory rate of 36 breaths/minute, and oxygen saturation of 96% on room air. Physical examination was significant for a diastolic murmur at the left lower sternal border with a 3/6 systolic murmur at the apex and water hammer femoral pulse bilaterally.

Laboratory workup was significant for a white blood cell count of 11.4 B/L, troponin of 187 ng/L, NT pro-B natriuretic peptide of 7,800 pg/mL, and a lactate level of 4.7 mmol/L. His chest x-ray showed mild diffuse pulmonary edema

and mild cardiomegaly. Electrocardiogram showed sinus tachycardia with first-degree atrioventricular block with poor R wave progression in leads V1-V3. Transthoracic echocardiogram revealed severe aortic regurgitation (AR) with a large irregular mobile mass measuring at least 2 cm. An ejection fraction of 40% to 45% prompted concern for aortic valve (AV) vegetation and left ventricle (LV) dysfunction.

Transesophageal echocardiogram further showed bicuspid AV with large vegetation and thickened aortic root concerning for abscess, perforation of the noncoronary cusp of AV with torrential AR, perforation of the anterior leaflet, and severe regurgitation of the mitral valve. Color flow Doppler revealed a large ventriculoatrial shunt with flow originating from the LV and exiting mostly into the right atrium and partially into the right ventricle, consistent with Gerbode defect (Figure 1, Videos 1–5).

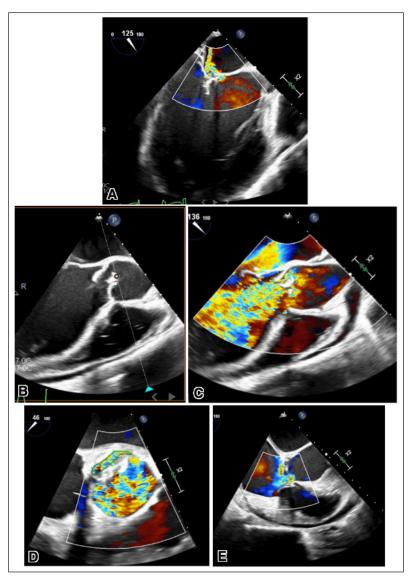

**Figure 1 (A)** Transesophageal echocardiogram images showing perforated anterior leaflet of the mitral valve. **(B)** Long- and short-axis views showing perforated aortic valve **(C, D)** with color flow Doppler. **(E)** Transesophageal echocardiography long-axis view with color flow Doppler showing ventriculoatrial shunt flow from the left ventricle into the right atrium.

The patient was treated with intravenous antibiotics and was moved to the operating room due to his LV dysfunction, magnitude of shunt, concomitant anatomic abnormalities, and hemodynamics, for which he underwent full sternotomy with AV replacement with a bioprosthetic valve and repair of the Gerbode defect with a pericardial patch. The vegetation of the mitral valve anterior leaflet was resected and the anterior leaflet patch was repaired along with the tricuspid valve.

Following the procedure, the patient developed a complete heart block with biventricular failure complicated by cardiogenic shock and polymorphic ventricular tachycardia arrest. He underwent stellate ganglion block

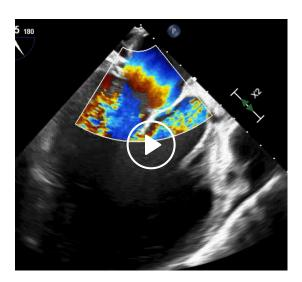

**Video 1** Two-dimensional transesophageal echocardiography long-axis view showing perforated anterior leaflet of the mitral valve; see also at https://youtu.be/pEjZ2OEgRFw.

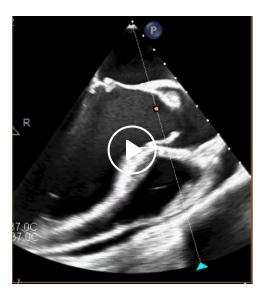

**Video 2** Two-dimensional transesophageal echocardiography long-axis view showing perforated aortic valve; see also at https://youtube.com/shorts/JyoJwJF3QJM.

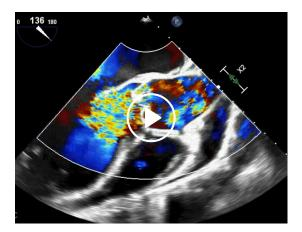

**Video 3** Two-dimensional transesophageal echocardiography long-axis view with color flow Doppler showing perforated aortic valve; see also at https://youtu.be/cYE\_BPoucqE.

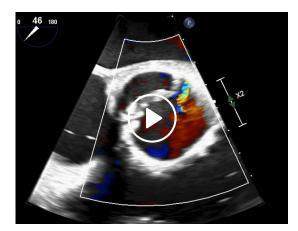

**Video 4** Two-dimensional transesophageal echocardiography short-axis view with color flow Doppler showing perforated aortic valve; see also at https://youtu.be/HrZUch23SbA.

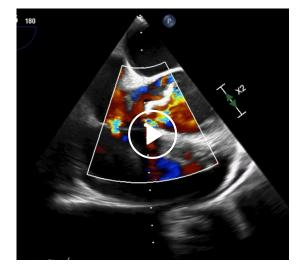

**Video 5** Two-dimensional transesophageal echocardiography long-axis view with color flow Doppler showing ventriculoatrial shunt flow from the left ventricle into the right atrium; see also at https://youtu.be/LQRjok6eTGM.

and subsequent cardiac resynchronization therapy with a defibrillator. The patient eventually improved, was started on goal-directed medical therapy, and was able to be discharged to his home.

#### **DISCUSSION**

Given the high risk of infective endocarditis (IE) in patients with a bicuspid AV (BAV), particularly when involving IE from the viridans group streptococci that are odontologic in origin, antibiotic prophylaxis to prevent IE should be reconsidered in these patients. The American Heart Association (in 2007 and 2021) and the European Society of Cardiology (in 2009) recommend antibiotic prophylaxis for IE in high-risk patients only and do not recommend antibiotic prophylaxis for IE in BAV patients (who are considered intermediate-risk).<sup>1-3</sup>

However, multiple studies now suggest that patients with BAV have clinical risk/profiles that are similar to patients who are at high risk for IE. Hence, antibiotic prophylaxis should be revisited in these patients.<sup>4,5</sup>

#### **COMPETING INTERESTS**

The authors have no competing interests to declare.

#### **AUTHOR AFFILIATIONS**

Hussam Al Hennawi, MD orcid.org/0000-0002-1968-4962

Jefferson Abington Hospital, Abington, Pennsylvania, US

Shayan Iqbal Khan, MD orcid.org/0000-0003-2338-4759

Jefferson Abington Hospital, Abington, Pennsylvania, US

Aamna Khan, MD orcid.org/0000-0001-9428-0506

Jefferson Abington Hospital, Abington, Pennsylvania, US

Usama Sadiq, MD orcid.org/0000-0002-5174-0477

Thomas Jefferson University Hospital, Philadelphia, Pennsylvania, US

Sung-Hae Cho, MD orcid.org/0000-0003-4816-5966

Thomas Jefferson University Hospital, Philadelphia, Pennsylvania, US

#### **REFERENCES**

 Wilson W, Taubert KA, Gewitz M, et al.; American Heart Association Rheumatic Fever, Endocarditis, and Kawasaki Disease Committee; American Heart Association Council on Cardiovascular Disease in the Young; American Heart Association Council on Clinical Cardiology; American Heart Association Council on Cardiovascular Surgery and Anesthesia; Quality of Care and Outcomes Research Interdisciplinary Working Group. Prevention of infective endocarditis: guidelines from the American Heart Association: a guideline from the American Heart Association Rheumatic Fever, Endocarditis, and Kawasaki Disease Committee, Council on Cardiovascular Disease in the Young, and the Council on Clinical Cardiology, Council on Cardiovascular Surgery and Anesthesia, and the Quality of Care and Outcomes Research Interdisciplinary Working Group. Circulation. 2007 Oct 9;116(15):1736-54. doi: 10.1161/CIRCULATIONAHA.106.183095

- 2. Wilson WR, Gewitz M, Lockhart PB, et al.; American Heart Association Young Hearts Rheumatic Fever, Endocarditis and Kawasaki Disease Committee of the Council on Lifelong Congenital Heart Disease and Heart Health in the Young; Council on Cardiovascular and Stroke Nursing; and the Council on Quality of Care and Outcomes Research. Prevention of Viridans Group Streptococcal Infective Endocarditis: A Scientific Statement From the American Heart Association.

  Circulation. 2021 May 18;143(20):e963-e978. doi: 10.1161/CIR.000000000000000969
- Habib G, Hoen B, Tornos P, et al.; ESC Committee for Practice Guidelines. Guidelines on the prevention, diagnosis, and treatment of infective endocarditis (new version 2009): the Task Force on the Prevention, Diagnosis, and Treatment of Infective Endocarditis of the European Society of Cardiology (ESC). Endorsed by the European Society of Clinical Microbiology and Infectious Diseases (ESCMID) and the International Society of Chemotherapy (ISC) for Infection and Cancer. Eur Heart J. 2009 Oct;30(19):2369-413. doi: 10.1093/eurheartj/ehp285
- Zegri-Reiriz I, de Alarcón A, Muñoz P, et al.; Spanish Collaboration on Endocarditis—Grupo de Apoyo al Manejo de la Endocarditis infecciosa en España (GAMES). Infective Endocarditis in Patients With Bicuspid Aortic Valve or Mitral Valve Prolapse. J Am Coll Cardiol. 2018 Jun 19;71(24):2731-2740. doi: 10.1016/j.jacc.2018.03.534
- Pereira SC, Abrantes AL, António PS, et al. Infective endocarditis risk in patients with bicuspid aortic valve: Systematic review and meta-analysis. Int J Cardiol Heart Vasc. 2023 Jul 28;47:101249. doi: 10.1016/j. ijcha.2023.101249

#### TO CITE THIS ARTICLE:

Al Hennawi H, Khan SI, Khan A, Sadiq U, Cho S-H. Swiss Cheese Heart: A Tale of Multiple Valve Perforations. Methodist DeBakey Cardiovasc J. 2024;20(1):18-22. doi: 10.14797/mdcvj.1341

Submitted: 11 January 2024 Accepted: 12 February 2024 Published: 05 April 2024

#### **COPYRIGHT:**

© 2024 The Author(s). This is an open-access article distributed under the terms of the Attribution-NonCommercial 4.0 International (CC BY-NC 4.0), which permits unrestricted use, distribution, and reproduction in any noncommercial medium, provided the original author and source are credited. See https://creativecommons.org/licenses/by-nc/4.0/.

Methodist DeBakey Cardiovascular Journal is a peer-reviewed open access journal published by Houston Methodist DeBakey Heart & Vascular Center.

