



Current status of yttrium-90 microspheres radioembolization in primary and metastatic liver cancer

Yasaman Anbari^{a,*}, Floortje E. Veerman^a, Grace Keane^a, Arthur J.A.T. Braat^a, Maarten L.J. Smits^a, Rutger C.G. Bruijnen^a, Wenle Tan^b, Ye Li^b, Feng Duan^b, Marnix G.E.H. Lam^a

^a University Medical Center Utrecht, Utrecht, the Netherlands

^b Interventional Radiology Department, Chinese PLA General Hospital, Beijing, China

ARTICLE INFO

Keywords:

Yttrium-90 microspheres
Primary liver cancer
Metastatic liver cancer
Selective internal radiation therapy
Trans-arterial radioembolization

ABSTRACT

Liver malignancy, including primary liver cancer and metastatic liver cancer, has become one of the most common causes of cancer-related death worldwide due to the high malignant degree and limited systematic treatment strategy. Radioembolization with yttrium-90 (⁹⁰Y)-loaded microspheres is a relatively novel technology that has made significant progress in the local treatment of liver malignancy. The different steps in the extensive work-up of radioembolization for patients with an indication for treatment with ⁹⁰Y microspheres, from patient selection to follow up, both technically and clinically, are discussed in this paper. It describes the application and development of ⁹⁰Y microspheres in the treatment of liver cancer.

1. Introduction

Radioembolization, also known as selective internal radiation therapy (SIRT) or *trans*-arterial radioembolization (TARE), is a locoregional intervention for primary and metastatic liver malignancy. Radioactive microspheres are administered through a microcatheter placed in the hepatic arterial vasculature. Currently, two ⁹⁰Y microspheres are available, produced with different carrier materials. The options are ⁹⁰Y on the surface of a resin microsphere (SIR-Spheres, Sirtex Medical) or incorporated in a glass microsphere (TheraSphere, Boston Scientific) (Table 1).

Administration of either glass or resin microspheres is based on the principle that liver lesions are almost exclusively supplied by the arterial vasculature, while normal liver parenchyma is mainly supplied by the portal vein. After intra-arterial administration, ⁹⁰Y microspheres lodge in the peripheral blood vessels of the tumor and accumulate in the microvasculature of the tumor. This results in the emission of high-energy beta-radiation in the liver lesions, inducing cell death, while relatively sparing the healthy liver parenchyma. Since the average tissue penetration of ⁹⁰Y in the liver is only 2.5 mm (maximum 11 mm), ⁹⁰Y causes little damage to normal tissue. Different from the traditional transcatheter arterial

chemoembolization (TACE), ⁹⁰Y radioembolization mainly depends on the radiation effect of ⁹⁰Y microspheres, rather than relying on the hypoxia caused by embolism.¹

2. Patient selection

According to the most recent guidelines for radioembolization of the European Association of Nuclear Medicine (EANM), radioembolization is indicated for unresectable liver tumors, both primary tumors and metastases.² Contraindications can be classified into absolute and relative contraindications. Absolute contraindications include life expectancy of less than three months, clinical liver failure, and pregnancy.

Relative contraindications include a Child-Pugh score higher than B7, extensive intrahepatic tumor burden (depending on the tumor type, a cut-off of 50–70% is often reported), extrahepatic tumor burden (depending on tumor type, more (in case prognosis depends on liver disease, e.g., more indolent neuroendocrine tumors) or less (e.g., more aggressive intrahepatic cholangiocarcinoma (ICC)) extrahepatic disease is acceptable), main portal vein tumor thrombosis (PVT), poor targeting of portal vein tumor thrombosis in the main trunk, contraindications to hepatic artery catheterization (unmanageable coagulation disturbance, renal failure, allergy to contrast media and vascular abnormalities) and

* Corresponding author. University Medical Center Utrecht Heidelberglaan 100, 3584 CX, Utrecht, the Netherlands.

E-mail addresses: Y.AnbariYazdi@umcutrecht.nl, yasaman.y.anbariyazdi@utu.fi (Y. Anbari), F.E.Veerman-6@umcutrecht.nl (F.E. Veerman), G.E.M.Keane@umcutrecht.nl (G. Keane), A.J.A.T.Braat@umcutrecht.nl (A.J.A.T. Braat), M.L.J.Smits-3@umcutrecht.nl (M.L.J. Smits), R.Bruijnen@umcutrecht.nl (R.C.G. Bruijnen), tanwenle1991@163.com (W. Tan), 300333@qq.com (Y. Li), duanfeng@vip.sina.com (F. Duan), M.Lam@umcutrecht.nl (M.G.E.H. Lam).

<https://doi.org/10.1016/j.jimed.2023.09.001>

Received 5 June 2023; Received in revised form 2 September 2023; Accepted 7 September 2023

Available online 19 September 2023

2096-3602/© 2023 Shanghai Journal of Interventional Radiology Press. Publishing services by Elsevier B.V. on behalf of KeAi Communications Co. Ltd. This is an open access article under the CC BY-NC-ND license (<http://creativecommons.org/licenses/by-nc-nd/4.0/>).

Abbreviations:			
TARE	Trans-arterial radioembolization	TLG	Total lesion glycolysis
SIRT	Selective internal radiation therapy	mCRC	Metastatic colorectal cancer
⁹⁰ Y	Yttrium-90	HCC	Hepatocellular carcinoma
TACE	Transcatheter arterial chemoembolization	REILD	Radioembolization-induced liver disease
EANM	European Association of Nuclear Medicine	RECIST	Response evaluation criteria in solid tumors
^{99m} Tc-MAA	Technetium-99 m macro-aggregated albumin	SD	Stable disease
MBq	Megabecquerel	PD	Progressive disease
T/N	Tumor-to-non-tumor ratio	mRECIST	Modified response evaluation criteria in solid tumors
MIRD	Medical internal radiation dose	PVT	Portal vein thrombosis
BSA	Body surface area	ORR	Objective response rate
SPECT	Single-photon emission computerized tomography	TTP	Time to progression
PET	Positron emission tomography	PFS	Progression-free survival
MRI	Magnetic Resonance Imaging	iCCA	Intrahepatic cholangiocarcinoma
CT	Computerized tomography	NET	Neuroendocrine tumor
LFS	Lung shunt fraction	CR	Complete response
¹⁸ F FDG-PET	Fluorine-18 fluorodeoxyglucose positron emission tomography	PR	Partial response
SUV _{max}	Standardized Uptake Value	GI	Gastro-intestinal
FTV	Functional tumor volume	OS	Overall survival
		DoR	Duration of response
		HAIC	Hepatic arterial infusion of chemotherapy
		ESMO	European Society of Medical Oncology

Table 1
⁹⁰Y microspheres characteristics.

RADIO-ISOTOPE	Half-life: 64.2 h	
CHARACTERISTICS	Approximated deposited energy per activity: 49.67 J/GBq	
	Maximum tissue penetration: 2.5–1 mm	
	Imaging possibilities: PET (internal pair production) and SPECT (Bremsstrahlung)	
MANUFACTURER	SIR-Spheres, Sirtex	TheraSphere, Boston Scientific
CARRIER	Resin microspheres	Glass microspheres
SPECIFIC ACTIVITY	50–200 Bq	250–2500 Bq
SIZE RANGE	20–60 µm	20–30 µm
EMBOLIZING EFFECT	Moderate	Low
APPROVAL	CE and FDA	CE and FDA
DENSITY	1.6 g/mL	3.3 g/mL
MAXIMUM ENERGY	2.28 MeV	2.28 MeV

lung shunting that leads to a lung dose >30 Gy or 50 Gy cumulatively after repeated treatment. Of note: technetium-99 m (^{99m}Tc)-labelled macro-aggregated albumin (^{99m}Tc-MAA) lung shunting generally leads to some overestimation.²

3. Baseline imaging

Imaging techniques include contrast-enhanced CT or MRI performed within 30 days of the procedure for the calculation of the tumor volume and for staging purposes. Also, (early) arterial CT may be performed prior to radioembolization to identify and evaluate the hepatic arterial anatomy (e.g., the origin of the right gastric artery, the origin of segment 4 arteries) and identify any variations or abnormalities in the vasculature. This step is important to establish the feasibility and objectives of treatment.²

4. Pre-treatment work-up

The actual treatment is preceded by a simulation angiography of the upper abdominal vessels in which a surrogate for microspheres is used, ^{99m}Tc-MAA. During the angiography, vessels of the coeliac trunk and upper mesenteric artery are visualized, and the position of the catheter in the hepatic artery is determined, after which a test dose of ^{99m}Tc-MAA

(approximately 150 MBq²) is administered. Shortly after the test procedure, a SPECT/CT is obtained to assess the possible inadvertent distribution of ^{99m}Tc-MAA in the lungs and abdominal extrahepatic tissue. Hepatico-enteric anastomoses may lead to extrahepatic deposition of activity in the lungs or in the gastro-intestinal (GI) tract. Microsphere deposition in the GI tract can cause radiation-induced tissue damage, including ulceration and inflammation. Lung shunting is seen in HCC more often than in other tumor types and can lead to radiation pneumonitis. Excessive lung shunting or extrahepatic deposition of activity are contraindications that are ruled out during this test procedure.

The dual vascularization principle implies that most intra-arterially administered microspheres will accumulate in and around the tumor. The tumor-to-non-tumor ratio (T/N) can be variable among patients. If the T/N is low, a relatively low tumor dose is achieved to ensure the non-tumor dose is not too high. The ^{99m}Tc-MAA distribution is used for the simulation of the distribution of the microspheres in the liver and in the healthy liver parenchyma. This simulation can be used for treatment planning (Fig. 1).

5. Treatment planning

5.1. Pre-treatment activity measurements

The goal of radioembolization is to yield the maximum achievable tumor absorbed dose, inducing the maximum apoptosis in tumor cells, while maintaining minimum effect on the non-tumorous tissue. Therefore, the ideal implementation of this technique relies on dosimetric optimization and individualized treatment planning. Pre-treatment calculations for activity planning ensure an effective and safe administration of radioembolization, contributing to individualized treatment.

Pre-treatment activity measurement approaches have favorably evolved over time. Contemporarily, three approaches, including the so-called body surface area (BSA) method, medical internal radiation dose (MIRD) method, and partition method, are commonly applied among treatment centers. (Table 2).

6. The BSA method

The BSA method was the most used activity calculation method for resin microspheres. In a myriad of randomized clinical trials, the BSA method calculates a patient-specific prescribed activity by a theoretically

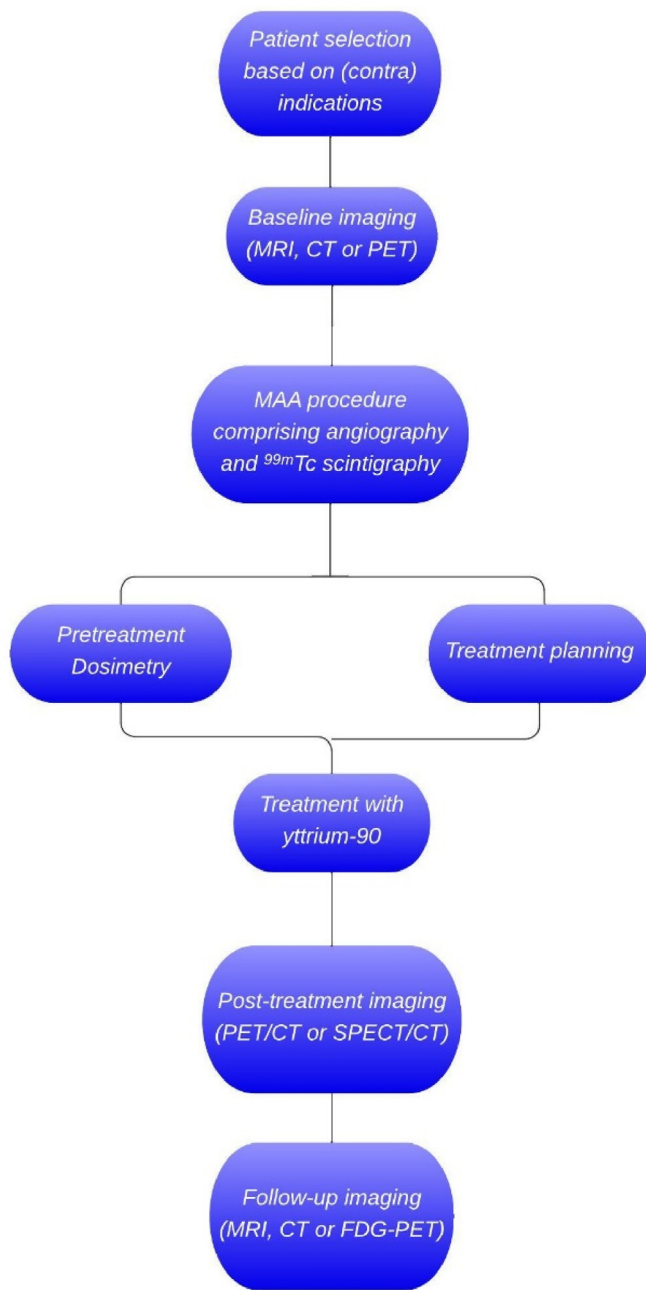

Fig. 1. The workflow of radioembolization.

estimated normal liver volume based on the body surface area. Additionally, this method takes the tumor load into account, but not the tumor absorbed dose and the non-tumor absorbed dose.

The BSA method may underestimate the optimal activity in small patients with a large liver or overestimate the optimal activity in large patients with a small liver. Plus, the data by which the BSA method estimates the liver volume is derived from a healthy cohort of patients, whose liver volume is not representative of patients in a disease state. The BSA method does not consider the intrahepatic distribution variations derived from the T/N ratio, leading to an inaccurate dose distribution in patients with hypo- or hypervascular cancer tissue.

7. The single-compartment MIRD method

The MIRD method is a mono-compartment activity calculation approach that is mainly used for glass microspheres. The MIRD method

Table 2
Comparing different pretreatment activity calculation equations.

Method	Activity calculation equation
Empiric ³⁸	$\geq 50\%$ Tumor Load = 3 GBq $25\text{--}50\%$ tumor Load = 2.5 GBq $\leq 25\%$ Tumor Load = 2 GBq
BSA ³⁸	$A(\text{GBq}) = (\text{BSA} - 0.2) + \left[\frac{\text{tumor volume}}{\text{tumor volume/liver volume}} \right]$ in which $\text{BSA} = 0.20247 \times \text{height}(\text{m})^{0.725} \times \text{weight}(\text{kg})^{0.425}$
MIRD ³⁸	$A(\text{GBq}) = \frac{D(\text{Gy}) \times \text{liver mass (kg)}}{50 \times (1 - \text{LFS})}$ with upper limit of lung shunt activity: $\text{LFS}\% \times A(\text{GBq}) = 0.61 \text{ GBq}$
Partition ³⁸	$A(\text{GBq}) = \frac{D(\text{Gy}) \times \left(\left[\frac{T}{N} \times \text{tumor mass (kg)} \right] + \text{liver mass (kg)} \right)}{49.670 \times (1 - \text{LFS})}$ in which, based on MAA SPECT/CT: $T/N = \frac{\text{Tumor activity (GBq)}/\text{tumor mass (kg)}}{\text{liver activity (GBq)}/\text{liver mass (kg)}}$

considers the target average dose and the volume of the targeted hepatic tissue. Based on the clinical interpretation by the responsible physician, an average absorbed dose between 80 and 150 Gy can be considered for glass microspheres. The volumetric liver measurement may be achieved by CT, MRI, or PET/SPECT. Unfortunately, specific factors are not taken into consideration in this approach. The volume of the tumor and the normal liver tissue, the T/N ratio, and the heterogeneous dose distribution within compartments are among the disregarded attributes.³

8. Multi-compartment MIRD or partition method

Owing to the advances in dosimetry techniques, the most accurate and safe activity measurements have evolved. The partition model, also known as the multi-compartment method, is the most accurate and comprehensive activity planning approach in use clinically today. The basis of this MIRD-derived method is the theoretical determination of the radiation activity partitioned into the tumor, non-tumorous liver, and lungs.

Most of the patient-based factors overlooked by the BSA and the MIRD methods are taken into consideration in the partition method. This technique aims for a maximum absorbed dose to the cancer tissue and a minimum absorbed dose in the lungs and the normal liver tissue. Primary determinants of the compartmental dose and activity in the partition-based activity planning include volume (of compartments involved), shunt fraction, and T/N avidity ratio. This method usually does not consider the heterogeneous dose distribution within the compartments.⁴ However, the voxel-based multi-compartment MIRD method considers the heterogeneity of the microspheres distribution, which may be crucial for intra-tumoral dose distribution.⁵

Partition-based activity calculation relies on the implementation of ^{99m}Tc-MAA SPECT/CT, in which the treatment activity in each involved compartment is simulated. The ^{99m}Tc-MAA is a surrogate of the actual ⁹⁰Y microspheres distribution. Dissimilarities in the ⁹⁰Y microspheres distribution and its surrogate are a limitation of the method⁶

Despite its promising accuracy and safety, the partition method is not commonly practiced in treatment centers. A limiting factor may be the fact that this approach is inherently demanding due to the labor-intensive volume determination and limited ability to evaluate the T/N ratio.

9. Treatment

After performing preparatory angiography, ^{99m}Tc-MAA scintigraphy, and activity calculation, the therapeutic microspheres embedded with the beta-emitting isotope ⁹⁰Y are injected via a microcatheter. Like the preparatory angiography, this procedure is performed by an interventional radiologist by using X-ray fluoroscopy. The treatment procedure usually takes place one or two weeks after the preparatory angiography.

A *trans*-femoral or *trans*-radial approach may be used for entry. The microcatheter (generally 2.7 F) is positioned as selectively as possible (making sure that all the tumors are covered) and in the exact same position as used during preparatory angiography and injection of ^{99m}Tc -MAA. A vial containing ^{90}Y microspheres is then infused through a specific administration system, supplied by the vendor of the microspheres used.

The dosage of glass ^{90}Y microspheres typically ranges from 1.2 to 8 million microspheres with a specific activity ranging from >4000 Bq per microsphere to <400 Bq per microsphere. The infusion requires a low volume of saline solution, typically around 100 ml. Continuous fluoroscopic guidance is not necessary as the vascular bed is not completely saturated. The complete infusion usually requires 5 min.⁷ A typical resin ^{90}Y microspheres treatment consists of injecting around 20–40 million microspheres (with a specific activity of 50 Bq per microsphere at the day of calibration). Resin microspheres are provided in a vial with water for injection. To ensure safe and effective delivery of resin microspheres, it is essential to administer them slowly, at a rate not exceeding 5 ml/min. Rapid delivery can lead to reflux, which can potentially lead to extrahepatic deposition of activity. During the procedure, the interventional radiologist must continuously monitor the catheter's position to prevent reflux and ensure it remains correctly placed.

For both products, keeping the catheter tip in the same position during the ^{99m}Tc -MAA procedure and the actual treatment is very important to ensure that the distribution of ^{90}Y microspheres after treatment resembles the treatment plan. In the two weeks following radioembolization, more than 95% of the radiation dose is delivered to the surrounding tissues where the microspheres were deposited⁸

9.1. Post-treatment imaging and dosimetry

After radioembolization, post-treatment imaging with either SPECT or PET is recommended. These scans aim to assess therapy effectiveness, calculate absorbed doses, and correlate results with clinical response (Fig. 2). Though SPECT/CT is a widely available modality, its spatial resolution is limited, and energy window-based scatter methods cannot be used for ^{90}Y SPECT due to the absence of an identifiable energy peak in the continuous bremsstrahlung energy spectrum measured during ^{90}Y SPECT/CT. PET/CT, on the other hand, is generally considered superior in terms of image quality due to its higher spatial resolution. As such, guidelines recommend ^{90}Y PET/CT as being the preferred choice for post-treatment imaging since it offers images suitable for visual evaluation and quantitative assessment.⁹ Lhommel et al. first demonstrated the feasibility of using PET/CT for post-treatment imaging after radioembolization, yet many centers often skip this step in the workflow and

proceed directly to follow-up imaging despite its importance in contemporary practice. Recent guidelines strongly advocate for post-treatment radioembolization imaging with PET/CT, yet this step remains often neglected.¹⁰

In comparison with *trans*-arterial chemoembolization (TACE), post-treatment imaging after radioembolization relies on different techniques. TACE is usually evaluated using CT or X-ray fluoroscopy to assess the distribution, while radioembolization requires specialized imaging techniques such as ^{90}Y SPECT or PET to analyze the microspheres distribution.

9.2. Follow-up imaging

Following radioembolization, a clinical evaluation is usually performed one to three months after treatment to assess side effects. Imaging is usually performed three months post-radioembolization, followed by three-monthly follow-up imaging thereafter. The definition of "treatment response" and the best imaging method to evaluate this response may vary depending on the tumor's characteristics (e.g., FDG uptake) and the treatment goal.¹⁰

For over 20 years, MRI has been utilized for abdominal imaging and has undergone various technical advancements in sequence design and contrast media use, leading to improved diagnostic accuracy. These advancements have notably sharpened image quality and reduced motion and breathing-related artifacts. It should be noted that early performance of MRI after radioembolization may result in enhancement around the treated tumor. It often corresponds to treatment-induced inflammation and is not to be mistaken with a viable tumor or progression.¹¹

At the same time, there has been a dramatic development in CT over the last decade. By utilizing a scanner with 64 or more rows, high spatial and temporal resolution imaging can be performed, enabling the integration of bi- or triphasic liver examinations. As a result of the short acquisition time and high resolution of multidetector CT scanners, they have become the backbone of oncological therapy assessment. Although the imaging technique must be adapted to the underlying tumor entity, a late-arterial and a portal venous phase abdominal CT is generally considered to be standard procedures.

^{18}F FDG-PET (CT) imaging after radioembolization with the calculation of SUV_{max} (Standardized Uptake Value), FTV (Functional Tumor Volume), and TLG (Total Lesion Glycolysis) and comparing them with the result of pre-treatment functional imaging may be an invaluable method in evaluating the result of treatment in mCRC patients, earlier than other imaging modalities (i.e., already after 4–6 weeks).¹² However, FDG-PET has shown limited value for HCC imaging because of its limited sensitivity for HCC lesions.¹¹

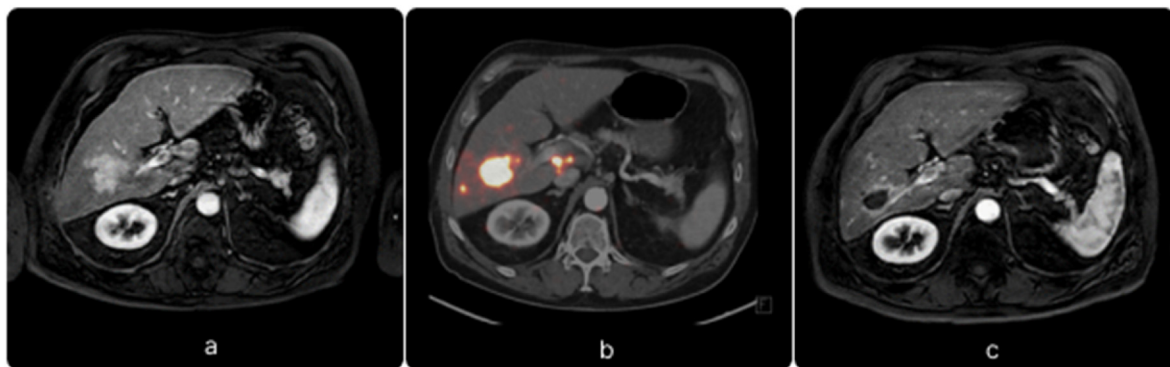

Fig. 2. Patient with HCC who received radioembolization with ^{90}Y glass microspheres. (a) The baseline image (MRI) demonstrated enhancing hepatocellular carcinoma in segment V/VI. (b) PET/CT image immediately after the treatment, ^{90}Y glass microspheres were selectively injected into the right hepatic artery. As shown, the microspheres are concentrated in the tumor located in segment V/VI. (c) Follow-up MRI 2 months after radioembolization showing complete response to the treatment as the tumor is no longer enhanced.

10. Tumor response assessment and clinical outcome

The assessment criteria for radioembolization are generally based on tumor size assessment of representative tumors on MRI or CT. Response Evaluation Criteria in Solid Tumors (RECIST) is the assessment tool of choice for solid tumors assessing the tumor response, such as complete response (complete disappearance of lesions) or partial response (at least a 30% decrease in the sum of the longest diameters of target lesions), and stable disease (SD), or progressive disease (PD) to the given treatment. For the particularities of HCC, modified RECIST (mRECIST) criteria are proposed in the literature to assess the tumor response.¹³ This method specifically evaluates the remaining viable tumor, defined as the remaining contrast-enhanced tumor tissue on CT or MRI.

11. Complications and adverse events

Radioembolization is well tolerated by most patients. However, mild side effects generally occur the first 4–6 weeks after radioembolization, for example, nausea, vomiting, fatigue, abdominal pain, and fever. Riaz et al. noted that the incidence of severe complications, grade 3 or higher according to the CTCAE criteria, occur in <10% of patients.¹⁴ Liver decompensation and extrahepatic deposition of activity (e.g., radiation pneumonitis, pancreatitis, gastric ulceration) are more severe side effects that may develop 2–4 months after treatment, with an incidence of <1%. The most severe complication of radioembolization is radioembolization induced liver disease (REILD), caused by high dose irradiation of healthy liver parenchyma. REILD can be fatal. It is characterized by jaundice and massive ascites 2–4 months after treatment.¹⁵ Also, hypoalbuminemia and hyperbilirubinemia are signs of liver failure and may direct to REILD, in case biliary obstruction or disease progression is not the explanation for these adverse effects. The incidence of REILD is around 1–3%.¹⁶ Risk factors for REILD are, e.g., prior chemotherapy, low tumor burden, cirrhotic liver disease, and high baseline bilirubin level.

12. Hepatocellular carcinoma

The treatment philosophy for unresectable advanced primary liver cancer is to prolong survival and improve the quality of life. Accumulating studies have shown the favorable efficacy of ⁹⁰Y microspheres radioembolization in improving the quality of life of patients with unresectable advanced liver cancer. Radioembolization, compared to *trans*-arterial chemoembolization (TACE), shows similar survival outcomes. However, PVT and bile duct anastomoses are no strict contraindications for radioembolization.¹⁷ Radioembolization for HCC is applied as treatment in a variety of disease states: e.g., ‘ablative’ radiation segmentectomy, conversion therapy, or as palliative therapy. Radiation segmentectomy is applied in patients with a tumor ineligible for ablation or surgical resection. Selective catheterization provides an ablative radiation absorbed dose, aiming to induce necrosis in a (super)selective part of the liver, including the tumor. The LEGACY study (local radioembolization using glass microspheres for the assessment of tumor control with ⁹⁰Y), a multi-center, single-arm, retrospective study, included 162 patients with solitary, unresectable HCC lesions and reported an objective response rate (ORR) of 88.3% with 62.2% exhibiting a duration of response (DoR) of more than 6 months. As much as 86.6% of all patients had a three-year overall survival.¹⁸ The RASER study¹⁹ (radiation segmentectomy for curative intent of unresectable very early to early-stage hepatocellular carcinoma), a single-center, single-arm study, included 29 patients with early-stage HCC who were not eligible for ablation. The study reported a complete response in 83% of the patients, all patients had an initial objective response and 90% had a sustained complete response. Also, the study reported a low incidence of high-grade adverse events. These results contributed to recommending radiation segmentectomy as a viable treatment option for patients with solitary small HCC.

The aim of conversion therapy is to accomplish a reduction of tumor size, an increase of the residual non-treated liver volume, and to provide

patients with the opportunity of radical resection after radioembolization, thereby ensuring that the remaining liver volume after tumor resection can maintain adequate liver function, improving the success rate of surgery, and increasing the survival rate of patients. Gaba et al. included 24 patients who were eligible for surgery after a so-called radiation lobectomy. Their results showed that the contralateral hepatic lobe of all patients increased after 9 months, with a maximum residual liver volume increase of 45% and an average residual liver volume increase of 26%. Therefore, it is recommended that radiation lobectomy can be used as a conversion therapy before surgical resection.²⁰

Bridging therapy can retard tumor progression and enable patients to overcome the waiting period for liver transplantation due to the shortage of donor livers. According to the results of Ettorre et al.,²¹ 78.9% of patients who received radioembolization before transplantation successfully experienced tumor reduction. Salem et al.²² compared the effects of radioembolization and TACE as bridging therapy before HCC transplantation and found that the time-to-progression of patients in the radioembolization group was significantly longer than that in the TACE group (26 months vs. 6.8 months). Based on this study, the European Society for Medical Oncology (ESMO) guidelines for liver cancer in 2018 recommended that radioembolization could replace TACE as bridging therapy to prevent patients from losing the chance of liver transplantation due to tumor progression.²³

In addition, radioembolization can potentially also be used in combination with sorafenib or immune checkpoint inhibitors to prolong the survival of patients with advanced HCC (BLCL B or C). Ricke et al.²⁴ carried out a prospective, randomized, controlled phase II clinical study to compare the survival of HCC patients receiving sorafenib treatment combined with radioembolization and sorafenib alone. The subgroup analysis found that the OS of HCC patients in the subgroup without cirrhosis and HCC patients ≤65 years old was significantly prolonged after sorafenib treatment combined with radioembolization. Furthermore, Chew et al.²⁵ suggested that radioembolization induced immune activation in the tumor microenvironment of HCC and exerted a synergistic effect with immune checkpoint inhibitors, which enhanced the effect of immunotherapy.

13. Intrahepatic cholangiocarcinoma (iCCA)

iCCA is part of the invasive growing biliary tract carcinomas with poor prognosis.²⁶ Encouragingly, radioembolization has shown safety and efficacy in the treatment of iCCA. Saxena et al. conducted a prospective cohort study of 25 patients with unresectable iCCA to evaluate the efficacy of radioembolization. Most included patients had received chemotherapy and surgery, with multiple lesions involving more than two liver lobes, and 48% of the patients had extrahepatic metastasis. All enrolled patients received radioembolization treatment, with an ORR of 24% and a median OS of 9.3 months.²⁷ A phase II clinical trial for which patients were treated with radioembolization, combined with chemotherapy, as a first-line treatment of unresectable iCCA, reported ORR of 39% and OS of 22 months.²⁸ According to the ESMO practical guideline for biliary tract cancer, radioembolization in combination with chemotherapy is recommended for selective patients.²⁶

14. Liver metastases from colorectal cancer

At present, numerous studies have proven the efficacy and safety of radioembolization in patients with metastatic colorectal cancer (mCRC). In the ESMO guideline on mCRC, radioembolization is indicated when liver-limited disease and metastases are unresectable, and chemotherapy is not indicated.²⁹ In 2001, Gray et al.³⁰ carried out a phase III clinical study of radioembolization combined with hepatic arterial infusion of chemotherapy (HAIC) in the treatment of mCRC. It was found that radioembolization in combination with HAIC significantly elevated the ORR of patients compared with HAIC treatment alone (44.0% vs. 17.6%), prolonged the TTP (15.9 months vs. 9.7 months), and improved the 1-, 2-,

3-, and 5-year survival rates. There was no significant increase in adverse reactions in the radioembolization plus HAIC group.

In 2021, Mulcahy et al.³¹ reported a randomized, multi-center study on radioembolization in treating mCRC. The study included 428 patients with liver metastasis from colorectal cancer who failed first-line systemic treatment. The results showed that the TTP (8.0 months vs. 7.2 months) and ORR (34% vs. 21.2%) of the combined treatment group were better than those of the control group (chemotherapy alone). It is confirmed that the combination of radioembolization can locally control the liver metastasis of mCRC patients, effectively prolong the survival period, and improve the quality of life.

15. Liver metastases from neuroendocrine tumor

Preliminary clinical studies^{32–34} and retrospective studies have shown that radioembolization is well-tolerated in patients with liver metastasis from unresectable neuroendocrine tumors (NET), which can achieve persistent liver tumor responses and alleviate symptoms. NET is a disease with a lower incidence than the tumor types mentioned above. Hepatic involvement in NET occurs in many cases and is one of the major factors related to survival. Rhee et al. carried out a non-blinded, non-randomized phase II clinical trial and recruited 42 patients with metastatic NET who experienced standard treatment failure, 74% of whom had carcinoids, and the rest (26%) had pancreatic tumors. Standard treatment failure was defined as tumor progression after the use of octreotide, tumor resection, ablation, or embolization.³² This study reported the safety and effectiveness of radioembolization in treating metastatic NET. After radioembolization, only six patients had grade 3 toxic reactions related to serological changes in liver function tests. According to the criteria of response evaluation criteria in solid tumors (RECIST), the ORR of radioembolization was around 50%, and patients with stable disease (SD) accounted for around 40%. These findings demonstrated that radioembolization is safe and has a high tumor response in metastatic NET.

16. Liver metastases from breast cancer

Breast cancer is one of the most common malignant tumors in women. Although the overall 5-year survival rate can be as high as 90%, the survival rate of patients with metastasis is only 3–20%. Breast cancer metastases most frequently occur in the bone, liver, lung, and brain, and about 61% of metastatic patients are complicated with liver metastasis³⁵ Radioembolization has been explored as an option for the treatment of liver metastases from breast cancer. Fendler et al. applied radioembolization to treat 81 patients with breast cancer liver metastasis and found that the standardized uptake value of positron emission tomography (PET) imaging in 52% of patients decreased significantly after treatment.³⁶ The median OS after radioembolization was 8 months. Pieper et al. reported the outcomes of 44 patients with breast cancer liver metastasis after the treatment with radioembolization. The samples in this study represented a group of extremely advanced patients, of whom 73% had received more than five lines of systemic chemotherapy, and most patients had multi-focal or diffuse tumors in the liver.³⁷ According to the evaluation criteria of RECIST, 29% of patients achieved objective response after radioembolization, and the median OS after treatment was 6 months. The above-mentioned studies showed that radioembolization could provide clinical survival benefits for breast cancer patients with liver metastasis after primary chemotherapy failure.

17. Conclusion

Radioembolization is a *trans*-arterial procedure that delivers embolic microspheres loaded with a high radiation absorbed dose to the tumor while normal hepatocytes surrounding the tumor are minimally exposed. Clinical studies over the past two decades have established a solid foundation for the efficacy and safety of radioembolization in treating

primary and metastatic liver cancer. As a result, various guidelines have endorsed radioembolization as a valid treatment option. Nevertheless, further clinical evidence is necessary to advance the treatment of primary and secondary liver cancer and ultimately enhance patient survival.

Declaration of competing interest

Feng Duan is the youth editorial board member for Journal of Interventional Medicine and was not involved in the editorial review or the decision to publish this article. All authors declare that they have no known competing financial interests or personal relationships that could have appeared to influence the work reported in this paper.

References

- Singh P, Anil G. Yttrium-90 radioembolization of liver tumors: what do the images tell us? *Cancer Imag.* 2014;13:645–657.
- Weber M, Lam M, Chiesa C, et al. EANM procedure guideline for the treatment of liver cancer and liver metastases with intra-arterial radioactive compounds. *Eur J Nucl Med Mol Imag.* 2022;49:1682–1699.
- Dewaraja YK, Devasia T, Kaza RK, et al. Prediction of tumor control in 90Y radioembolization by logit models with PET/CT-based dose metrics. *J Nucl Med.* 2020;61:104–111.
- Kim SP, Cohalan C, Koepke N, et al. A guide to 90Y radioembolization and its dosimetry. *Phys Med.* 2019;68:132–145.
- Levillain H, Bagni O, Deroose CM, et al. International recommendations for personalised selective internal radiation therapy of primary and metastatic liver diseases with yttrium-90 resin microspheres. *Eur J Nucl Med Mol Imag.* 2021;48:1570–1584.
- Wondergem M, Smits ML, Elschot M, et al. 99mTc-macroaggregated albumin poorly predicts the intrahepatic distribution of 90Y resin microspheres in hepatic radioembolization. *J Nucl Med.* 2013;54:1294–1301.
- Giammarile F, Bodei L, Chiesa C, et al. EANM procedure guideline for the treatment of liver cancer and liver metastases with intra-arterial radioactive compounds. *Eur J Nucl Med Mol Imag.* 2011;38:1393–1406.
- Lourenço V, Bobin C, Chisté V, et al. Primary standardization of SIR-Spheres based on the dissolution of the 90Y-labeled resin microspheres. *Appl Radiat Isot.* 2015;97:170–176.
- Lhommel R, Van Elmbt L, Goffette P, et al. Feasibility of 90Y TOF PET-based dosimetry in liver metastasis therapy using SIR-Spheres. *Eur J Nucl Med Mol Imag.* 2010;37:1654–1662.
- Levillain H, Bagni O, Deroose CM, et al. International recommendations for personalised selective internal radiation therapy of primary and metastatic liver diseases with yttrium-90 resin microspheres. *Eur J Nucl Med Mol Imag.* 2021;48:1570–1584.
- Maas M, Beets-Tan R, Gaubert JY, et al. Follow-up after radiological intervention in oncology: ECIO-ESOI evidence and consensus-based recommendations for clinical practice. *Insights Imaging.* 2020;11:83.
- Soydal C, Kucuk ON, Gecim EI, et al. The prognostic value of quantitative parameters of 18F-FDG PET/CT in the evaluation of response to internal radiation therapy with yttrium-90 in patients with liver metastases of colorectal cancer. *Nucl Med Commun.* 2013;34:501–506.
- Llovet JM, Lencioni R. mRECIST for HCC: performance and novel refinements. *J Hepatol.* 2020;72:288–306.
- Riaz A, Awais R, Salem R. Side effects of yttrium-90 radioembolization. *Front Oncol.* 2014;4:198.
- Braat AJ, Smits ML, Braat MN, et al. ⁹⁰Y hepatic radioembolization: an update on current practice and recent developments. *J Nucl Med.* 2015;56:1079–1087.
- Kennedy AS, McNeillie P, Dezarn WA, et al. Treatment parameters and outcome in 680 treatments of internal radiation with resin 90Y-microspheres for unresectable hepatic tumors. *Int J Radiat Oncol Biol Phys.* 2009;74:1494–1500.
- Weber M, Lam M, Chiesa C, et al. EANM procedure guideline for the treatment of liver cancer and liver metastases with intra-arterial radioactive compounds. *Eur J Nucl Med Mol Imag.* 2022;49:1682–1699.
- Salem R, Johnson GE, Kim E, et al. Yttrium-90 radioembolization for the treatment of solitary, unresectable HCC: the LEGACY study. *Hepatology.* 2021;74:2342–2352.
- Kim E, Sher A, Abboud G, et al. Radiation segmentectomy for curative intent of unresectable very early to early stage hepatocellular carcinoma (RASER): a single-centre, single-arm study. *Lancet Gastroenterol Hepatol.* 2022;7:843–850.
- Gaba RC, Lewandowski RJ, Kulik LM, et al. Radiation lobectomy: preliminary findings of hepatic volumetric response to lobar yttrium-90 radioembolization. *Ann Surg Oncol.* 2009;16:1587–1596.
- Ettorre GM, Levi Sandri GB, Vennarecci G. Yttrium-90 radioembolization for hepatocellular carcinoma prior to liver transplantation: reply. *World J Surg.* 2017;41:2977.
- Salem R, Gordon AC, Mouli S, et al. Y90 radioembolization significantly prolongs time to progression compared with chemoembolization in patients with hepatocellular carcinoma. *Gastroenterology.* 2016;151:1155–1163.e2.
- Vogel A, Cervantes A, Chau I, et al. Hepatocellular carcinoma: ESMO Clinical Practice Guidelines for diagnosis, treatment and follow-up. *Ann Oncol.* 2018;29:iv238–iv255.

24. Ricke J, Klümper HJ, Amthauer H, et al. Impact of combined selective internal radiation therapy and sorafenib on survival in advanced hepatocellular carcinoma. *J Hepatol*. 2019;71:1164–1174.
25. Chew V, Lee YH, Pan L, et al. Immune activation underlies a sustained clinical response to Yttrium-90 radioembolisation in hepatocellular carcinoma. *Gut*. 2019;68:335–346.
26. Vogel A, Bridgewater J, Edeline J, et al. Biliary tract cancer: ESMO Clinical Practice Guideline for diagnosis, treatment and follow-up. *Ann Oncol*. 2023;34:127–140.
27. Saxena A, Bester L, Chua TC, et al. Yttrium-90 radiotherapy for unresectable intrahepatic cholangiocarcinoma: a preliminary assessment of this novel treatment option. *Ann Surg Oncol*. 2010;17:484–491.
28. Edeline J, Toucheffeu Y, Guiu B, et al. Radioembolization plus chemotherapy for first-line treatment of locally advanced intrahepatic cholangiocarcinoma: a phase 2 clinical trial. *JAMA Oncol*. 2020;6:51–59.
29. Cervantes A, Adam R, Roselló S, et al. Metastatic colorectal cancer: ESMO clinical practice guideline for diagnosis, treatment and follow-up. *Ann Oncol*. 2023;34:10–32.
30. Gray B, Van Hazel G, Hope M, et al. Randomised trial of SIR-Spheres plus chemotherapy vs. chemotherapy alone for treating patients with liver metastases from primary large bowel cancer. *Ann Oncol*. 2001;12:1711–1720.
31. Mulcahy MF, Mahvash A, Pracht M, et al. Radioembolization with chemotherapy for colorectal liver metastases: a randomized, open-label, international, multicenter, phase III trial. *J Clin Oncol*. 2021;39:3897–3907.
32. Rhee TK, Lewandowski RJ, Liu DM, et al. ⁹⁰Y Radioembolization for metastatic neuroendocrine liver tumors: preliminary results from a multi-institutional experience. *Ann Surg*. 2008;247:1029–1035.
33. King J, Quinn R, Glenn DM, et al. Radioembolization with selective internal radiation microspheres for neuroendocrine liver metastases. *Cancer*. 2008;113:921–929.
34. Kennedy AS, Dezarn WA, McNeillie P, et al. Radioembolization for unresectable neuroendocrine hepatic metastases using resin ⁹⁰Y-microspheres: early results in 148 patients. *Am J Clin Oncol*. 2008;31:271–279.
35. Eichbaum MH, Kaltwasser M, Bruckner T, et al. Prognostic factors for patients with liver metastases from breast cancer. *Breast Cancer Res Treat*. 2006;96:53–62.
36. Fendler WP, Lechner H, Todica A, et al. Safety, efficacy, and prognostic factors after radioembolization of hepatic metastases from breast cancer: a large single-center experience in 81 patients. *J Nucl Med*. 2016;57:517–523.
37. Pieper CC, Meyer C, Wilhelm KE, et al. Yttrium-90 radioembolization of advanced, unresectable breast cancer liver metastases—a single-center experience. *J Vasc Intervent Radiol*. 2016;27:1305–1315.
38. Braat AJ, Smits ML, Braat MN, et al. ⁹⁰Y hepatic radioembolization: an update on current practice and recent developments. *J Nucl Med*. 2015;56:1079–1087.