Contents lists available at ScienceDirect



Case report

International Journal of Surgery Case Reports

journal homepage: www.elsevier.com/locate/ijscr



Local recurrence at the site of the Lone Star device through implantation of exfoliated cells during local excision for early rectal cancer: A case report



A.S. van Lieshout^a, A.A.J. Grüter^a, L.J.H. Smits^a, P.J. Tanis^{a,b}, J.B. Tuynman^{a,*}

^a Department of Surgery, Amsterdam UMC, Vrije Universiteit, Cancer Center Amsterdam, the Netherlands

^b Department of Surgical Oncology and Gastrointestinal Surgery, Erasmus MC, Rotterdam, the Netherlands

| ARTICLE INFO | A B S T R A C T |
|---|---|
| <i>Keywords</i> : Rectal cancer Anal metastasis Lone star retractor TAMIS Local recurrence Implantation of exfoliated cells | Introduction: Invasive procedures for colorectal cancer can cause iatrogenic tumor cell seeding. Implantation of these exfoliated cells in the surrounding tissue can result in locoregional cancer recurrence. This has been described in endoscopic procedures and major surgical resections, however recurrence in iatrogenic lesions of the anal canal during minimal invasive rectal surgery has not been shown in literature yet. This is the first reported case of recurrent rectal cancer that developed into an anal metastasis at the site where hooks of the Lone Star Retractor disrupted the epithelial lining of the anal canal during a local excision of early rectal cancer using TAMIS. <i>Presentation of case</i> : A 57 year old male was diagnosed with a high risk early stage rectal adenocarcinoma. He was treated with transanal minimally invasive surgery (TAMIS) with the use of a Lone Star retractor and he received subsequent chemo-radiotherapy. 23 months later the patient developed a bleeding mass bulging out of the anus. A true cut and incision biopsy was performed and the pathology report revealed localization of adenocarcinoma at the anal canal which was similar to the earlier diagnosed rectal carcinoma. The patient underwent an abdominal perineal resection and left-sided lymph node dissection. <i>Discussion and conclusion:</i> This shows that local recurrence through implantation of exfoliated tumor cells can occur in iatrogenic lesions of the anal canal on only in major but also in minimal invasive rectal surgery. Careful |

occur in iatrogenic lesions of the anal canal not only in major but also in minimal invasive rectal surgery. Careful tissue handling and rectal washout may reduce the chance of this implantation metastasis.

1. Introduction and importance

Invasive procedures for colorectal cancer can cause iatrogenic tumor cell seeding [1]. Implantation of these exfoliated cells in the surrounding tissue can result in locoregional cancer recurrence [2]. This has been shown for both endoscopic procedures and surgical resections for colorectal cancer [3–6]. It is thought that free intraluminal cancer cells during endoscopy implant in mucosal or serosal lesions of the intestinal tract and may lead to locoregional ent-metastases [7]. For transanal minimally invasive surgery (TAMIS) procedures in patients with early rectal cancer, endoluminal recurrences have been described. However recurrence in iatrogenic lesions of the anal canal during TAMIS is not yet described in literature. We present the first reported case of recurrent rectal cancer that developed into an anal metastasis at the site where hooks of the Lone Star Retractor disrupted the epithelial lining of the anal canal during a local excision of early rectal cancer using TAMIS. This case report has been reported in line with the SCARE 2020 criteria

[8].

2. Presentation of case

A 57 year old male was presented with anal blood loss, intermittent diarrhea, rectal tenesmus and a palpable mass in the rectum. Laboratory results showed a normal carcinoembryonic antigen (CEA) level of $<5 \mu g/L$. Colonoscopy with polypectomy of nine polyps and biopsies of a malignant lesion in the rectum was performed. Pathology examination revealed a well differentiated adenocarcinoma of the mid rectum. Abdominal MRI showed a lesion with a diameter of 2 cm located 8 cm proximal to the anorectal junction without infiltration of the muscularis propria and no suspicious lymph nodes or extramural vascular invasion (EMVI) [Fig. 1]. On the additional CT imaging of chest and abdomen, no signs of distant metastases were observed, resulting in cT1N0MO stage according to the American Joint Committee on Cancer (AJCC) classification. Since the tumor was a small T1 rectal cancer without signs of

https://doi.org/10.1016/j.ijscr.2022.106891

Received 10 January 2022; Received in revised form 13 February 2022; Accepted 26 February 2022 Available online 1 March 2022

2210-2612/© 2022 The Authors. Published by Elsevier Ltd on behalf of IJS Publishing Group Ltd. This is an open access article under the CC BY license (http://creativecommons.org/licenses/by/4.0/).

^{*} Corresponding author at: Amsterdam UMC, location VUmc, Department of Surgery 7F, De Boelelaan 1117/1118, 1081 HV Amsterdam, the Netherlands. *E-mail address:* j.tuynman@amsterdamumc.nl (J.B. Tuynman).

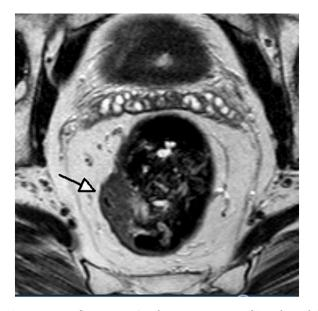

Fig. 1. MRI scan at first presentation shows a tumor mass of 2 cm located 11 cm proximal to the anal verge at the right side of the rectum.

suspicious lymph nodes, a local excision was proposed as rectal preserving therapy. This was done through TAMIS with Lone Star retraction of the anal canal and a Gelpoint platform. Rectal washout with povidone iodine was performed following the local excision. The pathology report showed a complete resection of a stage pT1 tumor according to the Union for International Cancer Control (UICC) classification with free resection margins, however vascular invasion was seen and therefore complementary treatment was indicated.

In this case, the patient participated in a randomized controlled trial that compares completion total mesorectal excision (TME) versus adjuvant chemo radiotherapy after local excision in patients with intermediate risk early rectal cancer (TESAR trial) [9]. He was randomized to the chemo-radiotherapy arm and received small field radiation of the rectum and mesorectum (25×1.8 Gy) with concomitant capecitabine (825 mg/m² twice a day) for 5 weeks. Strict follow-up evaluation and imaging after 6, 12 and 18 months did not show any signs of recurrence.

However, after 23 months the patient developed a painless, growing and bleeding mass bulging out of the anus [Fig. 2]. The differential diagnosis included malignancy (recurrence or anal cancer) and a thrombosed hemorrhoid. Imaging showed involvement of the internal

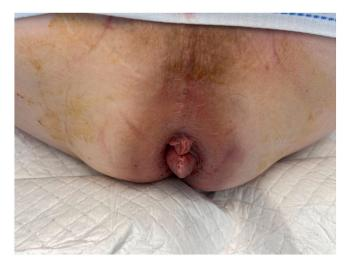

Fig. 2. Photo of the tumor recurrence during physical examination 23 months after TAMIS: bleeding, painless mass bulging out of the anus.

sphincter and intersphincteric space and a left-sided suspicious inguinal lymph node of 19 mm [Fig. 3]. Inspection at the operating room was performed. The mass appeared to be 4 cm located at the site of the Lone star Retractor used during the TAMIS procedure and was suspected for a submucosal malignancy [Fig. 4]. A true cut and incision biopsy of the mass and biopsy of the lymph node was performed since en-bloc resection was not possible. The pathology report revealed localization of adenocarcinoma at the anal canal and inguinal node which was similar to the earlier diagnosed rectal carcinoma. The TAMIS scar was free of tumor. Additional imaging showed no distant metastases.

The patient underwent an abdominal perineal resection and leftsided lymph node dissection. Pathology showed stage rpT2N1b with radical removal and 22 resected lymph nodes of which 2 were positive for metastasis. Postoperative recovery was complicated by wound infection for which vacuum sponge and antibiotic treatment was initiated. Furthermore, the patient had an uneventful recovery. The patient is currently at two years follow up after TAMIS and approximately one year after APR surgery. No new recurrence was seen and no further adjuvant treatment was given.

3. Clinical discussion

Spreading of rectal tumor cells to the anal canal or perianal region is rare. Colorectal cancer usually metastasizes via hematogenous route to the liver, lungs, bone, nervous system, via lymphatics to regional and distant nodes, and with intraabdominal exfoliated cancers cells to the peritoneum [10,11]. However several cases of perianal metastasis have been described [2]. These metastases are thought to be a result of three possible mechanisms: (1) implantation of exfoliated intraluminal tumor cells in preexisting lesions of the anal canal such as fissuras [12], fistulas [2,13–17] and anal crypts [17], (2) lymphovascular metastasis [7], and (3) seeding and implantation of tumor cells into injured anal tissue caused by an invasive procedure [7]. Both anal metastases at the site of preexisting lesions and hematogenous or lymphatic metastases have well been described in literature although the latter occurs less frequently [2]. However, implantation of rectal tumor cells in the perianal region during an invasive procedure is scarce. This type of metastasis has been described with the use of a circular stapler

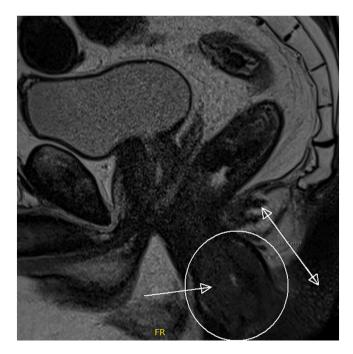

Fig. 3. MRI scan at recurrence shows a mass in the anal canal bulging out of the anus.

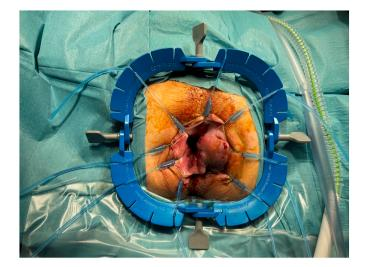

Fig. 4. Photo of the tumor recurrence during inspection at the operation room. A true cut and incision biopsy was taken.

[5,6,18,19], a perianal purse string suture [20,21], a Gelpi retractor [22,23], a hemorrhoidectomy scar [24,25] and a Lone Star retractor [26,27].

The Lone Star retractor is a frequently used flexible and adjustable self-retaining retractor system designed to maximize visualization during anorectal surgery. It is placed at the anal verge by using small hooks penetrating the mucosa of the anal canal resulting in small scars. In this case, the recurrence was located in the anal canal below the dentate line close to the normal epithelium of the skin where the Lone Star hooks were located during TAMIS. Based on the anatomy and embryological origin of the rectum it is unlikely that the recurrence in the anal canal was due to vascular invasion and therefore we presume that tumor cell implantation occurred in one of the Lone Star lesions. So far only three cases of Lone Star metastasis have been reported of which all of them in the context of anterior resection [26,27]. This is the first case of an anal iatrogenic metastasis after local excision, which is a less invasive procedure with a probably lower change of tumor spill. It is important to draw attention to the phenomenon of implantation of malignant cells in both major and minimally invasive rectal cancer surgery.

To prevent implantation metastases, the rectum and anal canal are washed with cytotoxic solutions such as povidone-iodine. Despite the available conflicting data and lack of randomized clinical trials, rectal washout is recommended to be routinely performed in rectal surgery until more convincing evidence is obtained [28–32]. In this case, rectal washout was performed following local excision, however it did not prevent exfoliating cells from attaching to the Lone Star site. Surgeons should be careful with tissue handling and try to minimize traumatic use of instruments.

In this case the patient participated in a clinical trial and was randomized in the experimental arm. The patient received adjuvant chemoradiation instead of standard completion surgery. The chemoradiation field is limited to the rectum and mesorectum, therefore the implanted tumor cells in the anal canal did not receive any of this treatment. Completion surgery might have prevented this if an abdominoperineal resection would have been performed, but not in case of sphincter preserving surgery.

4. Conclusion

We present a rare case of anal implantation metastasis at the site of a scar form a Lone Star Retractor hook that developed following local excision using TAMIS approach. This shows that this phenomenon can occur not only in major but also in minimal invasive rectal surgery. Careful tissue handling and rectal washout may reduce the chance of implantation metastasis during invasive procedures for rectal cancer.

Sources of funding

This research did not receive any specific grant from funding agencies in the public, commercial, or not-for-profit sectors.

Ethical approval

Waived by ethical committee of our institute.

Consent

Written informed consent was obtained from the patient for publication of this case report and accompanying images. A copy of the written consent is available for review by the Editor-in-Chief of this journal on request.

Author contribution

A.S. van Lieshout, A.A.J. Grüter and L.J.H. Smits wrote the paper. J. B. Tuynman and P.J. Tanis revised and edited the paper. J.B. Tuynman and P.J. Tanis performed the surgical procedure.

Registration of research studies

This work is registered in Research Registry with the unique identifying number: researchregistry7527.

Guarantor

Ass. prof. dr. J.B. Tuynman.

Provenance and peer review

Not commissioned, externally peer-reviewed.

Declaration of competing interest

All authors have no conflict of interest.

References

- G. Basha, F. Penninckx, Exfoliated tumour cells and locally recurrent colorectal cancer, Acta Chir. Belg. 96 (2) (1996) 66–70.
- [2] H. Takahashi, M. Ikeda, I. Takemasa, et al., Anal metastasis of colorectal carcinoma origin: implications for diagnosis and treatment strategy, Dis. Colon Rectum 54 (4) (2011) 472–481.
- [3] T. Inoue, H. Fujii, F. Koyama, et al., Local recurrence after rectal endoscopic submucosal dissection: a case of tumor cell implantation, Clin. J. Gastroenterol. 7 (1) (2014) 36–40.
- [4] G. Basha, N. Ectors, F. Penninckx, et al., Tumor cell implantation after colonoscopy with biopsies in a patient with rectal cancer: report of a case, Dis. Colon Rectum 40 (12) (1997) 1508–1510.
- [5] D.J. De Friend, E. Kramer, R. Prescott, et al., Cutaneous perianal recurrence of cancer after anterior resection using the EEA stapling device, Ann. R. Coll. Surg. Engl. 74 (2) (1992) 142–143.
- [6] P. Wind, R. Douard, E. Poupardin, et al., Anal implantation of exfoliated tumour cells from a rectal adenocarcinoma after colorectal stapled anastomosis, Eur. J. Surg. 165 (9) (1999) 905–906.
- [7] P.H. Sugarbaker, Mechanisms of relapse for colorectal cancer: implications for intraperitoneal chemotherapy, J. Surg. Oncol. 2 (1991) 36–41.
 [8] R.A. Agha, T. Franchi, C. Sohrabi, G. Mathew, for the SCARE Group, The SCARE
- [8] R.A. Agha, T. Franchi, C. Sohrabi, G. Mathew, for the SCARE Group, The SCARE 2020 guideline: updating consensus Surgical CAse REport (SCARE) guidelines, Int. J. Surg. 84 (2020) 226–230.
- [9] W.A.A. Borstlap, et al., A multi-centred randomised trial of radical surgery versus adjuvant chemoradiotherapy after local excision for early rectal cancer, BMC Cancer 16 (513) (2016).
- [10] L.G. van der Geest, J. Lam-Boer, M. Koopman, et al., Nationwide trends in incidence, treatment and survival of colorectal cancer patients with synchronous metastases, Clin. Exp. Metastasis 32 (5) (2015) 457–465.
- [11] M. Riihimaki, A. Hemminki, J. Sundquist, et al., Patterns of metastasis in colon and rectal cancer, Sci. Rep. 6 (2016) 29765.

A.S. van Lieshout et al.

- [12] K.C.L.R. Buzatti, et al., Rectal cancer metastasis to an anal fissure, J. Clin. Gastroenterol. Treat. 4 (2) (2018).
- [13] S. Badiani, E. Cooper, C.R. Berney, A fall worth it: cutaneous metastatic deposit of a distant colorectal cancer with fistula-in-ano, Cureus. 12 (8) (2020), e9979.
- [14] T. Ikeda, A. Nanashima, A. Ichihara, et al., A rare case of rectal cancer with perianal metastasis: a case report, World J. Surg. Oncol. 17 (1) (2019) 149.
- [15] S. Ishiyama, S. Inoue, K. Kobayashi, et al., Implantation of rectal cancer in an anal fistula: report of a case, Surg. Today 36 (8) (2006) 747–749.
- [16] G. Kouraklis, A. Glinavou, M. Kouvaraki, et al., Anal lesion resulting from implantation of viable tumour cells in a pre-existing anal fistula. A case report, Acta Chir. Belg. 102 (3) (2002) 212–213.
- [17] K. Wakatsuki, Y. Oeda, T. Isono, et al., Adenocarcinoma of the rectosigmoid colon seeding into pre-existing anal fistula, Hepato-Gastroenterology 55 (84) (2008) 952–955.
- [18] J. Norgren, J.O. Svensson, Anal implantation metastasis from carcinoma of the sigmoid colon and rectum–a risk when performing anterior resection with the EEA stapler? Br. J. Surg. 72 (8) (1985) 602.
- [19] M.W. Reed, C.J. Stoddard, Cutaneous perianal recurrence of cancer after anterior resection using the EEA stapling device, Ann. R. Coll. Surg. Engl. 74 (4) (1992) 301–302.
- [20] S.C. Chung, T.J. Crofts, Implantation of rectal tumour at the site of circum-anal purse-string suture, Aust. N.Z. J. Surg. 57 (8) (1987) 579–580.
- [21] C. Bisgaard, A.S. Jensen, Iatrogenic cutaneous implantation metastasis from exfoliated rectal adenocarcinoma cells.Case report, Acta Chir. Scand. 155 (2) (1989) 137–138.
- [22] W.H. Thomson, Adenocarcinoma arising on the site of a Gelpi retractor after coloanal anastomosis for rectal cancer, Br. J. Surg. 84 (8) (1997) 1176.

- International Journal of Surgery Case Reports 93 (2022) 106891
- [23] F. Zinzindohoue, C. Penna, R. Parc, Adenocarcinoma arising on the site of a Gelpi retractor after coloanal anastomosis for rectal cancer, Br. J. Surg. 84 (3) (1997) 362
- [24] F. Abbasakoor, V. Srivastava, K. Swarnkar, et al., Implantation anal metastases after out-patient treatment of haemorrhoids, Ann. R. Coll. Surg. Engl. 86 (1) (2004) 38–39.
- [25] W.H. Isbister, Unusual 'recurrence' sites for colorectal cancer, Dig. Surg. 17 (1) (2000) 81–83.
- [26] H. Tranchart, S. Benoist, C. Penna, et al., Cutaneous perianal recurrence on the site of Lone Star Retractor after J-pouch coloanal anastomosis for rectal cancer: report of two cases, Dis. Colon Rectum 51 (12) (2008) 1850–1852.
- [27] M. Hamid, A.M. Majbar, A. Hrora, et al., Perineal skin recurrence on the site of Lone Star Retractor: case report, Surg. Case Rep. 3 (1) (2017) 130.
- [28] F. Jörgren, et al., The importance of rectal washout for the oncological outcome after Hartmann's procedure for rectal cancer: analysis of population-based data from the Swedish Colorectal Cancer Registry, Tech. Coloproctol. 21 (5) (2017) 373–381.
- [29] K. Kodeda, E. Holmberg, F. Jörgren, et al., Rectal washout and local recurrence of cancer after anterior resection, Br. J. Surg. 97 (10) (2010) 1589–1597.
- [30] J.R.T Monson, et al., Practice parameters for the management of rectal cancer (revised), Dis. Colon Rectum 56 (5) (2013) 535–550.
- [31] K. Okoshi, E. Kono, Y. Tomizawa, et al., Can rectal washout reduce anastomotic recurrence after anterior resection for rectal cancer? A review of the literature, Surg. Today 50 (7) (2020) 644–649.
- [32] E.A. Agaba, Does rectal washout during anterior resection prevent local tumor recurrence? Dis. Colon Rectum 47 (3) (2004) 291–296.