

REVIEW

Translational neuroimaging in mild traumatic brain injury

Tim L. T. Wiegand¹ | Nico Sollmann^{1,2,3,4}  | Elena M. Bonke^{1,5}  |
 Kosisochukwu E. Umeasalu^{1,5,6} | Kristen R. Sobolewski^{7,8} |
 Nikolaus Plesnila^{6,9}  | Martha E. Shenton^{7,10,11} | Alexander P. Lin^{7,8,10} |
 Inga K. Koerte^{1,10,11} 

¹cBRAIN, Department of Child and Adolescent Psychiatry, Psychosomatics and Psychotherapy, Ludwig-Maximilians-Universität, Munich, Germany

²Department of Diagnostic and Interventional Neuroradiology, School of Medicine, Klinikum rechts der Isar, Technical University of Munich, Munich, Germany

³TUM-Neuroimaging Center, Klinikum rechts der Isar, Technical University of Munich, Munich, Germany

⁴Department of Diagnostic and Interventional Radiology, University Hospital Ulm, Ulm, Germany

⁵Graduate School of Systemic Neurosciences, Ludwig-Maximilians-Universität, Munich, Germany

⁶Institute for Stroke and Dementia Research, Ludwig-Maximilians-Universität, Munich, Germany

⁷Department of Radiology, Brigham and Women's Hospital, Harvard Medical School, Boston, MA, USA

⁸Center for Clinical Spectroscopy, Brigham and Women's Hospital, Harvard Medical School, Boston, MA, USA

⁹Munich Cluster for Systems Neurology (Synergy), Munich, Germany

¹⁰Psychiatry Neuroimaging Laboratory, Brigham and Women's Hospital, Harvard Medical School, Boston, MA, USA

¹¹Department of Psychiatry, Massachusetts General Hospital, Harvard Medical School, Boston, MA, USA

Correspondence

Inga K. Koerte, cBRAIN, Department of Child and Adolescent Psychiatry, Psychosomatics and Psychotherapy, University Hospital, Ludwig-Maximilians-Universität, Waltherstr. 23, 80337 Munich, Germany.
 Email: ikoerte@med.lmu.de

Funding information

European Research Council, Grant/Award Number: 804326; National Institutes of Health, Grant/Award Number: R01NS100952

Abstract

Traumatic brain injuries (TBIs) are common with an estimated 27.1 million cases per year. Approximately 80% of TBIs are categorized as mild TBI (mTBI) based on initial symptom presentation. While in most individuals, symptoms resolve within days to weeks, in some, symptoms become chronic. Advanced neuroimaging has the potential to characterize brain morphometric, microstructural, biochemical, and metabolic abnormalities following mTBI. However, translational studies are needed for the interpretation of neuroimaging findings in humans with respect to the underlying pathophysiological processes, and, ultimately, for developing novel and more targeted treatment options. In this review, we introduce the most commonly used animal models for the study of mTBI. We then summarize the neuroimaging findings in humans and animals after mTBI and, wherever applicable, the translational aspects of studies available today. Finally, we highlight the importance of translational approaches and outline future perspectives in the field of translational neuroimaging in mTBI.

KEYWORDS

animal models, brain injury, magnetic resonance imaging, neuroimaging, rodents, translational medicine

Edited by Sandra Chanraud and Junie Warrington. Reviewed by Fengshan Yu and David Wright.

This is an open access article under the terms of the Creative Commons Attribution License, which permits use, distribution and reproduction in any medium, provided the original work is properly cited.

© 2021 The Authors. *Journal of Neuroscience Research* published by Wiley Periodicals LLC.

Significance

While advanced neuroimaging makes possible the detection and characterization of brain morphometric, microstructural, biochemical, and metabolic alterations following mild traumatic brain injuries (mTBIs) in humans, these measures are often non-specific, and consequently, the underlying biological processes remain to be elucidated. Translational approaches apply neuroimaging and histopathology in animal models of mTBI. They thus inform the interpretation of neuroimaging findings in human mTBI. Here, we summarize findings from translational neuroimaging studies in mTBI and highlight the importance of future translational approaches.

1 | INTRODUCTION

Traumatic brain injuries (TBIs) are common, with an estimated 27.1 million cases per year ("Global, regional, and national burden of traumatic brain injury and spinal cord injury, 1990–2016: A systematic analysis for the Global Burden of Disease Study 2016," 2019). Approximately 80% of TBIs are categorized as mild TBI (mTBI) based on initial symptom presentation (Cassidy et al., 2004; Shaw, 2002). Mild TBI is a clinical diagnosis characterized by transient neurological, cognitive, and behavioral symptoms following an insult to the head (Mild Traumatic Brain Injury Committee of the American Congress of Rehabilitation Medicine, 1993). While in most individuals, symptoms resolve within days to weeks, in 10% to 30% of cases symptoms may become chronic (Alexander, 1995; Bazarian et al., 1999; Bigler, 2008; Sigurdardottir et al., 2009; Vanderploeg et al., 2007). Persistent symptoms are heterogeneous, but predominantly include fatigue, post-traumatic headache (PTH), anxiety, depression, and irritability (Mild Traumatic Brain Injury Committee of the American Congress of Rehabilitation Medicine, 1993). Importantly, to date, predictors of trajectory of recovery from mTBI are sparse. Furthermore, current treatment strategies are symptom driven and fail to prevent adverse outcome. A better understanding of the pathophysiology of mTBI, as well as identification of objective biomarkers, is thus needed to develop more targeted treatment.

Current clinical practice guidelines do not recommend routine neuroimaging following mTBI (Jagoda et al., 2009; Lumba-Brown et al., 2012). Yet, computed tomography and conventional magnetic resonance imaging (MRI) are frequently used in the acute clinical setting to rule out severe complications of head injury, such as skull fracture, intracranial hemorrhage, or brain edema (Koerte et al., 2016). However, the brain typically appears normal using conventional imaging techniques since they lack the required sensitivity to detect more subtle changes such as diffuse axonal injury (DAI), which is a signature injury of mTBI (Shenton et al., 2012). In contrast, advanced neuroimaging techniques provide the necessary sensitivity to non-invasively characterize even subtle brain abnormalities following mTBI *in vivo*. Characteristics commonly assessed using advanced neuroimaging include, but are not limited to brain morphology, microstructure, biochemistry, and metabolism (for reviews see Koerte et al., 2016; Shenton et al., 2012; Smith et al., 2019).

However, neuroimaging usually captures information of all structures present in a given voxel. Thus, neuroimaging measures are non-specific because they reflect a summation of different cellular structures and cannot sharply differentiate between co-occurring processes. Therefore, histopathological information is needed for their interpretation.

While usually not available in humans, animal models allow for neuroimaging as well as histopathological evaluation following mTBI. Moreover, while the circumstances leading to mTBI and the injury mechanisms are heterogeneous in humans, they can be more precisely modeled in animal models of mTBI (for review see Shultz et al., 2017). Therefore, animal models of mTBI are not only a valuable tool to understand further the pathophysiology of mTBI in general but they also provide support for the interpretation of neuroimaging findings in humans (for review see Bruce et al., 2015). The latter such approach is referred to as translational research, which is at the intersection of basic neuroscience and clinical application, bridging the gap from "bench to bedside." More specifically, translational neuroimaging approaches in mTBI aim to improve patient care by (a) using animal models to imitate human mTBI, and (b) using histopathological assessment and neuroimaging in animals to improve the interpretation of neuroimaging findings in human mTBI.

In this review, we briefly summarize the most commonly used animal models and neuroimaging techniques in experimental studies of mTBI. We then summarize the neuroimaging findings in humans and animals after mTBI and, wherever applicable, the translational aspects of study findings. Finally, we highlight the importance of translational approaches and outline future perspectives in the field of translational neuroimaging in mTBI.

2 | ANIMAL MODELS OF MILD TBI

The most common experimental models to induce TBI in animals include weight drop (Creeley et al., 2004), fluid percussion injury (FPI) (Hyltin et al., 2013; Webster et al., 2015), controlled cortical impact (CCI) (Donovan et al., 2014), and closed head injury (CHI) models (Namjoshi et al., 2014; Rodriguez-Grande et al., 2018; Shultz et al., 2017; Wortman et al., 2018; for reviews on animal models of TBI and mTBI see e.g., Xiong et al., 2013). In these animal models, the

injury severity can be adapted to deliver milder forms of TBI (Xiong et al., 2013). The variety of models available makes it possible to imitate different injury mechanisms, for example, more localized or generalized damage, or induced focal brain contusion or DAI (Johnson et al., 2015). For an overview of animal models of mTBI see Figure 1.

2.1 | Weight drop models

In weight drop models, the injury is delivered via a free falling, guided weight onto the head of the animal (with or without a craniotomy) (Morales et al., 2005). Injury severity can be altered by adjusting the

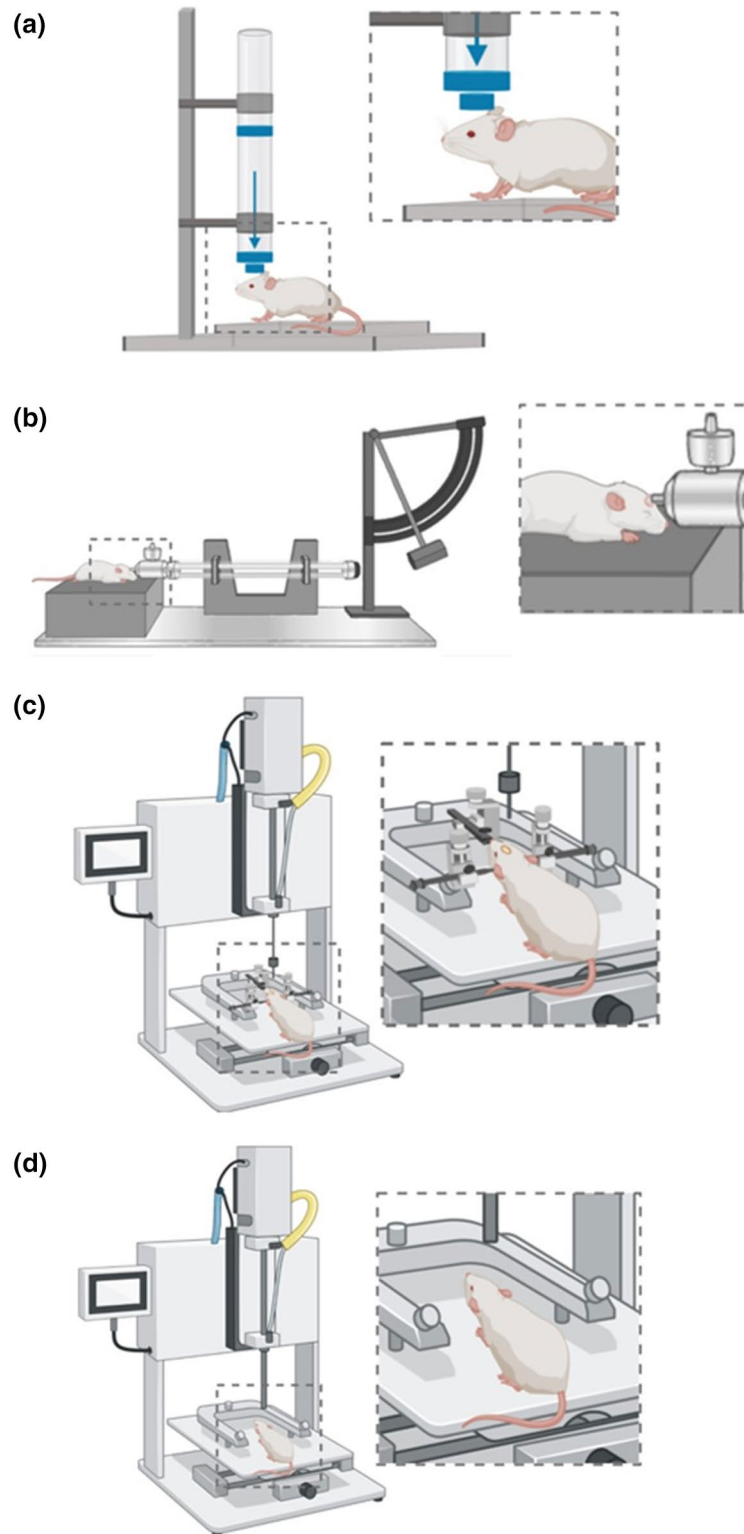

FIGURE 1 Animal models of mild traumatic brain injury (mTBI). (a) Weight drop model. (b) Fluid percussion injury (FPI) model. (c) Controlled cortical impact (CCI) model. (d) Closed head injury (CHI) model

mass of the weight and the drop height. In a commonly used weight drop model by Marmarou et al., a metal disk is placed over the skull to prevent bone fracture. This makes possible mimicking DAI, which is a signature injury of mTBI and often observed following falls or other accidents in humans (Marmarou et al., 1994).

In other models, such as the weight drop model by Feeney et al., a free weight is released directly onto the exposed dura, resulting in cortical contusion (Feeney et al., 1981; Xiong et al., 2013). Still another model allows for unrestricted movement of the head in the antero-posterior plane after weight drop, resulting in inertial injury (i.e., head is not fixed) with rotational acceleration. This may closely model human mTBI that presents with DAI, even in the absence of skull fractures, hemorrhage, or edema (Kane et al., 2012; Khuman et al., 2011).

2.2 | Fluid percussion injury models

In FPI models, the insult is inflicted by a pendulum generating a fluid pressure pulse to the intact dura through a craniotomy. The percussion results in brief displacement and deformation of brain tissue, and the injury severity depends on the strength of the pressure pulse (McIntosh et al., 1989; Xiong et al., 2013). However, inconsistencies in the delivery of damage are often reported (Bruce et al., 2015; Cernak, 2005; Xiong et al., 2013). FPI models replicate clinical TBI without skull fracture (Thompson et al., 2005), which allows for a more realistic model of human mTBI that often also occurs without skull fracture. Additionally, FPI models can replicate intracranial hemorrhage, brain swelling, and progressive gray matter (GM) damage—all possible sequelae of mTBI, albeit less common than in more severe cases of TBI (Borg et al., 2004; Graham et al., 2000; Koerte et al., 2016).

2.3 | Controlled cortical impact models

The CCI model uses an air or electromagnetically driven piston to penetrate the brain with a defined depth and velocity (Dixon et al., 1991). The advantage of this injury model is the ease at which mechanical factors, such as time, velocity, and depth of impact, can be controlled. This makes the CCI model more reproducible than the FPI model for biomechanical studies of TBI (Cernak, 2005; Mao et al., 2006; Wang & Ma, 2010). Unlike FPI, however, the damage resulting from CCI is focal in nature and mainly models contusions (i.e., non-mild TBI) (Bruce et al., 2015; Osier & Dixon, 2016). When used in combination with a silicon cap and a closed skull preparation, devices to induce CCI may also be used to induce mTBI (Gao & Chen, 2011; Hoogenboom et al., 2019).

2.4 | Closed head injury models

The CHI model uses a pneumatic or electromagnetic impact system to generate a head impact, similar to the CCI model (Yang

et al., 2016). But unlike the CCI model, there is no craniotomy and, in some cases, no surgical scalp incision at all. Additionally, the animal head may not be fixed in a stereotactic frame. To mimic sport-related mTBI, the experimenter may add a blunt silicon cap to the piston or attach a protective gear to the animal's head and produce repeated head impacts (Petraglia et al., 2014).

A specific type of CHI model is the Closed-Head Impact Model of Engineered Rotational Acceleration (CHIMERA) model that permits rotational movement of the head after impact (Namjoshi et al., 2014). It mimics many functional and pathological characteristics of human mTBI and may be suitable to model, for example, head injury from road traffic accidents as well as repeated mTBI (Namjoshi et al., 2014).

3 | IMAGING OF MILD TBI IN HUMANS AND RODENTS

Advanced neuroimaging allows for the *in vivo* and non-invasive assessment of alterations of the brain due to mTBI. It can therefore be used for both clinical applications and for mTBI research in humans and animals. In the following, we provide a summary of the most important neuroimaging findings in humans and animals following mTBI and, wherever applicable, provide a summary of the translational aspects of study findings. For an overview of neuroimaging techniques in humans see Figure 2. For an overview of neuroimaging techniques in animals see Figure 3.

3.1 | T1/T2-weighted magnetic resonance imaging

T1/T2-weighted structural MRI allows for the assessment of morphometric characteristics of the brain such as brain total and regional volume, and cortical thickness (Hutton et al., 2008; Mechelli et al., 2005). Software such as Statistical Parametric Mapping or FreeSurfer (Dale et al., 1999; Fischl et al., 1999; Friston, 2007) make possible the automated segmentation of the brain's GM, white matter (WM), and cerebrospinal fluid (CSF) space. Brain atlases can be used to segment the subcortical GM structures and cerebral cortex for the whole brain or specific regions.

Numerous studies in humans have reported brain structural alterations following mTBI (for reviews see Koerte et al., 2016; Shenton et al., 2012). Importantly, structural alterations are associated with symptom severity, impaired cognitive performance and behavior, as well as trajectory of recovery following mTBI. More specifically, studies have shown decreased GM and WM volumes following mTBI. Reduced hippocampal volume following mTBI has been associated with later-life memory deficits and reduced cortical activity during memory performance as detected via functional MRI (fMRI) (Monti et al., 2013). Another study reported global brain atrophy as well as changes in regional GM and WM in various locations 1 year following mTBI (Zhou et al., 2013). The lower the WM volumes in subregions of the cingulate gyrus, the worse were memory

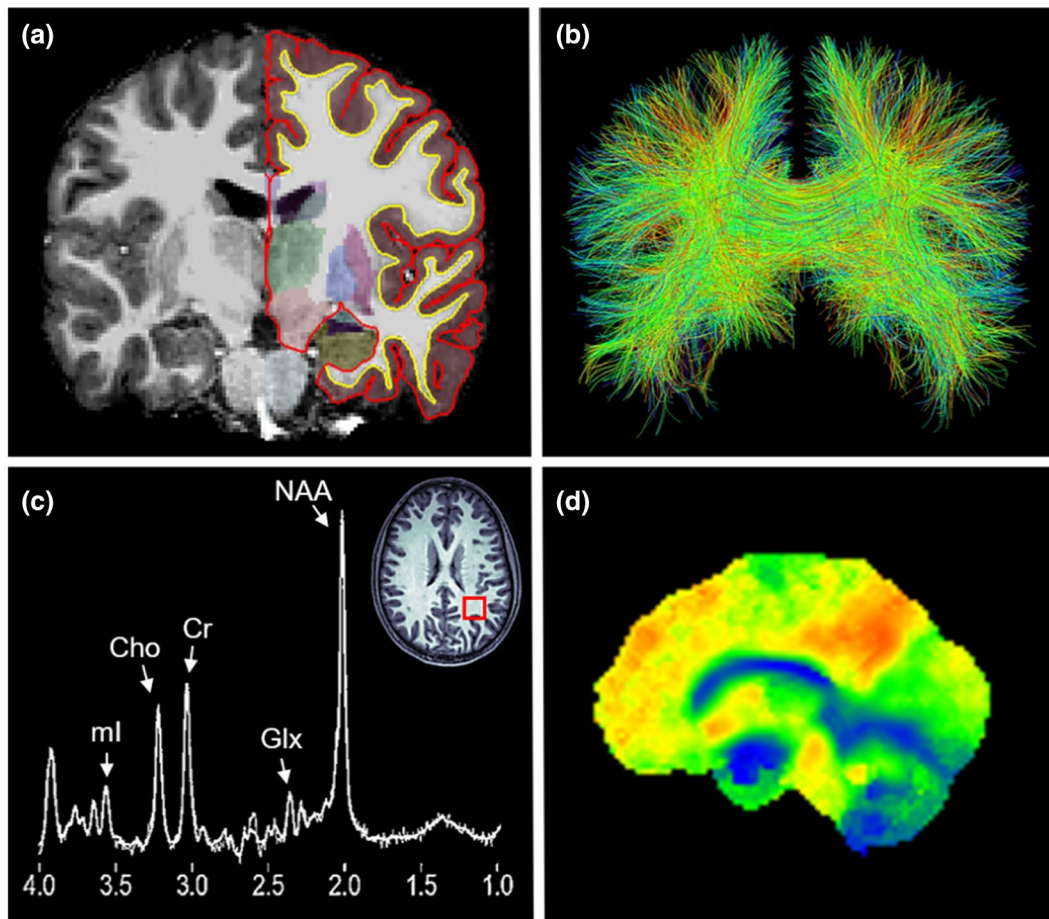

FIGURE 2 Neuroimaging techniques applied to human brains. (a) T1-weighted magnetic resonance imaging (MRI); on the right, morphometric measures superimposed on T1-weighted image using FreeSurfer software; red line = pial surface, yellow line = white matter (WM)–gray matter (GM) boundary, colored shapes = segmentation of subcortical structures. (b) Diffusion tensor imaging (DTI); reconstruction of WM fibers crossing the corpus callosum. (c) Magnetic resonance spectroscopy (MRS); spectrum from single voxel spectroscopy with superimposed T1-weighted image showing voxel location in periventricular WM (red box); spectral peaks: Cho, choline; Cr, creatine; Glx, glutamate and glutamine; ml, myo-inositol; NAA, N-acetyl aspartate. (d) Positron emission tomography (PET); image obtained using 18F-AV-45 (Florbetapir) tracer that allows for detecting amyloid plaque accumulation

and attention and the higher were clinical scores of anxiety and persistent symptoms. Furthermore, mTBI patients with PTH were shown to have decreased GM volume compared to mTBI patients without PTH (Burrowes et al., 2019). Cortical thickness has also been reported to be increased in the acute and subacute phase following mTBI, while it decreased in the long-term (Govindarajan et al., 2016; Santhanam et al., 2019; Wang et al., 2015). Increased cortical thickness in the acute phase following mTBI has been associated with prolonged recovery (i.e., number of days on which patients could not perform their usual activities) (Wang et al., 2015). Of note, a preliminary study provides initial evidence of sex-related differences in the acute phase following mTBI. That is, female patients have increased cortical thickness in the left caudal anterior cingulate gyrus (ACG), compared to men (Shao et al., 2018).

T1/T2-weighted MRI has proven to be sufficiently sensitive for detecting brain structural alterations associated with symptoms, both in the acute phase as well as during recovery following mTBI in humans. However, the pathophysiology and cellular processes

underlying these alterations remain to be elucidated. This information is necessary for a better understanding of the brain's structural alterations following mTBI. Therefore, studies linking neuroimaging findings to cellular processes in mTBI are of great value in translational research. This becomes possible through animal studies of mTBI that are combining neuroimaging and microscopy/histology.

Animal studies investigating brain structure following mTBI using neuroimaging are, nonetheless, still sparse. However, the existing studies confirm findings from human studies regarding decreased cortical thickness (Goddeyne et al., 2015; Wright et al., 2017) and brain regional volumes (Qin et al., 2018). Of note, animal studies also report symptoms comparable to those found in humans following mTBI. For example, awake CHI in mice induced acute neurological deficits (Meconi et al., 2018). A study on repeated mTBI found decreased volumes of the cortex and the hippocampus and increased volume of the lateral ventricles. The same study also found prolonged recovery time and worse balance (Qin et al., 2018). These studies indicate that animal models of mTBI are suitable to mimic

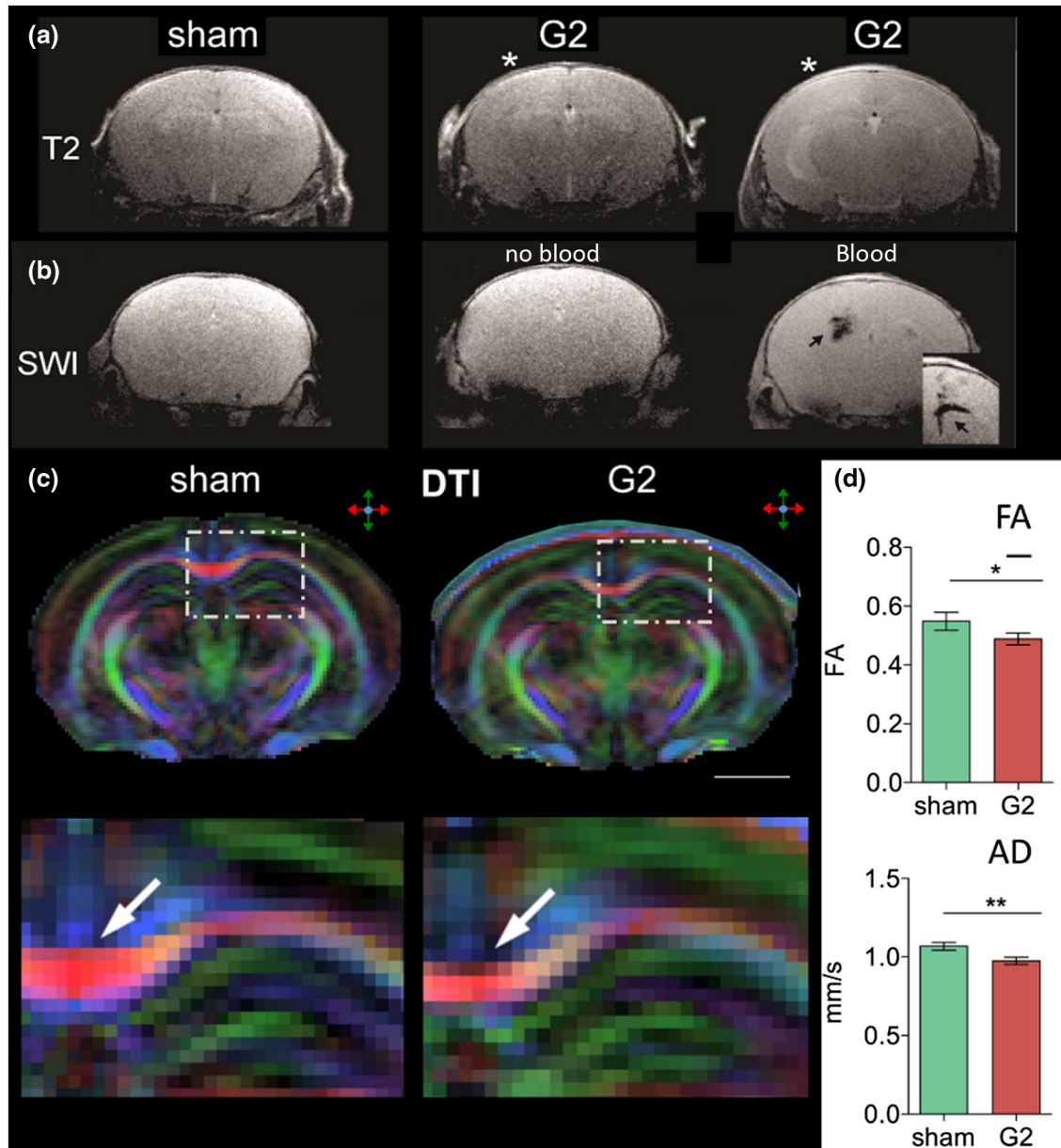

FIGURE 3 Neuroimaging techniques applied to mouse brains after Closed Head Injury with Long-term Disorders (CHILD), grade 2 (G2) (Rodriguez-Grande et al., 2018). (a) T2-weighted imaging, and (b) susceptibility-weighted imaging (SWI) 24 hr after CHILD G2. White asterisk indicates the site of impact. No major differences between injured and sham mice were visually observable on the T2-weighted images. However, in a subpopulation of mice, SWI showed micro-hemorrhages as indicated by the black arrows. (c) Diffusion tensor imaging (DTI) of sham and injured mice illustrates white matter (WM) damage 1 month after CHILD G2 in the corpus callosum (CC). White dashed rectangles in top panel correspond to the regions shown in higher magnification in the bottom panels. White arrows point to the medial CC where DTI parameters were quantified. Scale bar indicates 1.5 mm. (d) One month post-injury, injured mice showed significantly decreased fractional anisotropy (FA) and axial diffusivity (AD) compared to sham mice

human mTBI, which also suggests that neuroimaging findings may be comparable between humans and animals.

Importantly, a few animal studies of mTBI combined neuroimaging and histology. In a rodent model of repeated mTBI, juvenile rats were subjected to repeated weight drop impacts (Goddeyne et al., 2015). T2-weighted MRI performed 14 days after repeated mTBI revealed cortical atrophy. Specifically, cortical thickness directly below the impact zone was reduced by up to 46%. Immunostaining with the neuron-specific marker NeuN revealed

an overall loss of neurons within the motor cortex but no change in neuronal density. This likely explains the finding of reduced cortical thickness. Another study investigated the morphology of spared neurons in the mouse cortex 3 days after mTBI using a device to induce CCI (Gao & Chen, 2011). Although mTBI did not cause gross neuroanatomic changes in the brain, NeuN revealed neuron death in the injury epicenter. Furthermore, mTBI led to extensive dendrite degeneration and synapse reduction as shown by Golgi staining. This suggests that neuronal death is less common in the acute phase

following a single mTBI, while impairment of synaptic connections may already be present. This, in turn, could explain symptoms such as impaired cognitive function following mTBI.

With regard to sex differences, a study using a rat model of repeated mTBI found atrophy of the prefrontal cortex (PFC) to be greater in female rats, compared to male rats with mTBI and compared to controls (Wright et al., 2017). Furthermore, sex-dependent changes in brain expression of glial fibrillary acidic protein (GFAP), a marker for activation or injury of astroglia, myelin basic protein, a marker of myelin damage, and tau, a marker of axonal damage were reported. This suggests that inter-individual differences in brain structural alterations may be caused by differences in cellular processes in response to mTBI. Future studies need to investigate whether this is associated with the initial evidence of sex differences in brain structural alterations following mTBI in humans (for review on sex differences in sport-related mTBI see Koerte et al., 2020). Biomarkers of cellular structures, such as glia or myelin, in combination with neuroimaging measures may further our understanding of inter-individual differences in the recovery from mTBI.

In summary, brain structural alterations in humans have been confirmed by animal studies. Furthermore, findings from animal studies suggest that the underlying pathomechanism of structural alterations includes loss of neurons and loss of synapses. Future research is needed to determine whether and how different injury mechanisms lead to specific brain structural alterations, and how these alterations are related to the clinical presentation. Moreover, animal studies on long-term outcome following mTBI are needed. Finally, further research is needed to understand the underlying pathomechanisms of sex-related differences in recovery and outcome following mTBI.

3.2 | Diffusion magnetic resonance imaging

Diffusion tensor imaging (DTI) studies make it possible to assess the brain's microstructure. DTI quantifies the magnitude (diffusivity) and the direction (anisotropy) of water molecule diffusion (Assaf & Pasternak, 2008; Basser & Jones, 2002; Basser & Pierpaoli, 1996; Symms et al., 2004). Measures are often reported for either global WM and GM, or for brain regions as defined by regions of interest or specific WM tracts (i.e., tractography). DTI provides scalar measures, such as fractional anisotropy (FA), mean diffusivity (MD), axial diffusivity (AD), and radial diffusivity (RD). FA describes the directionality of diffusion. In locations where water can diffuse freely in all directions, such as CSF space, FA values are close to 0. This is called isotropic diffusion. In locations where water diffuses along a single main axis, such as in densely packed WM fiber tracts, FA values are close to 1. This is called anisotropic diffusion. MD describes the magnitude of the average diffusion along all three spatial axes. It represents the amount of diffusion in a given volume. AD describes the magnitude of diffusion along the main axis and has been interpreted as a measure of axonal integrity (Heckel et al., 2015). RD describes the magnitude of diffusion perpendicular to the main axis

(i.e., along the two radial/tangent axes). RD has been interpreted as a measure of the integrity of the myelin sheath (Heckel et al., 2015). Importantly, novel diffusion MRI techniques such as diffusion kurtosis imaging (DKI) and neurite orientation dispersion and density imaging (NODDI) are increasingly being used in neuroimaging studies. While DTI considers diffusion to be normally distributed, DKI is an extension to DTI that quantifies non-Gaussian distribution of water diffusion (Jensen & Helpert, 2010). It thus provides metrics such as mean kurtosis (MK), axial kurtosis (AK), and radial kurtosis (RK). NODDI can be used to estimate the microstructural complexity of dendrites and axons by providing a neurite density index (NDI) and an orientation dispersion index (ODI) (Churchill et al., 2017; Fukutomi et al., 2018). Moreover, novel analysis approaches such as fixel-based analysis (FBA) and two-tensor tractography are being applied to better characterize brain regions that are rich in crossing fibers (e.g., corona radiata) (Malcolm et al., 2010; Raffelt et al., 2017).

Many human studies observed and quantified alterations in diffusion properties following mTBI and reported associations with symptoms, neuropsychological functioning, and trajectory of recovery (for review see Shenton et al., 2012). One study reported reduced FA and increased MD in several WM tracts in patients 1 month after mTBI compared to controls. This study found that the higher MD in the uncinate fasciculus, the lower the performance in working memory. Similarly, the higher MD in the internal capsule, the lower the individual's processing speed. In the same study, higher FA in the uncinate fasciculus was associated with better performance in the Mini Mental State Examination (Xiong et al., 2014). Another study reported higher RD in the corpus callosum (CC) (Dailey et al., 2018). Increased RD was associated with higher levels of aggression in patients with mTBI 6 or 12 months post-injury compared to controls. While WM alterations were observed in various regions and tracts of the brain, alterations of the CC have most often been reported. In fact, a meta-analysis of 13 mTBI studies with humans showed that the posterior part of the CC seems to be particularly vulnerable to mTBI (Aoki et al., 2012). McAllister et al. (2012) ascribed the susceptibility of the CC to mTBI to its vulnerability for stretch and strain after head impacts. Using computational models, it was later demonstrated that the CC is indeed among the brain regions most susceptible to strain (Ghajari et al., 2017). Finally, DTI provides initial evidence on sex differences. Male mTBI patients were shown to have significantly decreased FA values in the left and right uncinate fasciculus compared to female patients and controls (Fakhran et al., 2014).

Taken together, these studies suggest increased diffusivity and less directed or organized diffusion in the WM following mTBI. However, the interpretation of diffusion measures remains challenging as they represent many different structures and types of cells within a given voxel. A decrease in FA, for example, may occur due to injury of myelin and/or axons (Shenton et al., 2012). Yet, it may also indicate regenerative, neurodegenerative, and/or neuroinflammatory processes.

Animal studies also report diffusion abnormalities following mTBI, albeit earlier post-injury than in human studies. Some studies

used diffusion MRI in combination with histology to compare different animal models of mTBI. For example, one study compared alterations after mTBI due to FPI and due to a CCI device over 7 days (Obenaus et al., 2007). While the CCI device led to a slow increase in apparent diffusion coefficient (ADC) and T2 signal with only moderate glial changes in the hippocampus, the FPI model resulted in reduction of ADC and gliosis. This suggests that different animal models of mTBI may lead to different pathologies and, thus, that results cannot be compared without caution. Moreover, results suggest that CCI may produce less severe injury than FPI. Another study compared results of mTBI due to CHI of two severity grades in mice using T2-weighted MRI, DTI, and immunohistochemistry (Rodriguez-Grande et al., 2018). Thirty days post-injury, FA and AD were significantly lower in the CC in the group of more severe mTBI compared to the less severe mTBI and the control group. Furthermore, both mTBI groups showed increased GFAP levels at 1 day, and signs of anxiety at 30 days post-injury. In the more severe mTBI group, increase in T2 signal was indicative of WM edema, and immunoglobulin G extravasation of blood–brain barrier damage. The less severe mTBI group, on the other side, showed decreased T2 signal and increased levels of astrocytic water channel aquaporin-4 at 1 day post-injury. This suggests differences in pathology in mTBI of animal models with similar injury mechanism but different severities. More specifically, even the mildest forms of TBI may lead to neuroinflammation and anxiety symptoms, more severe cases of mTBI may lead to blood–brain barrier damage and edema, and there may be a dose–response relationship in FA and AD in the CC following mTBI.

One study using a device to induce CCI in rats reported WM alterations to be most pronounced 1 week post-injury followed by a return to baseline after 2 weeks (Hoogenboom et al., 2019). More specifically, in the genu of the CC, FA was increased, and RD and MD were decreased. Interestingly, conventional anatomical MRI as well as hematoxylin and eosin staining appeared normal, highlighting the sensitivity of DTI to detect subtle structural abnormalities. Several studies reported abnormalities in diffusion imaging and associations with signs of neuroinflammation and gliosis. For example, one study found lower FA in the ipsilateral infralimbic area, and lower MD in the ipsilateral dentate gyrus 30 days after mTBI due to CHI. Increased GFAP levels were observed up to 30 days post-injury in the ipsilateral somatosensory cortex, the initial site of the impact (Clément et al., 2020). The morphology of GFAP positive cells was significantly altered in several regions up to 7 days post-injury. In the dentate gyrus, the lower FA, the longer were glia cell processes. Another study examined rats up to 7 days after mTBI induced by a CCI device using DTI, DKI, and immunohistochemistry (Zhuo et al., 2012). DTI showed changes in MD and FA in several brain regions already 2 hr post-injury. These changes returned to baseline at 7 days post-injury. Increased MK was observed at 7 days post-injury while no other changes in diffusion parameters were observed. Increased MK was associated with astrogliosis as shown by immunohistochemistry. These findings suggest that DKI is sensitive to microstructural changes associated with astrogliosis that could be missed by conventional DTI measures. Another study on weight

drop-induced mTBI found significantly lower MD in the hippocampus, and lower RD and radial extra-axonal diffusivity in the cingulum 1 week post-injury (Braeckman et al., 2019). In the hippocampus, the higher FA at 1 day post-injury and the higher RD, AK, RK, and MK at 3 months, the higher were GFAP levels at 3 months indicating astrogliosis. In addition, the higher MD, RD, AK, and MK at 3 months post-injury, the lower were neurofilament levels at 3 months indicating axonal injury. Another study reported a significant decrease in MD and RD in the cortex 3 and 5 days after weight drop mTBI as compared to baseline (Singh, Trivedi, Devi, et al., 2016). Rats with mTBI showed significantly higher levels of the inflammatory cytokines tumor necrosis factor α at 4 hr and interleukin-10 1 day post-injury compared to controls. The number of GFAP positive cells in the cortex was significantly increased 3 and 5 days post-injury compared to controls. In the cortex, the lower MD, AD, and RD the more GFAP positive cells were observed. Together, these studies highlight the sensitivity of DTI and DKI to detect WM damage after mTBI. Moreover, they indicate that WM damage after mTBI is associated with neuroinflammation as shown by glial activation and increased cytokine levels as well as axonal injury.

While difficult to study in humans, animal models provide the opportunity to repeat injury in set time frames. This may help to better understand repeated injury in humans (e.g., in intimate partner violence where mTBI often occurs repeatedly). While the above-mentioned studies on single mTBI suggest that most WM abnormalities occur within days following mTBI, a repeated mTBI model in mice reported abnormalities up to 42 days post-injury (Yu et al., 2017). More specifically, cortical regions under the impact site (M1–M2, ACG) showed reduced AD at 3, 6, and 42 days post-injury. In the CC, only FA showed a significant decrease 42 days post-injury. Pathological evaluation revealed microglial activation in both the CC and cortex at 42 days post-injury. Furthermore, the more pronounced cortical microglial activation, the lower was cortical AD. Another study combined DTI with myelin and Nissl staining 3 and 28 days after mild FPI in rats (San Martín Molina et al., 2020). In the acute phase post-injury, FA, MD, and AD were decreased in both WM and GM areas at the primary lesion site. In the subacute phase, decreases in FA and/or AD remained only in the CC, external capsule, and internal capsule. Histology revealed axonal damage and gliosis throughout the brain in both WM and GM. Furthermore, one study found increased RD in the CC 60 days following repeated mTBI via a CCI device in rats (Donovan et al., 2014). Transmission electron microscopy showed increased axon calibers and myelin sheath abnormalities. Another study found a reduction of AD and MD in the CC and external capsule of mice 7 days after mTBI (Bennett et al., 2012). In addition, the higher relative anisotropy at 7 days, the higher was the degree of silver staining indicating protein aggregation. Another study used DTI and susceptibility-weighted imaging in mice 1 day and 1 week after repeated mild CHI (Robinson et al., 2017). Lower AD in several WM regions, and focal cortical micro-hemorrhages were found 1 week post-injury. These abnormalities were associated with a significant increase in microglia. Furthermore, microgliosis was accompanied by alterations in tumor necrosis factor α receptor

messenger ribonucleic acid levels in the hippocampus and cortex. This suggests diffusion abnormalities in association with neuroinflammation also in the context of repeated mTBI.

With regard to sex differences, while the above-mentioned study using a rat model of repeated mTBI found atrophy of the PFC to be greater in female rats, male rats exhibited reduced AD and curvature in the CC (Wright et al., 2017). Another study subjected adolescent mice to repeated mTBI using a lateral impact model (Eyolfson et al., 2020). T2-weighted MRI and DTI were performed in males, and motor assessment, behavioral testing, and histopathological analysis in males and females. Five mTBIs caused significant motor deficits, and larger volumes of the cortex, hippocampus, and CC. DTI revealed significantly lower FA and higher ADC, AD, and RD in several brain regions. Males performed worse in motor assessments, whereas both sexes showed dysfunction in learning and memory. Pathological evaluation showed a global reduction of microglia in male but not female mice. There was a significant increase in macrophages within 1 hr post-injury in male mice whereas macrophage infiltration peaked at 6 hr in females. Both males and females showed significant increases in T-cell invasion at 1 and 3 days post-injury, with males showing even more infiltration. These studies link volumetric and microstructural alterations to neuroinflammation in male mice following repeated mTBI. In addition, they suggest sex-specific differences in neuroinflammatory response.

In summary, DTI is highly sensitive to brain microstructural alterations following mTBI. However, the interpretation of diffusion measures remains challenging. Animal models using both, diffusion imaging and histological evaluation point to diffusion abnormalities due to neuroinflammation and glial activation, reduced axonal diameter, and myelin sheath abnormalities.

3.3 | Magnetic resonance spectroscopy

Magnetic resonance spectroscopy (MRS) studies make possible the assessment of brain metabolism by obtaining signals of metabolites either in the whole brain or specific voxels of interest (Lin, Liao, et al., 2012; Soares & Law, 2009). The most commonly measured metabolites in the study of mTBI include lactate (Lac, a measure of hypoxia), N-acetyl-aspartate (NAA, a measure of neuronal viability), glutamate (Glu) and glutamine (Gln) and both together (Glx, a measure of excitatory neurotransmission), creatine (Cr, a marker of cerebral energetics), choline (Cho, a measure of axonal injury and inflammation), and myo-inositol (ml, a measure of glia cell activation and inflammation) (Lin, Liao, et al., 2012). Cr is typically collected as an internal reference for the measurement of other metabolite signal peaks, with metabolites often being reported as ratios with Cr as the denominator (Lin, Liao, et al., 2012). Chemical exchange saturation transfer (CEST) imaging is another MR technique that can measure various metabolites such as Glu (Mao et al., 2019), glucose (Tu et al., 2018), amides (Zhang et al., 2017), or protons/pH (Ellingson et al., 2019) by magnetically labeling exchangeable protons on the metabolites and transferring them to the water protons. This has the

advantage of providing high resolution and whole brain metabolite measures. It could thus potentially serve as a complementary technique to MRS or positron emission tomography (PET).

Human MRS studies have found abnormalities in metabolite concentrations following mTBI and associations with neuropsychological abnormalities (for review see Lin, Tran, et al., 2012). Several studies reported reduced NAA as well as reduced NAA/Cr and NAA/Cho ratios between 10 hr and 3 days following mTBI (Johnson et al., 2012; Sivák et al., 2014; Veeramuthu et al., 2018), suggesting an early decrease in axonal viability. One study found reduced NAA in the left frontal lobe and NAA/Cr in the right frontal lobe to be associated with worse performance in several cognitive tests (Sivák et al., 2014). Importantly, a second mTBI prolonged the time of NAA return to baseline by 15 days (Vagnozzi et al., 2008). Another study assessed metabolite concentrations in a supraventricular tissue slab in patients up to 1 month after mTBI (Yeo et al., 2011). WM concentrations of Cr and phosphocreatine (PCr) as well as Glx were elevated in the mTBI group compared to controls, while GM concentrations of Glx were reduced. Partial normalization of these metabolites and NAA occurred within days post-injury. Another study found higher levels of Cr in the supraventricular WM and CC to be predictive of executive function and emotional distress (Gasparovic et al., 2009). Furthermore, changes in neurotransmitter levels of Glu and gamma-aminobutyric acid (GABA) were reported following mTBI. In the PFC, Glu concentrations were lower in the mTBI group compared to controls at 72 hr post-injury, and GABA concentrations were lower in the mTBI group at 72 hr and 2 weeks (Yasen et al., 2018). A study using GluCEST in patients with acute mild to moderate TBI reported significantly increased Glu in acute TBI and a strong correlation with cognitive outcome as assessed by the Montreal Cognitive Assessment 1 month post-injury (Mao et al., 2019). Notably, GluCEST performed better than MRS in predicting cognitive outcome after TBI. Another study used CEST to study cerebral acidosis in patients with mild to severe TBI (Ellingson et al., 2019). In areas of T2 hyperintensity or edema, CEST showed significant acidosis (i.e., increase in proton signal). The degree of acidosis was strongly correlated with the severity of TBI at the time of MRI and outcome at 6 months post-injury.

MRS has shown to be sensitive to changes in brain biochemistry already hours following mTBI. It has thus been referred to as "virtual biopsy" (Lin, Tran, et al., 2012). In fact, it has been argued that MRS should be used more often in studies on mTBI (Bartnik-Olson et al., 2020). However, animal studies including histopathological assessments are needed to allow for better interpretation of MRS findings in mTBI based on the underlying cellular processes.

Studies on MRS in animals confirm findings from human studies regarding alterations in several metabolite concentrations hours to a few days after mTBI (Signoretti et al., 2010; Singh, Trivedi, Haridas, et al., 2016). One study examined rabbits 1, 6, and 24 hr after they sustained different severities of TBI via weight drop (Xiao et al., 2017). In the mTBI cohort, the NAA/Cr ratio in the ipsilateral cortex was reduced by 13% at 1 hr, and by 25% at 24 hr post-injury. Furthermore, the Cho/Cr ratio in the ipsilateral

cortex was reduced by 11% at 1 hr, and by 25% at 6 hr, and increased slightly at 24 hr post-injury. Pathological evaluation in one rabbit revealed mild cerebral contusion, accompanied by a small amount of subarachnoid hemorrhage. Furthermore, light microscopic evaluation showed neuronal swelling and brain edema. According to the authors, reduced NAA may have been caused by temporary neurological dysfunction, and reduced Cho by cell membrane damage. They conclude that reduced NAA is consistent with the microscopic findings. Using a weight drop model of mTBI in rats, one study reported transient alterations of Cr, PCr, NAA, adenosine triphosphate (ATP), adenosine diphosphate (ADP), and phosphatidylcholine (PC) post-injury (Signoretti et al., 2010). More specifically, a reversible decrease in all metabolites but PC was observed, with minimal values 24 to 48 hr post-injury. Additionally, an increase in the NAA/Cr ratio and a decrease in the NAA/PC ratio were observed. Similarly, another study found significant decreases in PCr, NAA, and total Cho that is thought to reflect deficits in mitochondrial bioenergetics (Lyons et al., 2018). Isolation of synaptic mitochondria demonstrated that deficits in mitochondrial respiration were primarily neuronal. Another MRS study has examined mTBI in younger rats, thus providing a proxy for the effects of mTBI on children and adolescents. It used 18 day old male rats and a CCI device of mTBI (Fidan et al., 2018). Their results showed reduced NAA and increased ml reflecting neuronal damage and glial response 7 days after injury. Further repeated impacts exacerbated the NAA changes. DTI detected decreased anisotropy and increased diffusivity in several WM regions. In addition, there was an accumulation of amyloid precursor protein in the external capsule after single and repeated mTBI. Together, these findings point toward damage of neurons and inflammation following mTBI.

Another study using a weight drop model of mTBI in rats reported reduced taurine/total Cr levels in the cortex 5 days post-injury (Singh, Trivedi, Haridas, et al., 2016). Additionally, injured rats showed mTBI-induced anxiety-like behavior with normal cognition. The authors conclude that this mTBI model may closely mimic human mTBI with anxiety-like behavior and normal cognition. Reduced cortical taurine levels may provide a putative neurometabolic basis of anxiety-like behavior following mTBI. Another MRS study evaluated the association between GABA and Glu levels in the PFC, amygdala, and hippocampus and fear conditioning after mild CCI (Schneider et al., 2016). Mice with mTBI displayed enhanced acquisition and delayed extinction of fear conditioning. Eight days post-injury, before fear conditioning, GABA was increased in the PFC. In animals receiving fear conditioning and mTBI, Glu trended toward an increase and the GABA/Glu ratio decreased in the ventral hippocampus at 25 days post-injury, whereas GABA and GABA/Glu decreased in the dorsal hippocampus. Finally, it should be noted that various experimental animal studies have highlighted neurotransmitter alterations, including glutamatergic, adrenergic, and cholinergic systems following mTBI (for review see Giza & Hovda, 2001). This is likely directly related to brain functional alterations post-injury.

While there are no animal studies on CEST specifically in mTBI, in a weight drop model of TBI in rats, glucose CEST showed reduced

glucose uptake in the cortex and CC at 2 weeks post-injury that was confirmed by glucose autoradiography (Tu et al., 2018).

In summary, MRS has yielded comparable results in human and animal mTBI studies. However, more studies combining MRS and histopathological evaluations in animal mTBI are needed for better interpretation of biochemical alterations following mTBI. Also, more animal studies using CEST are needed to assess its value for translational research purposes in mTBI.

3.4 | Positron emission tomography

PET relies on the use of radioactive tracers such as fluorodeoxyglucose (FDG) or Flortetapir that are detected via gamma cameras. The tracers deposit in regions with, for example, increased metabolism or tau protein aggregation and are therefore valuable for the assessment of brain function, degeneration, and tauopathies.

In humans, FDG-PET revealed impaired cerebral glucose metabolism primarily in the chronic phase following mTBI. In a study with chronic mTBI in boxers, reduced glucose metabolism was detected in the frontal lobe, the posterior cingulate gyrus, and the cerebellum using FDG-PET (Provenzano et al., 2010). While the head impact exposure is not specified, boxers are likely to be exposed to repetitive head impacts and suffer from multiple mTBI. Another study found alterations in glucose metabolism in several regions of the frontal and temporal lobes, and the CC up to 5 years post-injury (Gross et al., 1996). Impaired glucose metabolism was associated with the overall number of clinical complaints and impairment in memory, executive functioning, language, and perception. PET has also been used to examine amyloid- β ($A\beta$) accumulation following mTBI. Increased levels of $A\beta$ have been detected as early as 2 hr post-injury in autopsy studies of patients who died through their TBI (Ikonovic et al., 2004). Six years after mTBI, increases in $A\beta$ accumulation and allele frequency of apolipoprotein E4 were detected in patients with cognitive impairment, compared to healthy controls (Yang et al., 2015).

In human mTBI, PET studies have provided initial valuable evidence on impaired glucose metabolism as well as $A\beta$ accumulation in the chronic phase following mTBI. These findings may to some extent explain brain functional alterations in the long term and provide a possible link to accelerated cognitive decline following mTBI (Graham & Sharp, 2019). However, the exact mechanisms remain unclear. Importantly, PET is typically not part of clinical or research neuroimaging protocols following mTBI. Also due to the use of radiation through radioactive tracers, PET studies in humans are rare. Moreover, PET lacks spatial resolution and allows no conclusions on the exact locations of abnormalities or, even less so, the underlying cellular processes.

Similar as in humans, studies on PET in animal mTBI are sparse. Using FDG-PET, one animal study on weight drop-induced mTBI found alterations in glucose metabolism over a 3-month period post-injury (Vallez Garcia et al., 2016). Increased uptake was detected in the medulla, decreased uptake in the globus pallidus, striatum, and

thalamus. In addition, using PK11195-PET, the authors detected neuroinflammation in various brain regions, including the globus pallidus and striatum up to 12 days post-injury. The overlap in brain regions suggests a link between reduced glucose uptake and neuroinflammation. Another study used FDG-PET prior to injury and up to 16 days after mild FPI in combination with histology (Selwyn et al., 2013). Glucose uptake was significantly reduced in both hemispheres 3 hr to 5 days post-injury compared to controls. Areas of reduced glucose uptake were associated with regions of glial activation and axonal damage. However, no significant neuronal loss or gross tissue damage was observed. In another study on FDG-PET, rats were subjected to repeated mTBI with a latency of 1, 5, or 15 days between injuries (Selwyn et al., 2016). Repeated mTBI with latencies of 1 and 5 days showed significant alterations in glucose uptake, as well as increased levels of GFAP and the microglia marker ionized calcium-binding adaptor molecule 1. Alterations were lower in single mTBI or repeated mTBI with a latency of 15 days. These findings suggest that vulnerability after a second impact may be highest a few days after the first injury. Another study examined mice 12 and 24 weeks after they had been subjected to a CCI device or FPI model of mTBI, using A β -PET and immunohistochemistry (Zyśk et al., 2019). The injured mice showed a late upregulation of reactive gliosis, which concurred with a more pronounced A β pathology compared to healthy mice. In addition, injured mice demonstrated significantly worse performance on the Morris water maze test. This suggests that the delayed gliosis may be a link between mTBI and cognitive decline/dementia in the long term. However, further studies, both experimental and in humans, are required to explain how chronic neurodegeneration is linked to mTBI.

In summary, while PET has mainly been applied to investigate changes in humans following mTBI several years post-injury, in animal studies, PET was used up to 6 months post-injury. Despite this lack of comparability between species, animal PET may be a valuable tool for translational research in mTBI. Moreover, the use of radiation in PET limits its research application in humans. However, this limitation does not apply to animal studies. More animal studies with PET and histopathological evaluation are needed to better explain neuroimaging findings in humans.

4 | DISCUSSION

4.1 | Translational neuroimaging in mild TBI

In humans, mTBI is a heterogeneous condition. Both acute symptoms and trajectory of recovery vary greatly between patients, for example, across the age range and between females and males. Moreover, differences in injury mechanism include mTBI due to falls, traffic accidents, assault, or sport-related accidents. In addition, the force and localization of impact as well as comorbidities vary considerably in human mTBI. In animal models, however, parameters like injury mechanism, force, and localization of impact can be precisely defined, thereby minimizing confounds. Furthermore, in animals,

pre-injury neuroimaging is feasible, thus providing valuable insight in brain alterations over time.

Advanced neuroimaging techniques have the potential for capturing morphometric, microstructural, neurochemical, and metabolic changes that occur acutely and during recovery following mTBI. Histology allows for characterizing abnormalities on a microscopic level following mTBI. It thus has the potential for detecting the cellular processes underlying neuroimaging abnormalities, such as neuronal death, reduced connectivity, and gliosis. In humans, except for *post-mortem* studies, assessment of the brain is only possible *in vivo* and non-invasively. In animal models of mTBI, however, the combination of neuroimaging as well as histopathological evaluations post-injury is feasible. In translational neuroimaging of mTBI, animal studies therefore combine neuroimaging and histopathological evaluations to help interpret neuroimaging findings in human mTBI.

In T1/T2-weighted MRI, animal studies have confirmed brain structural alterations observed in humans, suggesting that animal models of mTBI may be comparable to human mTBI. Histology has provided insight that the underlying pathomechanisms of structural alterations may include loss of neurons and loss of synapses. In DTI, animal studies have confirmed DTI to be sensitive enough to detect subtle microstructural abnormalities following mTBI. Histology has provided insight that the underlying pathomechanisms of diffusion alterations may include glial activation, reduced axonal diameter, and myelin sheath abnormalities. In MRS, animal studies have also yielded comparable results as human studies in mTBI, such as reduced NAA, increased Cr or PCr, and neurotransmitter abnormalities. However, the underlying cellular processes remain to be elucidated as translational studies combining MRS and histology are sparse. Finally, in PET, animal studies have confirmed metabolic abnormalities in the long-term following mTBI. However, studies combining PET and histology are also sparse.

4.2 | Limitations

The “translation” between animal and human mTBI relies on the quality of animal models used to induce mTBI (Bruce et al., 2015) and their comparability with mTBI in humans. Differences in anatomy and physiology of rodent and human brains impede the comparison of neuroimaging data from humans and rodents. Notable differences include brain geometry, craniospinal angle, gyral complexity, and WM to GM ratio (Laurer & McIntosh, 1999; Morales et al., 2005; Xiong et al., 2013). In humans, the Glasgow Coma Scale (GCS) serves as primary mean for the assessment of trauma severity. The GCS has very limited prognostic value particularly with regard to the milder spectrum of brain injury (Daneshvar et al., 2011; Daneshvar, Riley, et al., 2011; Koerte et al., 2012). Furthermore, there is a lack of consensus concerning a scoring system for injury severity in animal models of TBI (Bruce et al., 2015). In fact, studies using animal models of TBI often do not specify injury severity. Moreover, behavioral characteristics are challenging to compare between species. This is also the case for conditions associated with

mTBI in humans, such as psychiatric symptoms or long-term sequelae like neurodegenerative disease (e.g., chronic traumatic encephalopathy) (Borghans & Homberg, 2015; McAteer et al., 2017; Tucker et al., 2017). Finally, while neuroimaging in rodents has also provided insight into differences in acute, subacute, and chronic sequelae of mTBI, comparing time scales between species may be challenging as well. Nevertheless, animal studies and translational neuroimaging in mTBI furthers our understanding of the pathophysiology of mTBI. This may pave the way for identifying objective biomarkers for the purpose of developing more targeted treatment options.

4.3 | Future perspectives

In general, translational neuroimaging studies are needed to further our understanding of the pathophysiology of mTBI. There are perhaps three specific areas of research to be particularly considered: (a) the application of multimodal imaging, (b) the study of sex differences, and (c) the use of artificial intelligence (AI) in the analyses of data.

Multimodal neuroimaging is defined as the combination of neuroimaging data from different modalities, such as structural imaging (e.g., T1/T2-weighted MRI, DTI), biochemistry (e.g., MRS), and metabolism (e.g., PET) (Tulay et al., 2019). It may therefore provide additional information in the study of mTBI. For example, in one fMRI study, mTBI patients with persistent symptoms showed increased activation in the ACG, as well as lower activation in the default mode network, the temporal cortex, and the PFC (Dean et al., 2015). The same study showed that fMRI changes were stronger, the lower FA in the CC and anterior WM, and the lower the Cr concentrations in the in PFC. This indicates a link between structural, neurochemical, and functional neuroimaging alterations following mTBI. Two studies used multimodal neuroimaging to evaluate the temporal evolution of abnormalities in structural and functional imaging, as well as behavior. In one study on mice up to 14 days after mild CHI, behavioral deficits were seen until 7 days post-injury while DTI, NODDI, and fMRI showed abnormalities also at 14 days post-injury (To & Nasrallah, 2021). Similarly, another study on rats up to 30 days after mild FPI detected cognitive impairment at 3 days while structural imaging showed abnormalities up to 30 days post-injury (Wright et al., 2016). Blood proteomics showed significantly higher levels of ceruloplasmin indicating neuroinflammation and metabolic abnormalities, and neurofilament heavy chain indicating axonal injury at 1 day post-injury. Moreover, injured rats had significantly lower levels of vascular endothelial growth factor, a stimulator of angiogenesis and neurogenesis at 7 and 30 days, and, surprisingly, lower levels of tau, a marker of axonal injury, at 7 days post-injury. Future studies should validate multimodal imaging approaches in human mTBI using animal models. More specifically, it needs to be elucidated, to what extent multimodal neuroimaging can explain the pathophysiology of mTBI, and what sequences are most useful.

The literature on sex differences is still sparse. In most animal models of mTBI, sex differences are not regarded. In fact, male

animals are often chosen by default. However, there is evidence for sex differences in symptoms and outcome of mTBI in both animals and humans concerning working memory, behavior, and brain structural integrity (Hsu et al., 2015; Wright et al., 2017; for review on sex differences in sport-related mTBI see Koerte et al., 2020). There is also evidence that mTBI outcomes in females may be linked to the hormonal profile at time of injury (i.e., follicular vs. luteal phase of the menstrual cycle) (Wunderle et al., 2014). Future studies should ideally include a measurement of hormonal profiles, with the aim of directly associating hormone levels at time of injury with clinical outcome. While the menstrual cycle in rodents takes around 4 to 5 days (Byers et al., 2012) and may allow no comparison to humans, the menstrual cycle in pigs has been shown to take up to 24 days (Soede et al., 2011). Pig models of mTBI may therefore be more suitable for the study on sex differences in mTBI.

Furthermore, AI allows for the integration of vast amounts of data such as patients' demographic information, medical history, neuropsychological assessment scores, and neuroimaging measures. More specifically, pattern recognition techniques make possible detecting abnormalities in the data, and predictive modeling makes possible predicting further disease sequelae and outcome. The application of AI to neuroimaging data has thus been referred to as "translational neuroimaging 2.0" (Woo et al., 2017). To date, AI has mainly been applied to more severe forms of human TBI (Hale et al., 2018). However, in one study in retired athletes, a classification model detected former sport-related mTBI with up to 93% sensitivity and 87% specificity by combining diffusion measures with MRS, volumetric measures, behavioral data, and genetic markers (Tremblay et al., 2017). Integrating vast amounts of patient data holds promise to predict disease sequelae and identify those at high risk for persisting symptoms following mTBI. However, the more subtle the data abnormalities in mTBI patients, the more advanced AI models and the more data may be required to achieve high performance.

5 | CONCLUSION

Advanced neuroimaging has the potential for capturing brain morphometric, microstructural, biochemical, and metabolic abnormalities following mTBI. However, translational studies are needed for the interpretation of human neuroimaging findings with respect to the underlying pathophysiological processes. To date, the main neuroimaging findings in human mTBI are alterations in volumetry and cortical thickness, WM microstructure, neurochemical concentrations, and brain metabolism. Animal studies confirmed many of these findings. Furthermore, they suggest that structural alterations may be due to loss of neurons and loss of synapses, and that diffusion and metabolic abnormalities may be due to neuroinflammation and axonal injury. Future studies should (a) address the gap of missing studies combining neuroimaging and histopathological evaluation in mTBI, (b) integrate neuroimaging measures in multimodal approaches, (c) focus on sex differences, and (d) apply modern AI algorithms. This will pave the way toward a better understanding of

the pathophysiology of mTBI and individual disease sequelae as well as targeted treatment options.

CONFLICT OF INTEREST

The authors declare no conflict of interest related to the present work.

AUTHOR CONTRIBUTIONS

Conceptualization, T.L.T.W., N.S., and I.K.K.; *Investigation*, T.L.T.W. and N.S.; *Writing – Original Draft*, T.L.T.W., N.S., and I.K.K.; *Writing – Review & Editing*, T.L.T.W., N.S., E.M.B., K.E.U., K.R.S., N.P., M.E.S., A.P.L., and I.K.K.; *Visualization*, T.L.T.W., E.M.B., and K.E.U.; *Supervision*, I.K.K.

PEER REVIEW

The peer review history for this article is available at <https://publons.com/publon/10.1002/jnr.24840>.

ORCID

Nico Sollmann  <https://orcid.org/0000-0002-8120-2223>

Elena M. Bonke  <https://orcid.org/0000-0002-8547-7283>

Nikolaus Plesnila  <https://orcid.org/0000-0001-8832-228X>

Inga K. Koerte  <https://orcid.org/0000-0003-1281-9286>

REFERENCES

- Alexander, M. P. (1995). Mild traumatic brain injury: Pathophysiology, natural history, and clinical management. *Neurology*, 45(7), 1253–1260. <https://doi.org/10.1212/WNL.45.7.1253>
- Aoki, Y., Inokuchi, R., Gunshin, M., Yahagi, N., & Suwa, H. (2012). Diffusion tensor imaging studies of mild traumatic brain injury: A meta-analysis. *Journal of Neurology, Neurosurgery and Psychiatry*, 83(9), 870–876. <https://doi.org/10.1136/jnnp-2012-302742>
- Assaf, Y., & Pasternak, O. (2008). Diffusion tensor imaging (DTI)-based white matter mapping in brain research: A review. *Journal of Molecular Neuroscience*, 34(1), 51–61. <https://doi.org/10.1007/s12031-007-0029-0>
- Bartnik-Olson, B. L., Alger, J. R., Babikian, T., Harris, A. D., Holshouser, B., Kirov, I. I., Maudsley, A. A., Thompson, P. M., Dennis, E. L., Tate, D. F., Wilde, E. A., & Lin, A. (2020). The clinical utility of proton magnetic resonance spectroscopy in traumatic brain injury: Recommendations from the ENIGMA MRS working group. *Brain Imaging and Behavior*. <https://doi.org/10.1007/s11682-020-00330-6>
- Basser, P. J., & Jones, D. K. (2002). Diffusion-tensor MRI: Theory, experimental design and data analysis—A technical review. *NMR in Biomedicine*, 15(7–8), 456–467. <https://doi.org/10.1002/nbm.783>
- Basser, P. J., & Pierpaoli, C. (1996). Microstructural and physiological features of tissues elucidated by quantitative-diffusion-tensor MRI. *Journal of Magnetic Resonance, Series B*, 111(3), 209–219. <https://doi.org/10.1006/jmrb.1996.0086>
- Bazarian, J. J., Wong, T., Harris, M., Leahey, N., Mookerjee, S., & Dombrov, M. (1999). Epidemiology and predictors of post-concussive syndrome after minor head injury in an emergency population. *Brain Injury*, 13(3), 173–189. <https://doi.org/10.1080/026990599121692>
- Bennett, R. E., Mac Donald, C. L., & Brody, D. L. (2012). Diffusion tensor imaging detects axonal injury in a mouse model of repetitive closed-skull traumatic brain injury. *Neuroscience Letters*, 513(2), 160–165. <https://doi.org/10.1016/j.neulet.2012.02.024>
- Bigler, E. D. (2008). Neuropsychology and clinical neuroscience of persistent post-concussive syndrome. *Journal of the International Neuropsychological Society*, 14(1), 1–22. <https://doi.org/10.1017/s135561770808017x>
- Borg, J., Holm, L., Peloso, P. M., Cassidy, J. D., Carroll, L. J., von Holst, H., Paniak, C., Yates, D., & WHO Collaborating Centre Task Force on Mild Traumatic Brain Injury. (2004). Non-surgical intervention and cost for mild traumatic brain injury: Results of the WHO Collaborating Centre Task Force on Mild Traumatic Brain Injury. *Journal of Rehabilitation Medicine*, 36, 76–83. <https://doi.org/10.1080/16501960410023840>
- Borghans, B., & Homberg, J. R. (2015). Animal models for posttraumatic stress disorder: An overview of what is used in research. *World Journal of Psychiatry*, 5(4), 387–396. <https://doi.org/10.5498/wjp.v5.i4.387>
- Braeckman, K., Descamps, B., Pieters, L., Vral, A., Caeyenberghs, K., & Vanhove, C. (2019). Dynamic changes in hippocampal diffusion and kurtosis metrics following experimental mTBI correlate with glial reactivity. *Neuroimage Clinical*, 21, 101669. <https://doi.org/10.1016/j.nicl.2019.101669>
- Bruce, E. D., Konda, S., Dean, D. D., Wang, E. W., Huang, J. H., & Little, D. M. (2015). Neuroimaging and traumatic brain injury: State of the field and voids in translational knowledge. *Molecular and Cellular Neurosciences*, 66(Pt B), 103–113. <https://doi.org/10.1016/j.mcn.2015.03.017>
- Burrowes, S. A. B., Rhodes, C. S., Meeker, T. J., Greenspan, J. D., Gullapalli, R. P., & Seminowicz, D. A. (2019). Decreased grey matter volume in mTBI patients with post-traumatic headache compared to headache-free mTBI patients and healthy controls: A longitudinal MRI study. *Brain Imaging and Behavior*, 14(5), 1651–1659. <https://doi.org/10.1007/s11682-019-00095-7>
- Byers, S. L., Wiles, M. V., Dunn, S. L., & Taft, R. A. (2012). Mouse estrous cycle identification tool and images. *PLoS ONE*, 7(4), e35538. <https://doi.org/10.1371/journal.pone.0035538>
- Cassidy, J. D., Carroll, L. J., Peloso, P. M., Borg, J., von Holst, H., Holm, L., Kraus, J., Coronado, V., & WHO Collaborating Centre Task Force on Mild Traumatic Brain Injury. (2004). Incidence, risk factors and prevention of mild traumatic brain injury: Results of the WHO Collaborating Centre Task Force on Mild Traumatic Brain Injury. *Journal of Rehabilitation Medicine*, 36, 28–60. <https://doi.org/10.1080/16501960410023732>
- Cernak, I. (2005). Animal models of head trauma. *NeuroRx*, 2(3), 410–422. <https://doi.org/10.1602/neurorx.2.3.410>
- Churchill, N. W., Caverzasi, E., Graham, S. J., Hutchison, M. G., & Schweizer, T. A. (2017). White matter microstructure in athletes with a history of concussion: Comparing diffusion tensor imaging (DTI) and neurite orientation dispersion and density imaging (NODDI). *Human Brain Mapping*, 38(8), 4201–4211. <https://doi.org/10.1002/hbm.23658>
- Clément, T., Lee, J. B., Ichkova, A., Rodriguez-Grande, B., Fournier, M.-L., Aussudre, J., Ogier, M., Haddad, E., Canini, F., Koehl, M., Abrous, D. N., Obenaus, A., & Badaut, J. (2020). Juvenile mild traumatic brain injury elicits distinct spatiotemporal astrocyte responses. *Glia*, 68(3), 528–542. <https://doi.org/10.1002/glia.23736>
- Creeley, C. E., Wozniak, D. F., Bayly, P. V., Olney, J. W., & Lewis, L. M. (2004). Multiple episodes of mild traumatic brain injury result in impaired cognitive performance in mice. *Academic Emergency Medicine*, 11(8), 809–819. <https://doi.org/10.1197/j.aem.2004.03.006>
- Dailey, N. S., Smith, R., Bajaj, S., Alkozei, A., Gottschlich, M. K., Raikes, A. C., Satterfield, B. C., & Killgore, W. D. S. (2018). Elevated aggression and reduced white matter integrity in Mild traumatic brain injury: A DTI study. *Frontiers in Behavioural Neurosciences*, 12, 118. <https://doi.org/10.3389/fnbeh.2018.00118>
- Dale, A. M., Fischl, B., & Sereno, M. I. (1999). Cortical surface-based analysis. I. Segmentation and surface reconstruction. *Neuroimage*, 9(2), 179–194. <https://doi.org/10.1006/nimg.1998.0395>

- Daneshvar, D. H., Nowinski, C. J., McKee, A. C., & Cantu, R. C. (2011). The epidemiology of sport-related concussion. *Clinics in Sports Medicine*, 30(1), 1–17. <https://doi.org/10.1016/j.csm.2010.08.006>
- Daneshvar, D. H., Riley, D. O., Nowinski, C. J., McKee, A. C., Stern, R. A., & Cantu, R. C. (2011). Long-term consequences: Effects on normal development profile after concussion. *Physical Medicine and Rehabilitation Clinics of North America*, 22(4), 683–700. <https://doi.org/10.1016/j.pmr.2011.08.009>
- Dean, P. J., Sato, J. R., Vieira, G., McNamara, A., & Sterr, A. (2015). Multimodal imaging of mild traumatic brain injury and persistent postconcussion syndrome. *Brain and Behavior*, 5(1), 45–61. <https://doi.org/10.1002/brb3.292>
- Dixon, C. E., Clifton, G. L., Lighthall, J. W., Yaghmai, A. A., & Hayes, R. L. (1991). A controlled cortical impact model of traumatic brain injury in the rat. *Journal of Neuroscience Methods*, 39(3), 253–262. [https://doi.org/10.1016/0165-0270\(91\)90104-8](https://doi.org/10.1016/0165-0270(91)90104-8)
- Donovan, V., Kim, C., Anugerah, A. K., Coats, J. S., Oyoyo, U., Pardo, A. C., & Obenaus, A. (2014). Repeated mild traumatic brain injury results in long-term white-matter disruption. *Journal of Cerebral Blood Flow and Metabolism*, 34(4), 715–723. <https://doi.org/10.1038/jcbfm.2014.6>
- Ellingson, B. M., Yao, J., Raymond, C., Chakhoyan, A., Khatibi, K., Salamon, N., Villablanca, J. P., Wanner, I., Real, C. R., Laiwalla, A., McArthur, D. L., Monti, M. M., Hovda, D. A., & Vespa, P. M. (2019). pH-weighted molecular MRI in human traumatic brain injury (TBI) using amine proton chemical exchange saturation transfer echoplanar imaging (CEST EPI). *Neuroimage Clinical*, 22, 101736. <https://doi.org/10.1016/j.nicl.2019.101736>
- Eyolfson, E., Carr, T., Khan, A., Wright, D. K., Mychasiuk, R., & Lohman, A. W. (2020). Repetitive mild traumatic brain injuries in mice during adolescence cause sexually dimorphic behavioral deficits and neuroinflammatory dynamics. *Journal of Neurotrauma*, 37(24), 2718–2732. <https://doi.org/10.1089/neu.2020.7195>
- Fakhran, S., Yaeger, K., Collins, M., & Alhilali, L. (2014). Sex differences in white matter abnormalities after mild traumatic brain injury: Localization and correlation with outcome. *Radiology*, 272(3), 815–823. <https://doi.org/10.1148/radiol.14132512>
- Feeney, D. M., Boyeson, M. G., Linn, R. T., Murray, H. M., & Dail, W. G. (1981). Responses to cortical injury: I. Methodology and local effects of contusions in the rat. *Brain Research*, 211(1), 67–77.
- Fidan, E., Foley, L. M., New, L. A., Alexander, H., Kochanek, P. M., Hitchens, T. K., & Bayir, H. (2018). Metabolic and Structural Imaging at 7 Tesla after repetitive mild traumatic brain injury in immature rats. *ASN Neuro*, 10, 1759091418770543. <https://doi.org/10.1177/1759091418770543>
- Fischl, B., Sereno, M. I., & Dale, A. M. (1999). Cortical surface-based analysis. II: Inflation, flattening, and a surface-based coordinate system. *Neuroimage*, 9(2), 195–207. <https://doi.org/10.1006/nimg.1998.0396>
- Friston, K. J. (2007). *Statistical parametric mapping: The analysis of functional brain images*. Elsevier/Academic Press.
- Fukutomi, H., Glasser, M. F., Zhang, H., Autio, J. A., Coalson, T. S., Okada, T., Togashi, K., Van Essen, D. C., & Hayashi, T. (2018). Neurite imaging reveals microstructural variations in human cerebral cortical gray matter. *Neuroimage*, 182, 488–499. <https://doi.org/10.1016/j.neuroimage.2018.02.017>
- Gao, X., & Chen, J. (2011). Mild traumatic brain injury results in extensive neuronal degeneration in the cerebral cortex. *Journal of Neuropathology and Experimental Neurology*, 70(3), 183–191. <https://doi.org/10.1097/NEN.0b013e31820c6878>
- Gasparovic, C., Yeo, R., Mannell, M., Ling, J., Elgie, R., Phillips, J., Doezeza, D., & Mayer, A. R. (2009). Neurometabolite concentrations in gray and white matter in mild traumatic brain injury: An ¹H-magnetic resonance spectroscopy study. *Journal of Neurotrauma*, 26(10), 1635–1643. <https://doi.org/10.1089/neu.2009.0896>
- GBD 2016 Traumatic Brain Injury and Spinal Cord Injury Collaborators. (2019). Global, regional, and national burden of traumatic brain injury and spinal cord injury, 1990–2016: A systematic analysis for the Global Burden of Disease Study. *Lancet Neurology*, 18(1), 56–87. [https://doi.org/10.1016/s1474-4422\(18\)30415-0](https://doi.org/10.1016/s1474-4422(18)30415-0)
- Ghajari, M., Hellyer, P. J., & Sharp, D. J. (2017). Computational modelling of traumatic brain injury predicts the location of chronic traumatic encephalopathy pathology. *Brain*, 140(2), 333–343. <https://doi.org/10.1093/brain/aww317>
- Giza, C. C., & Hovda, D. A. (2001). The neurometabolic cascade of concussion. *Journal of Athletic Training*, 36(3), 228–235.
- Goddeyne, C., Nichols, J., Wu, C., & Anderson, T. (2015). Repetitive mild traumatic brain injury induces ventriculomegaly and cortical thinning in juvenile rats. *Journal of Neurophysiology*, 113(9), 3268–3280. <https://doi.org/10.1152/jn.00970.2014>
- Govindarajan, K. A., Narayana, P. A., Hasan, K. M., Wilde, E. A., Levin, H. S., Hunter, J. V., Miller, E. R., Patel, V. K. S., Robertson, C. S., & McCarthy, J. J. (2016). Cortical thickness in mild traumatic brain injury. *Journal of Neurotrauma*, 33(20), 1809–1817. <https://doi.org/10.1089/neu.2015.4253>
- Graham, D. I., McIntosh, T. K., Maxwell, W. L., & Nicoll, J. A. (2000). Recent advances in neurotrauma. *Journal of Neuropathology and Experimental Neurology*, 59(8), 641–651. <https://doi.org/10.1093/jnen/59.8.641>
- Graham, N. S., & Sharp, D. J. (2019). Understanding neurodegeneration after traumatic brain injury: From mechanisms to clinical trials in dementia. *Journal of Neurology, Neurosurgery and Psychiatry*, 90(11), 1221–1233. <https://doi.org/10.1136/jnnp-2017-317557>
- Gross, H., Kling, A., Henry, G., Herndon, C., & Lavretsky, H. (1996). Local cerebral glucose metabolism in patients with long-term behavioral and cognitive deficits following mild traumatic brain injury. *Journal of Neuropsychiatry and Clinical Neurosciences*, 8(3), 324–334.
- Hale, A. T., Stonko, D. P., Brown, A., Lim, J., Voce, D. J., Gannon, S. R., Le, T. M., & Shannon, C. N. (2018). Machine-learning analysis outperforms conventional statistical models and CT classification systems in predicting 6-month outcomes in pediatric patients sustaining traumatic brain injury. *Neurosurgical Focus*, 45(5), E2. <https://doi.org/10.3171/2018.8.Focus17773>
- Heckel, A., Weiler, M., Xia, A., Ruetters, M., Pham, M., Bendszus, M., Heiland, S., & Baeumer, P. (2015). Peripheral nerve diffusion tensor imaging: Assessment of axon and myelin sheath integrity. *PLoS ONE*, 10(6), e0130833. <https://doi.org/10.1371/journal.pone.0130833>
- Hoogenboom, W. S., Rubin, T. G., Ye, K., Cui, M.-H., Branch, K. C., Liu, J., Branch, C. A., & Lipton, M. L. (2019). Diffusion tensor imaging of the evolving response to mild traumatic brain injury in rats. *Journal of Experimental Neuroscience*, 13, 1179069519858627. <https://doi.org/10.1177/1179069519858627>
- Hsu, H.-L., Chen, D.-T., Tseng, Y.-C., Kuo, Y.-S., Huang, Y.-L., Chiu, W.-T., Yan, F.-X., Wang, W.-S., & Chen, C.-J. (2015). Sex differences in working memory after mild traumatic brain injury: A functional MR imaging study. *Radiology*, 276(3), 828–835. <https://doi.org/10.1148/radiol.2015142549>
- Hutton, C., De Vita, E., Ashburner, J., Deichmann, R., & Turner, R. (2008). Voxel-based cortical thickness measurements in MRI. *Neuroimage*, 40(4), 1701–1710. <https://doi.org/10.1016/j.neuroimage.2008.01.027>
- Hyllin, M. J., Orsi, S. A., Zhao, J., Bockhorst, K., Perez, A., Moore, A. N., & Dash, P. K. (2013). Behavioral and histopathological alterations resulting from mild fluid percussion injury. *Journal of Neurotrauma*, 30(9), 702–715. <https://doi.org/10.1089/neu.2012.2630>
- Ikonovic, M. D., Uryu, K., Abrahamson, E. E., Ciallella, J. R., Trojanowski, J. Q., Lee, V.-Y., Clark, R. S., Marion, D. W., Wisniewski, S. R., & DeKosky, S. T. (2004). Alzheimer's pathology in human temporal cortex surgically excised after severe brain injury. *Experimental Neurology*, 190(1), 192–203. <https://doi.org/10.1016/j.expneurol.2004.06.011>
- Jagoda, A. S., Bazarian, J. J., Bruns, J. J., Cantrill, S. V., Gean, A. D., Howard, P. K., Ghajar, J., Riggio, S., Wright, D. W., Wears, R. L.,

- Bakshy, A., Burgess, P., Wald, M. M., & Whitson, R. R. (2009). Clinical policy: Neuroimaging and decisionmaking in adult mild traumatic brain injury in the acute setting. *Journal of Emergency Nursing*, 35(2), e5–e40. <https://doi.org/10.1016/j.jen.2008.12.010>
- Jensen, J. H., & Helpert, J. A. (2010). MRI quantification of non-Gaussian water diffusion by kurtosis analysis. *NMR in Biomedicine*, 23(7), 698–710. <https://doi.org/10.1002/nbm.1518>
- Johnson, B., Zhang, K., Gay, M., Neuberger, T., Horovitz, S., Hallett, M., Sebastianelli, W., & Slobounov, S. (2012). Metabolic alterations in corpus callosum may compromise brain functional connectivity in MTBI patients: An 1H-MRS study. *Neuroscience Letters*, 509(1), 5–8. <https://doi.org/10.1016/j.neulet.2011.11.013>
- Johnson, V. E., Meaney, D. F., Cullen, D. K., & Smith, D. H. (2015). Animal models of traumatic brain injury. *Handbook of Clinical Neurology*, 127, 115–128. <https://doi.org/10.1016/b978-0-444-52892-6.00008-8>
- Kane, M. J., Angoa-Pérez, M., Briggs, D. I., Viano, D. C., Kreipke, C. W., & Kuhn, D. M. (2012). A mouse model of human repetitive mild traumatic brain injury. *Journal of Neuroscience Methods*, 203(1), 41–49. <https://doi.org/10.1016/j.jneumeth.2011.09.003>
- Khuman, J., Meehan, W. P., Zhu, X., Qiu, J., Hoffmann, U., Zhang, J., Giovannone, E., Lo, E. H., & Whalen, M. J. (2011). Tumor necrosis factor alpha and Fas receptor contribute to cognitive deficits independent of cell death after concussive traumatic brain injury in mice. *Journal of Cerebral Blood Flow and Metabolism*, 31(2), 778–789. <https://doi.org/10.1038/jcbfm.2010.172>
- Koerte, I. K., Ertl-Wagner, B., Reiser, M., Zafonte, R., & Shenton, M. E. (2012). White matter integrity in the brains of professional soccer players without a symptomatic concussion. *JAMA*, 308(18), 1859–1861. <https://doi.org/10.1001/jama.2012.13735>
- Koerte, I. K., Hufschmidt, J., Muehlmann, M., Lin, A. P., & Shenton, M. E. (2016). Advanced neuroimaging of mild traumatic brain injury. In D. Laskowitz & G. Grant (Eds.), *Frontiers in neuroscience: Translational research in traumatic brain injury* (pp. 277–297). CRC Press/Taylor and Francis Group (c) 2016 by Taylor & Francis Group, LLC.
- Koerte, I. K., Schultz, V., Sydnor, V. J., Howell, D. R., Guenette, J. P., Dennis, E., Kochsiek, J., Kaufmann, D., Sollmann, N., Mondello, S., Shenton, M. E., & Lin, A. P. (2020). Sex-related differences in the effects of sports-related concussion: A review. *Journal of Neuroimaging*, 30(4), 387–409. <https://doi.org/10.1111/jon.12726>
- Laurer, H. L., & McIntosh, T. K. (1999). Experimental models of brain trauma. *Current Opinion in Neurology*, 12(6), 715–721. <https://doi.org/10.1097/00019052-199912000-00010>
- Lin, A. P., Liao, H. J., Merugumala, S. K., Prabhu, S. P., Meehan, W. P., 3rd, & Ross, B. D. (2012). Metabolic imaging of mild traumatic brain injury. *Brain Imaging and Behavior*, 6(2), 208–223. <https://doi.org/10.1007/s11682-012-9181-4>
- Lin, A. P., Tran, T., Bluml, S., Merugumala, S., Liao, H. J., & Ross, B. D. (2012). Guidelines for acquiring and reporting clinical neurospectroscopy. *Seminars in Neurology*, 32(4), 432–453. <https://doi.org/10.1055/s-0032-1331814>
- Lumba-Brown, A., Yeates, K. O., Sarmiento, K., Breiding, M. J., Haegerich, T. M., Gioia, G. A., Turner, M., Benzel, E. C., Suskauer, S. J., Giza, C. C., Joseph, M., Broomand, C., Weissman, B., Gordon, W., Wright, D. W., Moser, R. S., McAvooy, K., Ewing-Cobbs, L., Duhaime, A.-C., ... Timmons, S. D. (2018). Centers for disease control and prevention guideline on the diagnosis and management of mild traumatic brain injury among children. *JAMA Pediatrics*, 172(11), e182853. <https://doi.org/10.1001/jamapediatrics.2018.2853>
- Lyons, D. N., Vekaria, H., Macheda, T., Bakshi, V., Powell, D. K., Gold, B. T., Lin, A.-L., Sullivan, P. G., & Bachstetter, A. D. (2018). A mild traumatic brain injury in mice produces lasting deficits in brain metabolism. *Journal of Neurotrauma*, 35(20), 2435–2447. <https://doi.org/10.1089/neu.2018.5663>
- Malcolm, J. G., Shenton, M. E., & Rathi, Y. (2010). Filtered multitensor tractography. *IEEE Transactions on Medical Imaging*, 29(9), 1664–1675. <https://doi.org/10.1109/tmi.2010.2048121>
- Mao, H., Zhang, L., Yang, K. H., & King, A. I. (2006). Application of a finite element model of the brain to study traumatic brain injury mechanisms in the rat. *Stapp Car Crash Journal*, 50, 583–600.
- Mao, Y., Zhuang, Z., Chen, Y., Zhang, X., Shen, Y., Lin, G., & Wu, R. (2019). Imaging of glutamate in acute traumatic brain injury using chemical exchange saturation transfer. *Quantitative Imaging in Medicine and Surgery*, 9(10), 1652–1663. <https://doi.org/10.21037/qims.2019.09.08>
- Marmarou, A., Foda, M. A., van den Brink, W., Campbell, J., Kita, H., & Demetriadou, K. (1994). A new model of diffuse brain injury in rats. Part I: Pathophysiology and biomechanics. *Journal of Neurosurgery*, 80(2), 291–300. <https://doi.org/10.3171/jns.1994.80.2.0291>
- McAllister, T. W., Ford, J. C., Ji, S., Beckwith, J. G., Flashman, L. A., Paulsen, K., & Greenwald, R. M. (2012). Maximum principal strain and strain rate associated with concussion diagnosis correlates with changes in corpus callosum white matter indices. *Annals of Biomedical Engineering*, 40(1), 127–140. <https://doi.org/10.1007/s10439-011-0402-6>
- McAteer, K. M., Turner, R. J., & Corrigan, F. (2017). Animal models of chronic traumatic encephalopathy. *Concussion*, 2(2), Cnc32. <https://doi.org/10.2217/cnc-2016-0031>
- McIntosh, T. K., Vink, R., Noble, L., Yamakami, I., Fernyak, S., Soares, H., & Faden, A. L. (1989). Traumatic brain injury in the rat: Characterization of a lateral fluid-percussion model. *Neuroscience*, 28(1), 233–244. [https://doi.org/10.1016/0306-4522\(89\)90247-9](https://doi.org/10.1016/0306-4522(89)90247-9)
- Mechelli, A., Price, C. J., Friston, K. J., & Ashburner, J. (2005). Voxel-based morphometry of the human brain: Methods and applications. *Current Medical Imaging*, 1(2), 105–113. <https://doi.org/10.2174/1573405054038726>
- Meconi, A., Wortman, R. C., Wright, D. K., Neale, K. J., Clarkson, M., Shultz, S. R., & Christie, B. R. (2018). Repeated mild traumatic brain injury can cause acute neurologic impairment without overt structural damage in juvenile rats. *PLoS ONE*, 13(5), e0197187. <https://doi.org/10.1371/journal.pone.0197187>
- Mild Traumatic Brain Injury Committee of the American Congress of Rehabilitation Medicine. (1993). Definition of mild traumatic brain injury. *Journal of Head Trauma Rehabilitation*, 8(3), 86–87.
- Monti, J. M., Voss, M. W., Pence, A., McAuley, E., Kramer, A. F., & Cohen, N. J. (2013). History of mild traumatic brain injury is associated with deficits in relational memory, reduced hippocampal volume, and less neural activity later in life. *Frontiers in Aging Neuroscience*, 5, 41. <https://doi.org/10.3389/fnagi.2013.00041>
- Morales, D. M., Marklund, N., Lebold, D., Thompson, H. J., Pitkanen, A., Maxwell, W. L., Longhi, L., Laurer, H., Maegele, M., Neugebauer, E., Graham, D. I., Stocchetti, N., & McIntosh, T. K. (2005). Experimental models of traumatic brain injury: Do we really need to build a better mousetrap? *Neuroscience*, 136(4), 971–989. <https://doi.org/10.1016/j.neuroscience.2005.08.030>
- Namjoshi, D. R., Cheng, W., McInnes, K. A., Martens, K. M., Carr, M., Wilkinson, A., Fan, J., Robert, J., Hayat, A., Cripton, P. A., & Wellington, C. L. (2014). Merging pathology with biomechanics using CHIMERA (Closed-Head Impact Model of Engineered Rotational Acceleration): A novel, surgery-free model of traumatic brain injury. *Molecular Neurodegeneration*, 9, 55. <https://doi.org/10.1186/1750-1326-9-55>
- Obenaus, A., Robbins, M., Blanco, G., Galloway, N. R., Snissarenko, E., Gillard, E., Lee, S., & Currás-Collazo, M. (2007). Multi-modal magnetic resonance imaging alterations in two rat models of mild neurotrauma. *Journal of Neurotrauma*, 24(7), 1147–1160. <https://doi.org/10.1089/neu.2006.0211>
- Osier, N. D., & Dixon, C. E. (2016). The controlled cortical impact model: Applications, considerations for researchers, and future directions. *Frontiers in Neurology*, 7, 134. <https://doi.org/10.3389/fneur.2016.00134>
- Petraglia, A. L., Plog, B. A., Dayawansa, S., Dashnaw, M. L., Czerniecka, K., Walker, C. T., Chen, M., Hyrien, O., Iliff, J. J., Deane, R., Huang, J. H., & Nedergaard, M. (2014). The pathophysiology underlying

- repetitive mild traumatic brain injury in a novel mouse model of chronic traumatic encephalopathy. *Surgical Neurology International*, 5, 184. <https://doi.org/10.4103/2152-7806.147566>
- Provenzano, F. A., Jordan, B., Tikofsky, R. S., Saxena, C., Van Heertum, R. L., & Ichise, M. (2010). F-18 FDG PET imaging of chronic traumatic brain injury in boxers: A statistical parametric analysis. *Nuclear Medicine Communications*, 31(11), 952–957. <https://doi.org/10.1097/MNM.0b013e32833e37c4>
- Qin, Y., Li, G. L., Xu, X. H., Sun, Z. Y., Gu, J. W., & Gao, F. B. (2018). Brain structure alterations and cognitive impairment following repetitive mild head impact: An in vivo MRI and behavioral study in rat. *Behavioral Brain Research*, 340, 41–48. <https://doi.org/10.1016/j.bbr.2016.08.008>
- Raffelt, D. A., Tournier, J. D., Smith, R. E., Vaughan, D. N., Jackson, G., Ridgway, G. R., & Connelly, A. (2017). Investigating white matter fibre density and morphology using fixel-based analysis. *Neuroimage*, 144(Pt A), 58–73. <https://doi.org/10.1016/j.neuroimage.2016.09.029>
- Robinson, S., Berglass, J. B., Denson, J. L., Berkner, J., Anstine, C. V., Winer, J. L., Maxwell, J. R., Qiu, J., Yang, Y., Sillerud, L. O., Meehan, W. P., Mannix, R., & Jantzie, L. L. (2017). Microstructural and microglial changes after repetitive mild traumatic brain injury in mice. *Journal of Neuroscience Research*, 95(4), 1025–1035. <https://doi.org/10.1002/jnr.23848>
- Rodriguez-Grande, B., Obenaus, A., Ichkova, A., Aussudre, J., Bessy, T., Barse, E., Hiba, B., Catheline, G., Barrière, G., & Badaut, J. (2018). Gliovascular changes precede white matter damage and long-term disorders in juvenile mild closed head injury. *Glia*, 66(8), 1663–1677. <https://doi.org/10.1002/glia.23336>
- San Martín Molina, I., Salo, R. A., Abdollahzadeh, A., Tohka, J., Gröhn, O., & Sierra, A. (2020). In vivo diffusion tensor imaging in acute and subacute phases of mild traumatic brain injury in rats. *eNeuro*, 7(3), ENEURO.0476-0419.2020. <https://doi.org/10.1523/eneuro.0476-19.2020>
- Santhanam, P., Wilson, S. H., Oakes, T. R., & Weaver, L. K. (2019). Accelerated age-related cortical thinning in mild traumatic brain injury. *Brain and Behavior*, 9(1), e01161. <https://doi.org/10.1002/brb3.1161>
- Schneider, B. L., Ghodoussi, F., Charlton, J. L., Kohler, R. J., Galloway, M. P., Perrine, S. A., & Conti, A. C. (2016). Increased cortical gamma-aminobutyric acid precedes incomplete extinction of conditioned fear and increased hippocampal excitatory tone in a mouse model of mild traumatic brain injury. *Journal of Neurotrauma*, 33(17), 1614–1624. <https://doi.org/10.1089/neu.2015.4190>
- Selwyn, R. G., Cooney, S. J., Khayrullina, G., Hockenbury, N., Wilson, C. M., Jaiswal, S., Bermudez, S., Armstrong, R. C., & Byrnes, K. R. (2016). Outcome after repetitive mild traumatic brain injury is temporally related to glucose uptake profile at time of second injury. *Journal of Neurotrauma*, 33(16), 1479–1491. <https://doi.org/10.1089/neu.2015.4129>
- Selwyn, R., Hockenbury, N., Jaiswal, S., Mathur, S., Armstrong, R. C., & Byrnes, K. R. (2013). Mild traumatic brain injury results in depressed cerebral glucose uptake: An (18)FDG PET study. *Journal of Neurotrauma*, 30(23), 1943–1953. <https://doi.org/10.1089/neu.2013.2928>
- Shao, M., Cao, J., Bai, L., Huang, W., Wang, S., Sun, C., Gan, S., Ye, L., Yin, B. O., Zhang, D., Gu, C., Hu, L., Bai, G., & Yan, Z. (2018). Preliminary evidence of sex differences in cortical thickness following acute mild traumatic brain injury. *Frontiers in Neurology*, 9, 878. <https://doi.org/10.3389/fneur.2018.00878>
- Shaw, N. A. (2002). The neurophysiology of concussion. *Progress in Neurobiology*, 67(4), 281–344. [https://doi.org/10.1016/S0301-0082\(02\)00018-7](https://doi.org/10.1016/S0301-0082(02)00018-7)
- Shenton, M. E., Hamoda, H. M., Schneiderman, J. S., Bouix, S., Pasternak, O., Rathi, Y., Vu, M.-A., Purohit, M. P., Helmer, K., Koerte, I., Lin, A. P., Westin, C.-F., Kikinis, R., Kubicki, M., Stern, R. A., & Zafonte, R. (2012). A review of magnetic resonance imaging and diffusion tensor imaging findings in mild traumatic brain injury. *Brain Imaging and Behavior*, 6(2), 137–192. <https://doi.org/10.1007/s11682-012-9156-5>
- Shultz, S. R., McDonald, S. J., Vonder Haar, C., Meconi, A., Vink, R., van Donkelaar, P., Taneja, C., Iverson, G. L., & Christie, B. R. (2017). The potential for animal models to provide insight into mild traumatic brain injury: Translational challenges and strategies. *Neuroscience and Biobehavioral Reviews*, 76(Pt B), 396–414. <https://doi.org/10.1016/j.neubiorev.2016.09.014>
- Signoretti, S., Di Pietro, V., Vagnozzi, R., Lazzarino, G., Amorini, A. M., Belli, A., D'Urso, S., & Tavazzi, B. (2010). Transient alterations of creatine, creatine phosphate, N-acetylaspartate and high-energy phosphates after mild traumatic brain injury in the rat. *Molecular and Cellular Biochemistry*, 333(1–2), 269–277. <https://doi.org/10.1007/s11010-009-0228-9>
- Sigurdardottir, S., Andelic, N., Roe, C., Jerstad, T., & Schanke, A. K. (2009). Post-concussion symptoms after traumatic brain injury at 3 and 12 months post-injury: A prospective study. *Brain Injury*, 23(6), 489–497. <https://doi.org/10.1080/02699050902926309>
- Singh, K., Trivedi, R., Devi, M. M., Tripathi, R. P., & Khushu, S. (2016). Longitudinal changes in the DTI measures, anti-GFAP expression and levels of serum inflammatory cytokines following mild traumatic brain injury. *Experimental Neurology*, 275(Pt 3), 427–435. <https://doi.org/10.1016/j.expneurol.2015.07.016>
- Singh, K., Trivedi, R., Haridas, S., Manda, K., & Khushu, S. (2016). Study of neurometabolic and behavioral alterations in rodent model of mild traumatic brain injury: A pilot study. *NMR in Biomedicine*, 29(12), 1748–1758. <https://doi.org/10.1002/nbm.3627>
- Sivák, Š., Bittšanský, M., Grossmann, J., Nosál, V., Kantorová, E., Siváková, J., Demková, A., Hnilicová, P., Dobrota, D., & Kurča, E. (2014). Clinical correlations of proton magnetic resonance spectroscopy findings in acute phase after mild traumatic brain injury. *Brain Injury*, 28(3), 341–346. <https://doi.org/10.3109/02699052.2013.865270>
- Smith, L. G. F., Milliron, E., Ho, M. L., Hu, H. H., Rusin, J., Leonard, J., & Sribnick, E. A. (2019). Advanced neuroimaging in traumatic brain injury: An overview. *Neurosurgical Focus*, 47(6), E17. <https://doi.org/10.3171/2019.9.Focus19652>
- Soares, D. P., & Law, M. (2009). Magnetic resonance spectroscopy of the brain: Review of metabolites and clinical applications. *Clinical Radiology*, 64(1), 12–21. <https://doi.org/10.1016/j.crad.2008.07.002>
- Soede, N. M., Langendijk, P., & Kemp, B. (2011). Reproductive cycles in pigs. *Animal Reproduction Science*, 124(3–4), 251–258. <https://doi.org/10.1016/j.anireprosci.2011.02.025>
- Symms, M., Jager, H. R., Schmierer, K., & Yousry, T. A. (2004). A review of structural magnetic resonance neuroimaging. *Journal of Neurology, Neurosurgery and Psychiatry*, 75(9), 1235–1244. <https://doi.org/10.1136/jnnp.2003.032714>
- Thompson, H. J., Lifshitz, J., Marklund, N., Grady, M. S., Graham, D. I., Hovda, D. A., & McIntosh, T. K. (2005). Lateral fluid percussion brain injury: A 15-year review and evaluation. *Journal of Neurotrauma*, 22(1), 42–75. <https://doi.org/10.1089/neu.2005.22.42>
- To, X. V., & Nasrallah, F. A. (2021). A roadmap of brain recovery in a mouse model of concussion: Insights from neuroimaging. *Acta Neuropathologica Communications*, 9(1), 2. <https://doi.org/10.1186/s40478-020-01098-y>
- Tremblay, S., Iturria-Medina, Y., Mateos-Pérez, J. M., Evans, A. C., & De Beaumont, L. (2017). Defining a multimodal signature of remote sports concussions. *European Journal of Neuroscience*, 46(4), 1956–1967. <https://doi.org/10.1111/ejn.13583>
- Tu, T. W., Ibrahim, W. G., Jikaria, N., Munasinghe, J. P., Witko, J. A., Hammoud, D. A., & Frank, J. A. (2018). On the detection of cerebral metabolic depression in experimental traumatic brain injury using Chemical Exchange Saturation Transfer (CEST)-weighted MRI. *Scientific Reports*, 8(1), 669. <https://doi.org/10.1038/s41598-017-19094-z>

- Tucker, L. B., Burke, J. F., Fu, A. H., & McCabe, J. T. (2017). Neuropsychiatric symptom modeling in male and female C57BL/6J mice after experimental traumatic brain injury. *Journal of Neurotrauma*, 34(4), 890–905. <https://doi.org/10.1089/neu.2016.4508>
- Tulay, E. E., Metin, B., Tarhan, N., & Arıkan, M. K. (2019). Multimodal neuroimaging: Basic concepts and classification of neuropsychiatric diseases. *Clinical EEG and Neuroscience*, 50(1), 20–33. <https://doi.org/10.1177/1550059418782093>
- Vagnozzi, R., Signoretti, S., Tavazzi, B., Floris, R., Ludovici, A., Marziali, S., Tarascio, G., Amorini, A. M., Di Pietro, V., Delfini, R., & Lazzarino, G. (2008). Temporal window of metabolic brain vulnerability to concussion: A pilot 1H-magnetic resonance spectroscopic study in concussed athletes—part III. *Neurosurgery*, 62(6), 1286–1296. <https://doi.org/10.1227/01.neu.0000333300.34189.74>
- Vallez Garcia, D., Otte, A., Dierckx, R. A., & Doorduyn, J. (2016). Three month follow-up of rat mild traumatic brain injury: A combined [(18)F]FDG and [(11)C]PK11195 positron emission study. *Journal of Neurotrauma*, 33(20), 1855–1865. <https://doi.org/10.1089/neu.2015.4230>
- Vanderploeg, R. D., Curtiss, G., Luis, C. A., & Salazar, A. M. (2007). Long-term morbidities following self-reported mild traumatic brain injury. *Journal of Clinical and Experimental Neuropsychology*, 29(6), 585–598. <https://doi.org/10.1080/13803390600826587>
- Veeramuthu, V., Seow, P., Narayanan, V., Wong, J. H. D., Tan, L. K., Hernowo, A. T., & Ramli, N. (2018). Neurometabolites alteration in the acute phase of mild traumatic brain injury (mTBI): An in vivo proton magnetic resonance spectroscopy (1H-MRS) study. *Academic Radiology*, 25(9), 1167–1177. <https://doi.org/10.1016/j.acra.2018.01.005>
- Wang, H. C., & Ma, Y. B. (2010). Experimental models of traumatic axonal injury. *Journal of Clinical Neuroscience*, 17(2), 157–162. <https://doi.org/10.1016/j.jocn.2009.07.099>
- Wang, X., Xie, H., Cotton, A. S., Tamburrino, M. B., Brickman, K. R., Lewis, T. J., McLean, S. A., & Liberzon, I. (2015). Early cortical thickness change after mild traumatic brain injury following motor vehicle collision. *Journal of Neurotrauma*, 32(7), 455–463. <https://doi.org/10.1089/neu.2014.3492>
- Webster, K. M., Wright, D. K., Sun, M., Semple, B. D., Ozturk, E., Stein, D. G., O'Brien, T. J., & Shultz, S. R. (2015). Progesterone treatment reduces neuroinflammation, oxidative stress and brain damage and improves long-term outcomes in a rat model of repeated mild traumatic brain injury. *Journal of Neuroinflammation*, 12, 238. <https://doi.org/10.1186/s12974-015-0457-7>
- Woo, C. W., Chang, L. J., Lindquist, M. A., & Wager, T. D. (2017). Building better biomarkers: Brain models in translational neuroimaging. *Nature Neuroscience*, 20(3), 365–377. <https://doi.org/10.1038/nn.4478>
- Wortman, R. C., Meconi, A., Neale, K. J., Brady, R. D., McDonald, S. J., Christie, B. R., & Shultz, S. R. (2018). Diffusion MRI abnormalities in adolescent rats given repeated mild traumatic brain injury. *Annals of Clinical and Translational Neurology*, 5(12), 1588–1598. <https://doi.org/10.1002/acn3.667>
- Wright, D. K., O'Brien, T. J., Shultz, S. R., & Mychasiuk, R. (2017). Sex matters: Repetitive mild traumatic brain injury in adolescent rats. *Annals of Clinical and Translational Neurology*, 4(9), 640–654. <https://doi.org/10.1002/acn3.441>
- Wright, D. K., Trezise, J., Kamnaksh, A., Bekdash, R., Johnston, L. A., Ordidge, R., Semple, B. D., Gardner, A. J., Stanwell, P., O'Brien, T. J., Agoston, D. V., & Shultz, S. R. (2016). Behavioral, blood, and magnetic resonance imaging biomarkers of experimental mild traumatic brain injury. *Scientific Reports*, 6, 28713. <https://doi.org/10.1038/srep28713>
- Wunderle, K., Hoeger, K. M., Wasserman, E., & Bazarian, J. J. (2014). Menstrual phase as predictor of outcome after mild traumatic brain injury in women. *Journal of Head Trauma Rehabilitation*, 29(5), E1–E8. <https://doi.org/10.1097/HTR.000000000000006>
- Xiao, Y., Fu, Y., Zhou, Y., Xia, J., Wang, L., & Hu, C. (2017). Proton magnetic resonance spectroscopy (¹H-MRS) study of early traumatic brain injury in rabbits. *Medical Science Monitor*, 23, 2365–2372. <https://doi.org/10.12659/msm.904788>
- Xiong, K., Zhu, Y., Zhang, Y., Yin, Z., Zhang, J., Qiu, M., & Zhang, W. (2014). White matter integrity and cognition in mild traumatic brain injury following motor vehicle accident. *Brain Research*, 1591, 86–92. <https://doi.org/10.1016/j.brainres.2014.10.030>
- Xiong, Y., Mahmood, A., & Chopp, M. (2013). Animal models of traumatic brain injury. *Nature Reviews Neuroscience*, 14(2), 128–142. <https://doi.org/10.1038/nrn3407>
- Yang, S.-T., Hsiao, I.-T., Hsieh, C.-J., Chiang, Y.-H., Yen, T.-C., Chiu, W.-T., Lin, K.-J., & Hu, C.-J. (2015). Accumulation of amyloid in cognitive impairment after mild traumatic brain injury. *Journal of the Neurological Sciences*, 349(1–2), 99–104. <https://doi.org/10.1016/j.jns.2014.12.032>
- Yang, Z., Lin, F., Weissman, A. S., Jaalouk, E., Xue, Q. S., & Wang, K. K. (2016). A repetitive concussive head injury model in mice. *Journal of Visualized Experiments*, 116, e54530. <https://doi.org/10.3791/54530>
- Yasen, A. L., Smith, J., & Christie, A. D. (2018). Glutamate and GABA concentrations following mild traumatic brain injury: A pilot study. *Journal of Neurophysiology*, 120(3), 1318–1322. <https://doi.org/10.1152/jn.00896.2017>
- Yeo, R. A., Gasparovic, C., Merideth, F., Ruhl, D., Doezenia, D., & Mayer, A. R. (2011). A longitudinal proton magnetic resonance spectroscopy study of mild traumatic brain injury. *Journal of Neurotrauma*, 28(1), 1–11. <https://doi.org/10.1089/neu.2010.1578>
- Yu, F., Shukla, D. K., Armstrong, R. C., Marion, C. M., Radomski, K. L., Selwyn, R. G., & Dardzinski, B. J. (2017). Repetitive model of mild traumatic brain injury produces cortical abnormalities detectable by magnetic resonance diffusion imaging, histopathology, and behavior. *Journal of Neurotrauma*, 34(7), 1364–1381. <https://doi.org/10.1089/neu.2016.4569>
- Zhang, H., Wang, W., Jiang, S., Zhang, Y. I., Heo, H.-Y., Wang, X., Peng, Y., Wang, J., & Zhou, J. (2017). Amide proton transfer-weighted MRI detection of traumatic brain injury in rats. *Journal of Cerebral Blood Flow and Metabolism*, 37(10), 3422–3432. <https://doi.org/10.1177/0271678x17690165>
- Zhou, Y., Kierans, A., Kenul, D., Ge, Y., Rath, J., Reaume, J., Grossman, R. I., & Lui, Y. W. (2013). Mild traumatic brain injury: Longitudinal regional brain volume changes. *Radiology*, 267(3), 880–890. <https://doi.org/10.1148/radiol.13122542>
- Zhuo, J., Xu, S., Proctor, J. L., Mullins, R. J., Simon, J. Z., Fiskum, G., & Gullapalli, R. P. (2012). Diffusion kurtosis as an in vivo imaging marker for reactive astrogliosis in traumatic brain injury. *Neuroimage*, 59(1), 467–477. <https://doi.org/10.1016/j.neuroimage.2011.07.050>
- Zysk, M., Clausen, F., Aguilar, X., Sehlin, D., Syvänen, S., & Erlandsson, A. (2019). Long-term effects of traumatic brain injury in a mouse model of Alzheimer's disease. *Journal of Alzheimer's Disease*, 72(1), 161–180. <https://doi.org/10.3233/jad-190572>

SUPPORTING INFORMATION

Additional Supporting Information may be found online in the Supporting Information section.

Transparent Peer Review Report

How to cite this article: Wiegand TLT, Sollmann N, Bonke EM, et al. Translational neuroimaging in mild traumatic brain injury. *J Neurosci Res*. 2022;100:1201–1217. <https://doi.org/10.1002/jnr.24840>