

## Joint Hypermobility

Scott Vogelgesang, MD  
University of Iowa

## Joint Hypermobility Syndrome

- Increased range of motion beyond its normal range (recognizing that range of motion is on a continuum)
- 10% general population <sup>(7)</sup>
  - Not clear if Joint Hypermobility Syndrome and Ehlers Danlos Hypermobility type are the same
- Can be associated with musculoskeletal pain
  - Easier/more frequent joint dislocations
  - Probable early degenerative arthritis
  - May also have muscular pain
- Important to recognize
  - Reassurance to patient - no evidence for more serious disease (i.e. cancer)
  - Give a name/reason to the patient for what they are feeling → allows them to learn about it and develop a coping strategy
  - Prevent unnecessary laboratory tests or X-rays
  - Rarely, identify a more serious cause of joint hypermobility

## Pathophysiology

- Unclear
- Common Hypotheses:
  - Biomechanical
    - Localized biomechanical overload during activity
    - Joint (ligament, ligaments) instability → microtrauma, compensation of movement patterns leading to overload in other MSK areas
    - Proprioception altered
  - Deconditioning
  - Generalized hyperalgesia
    - Up-regulation of central pain processes
    - Decreased responsiveness to lidocaine and opioids

## Screening Questions

- Questionnaire
  - Can you now (or could you ever) place your hands flat on the floor without bending your knees?
  - Can you now (or could you ever) bend your thumb to touch your forearm?
  - As a child, did you amuse your friends by contorting your body into strange shapes or could you do the splits?
  - As a child or teenager, did your kneecap or shoulder dislocate on more than 1 occasion?
  - Do you consider yourself 'double-jointed'?
- ≥ 2 are positive, Sensitivity 84%, Specificity 80%

Haidich A, Graham R. A simple questionnaire to detect hypermobility: an adjunct to the assessment of patients with diffuse musculoskeletal pain. Int J Clin Pract. 2003;57(1):45-6.

## Diagnosis

- Beighton Score
  - Place hands flat on floor <sup>(1)</sup>
  - Hyperextend elbow > 10° <sup>(2)</sup>
  - Hyperextend knee > 10° <sup>(3)</sup>
  - Bend thumb to forearm <sup>(4)</sup>
  - Dorsiflex pinkie > 90° <sup>(5)</sup>
- 1 point for each (bilateral except touching floor)
- 9 points possible



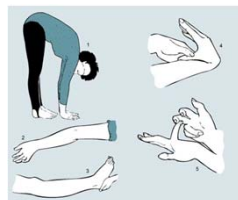

## Brighton Criteria <sup>(1998)</sup>

- Major
  - Beighton score of ≥ 4
  - Arthralgia for ≥ 3 months in ≥ 4 joints
- Minor
  - Beighton score of < 4
  - Arthralgia in < 4 joints; back pain/spondylolysis/isthesis
  - ≥ 3 soft tissue problems (epicondylitis, bursitis, tenosynovitis)
  - Marfanoid habitus (tall and slim)
  - Skin: striae, hyperextensibility, thin skin, abnl scarring
  - Eye: drooping eyelids, myopia, antimongoloid slant
  - Varicose veins, hernia or uterine/rectal prolapse
- Diagnosis
  - 2 major or
  - 1 major and 2 minor or
  - 4 minor or
  - 2 minor if affected 1<sup>st</sup>-degree relative
  - Exclude Marfan's and EDS (other than hypermobility type)
  - Caveat: Criteria designed for epidemiology research
    - Gives organized approach to pt

Grahame R, Bird HA, Child A, et al. J Rheumatology 2000; 27(7): 1777-9.

## Differential Diagnosis

- EDS classic types
- Marfan's Syndrome
- Osteogenesis Imperfecta
- Others
  - Loeys-Dietz
  - Arterial Tortuosity Syndrome
  - Lateral Meningocele Syndrome

## Ehler's Danlos Types

- Classic: Skin hyperextensibility w widened atrophic scars and joint hypermobility
- Vascular: Arterial, intestinal, uterine fragility with (catastrophic) rupture
- Kyphoscoliotic: Scoliosis at birth w scleral fragility with joint hypermobility
- Arthrochalasia: Recurrent, severe joint subluxations w severe joint hypermobility
- Dermatosparaxis: Severe skin fragility

## Ehler's-Danlos Hypermobility Type (III)

- Joint Hypermobility
- Soft, thin stretchy skin with thin scars
- Family history may be present
- Systemic involvement
  - **Musculoskeletal pain** (often labeled fibromyalgia)
    - Nonanatomic
    - Post-exertional worsening
  - **Autonomic Dysfunction**
    - Postural tachycardia syndrome (POTS) – most common
  - **Gastrointestinal dysmotility**
    - Constipation
    - Rectoceles
    - GI overlap with GU
    - Nausea, abdominal pain, reflux, bloating

## Osteogenesis Imperfecta

- Joint hypermobility
- Susceptibility to bone fractures
- Blue sclera
- Opalescent dentine
- Sensorineural deafness

## Marfan's Syndrome

- Hereditary connective tissue disease
- Autosomal dominant
- FBN1 gene mutations (encoding fibrillin 1 protein)
- Manifestations
  - Cardiovascular – aortic dilatation or aneurysm
  - Skeletal – joint hypermobility + Marfanoid Habitus
  - Ocular – ectopia lentis
  - Others
- Marfanoid Habitus:
  - Tall, thin
  - Arachnodactyly
  - Dolichostenomelia: arm span: height ratio  $\geq 1.03$

## Marfan's Syndrome (MFS):

### Diagnostic Criteria

- |  |  |
|--|--|
| <ul style="list-style-type: none"> <li>■ (+) Family History               <ul style="list-style-type: none"> <li>■ Ectopia Lentis (EL) = MFS</li> <li>■ <u>Systemic</u> <math>\geq 7</math> = MFS</li> <li>■ Aortic diameter<sup>(Ao)</sup> <ul style="list-style-type: none"> <li>■ <math>&gt; 20</math> years, <math>Z \geq 2</math> = MFS</li> <li>■ <math>&lt; 20</math> years, <math>Z \geq 3</math> = MFS</li> </ul> </li> </ul> </li> </ul> | <ul style="list-style-type: none"> <li>■ (-) Family History               <ul style="list-style-type: none"> <li>■ Ao (<math>Z \geq 2</math>) + EL = MFS</li> <li>■ Ao (<math>Z \geq 2</math>) + FBN1 = MFS</li> <li>■ Ao (<math>Z \geq 2</math>) + Systemic (<math>\geq 7</math>) = MFS</li> <li>■ EL + FBN1 = MFS</li> </ul> </li> </ul> |
|--|--|

- $Z_{age < 40 \text{ years}} = \frac{[\text{measured aortic root diameter} - (0.97 + 1.12 \times \text{BSA})]}{0.24}$
- $Z_{age > 40 \text{ years}} = \frac{[\text{measured aortic root diameter} - (1.92 + 0.74 \times \text{BSA})]}{0.37}$

## Scoring of Systemic Features

- Thumb and wrist sign – 3
- Wrist or thumb sign – 1
- Pectus carinatum – 2
- Hind foot deformity – 2
- Pneumothorax – 2
- Dural ectasia – 2
- Protrusio acetabuli – 2
- Reduced upper segment/lower segment and increased arm/length ratio and no severe scoliosis – 1
- Scoliosis or thoracolumbar kyphosis – 1
- Reduced elbow extension – 1
- Facial features (3/5) – 1 (dolichocephaly, enophthalmos, down-slanting palpebral fissures, malar hypoplasia, retrognathia)
- Skin striae – 1
- Myopia > 3 diopters – 1
- Mitral valve prolapse – 1
- Pectus excavatum or chest asymmetry – 1
- Plain pes planus – 1

[Back](#)

## Others:

Uncommon to Rare

- Loeys-Dietz: autosomal dominant
  - aortic aneurysm
  - Hypertelorism
  - Bifid uvula or cleft palate
- Arterial Tortuosity Syndrome: Autosomal dominant
  - Tortuosity and elongation of large/medium sized arteries
  - Tendency for aneurysm formation
- Lateral meningocele Syndrome
  - Widespread spinal lateral meningoceles protruding through intervertebral spaces

## Approach to a patient



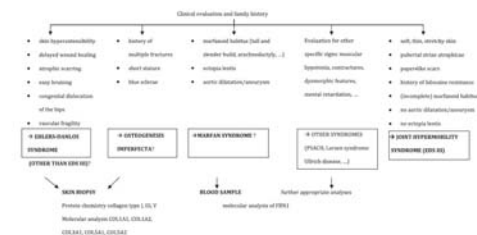

From: Filmer A, Aziz Q, Grahame R. Joint hypermobility syndrome. Rheum Dis Clin N Am. 2013; 39: 479-490 attributed to Malfait F, et al. Rheumatology (Oxford) 2006; 45(5): 500-9.

## Therapy

- Physical Therapy
- Avoidance of activity causing dislocations
- Occupational therapy (if finger laxity present)
- Cognitive Behavioral Therapy
- Family history, suspected other disease (e.g. Marfan's, Osteogenesis Imperfecta) – referral to pediatrics genetics clinic.

## Take Home Points

- Joint mobility is a continuum
- Joint hypermobility syndrome: chronic joint pain (and more)
- Diagnose with Beighton and Brighton scores
- Look for other causes
  - EDS
  - Marfan's
  - Osteogenesis Imperfecta
- Therapy: Physical therapy (and others)
- Refer if suspicion for other causes is high

## Questions?

### References

- Colombi M, Dordoni C, Chiarelli N, & Rittelli M. (2015). Differential diagnosis and diagnostic flow chart of joint hypermobility syndrome/Ehlers-Danlos syndrome hypermobility type compared to other heritable connective tissue disorders. *American journal of medical genetics. Part C, Seminars in medical genetics*, 169(C1), 6-22. doi: 10.1002/ajmg.c.31429
- Filmer A, Aziz Q, & Grahame R. (2013). Joint hypermobility syndrome. *Rheumatic diseases clinics of North America*, 39(2), 419-430. doi: 10.1016/j.rdc.2013.03.003
- Forlino A, & Marini J. C. (2015). Osteogenesis imperfecta. *Lancet*. doi: 10.1016/S0140-6736(15)00728-X
- Loeys B L, Dietz H C, Braverman A C, Callewaert B L, De Backer J, Devereux R B, ... De Paepe A M. (2010). The revised Ghent nosology for the Marfan syndrome. *Journal of medical genetics*, 47(7), 476-485. doi: 10.1136/jmg.2009.072785
- Malfait F, & De Paepe A. (2014). The Ehlers-Danlos syndrome. *Advances in experimental medicine and biology*, 802, 129-143. doi: 10.1007/978-94-007-7893-1\_9
- Radonic T, de Witte P, Groenink M, de Bruin-Bon R A, Timmermans J, Scholte A J, ... Mulder B J. (2011). Critical appraisal of the revised Ghent criteria for diagnosis of Marfan syndrome. *Clin Genet*, 80(4), 346-353. doi: 10.1111/j.1365-2214.2011.01245.x
- Scheepers M C, de Vries J E, Verbunt J, & Engelbert R H. (2015). Chronic pain in hypermobility syndrome and Ehlers-Danlos syndrome (hypermobility type): It is a challenge. *J Pain Res*, 8, 591-601. doi: 10.2147/JPR.S64251
- Sinibaldi L, Ursini G, & Castori M. (2015). Psychopathological manifestations of joint hypermobility and joint hypermobility syndrome (Ehlers-Danlos syndrome, hypermobility type): The link between connective tissue and psychological distress revisited. *American journal of medical genetics. Part C, Seminars in medical genetics*, 169(C1), 97-106. doi: 10.1002/ajmg.c.31430
- Sobey G. (2015). Ehlers-Danlos syndrome: how to diagnose and when to perform genetic tests. *Archives of disease in childhood*, 200(1), 57-61. doi: 10.1136/archdischild-2013-304822