

Approach to Masses of the Head and Neck

Kristi Chang, MD

Associate Professor

Department of Otolaryngology-Head and Neck Surgery

University of Iowa Hospitals and Clinics



Objectives

- Recognize when practitioners should worry about head and neck adenopathy
- Identify what are common serious causes of cervical lymphadenopathy and neck masses
- Understand how location of a neck mass guides differential dx
- Identify indications warranting a biopsy of a neck mass

Neck masses

15 yr old male presents with a 3 cm neck mass for 3 weeks

67 yr old female presents with a 3 cm neck mass for 5 weeks

Why are these patients different?
What information do you need to obtain?

Neck Mass - History

What is the AGE of patient?

Etiology of a neck mass is most closely linked to age

Neck mass etiologies by age



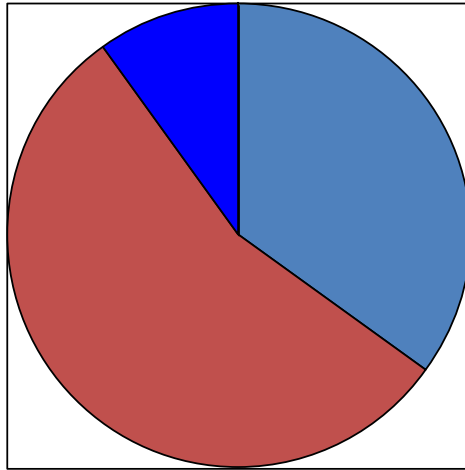

Pediatric
(0-15 y)



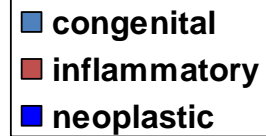

Peds ~ 80-90% benign



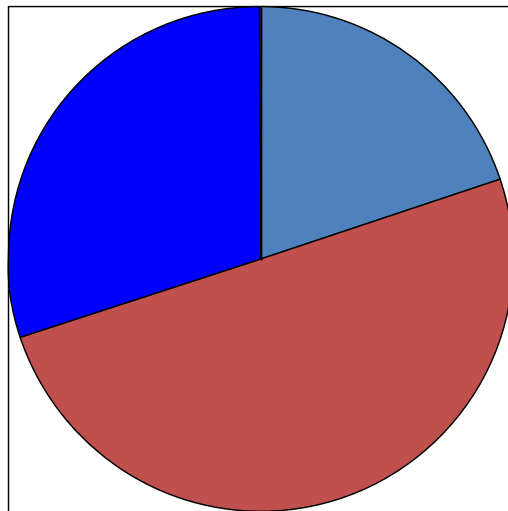

Adolescent
(16-40 y)



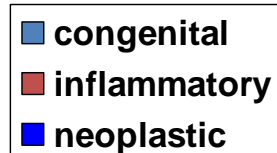

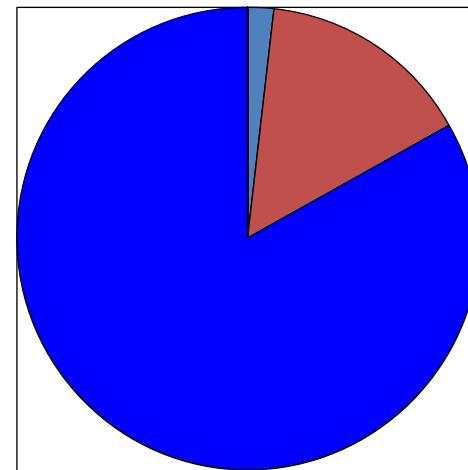

Adult >40 y



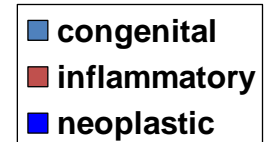

Adult ~ 80% neoplastic
(except thyroid masses)

80% of those are malignant
(except thyroid and parotid masses)

Neck Mass - History

AGE of patient? : etiology most closely linked to age

What is the LOCATION of mass? :

Location is a key factor in developing differential diagnosis

Any new lateral neck mass in an adult > 40 yrs old is likely to be malignant

Many upper aerodigestive tract cancers present with the chief concern of a painless neck mass

Neck anatomy

Neck triangles

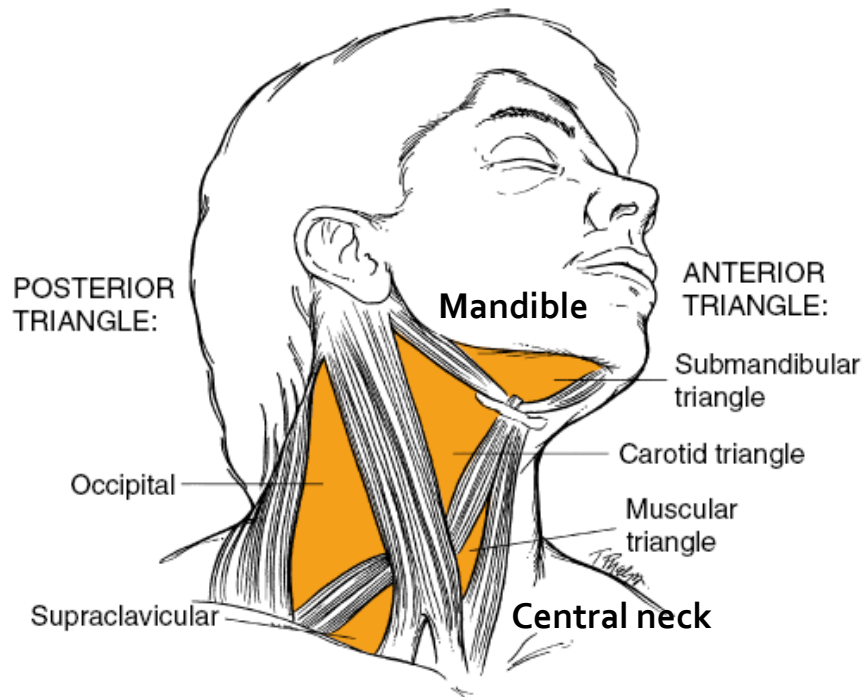

Figure 8-2. Triangles of the neck. The anterior triangle is divided from the posterior triangle by the sternocleidomastoid muscle.

Cervical lymph nodes

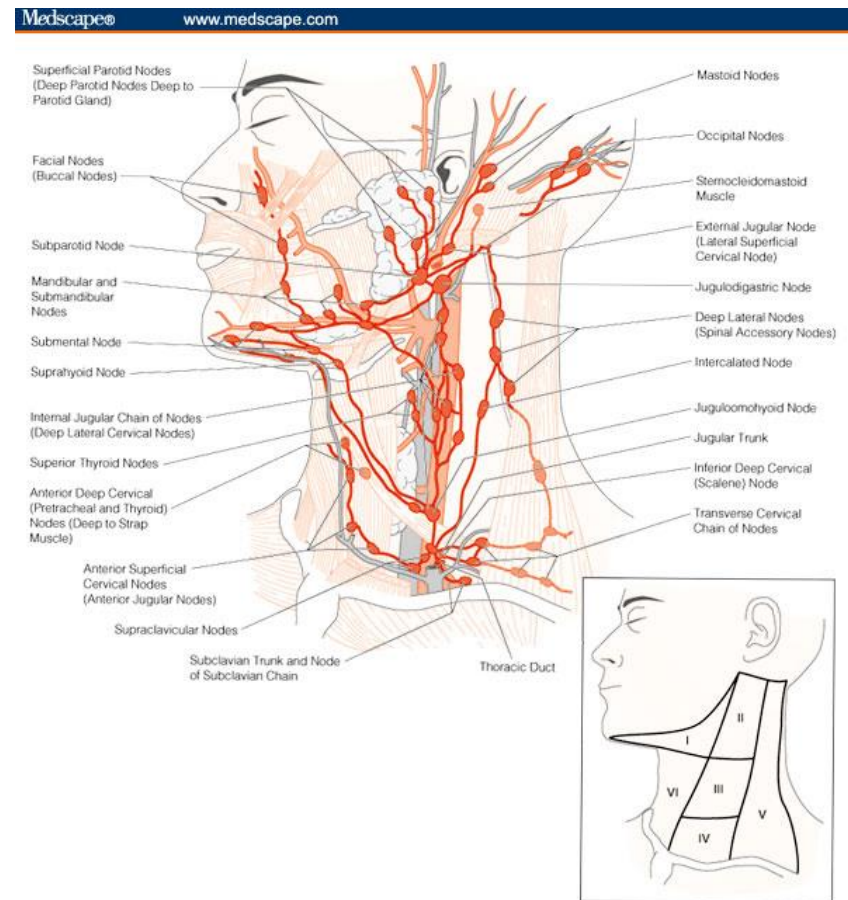

Source: ACS Surgery © 2004 WebMD Inc.

Predictive Factors for Neoplasia and Malignancy in a Neck Mass



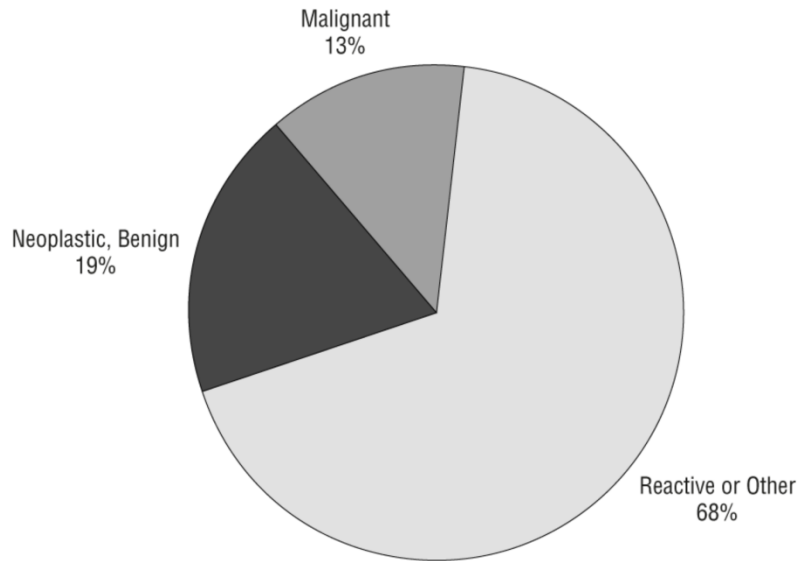

Final diagnoses for cervical masses



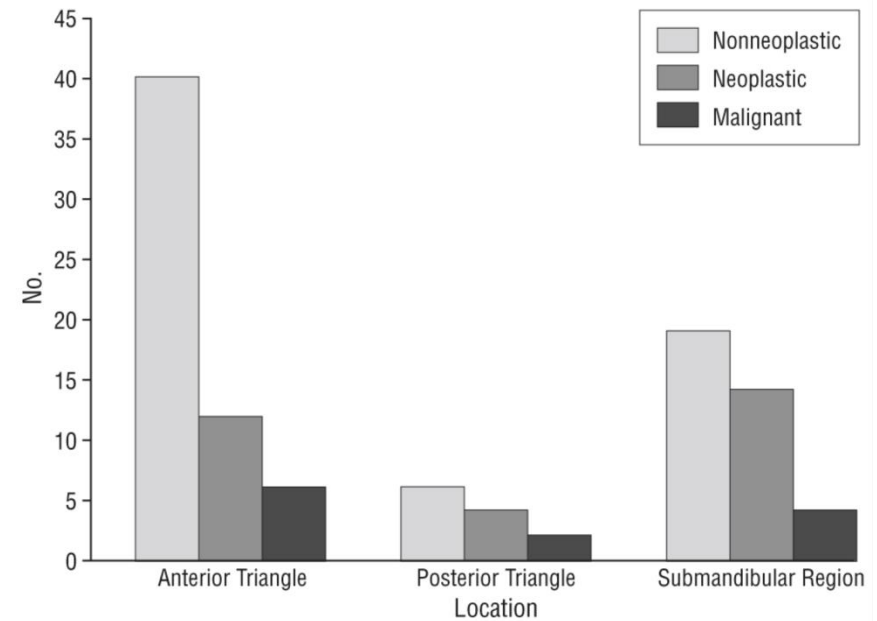

Distribution of neoplastic and malignant masses by location

Neck Mass - History

AGE of patient?

Location of mass?

Duration?: > 2-4 wks

Growth pattern? : worrisome if growing

Pain? : most metastatic nodes are painless

Recent infection? : cervical lymphadenitis more likely

Other similar masses?

Exposures? : sick contacts, travel, pets/animals , h/o TB

Prior trauma or surgery in that area

Neck mass - History

Associated symptoms?

- Dysphagia
- Odynophagia/sore throat
- Hoarseness
- Otalgia
- Dyspnea/stridor
- Constitutional symptoms

fever/chills
fatigue
weight loss
night sweats

flushing
palpitations
elevated BP

Risk factors for malignancy:

- smoking
- alcohol
- prior XRT to head and neck
- other malignancy, including skin cancer*
- immunosuppression
- family hx
 - thyroid, lymphoma

* Must r/o malignancy in any patient with facial or parotid mass with an associated facial nerve weakness or paralysis

Neck mass - exam

Location helps guide differential dx

- Lateral neck most common site for metastatic disease from UADT
 - upper neck anterior/deep to SCM
- Midline neck masses likely related to thyroid, elevates with swallowing

Concerning features:

- any abnormality in other area of head and neck
 - skin/scalp/ear lesions, mucosal lesion of nasal cavity, oral cavity, pharynx, larynx
- hard mass
- fixation to surrounding structures (skin, SCM, mandible)
- single, asymmetric node/mass ~ 1.5 cm
- mass in posterior neck or supraclavicular fossa
- neurologic abnormalities (cranial nerves)
- multiple rapidly growing nodes may suggest lymphoma

Concern for abscess warrants referral to ENT possible I & D

Neck mass - exam

Head and neck examination not complete without visualization of all mucosal surfaces of upper aerodigestive tract in patient with concern for primary head and neck malignancy--> ENT referral

- Waldeyer's ring: tonsils, base of tongue (oropharynx), nasopharynx
- hypopharynx
- larynx



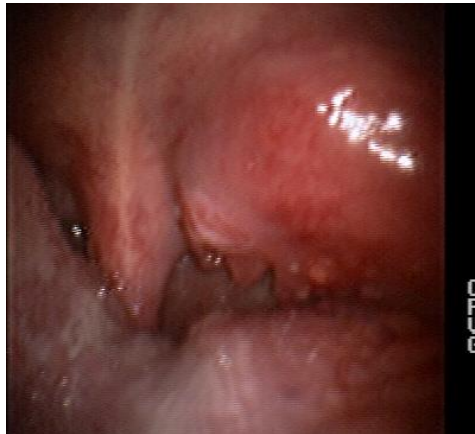

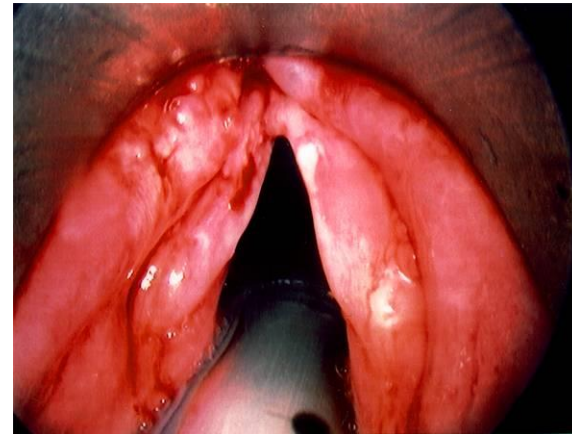

Common neck lumps and locations

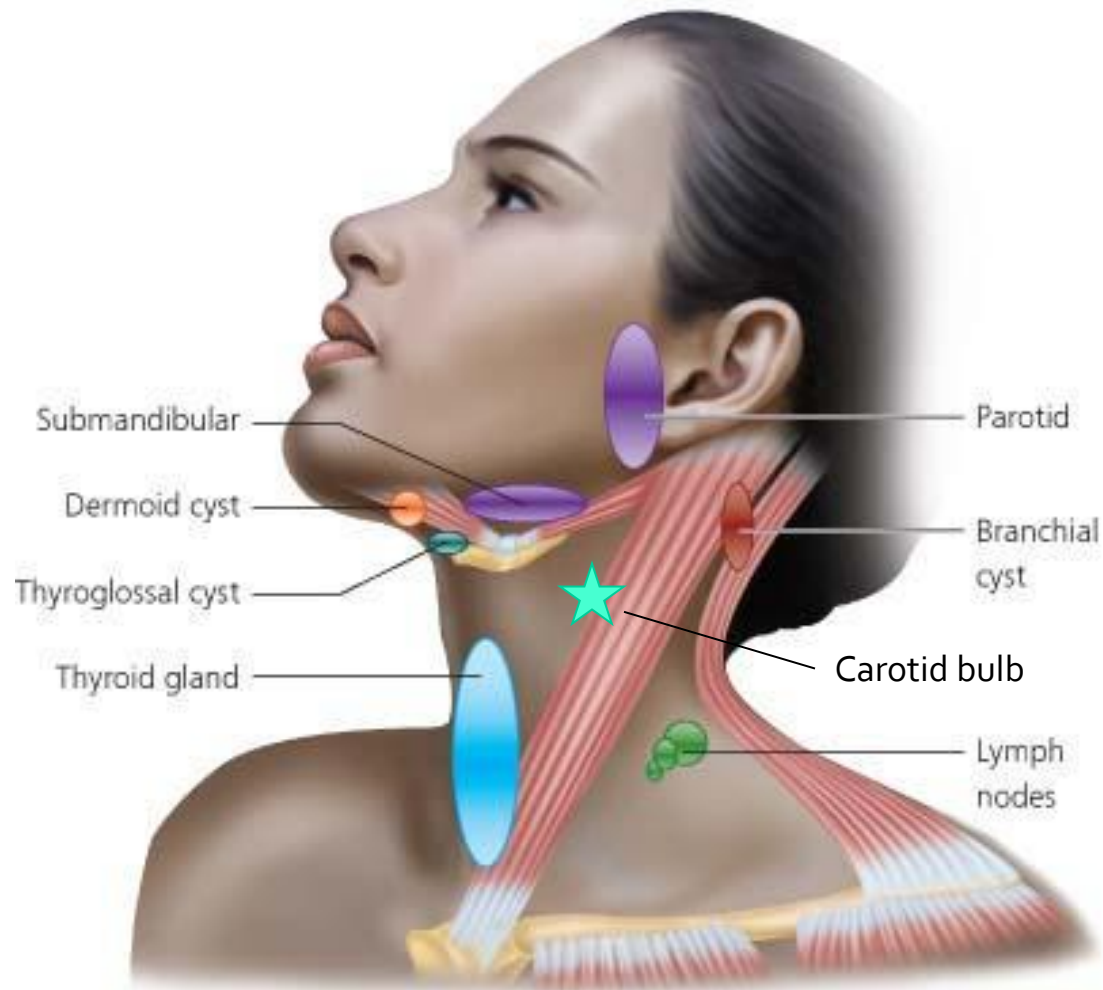

Roland N , and Bradley P J BMJ 2014;348

Lymphatic drainage of head and neck

Majority of mets in neck are to upper deep neck nodes

Posterior neck
NP mets, posterior
scalp, thyroid



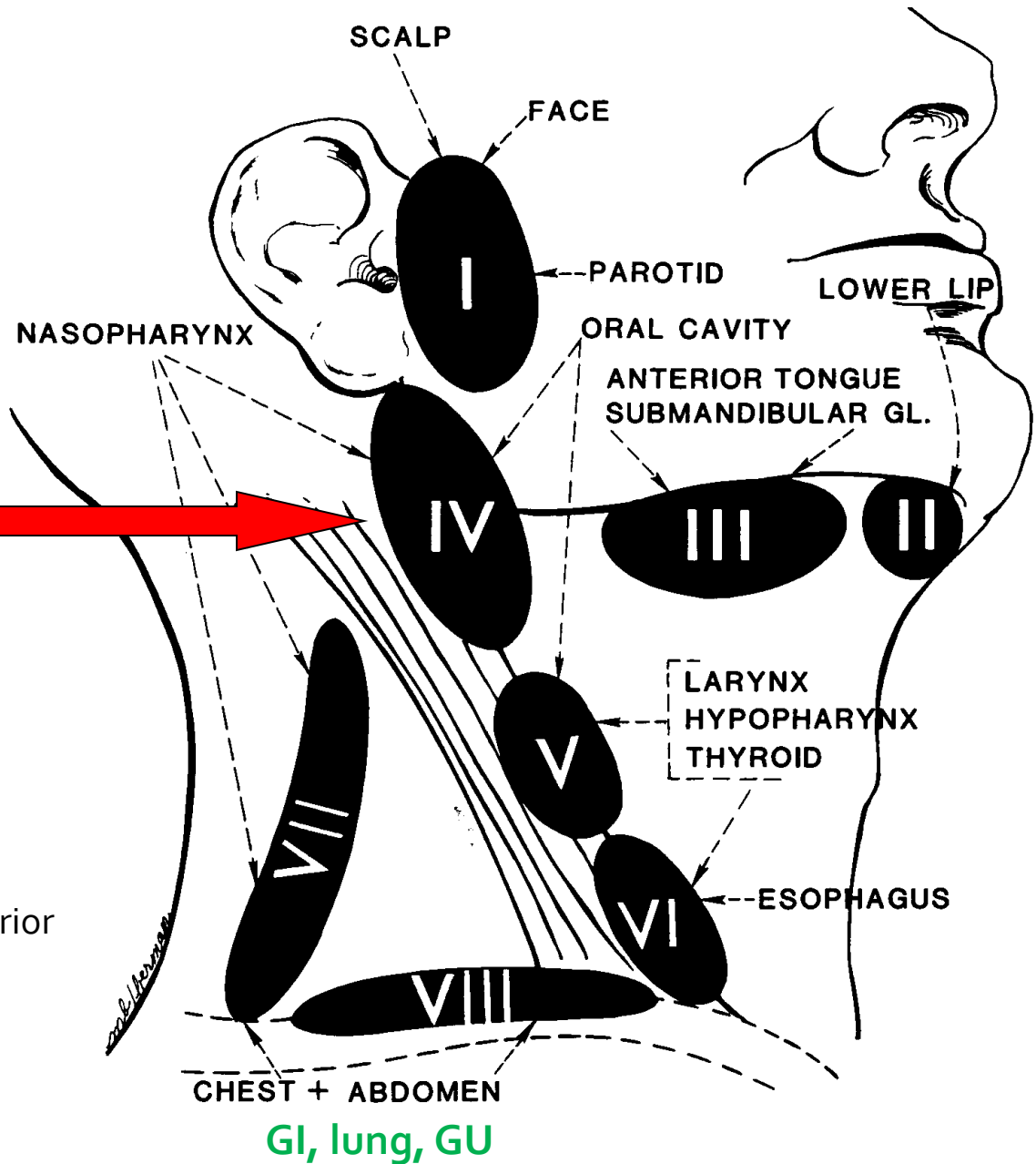

Neck Masses – Differential Dx

Inflammatory/infectious

- lymphadenopathy/lymphadenitis → LN > 1.5 cm
bacterial, viral, fungal, parasitic
can become neck abscess
- infectious granulomatous disease
TB, atypical mycobacteria, cat scratch
- non-infectious granulomatous disease
sarcoidosis, Kawasaki, Castleman, Kikuchi, Kimura
- sialadenitis/sialolithiasis

Congenital

- branchial cleft cysts
very rare in adults >40
- laryngocele

Traumatic

Vascular

Neoplastic

- metastatic disease
usually from lesion of mucosa
of upper aerodigestive tract, skin
- primary neoplasms
 - lymphoma
 - thyroid
 - salivary gland
 - neurogenic
 - paraganglioma
 - lipoma
 - sarcoma
 - others

Most inflammatory adenopathy is self-limited and will resolve without treatment

Neck masses

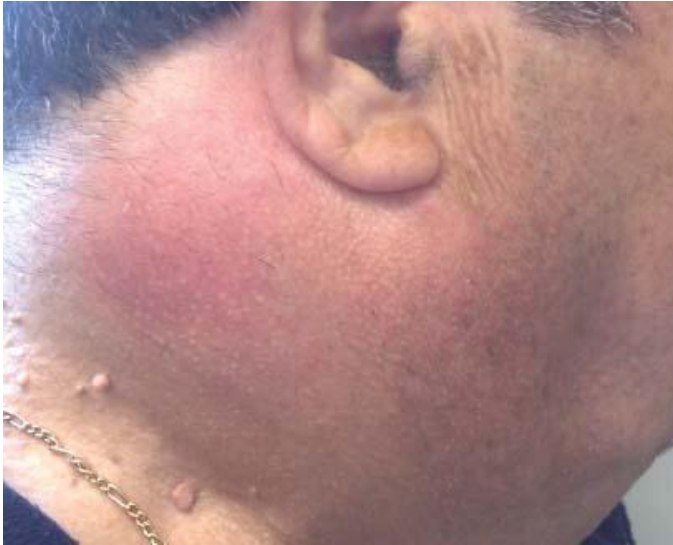

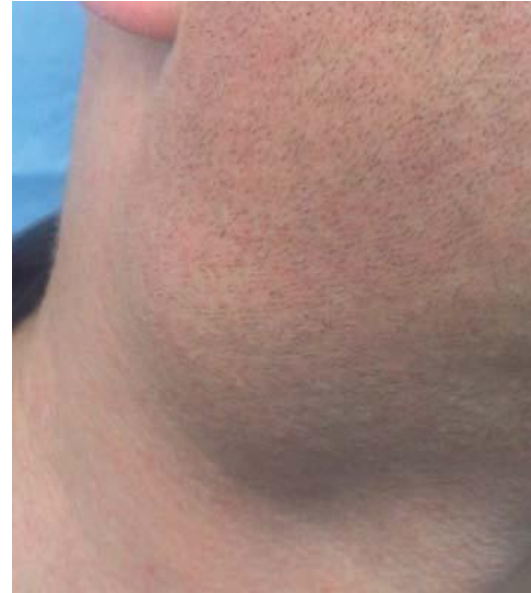

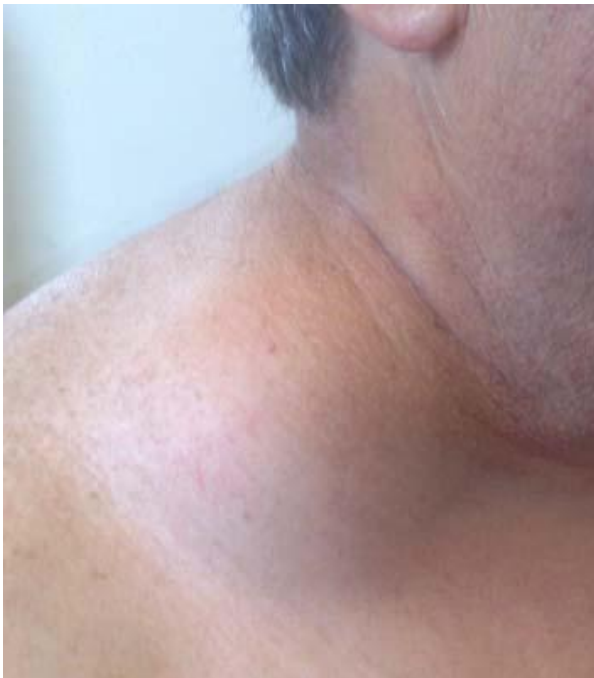

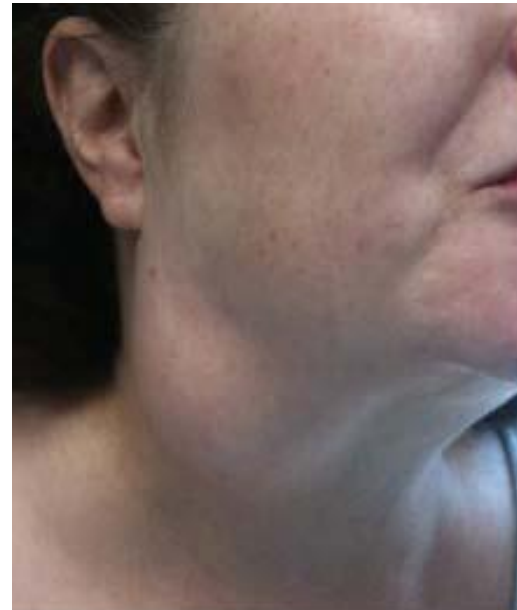

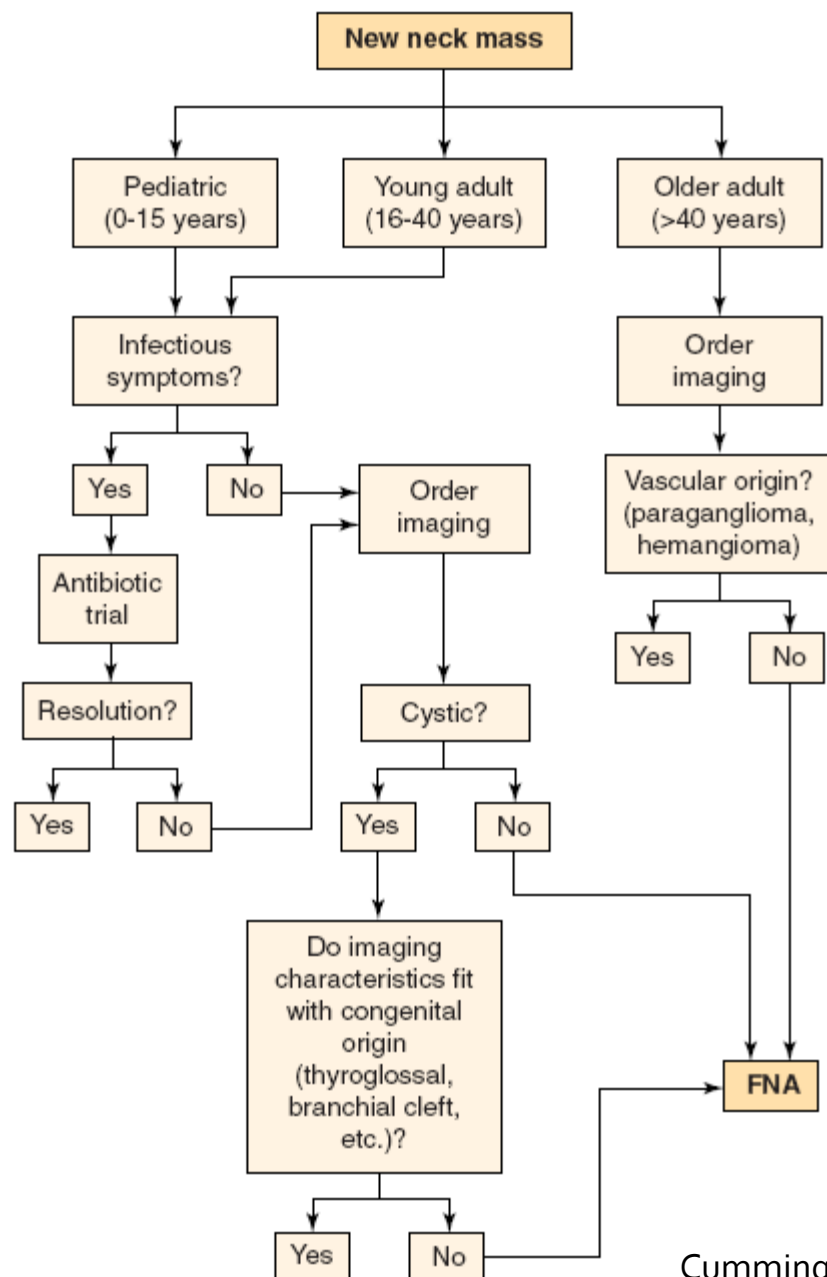

Cummings et al. Otolaryngology-HNS, 5th ed

Figure 116-2. Diagnostic schema for a new neck mass.

Imaging of neck masses



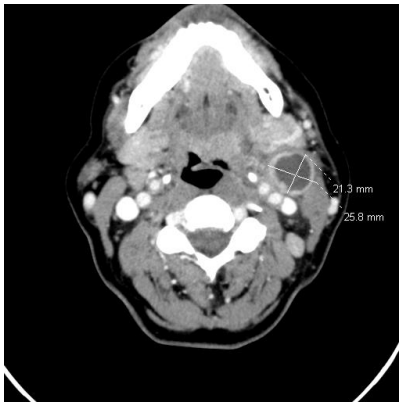

CT neck with contrast

- study of choice – >skull base to clavicles
- evaluation of mucosal surfaces, neighboring structures, detailed 3-d anatomy, enhancement, necrosis
- excellent bony resolution

Ultrasound: best for thyroid lesions, pediatric pts
Can distinguish cystic vs solid, guide biopsy



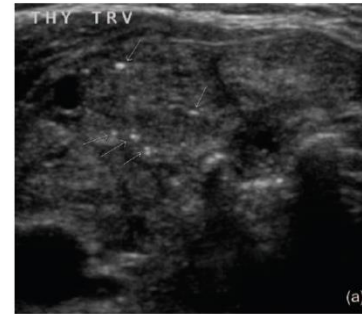

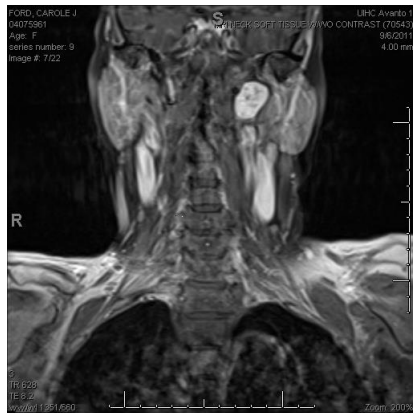

MRI with contrast:

- best soft tissue resolution, useful for salivary glands, concerns for nerve enhancement
- pts with iodinated contrast allergy

Other imaging studies:

- Pet/CT in pts with documented malignancy, staging or restaging
- CT or MR angiography in pts with vascular lesions
- no role for plain films

Neck mass biopsy

Fine needle aspiration is preferred method of biopsy

- safe, well-tolerated, can distinguish inflammatory vs neoplastic process, helps direct management
- can perform in pediatric patients

Indications for FNA:

- single asymmetric node >1.5 cm
- persistent enlarged node without prior signs of active infection
- persistence after trial of antibiotics and observation >2-4 wks
- increasing size of mass
- If concerned about vascular lesion, can obtain FNA after imaging studies

FNA success at establishing diagnosis of neck mass ~ 95%

Success at diagnosing malignancy ~ 95%

Success at diagnosing benign process ~ 87%

Neck mass biopsy

Fine needle aspiration is preferred method of biopsy

- try to avoid incisional biopsy if concerned about mass being metastatic SCC
- excisional biopsy may be necessary if FNA is non-dx, concerning for lymphoma or other malignancy
 - flow cytometry can be obtained in evaluation of possible lymphoma
 - negative FNA cannot completely rule out possibility of lymphoma
- can increase yield by U/S guidance or core biopsy
- can send material for gram stain and cultures
- may not be able to diagnose some thyroid malignancies on FNA alone

Thyroid masses

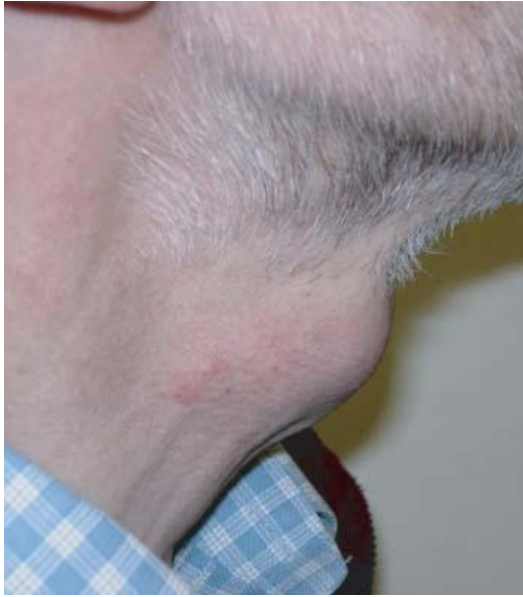

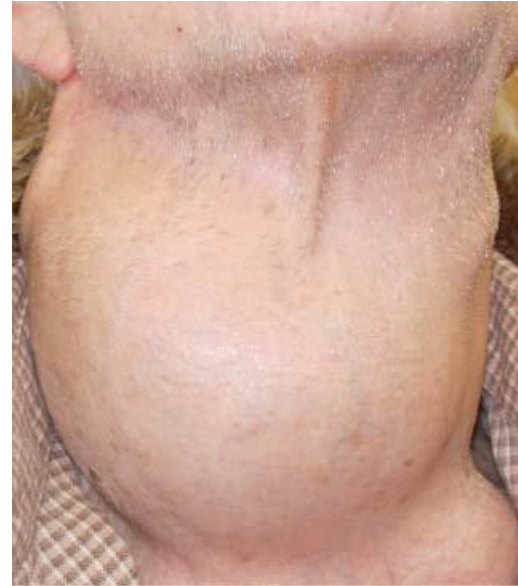

Majority are benign, but need to be concerned about potential malignancy
Common benign process: cysts, multinodular glands, adenoma, TGDC

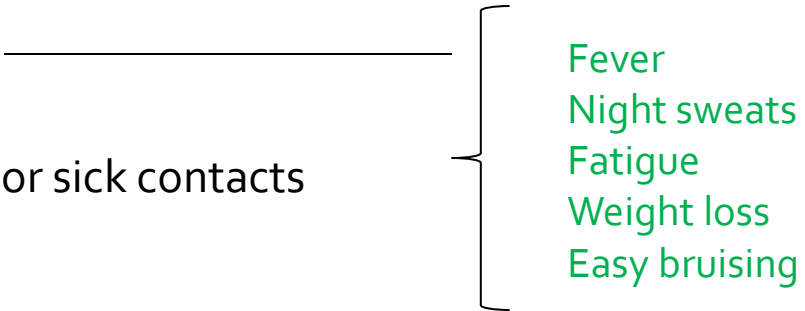
Workup: thyroid /neck US, FNA of any concerning lesions

Pediatric Neck Masses

- Differential diagnosis: inflammatory, congenital, neoplastic
- Majority of neck masses in children are a benign process
- Inflammatory disease is most common cause of neck masses in children
 - Cervical adenitis
- Up to 10-15% of peds neck masses will be malignant
- Location is key factor in determining Ddx



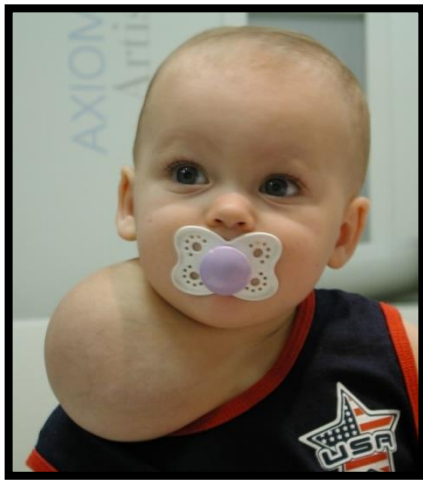

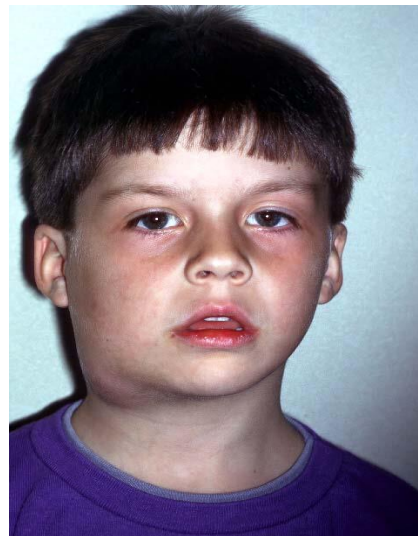

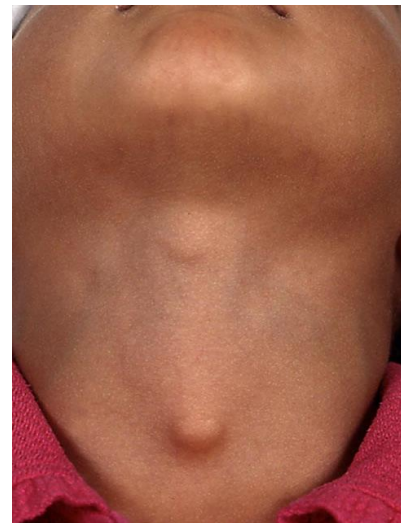

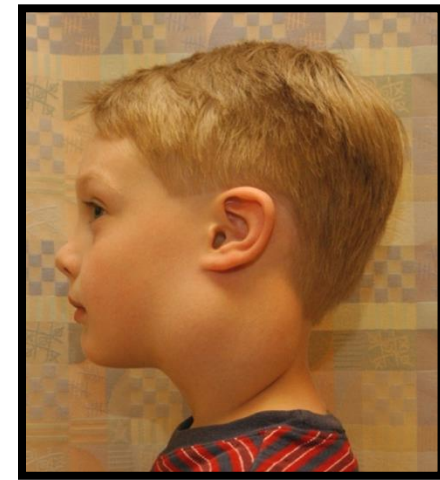

Peds neck mass - history

- duration
 - timing of onset –eg present at birth?
 - location
 - growth pattern
 - associated symptoms
 - painful
 - recent infections esp URI or sick contacts
 - animal bites or scratches
 - travel
 - family history (malignancy)
 - trauma
- 
- Fever
Night sweats
Fatigue
Weight loss
Easy bruising

Neck mass - exam

Location helps guide differential dx

- Lateral neck most common site for metastatic disease from UADT
 - upper neck anterior/deep to SCM
- Midline neck masses likely related to thyroid, elevates with swallowing

Concerning features:

- any abnormality in other area of head and neck
 - skin/scalp/ear lesions, mucosal lesion of nasal cavity, oral cavity, pharynx, larynx
- enlarging or hard mass
- fixation to surrounding structures (skin, SCM, mandible)
- single, asymmetric node/mass ~ > 2 cm
- mass in supraclavicular fossa or parotid
- neurologic abnormalities (cranial nerves)
- multiple rapidly growing nodes may suggest lymphoma

Concern for abscess warrants referral to ENT possible I & D

Pediatric neck masses

Reactive adenopathy from viral or bacterial illness → most common cause

The majority of inflammatory lesions are self-limited and will resolve with conservative therapy

- B cervical lymph nodes, node size < 3cm, decreasing size, not significantly tender or erythematous → may be treated with observation

Long, et al. Principles and practice of pediatric infectious disease, 2nd ed. 2003

Srouji IA et al Int J Pediatr Oto 2004;68(5):551-56

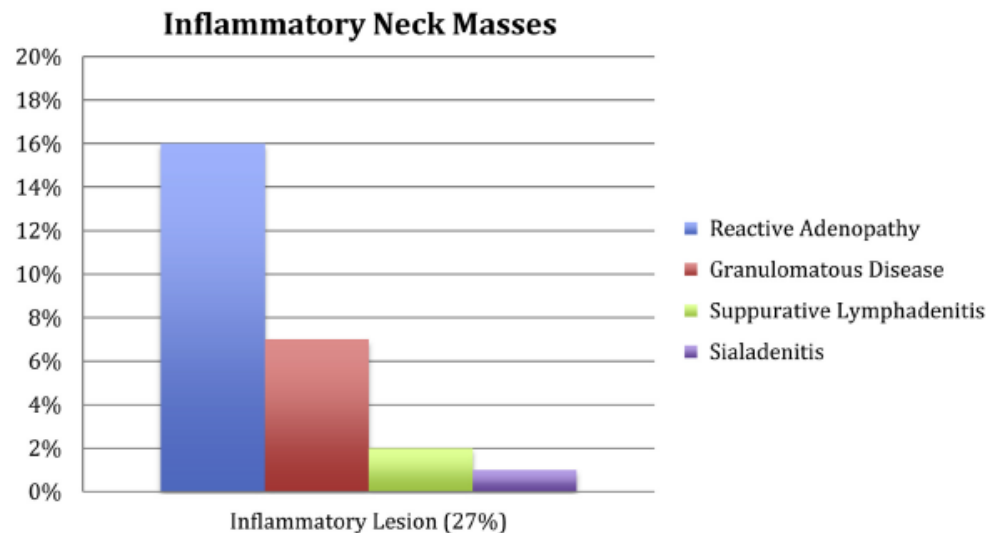

Fig. 16. Inflammatory neck masses of the neck in children. (Data from Torsiglieri AJ Jr, Tom LW, Ross AJ 3rd, et al. Pediatric neck masses: guidelines for evaluation. Int J Pediatr Otorhinolaryngol 1988;16(3):199-210.)

Antibiotic guidelines

Suggest empiric treatment with antibiotics for :

- pts with failure to regress ~4-wks
- pts without systemic symptoms
- node < 2-3 cm
- unilateral adenopathy
- associated erythema and tenderness

S. aureus and group A strep most common pathogens

10 day course of Cephalexin, amoxicillin/clavulanate, or clindamycin

IF:

- no decrease in size after 4-6 weeks
- or after appropriate abx course
- or signs of abscess formation or ulceration
- or matted/rubbery nodes without inflammation
- Or other concerning findings,
→ for biopsy or surgical excision, other evaluation

Pocket Guide to
Antimicrobial Therapy
in
**Otolaryngology —
Head and Neck Surgery**
13th Edition
DAVID N.F. FAIRBANKS, M.D.



The American Academy of Otolaryngology—
Head and Neck Surgery Foundation

Long, et al. Principles and practice of pediatric infectious disease, 2nd ed. 2003
Torsiglieri , et al. Int J Pediatr Otol 1988;16(3);199-210
Dulin, et al. Am Fam Physician 2008;78(9);1097-98



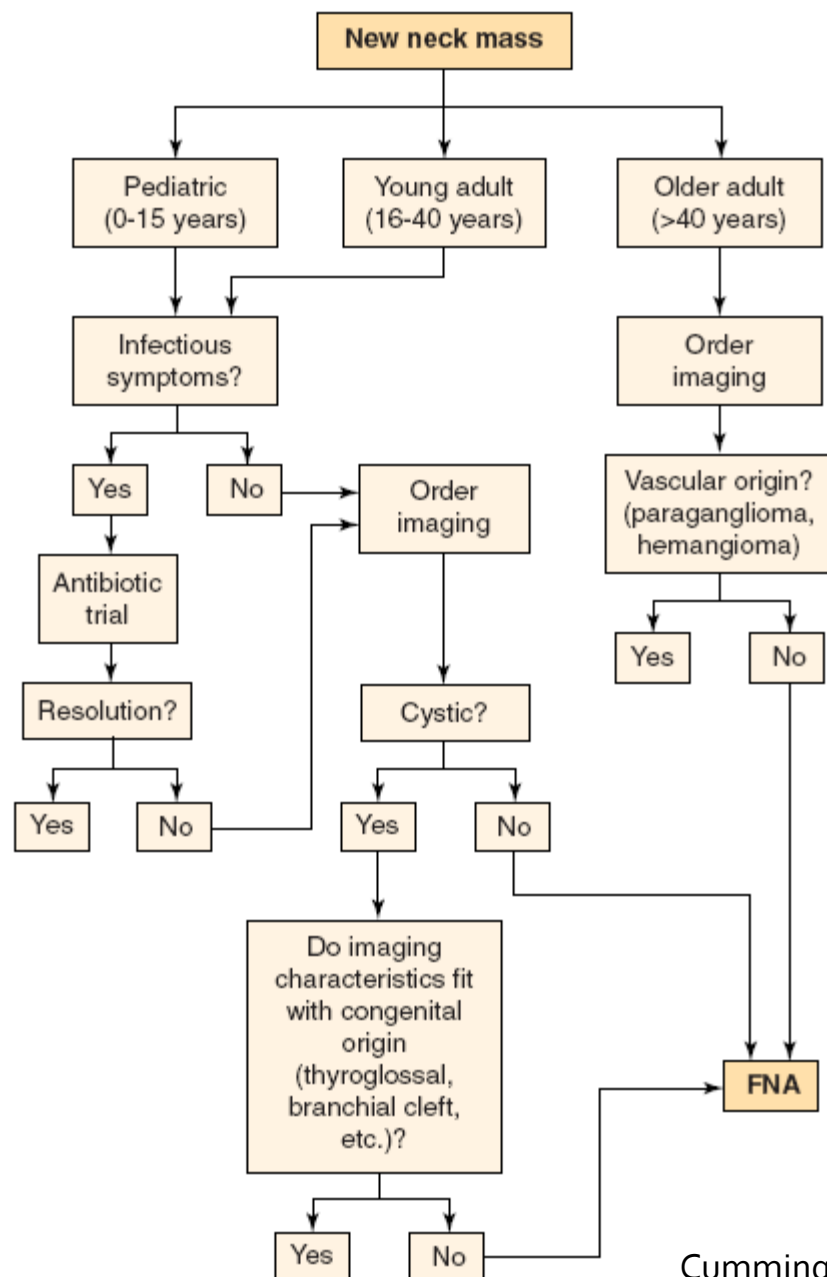

Cummings et al. Otolaryngology-HNS, 5th ed

Figure 116-2. Diagnostic schema for a new neck mass.

Peds neck mass - Evaluation

Imaging Studies

- Ultrasound
 - Allows differentiation between solid vs cystic
 - Assess normal thyroid tissue location in TGDC
- CT with contrast
 - Allows differentiation between phlegmon and abscess
 - Better anatomic detail, surgical planning
- MRI
 - Ideally suited for soft-tissue evaluation (ie vascular malformations)

Lab Studies

Can be useful particularly if malignancy or systemic infection suspected

- CBC
- ESR
- Ca if suspect sarcoidosis
- PPD
- Serology
 - EBV, CMV, cat-scratch disease, monospot
- FNA
 - For culture, histopathology

Peds neck mass

Indications for referral:

- Concern for neoplasm/malignancy
 - supraclavicular mass, posterior triangle mass
 - enlarging mass, size > 2cm
 - B symptoms without signs of associated infection
- Concern for congenital lesion
 - midline or lateral mass
- Concern for abscess or atypical infectious/inflammatory lesion
 - persistent, unilateral adenopathy
 - no resolution after single course of broad spectrum antibiotic
- Neck mass duration > 6 weeks

Lymphoma is most common malignancy that presents as a neck mass in children

Pediatric neck masses

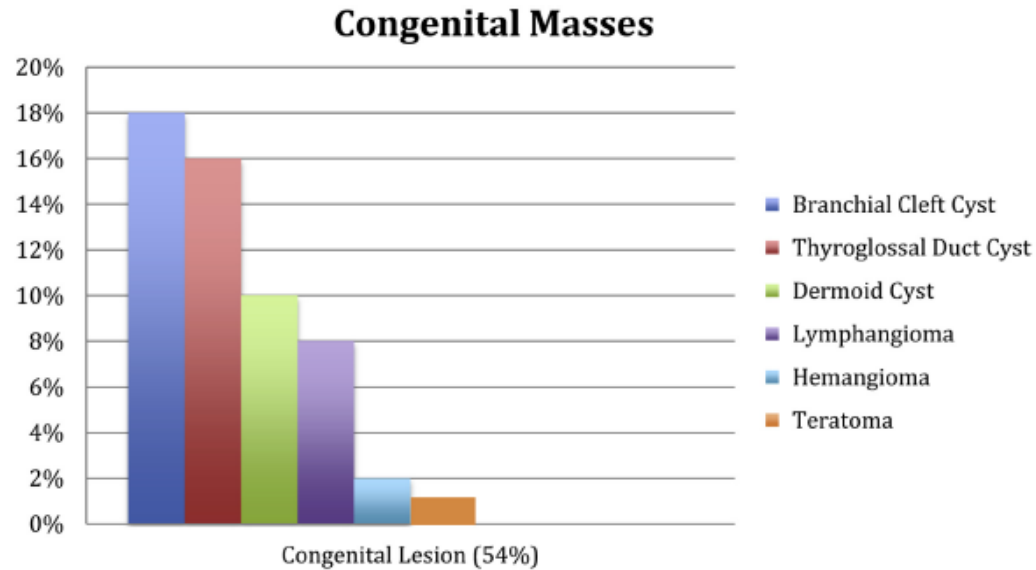

Fig. 2. Categories of congenital neck masses in children. (*Data from Torsiglieri AJ Jr, Tom LW, Ross AJ 3rd, et al. Pediatric neck masses: guidelines for evaluation. Int J Pediatr Otorhinolaryngol 1988;16(3):199–210.*)

Congenital neck masses



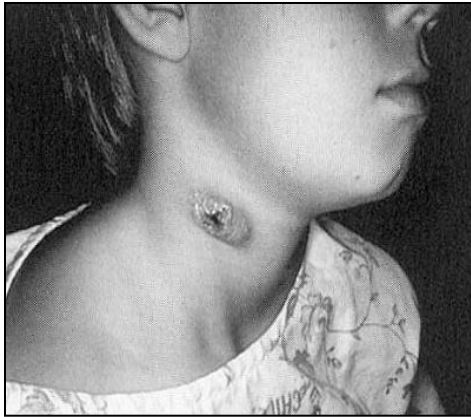

Second Branchial Cleft Sinus



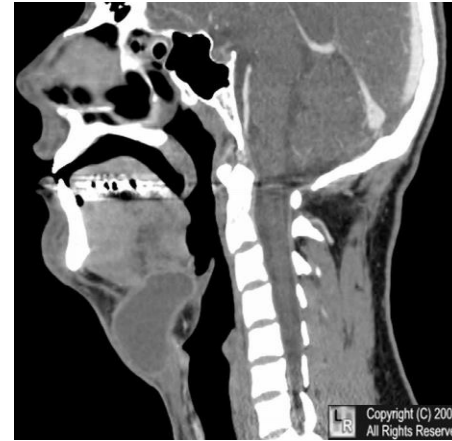

Thyroglossal duct cyst



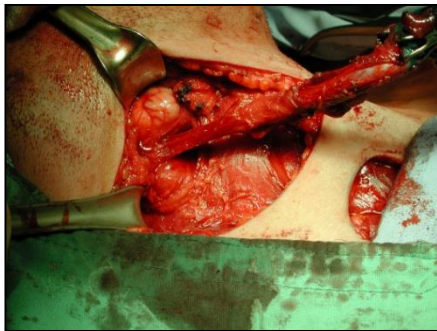

Excision of entire cyst tract



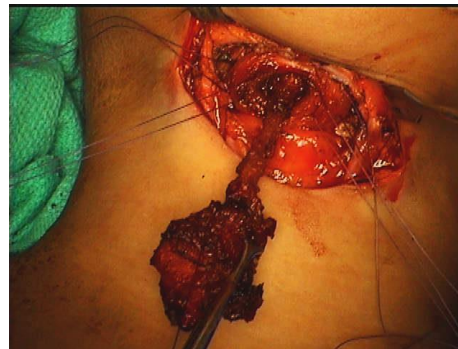

Excision of entire cyst tract including medial hyoid bone

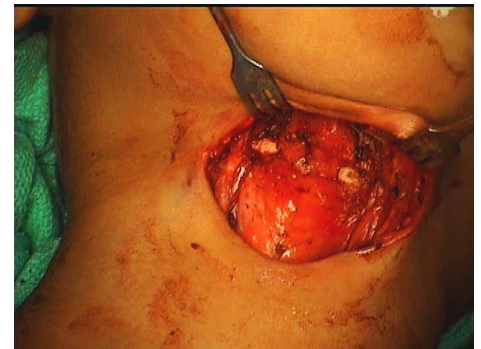

Parotid mass

7 yo with R parotid mass for 6 weeks, not responsive to 7 days of abx, low grade fevers, firm mass with central fluctuance, some tenderness, adjacent erythema and induration, normal facial nerve function



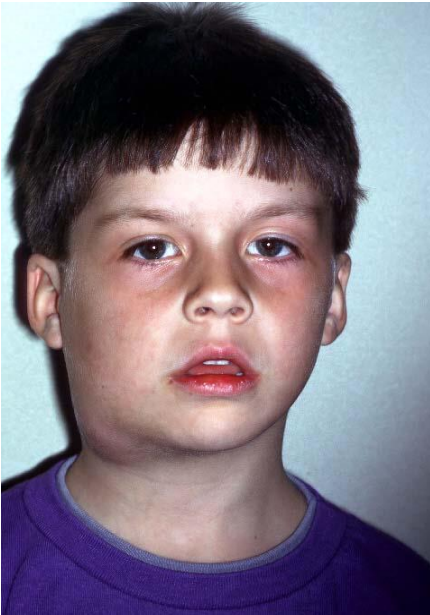

7 yo with R parotid mass for 6 weeks, not responsive to 7 days of abx, afebrile, no pain, firm mass with normal overlying skin, normal facial nerve function



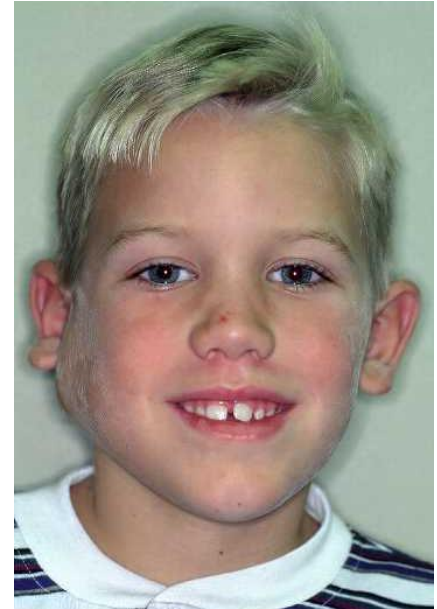

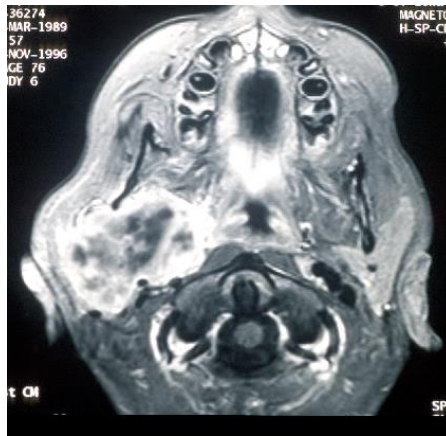

Pediatric neck mass



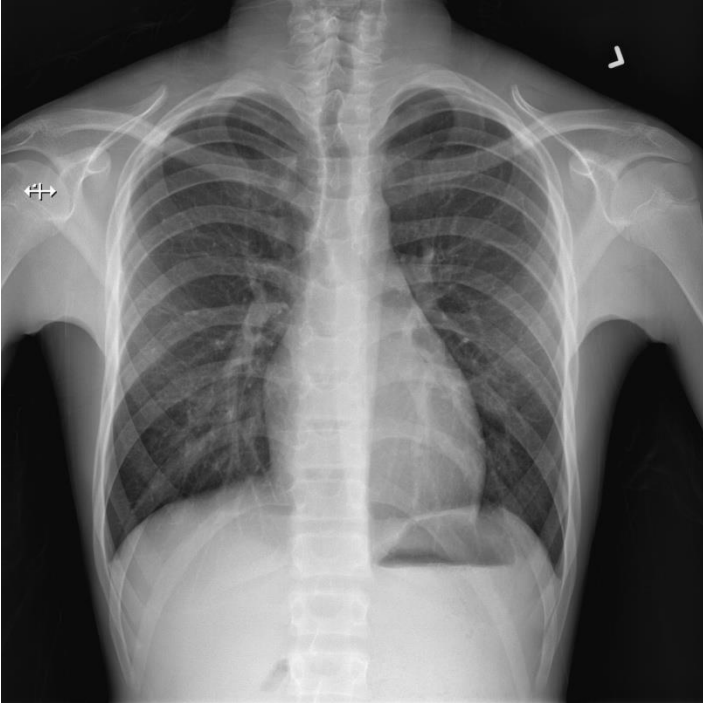

14 yo healthy male presents with DOE,
CXR obtained showing R deviation of trachea

US obtained showing ~ 3.5 cm solid nodule in
L thyroid lobe

FNA obtained showing follicular neoplasm

Underwent hemithyroidectomy showing
Follicular variant of papillary thyroid cancer

Neck mass

- Do not observe neck mass for > 2-4 wks in adult, > 6 wks in peds
 - Peds LN > 2-3 cm, adult LN/mass size >1.5 cm
- CT scan with contrast and FNA of mass are most useful dx tools, helpful if done before referral
 - U/S better than CT if pediatric patient or thyroid mass