

Accidental endoscopic piercing of the tongue with an Ovesco clip

A 77-year-old woman was sent to our center for radiological investigation of a suspect pancreatic lesion. A computed tomography (CT) scan with contrast had been performed of a malignant pancreatic neoplasia invading mesenteric vessels and conditioning jaundice. Under deep sedation with intravenous propofol (Diprivan; Astra Zeneca, Wilmington, Delaware, North Carolina, USA), the patient underwent endoscopic ultrasound to stage the lesion. During the passage of the endoscope between the stomach and duodenum, we observed a 15-mm diameter, full-thickness lesion on the posterior wall of the duodenal bulb, just above the duodenal knee.

Using an operative gastroscope (Pentax EG 3490K; Pentax, Hamburg, Germany), we tried to place on the perforation an 11-mm clip with sharp teeth (Ovesco Endoscopy, Tübingen, Germany) but, during the passage of the mouthpiece, the clips



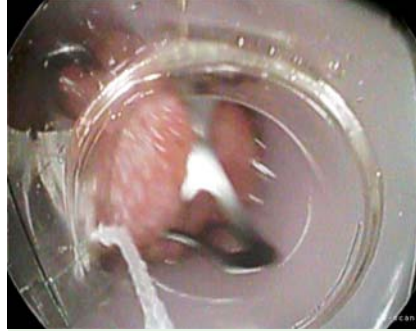

Fig. 1 Ovesco clip accidentally released on the tongue.

were accidentally released on the tongue (▶ **Fig. 1**). This was probably due to too much thread tension release. The clip was immediately removed manually.

Endoscopy_UCTN_Code_CPL_1AH_2AJ

Competing interests: None

B. Mangiavillano, E. Morandi, E. Masci

Gastrointestinal Endoscopy; Azienda Ospedaliera San Paolo – University Hospital, University of Milan, Milan

Bibliography

DOI <http://dx.doi.org/10.1055/s-0032-1309354>
 Endoscopy 2012; 44: E221
 © Georg Thieme Verlag KG
 Stuttgart · New York
 ISSN 0013-726X

Corresponding author

B. Mangiavillano, MD

Gastrointestinal Endoscopy
 Azienda Ospedaliera San Paolo – University Hospital, University of Milan
 8 Via A. di Rudini
 20142 Milano
 Italy
 Fax: +39-02-81844647
 b_mangiavillano@hotmail.com