

Oral candidiasis profile of the Indonesian HIV-infected pediatric patients at UPIPI Dr. Soetomo General Hospital, Surabaya, Indonesia

by Diah Savitri Ernawati

Submission date: 28-Jul-2020 08:16PM (UTC+0800)

Submission ID: 1363211751

File name: oral_candidiasis_profile.pdf (1.54M)

Word count: 4079

Character count: 22883

Oral candidiasis profile of the Indonesian HIV-infected pediatric patients at UPIPI Dr. Soetomo General Hospital, Surabaya, Indonesia

Mario P. Mensana¹, Diah S. Ernawati², Alexander P. Nugraha³, Bagus Soebadi², Erwin A. Triyono⁴, Dominicus Husada⁵, Remita A. Prasetyo⁶, Sulistyowati B. Utami⁶, Irna Sufiawati⁷

¹Undergraduate Student, Faculty of Dental Medicine, Universitas Airlangga, Surabaya, Indonesia

²Department of Oral Medicine, Faculty of Dental Medicine, Universitas Airlangga, Surabaya, Indonesia

³Doctoral Student of Medical Science, Faculty of Medicine, Universitas Airlangga, Surabaya, Indonesia

⁴Department of Internal Medicine, Faculty of Medicine, Universitas Airlangga, Intermediate Care and Infectious Disease Centre, Dr. Soetomo Hospital, Surabaya, Indonesia

⁵Department of Child Health, Faculty of Medicine, Universitas Airlangga, Intermediate Care and Infectious Disease Centre, Dr. Soetomo Hospital, Surabaya, Indonesia

⁶Division of Oral Medicine, Dental and Oral Health Unit Dr. Soetomo Hospital, Surabaya, Indonesia

⁷Department of Oral Medicine, Faculty of Dental Medicine, Padjajaran University, Indonesia

Abstract

Introduction: Indonesia is stated as one of Asia's fastest growing HIV epidemics, yet to date, studies on the characteristics of human immunodeficiency virus (HIV) infection, especially on Indonesian children, are very limited. Opportunistic infections, such as oral candidiasis have been an integral part of the disease and related to important diagnostic and prognostic values of the infection. The aim of this study was to determine the candidiasis profile of the Indonesian HIV-infected pediatric patients, and to correlate the clinical types of candidiasis with highly active antiretroviral therapy (HAART) use and the level of immune suppression.

Material and methods: HIV-infected pediatric patients attending the Intermediate Care and Infectious Disease Centre (UPIPI), Dr. Soetomo Hospital outpatient clinic between June-October 2017 were examined intraorally for the presence of oral candidiasis. Identification of *Candida* species was based on colony morphology on CHROM-Agar, hydrolysis of urea, carbohydrate fermentation tests, thermotolerance test, and microscopic morphology on slide culture from oral swab samples. Other relevant data regarding each patient were also obtained from medical records.

Results: Oral candidiasis was found in 55.17% patients, with 3 different clinical types: pseudomembranous (21.43%), erythematous (14.29%), and angular cheilitis (46.3%). There was a significant relationship between HAART with erythematous type ($p < 0.05$) and even stronger with the pseudomembranous type of *Candida* ($p < 0.01$). There was significant relationship between the level of immune suppression and pseudomembranous type ($p < 0.05$) and even stronger with the erythematous type ($p < 0.01$).

Conclusions: Concurrent pseudomembranous and erythematous candidiasis may indicate advanced progression of HIV-infected pediatric patients, therefore further studies are required to validate our findings.

HIV AIDS Rev 2018; 17, 4: 272-277
DOI: <https://doi.org/10.5114/hivar.2018.80259>

Key words: children, HIV/AIDS, opportunistic infection, oral candidiasis.

Address for correspondence: Prof. Diah S. Ernawati,
Faculty of Dental Medicine, Universitas Airlangga, Jl. Mayjend
Prof Dr Moestopo 47, 60132, Surabaya, Indonesia,
phone: +62 811376403, e-mail: diah-s-e@fkg.unair.ac.id

Article history:
Received: 31.01.2018
Received in revised form: 08.04.2018
Accepted: 30.04.2018
Available online: 30.11.2018

International Journal
of HIV-Related Problems
**HIV & AIDS
Review**

Introduction

Human immunodeficiency virus (HIV) infection in Indonesia is stated as one of Asia's fastest growing epidemics [1, 2]. Although there had been a national commitment to UNAIDS's "Getting to Zero" goal by 2015, Indonesia failed to cease the spread of new infections within the allocated time frame [3, 4]. To date, HIV incidence is still high with a rate of 48,000 new cases per year [1]. With 17,000 islands, as the world's largest archipelago country, connectivity between islands become main problem that greatly influence the ability to deliver healthcare services to all parts of the country. Limited access to health centers as well as poor understanding of the symptoms of the disease caused that only 35% of patients have been diagnosed and 13% of patients who are already on treatment received help [1, 2, 5, 6]. The failure to properly diagnose and treat HIV-infected individuals leads to an enormous spread of the infection to people of all ages, with no exception to newborns. In recent years, the number of HIV-infected infants and children have grown remarkably, with more than 230% increase from 2010 [7]. To overcome challenges on this growing epidemic, various studies to evaluate characteristics of HIV infection in Indonesia are critical. Opportunistic infections that manifest in the oral cavity has been an integral part of the disease that mirrors the general health of an individual. Of the many oral opportunistic infections, oral candidiasis is the most prevalent manifestation found in immunocompromised host [8, 9]. It is related to important diagnostic and prognostic values to HIV infection as well as in detecting treatment failure [10]. However, to date, studies on oral candidiasis were dominated by other countries, with scarcely any data from Indonesia, especially on pediatric patients. This aim of this study was to determine the candidiasis profile of the Indonesian HIV-infected pediatric patients, and to correlate the clinical types of candidiasis with highly active antiretroviral therapy (HAART) use and the level of immune suppression.

Material and methods

The study protocol was reviewed and approved by the Ethics Committee of Dr. Soetomo Hospital (No: 326/Panke.KKE/V/2017) and the Health Research Ethical Clearance Commission Universitas Airlangga (No: 137/HRECC.

FODM/VIII/2017). Confirmed HIV-seropositive pediatric patients attending the outpatient clinic, Intermediate Care and Infectious Disease Centre (UPIPI), Dr. Soetomo Hospital between June-October 2017 were recruited in this cross-sectional study. The age limit for all pediatric patients was set to 18 years, in consistency with the applied laws and regulations in Indonesia [11]. Prior to oral examination, a written consent was obtained from parents/guardians of the patients. An oral examination was carried out for each Indonesian patient by qualified oral medicine specialists, without prior knowledge of patient's immunologic status or whether the patient had received HAART or not. An examination was conducted while the patient was seated in a dental chair using disposable dental mirrors, sterile gauze pads, and tongue blades under adequate lighting. Oral candidiasis was diagnosed by its clinical features as: 1) pseudomembranous type; 2) erythematous type, and 3) angular cheilitis according to EC-Clearinghouse clinical diagnostic criteria [12]. Microbiological test to identify particular *Candida* species causing the infection was completed from oral swab sample. Oral swabs were collected from patients presented with oral candidiasis at the time of examination. These swabs were immediately immersed in sabouraud dextrose liquid medium and taken to the laboratory for culture. *Candida* species were identified based on: colony morphology on CHROM-Agar, hydrolysis of urea, carbohydrate fermentation tests, and thermotolerance test at 42-45°C and microscopic morphology on slide culture. Information on patient's immunological status and whether the patient had received HAART or not was obtained from the patient's medical record. Immunological status of each patient was determined by their age-specific CD4 values (CD4% or CD4 count) within 6 months interval from the time of oral examination, according to the WHO immunological classification (Table 1) [13]. The 6 months' time frame is in accordance with the Indonesian Ministry of Health guidelines on CD4 monitoring [14]. The data obtained were tabulated and subjected to statistical analysis using Statistical Package of Social Sciences (SPSS) 17.0 for windows. Chi-square tests were used to find the significances and associations of oral candidiasis to anti-retroviral therapy and to the level of immune suppression. *P* values < 0.05 were considered significant, and *p* values < 0.01 were considered very significant.

Table 1. WHO immunological classification for established HIV infection [13]

HIV-associated immunodeficiency	Age-related CD4 values			
	< 11 months (CD4%)	12-35 months (CD4%)	36-59 months (CD4%)	> 5 years (absolute number per mm ³)
None	> 35	> 30	> 25	> 500
Mild	30-35	25-30	20-25	350-499
Advanced	25-29	20-24	15-19	200-349
Severe	< 25	< 20	< 15	< 200

Table 2. Association of different types of oral candidiasis with

	No. of patients (n =28)		Chi-square	p value
	HAART	HAART naïve		
Pseudomembranous candidiasis (n = 6)				
Yes	3 (10.71%)	3 (10.71%)	7.96	0.005**
No	21 (75%)	1 (3.57%)		
Erythematous candidiasis (n = 4)				
Yes	2 (7.14%)	2 (7.14%)	4.86	0.027*
No	22 (78.57%)	2 (7.14%)		
Angular cheilitis (n = 13)				
Yes	10 (35.71%)	3 (10.71%)	1.53	0.216
No	14 (50%)	1 (3.57%)		

*Significant relationship between both variables (p value < 0.05)

**Very significant relationship between both variables (p value < 0.01)

Results

A total of 28 HIV-infected patients, 14 (50%) females and 14 (50%) males, participated in the current study. Participants were between 1-15 years, with mean age 6.8 ± 3.1 years. Oral candidiasis was found in 16 (57.14%) patients with 3 different clinical types. Of these children, 6 (21.43%) exhibited pseudomembranous type (Fig. 1A and 2), 4 (14.29%) with erythematous type (Fig. 1B), and 13 (46.43%) with angular cheilitis (Fig. 3). Analysis of *Candida* cultures isolated from those lesions identified two different species – *Candida albicans* (Fig. 4) and *C. tropicalis* (Fig. 5).

Pseudomembranous type was found in 3 (10.71%) patients on HAART and 3 (10.71%) patients HAART naïve. Erythematous type was found in 2 (7.14%) patients on HAART and 2 (7.14%) patients HAART naïve. Angular cheilitis was found in 10 (35.71%) patients on HAART and 3 (10.71%) patients HAART naïve. Statistical analysis using Chi-square tests on SPSS 17.0 showed a significant relationship ($p < 0.05$) between HAART and erythematous type, and even stronger relationship ($p < 0.01$) with the pseudomembranous type (Table 2). No patient in the study was classified into advanced immune suppression based on their age-specific CD4 values (Table 1). Pseudomembranous type was found in: 1 (3.57%) patient with no immune suppression, 1 (3.57%) patient with mild immune suppression, and 4 (14.29%) patients with severe immune suppression. Erythematous type was found in 4 (14.29%) patients with severe immune suppression. Angular cheilitis was found in: 7 (25%) patients with no immune suppression, 1 (3.57%) patient with mild immune suppression, and 5 (17.86%) patients with severe immune suppression. Statistical analysis using Chi-square tests on SPSS 17.0 showed a significant relationship ($p < 0.05$) between the level of immune suppression and pseudomembranous type, and even stronger relationship ($p < 0.01$) with the erythematous type (Table 3).

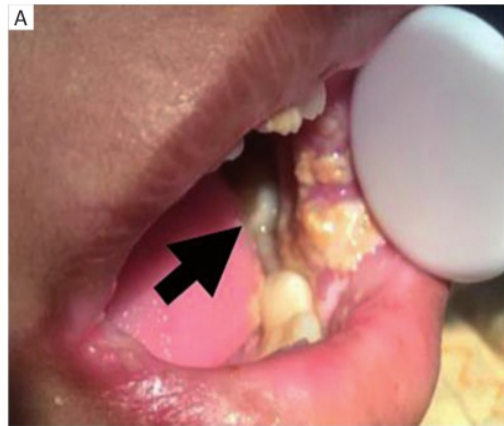

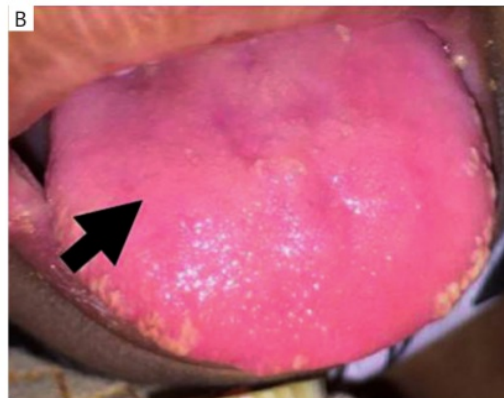

Figure 1. HIV/AIDS infected children with concurrent types of oral candidiasis. **A)** Pseudomembranous candidiasis on buccal mucosa. **B)** Erythematous candidiasis on dorsum of tongue

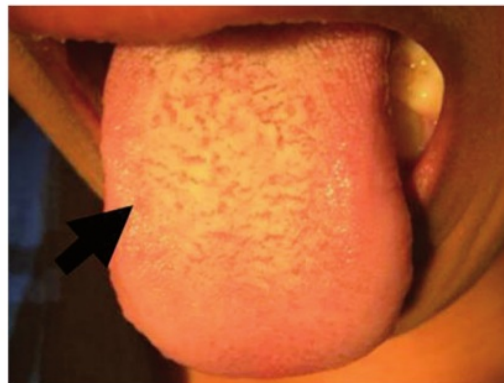

Figure 2. HIV/AIDS infected children with pseudomembranous candidiasis on dorsum of tongue

Table 3. Association of different types of oral candidiasis with immunological status

	No of patients (n = 28) WHO immune suppression classification				Chi-square	p value
	None	Mild	Advanced	Severe		
Pseudomembranous candidiasis (n = 6)						
Yes	1 (3.57%)	1 (3.57%)	0	4 (14.29%)	8.25	0.041*
No	17 (60.71%)	2 (7.14%)	0	3 (10.71%)		
Erythematous candidiasis (n = 4)						
Yes	0	0	0	4 (14.29%)	14.00	0.003**
No	18 (64.29%)	3 (10.71%)	0	3 (10.71%)		
Angular cheilitis (n = 13)						
Yes	7 (25%)	1 (3.57%)	0	5 (17.86%)	2.38	0.498
No	11 (39.29%)	2 (7.14%)	0	2 (7.14%)		

*Significant relationship between both variables (p < 0.05)
 **Very significant relationship between both variables (p < 0.01)

Discussion

The EC-Clearinghouse clinical diagnostic criteria included oral candidiasis as one of the five orofacial lesions commonly associated with pediatric HIV infection [12, 15]. Previous studies showed that the prevalence of oral candidiasis worldwide could be as high as 88% in Chilean HIV-positive children without antiretroviral therapy, and 79.1% in African HIV-positive children who already undergoing antiretroviral therapy. While in Asia, the highest oral candidiasis prevalence among children without antiretroviral therapy was reported to be 57.6%, and among children on therapy it was 45.9% [10]. In this study, a mix population of children (n = 24) undergoing HAART and children (n = 4) without HAART resulted in 57.14% prevalence. This prevalence is in between those studies conducted in Asia. Variation in the prevalence of oral candidiasis can be explained by several factors: characteristics of the studied population, adherence and duration under antiretroviral therapy, and geographical settings [10]. Oral candidiasis is primarily caused by *Candida albicans*. However, different studies have found an increasing number of non-albicans *Candida* species to cause the infection. *Candida* species vary widely in terms of their pathogenicity and virulence in causing an infection as well as their response to anti-fungal regimens [16]. A study from Northern Thailand among perinatally HIV-infected children identified *C. albicans* as the predominant causative agent, while only 2 cases were found with the respective *C. glabrata* and *C. krusei* [17]. In this study, another species, *C. tropicalis*, was also isolated from pediatric patients. With the advent of antiretrovirals therapies, the prevalence of oral candidiasis has been significantly decreased according to many studies [18-20]. Antiretroviral therapy effectively suppresses HIV replication through various mechanisms and thus allows immune restoration [21]. However, restored immunity does not imply a total eradication of oral candidiasis for those already undergoing HAART, as shown in this study. Pseudomembranous and erythematous types were mostly

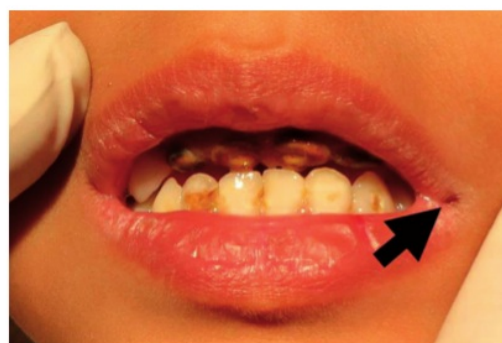

Figure 3. HIV/AIDS infected children with angular cheilitis

absent in patients undergoing HAART. Statistical analysis demonstrates both candidiasis types have significant associations to HAART use, yet no so for angular cheilitis. Different studies on the effect of antiretroviral therapy on oral candidiasis show conflicting results as some studies present significant reduction in prevalence, while others show the opposite [22-24]. In 10 patients undergoing HAART, angular cheilitis was found at the time of oral examination, however, other predisposing factors may explain its occurrence. Decreased vertical dimension due to incomplete teeth eruption during mixed dentition may cause saliva accumulation at the corners of the mouth that predisposes to angular cheilitis [25]. Long-term use of antiretroviral drugs, especially zidovudine, may also cause adverse effects. Furthermore, zidovudine according to studies, can cause anemia. Although patients' anemia could not be confirmed due to the absence of complete blood test corresponding to intraoral examination, it may as well predispose to angular cheilitis [26]. Oral candidiasis in this study was found in varying levels of immune suppression: none, mild, and severe. Patients with oral candidiasis in none or mild immune suppression

Figure 4. Analysis of *Candida* cultures. **A)** Green *C. albicans* colonies on CHROM-Agar plate. **B)** *C. albicans* – hydrolysis of urea and carbohydrate fermentation tests (dextrose, lactose, sucrose, maltose, galactose, trehalose). **C)** *C. albicans* microscopic morphology on slide culture

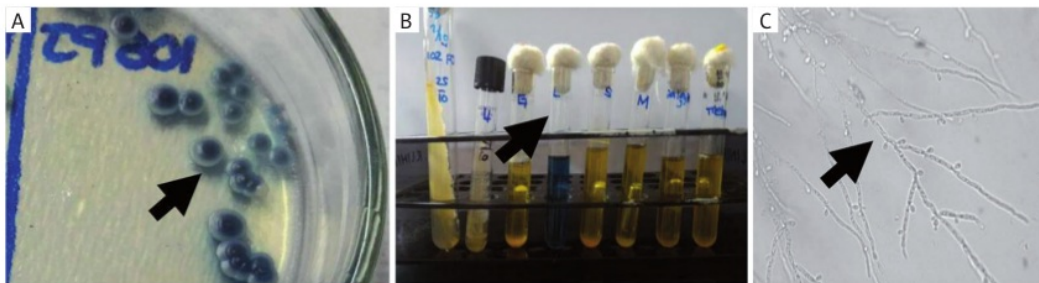

Figure 5. Analysis of *Candida* cultures. **A)** Metallic blue *C. tropicalis* colonies on CHROM-Agar plate. **B)** *C. tropicalis* – hydrolysis of urea and carbohydrate fermentation tests (dextrose, lactose, sucrose, maltose, galactose, trehalose). **C)** *C. tropicalis* microscopic morphology on slide culture

levels exhibited only one type of oral candidiasis at the time of examination (pseudomembranous type, erythematous type, or angular cheilitis). In contrast, patients with severe immune suppression exhibited more than one oral candidiasis types. Pseudomembranous and erythematous types were mostly absent in patients with none and mild immune suppression levels, yet not so for angular cheilitis. There is no significant difference between the number of children with angular cheilitis and without angular cheilitis in those levels of immune suppression. The aforementioned predisposing factors may contribute significantly to angular cheilitis presence in these patients. The presence of pseudomembranous or erythematous candidiasis in patients with none and mild immune suppression, despite that *Candida* has low virulence level, might be explained by the interaction between HIV protein and *Candida*. A study demonstrated that TAT (transcriptional activator) proteins that can be detected in saliva of HIV-infected individuals are able to bind to receptors on *C. albicans*' cell wall to trigger morphological changes. Following TAT binding to receptors, *C. albicans* transform from yeast to hyphae to produce secreted aspartyl proteinase (SAP) enzymes. SAP is an excellent extracellular hydrolytic enzyme that is capable of destroying mucosal cell wall

of the oral cavity to facilitate adhesion and invasion of *C. albicans*. This interaction favors oral candidiasis to manifest in the oral cavity [27]. Some patients were also accompanied by symptoms of xerostomia. This was confirmed by the explanations from parents/guardians that an additional fluid was necessary to help their child to swallow food during meal and/or the attachment of buccal mucosa on dental mirrors, once the dental mirror was retracted. Xerostomia is mainly caused (though not absolute) by the lack of salivary gland secretion (hyposalivation). This condition causes antimicrobial molecules, such as secretory immunoglobulin A (sIgA) and beta-defensin, which play important roles in preventing the adhesion and significantly reducing the colonization of *Candida* to oral mucosa [28-30]. All of these factors might increase the probability of oral candidiasis, although CD4 value was not directly affected.

Conclusions

Pseudomembranous and erythematous types are both significantly correlated to HAART use and the level of immune suppression. In this study, concurrent pseudomem-

braneous and erythematous candidiasis as seen only in patients with severe immune suppression, may indicate treatment failure and more advanced stage of HIV disease. Further studies are required to assess the coexistent of both types of candidiasis for its sensitivity and specificity to be used as a marker of severely declining immunity.

Acknowledgement

The authors would like to thank physicians, nurses, staffs, and volunteers of the Intermediate Care and Infectious Disease Center (UPIPI), Dr. Soetomo Hospital for providing technical support throughout this study and for the exceptional assistance provided to the patients.

Conflict of interests

The authors declare no conflicts of interest.

References

1. The Joint United Nations Program on HIV/AIDS. UNAIDS data book 2017. Available at: http://www.unaids.org/sites/default/files/media_asset/20170720_Data_book_2017_en.pdf (Accessed: 10.01.2018).
2. Wisaksana R, Alisjahbana B, van Crevel R, et al. Challenges in delivering HIV-care in Indonesia: experience from a referral hospital. *Acta Med Indonesia* 2009; 41 Suppl 1: 45-51.
3. The Joint United Nations Program on HIV/AIDS. UNAIDS 2011-2015 strategy: Getting to Zero. Available at: http://www.unaids.org/sites/default/files/sub_landing/files/JC2034_UNAIDS_Strategy_en.pdf (Accessed: 14.01.2018).
4. The Joint United Nations Program on HIV/AIDS. ASEAN leaders commit to "Getting to Zero". Available at: http://www.unaids.org/en/resources/presscentre/featurestories/2011/november/20111123a_sean (Accessed: 20.01.2018).
5. Pisani E, Olivier KM, Nugroho K. Indonesia's road to universal health coverage: a political journey. *Health Policy Plan* 2017; 32: 267-276.
6. National AIDS Commission Indonesia. National consultation on legal and policy barriers to HIV in Indonesia. Available at: <https://hivlawcommission.org/wp-content/uploads/2017/06/rbap-hhd-2015-national-consultation-legal-policy-barriers-hiv-indonesia.pdf> (Accessed: 21.01.2018).
7. Directorate General CDC & EH - Ministry of Health of Indonesia. Laporan situasi perkembangan HIV-AIDS di Indonesia Jan-Maret 2017. Available at: http://www.aidsindonesia.or.id/ck_upload/files/Laporan%20HIV%20AIDS%20TW%201%202017.pdf (Accessed: 10.01.2018).
8. Sharma G, Oberoi SS, Vohra P, Nagpal A. Oral manifestations of HIV/AIDS in Asia: Systematic review and future research guidelines. *J Clin Exp Dent* 2015; 7: e419-e427.
9. Nazemismalman B, Vahabi S, Bayat N, Ansari A. Early diagnosis of oral manifestation in HIV infected pediatric patients, a review of current literature. *Pediatr Neonatal Biol* 2016; 3: 001.
10. Gaitán-Cepeda LA, Sánchez-Vargas O, Castillo N. Prevalence of oral candidiasis in HIV/AIDS children in highly active antiretroviral therapy era: A literature analysis. *Int J STD AIDS* 2015; 26: 625-632.
11. Indonesian Law and Regulations. Undang-undang Republik Indonesia nomor 23 tahun 2002 tentang perlindungan anak. Available at: <http://www.kinerja.or.id/pdf/86547a83-b8d6-461f-afae-f16f-968fae8e.pdf> (Accessed: 10.04.2017).
12. EC-Clearinghouse. Classification and diagnostic criteria for oral lesions in HIV infection. EC-Clearinghouse on Oral Problems Related to HIV Infection and WHO Collaborating Centre on Oral Manifestations of the Immunodeficiency Virus. *J Oral Pathol Med* 1993; 22: 289-291.
13. World Health Organization. WHO case definitions of HIV for surveillance and revised clinical staging and immunological classification of HIV-related disease in adults and children. WHO Press, France 2007; pp. 14-15.
14. Ministry of Health Republic of Indonesia. Pedoman penerapan terapi HIV anak 2014. Available at: <http://www.spiritia.or.id/dokumen/pedoman-hivanak2014.pdf> (Accessed: 10.04.2017).
15. Leao JC, Riberiro CMB, Carvalho AAT, et al. Oral complications of HIV disease. *Clinics* 2009; 64: 459-470.
16. Byadarahally Raju S, Rajappa S. Isolation and identification of *Candida* from the oral cavity. *ISRN Dent* 2011; 2011: 487921.
17. Pongsiriwet S, Iamaroon A, Sriburee P, et al. Oral colonization of *Candida* species in perinatally HIV-infected children in northern Thailand. *J Oral Sci* 2004; 46: 101-105.
18. Rao KV, Chitturi RT, Kattappagari KK, et al. Impact of highly active antiretroviral therapy on oral manifestations of patients with human immunodeficiency virus/acquired immunodeficiency syndrome in South India. *Indian J Sex Transm Dis* 2015; 36: 35-39.
19. Ponnamm SR, Srivastava G, Theruru K. Oral manifestations of human immunodeficiency virus in children: An institutional study at highly active antiretroviral therapy centre in India. *J Oral Maxillofac Pathol* 2012; 16: 195-202.
20. Taiwo OO, Hassan Z. The impact of Highly Active Antiretroviral Therapy (HAART) on the clinical features of HIV-related oral lesions in Nigeria. *AIDS Res Ther* 2010; 7: 19.
21. Wilson EMP, Sereti I. Immune restoration after antiretroviral therapy: the pitfalls of hasty or incomplete repairs. *Immunol Rev* 2013; 254: 343-354.
22. Flanagan MA, Barasch A, Koenigsberg SR, et al. Prevalence of oral soft tissue lesions in HIV-infected minority children treated with highly active antiretroviral therapies. *Pediatr Dent* 2000; 22: 287-291.
23. Khongkuntian P, Grote M, Isaratanan W, et al. Oral manifestations in 45 HIV-positive children from Northern Thailand. *J Oral Pathol Med* 2001; 30: 549-552.
24. Hamza OJ, Matee MI, Simon EN, et al. Oral manifestations of HIV infection in children and adults receiving highly active anti-retroviral therapy [HAART] in Dar es Salaam, Tanzania. *BMC Oral Health* 2006; 6: 12.
25. Patil S, Rao RS, Majumdar B, Anil S. Clinical Appearance of Oral *Candida* Infection and Therapeutic Strategies. *Front Microbiol* 2015; 6: 1391.
26. Montessori V, Press N, Harris M, et al. Adverse effects of antiretroviral therapy for HIV infection. *CMAJ* 2004; 170: 229-238.
27. Gruber A, Lell CP, Speth C, et al. Human immunodeficiency virus type 1 TAT binds to *Candida albicans*, inducing hyphae but augmenting phagocytosis in vitro. *J Immunol* 2001; 104: 455-461.
28. Huber MA, Redding SW, Sankar V, Woo SB. Infectious Disease in Greenberg & Glick: *Burket's Oral Medicine*. 12th ed. BC Decker Inc, Hamilton 2015; pp. 560-561.
29. Mahajan B, Bagul N, Desai R, et al. Pseudomembranous Type of Oral Candidiasis is Associated with Decreased Salivary Flow Rate and Secretory Immunoglobulin A Levels. *Mycopathologia* 2015; 180: 75-80.
30. Vylkova S, Nayyar N, Li W, Edgerton M. Human β -Defensins Kill *Candida albicans* in an Energy-Dependent and Salt-Sensitive Manner without Causing Membrane Disruption. *Antimicrob Agents Chemother* 2007; 51: 154-161.

Oral candidiasis profile of the Indonesian HIV-infected pediatric patients at UPIPI Dr. Soetomo General Hospital, Surabaya, Indonesia

ORIGINALITY REPORT

19%

SIMILARITY INDEX

13%

INTERNET SOURCES

12%

PUBLICATIONS

9%

STUDENT PAPERS

PRIMARY SOURCES

- 1** Zuzanna Ślebioda, Elżbieta Szponar, Anna Kowalska. "Defensins and their role in the maintenance of the oral cavity homeostasis – a literature review", *Central European Journal of Immunology*, 2013

Publication

1%
- 2** James Chun-bong Li, Howard Chi-ho Yim, Allan SY Lau. "Role of HIV-1 Tat in AIDS pathogenesis: its effects on cytokine dysregulation and contributions to the pathogenesis of opportunistic infection", *AIDS*, 2010

Publication

1%
- 3** Barasch, A.. "Efficacy of chlorhexidine gluconate rinse for treatment and prevention of oral candidiasis in HIV-infected children: a pilot study", *Oral Surgery, Oral Medicine, Oral Pathology, Oral Radiology and Endodontology*, 200402

1%

4	www.archintsurg.org Internet Source	1%
5	www.celljournal.org Internet Source	1%
6	journals.sagepub.com Internet Source	1%
7	Desmonde, Sophie, Patrick A. Coffie, Edmond A. Aka, Clarisse Amani-Bosse, Eugène Messou, François Dabis, Andrea Ciaranello, and Valérie Leroy. "Health Care Resource Utilization in Untreated HIV-Infected Children in A Pediatric Programme, Abidjan, Côte d'Ivoire, 2004–2009 :", JAIDS Journal of Acquired Immune Deficiency Syndromes, 2013. Publication	1%
8	Hung, A., and F. Pradel. "A review of how the quality of HIV clinical services has been evaluated or improved", International Journal of STD & AIDS, 2015. Publication	1%
9	austinpublishinggroup.com Internet Source	1%
10	emedicine.qa01.medscape.com Internet Source	1%

11	Amanda Ramos da Cunha, Marina Bessel, Fernando Neves Hugo, Flávia Moreno Alves de Souza et al. "Sexual behavior and its association with persistent oral lesions: analysis of the POP-Brazil study", Clinical Oral Investigations, 2020 Publication	1%
12	ejfs.springeropen.com Internet Source	1%
13	www.nari-icmr.res.in Internet Source	1%
14	www.anionline.com Internet Source	1%
15	Submitted to Upper Sandusky High School Student Paper	1%
16	life-worldwide.org Internet Source	1%
17	Elizabeth F. Daher, Natália A. Rocha, Michelle J.C. Oliveira, Luiz F.L.G. Franco et al. "Renal Function Improvement with Pentavalent Antimonial Agents in Patients with Visceral Leishmaniasis", American Journal of Nephrology, 2011 Publication	1%
18	A Mwirigi, S Stockwell, D Radia, R	<1%

Kulasegaram, R Kesse-Adu. "Immune reconstitution inflammatory syndrome in a patient with HIV presenting as severe mixed haemolytic anaemia", International Journal of STD & AIDS, 2016

Publication

19

Joko Mulyanto, Dionne S Kringos, Anton E Kunst. "Socioeconomic inequalities in healthcare utilisation in Indonesia: a comprehensive survey-based overview", BMJ Open, 2019

Publication

20

Nazanin Narani. "Classifications of oral lesions in HIV infection", Journal Of Clinical Periodontology, 2/2001

Publication

21

Karen E. Charlton, K. Walton, L. Moon, K. Smith, A. T. McMahon, F. Ralph, M. Stuckey, F. Manning, J. Krassie. "“It could probably help someone else but not me”: A feasibility study of a snack programme offered to meals on wheels clients", The journal of nutrition, health & aging, 2013

Publication

22

Mathieu Marty, Emmanuelle Bourrat, Frédéric Vaysse, Mark Bonner, Isabelle Bailleul-Forestier. "Direct Microscopy: A Useful Tool to

<1%

<1%

<1%

<1%

Diagnose Oral Candidiasis in Children and Adolescents", Mycopathologia, 2015

Publication

-
- | | | |
|----|--|-----|
| 23 | nanoscalereslett.springeropen.com
Internet Source | <1% |
| 24 | www.nejm.org
Internet Source | <1% |
| 25 | publichealth.jmir.org
Internet Source | <1% |
| 26 | www.scirp.org
Internet Source | <1% |
| 27 | E. Blignaut. "Oral health needs of HIV/AIDS orphans in Gauteng, South Africa", AIDS Care, 2007
Publication | <1% |
| 28 | Submitted to Eastern Mediterranean University
Student Paper | <1% |
| 29 | www.imedpub.com
Internet Source | <1% |
| 30 | reliancepapersupport.net
Internet Source | <1% |
| 31 | Bezerra, T. M., D. C. Ferreira, F. L. Carmo, R. Pinheiro, D. C. A. Leite, F. S. Cavalcante, R. A. Belinho, R. S. Peixoto, A. S. Rosado, K. R. N. dos Santos, and G. F. B. A. Castro. | <1% |

"Herpesvirus in the oral cavity of children with leukaemia and its impact on the oral bacterial community profile", Journal of Clinical Pathology, 2015.

Publication

32

Submitted to University of Wales Swansea

Student Paper

<1%

33

id.123dok.com

Internet Source

<1%

34

Sri Utami, Anak Agung Sagung Sawitri, Luh Putu Lila Wulandari, I wayan Gede Artawan Eka Putra et al. "Mortality among people living with HIV on antiretroviral treatment in Bali, Indonesia: incidence and predictors", International Journal of STD & AIDS, 2017

Publication

<1%

35

Submitted to University of Technology, Sydney

Student Paper

<1%

36

"Liver & Pancreas", Laboratory Investigation, 2008

Publication

<1%

37

www.mcser.org

Internet Source

<1%

38

Eva-Maria Sommer, Søren Brostrøm.
"PROCEEDINGS: XV European Meeting of Trainees in Obstetrics and Gynaecology, 2

<1%

December 2005, Vall d'Hebron Hospital,
Barcelona, Spain", European Clinics in
Obstetrics and Gynaecology, 2006

Publication

39

Eric Jonasch, Lincy S. Lal, Bradley J. Atkinson,
Stacey DaCosta Byfield et al. "Treatment of
metastatic renal carcinoma patients with the
combination of gemcitabine, capecitabine and
bevacizumab at a tertiary cancer centre", BJU
International, 2011

Publication

<1%

40

scholar.uwindsor.ca

Internet Source

<1%

41

f1000researchdata.s3.amazonaws.com

Internet Source

<1%

42

Submitted to Nottingham Trent University

Student Paper

<1%

43

Submitted to The Institute for Optimum Nutrition

Student Paper

<1%

Exclude quotes Off

Exclude matches Off

Exclude bibliography Off

Oral candidiasis profile of the Indonesian HIV-infected pediatric patients at UPIPI Dr. Soetomo General Hospital, Surabaya, Indonesia

GRADEMARK REPORT

FINAL GRADE

/100

GENERAL COMMENTS

Instructor

PAGE 1

PAGE 2

PAGE 3

PAGE 4

PAGE 5

PAGE 6

PAGE 7
